Jones, Jennifer L Rotstein, David; Carey, Lauren FW: Zignature Kangaroo Formula: (b) (6) - EON-350158 Tuesday, March 27, 2018 3:25:32 PM Subject:

In case of interest - taurine level low?

From: PFR Event [mailto:pfreventcreation@fda.hhs gov]

Sent: Tuesday, March 27, 2018 3:20 PM

To: Cleary, Michael \* <Michael.Cleary@fda.hhs gov>; HQ Pet Food Report Notification <HQPetFoodReportNotification@fda.hhs gov>;

Subject: Zignature Kangaroo Formula: (b) (6) - EON-350158

A PFR Report has been received and PFR Event [EON-350158] has been created in the EON System

A "PDF" report by name "2044632-report pdf" is attached to this email notification for your reference Please note that all documents received in the report are compressed into a zip file by name "2044632-attachments zip" and is attached to this email notification

Below is the summary of the report:

**EON Key:** EON-350158 ICSR #: 2044632

EON Title: PFR Event created for Zignature Kangaroo Formula; 2044632

| AE Date           | (b) (6)              | Number Fed/Exposed | 1                          |
|-------------------|----------------------|--------------------|----------------------------|
| Best By Date      |                      | Number Reacted     | 1                          |
| Animal Species    | Dog                  | Outcome to Date    | Better/Improved/Recovering |
| Breed             | Retriever - Labrador |                    |                            |
| Age               | 13 Years             |                    |                            |
| District Involved | PFR- (b) (6) DO      |                    |                            |

Product information

**Individual Case Safety Report Number: 2044632** 

Product Group: Pet Food

Product Name: Zignature Kangaroo Formula

Description: At the time of diagnosis (b) (6) (6) (6) (6) was a 13 year old female spayed Labrador retriever who had been maintained on a Zignature Kangaroo formula She presented with a history of a progressive cough which, prior to presentation, became productive and she coughed up a small volume of pink foam (possible pulmonary edema) On examination she had a 2/6 left apical systolic heart murmur and on echo diagnosed with advanced dilated cardiomyopathy with severe left ventricular dilation, moderate to severe left ventricular systolic dysfunction, and moderate to severe left atrial dilation. Thoracic radiographs were suspicious for early congestive heart failure A whole blood taurine level was submitted and was low at 168 She was treatment with furosemide, benazepril, pimobendan, spironolactone, taurine and l-carnitine and her diet was changed to Royal Canin Early Cardiac At her recheck in 2/26/18, (b) (6) heart had improved significantly with now mild dilated cardiomyopathy with normalized left atrial dimensions, mild left ventricular dilation and low normal left ventricular systolic function The furosemide was able to be discontinued at this time

Submission Type: Initial

Report Type: Adverse Event (a symptom, reaction or disease associated with the product) Outcome of reaction/event at the time of last observation: Better/Improved/Recovering

Number of Animals Treated With Product: 1 Number of Animals Reacted With Product: 1

| Product Name               | Lot Number or ID | Best By Date |
|----------------------------|------------------|--------------|
| Zignature Kangaroo Formula |                  |              |

#### Sender information



#### **Owner information**



To view this PFR Event, please click the link below: https://eon fda gov/eon//browse/EON-350158

To view the PFR Event Report, please click the link below:

https://eon fda gov

(b)(6)

This email and attached document are being provided to you in your capacity as a Commissioned Official with the U S Department of Health and Human Services as authorized by law You are being provided with this information pursuant to your signed Acceptance of Commission

This email message is intended for the exclusive use of the recipient(s) named above It may contain information that is protected, privileged, or confidential Any dissemination, distribution, or copying is strictly prohibited

The information is provided as part of the Federal-State Integration initiative As a Commissioned Official and state government official, you are reminded of your obligation to protect non-public information, including trade secret and confidential commercial information that you receive from the U S Food and Drug Administration from further disclosure The information in the report is intended for situational awareness and should not be shared or acted upon independently Any and all actions regarding this information should be coordinated through your local district FDA office

Failure to adhere to the above provisions could result in removal from the approved distribution list. If you think you received this email in error, please send an email to FDAReportableFoods@fda.hhs.gov immediately

| D                       | 250450                         |   |   |  |
|-------------------------|--------------------------------|---|---|--|
| Report Details - EON-3  |                                |   |   |  |
| ICSR:                   | 2044632                        |   |   |  |
| Type Of Submission:     | Initial                        |   |   |  |
| Report Version:         | FPSR.FDA.PETF.V.V1             |   |   |  |
| Type Of Report:         | Adverse Event (a symptom,      | reaction or disease a   | associated with the product)  |  |
| Reporting Type:         | Voluntary                      |   |   |  |
| Report Submission Date: | 2018-03-27 15:12:36 EDT        |   |   |  |
| Reported Problem:       | Problem Description:           | At the time of diagnosis (b) (6), (b) (6) was a 13 year old female spayed Labrador retriever who had been maintained on a Zignature Kangaroo formula. She presented with a history of a progressive cough which, prior to presentation, became productive and she coughed up a small volume of pink foam (possible pulmonary edema). On examination she had a 2/6 left apical systolic heart murmur and on echo diagnosed with advanced dilated cardiomyopathy with severe left ventricular dilation, moderate to severe left ventricular systolic dysfunction, and moderate to severe left atrial dilation. Thoracic radiographs were suspicious for early congestive heart failure. A whole blood taurine level was submitted and was low at 168. She was treatment with furosemide, benazepril, pimobendan, spironolactone, taurine and I-carnitine and her diet was changed to Royal Canin Early Cardiac. At her recheck in 2/26/18, (b) (6) heart had improved significantly with now mild dilated cardiomyopathy with normalized left atrial dimensions, mild left ventricular dilation and low normal left ventricular systolic function. The furosemide was able to be discontinued at this time. |   |  |
|                         | Date Problem Started:          | (b) (6)   |   |  |
|                         | Concurrent Medical<br>Problem: | No  |   |  |
|                         |                                | Better/Improved/Red   | -   |  |
| Product Information:    | Product Name:                  | Zignature Kangaroo Formula  |   |  |
|                         | Product Type:                  | Pet Food  |   |  |
|                         | Lot Number:                    |   |   |  |
|                         | Package Type:                  | BAG   |   |  |
|                         | Possess Unopened<br>Product:   | Unknown   |   |  |
|                         | Possess Opened<br>Product:     | Unknown   |   |  |
|                         | Product Use<br>Information:    | Product Use<br>Stopped After the<br>Onset of the<br>Adverse Event:  |   |  |
|                         |                                | Adverse Event<br>Abate After<br>Product Stop:   |   |  |
|                         |                                | Product Use<br>Started Again:   |   |  |
|                         |                                | Perceived<br>Relatedness to<br>Adverse Event:   | Probably related  |  |
|                         |                                | Other Foods or<br>Products Given<br>to the Animal<br>During This Time<br>Period:  |   |  |
|                         | Manufacturer                   | Name:   | Pets Global - Zignature   |  |
|                         | /Distributor Information:      |   | Manufacturer  |  |
|                         |                                |   | 28334 Industry Dr<br>Valencia<br>California<br>91355<br>United States |  |

|                     |                                      | Contact:  | Phone:             | (661) 309-1235                |
|---------------------|--------------------------------------|---|--------------------|-------------------------------|
|                     |                                      |   |                    | www.zignature.com             |
|                     |                                      |   | Address:           |                               |
|                     |                                      | Possess One or<br>More Labels from<br>This Product: |                    |                               |
|                     | Purchase Location<br>Information:    |   |                    |                               |
| Animal Information: | Name:                                | (b) (6)   |                    |                               |
|                     | Type Of Species:                     | Dog   |                    |                               |
|                     | Type Of Breed:                       | Retriever - Labrador                                |                    |                               |
|                     | Gender:                              |   |                    |                               |
|                     | Reproductive Status:                 | Neutered  |                    |                               |
|                     | _                                    | 33.18 Kilogram                                      |                    |                               |
|                     |                                      | 13 Years  |                    |                               |
|                     | Assessment of Prior<br>Health:       |   |                    |                               |
|                     | Number of Animals Given the Product: | 1   |                    |                               |
|                     | Number of Animals<br>Reacted:        | 1   |                    |                               |
|                     | Owner Information:                   | Owner<br>Information<br>provided:                   |                    |                               |
|                     |                                      | Contact:  | Name:              | (b) (6)                       |
|                     |                                      |   | Phone:             |                               |
|                     |                                      |   | Other Phone:       |                               |
|                     |                                      |   | Email:             |                               |
|                     |                                      | Address:  | (b) (United States | (6)                           |
|                     | Healthcare Professional              | Practice Name:                                      | CVCA Cardiac       | Care for Pets                 |
|                     | Information:                         | Contact:  | Name:              | (b) (6)                       |
|                     |                                      |   | Phone:             |                               |
|                     |                                      |   | Email:             | .,,,                          |
|                     |                                      | Address:  |                    | (6)                           |
|                     |                                      | Practice Name:                                      | CVCA Cardiac       | Care for Pets                 |
|                     |                                      | Contact:  |                    | (b) (6)<br>(b) (6)            |
|                     |                                      | Address:  |                    | (6)                           |
|                     |                                      | Type of<br>Veterinarian:                            | Referred veteri    | narian                        |
|                     |                                      | Permission to<br>Release Records                    | Yes                | FDA-CVM-FOIA-2019-1704-000704 |

|                       |                                  | to FDA:                              |  |  |  |
|-----------------------|----------------------------------|--------------------------------------|--|--|--|
| Sender Information:   | Name:                            | (b) (6)                              |  |  |  |
|                       | Address:                         | (b) (6) United States                |  |  |  |
|                       | Contact:                         | Phone: (b) (6)                       |  |  |  |
|                       |                                  | Email: (b) (6)@cvcavets.com          |  |  |  |
|                       | Permission To Contact<br>Sender: | Yes                                  |  |  |  |
|                       | Preferred Method Of Contact:     | Email                                |  |  |  |
|                       | Reported to Other Parties:       | Other                                |  |  |  |
| Additional Documents: |                                  |                                      |  |  |  |
|                       | Attachment:                      | (b) (6) Echo Report (b) (6) .pdf     |  |  |  |
|                       | Description:                     | Echocardiogram (b) (6)               |  |  |  |
|                       | Туре:                            | Echocardiogram                       |  |  |  |
|                       | Attachment:                      | (b) (6) Echo Report 2018-02-26.pdf   |  |  |  |
|                       | Description:                     | on: Echocardiogram 2-26-2018         |  |  |  |
|                       | Туре:                            | Echocardiogram                       |  |  |  |
|                       | Attachment:                      | (b) (6) Taurine Level 2017-11-03.pdf |  |  |  |
|                       | Description:                     | BW Taurine Level 11-3-2017           |  |  |  |
|                       | Туре:                            | Laboratory Report                    |  |  |  |

## **CVCA, Cardiac Care for Pets**

(b) (6)

Email: (b) (6) @cvcavets.com

www.cvcavets.com

CVCA

Cardiac Care for Pets

Client: (b) (6) Co-owner:

Patient name: (b) (6) Species: Canine

Breed: Labrador Retriever

Sex: FS

Age: 13 years and 5 months old Weight: 33.18kg. / 73.15 lbs

Primary Care Veterinarian:
Primary Care Hospital:

(b)(6)

(b) (6) ext:

(b)(6)

(b) (6)

Phone: Fax:

Email:

## Cardiac Evaluation Report Exam Date: 02/26/2018

## Diagnosis

- Mild, improved dilated cardiomyopathy suspect taurine-responsive
- Mild, improved mitral and very mild tricuspid valve regurgitation as cause of heart murmur
- · Normal, improved left atrial chamber dilation
- Mild, improved eccentric left ventricular chamber dilation
- Low normal, improved left ventricular contractility/heart muscle function
- Cough suspect bronchial/primary respiratory disease

#### Medications

- Decrease Lasix/Furosemide 40 mg tablets Give 1 and 1/2 tablets twice daily for 1 week then decrease to 1 tablet twice daily for 1 week then decrease to 1/2 tablet twice a day for 1 week then discontinue. Please call if you note an increase respiratory rate while decreasing the Lasix. If there is an increase in cough (but normal respiratory rate), we will consider adding in a bronchodilator.
- Continue Benazapril 10 mg tablets Give 1 and 1/2 tablets twice daily
   Continue Vetmedin/Pimobendan 7.5 mg EZ tablets Give 1 tablet twice daily.
- Continue Spironolactone 25 mg tablets Give 1 tablet twice daily.
- · Continue Taurine 1500 mg twice daily.
- Continue L-carnitine 1500 mg three times daily.
- You may purchase the taurine and L-carnitine at any health food or nutrition store or www.puritanspride.com. You may also obtain the L-carnitine in bulk powder form from North Carolina State University by calling 919-513-6325.
- Continue with monthly heartworm and flea/tick control as prescribed by (b) (6)

Please allow 24-48 hours for CVCA to process prescription refill requests.

Refill all medications indefinitely unless directed by CVCA or your primary care veterinarian.

• Please check all medications and dosages on your discharge report against the pharmacy labels.

## Please Note

Please see our website www cycavets com for more information about (b) (6) dilated cardiomyopathy.

## **Nutrition Recommendations:**

Continue the Royal Canin Early Cardiac diet.

Consider fish oil supplements (omega-3 fatty acids). Her dose is approximately EPA 1220 mg and DHA 760 mg total per day. Please start at 1/2 the dose for one week, then increase to the full dose if tolerating well thereafter. Please avoid Cod liver oil and flax seed as well as products with Vit A and/orD.

For more information about fish oils, please visit -- http://vet.tufts.edu/heartsmart/diet/important-nutrients-for-pets-with-heart-disease/

\( \) In addition to the supplements approved by Tuft's Veterinary Nutrition Service, other reputable brands include Welactin and Nordic Naturals.
\( (b) (6) \) may have additional brand recommendations.

#### **Activity Recommendations:**

Continue normal activity as she wants and is able to do. Please allow (b) (6) to take more breaks and rest during activity.

Please avoid exercise in the hot/humid weather.

## **At Home Monitoring**:

In order to monitor for the development of early congestive heart failure in the out-patient setting, we recommend monitoring your pet's resting respiratory rate several times a week. Normal resting respiratory rates should be less than 30 breaths per minute. Consider using a respiratory rate monitoring application to track(b) (6) respiratory rate -Cardalis or BI Pharma have reliable phone applications. Please contact us if you note a persitent or progressive increase.

## Future Anesthesia/Fluid Recommendations:

We expect 60 60 to tolerate carefully monitored general anesthesia with normal preoperative bloodwork and a balanced anesthetic regimen. During anesthesia, we recommend careful monitoring of ECG, BP and pulse ox and 1/2 usual surgical fluid rate (ie: 2-4 ml/kg/hr). Carefully monitor for several hours post-operatively for signs of respiratory congestion and consider chest radiographs if these signs occur. There is some risk associated with all anesthetic events.

Avoid medications with tachycardia as a side effect, such as ketamine, telazol and glycopyrrolate. Cleared for low dose atropine if needed for intraprocedure bradycardia. Avoid medications that significantly alter blood pressure such as acepromazine and Domitor.

(b) (6) should not receive corticosteroids (prednisone) in the future please contact CVCA for recommendations, if corticosteroids are indicated.

#### Reevaluation

Recheck with (b) (6) in the next 2-4 weeks and every 6 months for wellness care as directed, close auscultation, blood pressure and complete lab tests including blood and urine testing (CBC/Chemistry/Urinalysis/Thyroid evaluation). Please forward these results when available.

 $\langle$  Please recheck with CVCA in 6 months for a follow up consultation/examination, blood pressure, and echocardiogram. Please contact us or schedule an earlier appointment if (b) (6) has any problems or symptoms indicative of worsening heart disease or if recommended by (b) (6).

We thank you for trusting in CVCA to care for 60 (6) today. Please do not hesitate to call us with any questions or concerns.

Sincerely,

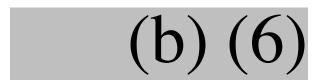

## **Visit Summary**

Heart Rate: 130 BP: 155 mmHg Cuff Size/Location: 6 cuff/LF

**History**: Recheck DCM, suspected early CHF; doing well; RRR - 16 bpm, increased Lasix in January due to increased cough; cough seems to be intermittent and related to excitement; good appetite; 3 kg weight gain since 10/2017; walks 30-45 minutes per day - slow pace, at times winded but recovers very quickly.

FDA-CVM-FOIA-2019-1704-000707
Information for (b) (6) CVCA (b) (6): 03/27/2018

(b) (6) developed a cough last Wednesday (10/25/17). Radiographs and blood work were performed by

The lab work (which is unavailable for review) reportedly showed an elevated ALP 440 and GG I 30 and mild lymphopenia. Thoracic radiographs were performed which revealed cardiomegaly. (b) (6) was treated with hydroxyzine 50mg BID, doxycycline 200mg AM and 100mg PM, and hydrocodone 5mg q8-12h. All medications were stopped on Monday as her cough had worsened and she was presented to the (b) (6) for a cardiac evaluation as her coughing had worsened and she had brought up a small volume of pink-tinged toam after a coughing fit. During this time there has been no evidence of lethargy and she continues to eat and drink normally at home.

PPHx: None Meds: None

Other: UTD on vaccinations, On HW preventative

Diet: changed from Zignature (Kangaroo) to Royal Canin Early Cardiac

**Physical Exam Findings**: 3/6 pansystolic murmur, PMI - mitral valve, regular rhythm with S3 gallop; LUNGS - clear all fields, panting, normal effort; SI. overweight body condition (BCS - 6/9); Pink mm; PP - SS; PLN - WNL; ABD - hepatomegaly; BAR

## **Echocardiographic Findings**

Mild left ventricular eccentric dilation - significant improvement compared to previous exam; mild, improved centrally located mitral regurgitant jet, normal, improved left atrial dimensions on 2D imaging and on M-mode imaging, mild, low velocity eccentric low velocity tricuspid regurgitation, subjectively normal right ventricular and right atrial dimensions, normal left and right ventricular outflow velocities, low normal, improved indices of systolic function (FS% and EF% by modified Simpson's, normal EPSS, normal transmitral inflow velocities and E:A wave ratio on spectral Doppler tracings, normal TDI E':A' ratio of the lateral mitral annulus, no masses, effusions or heartworms observed.

## Comments

Dear (b)(6),

Thank you for sending (b) (6) to see us with (b) (6) today. I am quite pleased with (b) (6) exam today. She has had remarkable improvement in her echocardiogram with the cardiac medications, change in diet and supplementation with Taurine and L-carnitine. Her risk for congestive heart failure at this point is very low so we will be weaning (b) (6) off the Lasix/furosemide while (b) (6) monitors (b) (6) respiratory rate. Her current cough is likely due to respiratory disease and if the cough progresses/worsens, we will consider adding in a bronchodilator, such as Theophylline. Right now, with the marked improvement, (b) (6) long-term prognosis has improved considerably. I suspect we will be able to further discontinue cardiac medications if her heart remains stable. We will continue to closely monitor (b) (6) heart disease via serial echocardiography and institute further therapy when progression is noted. While on this course of medication, it is important to monitor the chemistry profiles and blood pressures. Hopefully, (b) (6) will continue to do so well - she's a sweety!

We appreciate your continued referrals and the trust you place in CVCA to co-manage your cardiac patients. We look forward to working with you on this case and others. In an effort to continue to improve CVCA's service to both you and your clients, please visit our website at <a href="https://www.cvcavets.com">www.cvcavets.com</a> and complete our online referring veterinarian survey.

Sincerely,

(b) (6) - Cardiology



Account: 21467

Owner: Patient: Species: (b) (6)

Species: Breed: CANINE LABRADOR\_RETRIE

Age: Gender: 11Y FS

Requisition #: Accession #: Order recv'd: Ordered by: Reported: (b) (6) (b) (6) 11/03/2017

(b) (6) 11/10/2017

| TAURINE (WHOLE BLOC  | )D)              |                  |          |             |
|----------------------|------------------|------------------|----------|-------------|
| Test                 |                  | Result           | <u> </u> |             |
| TAURINE              | 168              | (200 - 350)      | LICT     | <del></del> |
| Testing performed at | University of Ca | alifornia, Davis |          |             |

(b) (6)

FINAL REPORT

PAGE 1 OF 1

## CVCA, Cardiac Care for Pets

(b) (6)



www.cvcavets.com

Client: (b) (6) Co-owner:

Patient name: (b) (6)
Species: Canine

Breed: Labrador Retriever

Sex: FS

Age: 13 years and 5 months old Weight: 33.18kg. / 73.15 lbs Primary Care Veterinarian: Primary Care Hospital:

(b) (6)

(b) (6)

Phone (b) (6) ext: Fax: (b) (6)

Email:

Cardiac Evaluation Report

Exam Date: (b) (6)

## Diagnosis

- Advanced dilated cardiomyopathy ruleout idiopathic vs. taurine-responsive
- Mild to moderate mitral valve regurgitation as cause of heart murmur
- · Trace tricuspid valve regurgitation
- · Moderate to severe left atrial chamber dilation
- · Severe eccentric left ventricular chamber dilation
- Moderate to severe decrease in contractility/heart muscle function
- · Mild left ventricular wall thinning
- Mild right atrial and right ventricular chamber dilation
- Progressive cough rule out: early left sided congestive heart failure vs. mainstem bronchial compression

## **Medications**

- Begin Lasix/Furosemide 40 mg tablets Give 1 tablet twice daily.
  - > For mild increases in respiratory rate/effort, you may give an additional dose of Lasix.
- > If you are consistently giving an additional dose of Lasix, please contact our office so we may help adjust medications long-term.
  - > We may increase this dose in the future based on at home monitoring of breathing and recheck blood work.
- Begin Benazapril 10 mg tablets Give 1 tablet twice daily for 4 days then increase to 1 and 1/2 tablet twice daily thereafter.
- Begin Vetmedin/Pimobendan 5mg tablets Give 1 and 1/2 tablets twice daily. Will switch to 7.5 mg EZ tablets at 1 tablet twice daily. The 7.5mg tablet will be compounded through (b) (6) pharmacy, please call them to set up shipping and billing (b) (6)
- Please call if you notice a decrease in appetite, vomiting, lethargy, weakness or any other signs of illness while beginning/adjusting the medications.
- Continue with monthly heartworm and flea/tick control as prescribed by (b) (6).

## In 2 weeks, if (b) (6) is eating and feeling well:

• Begin Spironolactone 25 mg tablets - Give 1 tablet once daily for 4 days then increase to 1 tablet twice daily thereafter.

FDA-CVM-FOIA-2019-1704-000710 CVCA (b) (6): 03/27/2018 Begin Taurine 1500 mg twice daily.

Begin L-carnitine 1500 mg three times daily.

You may purchase the taurine and L-carnitine at any health food or nutrition store or or www puritanspride com. You may also obtain the L-carnitine in bulk powder form from North Carolina State University by calling 919-513-6325.

Please allow 24-48 hours for CVCA to process prescription refill requests.

Refill all medications indefinitely unless directed by CVCA or your primary care veterinarian.

Please check all medications and dosages on your discharge report against the pharmacy labels.

## **Please Note**

Please see our website <u>www.cvcavets.com</u> for more information about (b) (6) dilated cardiomyopathy.

#### **Nutrition Recommendations:**

(b) (6) is on a specialized diet which could be contributing to taurine deficiency. Please change her to a new diet, as her housemate is on a novel protein diet - consider prescription diets such as Royal Canin or Science Diet. Please discuss diet options with (b) (6)

In patients with early/mild heart failure, CVCA recommends feeding a diet with less than 80 mg of sodium per 100 kCal of food (50-80 mg/100 kCal). In patients with refractory heart failure signs, further sodium restriction may be beneficial.

For more information about sodium content of various foods, please visit:

- O Dog: http://vet tufts edu/wp-content/uploads/reduced\_sodium\_diet\_for\_dogs.pdf
- O Treats: http://vet.tufts.edu/wp-content/uploads/treats for dogs with heart disease.pdf

CVCA recommends avoiding kidney diets unless (b) (6) has kidney disease that warrants protein restriction.

⟨ Diet changes should be done gradually (ie. over ~1 month) to avoid GI upset and avoided until (b) (6) is stable and eating well on the cardiac medications, usually about 2 weeks after starting or adjusting therapy.

\(
 \) If you are interested in a consultation with a veterinary nutritionist, please visit -- <a href="http://vetnutrition.tufts.edu/make-an-appointment/">http://vetnutrition.tufts.edu/make-an-appointment/</a>

CVCA recommends fish oil supplements (omega-3 fatty acids) in many dogs with cardiac disease. Her dose should
 be approximately EPA 1220 mg and DHA 760 mg total per day. Please start at 1/2 the dose for one week, then
 increase to the full dose if tolerating well thereafter. Please avoid Cod liver oil and flax seed as well as products with Vit
 A and/or D.

For more information about fish oils, please visit -- <a href="http://vet tufts edu/heartsmart/diet/important-nutrients-for-pets-with-heart-disease/">http://vet tufts edu/heartsmart/diet/important-nutrients-for-pets-with-heart-disease/</a>

 $\langle$  In addition to the supplements approved by Tuft's Veterinary Nutrition Service, other reputable brands include Welactin and Nordic Naturals. (b) (6) may have additional brand recommendations.

## **Activity Recommendations**:

( Keep (b) (6) very quiet for the next 3-4 days with only brief leash walks to eliminate.

Once her coughing has resolved, (b) (6) may gradually resume activity as she wants and is able to do. Please allow (b) (6) to take more breaks and rest during activity.

Please try avoid burst type activity, as this increases the arrhythmia risk and avoid exercise in the hot/humid weather.

Please try to warm (b) (6) up for 5-10 minutes with walking prior to moderate activity and take more rests during more vigorous activity.

## **At Home Monitoring:**

 $\langle$  Monitor for signs of cough, respiratory difficulty, exercise intolerance, abdominal swelling, weakness, lethargy, etc. If you note any of these symptoms, please notify CVCA or (b) (6) as these symptoms may indicate recurrent congestive heart failure. If you note an increase in cough, respiratory rate or effort, please feel free to give an additional dose of Lasix/Furosemide, while contacting CVCA.

 $\langle$  In order to monitor for the development of early congestive heart failure in the out-patient setting, we recommend monitoring your pet's resting respiratory rate several times a week. Normal resting respiratory rates should be less than 30 breaths per minute. Consider using a respiratory rate monitoring application to track(b) (6) respiratory rate - Cardalis or BI Pharma have reliable phone applications. Please contact us if you note a persitent or progressive increase.

In addition, (b) (6) is sadly at increased risk for sudden cardiac death due to her cardiac disease. Dobermans are particularly at risk for development of severe, sudden malignant arrhythmias that sadly may result in sudden death. However, we hope to minimize these risks with our treatment plan.

FDA-CVM-FOIA-2019-1704-000711 Information for (b) (6) CVCA (b) (6): 03/27/2018

## Future Anesthesia/Fluid Recommendations:

- Avoid intravenous or subcutaneous fluid therapy in the future, if possible. If fluid therapy is indicated, please contact CVCA.
- (b) (6) should not receive corticosteroids (prednisone) in the future please contact CVCA for recommendations, if corticosteroids are indicated.
- Avoid elective anesthesia, as(b) (6) is at high risk for complications due to the degree of cardiac disease. If anesthesia is necessary in the tuture, please contact CVCA for recommendations for monitoring and anesthetics.

## Reevaluation

- Please recheck with (b) (6) in the next day or two to obtain taurine levels. Please forward these results when available.
- Please recheck with with electrolytes and as recommended by (b) (6) in 2 weeks for a follow up examination and blood chemistry profile (b) (6). Please forward these results when available.
- Please recheck with (b) (6) every 4-6 months for a follow up examination and blood chemistry profile with electrolytes and as recommended by (b) (6). Please forward these results when available.
- Please recheck with CVCA in 5 months for a follow up consultation/examination, blood pressure, and echocardiogram. Please contact us or schedule an earlier appointment if (b) (6) has any problems or symptoms indicative of worsening heart disease or if recommended by (b) (6).

## Visit Summary

Heart Rate: 132 bpm BP: 100mmHg (based on MR gradient)

## History:

(b) (6) developed a cough last Wednesday (10/25/17). Radiographs and blood work were performed by The lab work (which is unavailable for review) reportedly showed an elevated ALP 440 and GGT 30 and mild lymphopenia. Thoracic radiographs were performed which revealed cardiomegaly. (b) (6) was treated with hydroxyzine 50mg BID, doxycycline 200mg AM and 100mg PM, and hydrocodone 5mg q8-12h. All medications were stopped on Monday as her cough had worsened and she was presented to the (b) (6) for a cardiac evaluation as her coughing had worsened and she had brought up a small volume of pink-tinged foam after a coughing fit. During this time there has been no evidence of lethargy and she continues to eat and drink normally at home.

PPHx: None Meds: None

Other: UTD on vaccinations, On HW preventative

Diet: Zignature (Kangaroo)

## Physical Exam Findings:

BAR, sweet but nervous

OP/EENT: Pink, moist mucous membranes, CRT <2s, mild periodontal disease, LS OU, clear AU, No nasal or ocular discharge, no cough on tracheal palpation

PLN: WNL

H/L: Grade 2/6 left apical protosystolic heart murmur, regular rhythm, strong synchronous femoral pulses, RR: 36 breaths/min, questionable mild increase in bronchovesicular sounds bilaterally, no crackles or wheezes ausculted, eupneic

Abd: Soft non-painful abdominal palpation, no palpable masses or fluid wave

MS/Neuro: BCS 5/9, Amb x 4, Mentally alert and appropriate

Integ: Normal turgor, subcutaneous mass left ventrum

## Other Diagnostics:

10/27/17 pDVM CXR: Generalized cardiomegaly characterized by widening of the cardiac silhouette and loss of the caudal cardiac waist consistent with left atrial enlargement. Slight left auricular bulge. Increased sternal contact and rounding of the right heart on the VD radiograph. Dorsal deviation of the trachea. Prominent pulmonary vasculature with a questionable mild increase in interstitial opacity in the caudodorsal lung fields which may suggest early congestive heart failure/pulmonary edema.

## **Echocardiographic Findings**

Severe left ventricular eccentric hypertrophy with apical rounding and increased spherocity, mild-moderate centrally FDA-CVM-FOIA-2019-1704-000712

CVCA (b) (6): 03/27/2018

located mitral regurgitant jet, moderate-severe secondary left atrial dilation on 2D imaging and moderately-severely increased LA:Ao ratio on M-mode imaging, mild eccentric low velocity tricuspid regurgitation with mildly elevated estimated right ventricular pressures consistent with mild pulmonary hypertension, mild right ventricular and right atrial dilation, normal left and right ventricular outflow velocities, moderately to severely depressed indices of systolic function (FS% and EF% by modified Simpson's - LVDI 144ml/m^2, LVSI 90ml/m^2), increased EPSS, elevated transmitral inflow velocities and E:A wave ratio on spectral Doppler tracings, normal TDI E':A' ratio of the lateral mitral annulus, no masses, effusions or heartworms observed.

ECG during echocardiogram: Normal sinus rhythm. No ventricular ectopy noted.

## Comments

Dear (b) (6),

Thank you for sending (b) (6) to see us with (b) (6) today. Sadly, (b) (6) has dilated cardiomyopathy with moderate to severe systolic dysfunction and moderate to severe left atrial dilation. This places her at a high risk of developing congestive heart failure and with the progression in her cough I am concerned that we may be dealing with congestive heart failure at this time. We have begun therapy to control congestive heart failure, support cardiac function, slow down the progression of the heart disease and improve survival. We are now seeing more dogs on specialized diets that are developing taurine deficiency and we have discussed submission of taurine levels to evaluate whether this may be a contributing factor to (b) (6) condition. (b) (6) is interested in pursuing this test at your clinic, taurine levels should be drawn and placed in a heparinized tube (green top) and should be frozen and submitted to (b) (6) (who sends it to UC Davis). It will be interesting to see if this is a contributing factor to (b) (6) condition.

We will continue to closely monitor (b) (6) heart disease via serial echocardiography and institute further therapy when progression is noted. While on this course of medication, it is important to monitor the chemistry profiles and blood pressures. Dogs with dilated cardiomyopathy are at a higher risk of developing ventricular arrhythmias. None were noted today; however, it will be important to monitor for arrhythmias periodically in the future. Unfortunately, the prognosis is guarded after the onset of congestive heart failure, and we discussed with the (b) (6) family that the average survival is  $\sim$  6-12 months. Survival time is highly individually variable depending on response to therapy.

We appreciate your continued referrals and the trust you place in CVCA to co-manage your cardiac patients. We look forward to working with you on this case and others. In an effort to continue to improve CVCA's service to both you and your clients, please visit our website at www.cvcavets.com and complete our online referring veterinarian survey.

Sincerely,

(b) (6) - Cardiology

FDA-CVM-FOIA-2019-1704-000713 CVCA (b) (6): 03/27/2018 From:

Panier Lee Aute
Jones, Jennifer L
Rotstein, David; Carey, Lauren
PW: Zignature Kangaroo Formula:
Thursday, April 12, 2018 1:39:10 PM Subject:

Attach

Hi Jen - were you expecting this one? Thx - LA

From: PFR Event [mailto:pfreventcreation@fda.hhs gov]

Sent: Thursday, April 12, 2018 1:36 PM

To: Cleary, Michael \* <Michael.Cleary@fda.hhs gov>; HQ Pet Food Report Notification <HQPetFoodReportNotification@fda.hhs gov>;

(b) (6) - EON-351031 Subject: Zignature Kangaroo Formula:

A PFR Report has been received and PFR Event [EON-351031] has been created in the EON System

A "PDF" report by name "2045676-report pdf" is attached to this email notification for your reference

Below is the summary of the report:

**EON Key:** EON-351031 ICSR #: 2045676

EON Title: PFR Event created for Zignature Kangaroo Formula; 2045676

| AE Date           | 02/22/2018         | Number Fed/Exposed | 1      |
|-------------------|--------------------|--------------------|--------|
| Best By Date      |                    | Number Reacted     | 1      |
| Animal Species    | Dog                | Outcome to Date    | Stable |
| Breed             | Retriever - Golden |                    |        |
| Age               | 6 Years            |                    |        |
| District Involved | PFR- (b) (6) DO    |                    |        |

Product information

Individual Case Safety Report Number: 2045676 Product Group: Pet Food Product Name: Zignature Kangaroo Formula

**Description:** (b) (6) Patient presented to the cardiology service at (b) (6) for tachypnea He was diagnosed with dilated cardiomyopathy and left side congestive heart failure Whole blood taurine level was 119 (ref 200-350, critical level <150) At the time, patient consuming Zignature Kangaroo Formula and was advised to change

Submission Type: Initial

Report Type: Adverse Event (a symptom, reaction or disease associated with the product)

Outcome of reaction/event at the time of last observation: Stable

Number of Animals Treated With Product: 1 Number of Animals Reacted With Product: 1

| Product Name               | Lot Number or ID | Best By Date |
|----------------------------|------------------|--------------|
| Zignature Kangaroo Formula |                  |              |

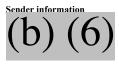

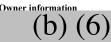

To view this PFR Event, please click the link below: https://eon fda gov/eon//browse/EON-351031

To view the PFR Event Report, please click the link below:

https://eon\_fda\_gov/eor

This email and attached document are being provided to you in your capacity as a Commissioned Official with the U S Department of Health and Human

Services as authorized by law You are being provided with this information pursuant to your signed Acceptance of Commission

This email message is intended for the exclusive use of the recipient(s) named above It may contain information that is protected, privileged, or confidential Any

dissemination, distribution, or copying is strictly prohibited

The information is provided as part of the Federal-State Integration initiative As a Commissioned Official and state government official, you are reminded of your obligation to protect non-public information, including trade secret and confidential commercial information that you receive from the U S Food and Drug Administration from further disclosure The information in the report is intended for situational awareness and should not be shared or acted upon independently Any and all actions regarding this information should be coordinated through your local district FDA office

Failure to adhere to the above provisions could result in removal from the approved distribution list. If you think you received this email in error, please send an email to <a href="mailto:FDAReportableFoods@fda.hhs.gov">FDAReportableFoods@fda.hhs.gov</a> immediately

| Report Details - EON-3  | 251021                                 |  |  |  |
|-------------------------|--|--|--|--|
| ICSR:                   | 2045676                                |  |  |  |
| Type Of Submission:     | Initial                                |  |  |  |
| Report Version:         | FPSR.FDA.PETF.V.V1                     |  |  |  |
| Type Of Report:         | Adverse Event (a symptom,              | reaction or disease  | associated with the product)   |  |
| Reporting Type:         | Voluntary                              | Touchor or discuse t   | associated with the product)   |  |
| Report Submission Date: | 2018-04-12 13:26:01 EDT                |  |  |  |
| Reported Problem:       |  | (b) (c) D-#  | t  |  |
| Reported Problem.       | Problem Description:                   | cardiomyopathy and<br>was 119 (ref 200-35<br>Zignature Kangaroo                  | t presented to the cardiology service at (b) (6) for tachypnea. He was diagnosed with dilated left side congestive heart failure. Whole blood taurine level 0, critical level <150). At the time, patient consuming Formula and was advised to change. |  |
|                         | Date Problem Started:                  | 02/22/2018   |  |  |
|                         | Concurrent Medical<br>Problem:         | Yes  |  |  |
|                         | Pre Existing Conditions:               |  | g disorder; on Prednisone 10mg every other day since 2015 odule on larynx (granulomatous)  |  |
|                         | Outcome to Date:                       | Stable   |  |  |
| Product Information:    | Product Name:                          | Zignature Kangaroo   | Formula  |  |
|                         | Product Type:                          |  |  |  |
|                         | Lot Number:                            |  |  |  |
|                         | Package Type:                          | BAG  |  |  |
|                         | Possess Unopened Product:              | No   |  |  |
|                         | Possess Opened Product:                |  |  |  |
|                         | Product Use<br>Information:            | Description:   | Owner feeding for 2-3 years prior to diagnosis.  |  |
|                         |  | Last Exposure Date:  | 03/01/2018   |  |
|                         |  | Time Interval<br>between Product<br>Use and Adverse<br>Event:                    |  |  |
|                         |  | Product Use<br>Stopped After the<br>Onset of the<br>Adverse Event:               |  |  |
|                         |  | Perceived<br>Relatedness to<br>Adverse Event:                                    | Possibly related   |  |
|                         |  | Other Foods or<br>Products Given<br>to the Animal<br>During This Time<br>Period: |  |  |
|                         | Manufacturer /Distributor Information: |  |  |  |
|                         | Purchase Location<br>Information:      | Name:  | Chewy.com  |  |
| Animal Information:     | Name:                                  | (b) (6)  |  |  |
|                         | Type Of Species:                       | : Dog  |  |  |
|                         |  | Retriever - Golden   |  |  |
|                         | Gender:                                |  |  |  |
|                         | Reproductive Status:                   |  |  |  |
|                         | ·                                      | t: 40 Kilogram   |  |  |
|                         | rroight                                | J  | FDA-CVM-FOIA-2019-1704-000716  |  |

|                       | Age:                                    | 6 Years                                      |                               |
|-----------------------|---|--|-------------------------------|
|                       | Assessment of Prior<br>Health:          | Good   |                               |
|                       | Number of Animals<br>Given the Product: | 1  |                               |
|                       | Number of Animals<br>Reacted:           | 1  |                               |
|                       | Owner Information:                      | Owner<br>Information<br>provided:            |                               |
|                       |   | Contact:                                     | Name: (b) (6) Phone: (b) (6)  |
|                       |   | Address:                                     | (b) (6) United States         |
|                       | Healthcare Professional                 | Practice Name:                               | (b) (6)                       |
|                       | Information:                            | Contact:                                     |                               |
|                       |   | Address:                                     | (b) (6) United States         |
|                       |   | Type of<br>Veterinarian:<br>Date First Seen: | Referred veterinarian (b) (6) |
|                       |   |  | (0) (0)                       |
| Sender Information:   | Name:                                   | (b) (6)                                      |                               |
|                       | Address:                                | (b) (6) United States                        |                               |
|                       | Contact:                                | Phone:                                       | (b) (6)                       |
|                       | 331111311                               | Email:                                       | (b) (6)                       |
|                       | Reporter Wants to Remain Anonymous:     |  | (6) (6)                       |
|                       | Permission To Contact<br>Sender:        | Yes  |                               |
|                       | Preferred Method Of Contact:            | Email  |                               |
|                       | Reported to Other Parties:              | None   |                               |
| Additional Documents: |   |  |                               |
|                       |   |  |                               |
|                       |   |  | FDA-CVM-FOIA-2019-1704-000717 |

From: <u>Darcy Adin</u>

To: <u>Joshua A Stern;</u> (b) (6); <u>Fries, Ryan C</u>; (b) (6)

Cc: Freeman, Lisa; Jones, Jennifer L

Subject: Fwd: hold-FDA call w/ NCSU & Tufts re: DCM Date: Tuesday, August 07, 2018 7:09:27 AM

Hi Josh, (b) (6), Ryan and (b) (6),

I know it is short notice but if any of you are available to conference with Dr. Jones and her group at the FDA,

(b) (5)

Thanks!

Darcy and Lisa

----- Forwarded message -----

From: Jones, Jennifer L < Jennifer.Jones@fda.hhs.gov>

Date: Mon, Aug 6, 2018 at 10:58 AM

Subject: hold-FDA call w/ NCSU & Tufts re: DCM

To: "Norris, Anne" < Anne. Norris@fda.hhs.gov >, "DeLancey, Siobhan"

< <u>Siobhan.Delancey@fda.hhs.gov</u>>, "Rotstein, David" < <u>David.Rotstein@fda.hhs.gov</u>>,

"Palmer, Lee Anne" < Lee Anne. Palmer@fda.hhs.gov>, "Carey, Lauren"

< Lauren. Carey@fda.hhs.gov >, "Reimschuessel, Renate"

< Renate. Reimschuessel@fda.hhs.gov>, "Ceric, Olgica" < Olgica. Ceric@fda.hhs.gov>,

"Nemser, Sarah" < Sarah. Nemser@fda.hhs.gov >, Darcy Adin < dbadin@ncsu.edu >, Lisa

Freeman < lisa.freeman@tufts.edu>

-- Do not delete or change any of the following text. --

## Join Webex meeting

Meeting number (access code) (b) (6) Meeting password: (b) (6)

Join by phone

+1-210-795-0506 US Toll

+1-877-465-7975 US Toll Free

Global call-in numbers | Toll-free calling restrictions

Can't join the meeting?

If you are a host, go here to view host information.

IMPORTANT NOTICE: Please note that this Webex service allows audio and other information sent during the session to be recorded, which may be discoverable in a legal matter. By joining this session, you automatically consent to such recordings. If you do not consent to being recorded, discuss your concerns with the host or do not join the session.

--

Darcy B. Adin, DVM, DACVIM (Cardiology) Clinical Assistant Professor of Cardiology North Carolina State University NC State Veterinary Hospital 1060 William Moore Drive Raleigh, NC 27607 919-513-6032 From: Freeman, Lisa To: Jones, Jennifer L Subject: ideas for dcm issue

Date: Wednesday, August 08, 2018 4:48:09 PM

Attachments:

ideas 8-1-18 for fda.docx van vleet ferrans myocardial diseases of animals am j pathol 1986.pdf

Attached is an article and the various nutritional deficiencies and nutritional toxicities that can cause myocardial disease Lisa

Lisa M. Freeman, DVM, PhD, DACVN Board Certified Veterinary Nutritionist<sup>TM</sup> Professor **Cummings School of Veterinary Medicine** Friedman School of Nutrition Science and Policy Tufts Clinical and Translational Science Institute **Tufts University** www.petfoodology.org





# Review Article

MYOCARDIAL DISEASES OF ANIMALS

## **CONTENTS**

| Introduction  | 98         |
|---|------------|
| Myocardial Diseases With Known or Suspected Heritability                    | 98         |
| Hereditary Cardiomyopathy (Muscular Dystrophy) in Hamsters                  | 99         |
| Hereditary Cardiomyopathies of Mice   | 99         |
| Hereditary Cardiomyopathy of Rats   | 101        |
| Hereditary Cardiomyopathy ("Round Heart Disease") of Turkeys                | 101        |
| Hereditary Cardiomyopathies of Cattle                                       | 102        |
| Myocardial Alterations in Glycogenosis                                      | 102        |
| Myocardial Calcification in Mice and Other Laboratory Animals               | 102        |
| Myocardial Lipofuscinosis (Xanthosis)                                       | 103        |
| Myocardia Liporuscinosis (Aantnosis)  | 103        |
| Myocardial Diseases Produced by Nutritional Deficiencies                    | 103        |
| Selenium-Vitamin E Deficiency   | 103        |
| Potassium Deficiency  | 111        |
| Copper and/or Iron Deficiency   | 111        |
| Thiamine Deficiency   | 112        |
| Magnesium Deficiency  | 113        |
| Protein Deficiency and Protein-Calorie Malnutrition (Kwashiorkor, Marasmus) | 113        |
| Tryptophan Deficiency   | 113        |
| Choline Deficiency  | 113        |
| •   |            |
| Myocardial Diseases of Unknown Etiology                                     | 113        |
| Hypertrophic Cardiomyopathy in Cats, Dogs, and Pigs                         | 113        |
| Dilated (Congestive) Cardiomyopathy in Cats, Dogs, and Pigs                 | 116        |
| Restrictive Cardiomyopathy and Endomyocardial Diseases in Cats and Rats     | 118        |
| Cardiomyopathy of Chickens and Geese  | 119        |
| Atrial Thrombosis in Hamsters and Mice                                      | 119        |
| Spontaneous Rupture of the Left Atrium in Dogs                              | 120        |
| Myocardial Fibrosis in Aged Rats  | 120        |
| Myocardial Degeneration and Fibrosis in Aged Horses                         | 121        |
| Basophilic Degeneration of Myocardium                                       | 121        |
| Myocardial Diseases of Toxic Etiology                                       | 121        |
| Toxicity of Metallic Salts  | 121        |
| Lead Cardiotoxicity   | 122        |
| Cobalt Cardiotoxicity   | 122        |
| Catecholamine Cardiotoxicity  | 123        |
| Histamine Cardiotoxicity  | 125        |
| Cardiotoxicity of Minoxidil and Other Vasodilating Antihypertensives        | 125        |
| Methylxanthine Cardiotoxicity   | 127        |
| Cardiotoxicity of Monensin and Other Ionophores                             | 128        |
| Doxorubicin and Daunorubicin Cardiotoxicity                                 | 129        |
| Cardiotoxicity of Other Antineoplastic Agents                               | 136        |
| · · · · · · · · · · · · · · · · · · ·                                       | 136        |
| Mitoxanthrone   | 136        |
| Cyclophosphamide  | 136        |
| 5-Fluorouracil  | 136        |
| Vincristine   | 136        |
| AMSA  |            |
| Furazolidone Cardiotoxicity in Poultry                                      | 136        |
| Sodium Chloride Cardiotoxicity in Poultry                                   | 137        |
| Myocardial Diseases Induced by Poisonous Plants                             | 137<br>140 |
| Myocardial Alterations From Vitamin D Toxicosis and Calcinogenic Plants     | 140        |
| MINOCATORA LIAMBRE IN BUSIEF BEELE POISONING OF HOTSES                      | 140        |

|    | Cardiotoxicity of High Erucic Acid Rapeseed Oil                    | 140 |
|----|--|-----|
|    | Cardiotoxicity of Brominated Vegetable Oils                        | 140 |
|    | Cardiotoxicity of Rancid Fat in Mice                               | 140 |
|    | Gossypol Cardiotoxicity  | 140 |
|    | Myocardial Alterations Induced by Chloroquine                      | 140 |
|    | Carbon Monoxide and Cigarette Smoke Cardiotoxicity                 | 140 |
|    | Cardiotoxicity of T-2 Mycotoxin                                    | 143 |
|    | Papain-Induced Myocardial Necrosis in Rats                         | 143 |
|    | Paraphenylenediamine-Induced Myocardial Necrosis                   | 144 |
|    | Cardiotoxicity of Brown FK   | 144 |
|    | Allylamine Cardiotoxicity  | 144 |
|    | Plasmocid Cardiotoxicity   | 144 |
|    | Hyperoxia Cardiotoxicity   | 145 |
|    | Ethanol Cardiotoxicity   | 145 |
|    | Emetine Cardiotoxicity   | 145 |
|    | Renal Failure  | 145 |
|    |  |     |
|    | yocardial Diseases Associated With Physical Injuries and Shock     | 145 |
|    | Central Nervous System Lesions and Trauma                          | 146 |
|    | Stress   | 146 |
|    | Overexertion   | 147 |
|    | Radiation  | 148 |
|    | Electrical Defibrillation  | 148 |
|    | Acceleration Stress  | 148 |
|    | Hemorrhagic Shock  | 149 |
| M  | yocardial Diseases Associated With Endocrine Disorders             | 149 |
|    | Glucocorticoid Excess  | 149 |
|    | Functional Pheochromocytomas                                       | 150 |
|    | Diabetes Mellitus  | 150 |
|    | Hyperthyroidism  | 150 |
|    | Hypothyroidism (Myxedema) in Dogs                                  | 151 |
|    | Growth Hormone Excess  | 151 |
|    |  |     |
|    | yocarditis   | 151 |
|    | Coxsackie Viral Myocarditis  | 151 |
|    | Encephalomyocarditis Viral Myocarditis in Pigs, Primates, and Mice | 152 |
|    | Canine Parvoviral Myocarditis                                      | 152 |
|    | Other Canine Viral Myocarditides                                   | 154 |
|    | Foot-and-Mouth Disease Viral Myocarditis                           | 154 |
|    | Other Viral Myocarditides in Laboratory Animals                    | 154 |
|    | Viral Myocarditides in Birds                                       | 154 |
|    | Myocarditis in Tyzzer's Disease                                    | 155 |
|    | Toxoplasmal Myocarditis  | 155 |
|    | Trypanosomal Myocarditis (Chagas' disease)                         | 155 |
|    | mmary  | 155 |
| Re | ferences   | 157 |
|    |  | 4-7 |

# Myocardial Diseases of Animals

JOHN F. VAN VLEET, DVM, PhD, and VICTOR J. FERRANS, MD, PhD From the Pathology Branch, National Heart, Lung and Blood Institute, National Institutes of Health, Bethesda, Maryland

INTEREST in the cardiomyopathies first developed in the 1960s, at which time the terms "primary myocardial disease," "cardiomyopathy," and "myocardiopathy" were proposed to identify a series of disorders that affected primarily the myocardium. More recently it was suggested that the use of the term "cardiomyopathy" be restricted to myocardial diseases of unknown etiology, and that cardiomyopathies of known etiology be referred to as "myocardial diseases" associated with a given specific entity or causative factor. In this review, we use the term "myocardial diseases" in its original connotation to refer to all disorders that affect primarily the heart muscle by producing degeneration, necrosis, or inflammation. A wide spectrum of such disorders has been demonstrated in human patients. However, a much larger number of myocardial diseases occur, either spontaneously or experimentally induced, in animals. The myocardial diseases of animals provide many unique opportunities to explore diverse aspects of cardiovascular medicine. Some of these diseases correspond closely to conditions known to affect humans; others constitute model systems for specific aspects of certain human disorders; and still others represent situations of intrinsic genetic, morphologic, toxicologic, or pharmacologic interest. We have attempted to emphasize many disorders that have received only limited attention in the literature; and, whenever possible, we have referred the reader to extensive reviews that have been published recently on some types of myocardial diseases of animals. In keeping with the definitions given above, we have excluded from consideration in

this review the following groups of disorders: ischemic heart disease; valvular, pericardial, and endocardial diseases; diseases of the conduction system; congenital malformations; and diseases caused by metazoan parasites.

## Myocardial Diseases With Known or Suspected Heritability

This group of diseases continues to expand, with recent descriptions of examples in the rat, cow, and mouse. The cardiomyopathies in hamsters, mice, rats, turkeys, cattle, and animals with glycogenosis may have progressive clinical courses and some morphologic alterations similar to those in certain cardiomyopathies in human patients and may provide useful models for the human diseases. The hamster model, especially, has been used extensively for studies on the morphologic and biochemical alterations of cardiomyopathies and the development of potential therapeutic agents. For the most part, these diseases may be eliminated from animal populations by selective breeding or may be maintained as models by breeding of affected or carrier animals.

Address reprint requests to Dr. John F. Van Vleet, Department of Pathology, School of Veterinary Medicine, Purdue University, West Lafayette, IN 47907.

## Hereditary Cardiomyopathy (Muscular Dystrophy) in Hamsters

In 1962, Homburger reported the coexistence of cardiomyopathy and skeletal myopathy in Syrian golden hamsters of the BIO 1.50 line. Numerous reports have followed on this hereditary polymyopathy in other lines such as BIO 14.6, 40.54, 82.62, 53.58, CHF146, CHF 147, and UM-X7.1<sup>1-12</sup> The cardiac disease is more severe than the skeletal muscle involvement in dystrophic hamsters. The condition is inherited as an autosomal recessive trait and affects both sexes. Some of the affected lines of hamsters, such as 40.54, survive for approximately one-third of the usual 600-day life span of nondystrophic hamsters. However, considerable variability exists in the rate of progression of the disease in various affected lines. Clinical signs of the disease include subcutaneous edema, muscle weakness, exercise intolerance, poor growth, ascites, hyperpnea, cyanosis, and death.

Numerous studies have characterized the myocardial pathology in affected hamsters.<sup>2-4,9,13,14</sup> In general, these studies have divided the disease into four phases: 1) prenecrotic, 2) necrotic, 3) hypertrophic, and 4) terminal. Most hamsters survive until they die in the terminal phase with congestive heart failure, cardiac dilatation, atrial thrombi, and multifocal pale areas of myocardial fibrosis. The initial histopathologic alterations were prominent by 30-50 days of age as focal myolysis and focal necrosis with myocyte calcification, macrophagic invasion, and postnecrotic fibrosis. By 100 days of age, myocardial hypertrophy had developed.

Ultrastructural study of the hearts of fetal hamsters from affected lines and young hamsters in the prenecrotic phase of the disease revealed increased numbers of cardiomyoblasts in fetal hearts, prolonged postnatal myocyte mitotic activity, increase in number and size of myocyte mitochondria, abnormal myofibril formation, focal myofibrillar lysis, increased numbers of polysomes, and edema of myocytes and the interstitium. 9.12,13,15

The biochemical pathogenesis and the pathophysiologic alterations in the myocardium of the cardiomyopathic hamster have been studied extensively, and many hypotheses have been proposed to account for the observed changes. Most recently, the myocardial damage has been attributed to: 1) microvascular spasm produced by catecholamine release; 2) an inherited hypersensitivity of cardiac and smooth muscle to catecholamine stimulation; 3) repeated episodes of ischemia, reperfusion, and eventual necrosis of hypersusceptible myocytes; 4) secondary hypertrophy of surviving myocytes; and 5) a final stage of cardiac decompensation with congestive heart failure. 6.11 Myo-

cardial protection was provided by verapamil administration. 6.16.17 Other studies have shown protection against the development of this cardiomyopathy by administration of α-adrenergic blockers, β-adrenergic blockers, verapamil, or taurine. 14.18-20 Potentiation of the cardiomyopathy is seen in affected hamsters fed diets low in potassium or magnesium. Affected hamsters are strikingly susceptible to catecholamine-induced myocardial necrosis. Myocardial calcium accumulation, defective carnitine transport, abnormalities in contractile proteins, altered distribution of myosin isoenzymes, and decreased sarcolemmal Na\*, K\*-adenosine-triphosphatase activity and adenosine triphosphate-independent Ca²\* binding capacity have been reported in cardiomyopathic hamsters. 20-25

Muscular dystrophy occurs in the hamster, mouse, chicken, dog, turkey, mink, and sheep; however, among these species only in the hamster and mouse has concurrent cardiomyopathy been shown to develop.<sup>26</sup>

#### Hereditary Cardiomyopathies of Mice

Mice with hereditary muscular dystrophy may have accompanying myocardial alterations. Dystrophy was originally described as an autosomal recessive trait in mice of the inbred strain 129/ReJ in 1955 at the Bar Harbor laboratory and later was also reported in C57BL/6J mice. <sup>26-30</sup> Affected mice show poor growth, muscular atrophy, and gradual onset of ataxia and posterior paresis. Most animals die by 1-6 months of age. Some mice have microscopic and ultrastructural alterations in the myocardium. <sup>31-33</sup> In Strain 129 mice, myocytes have fatty change, SR dilatation, and mitochondrial swelling with accompanying edema and fibrosis. <sup>31,32</sup> Delayed myofibrillogenesis was observed in the hearts of C57BL/6J-dydy mice. <sup>33</sup>

An inherited cardiomyopathy has also been described33 in KK mice, a strain in which diabetes mellitus and spontaneous soft tissue calcification also occur.34-38 However, morphologic study of the myocardial alterations indicated that the cardiac lesions develop prior to the onset of diabetes mellitus.33 The myocardial lesions were extensive at 8 and 11 weeks of age and were characterized by myofibrillar lysis, focal necrosis, and calcification and postnecrotic fibrosis (Figures 1 and 2).33,39 Some affected myocytes had cytoplasmic inclusions with the appearance of nemaline rods. No thickening of capillary basement membranes was observed, suggesting that the myocardial lesions of the KK mouse are not secondary to diabetes mellitus.39 However, Tomita40 described focal thickening and dispersion of the glycocalyx of cardiac myocytes in 40-week-old KK mice (Figure 3). The severity of the cardiomyopathy in



FDA-CVM-FOIA-2019-1704-000727

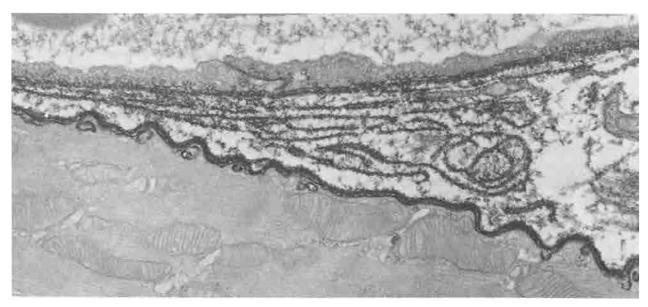

Figure 3 - Hereditary cardiomyopathy. KK mouse (40-week-old male). Reduplicated external lamina is present adjacent to a capillary. (Ruthenium red., x28,000)

KK mice was found to be considerably reduced by treatment with diltiazem, a calcium channel blocker. 40

#### Hereditary Cardiomyopathy of Rats

Rubin et al<sup>41</sup> recently described cardiomyopathy with congestive failure in SHR/N-cp rats. Affected rats had subcutaneous and facial edema, dyspnea, cyanosis, and malaise and survived from 5 to 14 days after the onset of clinical signs. Hypertension was present in 100% of the animals, and 25% were obese. Congestive heart failure developed in 75% of males 11 months of age or older and in 25% of females 24 months of age or older. At necropsy, lesions included hydrothorax, ascites, cardiomegaly, thickened ventricular walls, left atrial dilatation, and thrombosis, and hepatomegaly. Microscopic findings were myocardial hypertrophy and interstitial fibrosis. Ultrastructural study revealed altered Z bands.

# Hereditary Cardiomyopathy ("Round Heart Disease") of Turkeys

Sporadic death losses from "round heart disease" occur in turkey poults. The literature on this disease was recently reviewed. The frequency of the cardiac disease in several commercial turkey flocks in Canada varied from 3% to 28%. However, an inbred flock of turkeys maintained at the University of Minnesota as a source of research animals had a 70% incidence of the cardiac disease at 1 month of age, with 30% mortality in the affected birds by 10 days of age. Thus, it appears that the cardiac disease is heritable, although superimposed stresses have been suggested to play a role in precipitating deaths in some affected flocks.<sup>44</sup> It is important to differentiate inherited cardiomyopathy of turkeys from toxic cardiomyopathies produced in this species by either furazolidone or sodium chloride, because all three diseases may result in terminal cardiac dilatation ("round heart") and congestive heart failure.<sup>45–47</sup> The findings in furazolidone- and sodium chloride-induced cardiotoxicity are described in a later section of this review.

Clinically, turkeys with inherited cardiomyopathy have stunted growth and often have sudden, unexpected deaths. Mortality is highest in the first few weeks of life. Males are more frequently affected than females. Some affected birds will survive into adulthood but will be stunted. At necropsy, ascites and hydropericardium are often present. In poults, the hearts are dilated, especially the right ventricle, and assume a rounded shape ("round heart"). In older birds, left ventricular dilatation and hypertrophy and white, firm thickening of the left ventricular endocardium by fibroelastosis are seen. <sup>43,44,48-51</sup> Epicardial vessels are congested. In contrast, venticular dilatation, but without hypertrophy

and endocardial fibroelastosis, occurs in furazolidone- and sodium chloride-induced cardiomyopathy in turkeys. 45.46

Microscopic alterations described in poults have varied from interstitial myocarditis with focal myocardial necrosis<sup>51</sup> to myocardial congestion and hemorrhage and epicardial fibrosis.<sup>44</sup> Ultrastructural study demonstrated type C viral particles in myocytes from affected hearts,<sup>51,52</sup> but no further evidence for a viral etiology of the disease has been reported. Other ultrastructural alterations described include accumulation of sarcoplasmic glycogen deposits and myofibrillar lysis.<sup>53</sup>

Biochemical studies also demonstrated increased myocardial glycogen concentration in affected turkey poults.54 However, there is no convincing evidence to suggest that the biochemical pathogenesis of inherited cardiomyopathy in turkeys is related to a known form of glycogen storage disease. Other biochemical studies demonstrated altered composition and function of nuclear nonhistone proteins in the hearts of affected turkeys55,56 and altered plasma and tissue carnitine concentrations.<sup>57</sup> Decreased myocardial activities of lactic dehydrogenase, isocitric dehydrogenase, and creatine phosphokinase were also described.58 Studies of regional myocardial blood flow in affected turkeys indicated decreased subendocardial perfusion and led to the suggestion that this alteration may play a role in the development of endocardial fibroelastosis. 59 Daily administration of propranolol to newly hatched turkey poults from an inbred flock with a high incidence of hereditary cardiomyopathy delayed, but did not prevent, mortality from the disease. 60 The delayed mortality may have resulted from amelioration of cardiac arrhythmias and abnormal calcium transport demonstrated in young affected turkeys.61.62 The inducibility of ventricular tachyarrhythmias in cardiomyopathic turkeys was directly related to the extent of ventricular dilatation. 63

## Hereditary Cardiomyopathies of Cattle

A single report has characterized a cardiomyopathy in Japanese black calves in western Japan. <sup>64</sup> Affected animals, usually less than 1 month old, died suddenly after the onset of dyspnea that lasted for several minutes to a few hours. At necropsy, evidence of congestive cardiac failure was present as ascites, hydropericardium, hydrothorax, pulmonary edema, and hepatic congestion. The heart showed cardiomegaly and left ventricular dilatation. Microscopically, multifocal myocardial degeneration and necrosis were present and were most frequent in the left ventricular papillary muscles. Older lesions appeared as areas of myocardial fibrosis without infiltrating inflammatory cells. The disease was inherited as an autosomal recessive trait. In 1975 bulls

suspected of being carriers for the trait were destroyed, and no further cases have been seen.

More recently, another cardiomyopathy which seems to be hereditary has been described in Holstein-Friesian cattle in Japan. 65-67 The disease affects animals from 1 to 7 years of age (average, 3.3) and is manifested clinically by edema, venous distension, and hepatic congestion. The hearts of the affected animals are dilated and increased in weight, but the ventricular walls are not thickened. Histologically, hypertrophic and nonspecific degenerative changes are found, together with diffuse interstitial fibrosis involving both ventricles. Ultrastructural studies have shown splitting of myofibrils, mitochondrial swelling, intracellular edema, increase in Z-band material, and increased numbers of mitochondria that are smaller than normal. Cellular reaction (lymphocytic infiltration) was infrequently seen.

A suspected hereditary cardiomyopathy in young adult cattle, mainly Simmental/Red and White Holstein crossbreds, was reported from Switzerland. 68.69 Affected cattle had subcutaneous edema, hydrothorax, and ascites. It was suggested that an unknown environmental factor may precipitate the clinical onset of the disease. Grossly, cardiac enlargement and dilatation were observed. Myocardial degeneration and fibrosis were present microscopically, accompanied by hepatic congestion, pulmonary edema, sclerosis of pulmonary arteries, and chronic interstitial nephritis.

A cardiomyopathy has been reported from Australia in polled Hereford calves with dense curly coats. Affected calves die before 6 months of age and have severe myocardial necrosis and fibrosis.

#### Myocardial Alterations in Glycogenosis

The glycogenoses (glycogen storage diseases) reported in animals were recently analyzed in a comprehensive review.71 Animal models have been documented for four of the eight types identified in man: Type I, or Von Gierke's disease (glucose-6-phosphatase deficiency), in mice; Type II, or Pompe's disease (acid maltase or α-1, 4-glucosidase deficiency), in Shorthorn and Brahman cattle, Corriedale sheep, Lapland dogs, and Japanese quail<sup>72-84</sup>; Type III, or Cori's disease (amylo-1, 6glucosidase deficiency), in German shepherd and Akita dogs<sup>85-87</sup>; and Type VIII (phosphorylase kinase deficiency) in rats and mice. Significant myocardial involvement occurs only in animal models of Types II and III, in which myocardial glycogen accumulation has been demonstrated by light and electron microscopy and by biochemical analysis. In cattle with Type II glycogenosis, glycogen accumulated free within the sarcoplasm and within lysosomes73; in dogs with Type III glycogenosis, generalized cytoplasmic glycogen deposition was present<sup>67</sup>; and intralysosomal glycogen deposits were described in Japanese quail with Type II glycogenosis.78 In calves affected with Type II glycogenosis progressive muscular weakness developed, and they died at 9-16 months of age. Some animals had cardiomegaly and lesions of congestive cardiac failure at necropsy. 82 Autosomal recessive inheritance has been described in Type II glycogenosis of cattle<sup>74</sup>; but the mode of inheritance in Type II glycogenosis of sheep, dogs, and quail, and in Type III glycogenosis of dogs has not been established. Morphologic and biochemical study of muscle biopsy specimens from newborn calves homozygous for Type II glycogenosis revealed accumulation of free and membrane-bound glycogen. 73 Adult heterozygotes were detected by assay of acid αglucosidase activity in blood lymphocytes.

## Myocardial Calcification in Mice and Other Laboratory Animals

Myocardial calcification is a frequent finding (90-I00% incidence) in certain inbred mouse strains and has also been described in guinea pigs and rats. 1,88-96 Generally these cardiac lesions are clinically insignificant, but mice with severe calcification may die with congestive failure.91 Inbred mouse strains with a high incidence of cardiac calcification include DBA/2, C. C3H, BALB/c, A, CBA, and CHI. Genetic studies in DBA/2 mice indicate that cardiac mineralization is inherited as an autosomal recessive trait and that three or four alleles are involved.89 The frequency and severity of the cardiac lesions may be modified by age, sex, parity, and diet in the affected inbred mouse strains. 91 The lesions are more frequent and severe with advancing age, are generally seen at a younger age and are more severe in females than in males, are more severe in mice following multiple pregnancies than in virginal females, and are increased in frequency and severity in mice fed increasing amounts of dietary fat.

Many terms have been applied to this cardiac lesion, including "dystrophic cardiac calcinosis" (calcification), "dystrophic epicardial mineralization," "calcareous pericarditis," and "metastatic calcification." Affected mice and guinea pigs often have accompanying extracardiac calcification involving the kidney, lung, testis, ovary, skeletal muscle, stomach, intestine, and aorta. The distribution of the cardiac lesions varies between the various affected mouse strains, with epicardial localization in BALB/c, myocardial involvement in C3H and C3Hf, and both epicardial and myocardial lesions in DBA/2. Grossly, multiple small white to yellow flecks of calcification are seen in the epicardium and myocardium with mild lesions; a diffuse plaque of firm, white,

gritty material is seen in the right venticular epicardium in severe cases. Histologically and ultrastructurally, the initial alteration is focal myocyte necrosis with subsequent calcification (Figures 4 and 5); older lesions may have a mild macrophagic response and accompanying fibrosis.

#### Myocardial Lipofuscinosis (Xanthosis)

Myocardial lipofuscinosis, or brown atrophy, occurs in association with advanced age or cachexia in animals. 1.97 Affected myocytes have perinuclear accumulations of residual bodies that appear as yellowishbrown granules by light microscopy of hematoxylin and eosin-stained sections. The pigment granules have orange-yellow autofluorescence. Several recent reports have described lipofuscinosis of cardiac and skeletal muscles of healthy adult Ayrshire and Friesian cattle in England.98-100 Presumably, these animals have adequate vitamin E and selenium status. The affected myocardium and skeletal muscles appeared dark brown grossly and contained abundant lipofuscin granules by light and electron microscopy. The affected cattle had observable coat color alterations with yellowing of white areas, deep brown appearance of brown areas (Ayrshires), and brown discoloration of black areas (Holsteins). Frequent occurrence (9%) in Ayrshires suggests an inherited tendency in this breed.

## Myocardial Diseases Produced by Nutritional Deficiencies

Most of these diseases are produced in animals only under laboratory conditions by feeding purified diets. The exception is selenium-vitamin E (Se-E) deficiency, which has been of vast economic importance in animal production in many areas of the world. Widespread supplementation of selenium and vitamin E to animals in affected areas has largely controlled the occurrence of this disease in animals and has also proven effective in prevention of Se-E deficiency-related cardiac diseases in man (Keshan disease in China and the cardiomyopathy associated with parenteral hyperalimentation therapy).

#### Selenium-Vitamin E Deficiency

Necrosis of myocardium and skeletal muscles is a consistent finding in the numerous animal species in which spontaneous or experimental Se-E deficiency have been described. A number of excellent reviews<sup>26,97,101-112</sup> and many specific reports on the disease in chickens, <sup>113-118</sup> foals, <sup>119</sup> dogs, <sup>120</sup> nonhuman primates, <sup>121</sup> cats, <sup>122,123</sup> rats, <sup>124-126</sup> and mink <sup>127,128</sup> have

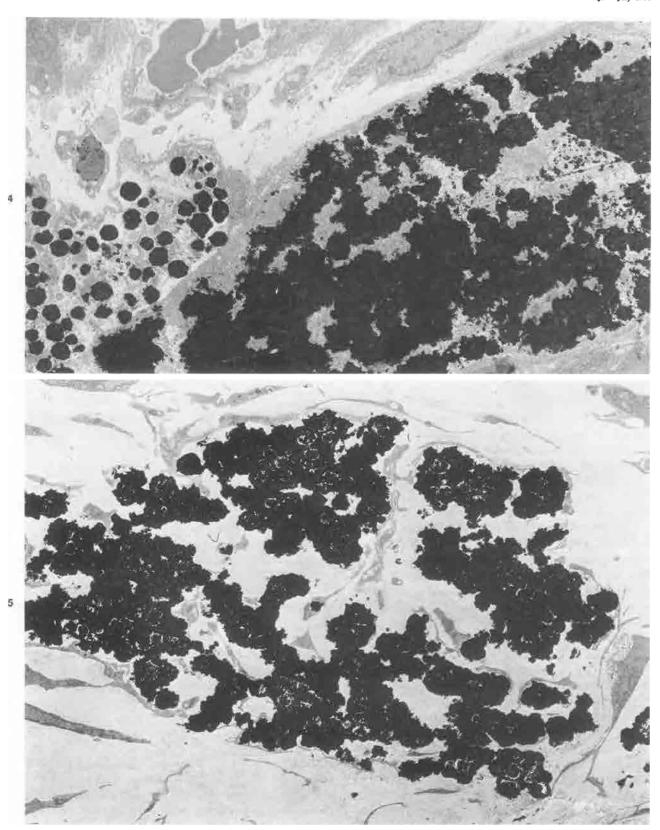

Figure 4 — Hereditary calcinosis. DBA mouse. One necrotic myocyte shows mitochondrial mineralization (*left*); another myocyte has more severe confluent sarcoplasmic mineralization (*center* and *right*). (×6200) Figure 5—Hereditary calcinosis. DBA mouse. Mineralized sarcoplasmic debris of a necrotic myocyte is surrounded by cytoplasmic processes of mesenchymal cells. (×6200)

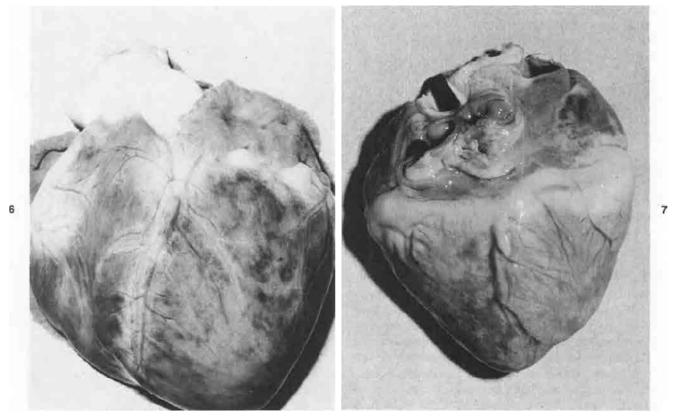

Figure 5—Selenium-vitamin E deficiency. Pig. Disseminated dark areas of epicardial and myocardial hemorrhage produce tesions termed "mulberry heart." Figure 7—Selenium-vitamin deficiency. Pig. Disseminated pale areas of myocardial necrosis are present in the ventricular myocardium of a pig with nonhemorrhagic cardiac tesions following exparimentally induced deficiency.

described the cardiac and skeletal muscle alterations and also the variety of other lesions seen in animals with Se-E deficiency. These lesions include necrosis of gizzard and intestinal musculature in turkey poults and ducklings; hepatic necrosis in pigs, rats, and mice; gastric ulceration in pigs and rats; encephalomalacia in chicks; embryonic death and resorption in rats, mice, pigs, guinea pigs, and hamsters; testicular degeneration in rats, hamsters, guinea pigs, rabbits, dogs, monkeys, and chickens; steatitis in cats, mink, and foals; anemia in monkeys, rats, and pigs; exudative diathesis in chicks; pancreatic necrosis in chicks; incisor depigmentation in rats and hamsters; lipofuscinosis in rats and dogs; nephrosis in rats and mice; alopecia in rats, monkeys, and quail; cataract formation and pulmonary hemorrhage in rats, and localized axonal dystrophy in rats.

Etiologic factors involved in the development of these lesions include 1) low dietary levels of selenium, vitamin E, and sulfur-containing amino acids; 2) high dietary concentrations of polyunsaturated fats; 3) exposure to prooxidant compounds; and 4) intake of selenium antagonists such as silver salts and various other metals. 129-133 Some of the above deficiency diseases (eg,

encephalomalacia in chicks; embryonic death and resorption in rats, mice, pigs, guinea pigs, and hamsters; steatitis in cats, mink, and foals; and lipofuscinosis in rats and dogs) are the result of pure vitamin E deficiency. Liu et al<sup>134</sup> have observed lesions of cardiomyopathy in various zoo animals, including Nyala antelopes, elephants, deer, baboons, and exotic birds, in which blood selenium levels were normal while plasma αtocopherol levels were very low. Pure selenium deficiency only rarely produces deficiency disease (eg. alopecia in rats and monkeys and feather loss in quail). The dietary requirement for selenium and vitamin E will be increased if the animal is exposed to prooxidant conditions (eg, toxicity by ozone, oxygen, iron, various drugs such as doxorubicin, and radiation injury) or ingests excessive amounts of certain metals that act as selenium antagonists (eg, silver, mercury, copper, cobalt, cadmium, tellurium, tin, and zinc).129

Myocardial lesions in Se-E-deficient animals are seen most frequently in calves, lambs, pigs, turkey poults and ducklings. <sup>135-143</sup> In calves and lambs with cardiac lesions the clinical finding is generally sudden, unexpected death following vigorous exercise. At necropsy,

106 VAN VLEET AND FERRANS AJP • july 1986

affected calves have extensive pale areas of necrosis and calcification in the left ventricular free wall and ventricular septum, whereas in lambs the pale lesions are present in the subendocardial myocardium of the right ventricle. <sup>102,108</sup> Histologically, areas of myocardial damage have hyaline necrosis with or without accompanying calcification, subsequent macrophagic invasion, and eventual formation of areas of stromal collapse and fibrosis.

Growing pigs, usually 2 to 4 months old, with the cardiac form of Se-E deficiency are generally found dead with no premonitory signs of disease. 142 At necropsy, abundant serous transudates are generally present in the body cavities, and the lungs have severe congestion and edema. The heart may have scattered pale streaks in the ventricular myocardium, but the most striking alterations are widespread epicardial and myocardial hemorrhages. These have resulted in the term "mulberry heart disease" for this lesion (Figures 6 and 7). The cardiac lesions may or may not be accompanied by multifocal massive hemorrhagic necrosis of the liver, a lesion termed "hepatosis dietetica." Skeletal muscle necrosis is also usually seen histologically but is not apparent grossly in Se-E-deficient pigs. Ulceration of the esophageal portion of the gastric mucosa is also often present in affected pigs. Histologically, the hearts have both vascular and myocyte lesions (Figure 8). Vascular changes include fibrinoid necrosis in intramyocardial arteries and arterioles and numerous fibrin microthrombi in myocardial capillaries. Myocardial hemorrhage and edema accompany the vascular lesions. Multifocal hyaline necrosis and calcification is followed by macrophagic invasion and myocardial fibrosis in some pigs with prolonged survival, but most animals have only the acute vascular and myocyte lesions. The myocardial lesions are present in the walls of all four chambers but tend to be most severe in the atria. Ultrastructural study of these hearts has demonstrated myocyte alterations that have included mitochondrial swelling and mineralization, myofibrillar lysis, and necrosis with contraction bands (Figures 9-12). Endothelial cell damage and necrosis with fibrin accumulation in the walls and lumina were observed in affected vessels (Figures 13 and 14).144,146

In turkey poults and ducklings with Se-E deficiency, polymyopathy is produced. <sup>140</sup> Necrosis and calcification develop in the smooth muscle of the gizzard and intestine, in myocardium, and in skeletal muscles. Ultrastructurally, gizzard smooth muscle showed initial mitochondrial damage and subsequent myofibrillar lysis and mineralization with macrophagic invasion. <sup>146</sup> Birds with heart lesions have serous transudates in body cavities and scattered pale areas of myocardial necrosis and calcification in the ventricles (Figures 15

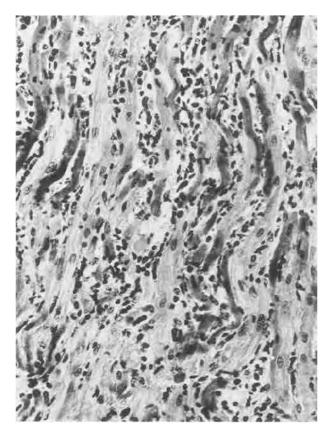

Figure 8 – Selenium-vitamin E deficiency. Pig. The atrial myocardium shows numerous dark necrotic myocytes with surrounding macrophagic infiltration. (H&E, ×250)

and 16). Histologically and ultrastructurally, the myocardium shows hyaline necrosis and calcification and prominent interstitial edema (Figures 17-19).<sup>147</sup>

In many other species, myocardial necrosis is inconsistently observed with Se-E deficiency. In most cases the lesions are detected microscopically but are not apparent grossly. Affected species include dogs, foals, mink, rats, goats, mice, guinea pigs, rabbits, Rottnest quokka, and monkeys. Recently we produced myocardial lesions in mice fed Se-E deficient diets (Van Vleet and Ferrans, unpublished data).

It is necessary to emphasize that Se-E deficiency is an important cause of cardiomyopathy in human patients in China. Recent reports<sup>148-154</sup> have established that selenium deficiency is associated with the development of congestive cardiomyopathy in Chinese patients with the naturally occurring form of the deficiency (Keshan disease) and in American patients maintained on long-term parenteral hyperalimentation. Keshan disease is an endemic cardiomyopathy that occurs in a belt running from the northeast to the southwest of China and results from consumption of products with low selenium concentration from the soil-plant-ani-

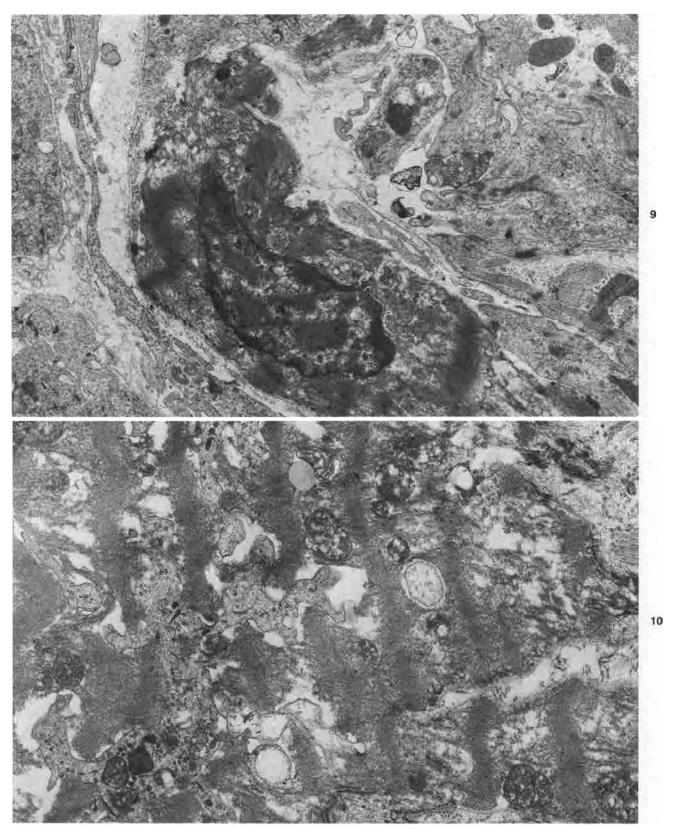

Figure 9—Selenium—vitamin E deficiency. Pig. Necrotic atrial myocyte has a dense pyknotic nucleus and dense transverse hypercontraction bands. (×12,000)

Figure 10—Selenium—vitamin E deficiency. Pig. Necrotic myocyte with numerous lysing hypercontraction bands is invaded by a macrophage. (×18,000)

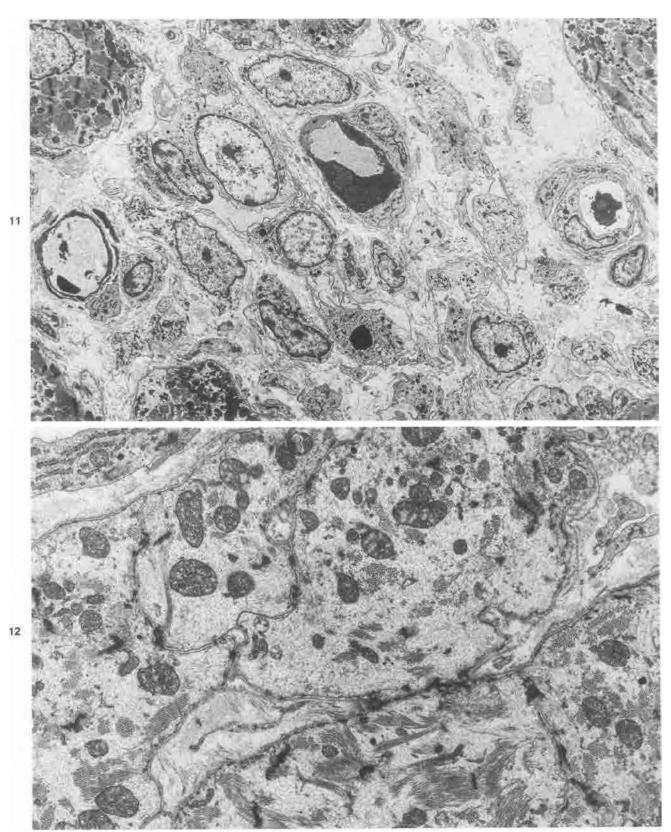

Figure 11—Selenium-vitamin E deficiency. Pig. Low magnification electron micrograph of an area of postnecrotic resolution in the atrial myocardium. Several "tubes," lined by the external lamina of missing myocytes, contain numerous macrophages. The interstitium shows edema and macrophagic invasion. (×4000) Figure 12—Selenium-vitamin E deficiency. Pig. Atrial myocytes show myocytolysis with numerous free myofilaments scattered throughout the sarcoplasm. (×13,000)

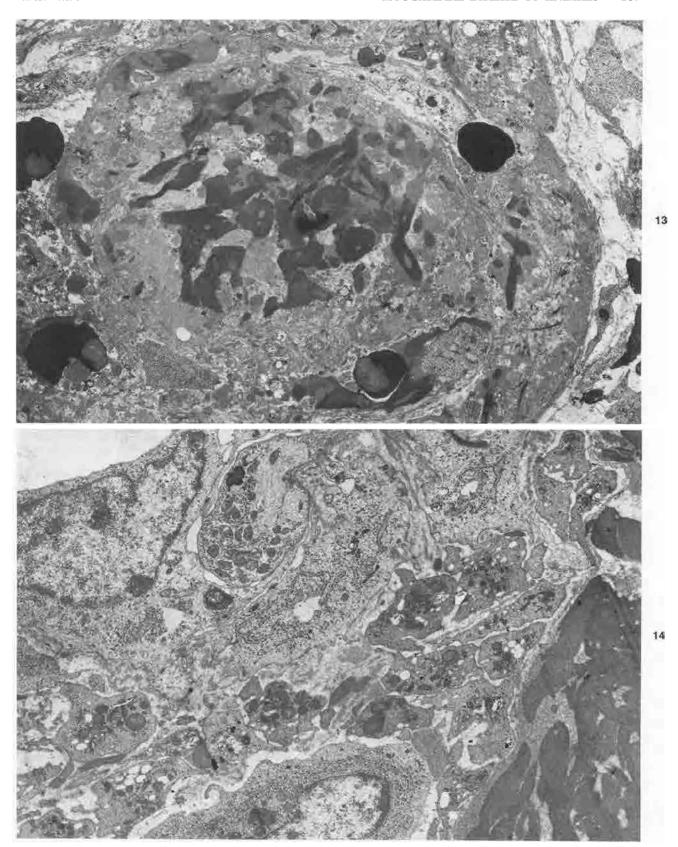

Figure 13—Selenium-vitamin E deficiency. Pig. Low magnification micrograph of a thrombosed intramyocardial arteriote shows dense masses of fibrin and serum protein deposits in the lumen and throughout the wall. Several erythrocytes lie in the outer wall and adventitia of the affected arteriole. (x5000) Figure 14—Selenium-vitamin E deficiency. Pig. Inner wall of an intramyocardial arteriole with fibrinoid necrosis has lerge loosely-attached endothelial cells (top) with numerous underlying platelets and a dense mass of accumulated fibrin fibrils (right). (x11,000)

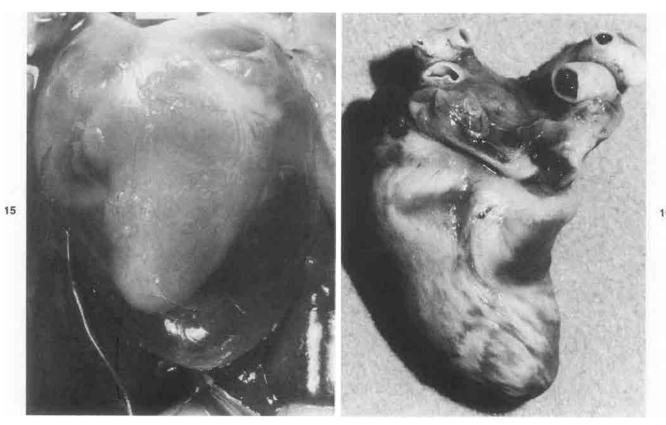

Figure 15—Selenium-vitamin E deficiency. Duckling. Marked hydropericardium in a bird fed tellurium (a selenium antagonist) at 500 ppm for 21 days.

Figure 16—Selenium-vitamin E deficiency. Duckling. Extensive pale areas of myocardial necrosis in the ventricular myocardium.



mal-man food chain in affected areas. Patients have low blood and hair selenium content. Cases are generally found in peasants, mostly in children and women of childbearing age. Clinically, Keshan disease has been classified into acute, subacute, chronic, and latent types. In fatal cases, the hearts show biventricular dilatation; mural thrombi may be present. Histologically, myocardial necrosis with contraction bands and mitochondrial calcification is seen in early, acute lesions; postnecrotic fibrosis is present in chronic cases. Necrosis of skeletal muscles has been reported in some patients with Keshan disease. 151 Administration of selenium supplements, such as sodium selenite tablets or soybean supplements, has provided protection in endemic areas of China.

Congestive cardiomyopathy has also been reported in a few human patients with low selenium status following long-term parenteral hyperalimentation. 155-157 Also, cardiomyopathy may develop in human patients in whom vitamin E deficiency is presumed to be induced by chronic intestinal lipid malabsorption syndromes

**Figure 17—** Selenium—vitamin E deficiency. Duckling. Extensive areas of postnecrotic fibrosis and a focus of mineralized necrotic fibers (*bottom*) are present in the left ventricular myocardium. (H&E, ×100)

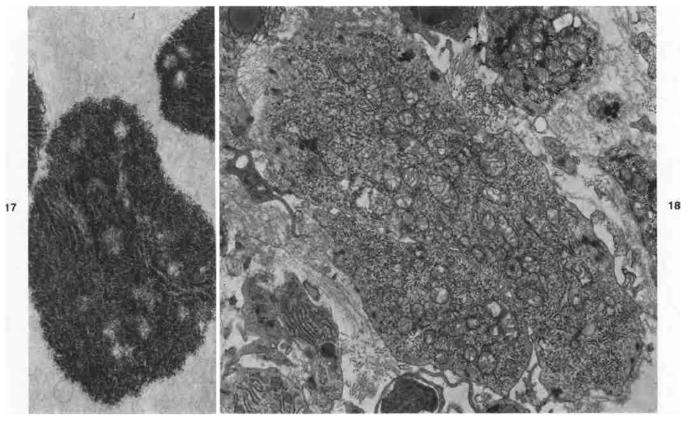

Figure 18—Selenium-vitamin E deficiency. Duckling. High magnification of a necrotic myocyta has multiple calcified mitochondria with dense granular matrical deposits, linear profiles of cristae, and scattered lucent foci in the matrix. (×20,000)

Figure 19—Selenium-vitamin E deficiency. Duckling. Area of resolving necrosis in the left ventricular myocardium has a dedifferentiated myocyte with numerous mitochondria and polysomes and a few scattered masses of Z-band material at the periphery. (×12,000)

such as cystic fibrosis, Byler's disease, and Bassen-Kornzweig syndrome. 158-161

#### Potassium Deficiency

Multifocal myocardial necrosis has been produced in rats, pigs, and dogs by potassium deficiency caused either by feeding potassium deficient diets, by inducing hypokalemia by administering glucocorticoids, or by hemodialysis. 162-174 In potassium-deficient calves, degenerative alterations were described in Purkinje fibers.175 In dogs, the cardiac lesions were accompanied by renal and skeletal muscle lesions. 172 Myocardial lesions were present mainly in the left ventricular free wall and ventricular septum. In rats, histologic study showed foci of myocytolysis and scattered mononuclear cells in the interstitium; ultrastructural study showed myofibrillar lysis in damaged myocytes, with restoration of the myocardium, but without accompanying fibrosis, upon repletion with potassium.169 These findings were interpreted to indicate that damaged myocytes underwent dedifferentation during potassium

depletion and were restored to their mature form upon repletion.

## Copper and/or Iron Deficiency

Naturally occurring copper (Cu) deficiency is seen in adult cattle maintained on copper-deficient pastures. The disease has been described in Australia, Europe, and the southeastern United States. <sup>176-179</sup> Affected cattle suffer weight loss and anemia and die unexpectedly. Because animals may literally "drop dead," the disease has been termed "falling disease." At necropsy, the hearts are atrophic, pale, and flabby. Extensive myocardial fibrosis is present microscopically.

Experimentally induced Cu deficiency was produced in newborn pigs fed deficient diets for 61–127 days. <sup>180–182</sup> Anemia developed, and 20 of 33 pigs died with hemopericardium from rupture of the myocardium, pulmonary, or coronary arteries. Rupture of papillary muscles, with or without atrial rupture, was seen in 6 pigs. Myocardial hypertrophy was present.

In rabbits with experimental Cu deficiency, myocar-

112 VAN VLEET AND FERRANS AJP • July 1986

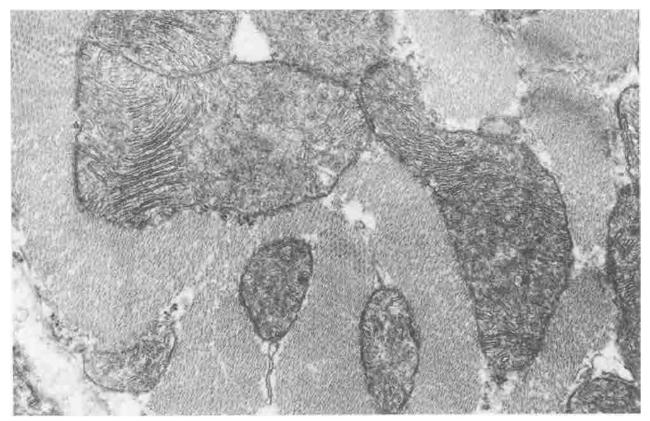

Figure 20 - Copper deficiency. Rat. Ventricular myocyte has several enlarged mitochondria. (x22,500)

dial necrosis and calcification were present together with degenerative changes in elastic fibers of large blood vessels. 183

Rats fed diets deficient in copper, iron (Fe), or both, developed myocardial hypertrophy. 184-187 In rats with combined Cu and Fe deficiency, severe anemia and congestive heart failure developed after 8-10 weeks. At necropsy, transudation was seen as hydrothorax, hydropericardium, ascites, and subcutaneous edema; and biventricular hypertrophy was present. Microscopically, multiple foci of myocardial degeneration, necrosis with calcification, infiltration with mononuclear leukocytes, and fibrosis were present. These lesions were concentrated in the inner third of the left ventricular wall and were attributed to anoxic injury from severe anemia. Development of myocardial hypertrophy appeared to precede the onset of severe anemia and was characterized ultrastructurally by an increase in the number and in the cell volume fraction of mitochondria (Figure 20).184,187 An increased ratio of Type III to Type I collagen was demonstrated in the hearts of Cu-deficient rats. 186 Young rats born of Cu-deficient dams had heart failure. 188 The hearts were hypertrophied and pale. Ventricular aneurysms and hemopericardium were occasionally seen. Microscopically, diffuse myocardial lipidosis and hypertrophy with focal necrosis was present. Extensive myocardial necrosis and hemorrhage occurred in the walls of the ventricular aneurysms.

Neonatal pigs with chronic Fe deficiency-induced anemia developed cardiac dilatation and hypertrophy. 189 Weanling mice with Cu deficiency developed anemia, atrial thrombosis and rupture, hemopericardium, hemothorax, and pleural effusion. 190

# Thiamine Deficiency

Cardiac lesions may accompany the neural lesions in animals with severe thiamine deficiency and have been reported in the rat, mouse, pigeon, pig, fox, sea lion, dog, and monkey. 191.192 Clinical signs of deficiency in the rat included weight loss, anorexia, and death. 193 The gross lesions in the hearts of thiamine deficient pigs were dilatation and scattered pale streaks of necrosis in the myocardium. 194 Histologically, multifocal myocardial necrosis was present in the atria and ventricles. Pigeons with chronic thiamine deficiency developed congestive heart failure and myocardial necrosis. 195 Affected dogs and foxes had multifocal myocardial necrosis and fibrosis. 196.197 Several ultrastructural studies of the hearts of

thiamine deficient rats have shown early mitochondrial alterations of swelling or condensation and later formation of vesicles and myelin figures from damaged mitochondria. Scattered, severely damaged myocytes had contraction band necrosis in rats fed the deficient diet for 28 days. 193,198,199 Rats with moderate thiamine deficiency were resistant to the cardiotoxic effect of isoproterenol. 191

# Magnesium Deficiency

Experimentally induced magnesium deficiency has been produced in rats, dogs, calves, and hamsters. 200-207 The clinical signs of deficiency in rats and dogs were slow growth, alopecia, cutaneous edema and erythema, hyperirritability, convulsions, and death. 201.206 At necropsy, myocardial lesions were usually present as scattered foci of necrosis with calcification; the lesions occasionally involved the full thickness of the ventricular wall. Selective involvement of the inner myocardium was seen. The extent of myocardial damage was increased in rats subjected to concurrent cold stress but was decreased in hamsters with concurrent thiamine deficiency. 203-205

Microscopic and ultrastructural study of the myocardial lesions revealed initial alterations in mitochondria with swelling and vacuolation. Affected necrotic myocytes had extensive mineralization of mitochondria. Areas of necrosis were infiltrated by mononuclear leukocytes, and healing of the lesions resulted in residual areas of fibrosis.

# Protein Deficiency and Protein-Calorie Malnutrition (Kwashiorkor, Marasmus)

Monkeys fed a protein-deficient diet for 12 weeks lost approximately 20% of their body weight. At necropsy, the hearts were atrophic, pale, and flabby. Microscopically, myocytes were atrophic; and multiple foci of myocardial degeneration, necrosis, and fibrosis were present. Fibrosis was most extensive in the atria.

Experimental protein-calorie malnutrition for 7 weeks in dogs resulted in approximately 40% weight loss, lethargy, and the death of 4 of 19 animals from superimposed sepsis. 209,210 The dogs that died had bronchopneumonia, hemorrhagic enterocolitis, hepatic lipidosis, ascites, edema of skeletal muscles, and depletion of fat depots. All of the starved dogs had cardiac atrophy with decreased heart weight and decreased myocardial glycogen content. Histologic and ultrastructural study of the hearts revealed atrophy of myocytes and prominent interstitial edema. Physiologic studies showed decreased left ventricular function, which was attributed to decreased cardiac compliance from myo-

cardial edema and to decreased myocardial contractility from atrophy.

# Tryptophan Deficiency

In rats fed maize and bean diets containing nutritionally inadequate amounts of tryptophan for 15-30 months congestive heart failure developed with cardiomegaly.211,212 At necropsy, the hearts had dilatation and hypertrophy and thick, opaque, left ventricular endocardium. Microscopically, endocardial and myocardial fibrosis was present. Feeding low tryptophan and low protein diets containing large amounts of plantain produced endocardial fibrosis, but not myocardial lesions, in rats and guinea pigs; however, these diets did not produce cardiac lesions in monkeys. 211,213,214 It was suggested that the high content of 5-hydroxytryptamine in plantains offers protection from the myocardial damage associated with feeding tryptophan-deficient diets. Adding supplements of tryptophan to the ration of rats after they had been fed the deficient diet for 1 year did not cause regression of the cardiac lesions.

## Choline Deficiency

In rats fed choline-deficient diets, with or without added ethyl laurate, myocardial lipidosis initially developed, followed by multifocal myocardial necrosis. 215-220 Affected rats died suddenly and had hydropericardium and fatty livers at necropsy. The cardiac lesions were accentuated by feeding large amounts of fats and were more severe in males than in females. Administration of choline supplements protected against the cardiac lesions.

# Myocardial Diseases of Unknown Etiology

This group of diseases is heterogeneous in clinical course and morphologic alterations. The idiopathic or primary cardiomyopathies in animals offer progressive diseases with many clinical and pathologic similarities to the human diseases. However, the value of these animal models of cardiomyopathy is limited by our present inability to reproduce the diseases for laboratory studies. Other diseases in this group include age-related lesions that are seen in various animal species and a syndrome of sudden cardiac failure observed in birds.

# Hypertrophic Cardiomyopathy in Cats, Dogs, and Pigs

Although this disease is known to occur in several species of animals, hypertrophic cardiomyopathy has been studied most extensively in humans, in which it occurs mostly as a genetically transmitted disorder

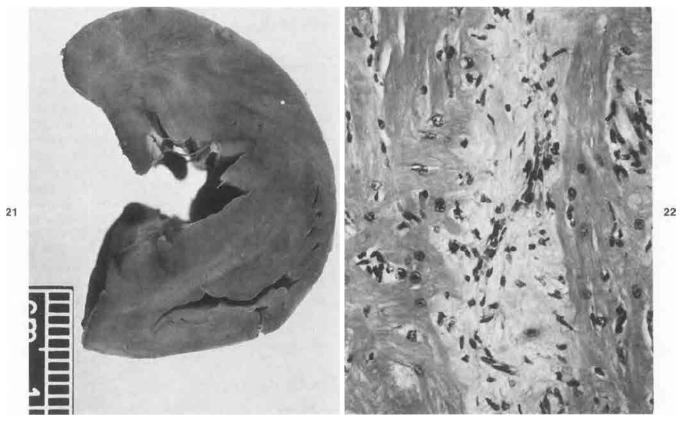

Figure 21—Hypertrophic cardiomyopathy. Cat. Cross-section of ventricles reveals prominent myocardial hypertrophy in the left and right free walls and septum.

Figure 22—Hypertrophic cardiomyopathy. Cat. Section of left vantricle has interweaving hypertrophied myocytes with extensive perivascular fibrosis. (H&E, ×300)

characterized by 1) severe hypertrophy that affects all chambers, but particularly the left ventricle; 2) asymmetric hypertrophy of the ventricular septum, the maximal thickness of which exceeds that of the left ventricular free wall (measured in the posterolateral region, at the level of the free margin of the posterior mitral leaflet) by a ratio of 1.3 (normal, 1.0); 3) a small, abnormally shaped left ventricular cavity; 4) relatively frequent occurrence (about 25%) of obstruction to left venticular outflow (caused by narrowing of the left ventricular outflow tract by hypertrophic septal muscle and by abnormal anterior systolic motion of the anterior mitral leaflet); 5) widespread disarray of ventricular myocytes (which in the majority of patients involves >5% of the myocytes in the ventricular septum and in the left ventricular free wall); and 6) a high incidence of fibromuscular intimal and medial thickening and adventitial fibrosis involving small, intramural coronary arteries.221 The presence of fibrous plaquelike lesions in the septal endocardium of the left ventricular outflow tract is regarded as evidence of contact between the anterior mitral leaflet and the ventricular septum (thus indicating the occurrence of obstruction). A small minority of cases of hypertrophic cardiomyopathy in humans have diffuse, symmetric hypertrophy, rather than the asymmetric hypertrophy described above. However, it is believed that these are two variants of the same disease, rather than two different, unrelated entities, because they coexist in some families. <sup>222</sup> Other uncommon anatomic variants of hypertrophic cardiomyopathy, including the midventricular obstruction part of the anatomic spectrum of this disorder in humans. <sup>225-226</sup>

Hypertrophic cardiomyopathy occurs frequently in cats and occasionally in dogs,<sup>230</sup> but only a single report<sup>231</sup> has described the disease in pigs. Numerous reports of series of cases in cats and dogs at the Animal Medical Center in New York over the past 13 years have characterized the clinical and pathologic aspects of the disease.<sup>230,232-242</sup> Early reports called all cases of primary myocardial disease in cats and dogs idiopathic cardiomyopathy; however, in publications since 1977, Liu has classified these cardiac diseases into hyper-



Figure 23 - Hypertrophic cardiomyopathy. Cat. Thick block of Z-band material in right ventricular myocyte. (×60,000)

trophic, congestive, and restrictive cardiomyopathies in the cat and hypertrophic and congestive cardiomyopathies in the dog.

Hypertrophic cardiomyopathy in cats tends to affect middle-aged males most frequently. The disease is three times more frequent in males than females. However, the age range of affected cats may be wide, as seen in a large series (n = 128) of affected cats that ranged from 8 months to 16 years of age. 212 The etiology is unknown, but the occurrence of cases in related cats suggests an hereditary role. 230 Clinically, affected cats generally present with sudden onset of congestive heart failure with dyspnea, anorexia, and lethargy. Approximately half of affected cats will have a ortic thromboembolism and posterior paresis. Some cats may have sudden, unexpected death without previous clinical signs. At necropsy, extracardiac findings include aortic thromboembolism, renal infarction, and pulmonary congestion and edema. Affected hearts are enlarged and have diffuse hypertrophy of the left ventricular free wall, ventricular septum, and left ventricular papillary muscles. marked dilatation and hypertrophy of the left atrium, and a narrow left ventricular cavity (Figure 21). In a few cats, asymmetric septal hypertrophy is observed,

as manifested by a septal/free wall thickness ratio of 1.1 or greater (rather than by the 1.3 or greater ratio used to classify the human cases). Histologically, diffuse hypertrophy, myocyte disarray (disarray occurs mostly in association with asymmetric septal hypertrophy), interstitial fibrosis, and fibromuscular hyperplasia of small intramural coronary arteries are seen (Figure 22). Of 129 cat hearts with hypertrophic cardiomyopathy, 44% had foci of myocyte disarray in the ventricular septum; in 31% the disarray involved at least 5% of the myocytes in the section.232 Ultrastructural study confirmed the presence of myocyte hypertrophy, disarray, interstitial fibrosis, lipofuscin accumulation, focal myofibrillar lysis, accumulation of masses of Z-band material, and distension of elements of sarcoplasmic reticulum (Figure 23).243,244

Hypertrophic cardiomyopathy in dogs predominates in males. German shepherds are most frequently affected, but cases in dogs of small breeds have also been reported.<sup>230,232,236,237,239,241</sup> Approximately 50% of the dogs had sudden unexpected death (which occurred in some dogs during routine surgical procedures); the remaining dogs had evidence of congestive cardiac failure with dyspnea and cough. At necropsy, the hearts

were enlarged and showed ventricular hypertrophy, decreased left ventricular cavity size, and left atrial dilatation. Asymmetric septal hypertrophy (septal/free wall thickness ratio, >1.1) was often present. Microscopically, myocyte disarray was seen in the ventricular septum of 20% of the dogs.

In a series of 1906 necropsy cases of pigs at the Pig Research Institute of Taiwan, 32 cases of hypertrophic cardiomyopathy were reported.231 Twenty-three of these had the symmetric form, and 9 the asymmetric form (which was defined by a septal/free wall thickness ratio of 1.1, rather than by the 1.3 ratio used in classifying the human disorder). Relative heart weights were increased by 50%. The ventricular walls were severely thickened, and the left ventricular cavity was small in size and abnormal in shape. Microscopic study revealed consistent myocyte hypertrophy; however, only some cases had disarray of myocytes. Thus, it seems that hypertrophic cardiomyopathy in pigs (and also in dogs and cats) is more frequently of the symmetric type and is less frequently associated with myocyte disarray than is the case in humans. A pattern of inheritance for hypertrophic cardiomyopathy has not been established in animals and is only incompletely understood in humans.245

The pathogenesis of hypertrophic cardiomyopathy in humans and animals in unclear. The nature of the basic defect in this disease is unknown. It has been suggested that the disease may result from a disturbance of the delicate interaction between immature, myocardial adrenergic receptor sites and extracardiac catecholamines, leading to myocyte hypertrophy and disarray. <sup>246</sup> Ferrans and Rodriguez<sup>247</sup> have postulated an abnormal sensitivity to hypertrophic stimili. In dogs infused with subhypertensive doses of nonepinephrine for 12–63 weeks left ventricular hypertrophy develops, and these dogs may offer a model for hypertrophic cardiomyopathy. <sup>248,249</sup>

# Dilated (Congestive) Cardiomyopathy in Cats, Dogs, and Pigs

Congestive (or ventricular-dilated) cardiomyopathy is a group of conditions in which systolic pump failure and ventricular cavity dilatation are common denominators. In many cases the cause of the disorder cannot be established, and it is termed "idiopathic." In others, congestive cardiomyopathy occurs in association with pregnancy or the postpartum period, toxic agents, and nutritional deficiency states.<sup>221,247</sup>

The heart is flabby and dilated and may show some degree of endocardial fibroelastotic thickening. Mural thrombi are common. Inflammatory reaction is absent

or very scanty; variable degrees of fibrosis and small foci of myocytolysis may be present.<sup>221,247</sup>

Idiopathic congestive cardiomyopathy occurs frequently in cats and somewhat less frequently in dogs230; a single report<sup>231</sup> has described the disease in pigs. In cats, the disease predominates in males (approximately 3 male/1 female), affects middle-aged cats (range, 3-16 years of age), and has no specific breed predilection.<sup>230,239,242,244,250-252</sup> Hydrothorax was present in 74% of 133 cats. Presenting features were dyspnea (60%), anorexia (30%), and posterior paresis from aortic thromboembolism (25%). At necropsy, the hearts showed cardiomegaly, with increase in heart weight and marked dilatation of all chambers (Figure 24). The papillary muscles and ventricular trabeculas were atrophic. Mild interstitial edema and fibrosis and occasional foci of myocytolysis were seen in the ventricular myocardium by light- and electron-microscopic study. 232, 239, 244 Extensive microscopic and ultrastructural alterations were described in severely dilated atria, including myocyte degeneration and hypertrophy and interstitial fibrosis.242 Atrial tachyarrhythmias were associated with the left atrial lesions.

Numerous reports of congestive cardiomyopathy in dogs have been published since 1970.230,232,239,240,253-262 The disease predominates in males (approximately 3 males/1 female) of middle age (range, 2-9 years of age). Generally, dogs of large breeds are affected, especially Doberman pinschers. 253,257 However, English cocker spaniels in western Australia also are affected. 256,261 In New England, cardiomyopathy occurs frequently in Boxers.<sup>263</sup> Frequent involvement of specific breeds suggests an inherited basis for the disease in the dog. Detweiler et al264 have suggested that some cases of canine cardiomyopathy are the result of an autoimmune reaction that follows canine parvoviral myocarditis. Clinical signs include ascites, weight loss, weakness, dyspnea, and cough. Atrial fibrillation was detected in 90% of 57 affected dogs. 232 At necropsy, ascites and hydrothorax were present. The hearts had markedly dilated ventricles with opaque endocardium and dilated atria with a rough granular epicardial surface (Figure 25). Pulmonary and hepatic congestion were present. Microscopically, multifocal myocardial fibrosis and medial hyperplasia of intramyocardial arteries were observed. Ultrastructurally, nonspecific alterations in myocytes were present as myocytolysis, lipofuscin accumulation, myelin figures, proliferation of sarcoplasmic reticulum, and altered mitochondria (Figures 26 and 27).254,260,262

In pigs, 17 cases of congestive cardiomyopathy were reported from Taiwan.<sup>231</sup> However, all 17 pigs had accompanying aortic stenosis, pericarditis, or vegetative

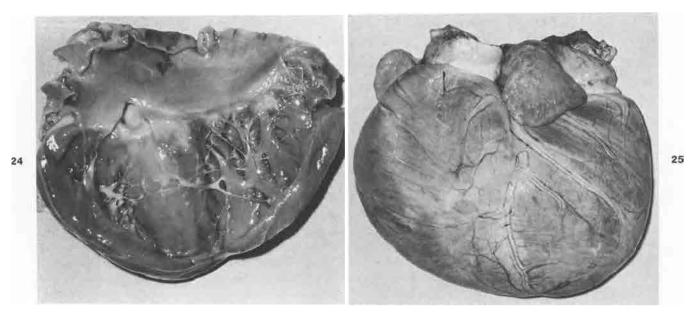

Figure 24 – Congestive cardiomyopathy. Cat. The left ventricle is dilated and the wall is thin. Figure 25 – Congestive cardiomyopathy. The heart from a 1-year-old Great Dane with congestive heart failure has cardiomegaly and a rounded shape from biventricular dilatation.

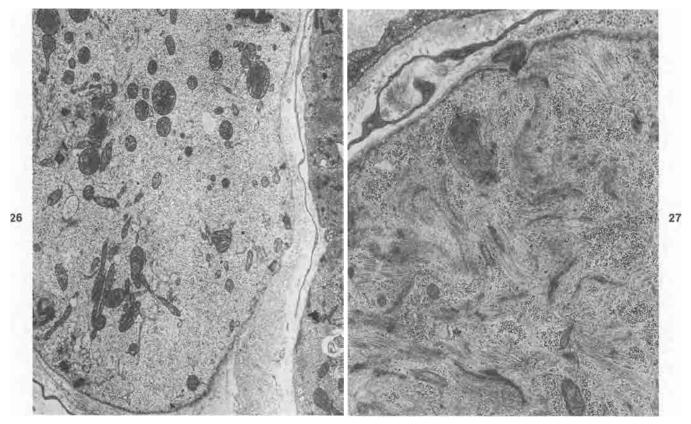

Figure 26—Congestive cardiomyopathy. Dog. Myocyte of left atrium has extensive myofibrillar lysis. The sarcoplasm contains numerous free filaments, scattered mitochondria, and a few lipofuscin granules. (×9000) Figure 27—Congestive cardiomyopathy. Dog. Sarcoplasm of a left atrial myocyte contains lysed myofibrils and numerous glycogen granules. (×18,000)

endocarditis; thus, they may have had end-stage cardiac disease with nonspecific, terminal cardiac dilatation, rather than congestive cardiomyopathy.

In a recent case report, 265 acute congestive heart failure was described in a 6-week postpartum Doberman pinscher dog. The animal had been normal at two physical examinations during the pregnancy. The onset of cardiac failure was rapid, and the dog collapsed and died upon admission to a veterinary hospital. At necropsy, the dog had ascites, pulmonary and hepatic congestion, and biventricular dilatation. Microscopically, the myocardium showed multifocal degeneration, necrosis, and fibrosis. The lesions were most extensive in the left ventricle. The authors concluded that the clinicopathologic picture in this dog was compatible with the diagnosis of postpartum cardiomyopathy, which has been the subject of a number of reports in humans and which represents a clinically distinctive type of dilated cardiomyopathy.247,266

# Restrictive Cardiomyopathy and Endomyocardial Diseases in Cats and Rats

The term "restrictive cardiomyopathy" designates a group of disorders characterized by impairment of ventricular filling by unyielding endocardial, subendocardial, or myocardial tissue. A Restrictive cardiomyopathy may be primary or may be due to infiltrative disorders (such as amyloidosis), endocardial fibroelastosis (in which both collagen and elastic fibers are abundant in the thickened endocardium), or endomyocardial fibrosis (in which the endocardial thickening is due to deposition of collagen). In humans, endomyocardial fibrosis often occurs in association with blood and tissue hypereosinophilia<sup>267</sup>; however, we are not aware of such an association in animals.

In cats, restrictive cardiomyopathy occurs less frequently than hypertrophic and congestive cardiomyopathy. In 47 cases, middle-aged male cats were generally affected, and no breed predilection was observed.232 Clinically, dyspnea, anorexia, and posterior paresis from aortic thromboembolism were observed. At necropsy, two types of cardiac lesions have been characterized in feline restrictive cardiomyopathy. 230, 232-234, 238, 239, 268 In the first type, the left ventricle shows diffuse, marked endocardial fibrosis, which appears as a thick, white, firm covering, especially over the inflow and outflow tracts, papillary muscles, and chordae tendineae. Massive left atrial enlargement is present. Histologically, the affected endocardium shows marked fibrosis with focal chondroid metaplasia. Myocardial hypertrophy and fibrosis also may be present. Intimal and medial hyperplasia of intramural coronary arteries are seen. Focal myocyte disarray has been found in the ventricular septum of some affected cats. In the second type of restrictive cardiomyopathy, increased numbers of left ventricular moderator bands were found to be the cause of the disease. <sup>268</sup> Left atrial dilatation and hypertrophy were present, with left ventricular hypertrophy in younger affected cats and left ventricular dilatation in older cats. Pulmonary edema was prominent. The anomalous development of these moderator bands is presumed to represent a congenital defect with delayed onset of clinical cardiac disease.

A disease termed "endocardial disease" or "subendocardial fibrosis" has been described in five strains of rats and may represent an example of restrictive cardiomyopathy. 269-273 The incidence of the lesion varied from 1% to 7% in the various strains examined and was increased in older rats. Some affected rats had terminal congestive cardiac failure with chronic pulmonary and hepatic congestion. Grossly, the left ventricular endocardium was white and thick. Histologic and ultrastructural study revealed uniform diffuse or focal tumorlike masses of fibroblastic proliferation and collagen deposition in the subendocardium.

Endomyocardial fibrosis developed in Sprague-Dawley rats that were treated for 1-14 weeks with the carcinogen N-nitrosomorpholine.<sup>274</sup> The incidence of the lesion was 5% and 20% in rats examined at 29-78 and 79-108 weeks after exposure, respectively. The lesion was usually limited to the left ventricle, the endocardium of which was diffusely involved; but a few rats had focal involvement with polypoid endocardial masses. Some rats had accompanying myocardial hypertrophy.

Endocardial fibroelastosis is characterized by diffuse thickening of mural endocardium by fibrous and elastic tissue. Mitral valvular endocardium also may be involved. The condition can be either primary (when it is congenital and not associated with other cardiovascular anomalies or myocardial lesions) or secondary (when it is associated with other disorders, including storage diseases, myocardial necrosis, radiation injury, and turbulent flow in the ventricular cavity after cardiac valvular replacement).275 Several reports have documented the occurrence of primary endocardial fibroelastosis as an inherited congenital anomaly in Burmese cats,276-278 and other reports have described sporadic cases of this disorder in dogs and cats.279,280 The disease is manifested by tachycardia, gallop rhythm, systolic murmur, cardiomegaly, and signs of congestive heart failure, especially dyspnea and often terminal cyanosis. The onset is commonly precipitated by a respiratory infection at between 3 weeks and 4 months of age. Sudden death is common. The mode of inheritance is complex. The left atrium and left ventricle are severely dilated; in Burmese cats with endocardial fibroelastosis the endocardium is opaque and thickened (up to 200 µ) by a subendothelial layer of collagenous and elastic fibers, which are thicker and more organized in the areas adjacent to the myocardium. The diameters of both the elastic and collagenous fibers are larger than normal. Endocardial edema and dilated lymph vessels are seen in the endocardium in early stages, suggesting that lymphatic obstruction is involved in the pathogenesis of the disorder. This also has been suggested by the results of studies of experimental obstruction of cardiac lymphatics in dogs<sup>281</sup> and monkeys. <sup>213</sup> Other studies have suggested that viral infection of the heart can be a cause of endocardial fibroelastosis in humans<sup>282,283</sup> as well as in dogs. <sup>284</sup>

#### Cardiomyopathy of Chickens and Geese

A syndrome of sudden collapse and death, usually at the time of excitement or exertion, occurs in chickens and geese. Many names have been applied to this disease, including "round heart disease," "enzootic syncope," "toxic heart degeneration," "Eierherz" ("eggheart"), "Kugelherz" ("bullet-heart"), "yellow heart degeneration," "idiopathic cardiac dilatation of hens," "toxic heart disease," and "enzootic Herztod."285-295 The etiology of this cardiac syndrome is unknown. A wide spectrum of cardiac lesions has been described, including cardiomegaly with rounded apex, left ventricular hypertrophy, and myocardial pallor. Mild ascites and hydropericardium may be present, with pulmonary and hepatic congestion. Microscopically, the hearts have acute alterations of myocardial degeneration and necrosis.

Recently a similar clinical syndrome was described in 24–30-week-old broiler-breeder hens in Australia. 296-298 The birds collapsed and died unexpectedly. Necropsy showed edema of the head, mild ascites, hydropericardium, visceral congestion, cardiomegaly, and ventricular hypertrophy with and without dilatation. Microscopically, the lesions were concentrated in the left atrium and consisted of myocardial degeneration, inflammatory cell infiltration, and prominent endocardial fibroelastosis. Intramyocardial arteries in the left atrium showed medial hypertrophy, adventitial fibrosis, and focal fibrinoid deposits in the walls. The syndrome was reproduced experimentally in broiler-breeders fed a diet low in potassium, phosphorus, protein, and caloric content. 297

Recent reports have demonstrated the economic importance of a cardiac failure syndrome in growing broiler chickens.<sup>299-301</sup> The disease has been termed "sudden death syndrome," "acute death syndrome," and "flip-over" by poultry diagnosticians. The etiology is unknown, but mortality is greater in males than in fe-

males, tends to be increased in heavier birds of the same age, is increased by continuous lighting, and tends to peak at 3-4 weeks of age. Affected hearts tended to be enlarged. Generalized visceral congestion was present. Microscopic studies have revealed inconsistent myocardial alterations varying from absence of lesions to hearts with extensive edema and interstitial leukocytic infiltration.<sup>299,301</sup>

Broiler chickens are also affected by heart failure due to a condition termed "hydropericardium-ascites syndrome," "edema disease," "toxic fat syndrome," or "water belly." 302,303 Severe ascites and cardiac dilatation are consistent findings. Suggested etiologies include toxic factors in dietary fats and polychlorinated biphenyl toxicosis.

Chickens raised at high altitudes may suffer high death losses from "high altitude disease." Necropsy findings include edema, hydropericardium, cardiac dilatation and hypertrophy, and visceral congestion. 304.305

# Atrial Thrombosis in Hamsters and Mice

Atrial thrombosis is the most common cardiovascular lesion seen in aged Syrian hamsters and also occurs frequently in certain strains of mice. 1,306,307 Affected hamsters may have hyperpnea, tachycardia, and cyanosis for up to a week prior to death. At necropsy, the thrombosed atria in both hamsters and mice are swollen, firm, and mottled. The atrial wall may have pale areas of scarring. The exposed thrombus is gray to tan, often laminated, and may be large enough to extend into the orifice of the mitral valve. Rarely atrial rupture occurs in mice. The left atrium is usually affected in hamsters and mice, but occasionally both atria are thrombosed and ventricular thrombi may be seen in some animals with atrial lesions. In mice with atrial thrombosis induced by feeding a high fat, low protein, and hypolipotropic diet the thrombi are found with equal frequency in both atria. 308,309 Hamsters may also have pulmonary edema and pleural effusion at necropsy.

Microscopically, the atrial thrombi vary from recently formed layered masses of fibrin to mature organized thrombi with fibrous connective tissue and occasionally metaplastic foci of cartilage and bone. Atrial myocarditis may be present, but opinions vary as to whether this lesion is the cause or the effect of thrombosis. 308,310 Hamsters with atrial thrombosis frequently have accompanying myocardial hypertrophy, degeneration, and fibrosis. Thus, it has been suggested that cardiac failure develops initially, with subsequent stasis of blood and initiation of thrombosis. 310

The sequential cardiac ultrastructural alterations were studied in mice fed a high fat, low protein, and hypolipotropic diet.<sup>311</sup> The atrial endocardium had ini-

120 VAN VLEET AND FERRANS

AJP • July 1986

tial alterations after 4 weeks, with subendothelial edema and thickening and duplication of the endothelial basement membrane. At 5 and 7 weeks, degeneration was present in the atrial endothelium. By 8-9 weeks, early thrombosis was seen over the severely damaged endothelium. Endothelial damage and disruption were observed by scanning electron microscopy prior to thrombus formation.<sup>312</sup>

Multiple factors are thought to be involved in the development of atrial thrombosis, including heredity, sex, age, diet, and number of pregnancies. In hamsters, females are affected at a younger age than males, but eventually both sexes may have 70-75% involvement.310 Endocrine studies showed that thrombosis was inhibited by testosterone injections in both sexes and was enhanced by castration of males. 313 In mice, the BALB/c strain has a high frequency of left atrial thrombosis; 65% of inactive female breeder animals are affected. 306 In three mouse strains fed high fat, low protein, and hypolipotropic diets for 40 weeks, the incidence of atrial thrombosis was 64% in the TS strain, 48% in the RF strain, and 10% in the C strain.308 DBA mice fed the same diet for 12 weeks had a 50% frequency of atrial thrombosis, but betaine-supplemented mice had increased involvement, with an 80% incidence.88 However, C strain mice fed the thrombogenic diet with and without choline supplementation had no difference in frequency of atrial thrombosis.314 The frequency of atrial thrombosis was also increased in BALB/c mice after multiple pregnancies306 and in pregnant versus nonpregnant RF mice.315 Male and female TS mice had a similarly high frequency of atrial thrombosis, but gonadectomized mice of both sexes given estrone had a low incidence of thrombosis.316 Feeding the thrombogenic diet with lard as 6%, 28%, and 40% of the diet resulted in 30%, 36%, and 65% frequency of atrial thrombosis, respectively.317 In comparing the effect of various types of fats, mice fed butter had the highest frequency of atrial thrombi (92%), and those fed cod liver oil had the lowest (20%).318

Further studies in mice fed the thrombogenic diet have demonstrated that the affected animals develop severe anemia concurrently with atrial thrombi, that administration of erythropoietin or packed erythrocytes prevents anemia and thrombosis, 319-321 and that feeding a normal diet to affected mice leads to remission of the lesions. 322 A recent report has shown that the thrombogenic diet is deficient in copper and that adding supplements of copper prevents the formation of atrial thrombi. 323 Mice with experimental copper deficiency have a high incidence of atrial thrombosis and rupture, with hemopericardium and hemothorax. 190

# Spontaneous Rupture of the Left Atrium in Dogs

Two autopsy series have reported a total of 41 cases of left atrial rupture in dogs. 324,325 In one series, 11 cases were found in 4033 canine necropsies.325 In the other report, 30 cases were detected over a 5-year period.324 The lesion was consistently found in old dogs, with males predominating. Dachshunds and cocker spaniels were the most frequently affected breeds. All affected dogs had extensive endocardiosis (noninflammatory valvular thickening by fibrous and myxomatous tissue) of the mitral valve, and most cases also involved ruptured chordae tendineae. At necropsy, three types of lesions were observed. In the first type, seen in 17 of 30 affected dogs, nonperforating left atrial endocardial or endomyocardial splits were present and were often apparent by an elongated zone of subepicardial hemorrhage before the atrium was opened. In 2 of these dogs, atrial thrombi were attached to splits. In the second type of lesion (9 of 30 dogs), perforations of the lateral wall were associated with hemopericardium. In the third type (4 of 30 dogs), the atrial septum had perforated, which resulted in acquired atrial septal defects.

The pathogenesis of atrial rupture in these dogs is not certain. Consistent concurrent lesions were 1) valvular endocardiosis, often with mitral regurgitation and "jet lesions" of the atrial endocardium, 2) ruptured chordae tendineae and 3) intimal thickening of intramural coronary arteries. The event initiating atrial rupture may be rupture of a chorda tendinea. Buchanan<sup>324</sup> has suggested that genetically influenced degeneration of collagen may be involved in the development of the atrial lesion.

# Myocardial Fibrosis in Aged Rats

Myocardial fibrosis is the most common cardiac disease of rats. <sup>1,271,326-329</sup> The lesion is age-related; it is seen initially at approximately 13 months of age. Males are somewhat more susceptible than females. The lesion develops earlier in males, and they have more severe involvement than do females at a given age. In several large necropsy series on aged rats, the frequency of myocardial fibrosis varied from 60% in Wistar (mean age 31 months) and inbred albino rats (mean age 24 months) to 90% in Wistar and BN/Bi rats (mean age greater than 37 months). <sup>271,326,329</sup>

Clinical evidence of cardiac disease has not been reported in rats with myocardial fibrosis. At necropsy, the lesions usually are not detected grossly, but in cases with severe lesions, areas of pallor may be scattered in the left ventricular myocardium. Microscopically, the

lesions are concentrated in the left ventricular papillary muscles, the left ventricular free wall, and the ventricular septum. The fibrotic areas often are detected initially at either the base or the apex of the left ventricle. The inner third of the left ventricular free wall is selectively affected. The lesions may be focal or disseminated and appear as prominent interstitial fibrosis with atrophy and degeneration of adjacent myocytes. Scattered lesions of myocardial necrosis and mineralization may be seen and probably represent early alterations that would be expected to progress to myocardial fibrosis. 328

The pathogenesis of myocardial fibrosis in aged rats is unclear. It has been proposed that the lesion is secondary to chronic renal disease or coronary arteriosclerosis, lesions that are also found frequently in aged rats.<sup>328,329</sup> However, myocardial fibrosis may be present in the absence of these two lesions.

#### Myocardial Degeneration and Fibrosis in Aged Horses

In several studies of hearts from horses, which either had been normal clinically or had had arrhythmias, myocardial fibrosis was observed at a frequency varying from 15% to 80%. 330-335 In a clinical study of 2477 horses, 63 (2.5%) were found to have atrial fibrillation. 334 Necropsy of 45 of the animals with atrial fibrillation revealed gross atrial lesions of patchy or diffuse fibrosis and dilatation in 80% of the hearts. In a large study of 2076 healthy horses, ponies, and donkeys, 14.3% had focal myocardial fibrosis.330 Most reports of myocardial fibrosis in equine hearts have described the affected hearts to have concurrent lesions of arteriosclerosis in the intramyocardial arteries. 330,333,335,336 In general, the vascular lesions and myocardial scarring were present more frequently in horses with advancing age. Rarely, atrial rupture has occurred in horses with severe atrial damage. 337,338

Grossly, the areas of myocardial fibrosis are usually apparent as pale, depressed streaks or foci on the epicardial surface. The lesions tend to be most frequent toward the base of the ventricle. Microscopically, the affected areas have central myocyte loss with replacement fibrosis, and adjacent myocytes have degenerative alterations such as sarcoplasmic vacuolation and myocytolysis. 330, 333-339 The pathogenesis of the myocardial lesions remains unclear but may be due to focal ischemic injury associated with intramyocardial vascular lesions like those that occur in dogs. 340 Another proposed mechanism attributes the myocardial lesions to microembolization from Strongylus vulgaris-induced lesions of endarteritis of the proximal aorta. 330

# Basophilic Degeneration of Myocardium

Basophilic degeneration of cardiac muscle cells was described as a frequent finding in the atria and ventricles of horses with atrial fibrillation or with chronic myocardial disease. <sup>5,335</sup> This lesion is occasionally present in the myocardium of dogs with chronic mitral endocardiosis and myocardial hypertrophy. <sup>5</sup> Affected cells have a mass of perinuclear basophilic material that gives a positive reaction with the periodic acid–Schiff (PAS) stain.

No ultrastructural studies of this material have been reported in animals; however, it appears histologically similar to the basophilic, finely fibrillar carbohydrate material that has been described as a nonspecific finding in the hearts of elderly humans. 341,342 Similar fibrils of basophilic, PAS-positive material also have been found in human myocardium in the Lafora type of myoclonic epilepsy (Lafora's disease, in which the metabolic defect is unknown), in Type IV glycogen storage disease (branching enzyme deficiency), and in phosphofructokinase deficiency. 342-344 Lafora's disease has been described in dogs, 345 but myocardial alterations were not reported in these animals. Type IV glycogen storage disease and phosphofructokinase deficiency have not been described in animals.

# Myocardial Diseases of Toxic Etiology

In this large group of diseases various biochemical mechanisms elicit morphologic evidence of cardiotoxicity as degeneration (myofibrillar lysis, vacuolar degeneration, fatty degeneration, lipofuscin deposition) and contraction band necrosis with or without mineralization. Many of these diseases have been utilized as models for studies of myocardial injury. Similar human diseases of toxic origin exist for many of these examples, including toxicity by cobalt, catecholamines, antihypertensives, antineoplastic agents, vitamin D, ethanol, uremia, and various infrequently used drugs. The cardiotoxic properties of many of these compounds were recognized in animals during drug safety studies. It is necessary to emphasize that a number of these cardiotoxicities have emerged as important naturally occurring diseases in animals including toxicities by ionophores, antineoplastic agents, furazolidone, poisonous plants, and vitamin D.

### Toxicity of Metallic Salts

Numerous metallic compounds, including salts of lithium, cadmium, nickel, barium, lanthanum, man-

ganese, vanadium, lead, and cobalt, are known to have cardiotoxic properties.<sup>346</sup> However, detailed structural studies of the changes induced by these compounds have been made only with respect to lead and cobalt.

#### Lead Cardiotoxicity

The cardiotoxicity induced by intake of excessive amounts of lead has received relatively little attention, although it is of biochemical interest because this metal interferes with certain actions of calcium.347 Moore et al348 observed various minor mitochondrial changes in rats given 1 mg lead per liter of drinking water for 1 year. In rats given 1% lead acetate in the drinking water for 6 weeks, Asokan349 observed myofibrillar fragmentation, intracellular edema, dilatation of sarcoplasmic reticulum, and twofold to threefold swelling of mitochondria with deformed, loosely packed cristae. The animals showing these changes had plasma lead levels of 112  $\pm$  5 µg/100 ml, which were considered comparable to those in mild, clinical lead poisoning. In mice, Khan et al350 found a correlation between blood lead levels and cardiac ultrastructural changes. No changes were detected in animals with blood levels <20 μg/100 ml. Animals having levels >20 µg/100 ml showed clumping of nuclear chromatin and nucleolar disorganization. Those having levels >40 µg/100 ml also had sarcotubular dilatation and mitochondrial changes consisting of mitochondrial enlargement, disarray of the crista, and an increase in intramitochondrial matrix. Animals with lead levels >60 µg/100 ml also had focal myofibrillar degeneration, focal areas of separation of the apposed membranes of the intercalated disks, and appearance of increased numbers of lysosomelike cytoplasmic dense bodies.

#### Cobalt Cardiotoxicity

"Beer-drinkers' cardiomyopathy," characterized by acute cardiac failure with myopericarditis and lactic acidosis, occurred in human patients in Canada, the United States, and Belgium in the 1960s, when cobalt salts were added to some beers to improve the quality of the foam.351-353 Cobalt cardiotoxicity has been induced experimentally in rats, rabbits, dogs, and guinea pigs, 354-362 but with the use of much larger doses of cobalt than those ingested by patients in whom beerdrinkers' cardiomyopathy developed. Animal experiments led to the conclusion that coexisting protein deficiency played an important role in the pathogenesis of the cardiomyopathy observed in humans, by increasing absorption of cobalt from the gastrointestinal tract.360 In an effort to develop a large animal model for cobalt cardiotoxicity, we administered cobalt sulfate, in doses of 125 mg/kg of body weight daily for 3 days, to weanling conventional pigs. 363 Surviving pigs were euthanatized 2 days later. The pigs showed anorexia, lethargy, vomiting, and diarrhea; and 6 of 20 treated pigs died. Serum activities of creatine phosphokinase and aspartate aminotransferase were markedly increased after administration of cobalt.

At necropsy, the affected pigs had mild to moderate hydropericardium and pale atria (Figure 28). Microscopically, the atria showed diffuse myocardial necrosis and calcification. The affected fibers showed necrosis with contraction bands and basophilic granular sarcoplasm from mitochondrial calcification. Within 2-3 days after necrosis, numerous macrophages had invaded the necrotic cells and the adjacent interstitium. The interstitium also showed edema and fibroblastic proliferation.

Ultrastructurally, cardiac muscle cells with mild injury had loss of glycogen granules, dilated elements of sarcoplasmic reticulum, and focal myofibrillar lysis. Myocytes with severe damage had necrosis, with contraction bands, pyknotic nuclei, damaged mitochondria, and ruptured plasma membranes (Figure 29). The damaged mitochondria showed swelling, striking accumulations of dense granular deposits containing large amounts of calcium and phosphorus, and disrupted membranes (Figure 30). The interstitium showed edema,

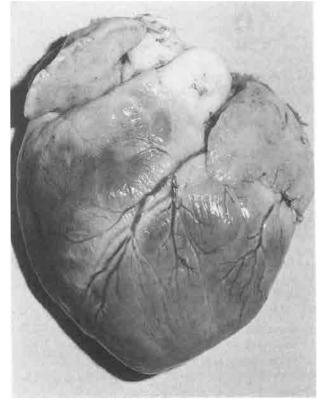

Figure 28—Cobalt cardiotoxicity, Ptg. Extensive necrosis of the atrial myocardium is evident by pallor of both atria.

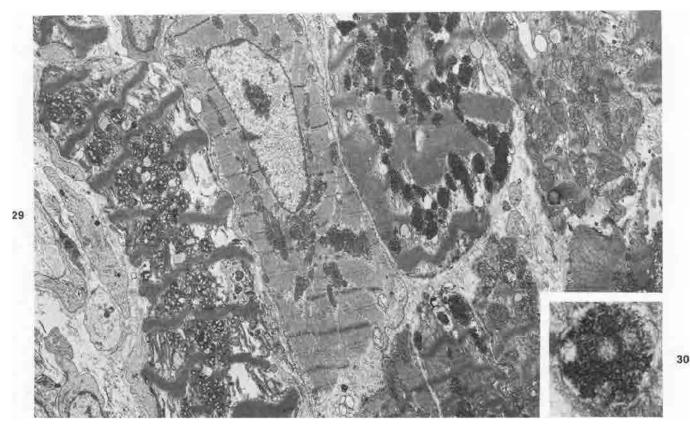

Figure 29 — Cobalt cardiotoxicity. Pig. Necrotic myocytes in atria have dense transverse hypercontraction bands and either dense granular calcified mitochondria or swollen mitochondria. (×6000) Figure 30—Cobalt cardiotoxicity. Pig. Calcified mitochondrion has dense granular matrical deposits and scattered lucent foci. (×50,000)

deposits of serum protein, occasional strands of fibrin, invading macrophages, and activated fibroblasts.

In this pig model of cobalt cardiotoxicity, the severity of the cardiac disease was markedly decreased in animals given selenium-vitamin E by injection 24 hours before cobalt administration. Pigs with inherited stress susceptibility had more severe cobalt-induced cardiac damage than did animals without this trait.

In the dog model, lesions of a dilated cardiomyopathy were produced by intravenous infusions of cobalt with or without feeding of a protein- and thiamine-deficient diet. <sup>361,364,365</sup> The myocardium was pale grossly, and myocyte degeneration and necrosis were scattered in both the ventricles and the atria.

The biochemical lesion in cobalt cardiotoxicity was demonstrated to involve blocking of the oxidation of  $\alpha$ -ketoglutarate and pyruvate by complexes formed between cobalt and the sulfhydryl groups of  $\alpha$ -lipoic acid. Thus, myocardial energy metabolism is compromised as in thiamine deficiency. Cobalt cardiotoxicity was potentiated in rats by increasing age, thiamine deficiency, protein deficiency, thyroidectomy, and preexisting cardiac disease (see Ferrans et al for review).  $^{352}$ 

#### Catecholamine Cardiotoxicity

Several recent reviews have summarized the voluminous literature on the cardiotoxicity of catecholamines.367-371 The myocardial lesions produced by endogenous and synthetic catecholamines have generally similar features. Most animal studies have utilized isoproterenol, but reports on epinephrine, norepinephrine, salbutamol, terbutaline and ephedrine are also numerous. Most pathologic studies have been done in rats, rabbits, and dogs. 371-381 In these species, the typical lesions are multifocal myocardial necroses with concentration of the damage in the left ventricular subendocardium and papillary muscles (Figures 31 and 32). Histologically and ultrastructurally, the damage is characterized by necrosis with contraction bands, with subsequent macrophagic invasion and fibrosis (Figure 32). Endocardial fibrous thickening and left ventricular aneurysms develop when the lesions are very extensive, as in the case of isoproterenol-induced necrosis in rats.371 Catecholamine-induced cardiac lesions have also been described in poikilotherms.362

Catecholamine cardiotoxicity was induced in swine

124 VAN VLEET AND FERRANS AP • July 1986

by administration of large doses of isoproterenol (125 mg/kg) intraperitoneally to weanling pigs. <sup>363</sup> Dyspnea, vomiting, ataxia, anorexia, and lethargy developed; and the pigs were reluctant to rise for 6-8 hours after treatment. Cutaneous alterations were evident as piloerection and patchy erythema. Moderate increases in serum creatine phosphokinase and aspartate aminotransferase activity were present. Twelve of 20 pigs died within 5 days of treatment.

At necropsy, the cardiac lesions included hydropericardium; scattered pale areas of myocardial necrosis, especially in the left ventricular papillary muscles; and focal left ventricular endocardial hemorrhages (Figure 31). Microscopically, hyaline necrosis was frequent in left ventricular subendocardial myocardium and was only occasionally present in atrial myocardium. Some necrotic myocytes had mineralized deposits. At 4–5 days after isoproterenol injection, the necrotic areas were evident as empty sarcolemmal tubes invaded by numerous macrophages and surrounded by proliferating fibroblasts. The severity of this cardiotoxicity was not affected by pretreatment with selenium-vitamin E but was increased in stress-susceptible pigs. 363

Numerous studies have been done for evaluation of procedures used to modify isoproterenol cardiotoxicity.367-388 Cardiac damage is potentiated by cold exposure, long-term isolation, administration of corticosteriods or thyroxine, diets high in fat and carbohydrates, and using obese animals. Protection against isoproterenol cardiotoxicity has been demonstrated with induction of hypocalcemia384 and administration of propranolol and other β-adrenergic receptor blockers, verapamil, ribose, and adenosine.369 Also, resistance to induction of myocardial necrosis with further doses of isoproterenol occurs in animals after production of an initial focus of myocardial damage. 367, 390, 391 Decreased severity of isoproterenol cardiotoxicity was seen in rats in which body weight was reduced by limiting food intake, 383 in rats fed normal diets after malnutrition for the first 7 weeks of life, and in exercised rats. 386,392 Recent studies have shown that the cardiotoxicity of isoproterenol is considerably reduced, compared with that in normal animals, in rats made diabetic by administration of streptozotocin393 and in mice with alloxan-induced or with genetically transmitted diabetes mellitus.394 In mice, treatment with insulin was shown

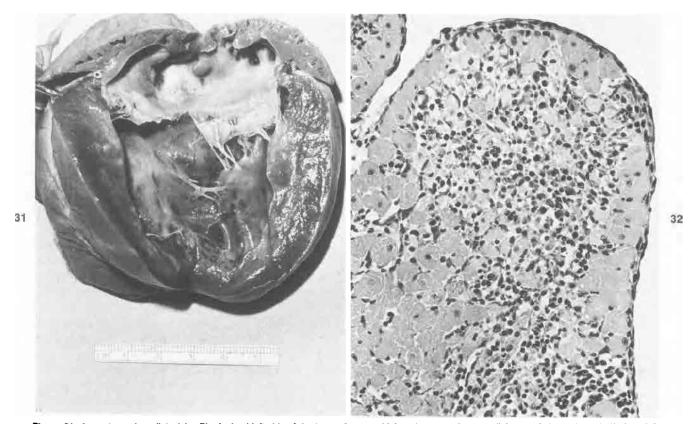

Figure 31—Isoproterenol cardiotoxicity. Pig. Incised left side of the heart shows multiple pale areas of myocardial necrosis in the inner half of the left ventricular wall.

Figure 32—Isoproterenol cardiotoxicity. Rat. Area of necrosis in the left ventricular subendocardial myocardium is invaded by mononuclear leukocytes. (H&E, ×250)

34

to correct the diabetes and to restore the sensitivity to the cardiotoxic effects of isoproterenol.

Other recent studies have suggested that free radical injury may be one of the factors mediating isoproterenol cardiotoxicity.<sup>395,396</sup> Vitamin E-deficient rats had increased susceptibility to isoproterenol-induced myocardial damage; and animals pretreated with vitamin E, an antioxidant, or Zn, a membrane-stabilizing agent, also showed evidence of protection.<sup>396</sup>

## Histamine Cardiotoxicity

In rabbits given histamine multifocal myocardial necrosis developed, with concentration of the lesions in the right ventricle, ventricular septum, and papillary muscles. <sup>397,398</sup> Microscopically, the lesions showed edema and hemorrhage and necrosis with contraction bands. During resolution, a mixed population of inflammatory cells was present, and late lesions showed stromal collapse and fibrosis. The myocardial lesions were not prevented by adrenergic blockade, which suggests that the damage was caused directly by histamine and was not mediated by catecholamines.

# Cardiotoxicity of Minoxidil and Other Vasodilating Antihypertensives

Minoxidil is a vasodilating antihypertensive drug that is useful in human patients with refractory hypertension. In animal safety testing it was demonstrated that minoxidil produced hemorrhagic right atrial lesions in dogs given doses as low as 1 mg/kg. <sup>399-402</sup> Minoxidil can also produce left ventricular papillary muscle necroses and superficial endocardial and epicardial hemorrhages in various regions of the heart. The hemorrhagic atrial lesions were associated with fibrinoid necrosis of arterioles, focal myocyte damage, and epicardial inflammation; they progressed to eventual fibrosis. Protection against minoxidil-induced lesions in dogs was provided by pretreatment for several days with furosemide, but not with propranolol or hydrochlorothiazide. <sup>400</sup> The mechanism of this protection is unknown.

In miniature swine, administration of minoxidil, 10 mg/kg/day for 2 days, produced tachycardia and hypotension.<sup>403</sup> At necropsy, 24 hours after minoxidil treatment, the cardiac lesions were diffuse left atrial epicardial hemorrhage and focal pale areas of myocar-

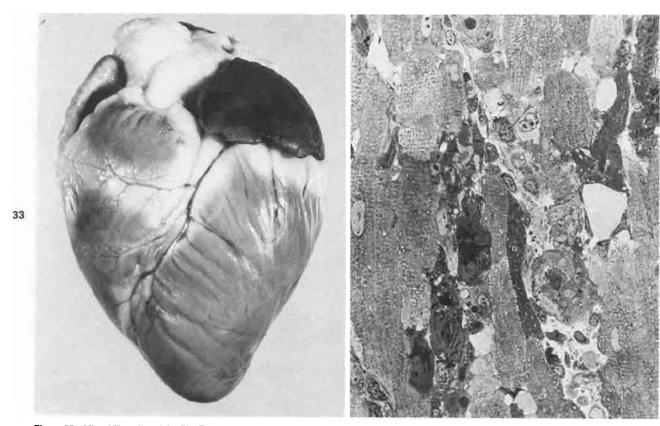

Figure 33 — Minoxidii cardiotoxicity. Pig. The left atrium has diffuse hemorrhage. Figure 34 — Minoxidii cardiotoxicity. Pig. Scattered dark necrotic myocytes are present in the left atrium. Endothelial thickening is present in an arteriole (center). (Plastic-embedded section 1 µ thick, alkaline toluidine blue, ×700)

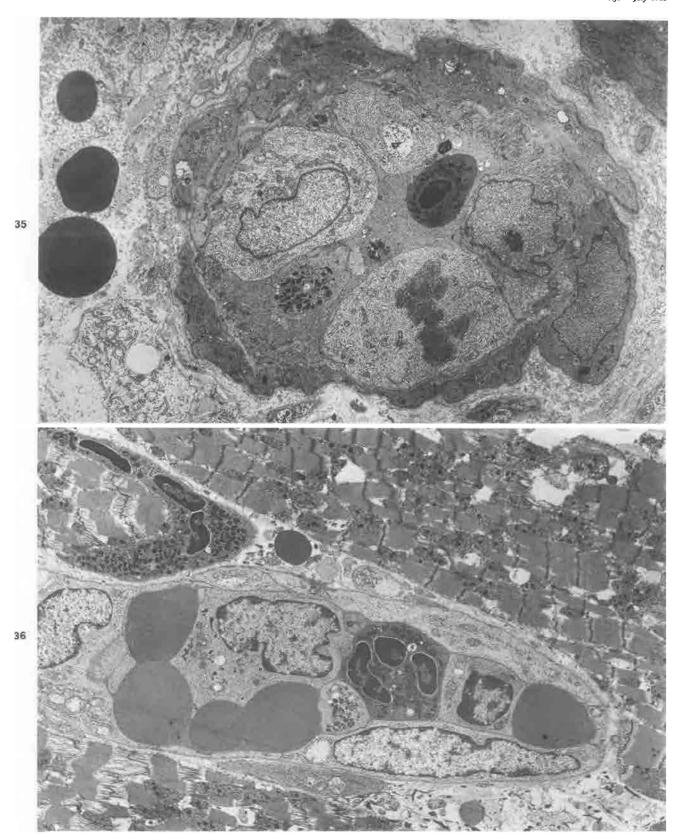

Figure 35 — Minoxidil cardiotoxicity. Pig. Damaged arteriole in the left atrial epicardium has endothelial swelling, an endothelial cell in mitosis, and several leukocytes in the lumen. The surrounding interstitium has hemorrhage and edema. (x4000) Figure 36 — Minoxidil cardiotoxicity. Pig. Myocytes with coagulation necrosis surround a cepillary occluded by leukocytes and erythrocytes in the left ventricular pepillary muscle. Lysis of I bands is extensive, and mitochondria contain flocculent densities. (x5000)

dial necrosis in the left ventricular papillary muscles (Figure 33).

Microscopic and ultrastructural study of the porcine cardiac lesions revealed vascular damage in the hemorrhagic left atria. Arterioles were selectively injured and showed endothelial swelling with prominent transmural and perivascular accumulations of leukocytes, fibrin deposits, and edema fluid (Figures 34 and 35). Thrombosis and endothelial necrosis were not present in damaged arterioles. The interstitium was edematous and had activated fibroblasts. In necrotic areas of left ventricular papillary muscles, myocytes had necrosis with contraction bands. The necrotic cells had pyknotic nuclei, mitochondrial matrical densities, and accumulations of sarcoplasmic lipid droplets (Figures 36 and 37). These studies demonstrate that the pig offers a suitable model for producing minoxidil cardiotoxicity and that the regional distributions of the cardiac lesions caused by this agent in the dog and in the pig are different. 404

Other vasodilating antihypertensive drugs, such as hydralazine, diazoxide, and SK&F 24260, produce left ventricular lesions similar to those produced by minoxidil. 367,368,405,406 However, these agents are not known to produce atrial hemorrhagic lesions such as those in-

duced by minoxidil and theobromine. 407 The left ventricular papillary muscle lesions are thought to result from a decrease in vascular perfusion.

#### Methylxanthine Cardiotoxicity

Cardiotoxicity has been demonstrated for the methylxanthine compounds theobromine, theophylline, and caffeine. Long-term theobromine administration produced a distinctive lesion in the right atrium of dogs. 407 The affected atria developed hemorrhage, myocardial necrosis, and residual fibrosis. Grossly, the atria were red. Arteries and arterioles in the right atrium had medial hyperplasia and perivascular fibrosis and inflammatory cell infiltration. Similar hemorrhagic lesions were present in both atria in pigs with acute theobromine toxicity (Figure 38) (Herman et al, unpublished data).

Acute theophylline and caffeine toxicity in rats caused extensive myocardial necrosis. 406,409 Lesions were concentrated in the left ventricular subendocardium and were similar to those produced by isoproterenol cardiotoxicity. In pigs, theophylline toxicity induced prominent endocardial hemorrhage (Figure 39).

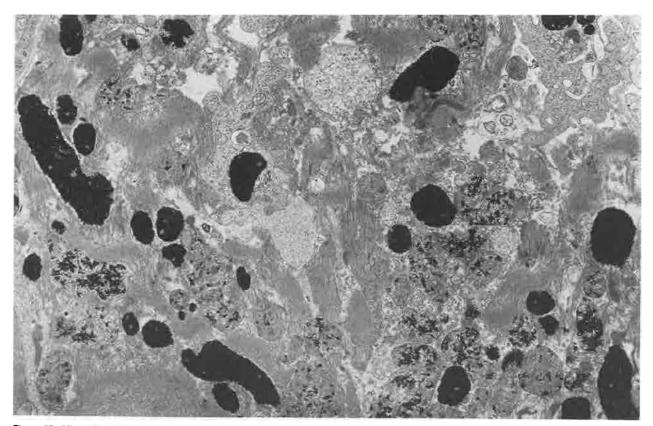

Figure 37—Minoxidil cardiotoxicity. Pig. Necrotic myocyte in the left ventricular papillary muscle has dense calcified mitochondria, clumps of disrupted contractile material, and multiple cytoplasmic processes of an invaded macrophage. (x12,000)

128 VAN VLEET AND FERRANS AJP • July 1986

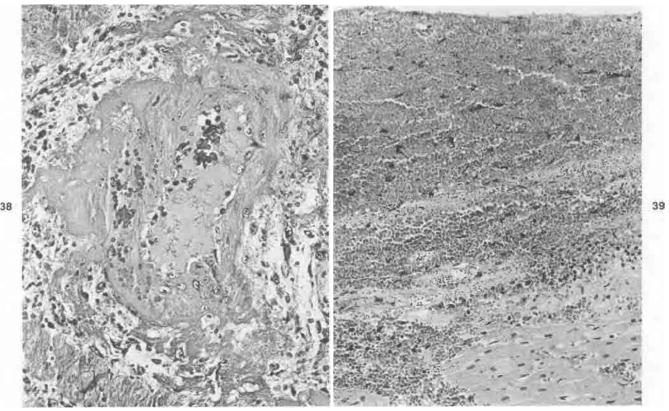

Figure 38—Theobromine cardiotoxicity. Pig. Fibrinoid necrosis and hemorrhage in the wall of an artery in the left atrial epicardium. (H& E, ×160)

Figure 38—Theophylline cardiotoxicity. Pig. Extensive endocardial hemorrhage is present in the left ventricle. (H&E, ×100)

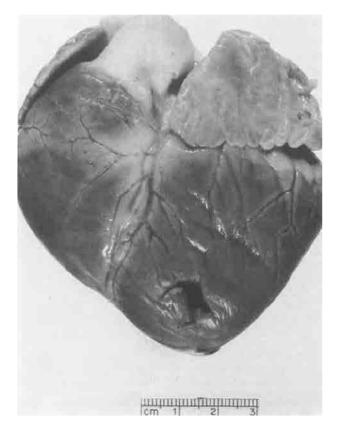

# Cardiotoxicity of Monensin and Other Ionophores

Monensin, a Na\*-selective carboxylic ionophore, is used extensively in veterinary medicine as a coccidiostat for poultry and as a growth-promoting agent for cattle. Reports of toxicosis in horses, cattle, sheep, pigs, dogs, and poultry have emphasized the occurrence of necrosis of skeletal and cardiac muscle. 410-447 Because few studies have been made of monensin toxicosis in pigs, we experimentally induced this toxicosis in weanling swine and characterized its clinical and pathologic features.440-442 The severity of clinical signs of toxicosis was dose-related. These signs occurred in pigs given 20, 30, 40, or 50 mg/kg of monensin orally and included dyspnea, lethargy, anorexia, ataxia, muscular weakness, myoglobinuria, and death. Serum activities of creatine phosphokinase and aspartate aminotransferase were increased.

At necropsy, the skeletal muscles had consistent lesions of pallor from myonecrosis. Less frequently, cardiac damage was apparent as pallor of the left atrium (Figure 40). Some pigs died within 24 hours and had generalized myocardial mottling. Histologic and ultra-

Figure 40 — Monensin cardiotoxicity. Pig. Left atrium appears pale, indicating myocardial necrosis.

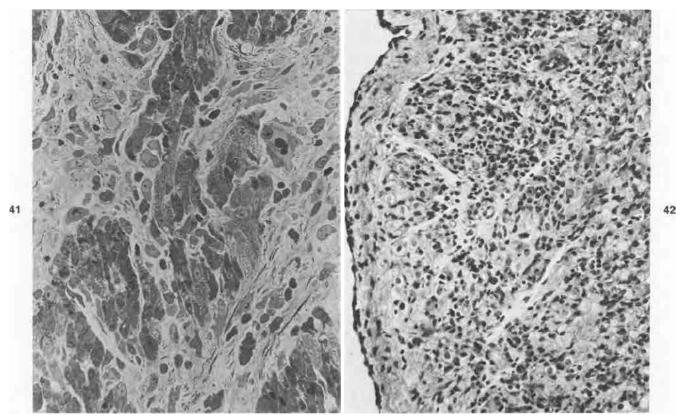

Figure 41 – Monensin cardiotoxicity. Pig. Left atrium contains numerous dense necrotic myocytes with contraction bands at 1 day after monensin administration. (Plastic-embedded section 1 μ thick, alkaline toluidine blue, ×400) Figure 42 – Monensin cardiotoxicity. Pig. Atrium has extensive infiltration of mononuclear leukocytes into an area of myocardial necrosis. (H&E, ×250)

structural study of the left atrial lesions demonstrated myocytes with contraction band necrosis (Figures 41-44). By Day 2 after monensin administration, numerous macrophages had invaded the necrotic myocytes and had engulfed sarcoplasmic debris. On Day 16 after treatment, the areas of necrosis of left atrial myocardium showed lysis of myocytes and persistent tubes of myocyte external lamina within supporting stromal tissue. Myocytes with sublethal injury had mitochondrial alterations, focal myofibrillar lysis, and sarcoplasmic vacuolation. Administration of selenium-vitamin E, 24 hours prior to monensin, provided protection against the development of necrosis of skeletal and cardiac muscle.

Our studies of monensin toxicosis in cattle 439,443 have shown that initial signs of intoxication were anorexia, diarrhea, and lethargy. Cardiac and skeletal muscle damage was reflected by marked elevations of serum aspartate aminotransferase and creatine phosphokinase activities. One of 12 calves given monensin at 40 mg/kg died 7 days later from acute congestive heart failure. At necropsy, the myocardial lesions were disseminated pale yellowish brown areas of necrosis in the ventricles

(Figure 45). Microscopic and ultrastructural study showed early sarcoplasmic vacuolation from lipid droplet accumulation and mitochondrial swelling (Figure 46). Numerous myelin figures were present by Day 4. Myocyte necrosis was present at 4 days after monensin administration. Necrotic fibers had disrupted contractile material and contraction bands (Figures 47-49). Macrophages invaded areas of necrosis and engulfed fragments of sarcoplasmic debris.

Cardiotoxicity has also been demonstrated for other ionophores including lasalocid in horses and cattle, 448,449 A204 in rats, 450 and salinomycin and narasin in turkeys. 451,452

## Doxorubicin and Daunorubicin Cardiotoxicity

Doxorubicin (Adriamycin; Adria Laboratories, Inc., Columbus, Ohio) is an antineoplastic compound that is used widely in human patients. However, a significant complication of long-term therapy with this agent, and with daunorubicin, a closely related compound, is the development of a dose-related chronic cardiotoxicity characterized by congestive heart failure. Suitable ani-

130 VAN VLEET AND FERRANS AJP • July 1986

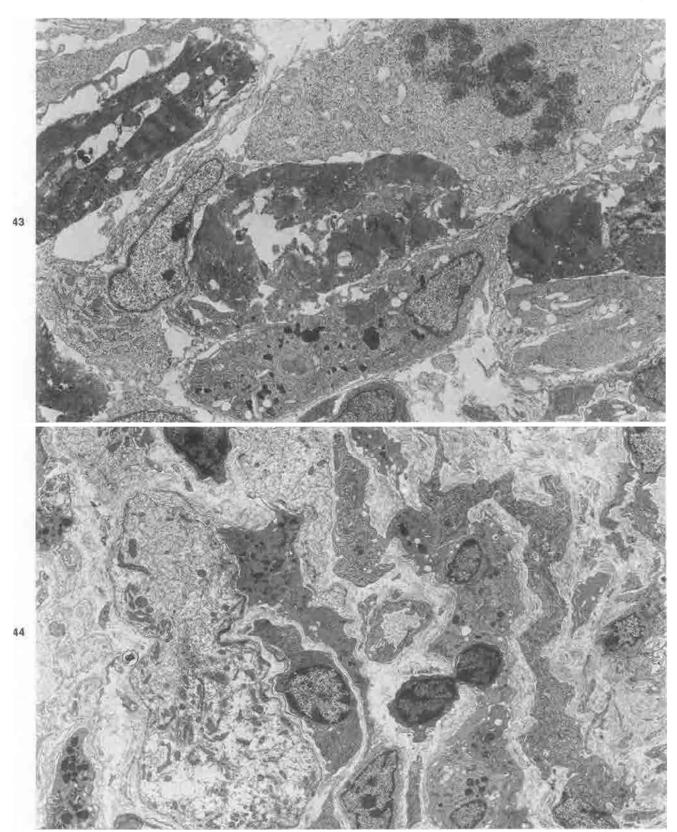

Figure 43—Monensin cardiotoxicity. Pig. Dense necrotic left atrial myocytes are invaded by macrophages at 2 days after monensin administration. (×6000) Figure 44—Monensin cardiotoxicity. Pig. Left atrial myocardium at 4 days after monensin administration has several myocytes at the right with extensive myofibrillar lysis. Macrophages lie within the external lamina of necrotic myocytes. (×4500)

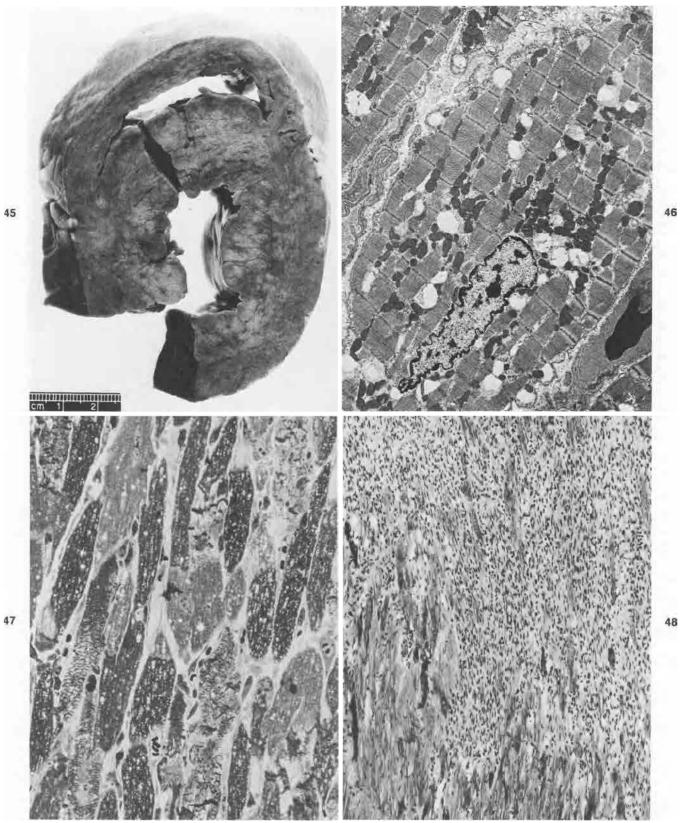

Figure 45—Monensin cardiotoxicity. Cow. Disseminated pale areas of myocardial necrosis are present in this transverse slice of the ventricles from a calf given monensin 4 days previously. Figure 46—Monensin cardiotoxicity. Cow. Left ventricular myocytes have moderate sarcoplasmic vacuolation at 2 days after monensin administration. (x-600) Figure 47—Monensin cardiotoxicity. Cow. Numerous dark necrotic myocytes are present in the left ventricle. Affected fibers have sarcoplasmic vacuolation and transverse hypercontraction bands. (Plastic-embedded section 1 µ thick, alkaline blue, x-500) Figure 48—Monensin cardiotoxicity. Cow. Area of resolving myocardial necrosis in ventricular septum has prominent fibroblastic stroma with a few scattered dark necrotic myocytes in an adjacent area of myocardium. (Phosphotungstic acid hematoxylin, x-150)

132 VAN VLEET AND FERRANS AJP • July 1986

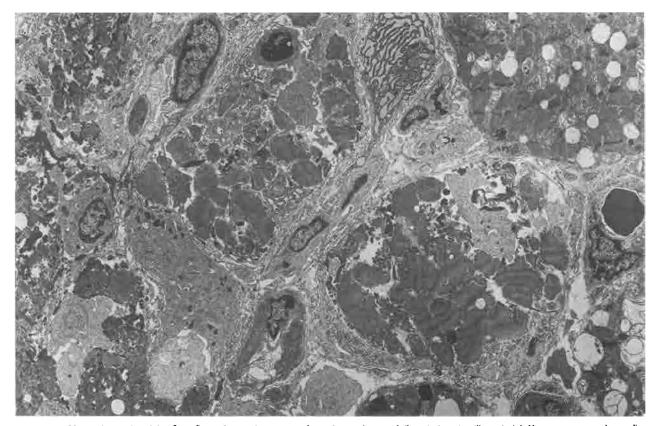

Figure 49 – Monensin cardiotoxicity. Cow. Several necrotic myocytes have dense clumps of disrupted contractile material. Numerous macrophages lie in the interstitium and invade necrotic myocytes. Myocytes at left have prominent sarcoplasmic vacuolation. (×4500)

mal models of chronic doxorubicin-induced cardiotoxicity are used for studying the prevention and management of this complication. Studies in the mouse, rat, rabbit, dog, and monkey have revealed development of chronic cardiotoxicity similar to that seen in human patients with prolonged administration of doxorubicin.453-473 The dog has been shown in a number of studies454-457 to provide an excellent model for studies of chronic doxorubicin cardiotoxicity. Characteristic myocardial lesions have been consistently produced in dogs by weekly doses of 1 mg/kg for 15 or 20 weeks or with administration of 1.75 mg/kg every 3 weeks for 7 doses. In rodents, chronic administration of doxorubicin produces not only cardiotoxicity but also renal toxicity and a nephrotic syndrome. 470,471 Spontaneously hypertensive rats (SHRs) are much more sensitive than Kyoto-Wistar rats to the cardiotoxic effects of doxorubicin.458

In our initial studies in pigs, we observed that conventional pigs were susceptible to damage to the alimentary tract and myeloid and lymphoid tissue if large doses of doxorubicin were given. 459 However, pigs given 0.64, 1.0, or 1.6 mg/kg once a week or 1.6 or 2.4 mg/kg every 3 weeks (mean cumulative dose, 520 mg/sqm) had

prolonged survival and frequently developed subacute or chronic doxorubicin cardiotoxicity. Miniature pigs given doxorubicin, 2.4 mg/kg every 3 weeks for six doses (cumulative dose, 475 mg/sqm), developed consistent lesions of cardiomyopathy with good survival. 455,460

Gross lesions of cardiotoxicity in pigs, rabbits, and dogs were hydropericardium, hydrothorax, and ascites. In occasional pigs, fibrinous pericarditis was present. The myocardium was pale, and the hearts were dilated when compared with control hearts (Figures 50 and 51); however, many animals had no gross evidence of cardiotoxicity at necropsy. The microscopic and ultrastructural alterations in the myocardium of pigs, rabbits, and dogs with chronic doxorubicin cardiotoxicity were similar to those in humans and in other species of animals. 453,457,461-473

The three major lesions observed in myocytes were 1) sarcoplasmic vacuolization, 2) myocytolysis, and 3) hyaline necrosis (Figures 52–56). The distinctive vacuolar lesions resulted from distention of elements of the sarcoplasmic reticulum and the T-tubules. In mildly affected myocytes, the vacuoles varied from 0.1 to 1  $\mu$  in diameter, but in severely affected cells the vacuoles were 1–5  $\mu$  in diameter. Myocytolysis was present in

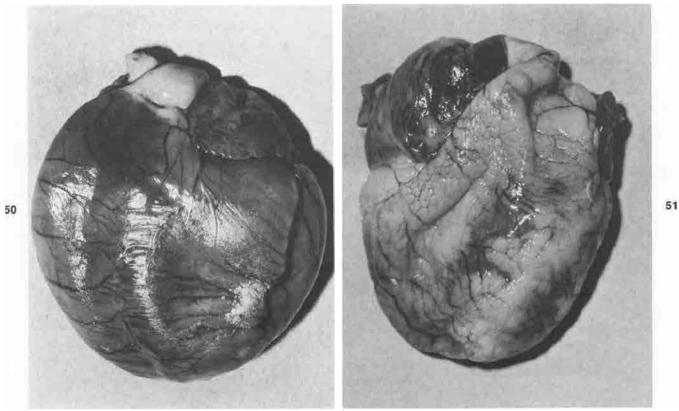

Figure 50—Chronic dexorubicin cardiotexicity. Rabbit. The heart has marked biventricular dilatation, diffuse pallor, and depleted epicardial fat deposits.

Figure 51—Heart of a control rabbit has abundant epicardial fat deposits and normal shape.

damaged myocytes either with or without sarcoplasmic vacuolization. Thick myofilaments were preferentially lysed, and irregular clumps of Z-band material were present. Accumulation of glycogen granules and elements of sarcoplasmic reticulum occurred in some fibers undergoing myofibrillar lysis. Affected myocytes also had mitochondrial alterations, consisting of swelling and disruption of membranes, and scattered accumulations of residual bodies. Occasional myocytes showed hyaline necrosis with dense masses of disrupted contractile elements, pyknotic nuclei, and macrophagic invasion. The interstitium showed edema, activated fibroblasts, and a few invading macrophages. Vacuolar degeneration and myocytolysis also were present in Purkinje fibers.

Rabbits, dogs, and pigs have been utilized to evaluate the ability of various compounds such as ICRF-187, vitamin E, selenium, N-acetyl cysteine, and thyroxine and lysosomal encapsulation to ameliorate the chronic cardiac lesions. 454-457,460,474-479 These studies have further established these species as suitable animal models for studies of the cardiotoxicity produced

Figure 52—Chronic doxorubicin cardiotoxicity. Rabbit. Prominent sarcoplasmic vacuolation is present in the left ventricular myocardium. (Plastic-embedded section 1 µ thick, alkaline toluidine blue, ×350)



134 VAN VLEET AND FERRANS

AJP • July 1986

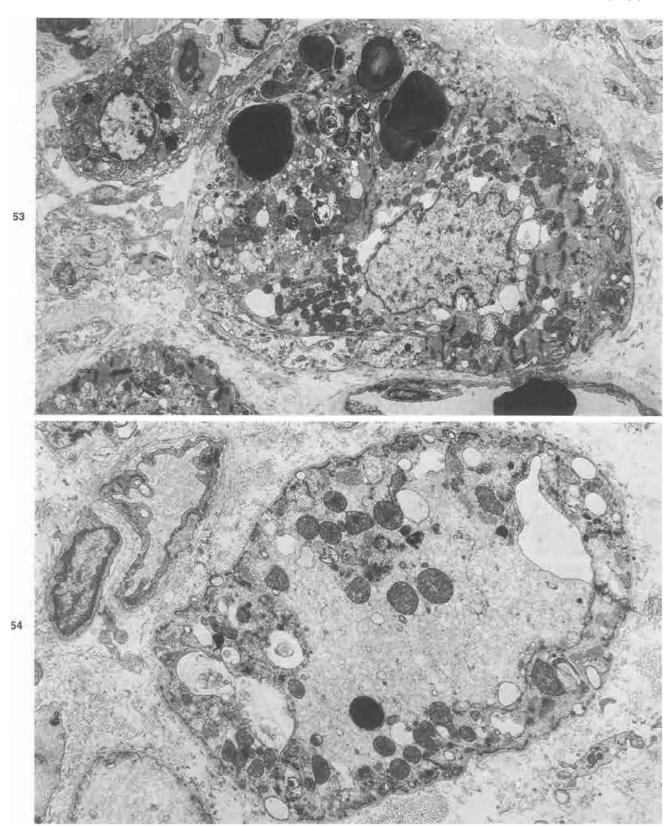

Figure 53—Chronic doxorubicin cardiotoxicity. Rabbit. Affected myocytes have myofibrillar lysis, sarcoplasmic vacuolation from distention of elements of sarcoplasmic reticulum, and several dense myelin figures. The interstitium is edematous. (×4500)

Figure 54—Chronic doxorubicin cardiotoxicity. Rabbit. Myofibrillar lysis is severe, and the interstitium is edematous. (×10,000)

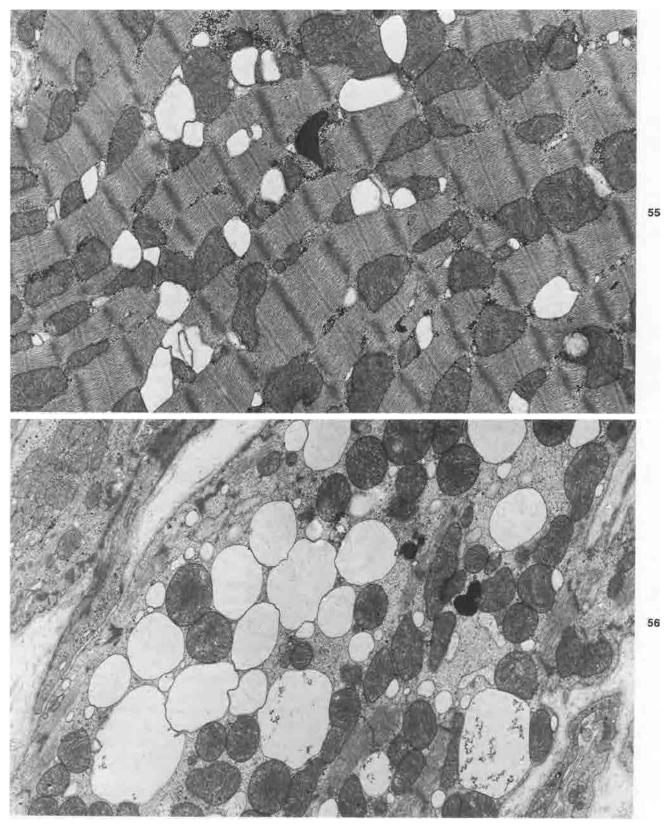

Figure 55—Chronic doxorubicin cardiotoxicity. Dog. Mild vacuolation of a left ventricular myocyte has resulted from distention of elements of sarcoplasmic reticulum. (×18,000) Figure 56—Chronic doxorubicin cardiotoxicity. Dog. Marked myofibrillar lysis and sarcoplasmic vacuolation is present in left ventricular myocytes. (×15,000)

by doxorubicin and by other compounds of the anthracycline family.

# Cardiotoxicity of Other Antineoplastic Agents

In addition to anthracyclines, other antineoplastic agents are capable of producing myocardial dysfunction and/or anatomic lesions. Among these drugs are mitoxanthrone, cyclophosphamide, 5-fluorouracil, vincristine, and amsacrine (m-AMSA).

### Mitoxanthrone

Mitoxanthrone is a synthetic anthraquinone that shares some of the biochemical effects of doxorubicin on nucleic acids. Chronic administration of mitoxanthrone to mice<sup>480</sup> and monkeys<sup>481</sup> produced myocardial alterations similar in type and severity to those induced by doxorubicin. Affected myocytes showed degeneration and sarcoplasmic vacuolization due to dilatation of sarcoplasmic reticulum. Similar changes were found in myocardial biopsies from human patients receiving mitoxanthrone.<sup>482,483</sup> However, previous safety studies in dogs had failed to demonstrate significant myocardial morphologic alterations from mitoxanthrone.<sup>484</sup>

Anthracenedione diacetate (NSC-287513), an analog of mitoxanthrone, was found to exert significant acute depression of cardiovascular function in dogs. When administered over 12 weeks, this agent was judged to be less toxic than doxorubicin, but it produced cardiomyopathy in 5 of 6 rabbits and renal toxicosis in 3 of 6.485

# Cyclophosphamide

Cyclophosphamide, a widely used alkylating agent, produces a syndrome of acute cardiac failure associated with myocardial edema and hemorrhage and fibrinous pericarditis when given to human patients in large doses (45 mg/kg/day for 4-6 days) in order to ablate bone marrow in preparation for bone marrow transplantation. 486-490 Similar myocardial hemorrhagic necrosis has been produced by cyclophosphamide in dogs<sup>491</sup> and monkeys.492 This toxicity is thought to be mediated by damage to endothelial cells, with transudation of the drug and its toxic metabolites into the extravascular compartment. In rhesus monkeys, cyclophosphamide and ifosfamide cause hypotension, bradycardia, cardiac depression, and histamine release. 493 Recent evidence suggests that formation of acrolein, a by-product of the metabolism of cyclophosphamide, is an important factor in the pathogenesis of these toxic effects and that they can be ameliorated by disulfiram. 494 In inbred female ACI rats, cyclophosphamide (three intraperitoneal doses of 150 mg/kg) produced a less acute syndrome of cardiotoxicity characterized by myocyte vacuolization and hypertrophy, vascular damage, marked lymphocytic infiltration, focal calcification, interstitial fibrosis, and cartilaginous metaplasia.<sup>495</sup>

#### 5-Fluorouracil

Focal myocardial necroses and associated inflammatory reaction were produced in 3-6-month-old Wistar rats by administration of large doses of 5-fluorouracil (125 mg/kg daily for 3 days). <sup>496</sup> This compound accumulates in myocardium, but to a lesser extent than in other organs, <sup>497</sup> and is an infrequent cause of cardiac complications (which consist mainly of anginal pain) in humans. <sup>498-502</sup>

### Vincristine

In 3-month-old male CBA/Kw mice, weighing 20-30 g, given 0.4 or 0.8 mg/kg/day of vincristine sulfate for 1-12 days, cardiac ultrastructural changes developed, consisting of focal mitochondrial lysis, increased amounts of autophagic vacuoles, accumulation of myelin figures, dilatation of sarcoplasmic reticulum, and widening of the intercalated disks, with separation of the apposed membranes.503 Another electronmicroscopic study showed that administration of single large doses (3 mg/kg) of vincristine or vinblastine to male 250-280-g Wistar rats produced degeneration of noradrenergic nerves (cholinergic nerves were unaffected) and a marked decrease in norepinephrine content in the atria within 24-48 hours. 504 However, the administration of vincristine to human patients only very rarely has been associated with cardiovascular dysfunction, which has consisted of manifestations suggestive of ischemic heart disease.505

# **AMSA**

AMSA (m-amsacrine, 4'-(9-acridinylamino) methanesulfon-m-anisidide), an acridine compound effective in the therapy of some refractory leukemias and lymphomas, has been shown to produce severe ventricular arrhythmias, particularly in patients with hypokalemia. 506-513 In mice, dogs, monkeys, and rabbits, this agent had significant hemodynamic and electrophysiologic effects but did not produce histologic changes. 514-518 Animal studies failed to support the suggestion that the solvent mixture (containing dimethylacetamide and lactic acid) used in the formulation of AMSA was responsible for the cardiotoxic effects.

# Furazolidone Cardiotoxicity in Poultry

Congestive cardiomyopathy is produced in turkeys, ducklings, and chickens by excessive intake of furazolidone (FZ). 42.45.47.53.57.519-542 This disease was first reported by Jankus et al in 1972 in turkey poults accidentally exposed to excessive amounts of this antibacterial drug. Since then, numerous studies have been reported on the clinical, pathologic, and biochemical alterations of FZ-induced cardiomyopathy. 42.519.532 The disease is produced readily by oral administration or feed supplementation of FZ. 47.528 In turkeys, the gross appearance of the heart is similar in the inherited cardiomyopathy ("round heart disease") described above and in FZ-induced cardiomyopathy.

In ducklings, FZ induced dose-related frequency and severity of clinical disease. 47,540-542 Signs were growth retardation, ascites, and death. Ducklings fed 750 mg FZ/kg of feed for 28 days developed a high incidence of cardiomyopathy and a low mortality. Cessation of FZ feeding resulted in regression of ascites and reversal of the cardiomyopathy. At necropsy, congestive heart failure was manifested as severe ascites and hydropericardium. The lungs and liver were congested. The hearts were large, with marked biventricular dilatation and thin ventricular walls ("round heart") (Figures 57-60). However, light-microscopic study of the myocardium failed to demonstrate necrosis, inflammation, or fibrosis and instead revealed myocytolysis with pale sarcoplasm (Figure 61). Ultrastructurally, the outstanding alteration was myofibrillar lysis (Figures 62-64). Affected myocytes showed a loss of intact myofibrils, with scattered masses of free thick and thin filaments. clumps of Z-band material, and accumulations of cytoskeletal filaments. Numerous polyribosomes were present in the areas of myofibrillar lysis. It is not known whether the myofibrillar lysis results from FZ-induced decreased synthesis, increased degradation, or disaggregation of contractile proteins. FZ-induced cardiotoxicity in ducklings offers an attractive model for studies of congestive cardiomyopathy.

The clinical and pathologic features of FZ cardiotoxicity appear to be similar in turkey poults and ducklings. Turkeys are slightly more sensitive to the cardiotoxicity; the disease was produced in this species by feeding 300 mg of FZ/kg of feed. Cardiac dilatation in turkeys developed initially in the right ventricle, with subsequent left ventricular distention. 519 Numerous biochemical studies in FZ-fed turkeys have suggested that FZ may induce 1) inhibition of monoamine oxidase activity, 2) altered carbohydrate metabolism. 3) altered protein metabolism, 4) decreased myocardial content of taurine, and 5) altered lipid metabolism. 57,525-528,535-537,539 In ducklings, feeding supplements of taurine, selenium, and vitamin E have not ameliorated the cardiotoxicity.540 However, administration of propranolol to FZ-fed turkey poults provided protection against the development of cardiomyopathy.<sup>531</sup> Further studies are needed to establish the primary biochemical alterations induced by FZ in the myocardium of birds.

#### Sodium Chloride Cardiotoxicity in Poultry

Cardiotoxicity with ventricular dilatation ("round heart") and ascites occurs in turkey poults and broiler chicks with sodium chloride toxicity. 46.543-546 Turkey poults with experimental disease, induced by drinking water containing 0.75% NaCl for 3 days, had ultrastructural alterations of myocytes with glycogen accumulation, myofibrillar lysis, and disruption of intercalated disks. 46 The cardiac lesions were suggested to be mediated via hypertension.

# Myocardial Diseases Induced by Poisonous Plants

Numerous syndromes of cardiac failure, with or without skeletal muscle involvement, have been described in grazing ruminants in many areas of the world.547-560 Fluoroacetate toxicity is the poisonous principle involved in a disease described in Australia as "gidyea poisoning" or "Georgina River poisoning" and is produced by Acacia georginae, Gastrolobium spp. and Oxylobium spp. In South Africa the same syndrome is produced by Dichapetalum cymosum and is called "gifblaar." Also in South Africa, ruminants may develop a toxic congestive cardiomyopathy called "gousiekte" ("quick disease") from ingestion of Pachystigma pygmaeum, Pachystigma thamnus, Pavetta harborii, Pavetta schumaniana and Fadogia monticola. In the United States, toxic cardiomyopathy has occurred in ruminants following consumption of Cassia occidentalis (coffee senna), Cassia obtusifolia, Karwinskia humboldtiana (coyotillo), and Vicia villosa (hairy vetch). Other plants implicated as cardiotoxic were Trigonella foenum-graecum in Israel and Palicourea marcgravii in South America. The toxic compound(s) involved with poisoning by the above plants and their mechanisms of cardiotoxicity are generally not known except for those plants containing fluoroacetate, a compound that interferes with cellular aerobic metabolism by blockade of the tricarboxylic acid cycle.

Clinically, most of these plant poisonings are characterized by the sudden onset of congestive cardiac failure. At necropsy, hydropericardium, hydrothorax, and ascites are generally observed. The heart may appear mottled, with dilatation and subserosal hemorrhage. Microscopically, the findings vary, depending on the time of cardiotoxic exposure prior to death. Acute damage will produce multifocal necrosis, and older lesions

138 VAN VLEET AND FERRANS AJP • July 1986

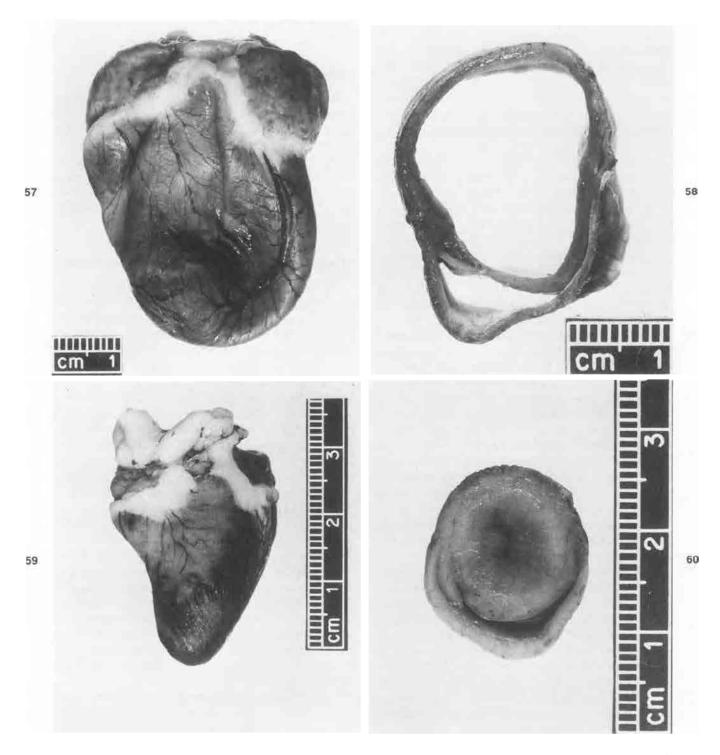

Figure 57—Furazolidone cardiotoxicity. Duckling. Marked cardiomegaly and biventricular dilatation are present.

Figure 58—Furazolidone cardiotoxicity. Duckling. Transverse section of the ventricular walls of the heart in Figure 57 shows marked dilatation of the ventricular chambers and thinned walls.

Figure 59—Heart from a control duckling has normal size and shape.

Figure 60—Transverse section of the ventricles of the heart in Figure 59 shows normal chamber size and wall thickness.

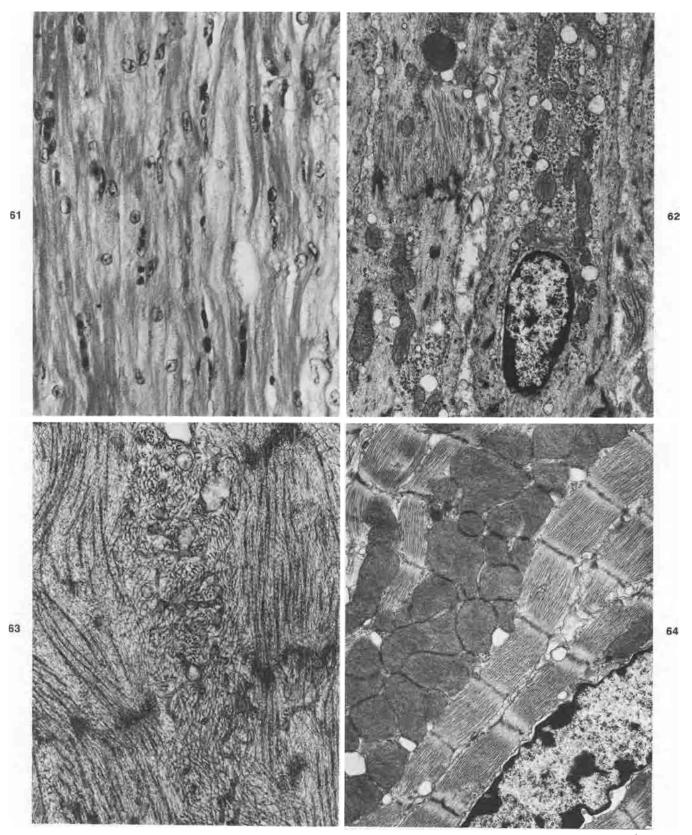

Figure 61—Furazolidone cardiotoxicity. Duckling. Left ventricular myocardium shows extensive myofibrillar lysis. (H&E, ×500) Figure 62—Furazolidone cardiotoxicity. Duckling. Diffuse myofibrillar lysis is present in left ventricular myocytes. The sarcoplasm contains scattered free myofilaments and dense clumps of Z-band material and numerous polysomes and mitochondria. (×14,000) Figure 63—Furazolidone cardiotoxicity. Duckling. Myocyte with early myofibrillar lysis shows abundant intermediate filaments and elements of sarcoplasmic raticulum lying between lysed myofibrils. (×35,000) Figure 64—Myocytes from the left ventricle of a control duckling have intact myofibrils and numerous mitochondria. (×14,000)

may show mild inflammatory cell infiltration and replacement fibrosis.

# Myocardial Alterations From Vitamin D Toxicosis and Calcinogenic Plants

Myocardial calcification has occurred in pigs fed a calcinogenic plant (Cestrum diurnum)<sup>561</sup> or large amounts of vitamin D.<sup>562,563</sup> The lesions consist of multifocal myocardial calcification and focal calcification of smooth muscle cells in the walls of intramyocardial arteries.

Extensive endocardial mineralization occurs in cattle and horses following prolonged ingestion of calcinogenic plants. 564-566 Many names have been applied to this disease in cattle throughout the world, including "Manchester wasting disease" in Jamaica, "enzootic calcinosis" in European countries, "naalehu" in Hawaii, "enteque seco" in Argentina, and "espichamento" in Brazil. The implicated plants include Solanum malacoxylon, Solanum torvum, Trisetum flavescens and Cestrum diurnum. The endocardial lesions are accompanied by extensive mineralization of the aorta, lungs, and tendons.

Vitamin D toxicosis in rats produced extensive myocardial damage. 567-574 Necrosis and calcification were seen as patchy white areas in the myocardium. Microscopically and ultrastructurally, dense spherical calcified bodies, representing calcified mitochondria, were present in intact and necrotic myocytes (Figures 65 and 66). 574 Calcification was also present within valves and the walls of intramyocardial arteries (Figures 67 and 68).

# Myocardial Damage in Blister Beetle Poisoning of Horses

Ingestion of baled hay contaminated with dead striped blister beetles (*Epicauta*) was reported to produce myocardial, gastrointestinal, and urinary lesions. <sup>575</sup> The affected myocardium showed pale patches grossly; and necrosis, with or without calcification, was observed microscopically.

#### Cardiotoxicity of High Erucic Acid Rapeseed Oil

Myocardial lesions occur in rats, rabbits, monkeys, gerbils, turkeys, chickens, ducklings, and pigs fed diets containing long-chain monoenoic fatty acids such as erucic acid, which is found in rapeseed oil. 576-584 Male rats were more susceptible than females to the cardiac lesions. 578 Light- and electron-microscopic studies revealed early lesions of myocardial lipidosis. Later lesions were focal myocardial necrosis, macrophagic invasion, and fibrosis. Ducklings and chicks, but not

turkey poults, were highly susceptible to the cardiotoxicity and developed prominent hydropericardium, ascites, and myocardial pallor.<sup>581</sup> New varieties of rape plants produce rapeseed oil that contains only small amounts of erucic acid.

# Cardiotoxicity of Brominated Vegetable Oils

Brominated vegetable oils have been used in North America for nearly 50 years to adjust the density of essential flavoring oils used in the manufacture of citrus-flavored beverages. Safety studies in rats have demonstrated that feeding large amounts of various brominated vegetable oils, including cottonseed oil, corn oil, sesame oil, and olive oil, will induce myocardial lesions. 585-590 The earliest myocardial alteration was lipid droplet accumulation; the liver and kidney also showed lipidosis. Later myocardial alterations were multifocal necrosis and myocytolysis.

## Cardiotoxicity of Rancid Fat in Mice

Mice inadvertently fed rancid powdered purified diets developed high mortality and cardiac lesions. 591 Affected hearts appeared mottled grossly and had necrotizing hemorrhagic myocarditis on microscopic study. Many animals had hemothorax. Elevated levels of lipoperoxides were detected in feed samples, but selenium and vitamin E concentrations were adequate.

### Gossypol Cardiotoxicity

Pigs are very susceptible to poisoning by gossypol, which is found in cottonseed meal, a protein supplement used in swine rations. In affected pigs, congestive heart failure develops, with prominent ventricular dilatation and pulmonary edema. 103.592 Hepatic necrosis and pale degenerated skeletal muscles also may be present. Microscopically, myocardial necrosis is seen. Similar lesions have been described in dogs with gossypol poisoning. 593,594

#### Myocardial Alterations Induced by Chloroquine

Myocardial alterations were produced in rabbit, rat, and fetal mouse hearts by chloroquine. 595-597 In rabbits, multifocal myocardial necrosis was seen. In rat and mouse hearts, numerous myelin figures were found by light and electron microscopy. In rats, the myocardial alterations were shown to be reversible.

## Carbon Monoxide and Cigarette Smoke Cardiotoxicity

Myocardial damage has been produced by exposure

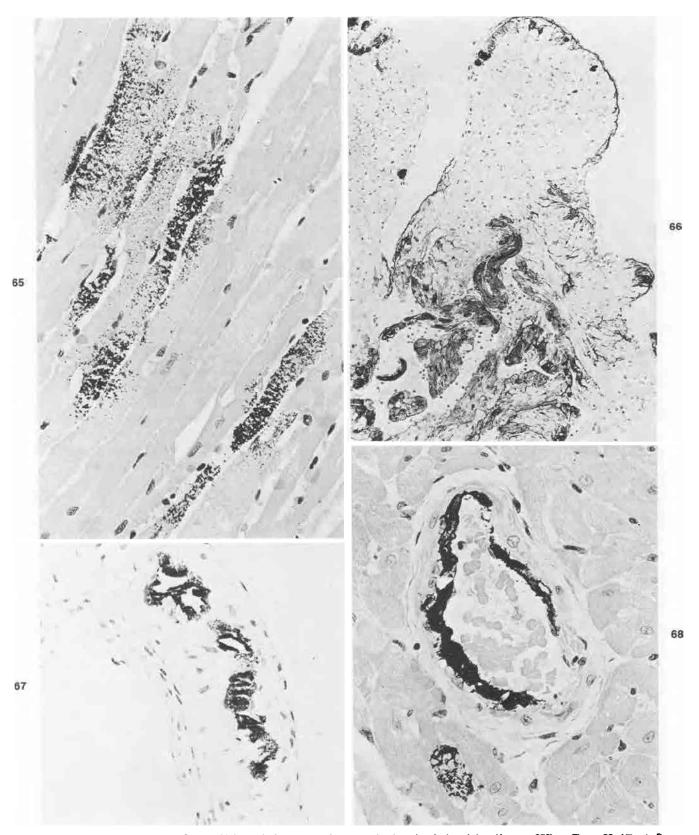

Figure 65—Vitamin D toxicity. Rat. Scattered left ventricular myocytes have granular deposits of mineral. (von Kossa, ×350)

Figure 66—Vitamin D toxicity. Rat. Extension mineralization is present in left atrial myocardium and endocardium. (von Kossa, ×100)

Figure 66—Vitamin D toxicity. Rat. Extension mineralization is present in the mitral valve leaflet. (von Kossa, ×350)

Figure 68—Vitamin D toxicity. Rat. Prominent mineralization is seen in the inner wall of an intramyocardial artery. (von Kossa, ×400)

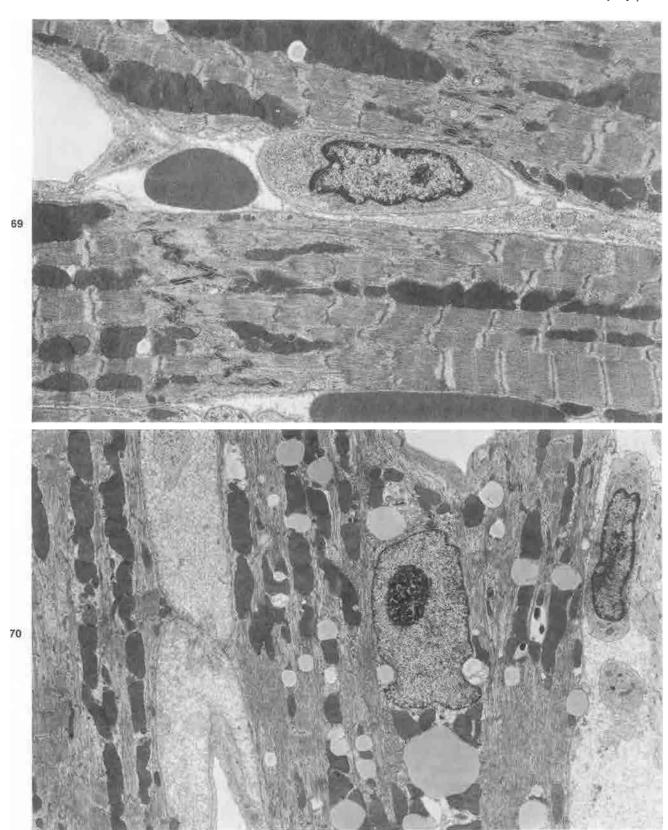

Figure 69—Allylamine cardiotoxicity. Rat. Early damage is seen as myofibrillar lysis in areas adjacent to intercalated disks. (×15,000) Figure 70—Allylamine cardiotoxicity. Rat. Myocytes with more advanced injury (compare with Figure 69) have diffuse myofibrillar lysis and lipid droplet accumulation. The interstitium shows severe edema. (×15,000)

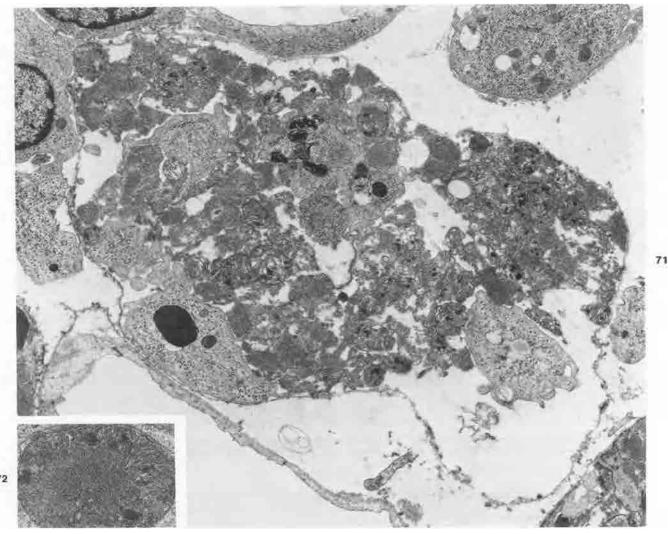

Figure 71 – Allylamine cardiotoxicity. Rat. Necrotic myocyte has disrupted contractile material and mitochondria with matrical densities. Macrophages are in the interstitium and within the "tube" of external lamina of the necrotic myocyte. (x11,000)

Figure 72 – Allylamine cardiotoxicity. Rat. Matrical densities are seen in a mitochondrion of a necrotic myocyte. (x20,000)

to carbon monoxide in dogs and rabbits. 598-602 In dogs, myocardial degeneration and fibrosis were described. Ultrastructural study of the hearts of exposed rabbits demonstrated myocyte alterations, including contraction bands, myofibrillar lysis, myelin figures, and dehiscence of intercalated disks.

Cigarette smoke inhalation by guinea pigs produced ultrastructural alterations in cardiac muscle cells, including mitochondrial damage, lipid droplet accumulation, and increased numbers of myelin figures and residual bodies. <sup>500</sup> These alterations were attributed to carbon monoxide exposure.

#### Cardiotoxicity of T-2 Mycotoxin

Rats given single or multiple doses of T-2 mycotoxin

developed myocardial lesions concentrated in the left ventricular subendocardium. 603 Microscopic and ultrastructural study showed myocardial edema and necrosis with subsequent fibrosis.

#### Papain-Induced Myocardial Necrosis in Rats

Intravenous administration of the proteolytic enzyme papain produced myocardial necrosis in rats. 604,608 The necrotic foci were observed as yellow-grey areas scattered throughout the myocardium but most numerous in the left ventricle. Microscopic and ultrastructural study showed interstitial edema and myocyte damage with myofibrillar lysis and sarcolemmal disruption. Necrotic myocytes were invaded by inflammatory cells, and late lesions showed fibrosis.

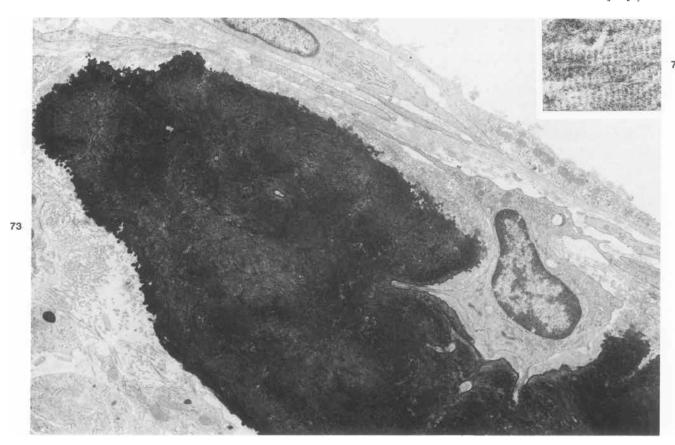

Figure 73—Allylamine cardiotoxicity. Rat. Late lesion of focal calcification of the left ventricular endocardium is seen as a large, dense deposit. (×9000) Figure 74—Allylamine cardiotoxicity. Rat. High magnification of calcified lesion in Figure 73 shows calcification of collagen fibrils. (×24,000)

## Paraphenylenediamine-Induced Myocardial Necrosis

In rats administered paraphenylenediamine cardiac and skeletal muscle lesions developed. Necrotic foci were concentrated in the subendocardium. Microscopic study revealed necrosis, cellular infiltration, and residual fibrosis.

# Cardiotoxicity of Brown FK

Brown FK, a food-coloring agent, produces cardiac and skeletal muscle lesions in rats. 608 In rats given massive doses, myocytes showed myofibrillar lysis and necrosis. Macrophagic invasion and fibrosis subsequently occurred in the necrotic foci. With lower doses of Brown FK, myocardial lipofuscinosis was produced.

# Allylamine Cardiotoxicity

Allylamine, an aliphatic amine used in the production of pharmaceuticals and polymers, produces myocardial and vascular alterations in rats. 609-613 The myocardial alterations are multifocal necrosis concentrated in the left ventricular subendocardium. These necrotic

areas undergo resolution with extensive fibrosis to form aneurysmal scars in the left ventricular and right ventricular apices. Ultrastructurally, the myocardial damage is evident as interstitial edema with prominent cellular activation and numerous mitoses in interstitial cells and capillary endothelium (Figures 69 and 70). 609 Severely damaged myocytes develop contraction band necrosis with lipid droplet accumulation (Figures 71 and 72). Erythrocytes are present in the interstitium. Extensive macrophagic invasion occurs into the areas of myocardial necrosis. Endocardial thickening, calcification, and cartilaginous metaplasia also are found in late stages of the lesions (Figures 73 and 74). 611

Calves given allylamine developed acute vascular injury and thrombosis with multiple foci of myocardial ischemic damage. <sup>613</sup> In rats the vascular lesions led to severe fibromuscular intimal thickening in intramural coronary arteries. <sup>610,612</sup>

#### Plasmocid Cardiotoxicity

Rats administered toxic amounts of plasmocid had myocardial and skeletal muscle necrosis. 614-616 The myo-

cardial damage was most severe in the subendocardium of the left ventricle; and microscopic and ultrastructural study showed early mitochondrial alterations, lipid droplet accumulation, and necrosis of myocytes. Macrophagic invasion occurred into necrotic areas. At lower doses, damaged atrial myocytes showed selective lysis of I bands and Z-band alterations; but ventricular myocytes showed intact myofibrils.<sup>514</sup>

# Hyperoxia Cardiotoxicity

Myocardial lesions have been produced in rats, rabbits, guinea pigs, and hamsters subjected to prolonged normobaric and hyperbaric hyperoxia. Animals that die may have lesions of congestion cardiac failure with cardiac dilatation and visceral congestion. Multifocal myocardial necrosis is present, and the most severe lesions are concentrated in the left ventricular papillary muscles and subendocardium. Microscopic and ultrastructural studies showed prominent mitochondrial alterations, dilatation of elements of sarcoplasmic reticulum, lipid droplet accumulation, and necrosis with contraction bands. An acrophagic invasion and fibrosis occur in resolving areas of necrosis.

#### **Ethanol Cardiotoxicity**

Numerous attempts have been made to establish an animal model of alcoholic cardiomyopathy in humans. Some reports have demonstrated various myocardial alterations in animals fed large amounts of ethanol, with and without various superimposed nutritional deficiencies. 620-625 Biochemical and morphologic alterations produced in myocardium of experimental animals by ethanol appear to be numerous<sup>626-634</sup> and include dilatation of sarcoplasmic reticulum, separation of intercalated disks, alterations in mitochondrial structure, formation of megamitochondria, decreased volume fraction of mitochondria, presence of increased amounts of glycoprotein material in myocardial interstitium, triglyceride deposits within myocytes, depression of myocardial contractility, diminished calcium content and reduction in the uptake and binding of calcium to the sarcoplasmic reticulum, and decrease in protein synthesis (an effect mediated by acetaldehyde). However, Ferrans et al352 reviewed the literature of alcoholic cardiomyopathy in humans and animals and concluded 1) that considerable variability existed in the morphologic data on the cardiotoxicity of ethanol in different studies of a given animal species and among different species, and 2) that none of the animal studies has produced cardiac morphologic alterations comparable to those found in humans with alcoholic cardiomyopathy.

Administration of ethanol potentiated the cardiac

damage in animals with isoproterenol cardiotoxicity, Coxsackie B<sub>3</sub> myocarditis, and *T cruzi* myocarditis. <sup>635,636</sup> Administration of 3-amino-1,2,4-triazole, an inhibitor of catalase, caused considerable worsening of morphologic changes caused by ethanol in rat myocardium. <sup>626</sup>

## **Emetine Cardiotoxicity**

Administration of emetine to rabbits, cats, and dogs, but not rats, produced myocardial lesions. <sup>637-641</sup> In rabbits, affected hearts were pale grossly, and microscopic and ultrastructural study showed contraction-band necrosis. Mitochondrial damage has been observed in myocardial biopsies from human patients with emetine cardiotoxicity. <sup>639</sup> Myocardial necrosis and fibrosis was described in rabbits and cats with emetine cardiotoxicity. <sup>637,640</sup>

#### Renal Failure

Cardiac lesions have been described in animals with experimentally induced and spontaneously occurring renal disease. 108,642-650 Myocardial necrosis is consistently found in rats, dogs, and rabbits with experimentally induced acute renal hypertension. 643-645.648.650 Procedures used to create renal hypertension have included unilateral renal ischemia, bilateral nephrectomy with administration of crude kidney extracts, and angiotensin administration. Focal myocardial necrosis with contraction bands was especially prominent in the left ventricular subendocardium.645 In early lesions, hemorrhage and edema were present; mononuclear leukocytic infiltration was prominent in the necrotic foci after several days. The myocardial lesions may be the direct effect of angiotensin or may be mediated by increased release of endogenous catecholamines. 643

Other cardiac lesions occur in uremic dogs with experimental toxic nephroses and spontaneous nephritis. 108,642,646,649 In acute renal insufficiency, distinctive necrotizing ulcerative lesions are present in the left atrial endocardium and intima of the proximal aorta and pulmonary arteries. In dogs that recover, raised, firm, rough healed lesions remain as residual alterations in the left atrium, aorta, and pulmonary artery. Dogs with chronic renal disease may have cardiac hypertrophy. 647,649 Uremic pericarditis, although frequent in human patients, occurs only rarely in dogs and cats. 108

# Myocardial Diseases Associated With Physical Injuries

This group of diseases represents a wide variety of insults that produce myocardial necrosis. In general, similar diseases have been seen in man. In animals, these

diseases occur sporadically under natural conditions or are solely recognized as experimental diseases.

## Central Nervous System Lesions and Trauma

Myocardial necrosis and/or hemorrhage has been described in animals with spontaneous and experimentally induced central nervous system (CNS) lesions. King et al651 reported 59 cases in dogs, sheep, cows, goats, pigs, and horses. Occasionally the cardiac lesions produced death by arrest or resulted in arrhythmias, but generally the cardiac damage was detected as an incidental finding at necropsy following euthanasia or natural death from irreversible CNS disease. The CNS lesions found in animals with heart lesions included trauma associated with vertebral and skull fractures, infections, and degenerative diseases. Cardiac lesions have been produced experimentally by intracranial injection of blood in mice, 652-654 rats, 655 and dogs, 656 and by electrical stimulation of stellate ganglia in dogs, 657.658 mesencephalic reticular formation in cats,659 vagus nerve in baboons,660,661 and hypothalamus in cats and monkeys. 662-665

In a clinical study of 10 dogs with development of cardiac arrhythmias (premature ventricular contractions and ventricular tachycardia) from 1 to 48 hours after trauma, disseminated myocardial necrosis was observed in a dog that died 4 days after trauma. 666 Eight of 10 affected dogs had been hit by an automobile, and most of the dogs had multiple skeletal fractures.

The cardiac lesions associated with this group of injuries were multiple pale foci or streaks of necrosis and calcification with preferential involvement of the left ventricular subendocardium and left ventricular papillary muscles and left ventricular subendocardial hemorrhage. Light-microscopic and ultrastructural studies revealed myocardial necrosis with contraction bands, infiltration of mononuclear leukocytes, and proliferation of fibroblasts.

The cardiac lesions are presumed to result from sympathetic overactivity and local catecholamine release in the myocardium. 667 The myocardial lesions are similar to those produced by administration of excessive doses of catecholamines. Protection studies in mice with experimentally induced intracranial hemorrhage showed cardioprotection by reserpine (blocked catecholamine release) and partial protection by atropine, propranolol, and adrenalectomy. 654,655

#### Stress

Cardiac necroses, which occur in association with various forms of stress in animals, can be divided into two groups: those in which cardiac lesions develop with-

out coexisting lesions in skeletal muscle and those in which skeletal muscle lesions are associated with cardiac lesions and constitute a predominant or important aspect of the clinicopathologic picture. This latter group includes the exertional rhabdomyolysis, or "capture myopathy" syndrome, and the porcine stress syndrome.

Stress-induced cardiac necroses without accompanying skeletal muscle lesions (the latter, however, may not have been specifically searched for) have been observed in immobilization or restraint in rats,668 overcrowding in rats<sup>669</sup> and rabbits, <sup>670,671</sup> repeated small electric shocks in rats<sup>672</sup> and squirrel monkeys, <sup>673-675</sup> exposure to cold in kangaroo rats, 676 exposure to heat in rats, 677 restraint and water immersion in rats, 678,679 various emotional and painful stresses in rats, 680-683 conflictive situations in rats with borderline hypertension,684 the stress associated with acceleration in pigs and a variety of other species,685 auditory stimuli (tape recording of hissing cats and squealing rats) in wild rats and to a much lesser extent in domesticated rats,686 gastric dilatation/volvulus in dogs, 32,687-689 and sudden death with focal myocardial necroses in calves. 690-692

The cardiac lesions in rabbits subjected to overcrowding progressed to myocardial fibrosis, endocardial thickening, and ventricular dilatation. Of 44 rabbits subjected to crowding, only 9 survived more than 10 months; 20 died during the first month, and 15 died between the second and ninth months.<sup>671</sup> No necrosis was found in animals subjected to prolonged isolation<sup>693</sup>; however, these animals had a greatly increased sensitivity to the cardiotoxicity of isoproterenol,<sup>694,695</sup> epinephrine,<sup>693</sup> and d-amphetamine.<sup>696</sup>

Perret<sup>697</sup> made histologic investigations over a 10-year period on 164 lesser mouse lemurs (Microcebus murinus) that died spontaneously in captivity. The principal lesions found were chronic nephrosis with nephritis (which affected 90% of the animals), focal areas of myocardial necrosis or fibrosis in the left ventricular wall, various changes in the endocrine glands, and a variety of other abnormalities. Analysis of the data led to the conclusion that the whole captive population of lesser mouse lemurs suffered from a syndrome leading to renal insufficiency and premature death. Most of the pathologic changes observed in this syndrome were of the type considered to be associated with aging in manimals. Perret hypothesized that these changes were due to an overload of cortico- and medulloadrenal secretions, and that they could be induced by stress factors occurring in captivity.697

Gastric dilatation, with or without associated volvulus, is a potentially fatal disease of humans, dogs, and other animals. Large-breed dogs are commonly affected. The mortality is high and is attributable to hypovolemic and neurogenic shock, endotoxemia, dis-

seminated intravascular coagulation with secondary fibrinolysis, acid-base and electrolyte imbalance, circulating myocardial depressant factors, and a surprisingly high incidence (42%) of cardiac arrhythmias. The latter were generally ventricular in origin (ventricular tachycardia in 23 of 48 dogs) and were considered to be due to reduced cardiac output (decreased venous return as a consequence of compression of the caudal vena cava and the portal vein by the dilated stomach). Nevertheless, of 13 dogs with gastric dilatation/volvulus, 8 had cardiac arrhythmias and cardiac necrosis with contraction bands. 689 One dog had cardiac lesions with arrhythmias; 2 had arrhythmias without lesions, and 2 had neither. Thus, myocardial damage (whether due to ischemia, to stimulation of the autonomic nervous system, or to a combination of these factors) also must be considered a potential contributing factor in the pathogenesis of these arrhythmias.

Five of 8 dogs in which experimental gastric distention was induced for 20 minutes had gross and microscopic lesions of myocardial necrosis, especially in the left ventricular myocardium, 3 days later. The lesions were evident as yellow to white subendocardial areas in the papillary muscles and free wall of the left ventricle.<sup>687</sup>

#### Overexertion

Captured wild animals may die from stress-associated necrosis of skeletal and cardiac muscle. This syndrome has been termed capture myopathy, exertional rhabdomyolysis, and overstraining disease. 698-700 Cases have been described in nonhuman primates, 22 different African ungulates, deer, mountain goats, antelopes, seals, and flamingoes. In affected animals generalized muscle weakness and dyspnea develop. Some animals die within several hours after overexertion, most die after 2-4 days, and a few die 1-4 weeks after stressing. Necropsy reveals generalized pallor of necrotic skeletal muscles, myoglobinuria, myoglobinuric nephrosis, and multifocal myocardial necrosis. Cardiac lesions attributed to capture have been reported in some species in the absence of massive skeletal muscle necrosis. 701

In Chacma baboons, Weber et al<sup>702</sup> found a high incidence of focal myocardial necroses in various stages of evolution. Adrenal cortical necroses were common in animals with cardiac lesions. Stress was considered to be an etiologic factor; however, this could not be clarified, because many of the animals in this study had been used for various surgical procedures.

Exertional rhabdomyolysis has long been recognized in horses, and myocardial necrosis may be present in fatal cases, along with skeletal muscle necrosis, myoglobinuria and myoglobinuric nephrosis. 97.103,703 Vari-

ous terms have been applied to the disease, including azoturia, paralytic myoglobinuria, and exertional rhabdomyolysis. Similar lesions have also been described in cattle and sheep with transport myopathy, a syndrome produced by overexertion. <sup>26,102</sup> The clinical disease in horses is often precipitated shortly after the onset of muscular exertion that followed a period of several days of rest.

Focal myocardial necrosis was reported in 15-30% of nonhuman primates that underwent necropsy after death from various spontaneous diseases and experimental procedures. 701.702.704 Microscopic examination revealed myocardial necrosis with contraction bands, mitochondrial mineralization, invasion of a few mononuclear leukocytes, and resolving lesions with fibrosis. The etiology of these lesions has not been established, although a relationship to stress has been postulated.

A syndrome of sudden death with myocardial necrosis precipitated by intense, excitement, such as that produced at feeding time, has been described in calves. 680-692,705.706 The disease is sporadic but may occur repeatedly in affected herds. Affected calves are generally 1-8 weeks old and die within several minutes to several hours following the onset of dyspnea, bawling, and hemorrhagic nasal discharge. At necropsy, lesions of acute congestive failure may be seen, including pulmonary edema, hydrothorax, and hepatic congestion. Grossly, the hearts may be dilated and show pale areas of myocardial necrosis, especially in the subendocardium of the left ventricular free wall and the ventricular septum. Microscopic and ultrastructural study reveals damaged myocytes with hyaline necrosis or necrosis with contraction bands. In some cases, myocardial necrosis is not detected in paraffin-embedded hematoxylin and eosin (H&E)-stained sections but is observed in sections stained by hematoxylin-basic fuchsin-picric acid and in semithin sections of plasticembedded tissue stained with toluidine blue. Skeletal muscle lesions have not been found, and the selenium status of other animals in affected herds was either deficient or adequate. Etiologic factors suggested have included enterotoxemia and inherited susceptibility, but as yet the syndrome must be considered idiopathic.

Myocardial necrosis may occur in pigs dying of porcine stress syndrome (PSS) or malignant hyperthermia and in swine subjected to restraint stress. 5.101.564.707-712 A high degree of heritability has been shown for PSS in several breeds, and the basic metabolic defect apparently involves abnormal Ca<sup>2+</sup> movement in cardiac and skeletal muscle cells. The clinical syndrome may be precipitated in susceptible pigs by administration of halothane or succinylcholine or by various emotional and physical stresses such as transportation, high am-

bient temperatures, high humidity, running, fighting, or mating. Affected pigs show exhaustion, collapse, dyspnea, hyperthermia, patchy cutaneous congestion, muscular rigidity, severe lactic acidosis, and death within minutes. At necropsy, the skeletal muscles may be pale and moist; and some pigs will show cardiac lesions of scattered pale areas in the left ventricular myocardium and epicardial and endocardial hemorrhages. Microscopic and ultrastructural studies of myocardium show either hyaline necrosis or necrosis with contraction bands.

Restraint stress, produced by administration of muscle relaxants and subsequent electrical stimulation, resulted in extensive myocardial necrosis with elevated blood catecholamine concentrations. Amygdalectomy and administration of propranolol prevented the development of cardiac lesions and the increase in catecholamine levels. 710.713 Affected hearts had pale areas of necrosis in the left ventricular free wall, with selective involvement of the inner third of the myocardium and the papillary muscles and multiple areas of epicardial, endocardial, and myocardial hemorrhage. Pharmacologic restraint induced by succinylcholine produced more severe myocardial and skeletal muscle necrosis in stress-susceptible than in non-stress-susceptible pigs. 714

Cardiac failure precipitated by stress is increasing in frequency in modern swine after continual genetic selection for prominent carcass musculature because the PSS trait and prominent muscularity are transmitted by similar genes. The hearts of these pigs have limited reserve capacity, due, in part, to the relatively low cardiac weight.<sup>715</sup>

A syndrome of malignant hyperthermia also occurs in humans, most often on a familial basis, and has many clinical and pathologic similarities to the syndrome in pigs, including having stress and anesthesia (halothane and succinylcholine) as precipitating factors<sup>716</sup> and the occurrence of myocardial necrosis with contraction bands.<sup>717,718</sup>

## Radiation

Rabbits and rats exposed to single or fractionated doses (2000 rads) of roentgen radiation developed myocardial fibrosis with congestive cardiac failure. The severity of myocardial damage was dose-dependent. Sequential morphologic studies revealed an initial acute pancarditis followed by a latent phase from 2 to 70 days after irradiation and a late phase of progressive cardiac disease after 70 days. Ultrastructural study showed selective damage to blood capillary endothelium in the myocardium. Fibrin and platelet microthrombi were present in damaged vessels, and ischemic injury was ini-

tiated in the myocardium. Slowly progressive myocardial fibrosis followed, and congestive heart failure developed terminally.

A synergistic effect of combined cardiac X-radiation and doxorubicin-induced cardiotoxicity produced myocardial damage in rabbits<sup>719</sup> at considerably lower cumulative doses of doxorubicin than in rabbits given doxorubicin alone.

Cardiac irradiation in dogs produced dose-related severity of cardiac damage. 730-732 Grossly, the pericardium was thickened by fibrosis. Accumulation of serosanguinous pericardial fluid resulted from vascular damage, and both atrial appendages showed hemorrhage and fibrosis. Microscopically, dose-related fibrosis was present in the epicardium, endocardium, and myocardium; and decreased capillary volume was seen in the myocardium. In a previous study of radiation injury in dogs, it was reported that selective damage with hemorrhage and fibrosis occurred in the right atrium. 733 However, this selective damage apparently resulted from a greater irradiation dose having been given to the right atrium than to the other portions of the heart.

#### Electrical Defibrillation

In dogs, administration of strong shocks of intensity several times greater than threshold intensity by electrodes positioned on the thoracic wall, on the epicardium, or against the endocardium produces lesions of myocardial necrosis.734-747 By 2 hours after shock, pale areas of myocardial necrosis are seen grossly in areas of high current density. Such areas are either adjacent to the electrodes on the serosal surfaces of the heart or within a path between the electrodes placed on the thoracic wall. By 2 days after shock, the necrotic myocardium is calcified and appears yellowish-white. Microscopically and ultrastructurally, the damaged fibers have necrosis with contraction bands and mitochondrial mineralization. Macrophagic invasion is prominent at 4 days after shock. At 2 and 8 weeks after shock, the residual lesions of shock-induced damage are focal loss of myocytes and stromal collapse.

Factors that increase the severity of shock-induced myocardial necrosis are 1) application of shocks of increased strength, 2) use of small electrodes, 3) delivery of multiple shocks, and 4) application of several shocks with short intervals between each shock.

# **Acceleration Stress**

In pigs exposed to acceleration stress cardiac lesions developed that were similar to those seen after restraint stress. 685.748-752 At necropsy, prominent subendocardial

hemorrhages were present in the left ventricle. The cardiac hemorrhages were more prominent in adult miniature swine than in adult conventional pigs. Microscopically, extravasated erythrocytes surrounded Purkinje fibers; and areas of necrosis with contraction bands were present in the left ventricular subendocardial myocardium, especially in the papillary muscles. The hemorrhagic lesions were prevented by propranolol, but not by atropine. The cardiac lesions may have been the result of emotional stress sustained by the pigs during the manipulations related to the acceleration procedure, because control pigs that were handled similarly but were not exposed to the acceleration had lesions that were similar to those in pigs exposed to high, sustained acceleration.<sup>752</sup>

Cardiac lesions have also been produced in rats and chickens exposed to acceleration stress.<sup>753,754</sup>

#### Hemorrhagic Shock

Myocardial lesions consistently develop in dogs, cats, rabbits, pigs, and monkeys subjected to hemorrhagic shock and may play a major role in the evolution of irreversible shock.755-762 Numerous studies in dogs have characterized the pathophysiologic and pathologic alterations involved in development of this cardiac damage. Two types of myocardial lesions are induced by shock, and the severity of the lesions is related to the duration of shock and subsequent survival time. Subendocardial hemorrhage and necrosis are concentrated in the ventricular subendocardium and are especially pronounced in the papillary muscles of both ventricles and in the middle of the ventricular septum. These lesions are related to hypoxia and are prevented by administration of hyperbaric oxygen.761 The second type of myocardial alteration is reversible and has been termed "zonal lesions." Zonal lesions are the result of hypercontraction of cardiac muscle cells and are characterized microscopically and ultrastructurally by an organelle-free zone that is adjacent to intercalated disks and results from longitudinal displacement of the myofibrils and mitochondria.760 Zonal lesions are more extensive and widespread in hearts than are subendocardial hemorrhage and necrosis. The zonal lesions are most frequent in the subendocardial myocardium and in the ventricular papillary muscles. Zonal lesions are not due to hypoxia and hyperbaric oxygen is not protective. However, zonal lesions are ameliorated either by administration of  $\beta$ -adrenergic blockers or by prevention of tachycardia by surgical production of complete heart block.759 Several papers755,759,762 have suggested that zonal lesions appear to be the result of mechanical injury to myocytes from the tachycardia and the small intraventricular volumes that are present in severe hemorrhagic

The myocardial lesions of hemorrhagic shock vary somewhat among species. Subendocardial hemorrhage and necrosis develop in dogs, pigs, cats, and monkeys, but not in rabbits. Zonal lesions are prominent in dogs, cats, pigs, and are less obvious in rabbits, and are not present in monkeys with hemorrhagic shock.<sup>755</sup> These differences remain unexplained.

# Myocardial Diseases Associated With Endocrine Disorders

In animals, most of these diseases are induced experimentally but may serve as models of similar diseases that occur naturally in man. A recently recognized, spontaneously occurring disease of some importance in cats is hyperthyroidism.

#### **Glucocorticoid Excess**

A few reports have demonstrated myocardial damage in rabbits, mice, and rats given large doses of glucocorticoids. 763-768 Heart weights were often increased. The major microscopic and ultrastructural alterations were accumulation of lipid droplets, increased numbers of mitochondria, degenerative changes in mitochondria, and myofibrillar lysis. 763.765-768 The severity of the myocardial alterations varied considerably among studies using different animal species and dose regimens of corticosteroids. Cardiac lesions have not been described in Cushing's disease of animals, although it represents an important disease of dogs. It would appear that rodents are more sensitive than humans to the cardiotoxic effects of corticosteroids.

Numerous studies have demonstrated the role of corticosteroids in the production of myocardial necrosis in rats with so-called electrolyte-steroid cardiopathy or necrotizing cardiomyopathies. 769-778 These studies have demonstrated the interaction of endocrine, nutritional, and toxic factors in cardiac injury. Exposure to many experimental stresses has produced myocardial necrosis in these studies. Such necroses appear to be mediated via a combination of excessive cardiac work and altered concentrations of endogenous catecholamines. adrenal cortical hormones, and electrolytes. In rats, similar cardiac lesions may be induced by a wide variety of exogenous manipulations, including administration of glucocorticoids, aldosterone, and various sodium salts and by producing deficiencies of potassium, magnesium, and chlorine. The production of a common cardiac lesion by these numerous manipulations suggests mediation of the injury via a common pathogenetic mechanism, such as exposure to excessive amounts of endogenous catecholamines or potentiation of the toxic effects of these agents.

## Functional Pheochromocytomas

Pheochromocytomas occur in dogs, in which they may be functional neoplasms, and produce clinical and pathologic alterations suggestive of hypertension.<sup>779</sup> Affected dogs showed lethargy and weakness, periods of incoordination, cardiac arrhythmias, and respiratory distress. Vascular degenerative alterations of arteriolar sclerosis and medial hyperplasia were observed in the kidneys, lungs, and spleen. However, myocardial lesions of necrosis with contraction bands seen in human patients (see McAllister<sup>780</sup> for review) have not been described in animals with this tumor. In two case reports, myocardial lipidosis was described in dogs with pheochromocytomas.<sup>781,782</sup>

#### **Diabetes Mellitus**

Cardiomyopathy has been reported in human diabetes patients in the absence of coronary atherosclerosis. However, the morphologic findings in these patients have not been completely correlated with the functional changes. These findings include thickening of the basement membranes of cardiac capillaries and myocytes, and microaneurysms. 780,783 Animal models utilized in the study of this myocardial disease include mice with genetically transmitted diabetes, rats with streptozotocin-induced diabetes, and dogs and rabbits with alloxan-induced diabetes.7,783-795 Ultrastructural studies of the hearts from C57BL/KsJ db+/db+ genetically diabetic mice showed progressive damage to ventricular myocytes. 790 The initial alteration was lipidosis. Mitochondria had dense matrical material, numerous residual bodies were present, and myofibrillar lysis resulted in atrophied myocytes. Myocardial capillaries had reduplication of their external laminas. Similar alterations developed in the hearts of rats given a single dose of 65 mg streptozotocin/kg body weight. 794

In rats with streptozotocin-induced diabetes, the myocardial lesions were markedly increased in animals with concurrent renovascular hypertension.<sup>785-788</sup> In animals with diabetes alone, the cardiac muscle cells had increased lipid droplets and mild focal myofibrillar lysis. In diabetic-hypertensive rats, loss of myocytes was produced, with fibrosis and proliferation of basal lamina.

Myocardium of dogs with alloxan diabetes had lipidosis but vascular lesions and myocardial fibrosis were not observed.<sup>792</sup> In alloxan-diabetic rabbits, myocytolysis with replacement fibrosis was described.<sup>795</sup>

#### Hyperthyroidism

Hyperthyroidism has been described in various animal species, including the rat, cat, dog, rabbit, and guinea pig. <sup>796-815</sup> Cardiac hypertrophy was consistently produced and regressed after restoration of normal thyroid functional status. <sup>811.812</sup> Cats given 1-thyroxine (0.75 mg/kg/day for 10 months) had biventricular hypertrophy with weight increases of 86% in the left ventricle and 60% in the right ventricle. <sup>812</sup> Light-microscopic and ultrastructural studies have demonstrated hypertrophy of cardiac muscle cells and increased numbers of mitochondria that showed densely packed cristal membranes. <sup>801.802</sup>

Hyperthyroidism in cats has recently been recognized as occurring frequently, and the clinical and pathologic features have been characterized. Affected cats usually have functional thyroidal adenomatous hyperplasia, but occasionally have functional thyroid adenocarcinomas. Clinically, the cats are middle- to old-aged; each sex is equally affected. They have weight loss, polyphagia, increased activity, polydipsia, polyuria, vomiting, tachycardia, and marked increases in serum T3 and T4 concentrations. 799,804 Congestive heart failure with pulmonary edema and pleural effusion occurred in 12% of 131 hyperthyroid cats. 805 Liu et al 800 has recently described the cardiac pathology of 23 hyperthyroid cats. Ventricular hypertrophy was symmetric in the left ventricular free wall and ventricular septum in 20 cats and asymmetric in 3 animals. Microscopic study showed myofiber hypertrophy, interstitial fibrosis, endocardial fibrosis, and fibrosis of the atrioventricular node. Disorganization of cardiac muscle cells was found in the 3 cases with asymmetric hypertrophy (ventricular septal/left ventricular free wall thickness >1.1). The cardiac alterations in these 3 cats may have resulted either from the effects of hyperthyroidism alone or from hyperthyroidism with concurrent idiopathic hypertrophic cardiomyopathy (which, as mentioned previously, is relatively frequent in cats).

Clinical hyperthyroidism is rarely seen in dogs and is difficult to produce experimentally. The condition was successfully produced in dogs given 1.2 mg/kg of l-thyroxine daily for several months; and in 13 of 30 treated dogs cardiac failure developed. 806,807

The offspring of pregnant rats administered triio-dothyroacetic acid (TRIAC), a thyroid hormone analog had hypertrophy and myofibrillar disarray of cardiac muscle cells, but only hypertrophy was seen in young rats treated with TRIAC.<sup>797.803.815</sup> Administration of propranolol to TRIAC-treated dams prevented the development of myofibrillar disarray, but not of the hypertrophy, in the hearts of the offspring.<sup>797.803</sup> The significance of these findings for the pathogenesis of hypertrophic cardiomyopathy is unclear.

# Hypothyroidism (Myxedema) in Dogs

Several of 19 dogs administered antithyroid medication for 4 to 7 years developed clinical signs of myxedema. <sup>816</sup> Ultrastructural study of myocardium and skeletal muscle showed marked thickening of capillary basement membranes. Myocytes had mitochondrial alterations, lipid droplet accumulation, and myelin figures.

Spontaneous cases of hypothyroidism occur frequently in dogs, but accompanying cardiac lesions have not been described.<sup>817</sup>

#### **Growth Hormone Excess**

In rats implanted with a growth hormone-secreting tumor cardiomegaly develops with prominent ventricular hypertrophy. 818.819 Similar cardiac lesions occur in human patients with acromegaly. 780

# **Myocarditis**

Many studies of myocarditis in animals have addressed the role of various host and infectous agent factors in the pathogenesis of the disease. In particular, many such studies have utilized experimental infection of laboratory animals with Coxsackie or encephalomyocarditis viruses. Another group of diseases with myocarditis represents naturally occurring infections in various animal species.

## Coxsackie Viral Myocarditis

Several excellent reviews have summarized the virologic and pathologic findings in viral myocarditis of humans and have also considered the results of numerous studies done in animal models of viral myocarditis.820-827 The majority of animal studies have been done in the mouse and have utilized Coxsackie B viruses, the viruses most frequently isolated from affected human patients. Some studies have also been done with hamsters, monkeys, and chimpanzees. In mice, yellowish-white foci of myocarditis may be present on the ventricular surface. Microscopically, nonsuppurative myocarditis or perimyocarditis is present, with necrosis and calcification of myocytes. Ultrastructural studies have demonstrated viral crystals in some infected myocytes.828 However, this is not a consistent finding. Damaged myocytes have myofibrillar lysis and mitochondrial alterations. Myocyte necrosis is followed by macrophagic invasion and phagocytosis of debris. 828-833 In animals that survive the early stages of the disease extensive myocardial fibrosis and calcification develop. 834-837 Ventricular aneurysms have been observed in mice and hamsters with late lesions. 838-840 Ventricular aneurysms also have been reported in humans with viral myocarditis. 841

Numerous animal studies have been done to determine the effect of many variables on the severity of viral myocarditis. In studies of Coxsackie B infections in mice, the cardiac disease was enhanced by young age, male sex, pregnancy, poor nutrition, whole-body ionizing radiation, cold environmental temperatures, alcohol ingestion, exercise, cortisone administration, and in certain strains of mice. 822.826 Also, considerable variation in cardiotropism and virulence was seen between different viral isolates.

The model of Coxsackie B<sub>3</sub> viral myocarditis developed by Woodruff, Huber, and associates842-848 in male BALB/c mice is of particular interest in that it has revealed a number of complexities in the immunologic response to viral infections of the heart. This model also has provided a system for investigating the possibility that Coxsackie viral infections are involved in the pathogenesis of chronic congestive (ventricular dilated) cardiomyopathy by inducing immunologic reactions which are directed against normal myocyte antigens and which persist after the viral infection has subsided. The histologic lesions produced by viral inoculation in this model system are very similar to those found in the human disease. Evidence has been presented to show that in this model most of the cardiac injury is produced by an immune, rather than by viral, mechanism: 1) cardiac cellular necrosis starts after the concentration of virus in the myocardium has begun to decrease; 2) virus is not detected in myocardium at the time when cellular and humoral immunity are maximal; and 3) studies on variant strains of Coxsackie B<sub>3</sub> and B<sub>4</sub> suggest that viral replication in the heart is not a direct cause of the necrosis. Cytolytic T lymphocytes from mice inoculated with Coxsackie B3 virus have been found to lyse primary cultures of both virus-infected and noninfected myocytes. Huber and Lodge846 demonstrated the existence of two distinct populations of cytolytic T lymphocytes in the infected animals. One population preferentially absorbed to and lysed uninfected myocytes (autoreactive cytolytic T lymphocytes), whereas the other absorbed to and lysed virus-infected myocytes (virus-specific cytolytic T lymphocytes). Neither population of cells adsorbed to monolayers of HeLa, L929, or umbilical cord endothelial cells or to myocytes infected with a related but nonmyocarditis variant of Coxsackie B<sub>3</sub>. Inoculation of T-lymphocyte-deficient mice with the virus failed to induce significant myocarditis, even though equivalent concentrations of virus were isolated from the hearts of T-lymphocyte-deficient and control animals. Both autoreactive and virus-specific cytolytic T lymphocytes induced myocarditis in vivo, but the lesions produced by the autoreactive cells were more extensive and necrotizing than those produced by virus-specific cells. Thus, these results support the hypothesis that Coxsackie B<sub>3</sub>-induced myocarditis results in part from autoimmunity to myocyte antigens. It remains to be determined whether these mechanisms become operational in myocarditides induced by other types of viruses.

# Encephalomyocarditis Viral Myocarditis in Pigs, Primates, and Mice

Spontaneous outbreaks of encephalomyocarditis virus (EMCV) infection occur in swine and nonhuman primates. 108,849-853 Initially described in 1945 in gibbons and chimpanzees, the disease was recognized in swine in 1958 in Panama, in 1960 in Florida, and in 1970 in Australia and New Zealand. Rats serve as the reservoir host of infection. Young pigs are particularly susceptible and die unexpectedly of acute cardiac failure. At necropsy, effusions with or without small amounts of fibrin are found in the body cavities. The affected hearts are dilated, and scattered white streaks are present in the right ventricular myocardium. Microscopically, lymphocytic myocarditis is found, with myocyte necrosis and calcification. Pigs that survive beyond the acute phase of the disease have scattered areas of resolving necrosis that initially appear as red highly vascular streaks and eventually form white fibrous scars. Inclusion bodies are not present.

Experimental infection of mice by the M variant of EMCV resulted in necrotizing myocarditis on Days 5-14, deaths with lesions of congestive heart failure on Days 10-14, and myocardial fibrosis on Days 28 and 90.854-857 Ultrastructural findings in infected mice included early nuclear alterations, occasional viral crystals, myocyte necrosis, and inflammatory cell infiltration (Figure 75).829,857-859 These workers have proposed the experimental disease in the mouse as a suitable model for congestive cardiomyopathy. Attempts to produce myocarditis in various mouse strains showed that A/J and C57BL were resistant and BALB/c, C3H, and DBA were susceptible. 860 Right ventricular aneurysms which were considered morphologically similar to the findings in right ventricular dysplasia or Uhl's anomaly were occasionally seen in mice 8-10 months after infection.861

# Canine Parvoviral Myocarditis

This disease is relatively new; outbreaks were first recognized in 1978.<sup>862</sup> Manifestations in affected dogs usually are hemorrhagic diarrhea and vomiting associated with a viral-induced necrotizing enteritis. Similar en-

teric lesions are present in cats with infection by feline parvovirus, which is antigenically similar to the canine parvovirus but does not infect dogs. Myocarditis develops in approximately 5% of dogs with parvovirus infection. Dogs with the cardiac form of the disease are generally free of enteric lesions, although in some animals cardiac disease develops several weeks after recovery from the enteric disease.

It has become apparent that several syndromes may develop in dogs with parvoviral myocarditis.863-872 In the peracute form that is seen most frequently, several puppies in a litter are affected suddenly with dyspnea and either die soon after clinical signs of disease are observed or may be found dead without any premonitory signs. Necropsy reveals lesions of acute congestive failure with pulmonary edema, hepatic congestion, ascites, and hydrothorax. The heart is dilated and diffusely pale or may have discrete white streaks in the ventricular myocardium. Histopathologic alterations in the myocardium are diagnostic and consist of diffuse lymphocytic myocarditis and scattered myocytes with large basophilic intranuclear inclusion bodies. Occasional necrotic myocytes are present. Increased numbers of fibroblasts are present in the interstitium.

In the delayed-onset clinical form congestive heart failure may develop rapidly with underlying chronic parvoviral myocarditis. Most cases have been approximately 5 months old and were littermates of puppies that suffered clinical signs of parvovirus infection, often fatal, at 3–8 weeks of age. Necropsy reveals lesions of congestive heart failure with pulmonary edema, hepatic congestion, ascites, and hydrothorax. The hearts are dilated and scattered white streaks of myocardial fibrosis are apparent beneath the ventricular epicardium. Microscopically, scattered foci of necrosis are present without accompanying leukocytic infiltration or viral inclusion bodies.

In a litter of puppies experimentally given injections in utero 8 days before parturition, 2 puppies died unexpectedly at 3-4 weeks of age with acute parvoviral myocarditis, and 2 puppies remained clinically normal but had multifocal chronic myocarditis without inclusion bodies when euthanized at 3 and 41/2 months of age. 873 In another report, 3 clinically normal 6-8-monthold beagle dogs with high serum titers indicative of previous natural infection with parvovirus were found to have electrocardiographic alterations when screened for use in drug safety studies. The dogs were necropsied and had scattered gray streaks in the ventricular myocardium. Microscopically, multifocal chronic myocarditis was present with myocyte degeneration, fibrosis, and sparse infiltrates of lymphocytes and plasma cells. 874 Experimental infection of 5-day-old pups produced myocyte degeneration and necrosis with inclu-

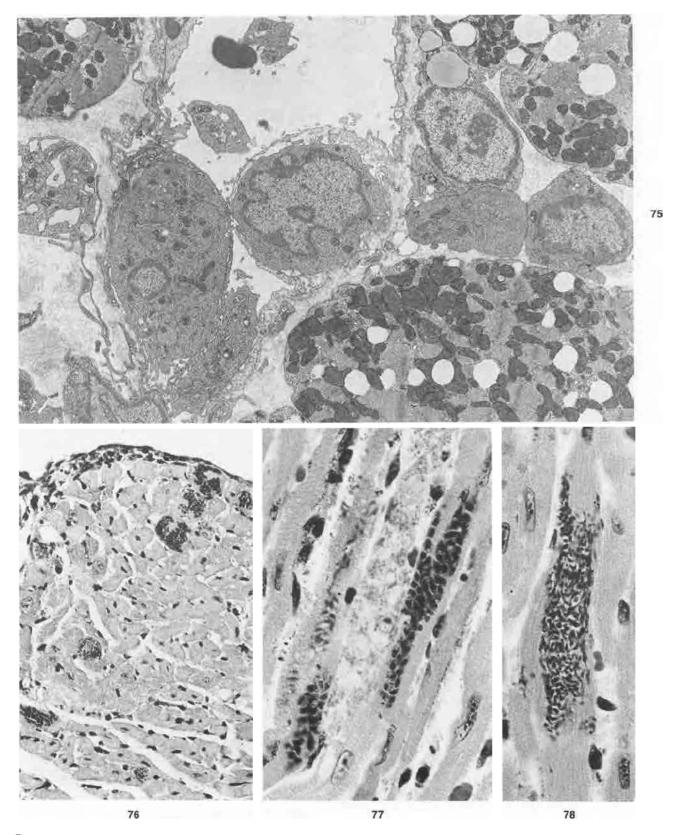

Figure 75 – Encephalomyocarditis viral myocarditis. Mouse, Left ventricular subendocardium 10 days after experimental infection with EMC virus, showing endothelial cell damage, interstitial edema, accumulation of lipid droplets in myocytes, and lymphocytic infiltration. (×9000) Figure 76 –7 cruzi myocarditis. Mouse. Clusters of darkly steined parasites are present within left ventricular myocytes. Inflammatory reaction is mild. (Giernsa, ×250) Figure 77 ~7 cruzi myocarditis. Mouse. High-magnification view showing myocyte necrosis and amastigotes of 7 cruzi within the cytoplesm of other, adjacent myocytes. (Giernsa, ×1000) Figure 78 –7 cruzi myocarditis. Mouse. Intracellular parasites have differentiated from amastigotes to trypanosomes, assuming elongated shapes. (Giernsa, ×1000)

sion bodies at 4 weeks after infection, lymphocytic myocarditis at 8 weeks, and multifocal myocardial fibrosis at 16 weeks.<sup>875</sup> A third clinical presentation of canine parvoviral myocarditis was described recently with development of fatal acute myocarditis, with inclusion bodies, in an adult 3½-year-old dog.<sup>876</sup> The dog initially developed fever, lethargy, and vomiting, and died unexpectedly on the eighth day of the illness.

### Other Canine Viral Myocarditides

Young puppies that die with multisystemic lesions of canine distemper may have myocarditis. Cardiac lesions developed in puppies that were infected experimentally at 5-7 days of age but not those which were infected at 10-21 days of age.<sup>877</sup> Grossly, scattered pale foci were observed. Microscopically, focal necrosis, with or without calcification, and minimal inflammatory cell infiltration were present. Electron-microscopic study showed infected myocytes with occasional sarcoplasmic inclusion bodies that contained aggregates of virus particles.

Experimental intrauterine infection of puppies during the second trimester of pregnancy with canine herpesvirus (CHV) resulted in fetal and perinatal deaths with disseminated lesions of CHV infection. Focal necrotizing myocarditis with intranuclear inclusion bodies was present.<sup>878</sup>

Infection with the herpesvirus of pseudorabies in naturally infected swine and in experimentally infected dogs and cats may result in multifocal necrotizing myocarditis.<sup>879</sup>

# Foot-and-Mouth Disease Viral Myocarditis

Foot-and-mouth disease (FMD) is a disease of domesticated and wild cloven-footed animals and is of great historic and international importance. 103,880 Currently the disease does not exist in North America, Central America, Australia, or New Zealand; and rigorous regulatory procedures are followed to prevent entry of infected animals into these areas. The causative virus is a picornavirus. Generally, the disease in adults produces high morbidity with mucocutaneous vesicular lesions, but mortality is low. However, myocarditis develops frequently in affected young calves, lambs, pigs, and goats, and 50% mortality may result. In some cases, outbreaks caused by FMD virus type C also have produced a high mortality from myocarditis in adult animals.

Gross lesions in the heart are multiple pale streaks in the ventricular myocardium, resulting in the term "tiger heart." The atria are only rarely affected. Microscopically, lymphocytic myocarditis is present, with hyaline necrosis and scattered neutrophils. Similar cardiac lesions are produced by experimental infection of mice and guinea pigs.

## Other Viral Myocarditides in Laboratory Animals

Myocarditis was produced in mice by experimental infections with adenovirus, reovirus, vaccinia virus, and herpes simplex virus. 881-884 Adenoviral myocarditis was characterized by scattered pale foci in the myocardium with hydropericardium and hydrothorax. Microscopically, multifocal nonsuppurative myocarditis with myocardial necrosis and calcification and intranuclear viral inclusion bodies were present. Mice infected with herpes simplex Type 1 and 2 had more severe disease in sucklings than in weanlings. Myocardial lesions included focal necrosis with scant inflammatory reaction and intranuclear viral inclusion bodies in several cell types, including cardiac muscle cells. In reovirusinfected mice, gray-yellow foci were scattered in the ventricular myocardium. Histologically, multifocal nonsuppurative myocarditis was accompanied by myocardial necrosis and calcification, interstitial fibrosis, and intracytoplasmic eosinophilic viral inclusion bodies. Experimental infection of mice with vaccinia virus produced similar gross and microscopic myocardial alterations, except that inclusion bodies were not observed by light microscopy (although viral particles were seen in myocytes by electron microscopy).

Rocio virus, an arbovirus associated with outbreaks of human encephalitis in South America, produced extensive myocardial necrosis with infiltration of mononuclear leukocytes in experimentally infected suckling hamsters.<sup>885</sup> Damaged myocytes were seen to contain numerous virus particles by electron microscopy. Myocardial lesions have also been described with infection by St. Louis encephalitis virus in suckling hamsters<sup>886</sup> and by Venezuelan equine encephalomyelitis virus in newborn mice.<sup>887</sup>

A febrile disease with myocardial lesions developed in rabbits experimentally infected with an agent thought to be a coronavirus. 888 Grossly, multiple red foci were seen throughout the epicardium and endocardium, and hydrothorax was present. Microscopically, multifocal myocardial necrosis with minimal accompanying inflammatory reaction was observed. Electron microscopy failed to demonstrate viral particles in the hearts.

## Viral Myocarditides in Birds

A disease occurred in geese in Europe that was termed infectious myocarditis or goose influenza. Intranuclear inclusion bodies were present in cardiac muscle cells. The causative virus was characterized as a par-

vovirus. A single outbreak of myocarditis, with accompanying intranuclear inclusion bodies in myocytes, was described in adult chickens at a research facility in Maryland. <sup>890</sup> The affected birds died unexpectedly with ascites. The hearts were pale grossly and had diffuse lymphocytic myocarditis with Feulgen-positive intranuclear inclusions in myocytes. Ultrastructural study showed virus particles 18–20 nm in diameter suggestive of parvovirus.

In chicks with experimentally induced avian encephalomyelitis, diffuse lymphocytic myocarditis was consistently present in the atria and affected the ventricular myocardium less frequently.<sup>891</sup>

Chicks experimentally infected with an arthritisinducing reovirus that was recovered from an adult chicken had extensive myocarditis, with infiltration of heterophils and mononuclear leukocytes.<sup>892</sup>

Focal nonsuppurative myocarditis was present in chickens with experimental infection with Newcastle disease.<sup>893</sup>

Myocarditis was a frequent finding in an outbreak of Eastern and Western encephalitis in chukar partridges in Florida. The affected hearts had multiple pale myocardial foci grossly and, microscopically, nonsuppurative myocarditis.<sup>894</sup>

Turkeys with experimental influenza A infection developed multifocal myocarditis. Multiple pale foci were evident grossly in the myocardium. Extensive ultrastructural alterations in myocytes were described, with myofibrillar lysis, mitochondrial alterations, and sarcolemmal disruption.

# Myocarditis in Tyzzer's Disease

Prominent myocardial lesions have been reported in several outbreaks of Tyzzer's disease in mice, rabbits, rats, and hamsters. <sup>896-900</sup> The gross lesions varied from bulging, large (0.2-0.5 cm in diameter) white foci in the myocardium of affected weanling Syrian hamsters to thin pale streaks in the left ventricular apical myocardium of nursing rabbits. <sup>896-900</sup> Microscopically, degeneration and necrosis of myocytes was accompanied by a mixed inflammatory cell infiltrate. Intact organisms of *Bacillus piliformis* were demonstrated in cardiac muscle cells by light and electron microscopy. <sup>899</sup>

#### Toxoplasmal Myocarditis

Toxoplasmosis occurs in a wide range of animal hosts. In clinical cases, disseminated lesions are often found in the myocardium. Cardiac lesions are described most commonly in dogs and cats. Scattered pale foci are seen grossly, and the microscopic findings are necrotizing myocarditis with scattered pseudocysts. 901 In

experimentally infected mice, multifocal myocardial necrosis with infiltration of mononuclear leukocytes was seen.<sup>902</sup>

#### Trypanosomal Myocarditis (Chagas' Disease)

Trypanosomiasis (Chagas' disease) is an important disease in animals in South America and is enzootic in wild animals in the southern United States. The experimental disease has been produced in mice, rabbits, monkeys, and dogs. Affected dogs in a Texas study died with evidence of right ventricular failure. He hearts had right ventricular and right atrial dilation with scattered pale foci in the myocardium. Microscopically, the lesions were those of necrotizing granulomatous myocarditis associated with scattered intracellular and extracellular amastigotes of Trypanosoma cruzi. In dogs with experimental chronic disease, microscopic lesions were demonstrated in the conduction system as well as in ordinary myocardium.

In experimental infection of mice, gross findings included cardiomegaly with right ventricular dilation, mural thrombi in the right atrium and right ventricle, hydrothorax, and pulmonary and hepatic congestion. 909,911,915 Microscopically and ultrastructurally, acute myocarditis with necrosis, neutrophilic infiltration and intramyocytic pseudocysts containing amastigotes were seen until 50 days after infection (Figures 76–79). Fibrosis accompanied by histiocytic invasion was present after 50 days, with the most severe damage in the right ventricular myocardium.

#### Summary

In this review we have attempted a comprehensive compilation of the cardiac morphologic changes that occur in spontaneous and experimental myocardial diseases of animals. Our coverage addresses diseases of mammals and birds and includes these diseases found in both domesticated and wild animals. A similar review of the myocardial diseases in this broad range of animal species has not been attempted previously. We have summarized and illustrated the gross, microscopic, and ultrastructural alterations for these myocardial diseases; and, whenever possible, we have reviewed their biochemical pathogenesis.

We have arranged the myocardial diseases for presentation and discussion according to an etiologic classification with seven categories. These include a group of idiopathic or primary cardiomyopathies recognized in man (hypertrophic, dilated, and restrictive types) and a large group of secondary cardiomyopathies with known causes, such as 1) inherited tendency; 2) nutritional deficiency; 3) toxicity; 4) physical injury

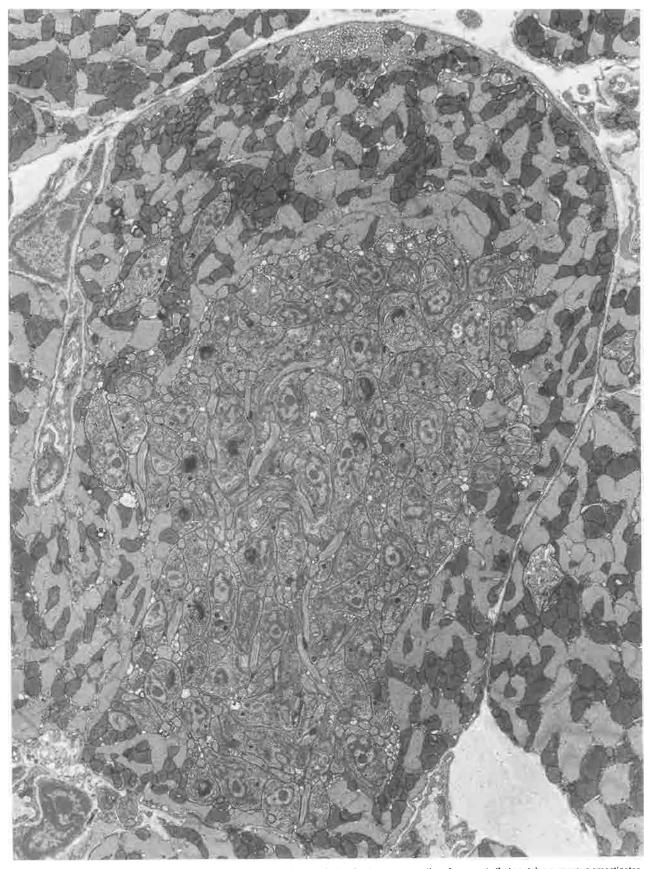

Figure 79—T cruzi myocarditis. Mouse. Low-magnification electron micrograph showing transverse section of a myocyte that contains numerous amastigotes of T cruzi that are beginning to differentiate into trypenosomal forms. Note the lack of structural abnormalities in cytoplasmic organelles of the invaded myocyte. One single parasite in evident in the cytoplasm of another myocyte (lower right). (x6000)

and shock; 5) endocrine disorders, and 6) myocarditides of viral, bacterial, and protozoal causation. Considerable overlap exists between each of the etiologic groups in the spectrum of pathologic alterations seen in the myocardium. These include various degenerative changes, myocyte necrosis, and inflammatory lesions. However, some diseases show rather characteristic myocardial alterations such as vacuolar degeneration in anthracycline cardiotoxicity, myofibrillar lysis in furazolidone cardiotoxicity, calcification in calcinosis of mice, glycogen accumulation in the glycogenoses, lipofuscinosis in cattle, fatty degeneration in erucic acid cardiotoxicity, myofiber disarray in hypertrophic cardiomyopathy, and lymphocytic inflammation with inclusion bodies in canine parvoviral myocarditis.

The myocardial diseases represent the largest group in the spectrum of spontaneous cardiac diseases of animals. Pericardial and endocardial diseases and congential cardiac diseases are seen less frequently; and, in contrast to man, coronary artery disease and myocardial ischemia are rather infrequent in animals. The present review shows clearly that the spectrum of myocardial diseases in animals is enlarging and that many newly recognized diseases are emerging and assuming considerable importance. For example, various heritable cardiomyopathies have recently been described in the KK mouse, cattle, and rats. Increasingly recognized myocardial diseases include cardiomyopathies in cats, dogs, and birds; anthracycline cardiotoxicity; furazolidone cardiotoxicity; ionophore cardiotoxicity; myocardial damage associated with central nervous system injuries; myocardial hypertrophy in hyperthyroid cats; and parvoviral myocarditis in dogs.

#### References

- Ayers KM, Jones SR: The cardiovascular system, Pathology of Laboratory Animals. Vol I. Edited by K Benirschke, FM Garner, TC Jones. New York, Springer-Verlag, 1978, pp 1-69
- Bajusz E: Hereditary cardiomyopathy: A new disease model. Am Heart J 1969, 77:686-696
- Bajusz E, Baker JR, Nixon CW, Homburger F: Spontaneous hereditary myocardial degeneration and congestive heart failure in a strain of Syrian hamster. Ann NY Acad Sci 1969, 156:105-129
- Bajusz E, Homburger F, Baker JR, Opie LH: The heart muscle in muscular dystrophy with special reference to involvement of the cardiovascular system in the hereditary myopathy of the hamster. Ann NY Acad Sci 1966, 138:213-229
- Bishop SP: Cardiovascular system, Spontaneous Animal Models of Human Disease. Vol I. Edited by EJ Andrews, BC Ward, NH Altman. New York, Academic Press, 1979, pp 39-79
- Factor SM, Minase T, Cho S, Dominitz R, Sonnenblick EH: Microvascular spasm in the cardiomyopathic Syrian hamster: A preventable cause of focal myocardial necrosis. Circulation 1982, 66:342-354
- 7. Factor SM, Sonnenblick EH: The pathogenesis of clin-

- ical and experimental congestive cardiomyopathies: Recent concepts. Prog Cardiovasc Dis 1985, 27:395-420
- 8. Hunter EG, Hughes V, White J: Cardiomyopathic hamsters, CHF146 and CHF147: A preliminary study. Can J Physiol Pharmacol 1984, 62:1423-1428
- Jasmin G, Eu HY: Cardiomyopathy of hamster dystrophy. Ann NY Acad Sci 1979, 317:46-58
- Liu S-K, Tilley LP: Animal models of primary myocardial diseases. Yale J Biol Med 1980, 53:191-211
- Sole MJ, Factor SM: Hamster cardiomyopathy: A genetically-transmitted sympathetic dystrophy? (Abstr) Univ Manitoba Med J 1984, 54:49
- Strobeck JE, Factor SM, Bhan A, Sole M, Liew CC, Fein F, Sonnenblick EH: Hereditary and acquired cardiomyopathies in experimental animals: Mechanical, biochemical, and structural features. Ann NY Acad Sci 1979, 317:59-87
- Büchner F, Onishi S, Wada A: Cardiomyopathy Associated with Systemic Myopathy: Genetic Defect of Actomyosin Influencing Muscular Structure and Function. Baltimore, Urban & Schwarzenberg, 1978, pp 7-95
- Jasmin G, Proschek L: Hereditary polymyopathy and cardiomyopathy in the Syrian hamster: I. Progression of heart and skeletal muscle lesions in the UM-X7.1 line. Muscle Nerve 1982, 5:20-25
- Wada A, Fushimi H, Takemura K, Inui Y, Onishi S: Cardiomyocytes in the embryonal stage of Syrian hamsters with a hereditary cardiomyopathy. J Mol Cell Cardiol 1977, 9:799-805
- Jasmin G, Solymoss B: Prevention of hereditary cardiomyopathy in the hamster by verapamil and other agents. Proc Soc Exp Biol Med 1975, 149:193-198
- agents. Proc Soc Exp Biol Med 1975, 149:193-198

  17. Lossnitzer K, Mohr W, Konrad A, Guggenmoos R: Hereditary cardiomyopathy in the Syrian golden hamster: Influence of verapamil as calcium antagonist, Cardiomyopathy and Myocardial Biopsy. Edited by M Kaltenbach, F Loogen, EGJ Olsen. New York, Springer-Verlag, 1978, pp 27-37

  18. Azari J, Brumbaugh P, Huxtable R: Prophylaxis by tau-
- Azari J, Brumbaugh P, Huxtable R: Prophylaxis by taurine in the hearts of cardiomyopathic hamsters. J Mol Cell Cardiol 1980, 12:1353-1366
- Factor SM, Cho S: Alpha adrenergic blockade of the cardiomyopathic Syrian hamster: Further evidence for the microvascular etiology of micronecrosis. (Abstr) Fed Proc 1983, 42:920
- York CM, Cantrell CR, Borum PR: Cardiac carnitine deficiency and altered carnitine transport in cardiomyopathic hamsters. Arch Biochem Biophys 1983, 221:526-533
- Malhotra A, Karell M, Scheuer J: Multiple cardiac contractile protein abnormalities in myopathic Syrian hamsters (BIO 53:58). J Mol Cell Cardiol 1985, 17:95-107
- Panagia V, Singh JN, Anand-Srivastava MB, Pierce GN, Jasmin G, Dhalla NS: Sarcolemmal alterations during the development of genetically determined cardiomyopathy. Cardiovasc Res 1984, 18:567-572
- Proschek L, Jasmin G: Hereditary polymyopathy and cardiomyopathy in the Syrian hamster. II. Development of heart necrotic changes in relation to defective mitochondrial function. Muscle Nerve 1982, 5:26-32
- 24. Saffitz JE, Barzilai B, Williamson E, Sedlis SP, Ahumada G, Sobel BE, Perez JE: Accumulation of calcium anteceding ultrastructural damage and its implication regarding pathogenesis of the Syrian hamster cardiomyopathy. (Abstr) J Am Coll Cardiol 1983, 1:583
- Wiegand V, Stroh E, Henniges A, Lossnitzer K, Kreuzer H: Altered distribution of myosin isoenzymes in the cardiomyopathic Syrian hamster (BIO 8.262). Basic Res Cardiol 1983, 78:665-670
- Hadlow WJ: Diseases of skeletal muscle, Comparative Neuropathology. Edited by JRM Innes, LZ Saunders. New York, Academic Press, 1962, pp 147-243

- Douglas WB: Murine muscular dystrophy,<sup>5</sup> Vol II, pp 86-90
- Harman PJ, Tassoni JB, Curtis RL, Hollinshead MB: Muscular dystrophy in the mouse, Muscular Dystrophy in Man and Animals. Edited by GH Bourne, MN Golarz. New York, Hafner Publishing Co, 1963, pp 407-456
- Meier H, Southard JL: Muscular dystrophy in the mouse caused by an allele at the dy-locus. Life Sci 1970, 9:137-144
- Russell ES, Silvers WK, Loosli R, Wolfe HG, Southard JL: New genetically homogeneous background for dystrophic mice and their normal counterparts. Science 1962, 135:1061-1062
- Forbes MS, Sperelakis N: Ultrastructure of cardiac muscle from dystrophic mice. Am J Anat 1972, 134:271-290
- 32. Jasmin G, Bajusz E: Myocardial lesions in strain 129 dystrophic mice. Nature 1962, 193:181-182
- Nishi S: A study on animal model for cardiomyopathy: Histopathological investigations of the heart in KK mice and dystrophic mice. J Clin Electron Microsc 1977, 10:77-108
- Camerini-Davalos RA, Oppermann W, Mittl R, Ehrenreich T: Studies of vascular and other lesions in KK mice. Diabetologia 1970, 6:324-329
- Dulin WE, Wyse BM: Diabetes in the KK mouse. Diabetologia 1970, 6:317-323
- Fujimoto K, Sakaguchi T, Ui M: Adrenergic mechanisms in the hyperglycaemia and hyperinsulinaemia of diabetic KK mice. Diabetologia 1981, 20:568-572
- Harnuro Y, Shino A, Suzuoki Z: Acute induction of soft tissue calcification with transient hyperphosphatemia in the KK mouse by modification in dietary contents of calcium, phosphorus, and magnesium. J Nutr 1970, 100:404-412
- 38. Nakamura M, Yamada K: Studies on a diabetic (KK) strain of the mouse. Diabetologia 1967, 3:212-221
- Saito K, Nishi S, Kashima T, Tanaka H: Histologic and ultrastructural studies on the myocardium in spontaneously diabetic KK mice: A new animal model of cardiomyopathy. Am J Cardiol 1984, 53:320-323
- Tomita Y: A histo-pathological study on the myocardial lesions in KK mice. With special reference to its causative factors and prevention of deteriorating the disease condition. J Nippon Med School 1984, 51:601-614
- ease condition. J Nippon Med School 1984, 51:601-614
  41. Ruben Z, Miller JE, Rohrbacher BA, Walsh GM: A potential model for a human disease: Spontaneous cardiomyopathy-congestive heart failure in SHR/N-cp rats. Human Pathol 1984, 15:902-903
- Czarnecki CM: Cardiomyopathy in turkeys. Comp Biochem Physiol 1984, 77A:591-598
- Hunsaker WB: Round heart disease in four commercial strains of turkeys. Poult Sci 1971, 50: 1720-1724
- Sautter JH, Newman JA, Kleven SH, Larsen CT: Pathogenesis of the round heart syndrome in turkeys. Avian Dis 1968, 12:614-628
- Jankus EF, Noren GR, Staley NA: Furazolidone-induced cardiac dilatation in turkeys. Avian Dis 1972, 16:958–961
- Onderka DK, Bhatnager R: Ultrastructural changes of sodium chloride-induced cardiomyopathy in turkey poults. Avian Dis 1982, 26:835-841
- Van Vleet JF, Ferrans VJ: Congestive cardiomyopathy induced in ducklings fed graded amounts of furazolidone. Am J Vet Res 1983, 44:76-85
- 48. Einzig S, Jankus EF, Moller JH: Round heart disease in turkeys: A hemodynamic study. Am J Vet Res 1972, 33-557-561
- Hunsaker WB, Robertson A, Magwood SE: The effect of round heart disease on the electrocardiogram and heart weight of turkey poults. Poult Sci 1971, 50: 1712-1720

- Magwood SE, Bray DF: Disease condition of turkey poults characterized by enlarged and rounded hearts. Can J Comp Med Vet Sci 1962, 26:268-272
- Noren GR, Staley NA, Jankus EF, Stevenson JE: Myocarditis in round heart disease of turkeys: A light and electron microscopic study. Virchows Arch [Pathol Anat] 1971, 352:285-295
- 52. Gough AW, Pinn S, Hulland TJ, Thomson RG, de la Iglesia F: Spontaneous cardiomyopathy: Histopathologic and ultrastructural alterations in turkey heart tissue. Am J Vet Res 1981, 42:1290-1297
- Czarnecki CM: Furazolidone-induced cardiomyopathy-Biomedical model for the study of cardiac hypertrophy and congestive heart failure. Avian Dis 1980, 24:120–138
- Czarnecki CM, Jankus EF: Observations on cardiac glycogen in spontaneous round heart disease. Avian Dis 1974, 18:614-618
- Limas CJ, Einzig S, Noren G: Contrasting effects of spontaneous and induced cardiomyopathy on the nucleoproteins of turkey hearts. Cardiovasc Res 1982, 16:263-268
- Limas CJ, Einzig S, Noren GR: Nucleoprotein changes in the hearts of cardiomyopathic turkeys. Cardiovasc Res 1982, 16:225-232
- Pierpont MM, Judd D, Borgwardt B, Noren GR, Staley NA, Einzig S: Carnitine alterations in spontaneous and drug-induced turkey congestive cardiomyopathy. Pediatr Res 1985, 19:415-420
- 58. Bogin E, Ratner D, Avidar Y: Biochemical changes in blood and tissues associated with round heart disease in turkey poults. Avian Pathol 1983, 12:437-442
- in turkey poults. Avian Pathol 1983, 12:437-442
  59. Einzig S, Staley NA, Mettler E, Nicoloff DM, Noren GR: Regional myocardial blood flow and cardiac function in a naturally occurring congestive cardiomyopathy of turkeys. Cardiovasc Res 1980, 14:396-407
  60. Staley NA, Noren GR, Einzig S, Rublein TG: Effect of
- Staley NA, Noren GR, Einzig S, Rublein TG: Effect of early propranolol treatment in an animal model of congestive cardiomyopathy: I. Mortality and Ca transport in sarcoplasmic reticulum. Cardiovasc Res 1984, 18:371-376
- Einzig S, Detloff BLS, Borgwardt BK, Staley NA, Noren GR, Benditt DG: Cellular electrophysiological changes in "round heart disease" of turkeys: A potential basis for dysrhythmias in myopathic ventricles. Cardiographysis Pag. 1981, 15:643-651.
- Cardiovasc Res 1981, 15:643-651
  62. Staley NA, Noren GR, Einzig S: Early alterations in the function of sarcoplasmic reticulum in a naturally occurring model of congestive cardiomyopathy. Cardiovasc Res 1981, 15:276-281
- 63. Dunnigan A, Noren GR, Einzig S, Benditt DG, Staley NA, Benson DW Jr: Inducible ventricular arrhythmias in a naturally occurring model of cardiomyopathy. Cardiovasc Res 1984, 18:645-650
- 64. Watanabe S, Akita T, Itakura C, Goto M: Evidence for a new lethal gene causing cardiomyopathy in Japanese black calves. J Hered 1979, 70:255-258
- Matsukawa K, Chihaya Y, Okada H, Ohtsuyama A: Hereditary cardiomyopathy in the dairy cattle: Pathomorphological study. Proceedings of the 4th Annual Meeting of the Federation of Asian Veterinary Association, Taipei, Taiwan (In press)
   Nomura T, Une Y, Shirota K: Dilated cardiomyopathy
- Nomura T, Une Y, Shirota K: Dilated cardiomyopathy in Holstein cattle. International Symposium on Cardiomyopathy and Myocarditis, December 12-15, 1984, Tokyo, Abstract S-33
- 67. Sonoda M, Takahashi K, Kurosawa T, Matsukawa K, Chiyada Y: Clinical and clinico-pathological studies on idiopathic congestive cardiomyopathy in cattle. Proceedings of the XII World Congress on Diseases of Cattle, 1982, pp 1187-1191
- 68. Martig J: Eine neue Herzerkrankung beim Rind (Abstr).

- Mitt Schweiz Verb Kunstl Besamung Schweiz Arbeitsgem 1983, 21:45
- 69. Martig J, Tschudi P, Perritaz C, Tontis A, Luginbühl H: Gehäufte Fälle von Herzinsuffizienz beim Rind: Vorläufige Mitteilung. Schweiz Arch Tierheilk 1982, 124:69-82
- 70. Cook RW: Cardiomyopathy and woolly hair coat in Poll Hereford calves. Australian Veterinary Association Yearbook. Edited by MG Cooper, JC Holt. 1981, p. 210
- 71. Walvoort HC: Glycogen storage diseases in animals and their potential value as models of human disease. J Inher Metab Dis 1983, 6:3-16
- 72. Edwards JR, Richards RB: Bovine generalized glycogenosis type II: A clinico-pathological study, Br Vet J 1979, 135:338-348
- 73. Howell J McC, Dorling PR, Cook RD: Generalised glycogenosis type II. Comp Pathol Bull 1983, 15:2-4 74. Howell J McC, Dorling PR, Cook RD, Robinson WF,
- Bradley S, Gawthorne JM: Infantile and late onset form of generalized glycogenosis type II in cattle. J Pathol 1981, 134:267-277
- 75. Jolly RD, Van-de-Water NS, Richards RB, Dorling PR: Generalized glycogenosis in beef Shorthorn cattleheterozygote detection. Aust J Exp Biol Med Sci 1977, 55:141-150
- 76. Manktelow BW, Hartley WJ: Generalized glycogen storage disease in sheep. J Comp Pathol 1975, 85:139-145
- 77. Murakami H, Takagi A, Nonaka S, Ishiura S, Sugita H, Mizutani M: Glycogenosis II in a Japanese quail. Exp Anim (Tokyo) 1980, 29:475-478
  78. Matsui T, Kuroda S, Mizutoni M, Kiuchi Y, Suzuki K,
- Ono T: Generalized glycogen storage disease in Japanese quail (Coturnix coturnix japonica). Vet Pathol 1983, 20:312-321
- 79. Mostafa IE: A case of glycogenic cardiomegaly in a dog. Acta Vet Scand 1970, 11:197-208

  80. O'Sullivan BM, Healy PJ, Fraser IR, Nieper RE, Whit-
- tle RJ, Sewell CA: Generalized glycogenosis in Brahman cattle. Aust Vet J 1981, 57:227-229
- 81. Richards RB, Edwards JR, Cook RD, White RR: Bovine generalized glycogenosis. Neuropathol Appl Neurobiol 1977, 3:45-56
- 82. Robinson WF, Howell J McC, Dorling PR: Cardiomyopathy in generalised glycogenosis type II in cattle. Cardiovasc Res 1983, 17:238-242 83. Walvoort HC, Slec RG, Koster JF: Canine glycogen stor-
- age disease type II: A biochemical study of an acid aglucosidase deficient Lapland dog. Biochim Biophys Acta 1982, 715:63-69
- 84. Walvoort HC, Van der Ingh TSGAM, Van Nes JJ: Glycogenosis type II in the dog (Abstr). Berl Munch Tierarztl Wochenschr 1981, 94:39
- 85. Ceh L, Hauge JG, Svenkerud R, Strande A: Glycogenosis type III in the dog. Acta Vet Scand 1976, 17:210-222 86. Otani T, Mochizuki H: Glycogen storage disease (III?)
- in a dog. Exp Anim (Tokyo) 1977, 26:172-173
- 87. Rafiquzzaman M, Svenkerud R, Strande A, Hauge JG: Glycogenosis in the dog. Acta Vet Scand 1976, 17: 196-209
- 88. Ball CR, Williams WL: Spontaneous and dietaryinduced cardiovascular lesions in DBA mice. Anat Rec 1965, 152:199-210
- 89. Brownstein DG: Genetics of dystrophic epicardial mineralization in DBA/2 mice. Lab Anim Sci 1983, 33:247-248
- 90. DiPaolo JA, Strong LC, Moore GE: Calcareous pericarditis in mice of several genetically related strains. Proc Soc Exp Biol Med 1964, 115:496-497
- 91. Eaton GJ, Custer RP, Johnson FN, Stabenow KT: Dystrophic cardiac calcinosis in mice. Genetic, hormonal and dietary influences. Am J Pathol 1978, 90:173-186

- 92. Galloway JH, Glover D, Fox WC: Relationship of diet and age to metastatic calcification in guinea pigs. Lab Anim Care 1964, 14:6-12
- 93. Highman B, Daft FS: Calcified lesions in C3H mice given purified low-protein diets. Arch Pathol 1951, 52:221-229
  94. Nabors CE, Ball CR: Spontaneous calcification in hearts
- of DBA mice. Anat Rec 1969, 164:153-162
- 95. Rings RW, Wagner JE: Incidence of cardiac and other soft tissue mineralized lesions in DBA/2 mice. Lab Anim Sci 1972, 22:344-352
- 96. Sparschu GL, Christie JR: Metastatic calcification in a guinea pig colony: A pathological survey. Lab Anim Care 1968, 18:520-526
- 97. Hulland TJ: Muscles and tendons, Pathology of Domestic Animals. 3rd edition. Vol 1. Edited by KFV Jubb, PC Kennedy, N Palmer. New York, Academic Press, 1985, pp 139-199
- 98. Bradley R, Duffell SJ: The pathology of the skeletal and cardiac muscles of cattle with xanthosis. J Comp Pathol 1982, 92:85-97
- 99. Duffell SJ, Edwardson R: Xanthosis in cattle. Vet Rec 1978, 102:269-270
- 100. Hayward AHS, Baker-Smith J: Xanthosis: An abnormal pigmentation of cattle. Vet Rec 1978, 102:96-97
- 101. Bradley R, Fell BF: Myopathies in animals, Disorders of Voluntary Muscle. Edited by J Walton. 4th edition.
- New York, Churchill Livingstone, 1981, pp 824-872 102. Hadlow WJ: Myopathies of animals, The Striated Muscle. International Academy of Pathology Monograph No. 12. Baltimore, Williams & Wilkins Co, Baltimore,
- 1973, pp 364-409 103. Jones TC, Hunt RD: Veterinary Pathology. 5th edition. Philadelphia, Lea & Febiger, 1983, pp 385-388, 925-927, 1044-1050, 1135-1161, 1250-1293

  104. Lannek N, Lindberg P: Vitamin E and selenium deficien-
- cies (VESD) of domestic animals. Adv Vet Sci Comp Med 1976, 19:127-164
- 105. Mason K: Effects of nutritional deficiency on muscle, The Structure and Function of Muscle. 2nd edition. Vol 4. Edited by GH Bourne. New York, Academic Press, 1973, pp 155-206
- 106. Mason KE, Horwitt MK: Effects of deficiency in animals, The Vitamins: Chemistry, Physiology, Pathology, Methods. Edited by WH Sebrell Jr, RS Harris. New York, Academic Press, 1972, pp 272-292
- 107. Nelson JS: Pathology of vitamin E deficiency, Vitamin E: A Comprehensive Treatise. Edited by LJ Machlin. New York, Marcel Dekker, 1980, pp 397-428
- 108. Robinson WF, Maxie MG: The cardiovascular system, 97 Vol 3, pp 1–81
- 109. Shamberger RJ: Selenium deficiency diseases in animals, Biochemistry of Selenium. New York, Plenum Press, 1983, pp 31-58
- 110. Subcommittee on Selenium, Committee on Animal Nutrition, Board on Agriculture, National Research Council. Selenium in Nutrition. Revised edition. Washington, DC, National Academy Press, 1983, pp 77-106
- 111. Telford IR: Experimental Muscular Dystrophies in Animals: A Comparative Study. Springfield, IL, Charles
- C Thomas, 1971, pp 3-243 112. Underwood EJ: Selenium, Trace Elements in Human and Animal Nutrition. 4th edition. New York, Academic
- Press, 1977, pp 302–346

  113. Cheville NF: The pathology of vitamin E deficiency in the chick. Pathol Vet 1966, 3:208–225
- 114. Gries CL, Scott ML: Pathology of selenium deficiency in the chick. J Nutr 1972, 102:1287-1296

  115. Jungherr EL: Ten year incidence of field encephalomala-
- cia in chicks and observations on its pathology. Ann NY Acad Sci 1959, 52:104-112

- Wolf A, Pappenheimer AM: The histopathology of nutritional encephalomalacia of chicks. J Exp Med 1931, 54:399-406
- Young PA, Taylor JJ, Yu W-H, Yu MC, Tureen LL: Ultrastructural changes in chick cerebellum induced by vitamin E deficiency. Acta Neuropathol 1973, 25:149-160
- 118. Yu W-H, Yu MC, Young PA: Ultrastructural changes in the cerebrovascular endothelium induced by a diet high in linoleic acid and deficient in vitamin E. Exp Mol Pathol 1974, 21:289-299
- Schougaard H, Basse A, Gessel-Nielson G, Simesen MG: Nutritional muscular dystrophy (NMD) in foals. Nord Vet Med 1972, 24:67-84
- Vet Med 1972, 24:67-84

  120. Van Vleet JF: Experimentally induced vitamin Eselenium deficiency in the growing dog. J Am Vet Med Assoc 1975, 166:769-774
- 121. Muth OA, Weswig PH, Whanger PD, Oldfield JE: Effect of feeding selenium-deficient ration to the subhuman primate (Saimiri sciureus). Am J Vet Res 1971, 32: 1603-1605
- 122. Dennis JM, Alexander RW: Nutritional myopathy in a cat. Vet Rec 1982, 111:195-196
- Gershoff SN, Norkin SA: Vitamin E deficiency in cats.
   J Nutr 1962, 77:303-308
- Lin CT, Chen LH: Ultrastructural and lysosomal enzyme studies of skeletal muscle and myocardium in rats with long-term vitamin E deficiency. Pathology 1982, 14:375-382
- 125. Machlin LJ, Filipski R, Nelson J, Horn LR, Brin M: Effects of a prolonged vitamin E deficiency in the rat. J Nutr 1977, 107:1200-1208
- 126. Porta EA, de la Iglesia FA, Hartroft WS: Studies on dietary hepatic necrosis. Lab Invest 1968, 18:283-297
- Nordstoga K: Muscular and myocardial degeneration in rapidly growing male mink kits. Acta Vet Scand 1983, 24:321-324
- Stowe HD, Whitehair CK: Gross and microscopic pathology of tocopherol-deficient mink. J Nutr 1963, 81: 287-300
- Hoekstra WG: Biochemical function of selenium and its relation to vitamin E. Fed Proc 1975, 34:2083-2089
- Van Vleet JF: Amounts of twelve elements required to induce selenium-vitamin E deficiency in ducklings. Am J Vet Res 1982, 43:851-857
- 131. Van Vleet JF: Amounts of eight combined elements required to induce selenium-vitamin E deficiency in ducklings and protection by supplements of selenium and vitamin E. Am J Vet Res 1982, 43:1049-1055
- 132. Van Vleet JF, Boon GD, Ferrans VJ: Induction of lesions of selenium-vitamin E deficiency in weanling swine fed silver, cobalt, tellurium, zinc, cadmium, and vanadium. Am J Vet Res 1981, 42:789-799
- 133. Van Vleet JF, Boon GD, Ferrans VJ: Induction of lesions of selenium-vitamin E deficiency in ducklings fed silver, copper, cobalt, tellurium, cadmium, or zinc: Protection by selenium or vitamin E supplements. Am J Vet Res 1981, 42:1206-1217
- 134. Liu SK, Dolensek EP, Tappe JP, Stover J, Adams CR: Cardiomyopathy associated with vitamin E deficiency in seven gelada baboons. J Am Vet Med Assoc, 1984, 185:1347-1350
- Bradley R: Selenium deficiency and bovine myopathy. Vet Annu 1975, 15:27-36
- 136. Grant CA: Morphological and etiological studies of dietetic microangiopathy in pigs ("mulberry heart disease") Acta Vet Scand (Suppl 2) 1961, 2:1-107
- 137. McMurray CH, Rice DA, Kennedy S: Experimental models for nutritional myopathy, Biology of Vitamin E. London, Pitman Books, 1983, pp 201-223
- Nafstad I, Tollersrud S: The vitamin E-deficiency syndrome in pigs: I. Pathological changes. Acta Vet Scand 1970, 11:452-480

- 139. Obel AL: Studies on the morphology and etiology of so-called toxic liver dystrophy (hepatosis dietetica) in swine. Acta Pathol Microbiol Scand (Suppl) 1953, 94:1-118
- Scott ML, Olson G, Krook L, Brown WR: Seleniumresponsive myopathies of myocardium and of smooth muscle in the young poult. J Nutr 1967, 91:573-583
- Van Vleet JF: Comparative efficacy of five supplementation procedures to control selenium-vitamin E deficiency in swine. Am J Vet Res 1982, 43:1180-1189
- 142. Van Vleet JF, Carlton W, Olander HJ: Hepatosis dietetica and mulberry heart disease associated with selenium deficiency in Indiana swine. J Am Vet Assoc 1970, 157:1208-1219
- Vawter LR, Records E: Muscular dystrophy (white muscle disease) in young calves. J Am Vet Med Assoc 1947, 110:152-157
- 144. Van Vleet JF, Ferrans VJ, Ruth GR: Ultrastructural alterations in nutritional cardiomyopathy of selenium-vitamin E deficient swine: I. Fiber lesions. Lab Invest 1977, 37:188-200
- 145. Van Vleet JR, Ferrans VJ, Ruth GR: Ultrastructural alterations in nutritional cardiomyopathy of selenium-vitamin E deficient swine: II. Vascular lesions. Lab Invest 1977, 37:201-211
- 146. Van Vleet JF, Ferrans VJ: Ultrastructural alterations in gizzard smooth muscle of selenium-vitamin E-deficient ducklings. Avian Dis 1977, 21:531-542
- Van Vleet JF, Ferrans VJ: Myocardial ultrastructural alterations in ducklings fed tellurium. Am J Vet Res 1982, 43:2000-2009
- 148. Chen XS: Selenium and Keshan disease. Ann NY Acad Sci 1982, 393:224-225
- 149. Chen X, Yang G, Chen J, Chen X, Wen Z, Ge K: Studies on the relations of selenium and Keshan disease. Biol Trace Elem Res 1980, 2:91-107
- Trace Elem Res 1980, 2:91-107
  150. Ge K, Xue A, Bai J, Wang S: Keshan disease: An endemic cardiomyopathy in China. Virchows Arch Pathol Anat, 1983, 401:1-15
- Gu B: Pathology of Keshan disease. A comprehensive review. Chin Med J 1983, 96:251-261
- 152. Levander OA: Clinical consequences of low selenium intake and its relationship to vitamin E. Ann NY Acad Sci 1982, 393:70-82
- Li G, Wang F, Kang D, Li C: Keshan Disease: An endemic cardiomyopathy in China. Human Pathol 1985, 16:602-609
- 154. Yu W-H: A study of nutritional and bio-geochemical factors in the occurrence and development of Keshan disease. Jpn Circ J 1982, 46:1201-1207
- 155. Collip PJ, Chen SY: Cardiomyopathy and selenium deficiency in a two-year-old girl. N Engl J Med 1981, 304:1304-1305
- 156. Fleming CR, Lie JT, McCall JT, O'Brien JR, Baillie EE, Thistle JL: Selenium deficiency and fatal cardiomyopathy in a patient on home parenteral nutrition. Gastroenterology 1982, 83:689-693
- 157. Johnson RA, Baker SS, Fallon JT, Maynard EP, Ruskin JN, Wen Z, Ge K, Cohen HJ: An occidental case of cardiomyopathy and selenium deficiency. N Engl J Med 1981, 304:1210-1212
- Dische MR, Porro RS: The cardiac lesions in Bassen-Kornzweig syndrome. Am J Med 1970, 49:568-571
- Hide DW, Martlew R: Cystic fibrosis and myocardial fibrosis. Arch Dis Child 1977, 52:163
- Nezelof C, LeSec G: Multifocal myocardial necrosis and fibrosis in pancreatic diseases of children. Pediatrics 1979, 63:361-368
- 161. Saito K, Matsumoto S, Yokoyama T, Okaniwa M, Kamoshita S: Pathology of chronic vitamin E deficiency in fatal familial intrahepatic cholestasis (Byler's disease). Virchows Arch [Pathol Anat] 1982, 396:319-330

- 162. Darrow DC, Miller HC: The production of cardiac lesions by repeated injections of deoxycorticosterone acetate. J Clin Invest 1942, 21:601-612
- 163. Follis RH Jr, Orent-Keiles E, McCollum EV: The production of cardiac and renal lesions in rats by a diet extremely deficient in potassium. Am J Pathol 1942, 18:29-35
- French JE: A histological study of the heart lesions in potassium-deficient rats. Arch Pathol 1952, 53:485-496
- Macpherson CR: Myocardial necrosis in the potassiumdepleted rat: A reassessment. Br J Exp Pathol 1956, 37:279-285
- Molnar Z, Larsen K, Spargo B: Cardiac changes in the potassium-depleted rat. Arch Pathol 1962, 74:339-347
- Newberne PM: Cardiorenal lesions of potassium depletion steroid therapy in the rat. Am J Vet Res 1964, 25:1256-1265
- 168. Poche R: Submikroskopische Beitrage zur Pathologie der Herzmuskelzelle bei Phosphorvergiftung, Hypertophie, Atrophie und Kaliummangel. Virchows Arch [Pathol Anat] 1958, 331:165-248
- Šarkar K, Levine DZ: Repair of the myocardial lesion during potassium repletion of kaliopenic rats: An ultrastructural study. J Mol Cell Cardiol 1979, 11:1165-1172
- 170. Sarkar K, Levine DZ: Persistence of a basal lamina-like structure following DOCA-induced myofibrillar degeneration in rats. Cardiology 1976, 61:112-121
- 171. Schrader GA, Prickett CO, Salmon WD: Symptomatology and pathology of potassium and magnesium deficiencies in the rat. J Nutr 1937, 14:85-110
- Tate CL, Bagdon WJ, Bokelman DL: Morphologic abnormalities in potassium-deficient dogs. Am J Pathol 1978, 93:103-116
- 173. Thomas RM, Mylon E, Winternitz MC: Myocardial lesions resulting from dietary deficiency. Yale J Biol Med 1940, 12:345-360
- Tucker VL, Hanna H, Kaiser CJ, Darrow DC: Cardiac necrosis accompanying potassium deficiency and administration of corticosteroids. Circ Res 1963, 13:420-431
- 175. Sykes JF, Moore LA: Lesions of the Purkinje network of the bovine heart as a result of potassium deficiency. Arch Pathol 1942, 33:467-471
- 176. Bennetts HW, Beck AB, Harley R: The pathogenesis of "falling disease": Studies on copper deficiency in cattle. Aust Vet J 1948, 24:237-244
- 177. Bennetts HW, Hall HTB: "Falling disease" of cattle in the southwest of western Australia. Aust Vet J 1939, 15:152-159
- 178. Bennetts HW, Harley R, Evans ST: Studies on copper deficiency of cattle: The fatal termination ("falling disease"). Aust Vet J 1942, 18:50-63
- Van den Ingh TSGAM, Lenghaus C: Myocardfibrose: cen geval van falling disease. Tijdschr Diergeneesk 1975, 100:327-329
- Coulson WF: Copper deficiency, with special reference to the cardiovascular system. Methods Achiev Exp Pathol 1972, 6:111-138
- 181. Shields GS, Coulson WF, Kimball DA, Carnes WH, Cartwright GE, Wintrobe MM: Studies on copper metabolism: XXXII. Cardiovascular lesions in copperdeficient swine. Am J Pathol 1962, 41:603-621
- 182. Waisman J, Cancilla PA, Coulson WF: Cardiovascular studies on copper-deficient swine: XIII. The effect of chronic copper deficiency on the cardiovascular system of miniature pigs. Lab Invest 1969, 21:548-554
- of miniature pigs. Lab Invest 1969, 21:548-554

  183. Hunt CE, Carlton WW: Cardiovascular lesions associated with experimental copper deficiency in the rabbit. J Nutr 1965, 87:385-393
- Datta BN, Silver MD: Cardiomegaly in chronic anemia in rats: An experimental study including ultrastructural,

- histometric, and stereologic observations. Lab Invest 1975, 32:503-514
- Datta BN, Silver MD: Cardiomegaly in chronic anemia in rats: Gross and histologic features. Ind J Med Res 1976, 64:447-458
- Dawson R, Milne G, Williams RB: Changes in the collagen of rat heart in copper-deficiency-induced cardiac hypertrophy. Cardiovasc Res 1982, 16:559-565
- Goodman JR, Warshaw JB, Dallman PR: Cardiac hypertrophy in rats with iron and copper deficiency: quantitative contribution of mitochondrial enlargement. Pediat Res 1970, 4:244-256
- 188. Kelly WA, Kesterson JW, Carlton WW: Myocardial lesions in the offspring of female rats fed a copper deficient diet. Exp Mol Pathol 1974, 20:40-56
- Lee JC, Fagenholz SA, Downing SE: Cardiac dimensions in severely anemic neonatal pigs. Am J Vet Res 1983, 44:1940-1942
- Kincaid SA, Carlton WW: Experimental copper deficiency in laboratory mice. Lab An Sci 1982, 32: 491-494
- Brown ML, McGrath JJ: Thiamine deficiency and experimental cardiac necrosis. Proc Soc Exp Biol Med 1970, 135:735-738
- 192. Loew FM: Effect of nutrient deficiencies in animals: thiamin, CRC Handbook series in Nutrition and Food. Section E: Nutritional Disorders. Vol II. Edited by M Rechcigl Jr. West Palm Beach, Florida, CRC Press, 1978, pp. 3-25
- pp 3-25
  193. Davies MJ, Jennings RB: The ultrastructure of the myocardium in the thiamine-deficient rat. J Pathol 1970, 102:87-95
- Follis RH Jr, Miller MH, Wintrobe MM, Stein HJ: Development of myocardial necrosis and absence of nerve degeneration in thiamine deficiency in pigs. Am J Pathol 1943, 19:341–357
- Swank RL: Avian thiamine deficiency. A correlation of the pathology and clinical behavior. J Exp Med 1940, 71:683-708
- 196. Evans CA, Carlson WE, Green RG: The pathology of Chastek paralysis in foxes: A counterpart of Wernicke's hemorrhagic polioencephalitis of man. Am J Pathol 1942, 18:79-91
- Swank RL, Porter RR, Yeomans A: The production and study of cardiac failure in thiamin-deficient dogs. Am Heart J 1941, 22:154-168
- 198. Bozner A, Knieriem HJ, Meesen H, Reinauer H: Die Ultrastruktur und Biochemie des Herzmuskels der Ratte im Thiaminmangel und nach einer Gabe von Thiamin. Virchows Arch Zellpathol 1969, 2:125-143
- Suzuki T: Electron microscopic study on myocardial lesions in thiamine deficient rats. Tohoku J Exp Med 1967, 91:249-255
- 200. Heggtveit HA: The cardiomyopathy of magnesiumdeficiency, Electrolytes and Cardiovascular Diseases. Edited by E Bajusz. New York, S Karger, 1965, pp 204-220
- Heggtveit HA, Herman L, Mishra RK: Cardiac necrosis and calcification in experimental magnesium deficiency. Am J Pathol 1964, 45:757-782
- Heggtveit HA, Nadkarni BB: Ultrastructural pathology of the myocardium. Methods Achiev Exp Pathol 1971, 5:474-517
- 203. Heroux O, Peter D, Heggtveit A: Long-term effect of suboptimal dietary magnesium on magnesium and calcium contents of organs, on cold tolerance and on lifespan, and its pathological consequences in rats. J Nutr 1977, 107:1640-1652
- 204. Hirota Y, Thorp K, Abelmann WH: Protective effect of coexistent thiamine deficiency upon the experimental cardiomyopathy associated with acute magnesium

- deficiency in the Syrian Golden Hamster. Recent Adv Stud Card Struct Metab 1975, 10:695-706
- 205. Mishra RK: Studies on experimental magnesium deficiency in the albino rat: 8. The influence of stress on cardiac and renal lesions in rats on Mg-deficient diet. Rev Can Biol 1960, 19:175-180
- 206. Vitale JJ, Hellerstein EE, Nakamura M, Lown B: Effects of magnesium-deficient diet upon puppies. Circ Res 1961, 9:387-394
- 207. Wener J, Pintor K, Simon MA, Matola R, Friedman R, Maymen A, Schucher R: The effects of prolonged hypomagnesemia on the cardiovascular system in young dogs. Am Heart J 1964, 67:221-231
- 208. Chauhan S, Nayak NC, Ramalingaswami V: The heart and skeletal muscle in experimental protein malnutrition in rhesus monkeys. J Pathol Bacteriol 1965. 90:301-309
- 209. Abel RM: Nutritional aspects of myocardial disease, Drug-Induced Heart Disease. Edited by MR Bristow. New York, Elsevier/North Holland Biomedical Press, 1980, pp 341-357
- 210. Abel RM, Grimes JB, Alonso D, Alonso M, Gay WA Jr: Adverse hemodynamic and ultrastructural changes in dog hearts subjected to protein-calorie malnutrition. Am Heart J 1979, 97:733-744
- 211. McKinney B: Studies on the experimental production of endomyocardial fibrosis and cardiomegaly of unknown origin by dietary means. Am Heart J 1975, 90:206-214
- 212. Reid JVO, Berjak P: Dietary production of myocardial fibrosis in the rat. Am Heart J 1966, 71:240-250
- 213. McKinney B: Endocardial changes produced in Patus monkeys by the ablation of cardiac lymphatics and the administration of a plantain diet. Am Heart J 1976, 91:484-491
- 214. McKinney B, Crawford MA: Fibrosis in guinea pig heart produced by plantain diet. Lancet 1965, 2:880-882
- 215. Kesten HD, Salcedo J Jr, Stetten DW Jr: Fatal myocarditis in choline deficient rats fed ethyl laurate. J Nutr 1945, 29:171-177
- 216. Rabin ER, Melnick JL: Experimental acute myocarditis. Prog Cardiovasc Dis 1964, 7:65-72
- 217. Salmon WD, Newberne PM: Cardiovascular disease in choline-deficient rats. Effects of choline deficiency, nature and level of dietary lipids and proteins, and duration of feeding on plasma and liver lipid values and cardiovascular lesions. Arch Pathol 1962, 73:190-209
- 218. Wilgram GF: Cardiovascular changes induced in cholinedeficient rats by growth hormone. Ann NY Acad Sci 1959, 72:863-869
- 219. Wilgram GF, Hartroft WS: Pathogenesis of fatty and sclerotic lesions in the cardiovascular system of cholinedeficient rats. Brit J Exp Pathol 1955, 36:298-305
- 220. Wilgram GF, Hartroft WS, Best CH: Dietary choline and the maintenance of the cardiovascular system in rats. Brit Med J 1954, 2:1-5 221. Roberts WC, Ferrans VJ: Pathologic anatomy of the
- cardiomyopathies (idiopathic dilated and hypertrophic types, infiltrative types and endomyocardial disease with and without eosinophilia). Hum Pathol 1975, 6:287-342
- 222. Ciro E, Maron BJ, Roberts WC: Coexistence of asymmetric left ventricular hypertrophy in a family with hypertrophic cardiomyopathy. Am Heart J 1982, 104:643-646
- Eslami B, Aryanpur I, Tabaeezadeh AJ, Alipour M, Nazarian I, Shakibi JG: Midventricular obstruction. Jpn Heart J 1979, 20:117-126
- 224. Falicov RE, Resnekov L, Bharati S, Lev M: Midventricular obstruction: A variant of obstructive cardiomyopathy. Am J Cardiol 1976, 37:432-437
- Maron BJ, Bonow RO, Seshagiri TNR, Roberts WC, Epstein SE: Hypertrophic cardiomyopathy with ventric-

- ular septal hypertrophy localized to the apical region of the left ventricle (apical hypertrophic cardiomyopathy). Am J Cardiol 1982, 49:1838-1848
- 226. Yamaguchi F, Nishijo T, Umeda T, Machii K: Hypertrophic nonobstructive cardiomyopathy with giant negative T waves (apical hypertrophy): Ventriculographic and echocardiographic features in 30 patients. Am J Cardiol 1979, 44:401-412
- 227. Ferrans VJ, Rodriguez ER: Specificity of light and electron microscopic features of hypertrophic obstructive and nonobstructive cardiomyopathy: Qualitative, quantitative and etiologic aspects. Eur Heart J (Suppl F) 1983, 4:9-22
- 228. Maron BJ, Gottdiener JS, Bonow RO, Epstein SE: Hypertrophic cardiomyopathy with unusual locations of left ventricular hypertrophy undetectable by M-mode echocardiography. Circulation 1981, 63:409-417
- 229. Maron, BJ, Gottdiener, JS, Epstein, SE: Patterns and significance of distribution of left ventricular hypertrophy in hypertrophic cardiomyopathy: A wide angle, two dimensional echocardiographic study of 125 patients. Am J Cardiol 1981, 48:418-428
- 230. Tilley LP, Liu S-K, Fox PR: Myocardial disease. Textbook of Veterinary Internal Medicine. Diseases of the Dog and Cat. 2nd edition Vol 1. Edited by SJ Ettinger, Philadelphia, WB Saunders, 1983, pp 1029-1051
- 231. Hsu FS, Du S-J: Cardiac diseases in swine. Pig Model for Biomedical Research. Edited by HR Roberts and WJ Dodds. Pig Research Institute, Taiwan, Republic of
- China 1982, pp 134-143 232. Liu S-K: Cardiac disease in the dog and cat,<sup>231</sup> pp 110-133
- 233. Liu S-K: Pathology of feline heart diseases. Vet Clin N Am 1977, 7:323-339
- 234. Liu S-K: Acquired cardiac lesions leading to congestive heart failure in the cat. Am J Vet Res 1970, 31:2071-2088
- 235. Liu S-K, Maron BJ, Tilley LP: Feline hypertrophic cardiomyopathy. Gross anatomic and quantitative histologic features. Am J Pathol 1981, 102:388-395
- Liu S-K, Maron BJ, Tilley LP: Canine hypertrophic car-diomyopathy. J Am Vet Med Assoc 1979, 174:708-713
- 237. Liu S-K, Maron BJ, Tilley LP: Hypertrophic cardiomyopathy in the dog. Am J Pathol 1979, 94:497-508
- 238. Liu S-K, Tashjian RJ, Patmak AK: Congestive heart failure in the cat. J Am Vet Med Assoc 1970, 156:1319-1330
- 239. Liu S-K, Tilley LP: Animal models of primary myocar-
- dial diseases. Yale J Biol Med 1980, 53:191-211 240. Maron BJ, Liu S-K, Tilley LP: Spontaneously occurring hypertrophic cardiomyopathy in dogs and cats: A potential animal model of a human disease. Hypertrophic Cardiomyopathy. Edited by M Kaltenbach, SE
- Epstein. Berlin, Springer-Verlag, 1982, pp 73-87 241. Tilley LP, Liu S-K: Cardiomyopathy in the dog. Recent Adv Stud Card Struct Metab 1975, 10:641-653
- 242. Tilley LP, Liu S-K, Gilbertson SR, Wagner BM, Lord PF: Primary myocardial disease in the cat. A model for human cardiomyopathy. Am J Pathol 1977, 86:494-522
- 243. Boyden PA, Tilley LP, Albala A, Liu S-K, Fenoglio JJ Jr, Wit AL: Mechanisms for atrial arrhythmias associated with cardiomyopathy: A study of feline hearts with primary myocardial disease. Circulation 1984, 69:1036-1047
- 244. Van Vleet JF, Ferrans VJ, Weirich WE: Pathologic alterations in hypertrophic and congestive cardiomyopa-
- thy of cats. Am J Vet Res 1980, 41:2037-2048 245. Maron BJ, Nichols PF III, Pickle LW, Wesley RY Mulvihill JJ: Patterns of inheritance in hypertrophic cardiomypathy: Assessment by M-mode and two-dimensional echocardiography. Am J Cardiol, 1984 53:1087-1094
- 246. Perloff AK: Pathogenesis of hypertrophic cardiomyopathy: Hypotheses and speculations. Am Heart J 1981, 101:219-226

- 247. Ferrans VJ, Rodriguez ER: The pathology of the cardiomyopathies. The Cardiomyopathies. Edited by TD Giles. New York, Wright PSG, 1986 (In press)
- 248. Laks MM, Morady F, Swan HJC: Myocardial hypertrophy produced by chronic infusion of subhypertensive doses of norepinephrine in the dog. Chest 1973, 64:75-78
- 249. Raum WJ, Laks MM, Garner D, Swerdloff RS: βadrenergic receptor and cyclic AMP alterations in the canine ventricular septum during long-term norepinephrine infusion: Implications for hypertrophic cardiomyopathy. Circulation 1983 68:693-699
- 250. Fincel TJ, Hill BL: A review of primary cardiomyopathy in the cat. Iowa State Univ Vet 1983, 45:118-124
- 251. Kimman TG, Van der Molen EJ: Patholoog anatomische bevindingen bij negentien Katten mit idiopathische cardiomyopathie. Tijdschr Diergeneeskd 1984, 109:132-141
- 252. Rozengurt N, Hayward AHS: Primary myocardial disease of cats in Britain: Pathological findings in twelve cases. J Small Anim Pract 1984, 25:617-626
- 253. Calvert CA, Chapman WL Jr, Toal RL: Congestive cardiomyopathy in Doberman Pinscher dogs. J Am Vet Med Assoc 1982, 181:598-602
- 254. Darke PGG, Else RW: Canine cardiomyopathy. Vet
- Annu 1984, 24:237-249
  255. Ettinger SJ, Suter PF: Acquired diseases of the myocardium. Canine Cardiology. Philadelphia, WB Saunders, 1970, pp 383-402
- 256. Gooding JP, Robinson WF, Wyburn RS, Cullen LK: A cardiomyopathy in the English Cocker Spaniel: A clinico-pathological investigation. J Small Anim Pract 1982, 23:133-149
- 257. Hazlett MJ, Maxie MG, Allen DG, Wilcock BP: A retrospective study of heart disease in Doberman Pinscher dogs. Can Vet J 1983, 24:205-210
- 258. Hill BL: Canine idiopathic congestive cardiomyopathy. Compend Contin Educ Pract Vet 1981, 3:615-621
- 259. Lombard CW: Echocardiographic and clinical signs of canine dilated cardiomyopathy. J Small Anim Pract 1984, 25:59-70
- 260. Sandusky GE Jr, Capen CC, Kerr KM: Histological and ultrastructural evaluation of cardiac lesions in idiopathic cardiomyopathy in dogs. Can J Comp Med 1984, 48:81-86
- 261. Staaden RV: Cardiomyopathy of English Cocker Spaniels. J Am Vet Med Assoc 1981, 178:1289-1292
- 262. Van Vleet JF, Ferrans VJ, Weirich WE: Pathologic alterations in congestive cardiomyopathy of dogs. Am J Vet Res 1981, 42:416-424
- 263. Harpster NK: Boxer cardiomyopathy. Current Veterinary Therapy VIII. Small Animal Practice. Philadel-phia, WB Saunders, 1983, pp 329-337
- 264. Detweiler DK, Glickman LT: Parvovirus-induzierte Kardiomyopathie: Eine Hypothese. Kleintierpraxis 1983, 28:295-298
- 265. Sandusky GE, Cho D-Y: Congestive cardiomyopathy in a dog associated with pregnancy. Cornell Vet 1984,
- 266. Walsh JJ, Burch GE, Black WC, Ferrans VJ, Hibbs RG: Idiopathic myocardiopathy of the puerperium (post-
- partal heart disease). Circulation 1965, 32:19-31 267. Fauci AS, Harley JB, Roberts WC, Ferrans VJ, Gralnick HR, Bjornson BH: The idiopathic hypereosinophilic syndrome (HES): Clinical, pathophysiologic and therapeutic considerations. Ann Intern Med 1982, 97:78-92
- 268. Liu S-K, Fox PR, Tilley LP: Excessive moderator bands in the left ventricle of 21 cats. J Am Vet Med Assoc 1982, 180:1215-1219
- 269. Boorman GA, Hollander CF: Spontaneous lesions in

- the female WAG/Rij (Wistar) rat. J Gerontol 1973, 28:152-159
- 270. Boorman GA, Zurcher C, Hollander CF, Feron VJ: Naturally occurring endocardial disease in the rat. Arch Pathol 1973, 96:39-45
- 271. Burek JD: Cardiovascular system. Pathology of Aging Rats. West Palm Beach, Florida, CRC Press, 1978, pp 75 - 94
- 272. Lewis DJ: Sub-endocardial fibrosis in the rat: A light and electron microscopical study. J Comp Pathol 1980, 90:577-583
- 273. Saegusa J, Kawai K: Six cases of endocardial disease in the rat. Jap J Vet Sci 1982, 44:961-966
- 274. Mayer D, Bannasch P: Endomyocardial fibrosis in rats treated with N-nitrosomorpholine. Virchows Arch Pathol Anat 1983, 401:129-135
- 275. Fishbein MD, Ferrans VJ, Roberts WC: Histologic and ultrastructural features of primary and secondary endocardial fibroelastosis. Arch Pathol Lab Med 1977; 101:49-51
- 276. Paasch LH, Zook BC: The pathogenesis of endocardial fibroelastosis in Burmese cats. Lab Invest 1980, 42:197-204
- 277. Zook BC, Paasch LH: Endocardial fibroelastosis in Burmese cats. Am J Pathol 1982, 106:435-438
- 278. Zook BC, Paasch LH, Chandra RS, Casey HW: The comparative pathology of primary endocardial fibroelastosis in Burmese cats. Virchows Arch [Pathol Anat] 1981, 390:211-227
- 279. Harpster NK: Cardiovascular diseases of the domestic
- cat. Adv Vet Sci Comp Med 1977, 21:39-74
  280. Zook BC: Some spontaneous cardiovascular lesions in dogs and cats. Adv Cardiol 1974, 13:148-168
- 281. Miller AJ, Pick R, Katz LN: Ventricular endomyocardial changes after impairment of cardiac lymph flow in dogs. Br Heart J 1963, 25:182-189
- 282. St. Geme JW Jr, Davis CW, Noren GR: An overview of primary endocardial fibroelastosis and chronic viral cardiomyopathy. Perspect Biol Med 1974, 17:495-505
- 283. St. Geme JW Jr, Peralta H, Farias E, Davis CW, Noren GR: Experimental gestational mumps virus infection and endocardial fibroelastosis. Pediatrics 1971, 48:821-826
- 284. Levin S: Parvovirus: A possible etiologic agent in cardiomyopathy and endocardial fibroelastrosis. Hum Pathol 1980, 11:404-405
- 285. Blaxland JD, Markson LM: Toxic heart degeneration, or "round heart disease" of poulty. Ir Vet J 1947, 103:401-405
- 286. Fischel WG: Enzootic fatal syncope (toxic heart degeneration) in fowl. Aust Vet J 1946, 22:144-149
- 287. Franze F: Beobachtungen über herztodähnliche Erkrankungen bei Jungenten. Monatsch Veterinaermed 1961, 16:109-110
- 288. Kilian JG, Babcock WE, Dickinson EM: A report on round heart disease in Oregon chickens. Avian Dis 1964,
- 289. Levine PP: Case report: Round heart disease in the United States. Avian Dis 1958, 2:530-536
- 290. Luke D: "Round heart disease" in poultry. Br Vet J 1947, 103:17-20
- 291. Natscheff B: Beitrag zur Behandlung des enzootischen Herztodes beim Huhn. Berl Münch Tierarztl Wochenschr 1965, 78:334-335
- 292. Peckham MC: Diseases of Poultry. 7th edition. Edited by Hofstad MS, Calnek BW, Helmboldt CF, Reid WM, Yoder HW Jr, Ames, Iowa, Iowa State University Press, 1978, pp 872-893
- 293. Shishov N, Obreshkov C, Enchev ST: Round heart disease of the domestic fowl (Gallus gallus) in Bulgaria. Pathol Vet 1968, 5:41-50

- 294. Wilson JE: Round heart disease in poultry. J Comp Pathol 1957, 67:239-251
- Wilson JE, Siller WG: Round heart disease in the fowl.
   J Comp Pathol 1954, 64:41-51
- Hopkinson WI, Griffiths GL, Jessop D, Williams W: Sudden death syndrome in broiler chickens. Aust Vet J 1983, 60:192-193
- Hopkinson WI, Williams W, Griffiths GL, Jessop D, Peters SM: Dietary induction of sudden death syndrome in broiler breeders. Avian Dis 1984, 28:352-357
- 298. Pass DA: A cardiomyopathy ("sudden death syndrome") of adult hens. Avian Pathol 1983, 12:363-369
- Ononiwu JC, Thomson RG, Carlson HC, Julian RJ: Pathological studies of "sudden death syndrome" in broiler chickens. Can Vet J 1979, 20:70-73
- Ononiwu JC, Thomson RG, Carlson HC, Julian RJ: Studies on effect of lighting on "sudden death syndrome" in broiler chickens. Can Vet J 1979, 20:74-77
- Riddell C, Orr JP: Chemical studies of the blood, and histological studies of the heart of broiler chickens dying from acute death syndrome. Avian Dis 1980, 24:751-757
- 302. Bergmann V, Müller-Molenar K, Birnbaum H: Zum auftreten eines Hydroperikard-Aszites-Syndroms ("Üdemkrankheit" in Broilerstanden). Mh Vet Med 1979, 34:626-628
- Lohr JE: Congestive heart failure in broilers, resembling toxic heart degeneration and chick oederna disease. NZ Vet J 1975, 23:200-206
- Hall SA, Machicao N: Myocarditis in broiler chickens reared at high altitude. Avian Dis 1968, 12:75-84
- Olander HJ, Burton RR, Adler HE: The pathophysiology of chronic hypoxia in chickens. Avian Dis 1967, 11:609-620
- 306. Fry RJM, Hamilton KH, Lisco H: Thrombi in the left atrium of the heart in mice. Arch Pathol 1965, 80:308-313
- Schmidt RE, Eason RL, Hubbard GB, Young JT, Eisenbrandt DL: Cardiovascular system. Pathology of Aging Syrian Hamsters. Boca Raton, Florida, CRC Press, 1983, pp. 3-19
- 1983, pp 3-19
  308. Ball CR, Clower BR, Williams WL: Dietary-induced atrial thrombosis in mice. Arch Pathol 1965, 80:391-396
- 309. Ball CR, Williams WL, Collum JM: Cardiovascular lesions in Swiss mice fed a high-fat, low-protein diet with and without betaine supplementation. Anat Rec 1963, 145:49-60
- 310. McMartin DN: Spontaneous atrial thrombosis in aged Syrian hamsters: I. Incidence and pathology. Thromb Haemost 1977, 38:447-456
- 311. Lockwood WR, Clower BR, Hetherington F: Light and electron micrscopy of diet-induced atrial thrombosis in TS mice. Am J Anat 1969, 126:185-200
- Davenport WD Jr, Ball CR: Diet-induced atrial endothelial damage: A scanning electron-microscopic study. Atherosclerosis 1981, 40:145-152
- 313. Sichuk G, Bettigole RE, Der BK, Fortner JG: Influence of sex hormones on thrombosis of left atrium in Syrian (golden) hamsters. Am J Physiol 1965, 208:465-470
- 314. Thomas HM Jr, Williams WL, Clower BR: Cardiac lesions in C mice: Result of choline-deficient and choline-supplemented diets. Arch Pathol 1968,85:532-538
- 315. Clower BR, Douglas BH: The effect of estrogen, reserpine, and pregnancy on development of diet-induced atrial thrombosis in mice. Am J Obstet Gynecol 1968, 102:928-931
- Wilson JL, Ashburn AD, Williams WL: Effects of sex hormones on diet-induced atrial thrombosis. Anat Rec 1970, 168:331-338
- 317. Clower BR: Relation of levels of dietary fat to atrial thrombosis in RF mice. J Atheroscler Res 1968, 8:885-890

- Wicks MS, Ball CR, Williams WL: Relation of types of dietary fat to cardiovascular damage in mice. Am J Anat 1969, 124:481-490
- 319. Ashburn AD, Weaver MM, Summers PA: Effects of red blood cell injections on diet-induced atrial thrombosis in Swiss mice. Am J Anat 1972, 133:341-348
- Ball CR: Hematologic studies of mice fed a thrombogenic diet. Arch Pathol 1968, 85:547-553
- Weaver MM, Ashburn AD: Effects of circulating red cell mass on diet-induced atrial thrombosis in mice. Yale J Biol Med 1974, 3:148-154
- 322. Ball CR, Westin DC: Anemia induced by thrombogenic diet and remission after normal diet. Arch Pathol 1970, 90:117-124
- 323. Klevay LM: Thrombosis, cardiac arrhythmia and sudden death in mice due to copper deficiency (Abstr). Fed Proc 1984, 43:844
- 324. Buchanan JW: Spontaneous left atrial rupture in dogs. Adv Exp Med Biol 1972, 22:315-334
- Stünzi H, Ammann-Mann M: Nicht-traumatische Rupturen des Herzvorhofs beim Hund. Zbl Vet Med A 1973, 20:409-418
- 326. Boorman GA, Hollander CF: Spontaneous lesions in the female WAG/Rij (Wistar) rat. J Gerontol 1973, 28:152-159
- 327. Fairweather FA: Cardiovascular disease in rats. Pathology of Laboratory Rats and Mice. Edited by E Cotchin, FJC Roe. Blackwell Scientific Publications. Oxford, 1967, pp 213-227
- 328. Lehr D: Lesions of the cardiovascular system. In The Pathology of Laboratory Animals. Edited by WE Ribelin, JR McCoy, Springfield, Ill, Charles C Thomas, 1965, pp 124-159
- 329. Willens SL, Sproul EE: Spontaneous cardiovascular disease in the rat: I. Lesions of the heart. Am J Pathol 1938, 14:177-200
- Cranley JJ, McCullagh KG: Ischaemic myocardial fibrosis and aortic strongylosis in the horse. Equine Vet J 1981, 13:35-42
- 331. Dudan F, Luginbühl H: Etude cardiovasculaire chez le cheval: Relation entre les altérations vasculaires et tissulaires du myocarde. Première partie. Schweiz Arch Tierheilk 1984, 126:277-286
- 332. Dudan F, Rossi GL, Luginbühl H: Etude cardiovasculaire chez le cheval: Relation entre les altérations vasculaires et tissulaires du myocarde. Deuxième partie. Schweiz Arch Tierheilk 1984, 126:527-538
- 333. Dudan F, Rossi GL, Luginbühl H: Etude cardiovasculaire chez le cheval: Relation entre les altérations vasculaires et tissulaires du myocarde. Schweiz Arch Tierheilk 1985, 127:369-378
- 334. Else RW, Holmes JR: Pathological changes in atrial fibrillation in the horse. Equine Vet J 1971, 3:56-64
- Marcus LC, Ross JN Jr: Microscopic lesions in the hearts of aged horses and males. Vet Pathol 1967, 4:162-185
- Kiryu K: Cardiopathology of arrhythmias in the horse. Proc 26th Annu Convent Am Assoc Equine Pract 1981, 457-468
- Haaland MA, Davidson JP: Spontaneous left atrial rupture with associated chronic fibrotic myocarditis in a stallion. Vet Clin North Am [Sm Anim Pract] 1983, 78:1284-1288
- Miller WC: Cardiovascular diseases in horses. Vet Rec 1962, 74:825-828
- 339. Else RW, Holmes JR: Cardiac pathology in the horse: 2. Microscopic pathology. Equine Vet J 1972, 4:57-62
- 340. Jonsson L: Coronary arterial lesions and myocardial infarcts in the dog: A pathologic and microangiographic study. Acta Vet Scand (Suppl 38) 1972, 13:1-80
- 341. Ferrans VJ, Boyce SW: Metabolic and familial diseases. Cardiovascular Pathology, Edited by MD Silver, New York, Churchill-Livingstone, 1982, pp 945-1004

- 342. Ferrans VJ, Buja LM, Jones M: Ultrastructure and cytochemistry of glycogen in cardiac diseases. Recent Adv Stud Card Struct Metab 1973, 3:97-144
- 343. Agamanolis DP, Askari AD, Di Mauro S, Hays A, Kumar K, Lipton M, Raynor A: Muscle phosphofructokinase deficiency: Two cases with unusual polysaccharide accumulation and immunologically active enzyme protein. Muscle Nerve 1980, 3:456-467 344. Reed GB Jr, Dixon JFP, Neustein HB, Donnell GN,
- Landing BH: Type IV glycogenosis: Patient with absence of a branching enzyme α-1,4-glucan: α-1,4-glucan 5-glycosyl transferase. Lab Invest 1968, 19:546-557
- 345. Holland JM, Davis WC, Prieur DJ, Collins GH; Lafora's disease in the dog: A comparative study. Am J Pathol 1970, 58:509-530
- 346. Revis NW: Relationship of vanadium, cadmium, lead, nickel, cobalt and soft water to myocardial and vascular toxicity and cardiovascular disease. Cardiovascular Toxicology, Edited by EW Van Stee, New York, Raven Press, 1982, pp 365-377 347. Williams BJ, Hejtmancik MR Jr, Abreu M: Cardiac
- effects of lead. Fed Proc 1983, 42:2989-2993
- 348. Moore MR, Goldberg A, Carr K, Toner P, Lawrie TDV: Biochemical and electron-microscopical studies of chronic lead exposure in the heart and other organs of rats. Scott Med J 1974, 19:155-156
- 349. Asokan SK: Experimental lead cardiomyopathy: Myocardial structural changes in rats given small amounts of lead. J Lab Clin Med 1974, 84:20-25
- 350. Khan MY, Buse M, Louria DB: Lead cardiomyopathy in mice: A correlative ultrastructural and blood level study. Arch Pathol Lab Med 1977, 101:89-94
- 351. Alexander CS, Cobalt-beer cardiomyopathy: A clinical and pathologic study of twenty-eight cases. Am J Med 1972, 53:395-417
- 352. Ferrans VJ, Buja LM, Roberts WC: Cardiac morphologic changes produced by ethanol. Alcohol and Abnormal Protein Biosynthesis. Edited by MA Rothschild, M Oratz, S Schreiber. New York, Pergamon Press, 1974, pp 139-185
- 353. Grice HC, Wiberg GS, Heggtveit HA: Studies in food additive cardiomyopathies. Cardiac Toxicology. Vol II. Edited by T Balazs. Boca Raton, Florida, CRC Press, 1981, pp 189-201
- 354. Achenbach H, Urbaszek W, Günther K, Schneider D, Schneider D, Kronberger H, Trenckmann H, Kiessling J, Hurlbeck M, Splith G: Die Kobaltmyokardose als Experimentiermodell für hypodyname Herz-Kreislauf-
- Situationen. Z Gesamte Inn Med 1974, 29:1-8
  355. Grice HC, Munro IC, Wiberg GS, Heggtveit HA: The pathology of experimentally induced cobalt cardiomyopathy: A comparison with beer drinkers' cardiomyopathy. Clin Toxicol 1969, 2:273-287

356. Hall JL, Smith EB: Cobalt heart disease: An electron microscopic and histochemical study in the rabbit. Arch

Pathol 1968, 86:403-412

- 357. Knieriem H-J, Herbertz G: Elektronenmikroskopische Befunde sowie photometrische und aktivierungsanalytische Ergebnisse bei experimenteller Herzinsuffizienz durch Kobaltchlorid. Virchows Arch Zellpathol 1969, 2:32-46
- 358. Lin JH, Duffy JL: Cobalt-induced myocardial lesions in rats. Lab Invest 1970, 23:158-162
- 359. Mohiuddin SM, Taskar PK, Rheault M, Roy PE, Chenard J, Morin Y: Experimental cobalt cardiomyopathy. Am Heart J 1970, 80:532-543
- 360. Rona G, Chappel CI: Pathogenesis and pathology of cobalt cardiomyopathy. Recent Adv Stud Card Struct Metab 1973, 2:407-422
- 361. Unverferth DV, Croskery RW, Leier CV, Altschuld R, Pipers FS, Thomas J, Magorien RD, Hamlin RL: Canine cobalt cardiomyopathy: A model for the study of heart failure. Am J Vet Res 1983, 44:989-995

- 362. Wiberg GS, Munro 1C, Meranger JC, Morrison AB, Grice HC: Factors affecting the cardiotoxic potential of cobalt. Clin Toxicol 1969, 1:257-271
- 363. Van Vleet JF, Rebar AH, Ferrans VJ: Acute cobalt and isoproterenol cardiotoxicity in swine: Protection by selenium-vitamin E supplementation and potentiation by stress-susceptible phenotype. Am J Vet Res 1977, 38:991-1002
- 364. Hossein R, Burmen SO, Casale T, Narula O, Greenberg S, Downing S, Schumer W: An experimental model of cardiomyopathy. Surg Forum 1976, 27:278-280
- Sandusky GE, Crawford MP, Roberts ED: Experimental cobalt cardiomyopathy in the dog: A model for cardiomyopathy in dogs and man. Toxicol Appl Pharmacol 1981, 60:263-278
- 366. Heggtveit HA, Grice HC, Wiberg GS: Cobalt cardiomyopathy: Experimental basis for the human lesion. Pathol Microbiol 1970, 35:110-113
- 367. Balazs T, Bloom S: Cardiotoxicity of adrenergic bronchodilator and vasodilating antihypertensive drugs,346 pp 199-220
- 368. Balazs T, Herman EH: Toxic cardiomyopathies. Ann Clin Lab Sci 1976, 6:467-476
- 369. Lehr D: Studies on the cardiotoxicity of α- and β-adrenergic amines, 353 pp 75-112
- Rona G: Catecholamine cardiotoxicity. J Mol Cell Cardiol 1985, 17:291-306
- 371. Rona G, Hüttner 1, Boutet M: Microcirculatory changes in myocardium with particular reference to catecholamine-induced cardiac muscle cell injury. Handbuch der Allgemeinen Pathologie. Vol 111/7. Edited by H
- Meesen, Berlin, Springer-Verlag, 1977, pp 791-888 372. Balazs T, Earl FL, Bierbower GW, Weinberger MA: The cardiotoxic effects of pressurized aerosol isoproterenol in the dog. Toxicol Appl Pharmacol 1973, 26:407-417
- 373. Bloom S, Cancilla P: Myocytolysis and mitochondrial calcification in rat myocardium after low doses of iso-proterenol. Am J Pathol 1969, 54:373-391
- 374. Downing SE, Chen V: Myocardial injury following endogenous catecholamine release in rabbits. J Mol Cell Cardiol 1985, 17:377-387
- 375. Downing SE, Lee JC: Contribution of α-adrenoceptor activation to the pathogenesis of norepinephrine cardiomyopathy. Circ Res 1983, 52:471-478
- 376. Dusek J, Boutet M, Rona G: Ultrastructural changes in isoproterenol-induced atrial necrosis. Recent Adv Card Struct Metab 1973, 2:423-432
- 377. Eliot RS, Todd GL, Clayton FC, Pieper GM: Experimental catecholamine-induced acute myocardial necrosis. Adv Cardiol 1978, 25:107-118
- 378. Ferrans, VJ, Hibbs RG, Black WC, Weilbaecher DG: Isoproterenol-induced myocardial necrosis: histochemical and electron-microscopic study. Am Heart J 1964, 68:71-90
- 379. Magnuson G, Hansson E: Myocardial necrosis in the rat: A comparison between isoprenaline, or ciprenaline, salbutamol, and terbutaline. Cardiology 1973, 58:174-180
- 380. Noronha-Dutra AA, Steen EM, Woolf N: The early changes induced by isoproterenol in the endocardium and adjacent myocardium. Am J Pathol 1984. 114:231-239
- 381. Todd GL, Baroldi G, Pieper GM, Clayton FC, Eliot RS: Experimental catecholamine-induced myocardial necrosis: I. Morphology, quantification and regional distribution of acute contraction band lesions. J Mol Cell Cardiol 1985, 17:317-338
- 382. Carlsten A, Poupa O, Volkmann R: Cardiac lesions in poikilotherms by catecholamines. Comp Biochem Physiol 1983, 76A:567~581
- 383. Balazs T, Arena E, Barron CN: Protection against the cardiotoxic effect of isoproterenol HCl by restricted food intake in rats. Toxicol Appl Pharmacol 1972, 21:237-242

- 384. Darsinos JT, Karli JN, Stathaki SN, Ziroyannis PN, Pistevos AC, Levis GM, Moulopoulos SD: Effect of hypocalcemia on isoproterenol induced cardiotoxicity in dogs. Angiology 1984, 35:152-162
- 385. Parizkova J, Faltova E: Physical activity, body fat and experimental cardiac necrosis. Br J Nutr 1970, 24:3-10
- 386. Parizkova J, Faltova E, Mraz M, Spatova M: Growth, food intake, motor activity and experimental cardiac necrosis in early malnourished male rats. Ann Nutr Metab 1982, 26:121-128
- 387. Rona G, Chappel CI, Balazs T, Gaudry R: The effect of breed, age, and sex on myocardial necrosis produced by isoproterenol in the rat. J Gerontol 1959, 14:169-173
- 388. Rona G, Chappel CI, Kahn DS: The significance of factors modifying the development of isoproterenolinduced myocardial necrosis. Am Heart J 1963, 66:389-395
- 389. Wexler BC: Prolonged protective effects following propranolol withdrawal against isoproterenol-induced myocardial infarction in normotensive and hypertensive rats. Br J Exp Pathol 1985, 66:143-154
- 390. Balazs T: Development of tissue resistance to toxic effects of chemicals, Toxicology 1974, 2:247-255
- 391. Joseph X, Bloom S, Pledger G, Balazs T: Determinants of resistance to the cardiotoxicity of isoproterenol in rats. Toxicol Appl Pharmacol 1983, 69:199-205
- 392. Mitova M, Bednarik B, Cerny E, Foukal T, Krathy J, Papousek F: Influence of physical exertion on early isoproterenol-induced heart injury. Basic Res Cardiol 1983, 78:131-139
- 393. Gotzsche O: Lack of cardiotoxic effect of isoproterenol in streptozotocin diabetic rats. Virchows Arch [Pathol Anat] 1982, 397:83-91
- 394. El-Hage AN, Herman EH, Jordan AW, Ferrans VJ: Influence of the diabetic state on isoproterenol-induced cardiac necrosis. J Mol Cell Cardiol 1985, 17:361-369
- 395. Singal PK, Beamish RE, Dhalla NS: Potential oxidative pathways of catecholamines in the formation of lipid peroxides and genesis of heart disease. Adv Exp Med Biol 1983, 161:391-401 396. Singal PK, Kapur N, Dhillon KS, Beamish RE, Dhalla
- NS: Role of free radicals in catecholamine-induced cardiomyopathy. Can J Physiol Pharmacol 1982, 60: 1390-1397
- 397. Kantrowitz NE, Bristow MR, Minobe WA, Billingham ME, Harrison DC: Histamine-mediated myocardial damage in rabbits. J Mol Cell Cardiol 1982, 14:551-555
- 398. Taterka W: Vergleichende histotopographische und elekrokardiographische Untersuchungen über linksbetonte und rechtesbetonte Coronarinsuffizienz bei Collaps. Beitr Pathol 1938, 102:287
- 399. Carlson RG, Feenstra ES: Toxicologic studies with the hypotensive agent minoxidil. Toxicol Appl Pharmacol 1977, 39:1-11
- 400. Herman EH, Balazs T, Ferrans VJ, Young RSK: Divergent effects of propranolol and furosemide pretreatment on acute cardiomyopathy induced by minoxidil in beagle dogs. Toxicology 1981, 20:155-164
- 401. Herman E, Balazs T, Young R, Earl FJ, Krop S, Ferrans VJ: Acute cardiomyopathy induced by the vasodilating antihypertensive agent minoxidil. Toxicol Appl Pharmacol 1979, 47:493-503
- 402. Sobota JT, Martin WB, Carlson RG, Feenstra ES: Minoxidil: Right atrial cardiac pathology in animals and in man. Circulation 1980, 62:376-38
- 403. Van Vleet JF, Herman EH, Ferrans VJ: Cardiac morphologic alterations in acute minoxidil cardiotoxicity in swine. Exp Mol Pathol 1984, 41:10-2:
- 404. Herman EH, Ferrans VJ, Balazs T: Minoxidil and cardiac lesions. Circulation 1981, 64:1299-1300
- 405. Balazs T: Cardiotoxicity of adrenergic bronchodilator and vasodilating antihypertensive drugs,353 pp 61-73
- 406. Balazs T, Payne BJ: Myocardial papillary muscle necrosis

- induced by hypotensive agents in dogs. Toxicol Appl Pharmacol 1971, 20:442-445
- 407. Gans JH, Korson R, Cater MR, Ackerly CC: Effects of short-term and long-term theobromine administration
- to male dogs. Toxicol Appl Pharmacol 1980, 53:481-496 408. Strubelt O, Hoffmann A, Siegers C-P, Sierra-Callejas J-L: On the pathogenesis of cardiac necroses induced by theophylline and caffeine. Acta Pharmacol Toxicol 1976, 39:383-392
- 409. Strubelt O, Wegener F, Siegers C-P: Zur Frage der Hepatotoxizität von Coffein und Theophyllin. Arzneimittelforsch 1970, 20:473-476
- 410. Amend JF, Mallon FM, Wren WB, Ramos AS: Equine monensin toxicosis: Some experimental clinicopathologic observations. Comp Contin Ed Pract Vet (Suppl) 1980, 2:173-183
- 411. Anderson TD, Van Alstine WG, Ficken MD, Miskimins DW, Carson TL, Osweiler GD: Acute monensin toxicosis in sheep: Light and electron microscopic changes. Am J Vet Res 1984, 45:1142-1147
- 412. Beck BE, Harries WN: The diagnosis of monensin toxicosis: A report on outbreaks in horses, cattle and chickens. Proceedings of the 22nd Annual Meeting of the American Association of Veterinary Laboratory Diagnosticians 1979, 269-282
- 413. Collery P: An outbreak of monensin poisoning in cat-
- tle. Irish Vet J 1983, 37:139-141 414. Collins EA, McCrea CT: Monensin sodium toxicity in cattle. Vet Rec 1978, 103:386
- 415. Confer AW, Reavis DU, Panciera RJ: Light and electron microscopic changes in cardiac and skeletal muscle of sheep with experimental monensin toxicosis. Vet Pathol 1983, 20:590-602
- 416. Dilov P, Dimitrov S, Jourov A, Nikolov A, Panchev I, Goranov H, Stoyanov K, Donev B, Dimitrov K: [Studies on the toxicity of monensin-sodium in pigs.] Veterinarnomeditsinski Nauki 1981, 18:55-63
- 417. Donev B, Stoyanov K, Dzhurov A, Dilov P: [Acute and subacute toxicity of monensin in lambs.] Veterinarnomeditsinski Nauki 1980, 17:17-25
- 418. Drake JN: Monensin-tiamulin interaction risk to pigs. Vet Rec 1981, 108:219-220
- 419. Geor RJ, Robinson WF: Suspected monensin toxicosis in feedlot cattle. Aust Vet J 1985, 62:130-131
- 420. Hanrahan LA, Corrier DE, Naqi SA: Monensin toxicosis in broiler chickens. Vet Pathol 1981, 18:665-671
- Horrox NE: Monensin-tiamulin interaction risk to poultry. Vet Rec 1980, 106:278
- 422. Hosie BD, Rollo DG: Nutritional myopathy in cattle associated with monensin toxicosis. Vet Rec 1985, 116: 132-133
- 423. Howell J, Hanson J, Onderka D, Harries WN: Monensin toxicity in chickens. Avian Dis 1980, 24:1050-1053
- 424. Janzen ED, Radostits OM, Orr JP: Possible monensin poisoning in a group of bulls. Can Vet J 1981, 22:92-94
- 425. Kemp J: Monensin poisoning in turkeys. Vet Rec 1978, 102:467
- 426. Matsuoka T: Evaluation of monensin toxicity in the horse. J Am Vet Med Assoc 1976, 169:1098-1100
- 427. Mollenhauer HH, Rowe LD, Cysewski SJ, Witzel DA: Ultrastructural observations in ponies after treatment with monensin. Am J Vet Res 1981, 42:35-40
- 428. Muylle E, Vandenhende C, Oyaert W, Thoonen H, Vlaeminck K: Delayed monensin sodium toxicity in horses. Equine Vet J 1981, 13:107-108
- 429. Nation PN, Crowe SP, Harries WN: Clinical signs and pathology of accidental monensin poisoning in sheep. Can Vet J 1982, 23:323-326
- 430. Newsholme SJ, Howerth EW, Bastianello SS, Prozesky L, Minne JA: Fatal cardiomyopathy in feedlot sheep attributed to monensin toxicosis. J S Afr Vet Assoc 1983,
- 431. Ordidge RM, Schubert FK, Stoker JW: Death of horses

- after accidental feeding of monensin. Vet Rec 1979, 104:375
- Pott JM, Skov B: Monensin-tiamulin interactions in pigs. Vet Rec 1981, 109:545
- Potter EL, VanDuyn RL, Cooley CO: Monensin toxicity in cattle. J Anim Sci 1984, 58:1499-1511
- Schweitzer D, Kimberling C, Spraker T, Sterner FE, McChesney AE: Accidental monensin sodium intoxication of feedlot cattle. J Am Vet Med Assoc 1984, 184:1273-1276
- Stansfield DG, Lamont MN: Monensin tiamulin interactions in pigs. Vet Rec 1981, 109:545
- 436. Stuart JC: An outbreak of monensin poisoning in adult turkeys. Vet Rec 1978, 102:303-304
- 437. Todd GC, Novilla MN, Howard LC: Comparative toxicology of monensin sodium in laboratory animals. J Anim Sci 1984, 58:1512-1517
- 438. Van de Kirk PL [Monensin-intoxicatie bij paarden.] Tijdschr Diiergeneeskd 1978, 103:699-700
- Van Vleet JF, Ferrans VJ: Myocardial ultrastructural alterations in monensin toxicosis of cattle. Am J Vet Res 1983, 44:1629-1639
- 440. Van Vleet JF, Ferrans VJ: Ultrastructural alterations in the atrial myocardium of pigs with acute monensin toxicosis. Am J Pathol 1984, 114:367-379
- 441. Van Vleet JF, Amstutz HE, Weirich WE, Rebar AH, Ferrans VJ: Clinical, clinicopathologic, and pathologic alterations of monensin toxicosis in swine. Am J Vet Res 1983, 44:1469-1475
- Res 1983, 44:1469-1475
  442. Van Vleet JF, Amstutz HE, Weirich WE, Rebar AH, Ferrans VJ: Acute monensin toxicosis in swine: Effect of graded doses of monensin and protection of swine by pretreatment with selenium-vitamin E. Am J Vet Res 1983, 44:1460-1468
- 443. Van Vleet JF, Amstutz HE, Weirich WE, Rebar AH, Ferrans VJ: Clinical, clinicopathologic, and pathologic alterations in acute monensin toxicosis in cattle. Am J Vet Res 1983, 44:2133-2144
- 444. Wardrope DD, Macleod NSM, Sloan JR: Outbreak of monensin poisoning in cattle. Vet Rec 1983, 112:560-561
- 445. Wentink GH, Vente JPh: Monensin poisoning in dairy cattle: Report of a case. Tijdschr Diergeneeskd 1981, 106:623-625
- 446. Whitlock RH, White NA, Rowland GN, Plue R: Monensin toxicosis in horses: Clinical manifestations. Proceedings of the Annual Convention of the American Association of Equine Practitioners 1978, 24:473-486
- Wilson JS: Toxic myopathy in a dog associated with the presence of monensin in dry food. Can Vet J 1980, 21:30-31
- Galitzer SJ, Bartley EE, Oehme FW: Preliminary studies on lasalocid toxicosis in cattle. Vet Hum Toxicol 1982, 24:406-409
- Hanson LJ, Eisenbeis HG, Givens SV: Toxic effects of lasalocid in horses. Am J Vet Res 1981, 42:456-461
- Todd GC, Meyers DB, Pierce EC, Worth HM: Acute reversible myopathy produced by compound A204. Antimicrob Agents Chemother 1970, 361-365
- 451. Davis C: Narasin toxicity in turkeys. Vet Rec 1983, 113:627
- 452. Stuart JC: Salinomycin poisoning in turkeys. Vet Rec 1983, 113:597
- 453. Arnolda L, McGrath B, Cocks M, Sumithran E, Johnston C: Adriamycin cardiomyopathy in the rabbit: An animal model of low output cardiac failure with activation of vasoconstrictor mechanisms. Cardiovasc Res 1985, 19:378-382
- 454. Herman EH, Ferrans VJ: Reduction of chronic doxorubicin cardiotoxicity in dogs by pretreatment with (±)-1,2-bis (3,5-dioxopiperazinyl-1-yl) propane (ICRF-187). Cancer Res 1981, 41:3436-3440
- Herman EH, Ferrans VJ: ICRF-187 Reduction of chronic daunorubicin and doxorubicin cardiotoxicity in rabbits,

- beagle dogs and miniature pigs. Drugs Exp Clin Res 1983, 9:483-490
- 456. Van Vleet JF, Ferrans VJ, Badylak SF: Effect of thyroid hormone supplementation on chronic doxorubicin (adriamycin)-induced cardiotoxicity and serum concentrations of T<sub>3</sub> and T<sub>4</sub> in dogs. Am J Vet Res 1982, 43: 2173-2182
- 457. Van Vleet JF, Ferrans VJ, Weirich WE: Cardiac disease induced by chronic adriamycin administration in dogs and an evaluation of vitamin E and selenium as cardioprotectants. Am J Pathol 1980, 99:13-42
- 458. Herman EH, El-Hage AN, Ferrans VJ, Ardalen B: Comparison of the severity of the chronic cardiotoxicity produced by doxorubicin in normotensive and hypertensive rats. Toxicol Appl Pharmacol 1985, 78:202-214
- 459. Van Vleet JF, Greenwood LA, Ferrans VJ: Pathologic features of adriamycin toxicosis in young pigs: Nonskeletal lesions. Am J Vet Res 1979, 40:1537-1552
- 460. Herman EH, Ferrans VJ: Influence of vitamin E and ICRF-187 on chronic doxorubicin cardiotoxicity in miniature swine. Lab Invest 1983, 49:69-77
- Bertazzoli C, Bellini O, Magrini U, Tosana MG: Quantitative experimental evaluation of adriamycin cardiotoxicity in the mouse. Cancer Treat Rep 1979, 63:1877–1883
- 462. Billingham ME, Mason JW, Bristow MR, Daniels JR: Anthracycline cardiomyopathy monitored by morphologic changes. Cancer Treat Rep 1978, 62:865-872
- Cortes EP, Lutman G, Wanka J, Wang JJ, Pickren J, Wallace J, Holland JF: Adriamycin (NSC-123127) cardiotoxicity: A clinicopathologic correlation, Cancer Treat Rep 1975, 6:215-225
- Doroshow JH, Locker GY, Myers CE: Experimental animal models of adriamycin cardiotoxicity. Cancer Treat Rep 1979, 63:855-860
- Ferrans VJ: Overview of cardiac pathology in relation to anthracycline cardiotoxicity. Cancer Treat Rep 1978, 62:955-961
- 466. Ferrans VJ: Anthracycline cardiotoxicity. Adv Exp Med Biol 1983, 161:519-532
- 467. Jackson JA, Reeves JP, Muntz KH, Kruk D, Prough RA, Willerson JT, Buja LM: Evaluation of free radical effects and catecholamine alterations in adriamycin cardiotoxicity. Am J Pathol 1984, 117:140-153
- Jaenke RS: An anthracycline antibiotic-induced cardiomyopathy in rabbits. Lab Invest 1974, 30:292-304
- Jaenke RS: Delayed and progressive myocardial lesions after adriamycin administration in the rabbit. Cancer Res 1976, 36:2958-2966
- 470. Mettler FP, Young DM, Ward JM: Adriamycin-induced cardiotoxicity (cardiomyopathy and congestive heart failure) in rats. Cancer Res 1977, 37:2705-2713
- Olson HM, Capen CC: Chronic cardiotoxicity of doxorubicin (adriamycin) in the rat: Morphologic and biochemical investigations. Toxicol Appl Pharmacol 1978, 44:605-616
- 472. Solcia E, Ballerini L, Bellini O, Magrini U, Bertazzoli C, Toxana MG, Sala L, Balconi F, Rallo F: Cardiomyopathy of doxorubicin in experimental animals: Factors affecting the severity, distribution and evolution of myocardial lesions. Tumori 1981, 67:461-472
- Van Vleet JF, Ferrans VJ: Clinical and pathologic features of chronic adriamycin toxicosis in rabbits. Am J Vet Res 1980, 41:1462-1469
- Herman EH, Ferrans VJ, Jordan W, Ardalan B: Reduction of chronic daunorubicin cardiotoxicity by ICRF-187 in rabbits. Res Commun Chem Pathol Pharmacol 1981, 31:85-97
- 475. Herman EH, Ferrans VJ, Myers CE, Van Vleet JF: Comparison of the effectiveness of (±)-1,2-bis (3,5 dioxopiperazinyl-1-yl) propane (ICRF-187) and Nacetylcysteine in preventing chronic doxorubicin cardiotoxicity in beagles. Cancer Res 1985, 45:276-281

- 476. Herman EH, Rehman A, Ferrans VJ, Vick JA, Schein PS: Prevention of chronic doxorubicin cardiotoxicity in beagles by liposomal encapsulation. Cancer Res 1983, 43:5427-5432
- Van Vleet JF, Greenwood L, Ferrans VJ, Rebar AH: Effect of selenium-vitamin E on adriamycin-induced cardiomyopathy in rabbits. Am J Vet Res 1978, 39:997-1010
- 478. Van Vleet JF, Ferrans VJ: Evaluation of vitamin E and selenium protection against chronic adriamycin toxicity in rabbits. Cancer Treat Rep 1980, 64:315-317
- ity in rabbits. Cancer Treat Rep 1980, 64:315-317
  479. Unverferth DV, Leier CV, Balcerzak SP, Hamlin RL:
  Usefulness of a free radical scavenger in preventing
  doxorubicin-induced heart failure in dogs. Am J Cardiol
  1985, 56:157-161
- 480. Perkins WE, Schroeder RL, Carrano RA, Imondi AR: Myocardial effects of mitoxanthrone and doxorubicin in the mouse and guinea pig. Cancer Treat Rep 1984, 68:841-847
- Iatropoulos MJ: Anthracycline cardiomyopathy: Predictive value of animal models. Cancer Treat Symp 1984, 3:3-17
- Unverferth DV, Bashore TM, Magorein RD, Fetters JK, Neidhart JA: Histologic and functional characteristics of human heart after mitoxanthrone therapy. Cancer Treat Symp 1984, 3:47-53
   Unverferth DV, Unverferth BJ, Balcerzak SP, Bashore
- 483. Unverferth DV, Unverferth BJ, Balcerzak SP, Bashore TM, Neidhart JA: Cardiac evaluation of mitoxanthrone. Cancer Treat Rep 1983, 67:343-350
- 484. Sparano BM, Gordon G, Hall C, Iatropoulos MJ, Noble JF: Safety assessment of a new anticancer compound, mitoxanthrone, in beagle dogs: Comparison with doxorubicin: II. Histologic and ultrastructural pathology. Cancer Treat Rep 1982, 66:1145-1158
- 485. Grieshaber CK: Preclinical toxicity of two mitoxanthrone analogs. Cancer Treat Symp 1984, 3:19-23
- 486. Applebaum FR, Strauchen RG, Graw RG Jr, Savage DD, Kent KM, Ferrans VJ, Herzig GP: Acute lethal carditis caused by high-dose combination chemotherapy: A unique clinical and pathological entity. Lancet 1976, 1:58-62
- 487. Buja LM, Ferrans VJ, Graw RD Jr: Cardiac pathologic findings in patients treated with bone marrow transplantation. Hum Pathol 1976, 7:17-45
- 488. Gottdiener JS, Appelbaum FR, Ferrans VJ, Deisseroth A, Ziegler J: Cardiotoxicity associated with high-dose cyclophosphamide therapy. Arch Intern Med 1981, 141:758-763
- 489. Santos GW, Sensenbrenner LL, Burke PJ, Colvin OM, Owens AH, Bias W, Slavin R: Marrow transplants in man utilizing cyclophosphamide: Summary of Baltimore experience. Exp Hematol 1970, 20:78-81
- Von Bernuth G, Adam D, Hofstetter R, Lang D, Mohr W, Kohne K, Niethammer D: Cyclophosphamide cardiotoxicity. Eur J Pediatr 1980, 134:87-90
- O'Connell TX, Berenbaum MC: Cardiac and pulmonary effects of high-dose cyclophosphamide and isophosphamide. Cancer Res 1984, 34:1586-1591
- 492. Storb RC, Buckner J, Dillingham LA, Thomas ED: Cyclophosphamide regimens in rhesus monkeys with and without marrow infusion. Cancer Res 1970, 31:2195-2203
- Herman EH, Mhatre RM, Waravdekar VS, Lee IP: Comparison of the cardiovascular actions of NSC-109, 724 (ifosfamide) and cyclophosphamide. Toxicol Appl Pharmacol 1972, 23:178-190
- macol 1972, 23:178-190
  494. Ershler WB, Hacker MP, Newman RA, Stewart JA, Gamelli RL, Krakoff IH: Effect of disulfiram on cyclophosphamide toxicity: A clinical trial. Cancer Treat Rep 1983, 67:1145-1146
- 495. Hopkins HA, Betsill WL Jr, Hobson AS, Looney WB: Cyclophosphamide-induced cardiomyopathy in the rat. Cancer Treat Rep 1982, 66:1521-1527

- 496. Levillain R: Myocardite experimentale: Etude anatomique de 210 coeurs de rats ayant ingéré du 5-fluorouracile. C R Acad Sci 1972, 166:340-342
- Liss RN, Chadwick M: Correlation of 5-fluorouracil (NSC-19893) distribution in rodents with toxicity and chemotherapy in man. Cancer Chemother Rep 1974, 58:777-786
- Dent RG, McColl I: 5-FU and angina. Lancet 1975, 1:347
   Pottage A, Holt S, Ludgate S, Langlands AO: Fluorouracil cardiotoxicity. Br Med J 1978, 1:547
- Roth A, Kolaric K, Popovic S: Cardiotoxicity of 5fluorouracil (NSC-19893). Cancer Chemother Rep Part 1, 1975, 59:1051-1053
- Sanani S, Spaulding MD, Masud ARZ, Canty R: 5-FU cardiotoxocity. Cancer Treat Rep 1981, 65:1123-1125
- Stevenson-Lange D, Mikhailidis P, Gillett DS: Cardiotoxicity of 5-fluorouracil. Lancet 1977, 2:406-407
- Dabros W, Ochalska B: Vincristine-induced ultrastructural alterations of cardiac and smooth muscles in mice. Folia Histochem Cytochem 1979, 17:259-266
- 504. Bennett T, Gardiner SM, Tomlinson DR: Selective noradrenergic denervation of the heart following intravenous injection of vinblastine or vincristine. Naunyn-Schmiederbergs Arch Pharmacol 1976, 293:175-182
- Mandel EM: Vincristine-induced myocardial infarction. Cancer 1975, 36:1979–1982
- 506. De Lena M, Rossi A, Bonadonna G: Phase II trial of AMSA in refractory breast cancer. Cancer Treat Rep 1982, 66:403-404
- Falkson G: Multiple ventricular extrasystoles following administration of 4'-(9-acridinylamino)methanesulfonm-anisidide (AMSA). Cancer Treat Rep. 1980, 64:358
- m-anisidide (AMSA). Cancer Treat Rep 1980, 64:358
  508. Legha SS, Latrelle J, McCredle KB, Bodey GP: Neurologic and cardiac rhythm abnormalities associated with
  4'-(9-acridinylamino)methanesulfon-m-anisidide
  (AMSA) therapy. Cancer Treat Rep 1979, 63:2001-2003
- Omura GA, Winton EF, Vogler WR, Zuckerman KS, Grillo-Lopez AJ: Phase II study of amsacrine gluconate in refractory leukemia. Cancer Treat Rep 1983, 67:1131-1132
- 510. Riela AR, Kimball JC, Patterson RB, Land VJ: Echocardiographic and ECG abnormalities associated with AMSA in a child: A southwest oncology group study. Cancer Treat Rep 1981, 65:1121-1123
- Steinherz LJ, Steinherz PG, Mangiacasale D, Tan C, Miller DR: Cardiac abnormalities after AMSA administration. Cancer Treat Rep 1982, 66:483-488
- 512. Von Hoff DD, Elson D, Polk G, Coltman C Jr: Acute ventricular fibrillation and death during infusion of 4'-(9-acridinylamino)methanesulfon-m-anisidide (AMSA). Cancer Treat Rep 1980, 64:356-358
- 513. Vorobiof DA, Iturralde M, Falkson G: Amsacrine cardiotoxicity: Assessment of ventricular function by radionuclide angiography. Cancer Treat Rep 1983, 67: 1115-1117
- 514. Flandina C, Leto G, Tumminello FM, Messina L: Effects of amsacrine (m-AMSA), a new aminoacridine antitumor drug, on the rabbit heart. Cancer Treat Rep 1983, 67:467-474
- 515. Hamlin RL, Pipers FS, Nguyen K, Mihalko P, Folk RM: Acute cardiovascular effects of acridinyl anisidide (NSC-249992) following continuous intravenous infusion to anesthetized beagle hounds. PB2464120/AS, US Dept of Commerce, Springfield, Va, National Technical Information Service, 1976
- Lowe MC: In vitro evaluation of the cardiotoxic potential of AMSA. Cancer Treat Rep 1982, 66:1571-1573
- 517. Van Echo DA, Chiuten DF, Gormley PE, Lichtenfeld JL, Scoltoch M, Wiernik PH: Phase I clinical and pharmacological study of 4'-(9-acridinylamino)methanesulfon-m-anisidide using an intermittent biweekly schedule. Cancer Res 1979, 39:3881-3884

- 518. Will J, Splitter G, Lalich J, Dennis S, Dennis W: Adriamycin cardiotoxicity: A comparison with m-AMSA (NSC-249992). PB81-110421, US Dept of Commerce, Springfield, Va, National Technical Information Service, 1980
- Czarnecki CM: Animal models of drug-induced cardiomyopathy. Comp Biochem Physiol 1984, 79C:9-14
- 520. Czarnecki CM, Bautch MP, Fletcher TF: Quantitation of cardiac gross morphology during the development of FZ-induced cardiomyopathy in turkey poults. Avian Dis 1983, 27:188-195
- Czarnecki CM, Evanson OA: Myocardial calcium levels in furazolidone-induced cardiomyopathy in turkey poults. Comp Biochem Physiol 1983, 75C:207-209
- 522. Czarnecki CM, Grahn DA: A morphometric study of myocardial mitochondria and myofibrils in turkey poults during development of furazolidone-induced cardiomyopathy. Avian Dis 1980, 24:955-970
- 523. Czarnecki CM, Jankus EF: Effect of furazolidone on heart weights and myocardial moisture content in turkey poults. Avian Dis 1965, 19:622-625
- 524. Czarnecki CM, Jankus EF, Hultgren BD: Effects of furazolidone on the development of cardiomyopathies in turkey poults. Avian Dis 1974, 18:125-133
- 525. Czarnecki CM, Jegers A, Jankus EF: Characterization of glycogen in selected tissues of turkey poults with spontaneous round heart disease and furazolidone-induced cardiomyopathy. Acta Anat 1979, 102:33-39
   526. Czarnecki CM, Reneau JK, Jankus EF: Effect of
- 526. Czarnecki CM, Reneau JK, Jankus EF: Effect of furazolidone on glycogen deposition in the left ventricle of turkey hearts. Avian Dis 1974, 18:551-558
- 527. Czarnecki CM, Reneau JK, Jankus EF: Blood glucose and tissue glycogen levels in turkey poults with spontaneous round heart disease and furazolidone-induced cardiomyopathy. Avian Dis 1975, 19:773-780
- Czarnecki CM, Salam A, Caldwell R, Jankus EF: Activity of alpha-1,4-glucosidase in furazolidone-induced glycogenosis. Poult Sci 1978, 57:301-303
- 529. Feron VJ, van Stratum PGC: The effect of furazolidone on broiler chickens fed rations containing amprolium or zoalene: II. Intoxication phenomena at continuous administration during six weeks. Tijdschr Diergeenskd 1966, 9:571-579
- 530. Good AL, Czarnecki CM: The production of cardiomyopathy in turkey poults by the oral administration of furazolidone. Avian Dis 1980, 24:980-988
- Gwathmey JK, Hamlin RL: Protection of turkeys against furazolidone-induced cardiomyopathy. Am J Cardiol 1983, 52:626-628
- Hamlin RL: Animal models of dilated cardiomyopathy. Dilated Cardiomyopathy. Edited by DV Unverferth, Mount Kisco, New York, Futura Publ, 1985, pp 257-283
- 533. Jensen LS, Chang CH, Washburn KW: Differential response in cardiomyopathy of chicks and turkeys to furazolidone toxicity. Avian Dis 1975, 19:596-602
- furazolidone toxicity. Avian Dis 1975, 19:596-602
  534. Mustafa AI, Idris SO, Ali BH, Mahdi BM, Abu Elgasim AI: Furazolidone poisoning associated with cardiomyopathy in chickens. Vet Rec 1984, 115:251
- 535. Powers MD, Good AL, Czarnecki CM, Evanson OA: Monoamine oxidase inhibition and furazolidoneinduced cardiomyopathy in turkey poults. Poult Sci 1983, 62:1850-1855
- 536. Schaffer SW, Czarnecki CM, Cawthray M, Chovan JP: Cardiac taurine levels and sarcolemmal calcium binding activity in furazolidone-induced cardiomyopathy. Comp Biochem Physiol 1981, 69:149-151
- Schaffer SW, Czarnecki CM, McClune J: Role of taurine in furazolidone-induced cardiomyopathy. Comp Biochem Physiol 1982, 72C:137-140
- 538. Simpson CF, Rollinghoff W, Preisig R, Fisher MJ: Hepatitis, cardiomyopathy and hemodynamics in furazolidone-induced round heart disease of turkeys. Can J Comp Med 1979, 43:345-351

- 539. Staley NA, Noren GR, Bandt CM, Sharp HL: Furazolidone-induced cardiomyopathy in turkeys: Association with a relative-antitrypsin deficiency. Am J Pathol 1978, 91:531-544
   540. Van Vleet JF, Ferrans VJ: Furazolidone-induced con-
- 540. Van Vleet JF, Ferrans VJ: Furazolidone-induced congestive cardiomyopathy in ducklings: Lack of protection from selenium, vitamin E and taurine supplements. Am J Vet Res 1983, 44:1143-1148
- Van Vleet JF, Ferrans VJ: Furazolidone-induced congestive cardiomyopathy in ducklings: Regression of cardiac lesions after cessation of furazolidone ingestion. Am J Vet Res 1983, 44:1007-1013
- Van Vleet JF, Ferrans VJ: Furazolidone-induced congestive cardiomyopathy in ducklings: Myocardial ultrastructural alterations. Am J Vet Res 1983, 44:1014–1023
- 543. Bigland CH: Ascites and edema in brooded turkey poults in Alberta. Can J Comp Med 1950, 14:144-156
  544. Dewar WA, Siller WG: Sodium toxicity resulting from
- 544. Dewar WA, Siller WG: Sodium toxicity resulting from feeding hen egg albumen powder to turkey poults. Br Poult Sci 1971, 12:535-543
- 545. Scrivner LH: Édema and ascites in poults. J Am Vet Med Assoc 1946, 108:27-32
- 546. Sibbald IR, Pepper WF, Slinger SJ: Sodium chloride in the feed and drinking water of chicks. Poult Sci 1962, 41:541-545
- 547. Adler JH, Nobel TA, Egyed M, Neuman F: Some effects of feeding *Trigonella foenum-graecum* straw to cattle. Refuch Vet 1960, 17:166-171
- 548. Dewan ML, Henson JB, Dollahite JW, Bridges CH: Toxic myodegeneration in goats produced by feeding mature fruits from the coyotillo plant (Karwinskia humboldtiana). Am J Pathol 1965, 46:215-226
- boldtiana). Am J Pathol 1965, 46:215-226
  549. Dollahite JW, Henson JB: Toxic plants as the etiologic agent of myopathies in animals. Am J Vet Res 1965, 26:749-752
- 550. Henson JB, Dollahite JW: Toxic myodegeneration in calves produced by experimental Cassia occidentalis intoxication. Am J Vet Res 1966, 27:947-949
- Henson JB, Dollahite JW, Bridges CH, Rao RR: Myodegeneration in cattle grazing Cassia species. J Am Vet Med Assoc 1965, 147:142-145
- 552. Harter LR, Naude TW, Adelaar TF, Smit JD, Codd LE: Suggestion of the plant Fadogia monticola Robyns as an additional cause of gousiekte in ruminants. Onderstepoort J Vet Res 1972, 39:71-82
- stepoort J Vet Res 1972, 39:71-82

  553. Marais JSC: Monofluoroacetic acid, the toxic principle of "gifblaar" Dichapetalum cymosum (Hook) Engl. Onderstepoort J Vet Res 1944, 20:67-73
- 554. Mercer HD, Neal FC, Himes JA, Edds GT: Cassia occidentalis toxicosis in cattle. J Am Vet Med Assoc 1967, 151:735-741
- 555. O'Hara PJ, Pierce KR, Read WK: Degenerative myopathy associated with ingestion of Cassia occidentalis L.: Clinical and pathologic features of the experimentally induced disease. Am J Vet Res 1969, 30:2173-2180
- 556. Panciera RJ, Johnson L, Osburn BI: A disease of cattle grazing hairy vetch pasture. J Am Vet Med Assoc 1966, 148:804-808
- 557. Pretorius PJ, Terblanche M, Van der Welt JD, Van Ryssen JCJ: Cardiac failure in ruminants caused by gousiekte. Recent Adv Stud Card Struct Metab 1973, 2:385-397
- 558. Schultz RA, Coetzer JAW, Kellerman TS, Naude TW: Observations on the clinical, cardiac and histopathological effects of fluoroacetate in sheep. Onderstepoort J Vet Res 1982, 49:237-245
- 559. Snyman LD, Van der Walt JJ, Pretorius PJ: A study on the function of some subcellular systems of the sheep myocardium during gousiekte: I. The energy production system. Onderstepoort J Vet Res 1982, 49:215-220
- Whitten JH, Murray LR: The chemistry and pathology of Georgina River poisoning. Aust Vet J 1963, 39:168-173

- Kasali OB, Krook L, Pond WG, Wasserman RH: Cestrum diurnum intoxication in normal and hyperparathyroid pigs. Cornell Vet 1977, 67:190-221
- Long GG: Acute toxicosis in swine associated with excessive dietary intake of vitamin D. J Am Vet Med Assoc 1984, 184:164-170
- 563. Quarterman J, Dalgarno AC, Adam A, Fell BF, Boyne R: The distribution of vitamin D between the blood and the liver in the pig, and observations on the pathology of vitamin D toxicity. Br J Nutr 1964, 18:65-77
- 564. Blood DC, Radostits OM, Henderson JA: Veterinary Medicine, 6th edition, London, Baillière and Tindall, 1983, pp 1179-1180
- 565. Krook L, Wasserman RH, McEntee K, Brokken TD, Tiegland MB: Cestrum diurnum poisoning in Florida cattle. Cornell Vet 1975, 65:557-575
- 566. Krook L, Wasserman RM, Shively JN, Tashjian AH Jr, Brokken TD, Morton JF: Hypercalcemia and calcinosis in Florida horses: Implication of the shrub, Cestrum diurnum, as the causative agent. Cornell Vet 1975, 65:26-56
- Gillman T, Grant RA, Hathorn M: Histochemical and chemical studies of calciferol-induced vascular injuries. Br J Exp Pathol 1960, 41:1-18
- 568. Grant RA, Gillman T, Hathorn M: Prolonged chemical and histochemical changes associated with wide-spread calcification of soft tissues following brief acute calciferol intoxication. Br J Exp Pathol 1963, 44:220-232
- Ham AW: Mechanism of calcification in the heart and aorta in hypervitaminosis D. Arch Pathol 1932, 14:613-626
- 570. Hass GM, Trucheart RE, Taylor CB, Stampe M: An experimental histologic study of hypervitaminosis D. Am J Pathol 1958, 34:395-431
- Shohl AT, Goldblatt H, Brown HB: The pathologic effects upon rats of excess irradiated ergosterol. J Clin Invest 1930, 8:505-531
- 572. Takeo S, Schraven E, Keil M, Nitz R-E: Vitamin D-induced myocardial lesions and the protection by carbocromen. Arzneim Forsch/Drug Res 1982, 32:1412-1417
- Wrzolek MA: The effect of zinc on vitamin D-induced cardiac necrosis. J Mol Cell Cardiol 1985, 17:109-117
- Wrzolkowa T, Zydowo M: Ultrastructural studies on the vitamin D-induced heart lesions in the rat. J Mol Cell Cardiol 1980, 12:1117-1133
- 575. Schoeb TR, Panciera RJ: Pathology of blister beetle (*Epicauta*) poisoning in horses. Vet Pathol 1979, 16:18-31
- 576. Abdellatif AMM, Vles RO: Pathological effects of dietary rapeseed oils with high or low erucic acid content in ducklings. Poult Sci 1973, 52:1932-1936
- 577. Beare-Rogers JL, Nera EA: Cardiac fatty acids and histopathology of rats, pigs, monkeys and gerbils fed rapeseed oil. Comp Biochem Physiol 1972, 41B:793-800
- 578. Charlton KM, Corner AH, Davey K, Kramer JKG, Mahadevan S, Sauer FD: Cardiac lesions in rats fed rapeseed oils. Can J Comp Med 1975, 39:261-269
- 579. Chien KR, Bellary A, Nicar M, Mukherjec A, Buja LM: Induction of a reversible cardiac lipidosis by a dietary long-chain fatty acid (erucic acid). Relationship to lipid accumulation in border zones of myocardial infarcts. Am J Pathol 1983, 112:68-77
- Clandinin MT, Yamashiro S: Effect of dietary supplementation with stearic acid on the severity of myocardial lesions. Res Vet Sci 1983, 35:306-309
- Ratanasethkul C, Riddell C, Salmon RE, O'Neil JB: Pathological changes in chickens, ducks and turkeys fed high levels of rapeseed oil. Can J Comp Med 1976, 40:360-369
- Sauer FD, Kramer JKG: The metabolism of long-chain monoenoic fatty acids in heart muscle and their cardiopathogenic implications. Adv Nutr Res 1980, 3:207-230
- 583. Umemura T, Slinger SJ, Bhatnager MK, Yamashiro S:

- Histopathology of the heart from rats fed rapeseed oils. Res Vet Sci 1978, 25:318-322
- 584. Yamashiro S, Clandinin MT: Myocardial ultrastructure of rats fed high and low erucic rapeseed oils. Exp Mol Pathol 1980, 33:55-64
- 585. Gaunt IF, Grasso P, Gangolli SD: Brominated maize oil: I. Short-term toxicity and bromine-storage studies in rats fed brominated maize oil. Food Cosmet Toxicol 1971, 9:1-11
- 586. Grice HC, Wiberg GS, Heggtveit HA: Studies in food additives cardiomyopathies, 353 pp 189-201
- 587. Munro IC, Hand B, Middleton EJ, Heggtveit HA, Grice HC: Toxic effects of brominated vegetable oils in rats. Toxicol Appl Pharmacol 1972, 22:432-439
- 588. Munro IC, Hasnain S, Salem FA, Goodman T, Grice HC, Heggtveit HA: Cardiotoxicity of brominated vegetable oils. Recent Adv Stud Card Struct Metab 1972, 1:588-595
- Munro IC, Middleton EJ, Grice HC: Biochemical and pathological changes in rats fed brominated cottonseed oil for 80 days. Food Cosmet Toxicol 1969, 7:25-33
- 590. Munro IC, Salem FA, Goodman T, Hasnain SH: Biochemical and pathological changes in the heart and liver of rats given brominated cottonseed oil. Toxicol Appl Pharmacol 1969, 19:62-70
- Kusewitt DF, Wagner JE, Dixon LW, Anderson PA: Fatal myocarditis in mice fed rancid purified feed. Lab Anim Sci 1984, 34:70-74
- 592. Smith HA: The pathology of gossypol poisoning. Am J Pathol 1957, 33:353-365
- 593. Patton CS, Legendre AM, Gompf RE, Walker MA: Heart failure caused by gossypol poisoning in two dogs. J Am Vet Med Assoc 1985, 187:625-627
- 594. West JL: Lesions of gossypol poisoning in the dog. J Am Vet Med Assoc 1940, 96:74-76
- Hendy RJ, Abraham R, Grasso P: The effect of chloroquine on rat heart lysosomes. J Ultrastruct Res 1969, 29:485-495
- 596. Ridout RM, Decker RS, Wildenthal K: Chloroquineinduced lysosomal abnormalities in cultured foetal mouse hearts. J Mol Cell Cardiol 1978, 10:175-183
- 597. Smith B, O'Grady F: Experimental chloroquine myopathy. J Neurol Neurosurg Psychiat 1966, 29:255-258
- Ehrich WE, Bellet S, Lewey FH: Cardiac changes from CO poisoning. Am J Med Sci 1944, 208:511-523
- Kjeldsen K, Thomsen HK, Astrup P: Effects of carbon monoxide on myocardium: Ultrastructural changes in rabbits after moderate, chronic exposure. Circ Res 1974, 34:339-348
- Lough J: Cardiomyopathy produced by cigarette smoke: Ultrastructural observations in guinea pigs. Arch Pathol Lab Med 1978, 102:377-380
- 601. Suzuki T: Effects of carbon monoxide inhalation on the fine structure of the rat heart muscle. Tohoku J Exp Med 1969, 97:197-211
- 602. Thomsen HK, Kjeldsen K: Threshold limit for carbon monoxide-induced myocardial damage. Arch Environ Health 1974, 29:73-78
- 603. Yarom R, More R, Sherman Y, Yagen G: T-2 toxininduced pathology in the hearts of rats. Br J Exp Pathol 1983, 64:570-577
- 604. Kellner A, Robertson T: Selective necrosis of cardiac and skeletal muscle induced experimentally by means of proteolytic enzyme solutions given intravenously. J Exp Med 1954, 99:387-404
- 605. Ruffolo PR: The pathogenesis of necrosis: I. Correlated light and electron microscopic observations of the myocardial necrosis induced by the intravenous injection of papain. Am J Pathol 1964, 45:741-756
- 606. Jasmin G: Toxic action of paraphenylenediamine in the rat and various other rodents. Rev Canad Biol 1961, 20:37-46
- 607. Jasmin G, Gareau R: Histopathological study of mus-

- cle lesions produced by paraphenylenediamine in rats. Br J Exp Pathol 1961, 42:592-596
- 608. Grasso P, Muir A, Golberg L, Batstone E: Studies on Brown FK: IV. Cytopathic effects of Brown FK on cardiac and skeletal muscle in the rat. Food Cosmet Toxicol 1968, 6:13-24
  609. Boor PJ, Ferrans VJ: Ultrastructural alterations in
- Boor PJ, Ferrans VJ: Ultrastructural alterations in allylamine-induced cardiomyopathy: Early lesions. Lab Invest 1982, 47:76-86
- Boor PJ, Moslen MT, Reynolds ES: Allylamine cardiotoxicity: I. Sequence of pathologic events. Toxicol Appl Pharmacol 1979, 50:581-592
- Boor PJ, Nelson TJ, Chieco P: Allylamine cardiotoxicity: II. Histopathology and histochemistry. Am J Pathol 1980, 100:739-764
- 612. Lalich JJ, Allen JR, Paik WCW: Myocardial fibrosis and smooth muscle cell hyperplasia in coronary arteries of allylamine-fed rats. Am J Pathol 1972, 66:225-234
- Will JA, Rowe GG, Olson L, Crampton CW: A chemically induced acute model of myocardial damage in intact calves. Res Commun Chem Pathol Pharmacol 1971, 2:61-66
- 614. Berger JM, Bencosme SA: Divergence in patterns of atrial and ventricular cardiocyte degeneration: Studies with plasmocid. J Mol Cell Cardiol 1971, 2:41-49
- 615. D'Agostino AN: An electron microscopic study of skeletal and cardiac muscle of the rat poisoned by plasmocid. Lab Invest 1963, 12:1060-1071
- 616. Hicks SP: Brain metabolism in vivo: II. The distribution of lesions caused by azide, malonitrile, plasmocid and dinitrophenol poisoning in rats. Arch Pathol 1950, 50:545-561
- 617. Balentine JD: Cardiovascular system and skeletal muscle. Pathology of Oxygen Toxicity. New York, Academic Press, 1982, pp 214-348
- Press, 1982, pp 214-348
  618. Busing CM, Kreinsen U, Buhler F, Bleyl U: Light and electron microscopic examinations of experimentally produced heart muscle necroses following normobaric hyperoxia. Virchows Arch [Pathol Anat] 1975, 366:137-147
- 619. Hughson M, Balentine JD, Daniell HB: The ultrastructural pathology of hyperbaric oxygen exposure: Observations on the heart. Lab Invest 1977, 37:516-525
- Alexander CS, Sekhri KK, Nagasawa HT: Alcoholic cardiomyopathy in mice: Electron microscopic observations. J Mol Cell Cardiol 1977, 9:247-254
- Hall JL, Rowlands DT: Cardiotoxicity of alcohol: An electron microscopic study in the rat. Am J Pathol 1970, 60:153-164
- 622. Noren GR, Staley NA, Einzig S, Mikell FL, Asinger RW: Alcohol-induced congestive cardiomyopathy: An animal model. Cardiovasc Res 1983, 17:81-87
- 623. Regan TJ: Alcoholic cardiomyopathy. Prog Cardiovasc Dis 1984, 27:141-152
- 624. Rossi MA: Alcohol and malnutrition in the pathogenesis of experimental alcoholic cardiomyopathy. J Pathol 1980, 130:105-116
- Rossi MA, Olivera JSM, Zucoloto S, Becker PFL: Norepinephrine levels and morphologic alterations of myocardium in chronic alcoholic rats. Beitr Pathol 1976, 159:51-60
- 626. Kino M: Chronic effects of ethanol under partial inhibition of catalase activity in the rat heart: Light and electron microscopic observations. J Mol Cell Cardiol 1981, 13:5-21
- 627. Mattfeldt T, Mall G, Volk B: Morphometric analysis of rat heart mitochondria after chronic ethanol treatment. J Mol Cell Cardiol 1980, 12:1311-1319
- 628. Polimeni PI, Otten MD, Hoeschen LE: In vivo effects of ethanol on the rat myocardium: Evidence for a reversible, non-specific increase of sarcolemmal permeability. J Mol Cell Cardiol 1983, 15:113-122
- 629. Regan TJ, Ettinger PO, Haider B, Oldewurtel HA, Lyons

- MM: The role of ethanol in cardiac disease. Annu Rev Med 1977, 28:393-409
- 630. Sarma JSM, Ikeda S, Fischer R, Maruyama Y, Weishaar R, Bing RJ: Biochemistry and contractility properties of heart muscle after prolonged ethanol administration. J Mol Cell Cardiol 1976, 8:951-972
- 631. Schreiber S, Brinden K, Oratz M, Rothschild MA: Ethanol, acetaldehyde and myocardial protein synthesis. J Clin Invest 1972, 51:2820-2826
  632. Segal LD, Rending SV, Choquet V, Chacko K, Amster-
- 632. Segal LD, Rending SV, Choquet V, Chacko K, Amsterdam EA, Mason DT: Effects of chronic graded ethanol consumption in the metabolism, ultrastructure, and mechanical function of the rat heart. Cardiovasc Res 1975, 9:649-663
- 633. Segel LD, Rendig SV, Mason DT: Alcohol-induced cardiac hemodynamic and Ca flux dysfunctions are reversible. J Mol Cell Cardiol 1981, 13:443-445
- 634. Whitman V, Schuler HG, Musselman J: Effects of chronic ethanol consumption on the myocardial hypertrophic response to a pressure overload in the rat. J Mol Cell Cardiol 1980, 12:519-525
- 635. Miller H, Abelmann WH: Effects of dietary ethanol upon experimental trypanosomal (*T cruzi*) myocarditis. Proc Soc Exp Biol Med 1967, 126:193-198
- 636. Morin Y, Roy PE, Mohiuddin SM, Taskar PK: The influence of alcohol on viral and isoproterenol cardiomyopathy. Cardiovasc Res 1967, 3:363-368
- 637. Anderson HH, Leake CD: The oral toxicity of emetine hydrochloride and certain related compounds in rabbits and cats. Am J Trop Med 1930, 10:249-259
- 638. Khan MY, Haider B, Thind IS: Emetine-induced cardiomyopathy in rabbits. J Submicrosc Cytol 1983, 15:495-507
- 639. Pierce MB, Bulloch RT, Murphy ML: Selective damage of myocardial mitochondria due to emetine hydrochloride. Arch Pathol 1971, 91:8-18
- 640. Rinehart JF, Anderson HH: Effect of emetine on cardiac muscle. Arch Pathol 1931, 11:546-553
- Zbinden G, Kleinert R, Rageth B: Assessment of emetine cardiotoxicity in a subacute toxicity experiment in rats. J Cardiovasc Pharmacol 1980, 2:155-164
- 642. Cohrs P: Circulatory system. Textbook of the Special Pathological Anatomy of Domestic Animals. New York, Pergamon Press, 1967, pp 1-72
  643. Fernandez LA, Downing SE: Cardiomyopathy produced
- Fernandez LA, Downing SE: Cardiomyopathy produced in rats with acute renal hypertension. J Lab Clin Med 1980, 95:159-167
- 644. Gavras H, Kremer D, Brown JJ, Gray B, Lever AF, Mac-Adam RF, Medina A, Morton JJ, Robertson JIS: Angiotensin- and norepinephrine-induced myocardial lesions: Experimental and clinical studies in rabbits and man. Am Heart J 1975, 89:321-332
- 645. Giacomelli F, Anversa P, Weiner J: Effect of angiotensininduced hypertension on rat coronary arteries and myocardium. Am J Pathol 1976, 84:111-138
- 646. Holman RL: Acute necrotizing arteritis, aortitis, and auriculitis following uranium nitrate injury in dogs with altered plasma proteins. Am J Pathol 1941, 17:359-381
- 647. Morioka S, Simon G: Echocardiographic evidence for early left ventricular hypertrophy in dogs with renal hypertension. Am J Cardiol 1982, 49:1890-1895
- 648. Muirhead EE: Renal tissue and extracts vs cardiovascular injury. Arch Pathol 1963, 76:613-619
- 649. Platt H: Morphological changes in the cardiovascular system associated with nephritis in dogs. J Pathol Bacteriol 1952, 64:539-549
- 650. Winternitz MC, Mylon E, Waters LL, Katzenstein R: Studies on the relation of the kidney to cardiovascular disease. Yale J Biol Med 1940, 12:623-687
- 651. King JM, Roth L, Haschek WM: Myocardial necrosis secondary to neural lesions in domestic animals. J Am Vet Med Assoc 1982, 180:144-148
- 652. Burch GE, Sohal RS, Sun SC, Colcolough HL: Effects

- of experimental intracranial hemorrhage on the ultrastructure of the myocardium of mice. Am Heart J 1969, 77:427-429
- 653. Burch GE, Sun SC, Colcolough HL, DePasquale NP, Sohal RS: Acute myocardial lesions following experimentally-induced intracranial hemorrhage in mice: A histological and histochemical study. Arch Pathol 1967, 84:517-521
- 654. Hawkins WE, Clower BR: Myocardial damage after head trauma and simulated intracranial hemorrhage in mice: The role of the autonomic nervous system. Cardiovasc Res 1971, 5:524-529
- 655. Hunt D, Gore I: Myocardial lesions following experimental intracranial hemorrhage. Prevention with propranolol. Am Heart J 1972, 83:232-236
- 656. Jacob WA, Van Bogaert A, de Groodt-Lasseal MHA: Myocardial ultrastructure and haemodynamic reactions during experimental subarachnoid hemorrhage. J Mol Cell Cardiol 1972, 4:287-298
- 657. Kaye MP, McDonald RH, Randall WC: Systolic hypertension and subendocardial hemorrhages produced by electrical stimuation of the stellate ganglion. Circulation 1961, 9:1164-1170
- 658. Klouda MA, Brynjolfsson G: Cardiotoxic effects of electrical stimulation of the stellate ganglia. Ann NY Acad Sci 1969, 156:271-280
- 659. Greenhoot JH, Reichenbach DD: Cardiac injury and subarachnoid hemorrhage: A clinical, pathological, and physiological correlation. J Neurosurg 1969, 30:521-531 660. Groover ME, Stout C: Neurogenic myocardial necro-
- sis. Angiology 1965, 16:180-186
- 661. Manning GW, Hall GE, Banting FG: Vagus stimulation and the production of myocardial damage. Can Med Assoc J 1937, 37:314-318
- 662. Afanassiev YI, Trepilets VY: Histostructural changes in the rabbit myocardium after stimulation of some of the hypothalamic nuclei. Folia Morphol (Praha) 1977, 25:260-265
- 663. Melville KI, Blum B, Shister H, Silver MD: Cardiac ischemic changes and arrhythmias induced by hypothalamic stimulation. Am J Cardiol 1963, 12:781-791
- 664. Melville KI, Garvey HL, Gillis RA: Neurogenic lesions of heart muscle. Recent Adv Stud Card Struct Metab 1973, 2:443-447
- 665. Melville KI, Garvey HL, Shister HE, Knaack J: Central nervous system stimulation and cardiac ischemic changes in monkeys. Ann NY Acad Sci 1969, 156: 241-260
- 666. Macintire DK, Snider TG: Cardiac arrhythmias associated with multiple trauma in dogs. J Am Vet Med Assoc 1984, 184:541-545
- 667. Reichenbach DD, Benditt EP: Catecholamine and cardiomyopathy: The pathogenesis and potential importance of myofibrillar degeneration. Hum Pathol 1970,
- 668. Sharma, VN, Barar FS: Restraint stress as it influences the myocardium of rat. Indian J Med Res 1966, 54:1102–1107
- 669. Fani K, Jiminez FA, De Soto F: Heart morphological changes in rats placed in a crowded environment. J Toxicol Environ Health 1977, 3:421-429
- 670. Weber HW, Van der Walt JJ: Cardiomyopathy in crowded rabbits: A preliminary report. S Afr Med J 1973, 47:1591–1595
- 671. Weber HW, Van der Walt JJ: Cardiomyopathy in crowded rabbits. Recent Adv Stud Card Struct Metab 1975, 6:471-477
- 672. Lauria P, Sharma VN, Vanjani S: Effect of prolonged stress of repeated electric shock on rat myocardium. Indian J Physiol Pharmacol 1972, 16:315-318
- 673. Corley KC, Mauck HP, Shiel F: Cardiac responses as-

- sociated with "yoked-chair" shock avoidance in squirrel monkeys. Psychobiology 1975, 12:439-444
- 674. Corley KC, Shiel FO, Mauck HP, Clark LS, Barber JH: Myocardial degeneration and cardiac arrest in squirrel monkey: Physiological and psychological correlates. Psychophysiology 1977, 14:322-328
- 675. Corley KC, Shiel FO, Mauck HP, Greenhoot J: Electrocardiographic and cardiac morphological changes associated with environmental stress in squirrel monkeys. Psychosom Med 1973, 35:361-364
- 676. Babero BB, Yousef MK, Wawerna JC: Histopathological changes in cold-exposed kangaroo rats, Dipodomys merriami. Comp Biochem Physiol 1971, 39:361-366
- 677. Lin MT, Chai CY, Sun SC, Kau SL: Myocardial lesions produced by external heat or cold exposure in rats. Chin J Physiol 1977, 22:115–125
- 678. Tanaka M: Electron microscopic study of cardiac lesions induced in rats by isoproterenol and by repeated stress: With suggestion that idiopathic cardiomyopathy may be a "disease of adaptation." Jpn Circ J 1981, 45: 1342-1354
- 679. Tanaka M, Tsuchihashi Y, Katsume H, Ijichi H, Ibata Y: Comparison of cardiac lesions induced in rats by isoproterenol and by repeated stress of restraint and water immersion with special reference to etiology of cardiomyopathy. Jpn Circ J 1980, 44:971-980
- 680. Kleimenova NN, Arefolov VA, Bondarenko NA: [Effect of chronic stress on the ultrastructure of the myocar-dium and hypothalamus of "emotional" and "unemotional" rats]. Biull Eksp Biol Med 1983, 95:1:18-21
- 681. Meerson FZ: Pathogenesis and prophylaxis of cardiac lesions in stress. Adv Myocardiol 1983, 4:3-21
- 682. Meerson FZ, Samosudova NV, Glagoleva EV, Shimkovich MV, Belkina LM: [Disorders of myocardial contraction and cardiomyocyte ultrastructure after emotional stress]. Arkh Anat Gistol Embriol 1983, 84: 2:43-49
- 683. Raab W: Emotional and sensory stress factors in myocardial pathology: Neurogenic and hormonal mechanisms in pathogenesis, therapy, and prevention. Am
- Heart J 1966, 72:538-564 684. Lawler JE, Barker GF, Hubbard JW, Schaub RG: Effects of stress on blood pressure and cardiac pathology of rats with borderline hypertension. Hypertension 1981, 31:496-505
- 685. Burns JW, Laughlin H, Witt WM, Young JT, Ellis JP Jr: Pathophysiologic effects of acceleration stress in the miniature swine. Aviat Space Environ Med 1983, 54:881-893
- 686. Raab W, Chaplin JP, Bajusz E: Myocardial necroses produced in domesticated rats and in wild rats by sensory and emotional stresses. Proc Soc Exp Biol Med 1964, 116:665-669
- 687. Horne WA, Gilmore DR, Dietze AE, Freden CO, Short CE: Effects of gastric distention-volvulus on coronary blood flow and myocardial oxygen consumption in the dog. Am J Vet Res 1984, 46:98-104
- 688. Muir WW: Gastric dilatation/volvulus in the dog, with emphasis on cardiac arrhythmias. J Am Vet Med Assoc 1982, 180:739-742 689. Muir WW, Weisbrode SE: Myocardial ischemia in dogs
- with gastric dilatation/volvulus. J Am Vet Med Assoc 1982, 181:363-366
- 690. Bradley R, Markson LM, Bailey J: Sudden death and myocardial necrosis in cattle. J Pathol 1981, 135:19-38
- 691. Jones TO: Sudden death in calves at feeding time. Vet Rec 1979, 104:414
- 692. Schofield FW: Sudden death in calves associated with myocardial degeneration. Can J Comp Med 1947, 11:324-329

- 693. Raab W, Bajusz E, Kimura H, Herrlich HC: Isolation, stress, myocardial electrolytes, and epinephrine cardiotoxicity in rats. Proc Soc Exp Biol Med 1968, 127:142-147
- 694. Balazs R, Murphy JB, Grice HC: The influence of environmental changes on the cardiotoxicity of isoprenaline in rats. J Pharm Pharmacol 1962, 14:750-755
- 695. Hatch A, Balazs T, Wiberg GS, Grice HC: Long-term isolation stress in rats. Science 1963, 142:507
- 696. Welch BL, Welch AS: Graded effect of social stimulation upon d-amphetamine toxicity, aggressiveness and heart and adrenal weight. J Pharmacol Exp Ther 1966, 151:331-338
- 697. Perret M: Stress-effects on Microcebus murinus. Folia Primatol (Basel) 1982, 39:63-114
- 698. Bartsch RC, McConnell EE, Imes GD, Schmidt JM: A review of exertional rhabdomyolysis in wild and domestic animals and man. Vet Pathol 1977, 14:314-324
- 699. McConnell EE, Basson PA, DeVos V, Myers BJ, Kuntz RE: A survey of diseases among 100 free-ranging baboons (Papio ursinus) from the Kruger National Park. Onderstepoort J Vet Res 1974, 41:97-168
- 700. Mugera GM, Wandera JG: Degenerative polymyopathies in East African domestic and wild animals. Vet Rec 1967, 80:410-413
- 701. Groover ME Jr, Seljeskos EL, Haglin JJ, Hitchcock CR: Myocardial infarction in the Kenya baboon without demonstrable atherosclerosis. Angiology 1963, 14:408-416
- 702. Weber HW, Van der Welt JJ, Greeff MJ: Spontaneous cardiomyopathies in Chacma baboons. Recent Adv Stud Card Struct Metab 1973, 2:361-375
- 703. Lindholm A, Johansson H, Kjaersgaard P: Acute rhabdomyolysis ("tying-up") in standardbred horses: A morphological and biochemical study. Acta Vet Scand 1974, 15:325-339
- 704. Cowan MJ, Giddens WE, Reichenbach DD: Selective myocardial cell necrosis in nonhuman primates. Arch Pathol Lab Med 1983, 107:34-39
- 705. Cawley GD, Bradley R: Sudden death in calves associated with acute myocardial degeneration and selenium deficiency. Vet Rec 1978, 103:239-240
- 706. Rogers PAM, Poole DBR: Sudden death in calves. Vet Rec 1978, 103:366
- 707. Bergmann V: Changes of cardiac and skeletal muscle in pigs following transport stress: An electron microscopic study. Exp Pathol 1979, 17:243-248
- 708. Johansson G, Jönsson L: Myocardial cell damage in the porcine stress syndrome. J Comp Pathol 1977, 87:67-74
- 709. Johansson G, Jönsson L, Lannek N, Blomgren L, Lindberg P, Poupa O: Severe stress-cardiopathy in pigs. Am Heart J 1974, 87:451-457
- 710. Johansson G, Olsson K, Häggendal J, Jönsson L, Thorén-Tolling K: Effect of stress on myocardial cells and blood levels of catecholamines in normal and amygdalectomized pigs. Can J Comp Med 1982, 46:176-182
- 711. Jönsson L, Johansson G: Cardiac muscle cell damage induced by restraint stress. Virchows Arch Cell Pathol B 1974, 17:1-12
- 712. Topel DG, Christian LL: Porcine stress syndome. Diseases of Swine. 5th edition, Edited by AD Leman, RD Glock, WL Mengeling, RHC Penny, E Scholl, B Straw. Ames, Iowa, Iowa State University Press, 1981, pp 647-655
- 713. Haggendal J, Johansson G, Jönsson L, Thorén-Tolling K: Effect of propranolol on myocardial cell necroses and blood levels of catecholamines in pigs subjected to stress. Acta Pharmacol Toxicol (Copenh) 1982, 50:58-66
- 714. Thorén-Tolling K, Jönsson L: Creatine kinase isoenzymes in serum of pigs having myocardial and skeletal muscle necrosis. Can J Comp Med 1983, 47:207-216

- 715. Thielscher HH: Zur Pathogenese des akaten Herzversagens veim Schwein, Tierärztl Unschau 1984, 39: 692-694
- 716. Gronert GA: Malignant hyperthermia. Anesthesiology 1980, 53:395-423
- 717. Fenoglio JJ Jr, Irey NS: Myocardial changes in malignant hyperthermia. Am J Pathol 1977, 89:51-58
- 718. Mambo NC, Silver MD, McLaughlin PR, Huckell VF, McEwan PM, Britt BA, Morch JE: Malignant hyperthermia susceptibility: A light and electron microscopic study of endomyocardial biopsy specimens from nine patients. Hum Pathol 1980, 11:381-388
- 719. Fajardo LF, Eltringham JR, Stewart JR: Combined cardiotoxicity of adriamycin and X-radiation. Lab Invest 1976, 34:86-96
- 720. Fajardo LF, Stewart JR: Pathogenesis of radiationinduced myocardial fibrosis. Lab Invest 1973, 29:244-257
- 721. Fajardo LF, Stewart JR: Experimental radiation-induced heart disease: I. Light microscopic studies. Am J Pathol 1970, 59:299-315
- 722. Fajardo LF, Stewart JR, Cohn KE: Morphology of radiation-induced heart disease. Arch Pathol 1968, 86:512-519
- 723. Khan MY: Radiation-induced cardiomyopathy: I. An electron microscopic study of cardiac muscle cells. Am J Pathol 1973, 73:131-146
- 724. Khan MY: Radiation-induced cardiomyopathy: II. An electron microscopic study of myocardial microvasculature. Am J Pathol 1974, 74:125-136
- 725. Lauk S, Kiszel Z, Buschmann J, Trott K-R: Radiationinduced heart disease in rats. Int J Radiat Oncol Biol Phys 1985, 11:801-808
- 726. Maeda S: Pathology of experimental radiation pancarditis: I. Observation on radiation-induced heart injuries following a single dose of X-ray irradiation to rabbit heart with special reference to its pathogenesis. Acta Pathol Jpn 1980, 30:59-78
- 727. Selwyn AP: The cardiovascular system and radiation. Lancet 1983, 2:152-154
- 728. Stewart JR, Fajardo LF: Radiation-induced heart disease: An update. Prog Cardiovasc Dis 1984, 27:173-194
  729. Tajuddin MR, Johri SK, Tarig M, Ram V: Effects of pro-
- pranolol and hydrocortisone pretreatment on radiationinduced myocardial injury in rats. Adv Myocardial 1983, 4:255-262
- 730. Gavin PR, Gillette EL: Radiation response of the canine cardiovascular system. Radiat Res 1982, 90:489-500
- 731. Moss AJ, Smith DW, Michaelson S, Schreiner BF Jr: Radiation technique for production of localized myocardial necrosis in the intact dog. Proc Soc Exp Biol Med 1963, 112:903-905
- 732. Zook BC, Bradley EW, Casarett GW, Rogers CC: Pathologic changes in the hearts of beagles irradiated with fractionated fast neutrons or photons. Radiat Res 1981, 88:607-618
- 733. Stryker JA, Lee KJ, Abt AB: The effects of X radiation
- on the canine heart. Radiat Res 1980, 82:200-210
  734. Barker-Voelz MA, Van Vleet JF, Tacker WA Jr, Bourland JD, Geddes LA, Schollmeyer MP: Alterations induced by a single defibrillating shock applied through a chronically implanted catheter electrode. J Electrocardiol 1983, 16:167-180
- 735. Dahl CF, Ewy GA, Warner ED, Thomas ED: Myocardial necrosis from direct current countershock. Circulation 1974, 50:956-961
- 736. Doherty PW, McLaughlin PR, Billingham ME, Kernoff R, Goris ML, Harrison DC: Cardiac damage produced by direct current countershock applied to the heart. Am J Cardiol 1979, 43:225-231
- 737. Lerman BB, Weiss JL, Bulkley BH, Becker LC, Weisfeldt ML: Myocardial injury and induction of arrhyth-

- mia by direct current shock delivered via endocardial catheters in dogs. Circulation 1984, 69:357-368
- Patton JN, Allen JD, Pantridge JF: The effects of shock energy, propranolol, and verapamil on cardiac damage caused by transthoracic countershock. Circulation 1984, 69:357-368
- Reichenbach D, Benditt EP: Myofibrillar degeneration: A common form of cardiac muscle injury. Ann NY Acad Sci 1969, 156:164-176
- 740. Tacker WA Jr, Van Vleet JF: Cardiac damage produced by defibrillation, Electrical Defibrillation. Edited by WA Tacker Jr, LA Geddes. Boca Raton, Florida, CRC Press, 1980, pp 137-153
- 741. Van Vleet JF, Ferrans VJ, Barker MA, Tacker WA Jr, Bourland JD, Schollmeyer MP: Ultrastructural alterations in the fibrous sheath, endocardium and myocardium of dogs with chronically implanted automatic defibrillator electrode catheters and given single defibrillating shocks terminally. Am J Vet Res 1982, 43:909-915
- 742. Van Vleet JF, Tacker WA Jr, Bourland JD, Kallok MJ, Schollmeyer MP: Cardiac damage in dogs with chronically implanted automatic defibrillator electrode catheters and given four episodes of multiple shocks. Am Heart J 1983, 106:300-307
- 743. Van Vleet JF, Tacker WA Jr, Cechner PE, Bright RM, Greene JA, Raffee MR, Geddes LA, Ferrans VJ: Effect of shock strength survival and acute cardiac damage induced by open-thorax defibrillation of dogs. Am J Vet Res 1978. 39:981-987
- Vet Res 1978, 39:981–987
  744. Van Vleet JF, Tacker WA Jr, Geddes LA, Ferrans VJ:
  Sequential cardiac morphologic alterations induced in
  dogs by single transthoracic damped sinusoidal waveform defibrillator shocks. Am J Vet Res 1978, 39:271–278
- 745. Van Vleet JF, Tacker WA Jr, Geddes LA, Ferrans VJ: Acute cardiac damage in dogs given multiple transthoracic shocks with a trapezoidal waveform defibrillator. Am J Vet Res 1977, 38:617-626
- 746. Van Vleet JF, Tacker WA Jr, Geddes LA, Ferrans VJ: Sequential ultrastructural alterations in ventricular myocardium of dogs given large single transthoracic damped sinusoidal waveform defibrillator shocks. Am J Vet Res 1980, 41:493-501
- Warner ED, Dahl C, Ewy CA: Myocardial injury from transthoracic defibrillator countershock. Arch Pathol Lab Med 1975, 99:55-59
- 748. Burton RR, MacKenzie WF: Cardiac pathology associated with high sustained + Gz: I. Subendocardial hemorrhage. Aviat Space Environ Med 1976, 47:711-717
- 749. Burton RR, MacKenzie NF: II. Heart pathology associated with exposure to high sustained +Gz. Aviat Space Environ Med 1975, 46:1251-1253
   750. Lindsey JN, Dowell RT, Sordahl LA, Erickson HH,
- Lindsey JN, Dowell RT, Sordahl LA, Erickson HH, Stone HL: Ultrastructural effects of +Gz stress on swine cardiac muscle. Aviat Space Environ Med 1976, 47:505-511
- MacKenzie WF, Burton RR, Butcher WI: Cardiac pathology associated with high sustained + Gz: II. Stress cardiomyopathy. Aviat Space Environ Med 1976, 47:718-725
- 752. Burns JW, Laughlin MH, Witt WM, Young JT, Ellis JP Jr: Pathophysiologic effects of acceleration stress in the miniature swine. Aviat Space Environ Med 1983, 54:881-893
- 753. Ranga V, Laky D, Budai M, Gadariu S: Experimental study on the effects of +Gz acceleration under gestational conditions: I. Ultrastructural myocardial lesions. Morphol Embryol 1982, 28:303-306
- 754. Smith AH, Spangler WL, Burton RR, Rhode EA: Responses of domestic fowl to repeated + Gz acceleration. Aviat Space Environ Med 1979, 50:1134-1138
- 755. Chang J, Hackel DB: Comparative study of myocar-

- dial lesions in hemorrhagic shock. Lab Invest 1973, 28:641-647
- 756. Hackel DB, Goodale WT: Effects of hemorrhagic shock on the heart and circulation of intact dogs. Circulation 1955, 11:628-634
- 757. Kajihara H, Hara H, Seyama S, Iijima S, Yoshidoa M: Light and electron microscopic observations of the myocardium of dogs in hemorrhagic shock. Acta Pathol Jap 1973, 23:315-333
- 758. Martin AM Jr, Hackel DB: An electron microscopic study of the progression of myocardial lesions in the dog after hemorrhagic shock. Lab Invest 1966, 15: 243-260
- 759. Martin AM Jr, Hackel DB, Entman ML, Capp MP, Spach MS: Mechanisms in the development of myocardial lesions in hemorrhagic shock. Ann NY Acad Sci 1969, 156:79-90
- Martin AM Jr, Hackel DB, Kurtz SM: The ultrastructure of zonal lesions of the myocardium in hemorrhagic shock. Am J Pathol 1964, 44:127-140
- 761. Ratliff NB, Hackel DB, Mikat E: The effect of hyper-baric oxygen on the myocardial lesions of hemorrhagic shock in dogs. Am J Pathol 1967, 51:341-349
- 762. Ratliff NB, Kopelman RI, Goldner RD, Cruz PT, Hackel DB: Formation of myocardial zonal lesions. Am J Pathol 1975, 79:321-334
- Clark AF, Tandler B, Vignos PJ Jr: Glucocorticoidinduced alterations in the rabbit heart. Lab Invest 1982, 47:603-610
- 764. Gupta RK: Cortisone induced cardiac lesions. Indian J Exp Biol 1977, 15:314-316
- 765. Ito T, Murata M, Kamiyana A: Experimental study of cardiomyopathy induced by glucocorticoids. Jpn Circ J 1979, 43:1043-1047
- 766. Ketelsen U-P, Freund-Molbert E, Struck E: Pathomorphological changes in steroid myopathy: Ultrastructural changes within the plasmalemma of skeletal and cardiac muscle cells as compared to the intracellular reaction. Beitr Pathol 1974, 153:133-164
- Lie RK, Jodalen HG, Rotevatn S: Accumulation of myocardial lipid droplets in dexamethasone-treated mice. Cell Tissue Res 1981, 216:661-663
- 768. Mall G, Reinhard H, Stopp D, Rossner JA: Morphometric observations on the rat heart after high-dose treatment with cortisol. Virchows Arch [Pathol Anat] 1980, 385:169-180
- 769. Bajusz E: The role of some essential nutrients in the pathogenesis of cardiac necroses (studies on K-, Mg-, Na- and Cl- deficiencies). Rev Canad Biol 1961, 20: 713-766
- 770. Bajusz E: Primary (nutritional and/or metabolic) and secondary cardiomyopathies in man and laboratory animals and methods for their analysis, Nutritional Aspects of Cardiovascular Diseases. Philadelphia, J B Lippincott, 1965, pp 72-126
- 771. D'Agostino AN: An electron microscopic study of cardiac necrosis produced by 9-fluorocortisol and sodium phosphate. Am J Pathol 1964, 45:633-644
- 772. Lehr D: Tissue electrolyte alteration in disseminated myocardial necrosis. Ann NY Acad Sci 1969, 156: 344-378
- 773. Lehr D, Krukowski M: About the mechanism of myocardial necrosis induced by sodium phosphate and adrenal corticoid overdosage. Ann NY Acad Sci 1963, 105:137-182
- 774. Nienhaus H, Poche R, Reimold E: Elektrolytverschiebungen, histologische Veränderungen der Organe and Ultrastruktur des Herzmuskels nach Belastung mit Cortisol, Aldosteron und primärem Natriumphosphat bei der Ratte. Virchows Arch [Pathol Anat] 1963, 337: 245-269

- 775. Selye H: The Chemical Prevention of Cardiac Necroses. New York, Ronald Press, 1958, pp 3-194
- 776. Selye H: The pluricausal cardiopathies. Ann NY Acad Sci 1969, 156:195-206
- 777. Selye H: Experimental Cardiovascular Diseases. Parts 1 and 2, New York, Springer-Verlag, 1970, pp 1-1099
- 778. Selye H, Gabbiani G: The role of electrolytes in the pathogenesis of experimental cardiopathies without vascular involvement,200 pp 135-160
- 779. Howard EB, Nielsen SW: Pheochromocytomas associated with hypertensive lesions in dogs. J Am Vet Med Assoc 1965, 147:245-252
- 780. McAllister HA Jr: Endocrine diseases and the cardiovascular system,<sup>341</sup> pp 1035–1057 781. Dahme E, Schlemmer W: Endokrin-aktive Nebennieren-
- marktumoren des Hunds und ihre Auswirkungen auf die arterielle Blutstrombahn: Eine morphologische und pharmakologisch-chemische-Studie. Zentralbl Vet Med 1959, 6:249-259
- 782. Müller B, Werle E, Sell J: Innersekretorisch Wirksame Nebennierenmarksgesch wulst (Phäochromozytom) bei einen Hund. Zentralbl Vet Med 1955, 2:289-300
- 783. Fein FS, Sonnenblick EH: Diabetic cardiomyopathy. Prog Cardiovasc Dis 1985, 27:255-270
- 784. Chobanian AV, Arquilla ER, Clarkson TB, Eder HA, Howard CF Jr, Regan TJ, Williamson JR: Cardiovascular complications. Diabetes (Suppl 1) 1982, 31:54-64
- 785. Factor SM, Bhan R, Minase T, Wolinsky H, Sonnenblick EH: Hypertensive-diabetic cardiomyopathy in the rat: An experimental model of human disease. Am J Pathol 1981, 102:219-228
- 786. Factor SM, Minase T, Bhan R, Wolinsky H, Sonnenblick EH: Hypertensive diabetic cardiomyopathy in the rat: Ultrastructural features. Virchows Arch [Pathol Anat] 1983, 398:305-317
- 787. Factor SM, Minase T, Cho S, Fein F, Capasso JM, Sonnenblick EH: Coronary microvascular abnormalities in the hypertensive-diabetic rat: A primary case of cardio-
- myopathy? Am J Pathol 1984, 116:9-20 788. Fein FS, Capasso JM, Aronson RS, Cho S, Nordin C, Miller-Green B, Sonnenblick EH, Factor SM: Combined renovascular hypertension and diabetes in rats: A new preparation of congestive cardiomyopathy. Circulation 1984, 70:318-330
- 789. Fluckiger W, Perrin IV, Ross GL: Morphometric studies on retinal microangiopathy and myocardiopathy in hypertensive rats (SHR) with induced diabetes. Virchows Arch [Cell Pathol] 1984, 47:79-94
- 790. Giacomelli F, Wiener J: Primary myocardial disease in the diabetic mouse: An ultrastructural study. Lab Invest 1979, 40:460-473
- 791. Murthy VK, Shipp JC: Accumulation of myocardial triglycerides in ketotic diabetes: Evidence for increased biosynthesis. Diabetes 1977, 26:222-229
- Regan TJ, Ettinger PO, Khan MI, Jesrani MU, Lyons MM, Oldewurtel HA, Weber M: Altered myocardial function and metabolism in chronic diabetes mellitus without ischemia in dogs. Circ Res 1974, 35:222-237 793. Schaffer SW, Tan BH, Wilson GL: Development of a
- cardiomyopathy in a model of noninsulin-dependent diabetes. Am J Physiol 1985, 248:179-185
- 794. Seager MJ, Singal PK, Orchard R, Pierce GN, Dhalla NS: Cardiac cell damage: A primary myocardial disease in streptozotocin-induced chronic diabetes. Br J Exp Pathol 1984, 65:613-623
- 795. Volk BW, Wellmann KF: Experimental atherosclerosis in normal and subdiabetic rabbits: II. Long-term studies. Atherosclerosis 1971, 14:331-339
- 796. Callas G, Hayes JR: Alterations in the fine structure of cardiac muscle mitochondria induced by hyperthyroidism. Anat Rec 1974, 178:539-550

- 797. Hawkey CM, Olsen EGJ, Symons C: Production of cardiac muscle abnormalities in offspring of rats receiving triiodothyroacetic acid (triac) and the effect of beta adrenergic blockade. Cardiovasc Res 1981, 15:196-205
- 798. Hoenig M, Goldschmidt MH, Ferguson DC, Koch K, Eymontt MJ: Toxic nodular goiter in the cat. J Small Anim Pract 1982, 23:1-12
- 799. Holzworth J, Theran P, Carpenter JL, Harpster NK, Todoroff RJ: Hyperthyroidism in the cat: Ten cases. J Am Vet Med Assoc 1980, 176:345-353
- 800. Liu S-K, Peterson ME, Fox PR: Hypertrophic cardiomyopathy and hyperthyroidism in the cat. J Am Vet Med Assoc 1984, 185:52-57
- 801. McCallister LP, Page E: Effects of thyroxin on ultrastructure of rat myocardial cells: A stereological study. J Ultrastruc Res 1973, 42:136-155
- 802. Page E, McCallister LP: Quantitative electron microscopic description of heart muscle cells: Application to normal, hypertrophied and thyroxin-stimulated hearts. Am J Cardiol 1973, 31:172–181
- Pearce PC, Hawkey CM, Symons C, Olsen EGJ: Effect of triac and β-adrenergic blocking agents on the myocardium of developing rats. Cardiovasc Res 1983, 17:7-14
- 804. Peterson ME, Keene B, Ferguson DC, Pipers FS: Electrocardiographic findings in 45 cats with hyperthyroidism. J Am Vet Med Assoc 1982, 180:934-937
- Peterson ME, Kintzer PP, Cavanagh PG, Fox PR, Ferguson DC, Johnson GF, Becker DV: Feline hyperthyroidism: Pretreatment clinical and laboratory evaluation of 131 cases. J Am Vet Med Assoc 1983, 183; 103-110
- 806. Piatnek DA, Olson RE: Experimental hyperthyroidism in dogs and effect of salivariectomy. Am J Physiol 1961, 201:723-728
- 807. Piatnek-Leunissen D, Olsen RE: Cardiac failure in the dog as a consequence of exogenous hyperthyroidism. Circ Res 1967, 20:242-252
- 808. Poche R: Das submikroskopische Bild der Herzmuskelveränderungen nach Überdosierung von Schilddrüsenhormon. Beitr Pathol 1957, 118:407-420
- 809. Poche R: Über der Einfluss von Dinitrophenol and Thyroxin auf die Ultrastruktur des Herzmuskels bei der Ratte. Virchows Arch [Pathol Anat] 1962, 335:282-297
- 810. Reith A, Fuchs S: The heart muscle of the rat under influence of triiodothyronine and riboflavin deficiency with special reference to mitochondria: A morphologic and morphometric study by electron microscopy. Lab
- Invest 1973, 29:229-235
  811. Sanford CF, Griffin EE, Wildenthal K: Synthesis and degradation of myocardial protein during the development and regression of thyroxine-induced cardiac hypertrophy in rats. Circ Res 1978, 43:688-694

812. Skelton CL, Sonnenblick EH: Heterogeneity of contractile function in cardiac hypertrophy. Čirc Res (Suppl II)

- 1974, 34 and 35:83-96 813. Smitherman TC, Johnson RS, Taubert K, Decker RS, Wildenthal K, Shapiro W, Butsch R, Richards EG: Acute thyrotoxicosis in the rabbit: Changes in cardiac myosin, contractility, and ultrastructure. Biochem Med 1979. 21:277-298
- 814. Stauer BE, Scherpe A: Experimental hyperthyroidism: I. Hemodynamics and contractility in situ. Basic Res Cardiol 1975, 70:115-129
- 815. Symons C, Olsen EGJ, Hawkey CM: The production of cardiac hypertrophy by triiodothyroacetic acid. J Endocr 1975, 65:341-346
- 816. McFadden PM, Berenson GS: Basement membrane changes in myocardial and skeletal muscle capillaries in myxedema. Circulation 1972, 45:808-814 817. Belshaw BE: Thyroid diseases.<sup>230</sup> Vol II, pp 1592-1614
- 818. Gilbert PL, Siegal RJ, Melmed S, Sherman CT, Fish-

- bein MC: Cardiac morphology in rats with growth hormone-producing tumors. J Mol Cell Cardiol 1985, 17:805-811
- Penney DG, Dunbar JC Jr, Baylerian MS: Cardiomegaly and haemodynamics in rats with a transplantable growth hormone-secreting tumor. Cardiovasc Res 1985, 19:270-277
- Gainer JH: Viral myocarditis in animals. Adv Cardiol 1974, 13:94-105
- Lansdown ABG: Viral infection and disease of the heart.
   Prog Med Virol 1978, 24:70-113
- Lerner AM, Wilson FM: Virus myocardiopathy. Prog Med Virol 1973, 15:63-91
- Matsumori A, Kawai C: Animal models of cardiomyopathy. Int J Cardiol 1983, 3:368-373
- Rabin ER, Melnick JL: Experimental acute myocarditis. Prog Cardiovas Dis 1964, 7:65-72
- Rabin ER, Jenson AB: Electron microscopic studies of animal viruses with emphasis on in vivo infections. Prog Med Virol 1967, 9:392-450
- Reyes MP, Lerner AM: Coxsackievirus myocarditis-with special reference to acute and chronic effects. Prog Cardiovasc Dis 1985, 27:373-394
- 827. Woodruff JF: Viral myocarditis. Am J Pathol 1980, 101:427-484
- 828. Deguchi H: Ultrastructural alterations of the myocardium in Coxsackie B3 virus myocarditis in mice: 18 Month follow-up study by transmission and analytical electron microscopy. Jpn Circ J 1981, 45:695-712
- Burch GE: Ultrastructural myocardial changes produced by viruses. Recent Adv Stud Card Struct Metab 1975, 6:501-523
- 830. Kawai C, Matsumori A, Kamagai N, Tokuda M: Experimental Coxsackie virus B-3 and B-4 myocarditis in mice. Jpn Circ J 1978, 42:43-47
  831. Matsumori A, Kawai C: Coxsackie virus B3 perimyo-
- 831. Matsumori A, Kawai C: Coxsackie virus B3 perimyocarditis in BALB/c mice: Experimental model of chronic perimyocarditis in the right ventricle. J Pathol 1980, 131:97-106
- 832. Morita H: Experimental Coxsackie B3 virus myocarditis in golden hamsters: Light and electron microscopic findings in a long-term follow-up study. Jpn Circ J 1981, 45:713-729
- 833. Rabin ER, Hassan SA, Jensen AB, Melnick JL: Coxsackie virus B3 myocarditis in mice: An electron microscopic, immunofluorescent and virus-assay study. Am J Pathol 1964, 44:795-797
- 834. Miranda QR, Kirk RS, Beswick TSL: The long-term effects of neonatal Coxsackie-B infection in mice: Reduced fecundity of recovered females. J Pathol 1973, 109:183-193
- Miranda QR, Kirk RS, Beswick TSL, Campbell ACP: Experimental Coxsackie-B myocarditis in mice. J Pathol 1973, 109:175–182
- 836. Reyes MP, Ho K-L, Smith F, Lerner AM: A mouse model of dilated-type cardiomyopathy due to Coxsackievirus B3. J Infect Dis 1981, 144:232-236
- B3. J Infect Dis 1981, 144:232-236
  837. Wilson FM, Miranda QR, Chason JL, Lerner AM: Residual pathologic changes following murine Coxsackie A and B myocarditis. Am J Pathol 1969, 55:253-265
- A and B myocarditis. Am J Pathol 1969, 55:253-265 838. El-Khatib MR, Chason JL, Lerner AM: Ventricular aneurysms complicating Coxsackie virus group B, types 1 and 4 murine myocarditis. Circulation 1979, 59:412-416
- l and 4 murine myocarditis. Circulation 1979, 59:412-416
  839. Hoshino T, Matsumori A, Kawai C, Imai J: Ventricular aneurysms and ventricular arrhythmias complicating Coxsackie virus BI myocarditis of Syrian golden hamsters. Cardiovasc Res. 1984, 18:24-29
- hamsters. Cardiovasc Res 1984, 18:24-29
  840. Khatib R, Chason JL, Lerner AM: A mouse model of transmural myocardial necrosis due to Coxsackie virus B4: Observations over 12 months. Intervirology 1982, 18:197-202

- 841. Saffitz JE, Schwartz DJ, Southworth W, Murphree S, Rodriguez ER, Ferrans VJ, Roberts WC: Coxsackie viral myocarditis causing transmural right and left ventricular infarction without coronary narrowing. Am J Cardiol 1983, 52:644-647
- 842. Huber SA, Job LP: Differences in cytolytic T cell response of Balb/c mice infected with myocarditis and non-myocarditic strains of Coxsackievirus Group B, Type 3. Infect Immun 1983, 39:1419-1427
- 843. Huber SA, Job LP: Cellular immune mechanisms in Coxsackievirus Group B, Type 3 induced myocarditis in Balb/c mice. Myocardial Injury. Edited by JJ Spitzer. New York, Plenum Publishing, 1983, pp 491-508
  844. Huber SA, Job LP, Auld KR, Woodruff JF: Sex-related
- 844. Huber SA, Job LP, Auld KR, Woodruff JF: Sex-related differences in the rapid production of cytotoxic spleen cells active against uninfected myofibers during Coxsackie virus B-3 infection. J Immunol 1981, 126: 1336-1340
- 845. Huber SA, Job LP, Woodruff JF: Lysis of infected myofibers by Coxsackievirus B-3 immune T lymphocytes. Am J Pathol 1980, 98:681-694
- 846. Huber SA, Lodge PA: Coxsackievirus B-3 myocarditis in Balb/c mice: Evidence for autoimmunity to myocyte antigens. Am J Pathol 1984, 116:21-29
- 847. Woodruff JF, Woodruff JJ: Involvement of T lymphocytes in the pathogenesis of Coxsackie virus B3 heart disease. J Immunol 1974, 113:1726-1734
- 848. Wong CY, Woodruff JJ, Woodruff JF: Generation of cytotoxic lymphocytes during Coxsackievirus B-3 infection: I. Model and viral specificity. J Immunol 1977, 118:1159-1164
- 849. Acland HM, Littlejohns IR: Encephalomyocarditis virus infection of pigs: I. An outbreak in New South Wales. Aust Vet J 1975, 51:409-415
- Acland HM, Littlejohns IR: Encephalomyocarditis, 712 pp 339-343
- 851. Gainer JH: Encephalomyocarditis virus infections in Florida, 1960-1966. J Am Vet Med Assoc 1967, 151: 421-425
- 852. Gainer JH, Sandefur JR, Bigler WJ: High mortality in a Florida swine herd infected with the encephalomyocarditis virus: An accompanying epizootiologic survey. Cornell Vet 1968, 58:31-47
- 853. Helwig FC, Schmidt ECH: A filter passing agent producing interstitial myocarditis in anthropoid apes and small animals. Science 1945, 102:31-33
- 854. Matsumori A, Kawai C: An animal model of congestive (dilated) cardiomyopathy: Dilatation and hypertrophy of the heart in the chronic stage in DBA/2 mice with myocarditis caused by encephalomyocarditis virus. Circulation 1982, 66:355-360
- 855. Matsumori A, Kawai C: An experimental model for congestive heart failure after encephalomyocarditis virus myocarditis in mice. Circulation 1982, 65:1230-1235
- 856. Matsumori A, Kawai C, Sawada S: Encephalomyocarditis (EMC) virus myocarditis in DBA/2 mice: I. Acute stage. Jpn Circ J 1981, 45:1403-1408
- 857. Meessen H, Muntefering H, Schmidt WAK, Muller-Rachholtz ER, Kieker W-R: Virus-induced damage of the myocardial cell. Recent Adv Stud Card Struct Metab 1975, 6:525-533
- 858. Burch GE, Harb MJ: Lesions induced by encephalomyocarditis virus and Coxsackie virus B in newborn mice. Arch Pathol Lab Med 1979, 103:348-354
- Harb JM, Burch GE: Ultrastructural cytopathology of mouse myocardium associated with EMC virus infection. J Mol Cell Cardiol 1973, 5:55-62
- 860. Matsumori A, Kawai C, Sawada S: Encephalomyocarditis virus myocarditis in inbred strains of mice: Chronic stage. Jpn Circ J 1982, 46:1192-1196
- 861. Matsumori A, Kishimoto C, Kawai C, Sawada S: Right

- ventricular aneurysms complicating encephalomyocarditis virus myocarditis in mice. Jpn Circ J 1983, 47:1322-1324
- 862. Lenghaus C, Studdert MJ: Acute and chronic viral myocarditis: Acute diffuse nonsuppurative myocarditis and residual myocardial scarring following infection with
- canine parvovirus. Am J Pathol 1984, 115:316-319 863. Atwell RB, Kelly WR: Canine parvovirus: A cause of chronic myocardial fibrosis and adolescent congestive heart failure. J Small Anim Pract 1980, 21:609-620
- 864. Bastianello SS: Canine parvovirus myocarditis: Clinical signs and pathological lesions encountered in natu-
- ral cases. J S Afr Vet Assoc 1981, 52:105-108 865. Carpenter JL, Roberts RM, Harpster NK, King NW Jr: Intestinal and cardiopulmonary forms of parvovirus infection in a litter of pups. J Am Vet Med Assoc 1980, 176:1269-1273
- 866. Hayes MA, Russell RG, Babiuk LA: Sudden death in young dogs with myocarditis caused by parvovirus. J Am Vet Med Assoc 1979, 174:1197-1203
- 867. Jezyk PF, Haskins ME, Jones CL: Myocarditis of probable viral origin in pups of weaning age. J Am Vet Med Assoc 1979, 174:1204-1207
- 868. Kramer JM, Meunier PC, Pollock RVH: Canine parvovirus: Update. Vet Med Small Anim Clin 1980, 175: 1541-1555
- 869. Parrish CR, Oliver RE, Julian AF, Smith BF, Kyle BH: Pathological and virological observations on canine parvoviral enteritis and myocarditis in the Wellington region. NZ Vet J 1980, 28:238-241
- 870. Robinson WF, Huxtable CR, Pass DA: Canine parvoviral myocarditis: A morphologic description of the natural disease. Vet Pathol 1980, 17:282-293
- 871. Robinson WF, Huxtable CRR, Pass DA, Howell J McC: Clinical and electrocardiographic findings in suspected viral myocarditis of pups. Aust Vet J 1979, 55:351-355
- 872. Thiel W: Myocarditis bei hundewelpen (Myocarditis in puppies). Berl Münch Tierarztl Wschr 1980, 93:271-273
- 873. Lenghaus C, Studdert MJ, Finnie JW: Acute and chronic canine parvovirus myocarditis following intrauterine inoculation. Aust Vet J 1980, 56:465–468
- 874. Cimprich RE, Robertson JL, Kutz SA, Struve PS, Detweiler DK, DeBaecke PJ, Streett CS: Degenerative cardiomyopathy in experimental Beagles following parvovirus exposure. Toxical Pathol 1981, 9:19-21
- 875. Meunier PC, Cooper BJ, Appel MJG, Slauson DO: Experimental viral myocarditis: Parvoviral infection of neonatal pups. Vet Pathol 1984, 21:509-515
- 876. Ilgen BE, Conroy JD: Fatal cardiomyopathy in an adult dog resembling parvovirus-induced myocarditis: A case report. J Am Anim Hosp Assoc 1982, 18:613-617
- 877. Higgins RJ, Krakowka S, Metzler AE, Koestner A: Canine distemper virus-associated cardiac necrosis in the dog. Vet Pathol 1981, 18:472-486
- 878. Hashimoto A, Hirai K, Suzuki Y, Fujimoto Y: Experimental transplacental transmission of canine herpes virus in pregnant bitches during the second trimester of gestation. Am J Vet Res 1983, 44:610-614 879. Flir K: Zur Pathologie des Morbus Aujeszky beim Hund.
- Arch Exp Vet Med 1955, 9:949-956
- 880. Callis JJ, McKercher PD: Foot-and-mouth disease,712 pp 278-287
- 881. Blailock ZR, Rabin ER, Melnick JL: Adenovirus myocarditis in mice: An electron microscopic study. Exp Mol Pathol 1968, 9:84-96 882. Grodums EI, Zbitnew A: Experimental herpes simplex
- virus carditis in mice. Infect Immun 1976, 14:1322-1331
- Hassan SA, Rabin ER, Melnick JL: Reovirus myocarditis in mice: An electron microscopic, immunofluorescent, and virus assay study. Exp Mol Pathol 1965, 4:66-80
- 884. Rabin ER, Phillips CA, Jenson AB, Melnick JL: Vac-

- cinia virus myocarditis in mice: An electron microscopic and virus assay study. Exp Mol Pathol 1965, 4:98-111
- 885. Harrison AK, Murphy FA, Gardner JJ, Bauer SP: Myocardial and pancreatic necrosis induced by Rocio virus, a new flavivirus. Exp Mol Pathol 1980, 32:102-113
  886. Harrison AK, Murphy FA, Gardner JJ: Visceral target
- organs in systemic St. Louis encephalitis virus infection of hamsters. Exp Mol Pathol 1982, 37:292-304
- 887. Garcia-Tamayo J: Venezuelan equine encephalomyelitis virus in the heart of newborn mice. Arch Pathol 1973, 96:294-297
- 888. Small JD, Aurelian L, Squire RA, Strandberg JD, Melby EC Jr, Turner TB, Newman B: Rabbit cardiomyopathy associated with a virus antigenically related to human coronavirus strain 229E. Am J Pathol 1979, 95:709-730
- 889. Nagy Z, Derzsy D: A viral disease of goslings: II. Microscopic findings. Acta Vet Acad Sci Hung 1968, 18:3-18
- 890. Parker GA, Stedham MA, Van Dellan A: Myocarditis of probable viral origin in chickens. Avian Dis 1977, 21:123-132
- 891. Springer WT, Schmittle SC: Avian encephalomyelitis: A chronological study of the histopathogenesis in
- selected tissues. Avian Dis 1968, 12:229-239
  892. Kerr KM, Olson NO: Cardiac pathology associated with viral and mycoplasmal arthritis in chickens. Ann NY Acad Sci 1967, 143:204-217
- 893. Cheville NF, Beard CW: Cytopathology of Newcastle disease: The influence of basal and thymic lymphoid systems in the chicken. Lab Invest 1972, 27:129-143
- 894. Ranck FM Jr, Gainer JH, Hanley JE, Nelson SL: Natural outbreak of Eastern and Western encephalitis in pen-raised chukars in Florida. Avian Dis 1965, 9:8-20
- 895. McKenzie BE, Easterday BC, Will JA: Light and electron microscopic changes in the myocardium of influenza-infected turkeys. Am J Pathol 1972, 69:239-254
- 896. Allen AM, Ganaway JR, Moore TD, Kinard RF: Tvzzer's disease syndrome in laboratory rabbits. Am J Pathol 1965, 46:859-882
- 897. Fujiwara K, Takagaki Y, Maejima K, Kato K, Naiki M, Tajima Y: Tyzzer's disease in mice: Pathologic studies on experimentally infected animals. Jpn J Exp Med 1963, 33:183-202
- 898. Jonas AM, Percy DH, Craft J: Tyzzer's disease in the rat: Its possible relationship with megaloileitis. Arch Pathol 1970, 90:516-528
- 899. Tsuchitani M, Umemura T, Narama I, Yanabe M: Naturally occurring Tyzzer's disease in a clean mouse colony: High mortality with coincidental cardiac lesions.
- J Comp Pathol 1983, 93:499-507

  900. Zook BC, Huang K, Rhorer RG: Tyzzer's disease in Syrian hamsters. J Am Vet Med Assoc 1977, 171:833-836

  901. Jubb KVF, Kennedy PC, Palmer N,97 pp 197-199
- 902. Henry L, Beverley JKA: Experimental toxoplasmic myo-
- carditis and myositis in mice. Br J Exp Pathol 1969. 50:230-238
- Castagnino HE, Thompson AC: Cardiopatía chágas-ica experimental. Cardiopatía Chagásica. Buenos Aires, Editorial Kapelusz, 1980, pp 299-308 904. Acosta AM, Santos-Buch CA: Autoimmune myocardi-
- tis induced by Trypanosmoma cruzi. Circulation 1985.
- 905. Andrade ZA, Andrade SG, Sadigursky M: Damage and healing in the conducting tissue of the heart (an experimental study in dogs infected with Trypanosoma cruzi). J Pathol 1984, 143:93-101
- 906. Andrade ZA, Andrade SG, Sadigursky M, Maguire JH: Experimental Chagas' disease in dogs: A pathologic and ECG study of the chronic indeterminate phase of the infection. Arch Pathol Lab Med 1981, 105:460-464
- 907. Federici EE, Abelmann WH, Nova FA: Chronic and progressive myocarditis and myositis in C3H mice in-

- fected with Trypanosoma cruzi. Am J Tryp Hyg 1964,
- 908. Johnson CM: Cardiac changes in dogs experimentally infected with Trypanosoma cruzi. Am J Trop Med 1938, 18:197-206
- 909. Kumar R, Kline IK, Abelmann WH: Experimental Trypanosoma cruzi myocarditis: Relative effects upon the right and left ventricles. Am J Pathol 1969, 57:31-48
- 910. MacClure E, Poche R: Die experimentelle Chagas-Myocarditis der weissen Maus im electronenmikroskopischen Bild. Virchows Arch [Pathol Anat] 1960, 333:405-420
- 911. Rossi MA, Goncalves S, Ribeiro-dos-Santos R: Experimental Trypanosoma cruzi cardiomyopathy in

- BALB/c mice: The potential role of intravascular platelet aggregation in its genesis. Am J Pathol 1984, 114:209-216
- 912. Santos-Buch CA: American trypanosomiasis: Chagas' disease. Int Rev Exp Pathol 1979, 19:63-100
  913. Teixeira ARL, Teixeira ML, Santos-Buch CA: The immunology of experimental Chagas' disease: IV. Production of legions in rabbits similar to these of characteristics. tion of lesions in rabbits similar to those of chronic Chagas' disease in man. Am J Pathol 1975, 80:163-180
- 914. Williams GD, Adams LG, Yaeger RG, McGrath RK, Read WK, Bilderback WR: Naturally occurring trypamasomiasis (Chagas' disease) in dogs. J Am Vet Med Assoc 1977, 171:171-177
- 915. Rossi MA, Carobrea SG: Experimental Trypanosoma cruzi cardiomyopathy in BALB/c mice: Histochemical evidence of hypoxic changes in the myocardium. Br J Exp Pathol 1985, 66:155-160

From: Jones, Jennifer L

Subject: RE: 800.261-Zignature Kangaroo Formula: (b) (6) - EON-350158 Wednesday, April 04, 2018 2:06:00 PM

image001.png image004.png image005.png

Sometimes, I'm the only one on the emails.

Jennifer Jones, DVM Veterinary Medical Officer

Tel: 240-402-5421





From: Nemser, Sarah

Sent: Wednesday, April 04, 2018 9:42 AM To: Jones, Jennifer L < Jennifer Jones@fda.hhs gov>

Subject: FW: 800 261-Zignature Kangaroo Formula: (b) (6) - EON-350158

I am not getting original emails about cases. Am I not on the emails?

S

Sarah Nemser M.S.

**Vet-LIRN Network Coordinator** 

tel: 240-402-0892

fax: 301-210-4685 sarah.nemser@fda.hhs.gov

From: Jones, Jennifer L

Sent: Wednesday, April 04, 2018 9:32 AM

To: Palmer, Lee Anne < Lee Anne < Lee Anne < Lauren Carey@fda.hhs.gov >; Rotstein, David < David.Rotstein@fda.hhs.gov >; Carey, Lauren < Lauren Carey@fda.hhs.gov >

Cc: Ceric, Olgica < O

Subject: RE: 800.261-Zignature Kangaroo Formula: (b) (6) - EON-350158

MRx summary below. We are purchasing store-bought product for Tau, Met, Cys testing. A previous case without food had a Cocker Spaniel-same Zignature Essentials Food, low Tau on labwork. If the Food results are negative, we may need to consider Tau/Cvs/Met inhibitors in the food or breed-related AA handling deficiencies causing the DCM

MRx summary:

Presenting complaint 10/27 to rDVM: developed a cough on 10/25, cough for 3-4 days, not lethargic, normal eating/drinking, no vomiting or diarrhea, worse when lying down, dog didn't cough while in clinic except for a tracheal cough when pulling on the leash > treated with hydroxyzine, doxycycline, hydrocodone > stopped all 3 drugs Monday b/c cough worsened → to ER on(b) (6) after coughing up pink tinged foam; no lethargy, continues to eat and drink; UTD on vaccines and HWP, no drugs → treat with Lasix, benazepril, vetmedin, spironolactone, Tau, L-carnitine and vet recommended a diet change  $\rightarrow$  labwork done 11/14  $\rightarrow$  to rDVM 11/16: doing well  $\rightarrow$  recheck 2/26/18: intermittent cough, related to excitement, change diet to RC Early Cardiac  $\rightarrow$  on recheck improved  $\rightarrow$  suspect Tau responsive DCM-mild, suspect cough secondary to bronchial or primary respiratory disease 🗲 recheck 3/13: resting RR 16 rpm, minimal coughing only when excited, since switching to cardiac food BMs are dense and tenesmus, owner Is weaning dog off lasix

PE 10/27 @ rDVM: numerous lipomatous & dermal masses, no audible murmur or arrhythmia, shallow breathing

PE(b) (6) @ specialist: LS-OU, HR 100 bpm, mild periodontal disease, Gr II/VI, left apical protosystolic murmur, questionable mild inc bronchovesicular sounds bilaterally, SC mass left ventrum, mildly tense cranial abdominal palpation

PE 11/16 @ rDVM: mild underbite, H/L wnl

PE 2/26: Gr III/VI pansystolic, PMI MV, reg rhythm with S3 gallop, HR 130, BCS 6/9, hepatomegaly

PE 3/13: T 99.9F, RR 56, HR 124 bpm, Gr III/VI murmur, rest nsf

Labs: 10/27 CBC: Lym 1.01 (1.05-5.1)

-3/13: Lym 1044 (1060-4950), Plt 615 (143-448), Plt inc on direct

10/27 Chem: ALP 440 (23-212), GGT 30 (0-11), rest nsf

-11/14: Glu 51 (70-143), Glob 4.7 (2.5-4 5), ALP 621, GGT 31

-3/13: Na:K 27, ALP 2243 (5-180), GGT 117 (0-13)

(b) (6) BP 100 (based on Echo)

-2/26:155 mg Hg, direct measurement

-3/13: 130-140 mmHg, direct measurement

11/3 Tau-blood: 168 (200-350)

3/13 UA: 1 010, pH 5

3/13 TT4: 0 8 (1-4)

Rads 10/27: generalized cardiomegaly, left atrial enlargement, slight left auricular bulge, increased sternal contact & rounded heart, dorsal tracheal deviation, prominent pulmonary vasculature with questionably mild inc interstitial opacity in caudal-dorsal lungs, suggesting early CHF/PE

(b) (6) Echo: severe LV hypertrophy, mild-mod MV regurgitation, mod-sev LA dilation,

mild TV regurg, mild RV & RA dilation, mod-sev lower systolic function values

-2/26: mild LV dilation, mild MV regurg, normal LA, mild TV regurg, normal RV & RA, low normal systolic functional indices of LV

(b) (6) ECG: normal sinus rhythm

Prior MHx: 7/2017: doing well at home-occasionally coughs several SQ masses, no murmur or cough on tracheal palpation; 10/23/2017-vaccines, doing well per O, no murmur ausculted, not been getting HWP consistently,

Jennifer Jones, DVM Veterinary Medical Officer Tel: 240-402-5421 9

From: Jones, Jennifer L

Sent: Tuesday, March 27, 2018 3:40 PM

To: Palmer, Lee Anne < Lee Anne . Palmer@fda.hhs gov>

Cc: Rotstein, David < David.Rotstein@fda.hhs.gov >; Carey, Lauren < Lauren.Carey@fda.hhs.gov >

Subject: RE: Zignature Kangaroo Formula: (b) (6) - EON-350158

Yes-let's take a look! I think we should check taurine, cysteine, methionine, and beta-alanine. I'm curious if those aminoacid levels are normal if there is some underlying renal disease causing whole body taurine depletion.

https://academic.oup.com/alcalc/article/36/1/29/138000

Jennifer Jones, DVM Veterinary Medical Officer Tel: 240-402-5421

?

From: Palmer, Lee Anne

Sent: Tuesday, March 27, 2018 3:25 PM

To: Jones, Jennifer L < Jennifer Jones@fda.hhs gov>

Cc: Rotstein, David < David.Rotstein@fda.hhs.gov>; Carey, Lauren < Lauren.Carey@fda.hhs.gov>

Subject: FW: Zignature Kangaroo Formula (b) (6) - EON-350158

In case of interest - taurine level low?

From: PFR Event [mailto:pfreventcreation@fda.hhs gov]

Sent: Tuesday, March 27, 2018 3:20 PM

To: Cleary, Michael \* < Michael. Cleary. @fda.hhs.gov > HQ Pet Food Report Notification < HQPetFoodReportNotification. @fda.hhs.gov >

Subject: Zignature Kangaroo Formula: (b) (6) - EON-350158

(b) (6)

A PFR Report has been received and PFR Event [EON-350158] has been created in the EON System

A "PDF" report by name "2044632-report pdf" is attached to this email notification for your reference. Please note that all documents received in the report are compressed into a zip file by name "2044632-attachments zip" and is attached to this email notification

Below is the summary of the report:

EON Key: EON-350158 ICSR #: 2044632

EON Title: PFR Event created for Zignature Kangaroo Formula; 2044632

| AE Date           | (b) (6)              | Number Fed/Exposed | 1                          |
|-------------------|----------------------|--------------------|----------------------------|
| Best By Date      |                      | Number Reacted     | 1                          |
| Animal Species    | Dog                  | Outcome to Date    | Better/Improved/Recovering |
| Breed             | Retriever - Labrador |                    |                            |
| Age               | 13 Years             |                    |                            |
| District Involved | PFR (b) (6) DO       |                    |                            |

<u>Product information</u> Individual Case Safety Report Number: 2044632

Product Group: Pet Food

Product Name: Zignature Kangaroo Formula

Description: At the time of diagnosis ((b) (6)), (b) (6) was a 13 year old female spayed Labrador retriever who had been maintained on a Zignature Kangaroo formula She presented with a history of a progressive cough which, prior to presentation, became productive and she coughed up a small volume of pink foam (possible pulmonary edema) On examination she had a 2/6 left apical systolic heart murmur and on echo diagnosed with advanced dilated cardiomyopathy with severe left ventricular dilation, moderate to severe left ventricular systolic dysfunction, and moderate to severe left atrial dilation. Thoracic radiographs were suspicious for early congestive heart failure A whole blood taurine level was submitted and was low at 168 She was treatment with furosemide, benazepril, pimobendan, spironolactone, taurine and 1-carnitine and her diet was changed to Royal Canin Early Cardiac At her recheck in 2/26/18, (b) (6) heart had improved significantly with now mild dilated cardiomyopathy with normalized left atrial dimensions, mild left ventricular dilation and low normal left ventricular systolic function The furosemide was able to be discontinued at this time

Submission Type: Initial

Report Type: Adverse Event (a symptom, reaction or disease associated with the product)

Outcome of reaction/event at the time of last observation: Better/Improved/Recovering

Number of Animals Treated With Product: 1 Number of Animals Reacted With Product: 1

| Product Name               | Lot Number or ID | Best By Date |
|----------------------------|------------------|--------------|
| Zignature Kangaroo Formula |                  |              |

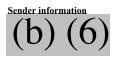

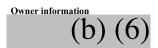

To view this PFR Event, please click the link below: <a href="https://eon fda gov/eon//">https://eon fda gov/eon//</a> (b) (6)

To view the PFR Event Report, please click the link below:

<a href="https://eon fda gov/eon/">https://eon fda gov/eon/</a>
(b) (6)

This email and attached document are being provided to you in your capacity as a Commissioned Official with the U.S. Department of Health and Human Services as authorized by law. You are being provided with this information pursuant to your signed Acceptance of Commission

This email message is intended for the exclusive use of the recipient(s) named above It may contain information that is protected, privileged, or confidential Any dissemination, distribution, or copying is strictly prohibited

The information is provided as part of the Federal-State Integration initiative. As a Commissioned Official and state government official, you are reminded of your obligation to protect non-public information, including trade secret and confidential commercial information that you receive from the U.S. Food and Drug Administration from further disclosure. The information in the report is intended for situational awareness and should not be shared or acted upon independently Any and all actions regarding this information should be coordinated through your local district FDA office

Failure to adhere to the above provisions could result in removal from the approved distribution list. If you think you received this email in error, please send an email to FDAReportableFoods@fda hhs gov immediately

From:

Palmer, Lee Anne; Rotstein, David; Carey, Lauren

Ceric, Olgica; Nemser, Sarah; "Re RE: 800.261-Zignature Kangaroo Formula: (b) (6) - EON-350158 Subject:

Wednesday, April 04, 2018 9:32:00 AM

EON-350158(b) (6) -case s

image001.pnc image002.png

MRx summary below. We are purchasing store-bought product for Tau. Met. Cvs testing. A previous case without food had a Cocker Spaniel-same Zignature Essentials Food. low Tau on labwork. If the Food results are negative, we may need to consider Tau/Cys/Met inhibitors in the food or breed-related AA handling deficiencies causing the

#### MRx summary:

Presenting complaint 10/27 to rDVM: developed a cough on 10/25, cough for 3-4 days, not lethargic, normal eating/drinking, no vomiting or diarrhea, worse when lying down, dog didn't cough while in clinic except for a tracheal cough when pulling on the leash → treated with hydroxyzine, doxycycline, hydrocodone → stopped all 3 drugs Monday b/c cough worsened → to ER on (b) (6) after coughing up pink tinged foam; no lethargy, continues to eat and drink; UTD on vaccines and HWP, no drugs → treat with Lasix, benazepril, vetmedin, spironolactone, Tau, L-carnitine and vet recommended a diet change > labwork done 11/14 > to rDVM 11/16: doing well > recheck 2/26/18: intermittent cough, related to excitement, change diet to RC Early Cardiac → on recheck improved → suspect Tau responsive DCM-mild, suspect cough secondary to bronchial or primary respiratory disease -> recheck 3/13: resting RR 16 rpm, minimal coughing only when excited, since switching to cardiac food BMs are dense and tenesmus, owner Is weaning dog off lasix

PE 10/27 @ rDVM: numerous lipomatous & dermal masses, no audible murmur or arrhythmia, shallow breathing

PE(b) (6) @ specialist: LS-OU, HR 100 bpm, mild periodontal disease, Gr II/VI, left apical protosystolic murmur, questionable mild inc bronchovesicular sounds bilaterally, SC mass left ventrum, mildly tense cranial abdominal palpation

PE 11/16 @ rDVM: mild underbite, H/L wnl

PE 2/26: Gr III/VI pansystolic, PMI MV, reg rhythm with S3 gallop, HR 130, BCS 6/9, hepatomegaly

PE 3/13: T 99.9F, RR 56, HR 124 bpm, Gr III/VI murmur, rest nsf

Labs: 10/27 CBC: Lym 1.01 (1.05-5.1)

-3/13: Lym 1044 (1060-4950), Plt 615 (143-448), Plt inc on direct

10/27 Chem: ALP 440 (23-212), GGT 30 (0-11), rest nsf

-11/14: Glu 51 (70-143), Glob 4.7 (2.5-4 5), ALP 621, GGT 31

-3/13: Na:K 27, ALP 2243 (5-180), GGT 117 (0-13)

(b) (6) BP 100 (based on Echo)

-2/26:155 mg Hg, direct measurement

-3/13: 130-140 mmHg, direct measurement

11/3 Tau-blood: 168 (200-350)

3/13 UA: 1 010, pH 5

3/13 TT4: 0.8 (1-4)

Rads 10/27: generalized cardiomegaly, left atrial enlargement, slight left auricular bulge, increased sternal contact & rounded heart, dorsal tracheal deviation, prominent pulmonary vasculature with questionably mild inc interstitial opacity in caudal-dorsal lungs, suggesting early CHF/PE

(b) (6) Echo: severe LV hypertrophy, mild-mod MV regurgitation, mod-sev LA dilation,

mild TV regurg, mild RV & RA dilation, mod-sev lower systolic function values

-2/26: mild LV dilation, mild MV regurg, normal LA, mild TV regurg, normal RV & RA, low normal systolic functional indices of LV

(b) (6) **ECG:** normal sinus rhythm

Prior MHx: 7/2017: doing well at home-occasionally coughs several SQ masses, no murmur or cough on tracheal palpation; 10/23/2017-vaccines, doing well per O, no murmur ausculted, not been getting HWP consistently,

Jennifer Jones, DVM Veterinary Medical Officer Tel: 240-402-5421





From: Jones, Jennifer L

Sent: Tuesday, March 27, 2018 3:40 PM

To: Palmer, Lee Anne <LeeAnne.Palmer@fda.hhs gov>

Cc: Rotstein, David <David.Rotstein@fda.hhs gov>; Carey, Lauren <Lauren.Carey@fda.hhs.gov>

Subject: RE: Zignature Kangaroo Formula: (b) (6) - EON-350158

Yes-let's take a look! I think we should check taurine, cysteine, methionine, and beta-alanine. I'm curious if those aminoacid levels are normal if there is some underlying renal disease causing whole body taurine depletion.

https://academic.oup.com/alcalc/article/36/1/29/138000

Jennifer Jones, DVM Veterinary Medical Officer



From: Palmer, Lee Anne

Sent: Tuesday, March 27, 2018 3:25 PM To: Jones, Jennifer L < Jennifer Jones@fda.hhs gov>

Cc: Rotstein, David < David.Rotstein@fda.hhs gov >; Carey, Lauren < Lauren.Carey@fda.hhs.gov >

Subject: FW: Zignature Kangaroo Formula (b) (6) - EON-350158

From: PFR Event [mailto:pfreventcreation@fda.hhs gov]

Sent: Tuesday, March 27, 2018 3:20 PM

To: Cleary, Michael \* < Michael. Cleary@fda.hhs gov>; HQ Pet Food Report Notification < HQPetFoodReportNotification@fda.hhs gov>;

(b) (d

Subject: Zignature Kangaroo Formula: (b) (6) - EON-350158

A PFR Report has been received and PFR Event [EON-350158] has been created in the EON System

A "PDF" report by name "2044632-report pdf" is attached to this email notification for your reference Please note that all documents received in the report are compressed into a zip file by name "2044632-attachments zip" and is attached to this email notification

Below is the summary of the report:

EON Key: EON-350158 ICSR #: 2044632

EON Title: PFR Event created for Zignature Kangaroo Formula; 2044632

| AE Date           | (b) (6)              | Number Fed/Exposed | 1                          |
|-------------------|----------------------|--------------------|----------------------------|
| Best By Date      |                      | Number Reacted     | 1                          |
| Animal Species    | Dog                  | Outcome to Date    | Better/Improved/Recovering |
| Breed             | Retriever - Labrador |                    |                            |
| Age               | 13 Years             |                    |                            |
| District Involved | PFR- (b) (6) DO      |                    |                            |

Product information

Individual Case Safety Report Number: 2044632

Product Group: Pet Food

Product Name: Zignature Kangaroo Formula

Description: At the time of diagnosis ( (b) (6)), (b) (6) was a 13 year old female spayed Labrador retriever who had been maintained on a Zignature Kangaroo formula. She presented with a history of a progressive cough which, prior to presentation, became productive and she coughed up a small volume of pink foam (possible pulmonary edema). On examination she had a 2/6 left apical systolic heart murmur and on echo diagnosed with advanced dilated cardiomyopathy with severe left ventricular dilation, moderate to severe left ventricular systolic dysfunction, and moderate to severe left atrial dilation. Thoracic radiographs were suspicious for early congestive heart failure. A whole blood taurine level was submitted and was low at 168. She was treatment with furosemide, benazepril, pimobendan, spironolactone, taurine and 1-carnitine and her diet was changed to Royal Canin Early Cardiac. At her recheck in 2/26/18, (b) (6) heart had improved significantly with now mild dilated cardiomyopathy with normalized left atrial dimensions, mild left ventricular dilation and low normal left ventricular systolic function. The furosemide was able to be discontinued at this time.

Submission Type: Initial

Report Type: Adverse Event (a symptom, reaction or disease associated with the product)
Outcome of reaction/event at the time of last observation: Better/Improved/Recovering

Number of Animals Treated With Product: 1 Number of Animals Reacted With Product: 1

| Product Name               | Lot Number or ID | Best By Date |
|----------------------------|------------------|--------------|
| Zignature Kangaroo Formula |                  |              |

Sender information



Owner information



To view this PFR Event, please click the link below: https://eon fda.gov (b) (6)

To view the PFR Event Report, please click the link below:

https://eon fda gov/eon/ (b) (b) (c)

This email and attached document are being provided to you in your capacity as a Commissioned Official with the U S Department of Health and Human Services as authorized by law You are being provided with this information pursuant to your signed Acceptance of Commission

This email message is intended for the exclusive use of the recipient(s) named above. It may contain information that is protected, privileged, or confidential. Any

dissemination, distribution, or copying is strictly prohibited

The information is provided as part of the Federal-State Integration initiative As a Commissioned Official and state government official, you are reminded of your obligation to protect non-public information, including trade secret and confidential commercial information that you receive from the U S Food and Drug Administration from further disclosure The information in the report is intended for situational awareness and should not be shared or acted upon independently Any and all actions regarding this information should be coordinated through your local district FDA office

Failure to adhere to the above provisions could result in removal from the approved distribution list. If you think you received this email in error, please send an email to <a href="mailto:FDAReportableFoods@fda.hhs.gov">FDAReportableFoods@fda.hhs.gov</a> immediately

#### **Vet-LIRN Case Summary Document**

| Vet-LIRN Case Number:        |                         |
|------------------------------|-------------------------|
| EON/CC#:                     | EON-350158              |
| Owner LAST Name:             | (b) (6)                 |
| Vet LAST Name:               | (b) (6)                 |
| Vet-LIRN Initiation Date:    | 3/28/2018               |
| MedRec: Requested:           | Received with Complaint |
| MedRec: Received:            |                         |
| MedRec: Significant finding: |                         |
| Vet-LIRN Tests (planned):    |                         |
| Vet-LIRN Test Results:       |                         |
| Result Interpretation:       |                         |
| IF NFA, justification:       |                         |

COMPLAINT Narrative: At the time of diagnosis ( (b) (6)), (b) (6) was a 13 year old female spayed Labrador retriever who had been maintained on a Zignature Kangaroo formula. She presented with a history of a progressive cough which, prior to presentation, became productive and she coughed up a small volume of pink foam (possible pulmonary edema). On examination she had a 2/6 left apical systolic heart murmur and on echo diagnosed with advanced dilated cardiomyopathy with severe left ventricular dilation, moderate to severe left ventricular systolic dysfunction, and moderate to severe left atrial dilation. Thoracic radiographs were suspicious for early congestive heart failure. A whole blood taurine level was submitted and was low at 168. She was treatment with furosemide, benazepril, pimobendan, spironolactone, taurine and l-carnitine and her diet was changed to Royal Canin Early Cardiac. At her recheck in 2/26/18, (b) (6) heart had improved significantly with now mild dilated cardiomyopathy with normalized left atrial dimensions, mild left ventricular dilation and low normal left ventricular systolic function. The furosemide was able to be discontinued at this time.

Signalment: (b) (6) -13 yr FS Lab

Signs: productive, progressive cough

Food Product: Zignature Kangaroo Formula

#### Plan:

MRx

• Open product for Tau, Cysteine, Methionine, +/- Beta-Alanine

#### MRx summary:

Presenting complaint 10/27 to rDVM: developed a cough on 10/25, cough for 3-4 days, not lethargic, normal eating/drinking, no vomiting or diarrhea, worse when lying down, dog didn't cough while in clinic except for a tracheal cough when pulling on the leash → treated with hydroxyzine, doxycycline, hydrocodone → stopped all 3 drugs Monday b/c cough worsened → to ER on  $\stackrel{\text{(b)}}{}$  after coughing up pink tinged foam; no lethargy, continues to eat and drink; UTD on vaccines and HWP, no drugs → treat with Lasix, benazepril, vetmedin, spironolactone, Tau, L-carnitine and vet recommended a diet change → labwork done 11/14 → to rDVM 11/16: doing well → recheck 2/26/18: intermittent cough, related to

excitement, change diet to RC Early Cardiac  $\rightarrow$  on recheck improved  $\rightarrow$  suspect Tau responsive DCM-mild, suspect cough secondary to bronchial or primary respiratory disease  $\rightarrow$  recheck 3/13: resting RR 16 rpm, minimal coughing only when excited, since switching to cardiac food BMs are dense and tenesmus, owner Is weaning dog off lasix

<u>PE 10/27 @ rDVM:</u> numerous lipomatous & dermal masses, no audible murmur or arrhythmia, shallow breathing

 $\underline{\text{PE}}$  (b) (6)  $\underline{\textit{o}}$  specialist: LS-OU, HR 100 bpm, mild periodontal disease, Gr II/VI, left apical protosystolic murmur, questionable mild inc bronchovesicular sounds bilaterally, SC mass left ventrum, mildly tense cranial abdominal palpation

PE 11/16 @ rDVM: mild underbite, H/L wnl

PE 2/26: Gr III/VI pansystolic, PMI MV, reg rhythm with S3 gallop, HR 130, BCS 6/9,

hepatomegaly

PE 3/13: T 99.9F, RR 56, HR 124 bpm, Gr III/VI murmur, rest nsf

**Labs:** 10/27 CBC: Lym 1.01 (1.05-5.1)

-3/13: Lym 1044 (1060-4950), Plt 615 (143-448), Plt inc on direct

10/27 Chem: ALP 440 (23-212), GGT 30 (0-11), rest nsf

-11/14: Glu 51 (70-143), Glob 4.7 (2.5-4.5), ALP 621, GGT 31

-3/13: Na:K 27, ALP 2243 (5-180), GGT 117 (0-13)

(b) (6) BP 100 (based on Echo)

-2/26:155 mg Hg, direct measurement

-3/13: 130-140 mmHg, direct measurement

11/3 Tau-blood: 168 (200-350)

3/13 UA: 1.010, pH 5

3/13 TT4: 0.8 (1-4)

<u>Rads 10/27:</u> generalized cardiomegaly, left atrial enlargement, slight left auricular bulge, increased sternal contact & rounded heart, dorsal tracheal deviation, prominent pulmonary vasculature with questionably mild inc interstitial opacity in caudal-dorsal lungs, suggesting early CHF/PE

(b) (6) Echo: severe LV hypertrophy, mild-mod MV regurgitation, mod-sev LA dilation,

mild TV regurg, mild RV & RA dilation, mod-sev lower systolic function values

-2/26: mild LV dilation, mild MV regurg, normal LA, mild TV regurg, normal RV & RA, low normal systolic functional indices of LV

(b) (6) **ECG:** normal sinus rhythm

<u>Prior MHx</u>: 7/2017: doing well at home-<u>occasionally coughs</u>, several SQ masses, no murmur or cough on tracheal palpation; 10/23/2017-vaccines, doing well per O, no murmur ausculted, not been getting HWP consistently,

An article about beta-alanine: <a href="https://academic.oup.com/alcalc/article/36/1/29/138000">https://academic.oup.com/alcalc/article/36/1/29/138000</a>
If Tau & Cys/Met are normal, we may need to reconsider other MOA's causing this, unrelated to the food.

I emailed the vet to request the full MRx and see if lot/best by information available for the leftover food.

#### 4/4/2018

JJ-Vet sent the full MRx available and does not have any leftover food. We will purchase the food for testing. A dog from a previous case without food (800.218- (b) (6)), Cocker Spaniel with Low Tau and also eating Zignature Essentials Kangaroo.

MRx added to above summary.

From: <u>Jones, Jennifer L</u>

To: Carey, Lauren; Hartogensis, Martine; Nemser, Sarah; Palmer, Lee Anne; Rotstein, David

Subject: RE: DCM Comms Going Live Today

Date: Thursday, July 19, 2018 9:32:00 AM

Attachments: PFI-VetLIRN DCM-7.19.2018.pptx

image001.png image003.png

Jennifer Jones, DVM Veterinary Medical Officer

Tel: 240-402-5421



From: Carey, Lauren

**Sent:** Thursday, July 19, 2018 9:28 AM

**To:** Hartogensis, Martine <Martine.Hartogensis@fda.hhs.gov>; Jones, Jennifer L <Jennifer.Jones@fda.hhs.gov>; Nemser, Sarah <Sarah.Nemser@fda.hhs.gov>; Palmer, Lee Anne <LeeAnne.Palmer@fda.hhs.gov>; Rotstein, David <David.Rotstein@fda.hhs.gov>

**Subject:** RE: DCM Comms Going Live Today

Hi Martine,

Slides attached. I'm willing to make any changes. Just let me know.

Thanks, Lauren

From: Hartogensis, Martine

**Sent:** Thursday, July 19, 2018 9:23 AM

**To:** Jones, Jennifer L < <u>Jennifer.Jones@fda.hhs.gov</u>>; Nemser, Sarah < <u>Sarah.Nemser@fda.hhs.gov</u>>; Palmer, Lee Anne < <u>LeeAnne.Palmer@fda.hhs.gov</u>>; Carey, Lauren < <u>Lauren.Carey@fda.hhs.gov</u>>;

Rotstein, David < <u>David.Rotstein@fda.hhs.gov</u>> **Subject:** FW: DCM Comms Going Live Today

Hi!

If you are comfortable and want to send me slides for the webinar today, that would be great. PFI can put them on the shared screen.

Thanks!! Martine

**From:** Tabor, Peter [mailto:peter@petfoodinstitute.org]

**Sent:** Thursday, July 19, 2018 9:11 AM

**To:** Hartogensis, Martine < <u>Martine.Hartogensis@fda.hhs.gov</u>>

**Subject:** RE: DCM Comms Going Live Today

Good morning, Martine. Will you/your FDA colleagues want to present anything on the screen? I recall during our last webinar with you that we could not give you presenter privileges in GoToMeeting – something to do with your IT/firewall, I think. If you want me to put anything on the screen, please send it to me. I have the redacted version of your presentation from June and the public announcement. Thanks.

Regards,

#### Peter

O: + (b) (6) M: (b) (6)

From: Hartogensis, Martine < <a href="mailto:Martine.Hartogensis@fda.hhs.gov">Martine.Hartogensis@fda.hhs.gov</a>>

**Sent:** Thursday, July 19, 2018 6:57 AM

**To:** Tabor, Peter < peter@petfoodinstitute.org > **Subject:** Re: DCM Comms Going Live Today

Ok, sounds good and thank you!

Martine

**From:** Tabor, Peter < peter@petfoodinstitute.org >

**Date:** July 18, 2018 at 10:40:10 PM EDT

**To:** Hartogensis, Martine < <u>Martine.Hartogensis@fda.hhs.gov</u>>

**Subject:** Re: DCM Comms Going Live Today

Thanks, Martine. Most participants PFI producer members participants are SMEs, with a few corporate/legal reps in the mix. I really want this webinar to focus on the science behind FDA's notice and got broad agreement from members during our prep for this meeting today.

Sent using OWA for iPhone

**From:** Hartogensis, Martine < <u>Martine.Hartogensis@fda.hhs.gov</u>>

**Sent:** Wednesday, July 18, 2018 7:16:01 PM

To: Tabor, Peter

**Subject:** RE: DCM Comms Going Live Today

Hi Peter,

Thank you so much for the list. Here are the folks invited from CVM:

Bill Burkholder

Siobhan DeLancey

Dave Rotstein

Pat McDermott

Jennifer Jones

Lauren Carey

Anne Norris

Lee Anne Palmer

David Edwards

Sarah Nemser

Janice Steinschneider

John Baker

Eric Nelson

Neal Bataller

Also, I recognize a few names on your list, but can you tell me (in general) if the PFI participants are mainly SMEs or leadership? We just want to get an idea of our audience.

Thanks very much in advance!

Martine

**From:** Tabor, Peter [mailto:peter@petfoodinstitute.org]

**Sent:** Wednesday, July 18, 2018 4:58 PM

**To:** Hartogensis, Martine < <u>Martine.Hartogensis@fda.hhs.gov</u>>

**Subject:** RE: DCM Comms Going Live Today

Good afternoon, Martine. Attached is a list of PFI member participants in tomorrow's webinar. Also attached is the proposed agenda and the questions we sent you earlier, just for reference.

Did you already send us a list of FDA participants in the webinar? If not, can you send it this afternoon/evening?

Thanks and we look forward to the call.

Regards,

Peter

O: + (b) (6) M: (b) (6)

**From:** Hartogensis, Martine < <u>Martine.Hartogensis@fda.hhs.gov</u>>

**Sent:** Monday, July 16, 2018 9:29 PM

**To:** Tabor, Peter < peter@petfoodinstitute.org > **Subject:** RE: DCM Comms Going Live Today

Hi Peter!

Looks great! Looking forward to our meeting Thursday!

Martine

**From:** Tabor, Peter < peter@petfoodinstitute.org >

**Date:** July 16, 2018 at 2:17:16 PM EDT

**To:** Hartogensis, Martine < <u>Martine.Hartogensis@fda.hhs.gov</u>>

**Subject:** RE: DCM Comms Going Live Today

Good afternoon, Martine. Not sure if you're still in Denver or on your way home — I hope the AVMA meeting went well. I wanted to get your input on a draft agenda for the Thu webinar, to make the most of everyone's time.

## Proposed Agenda

- Welcome, introductions and PFI anti-trust policy reminder PFI, FDA (10 minutes)
- Overview of the issue, including the FDA notice and the data FDA presented to PFI in June –
   FDA (30 minutes, including Qs from PFI)
- Review of questions PFI sent to FDA for the webinar PFI, FDA (50 minutes)
- Open Q&A PFI, FDA (20 minutes)
- Conclusion and adjourn (10 minutes)

Please take a look and reply to me at your earliest convenience (today if possible) with thoughts or suggested tweaks. Thanks and safe travels home.

Regards,

Peter

O: + (b) (6) M: (b) (6)

**From:** Hartogensis, Martine < <u>Martine.Hartogensis@fda.hhs.gov</u>>

**Sent:** Thursday, July 12, 2018 11:11 AM

**To:** Tabor, Peter < peter@petfoodinstitute.org > **Subject:** RE: DCM Comms Going Live Today

Hi Peter,

Yes, let's touch base. I am in a meeting until 12 and can call you then. Does that work for you?

#### Martine

**From:** Tabor, Peter [mailto:peter@petfoodinstitute.org]

**Sent:** Thursday, July 12, 2018 10:45 AM

**To:** Hartogensis, Martine < <u>Martine.Hartogensis@fda.hhs.gov</u>>

**Subject:** Re: DCM Comms Going Live Today

Thanks for the heads-up, Martine. Very kind of you. My colleagues and I will review the info and I'll be in touch this afternoon.

I was under the impression that our webinar next week would inform FDA's and pet food makers' understanding of the issue, perhaps before any public messaging was issued. So this is a little concerning. I imagine the public reaction might be quite severe and impact products that aren't implicated by FDA. Hopefully we can chat this afternoon. Thanks again for reaching out.

Sent using OWA for iPhone

**From:** Hartogensis, Martine < <u>Martine.Hartogensis@fda.hhs.gov</u>>

**Sent:** Thursday, July 12, 2018 10:34:41 AM

**To:** Tabor, Peter

**Subject:** DCM Comms Going Live Today

Hi Peter,

I just left you a VM. I am attaching the DCM comms materials that will be going live today. Please feel free to share them with your members and let me know if you have any questions.

Martine

Martine Hartogensis, DVM FDA Center for Veterinary Medicine Deputy Director, Office of Surveillance & Compliance (240) 402-7178 From: <u>Carey, Lauren</u>

To: Hartogensis, Martine; Jones, Jennifer L; Nemser, Sarah; Palmer, Lee Anne; Rotstein, David

Subject: RE: DCM Comms Going Live Today

Date: Thursday, July 19, 2018 9:46:11 AM

Attachments: PFI - 7-18-2018 DCM Presentation - Ic.ppt

Hi Martine,

How's this? Thanks, Lauren

From: Hartogensis, Martine

**Sent:** Thursday, July 19, 2018 9:39 AM

**To:** Carey, Lauren <Lauren.Carey@fda.hhs.gov>; Jones, Jennifer L <Jennifer.Jones@fda.hhs.gov>; Nemser, Sarah <Sarah.Nemser@fda.hhs.gov>; Palmer, Lee Anne <LeeAnne.Palmer@fda.hhs.gov>; Rotstein, David <David.Rotstein@fda.hhs.gov>

**Subject:** RE: DCM Comms Going Live Today

Hi Lauren,

I had some edits and questions on slide 4. Also, are the last 2 slides showing the same material (brands)? Maybe it will be more clear when you present.

(b)(5)

Thanks!!

Martine

From: Carey, Lauren

**Sent:** Thursday, July 19, 2018 9:28 AM

To: Hartogensis, Martine < Martine. Hartogensis@fda.hhs.gov>; Jones, Jennifer L

<<u>Jennifer.Jones@fda.hhs.gov</u>>; Nemser, Sarah <<u>Sarah.Nemser@fda.hhs.gov</u>>; Palmer, Lee Anne

<<u>LeeAnne.Palmer@fda.hhs.gov</u>>; Rotstein, David <<u>David.Rotstein@fda.hhs.gov</u>>

**Subject:** RE: DCM Comms Going Live Today

Hi Martine,

Slides attached. I'm willing to make any changes. Just let me know.

Thanks, Lauren

From: Hartogensis, Martine

**Sent:** Thursday, July 19, 2018 9:23 AM

**To:** Jones, Jennifer L < <u>Jennifer.Jones@fda.hhs.gov</u>>; Nemser, Sarah < <u>Sarah.Nemser@fda.hhs.gov</u>>; Palmer, Lee Anne < <u>LeeAnne.Palmer@fda.hhs.gov</u>>; Carey, Lauren < <u>Lauren.Carey@fda.hhs.gov</u>>;

Rotstein, David < <u>David.Rotstein@fda.hhs.gov</u>>

**Subject:** FW: DCM Comms Going Live Today

Hi!

If you are comfortable and want to send me slides for the webinar today, that would be great. PFI can put them on the shared screen.

Thanks!! Martine

**From:** Tabor, Peter [mailto:peter@petfoodinstitute.org]

**Sent:** Thursday, July 19, 2018 9:11 AM

**To:** Hartogensis, Martine < <u>Martine.Hartogensis@fda.hhs.gov</u>>

**Subject:** RE: DCM Comms Going Live Today

Good morning, Martine. Will you/your FDA colleagues want to present anything on the screen? I recall during our last webinar with you that we could not give you presenter privileges in GoToMeeting – something to do with your IT/firewall, I think. If you want me to put anything on the screen, please send it to me. I have the redacted version of your presentation from June and the public announcement. Thanks.

Regards,

Peter

O: + (b) (6) M: (b) (6)

**From:** Hartogensis, Martine < <u>Martine.Hartogensis@fda.hhs.gov</u>>

**Sent:** Thursday, July 19, 2018 6:57 AM

**To:** Tabor, Peter < peter@petfoodinstitute.org > **Subject:** Re: DCM Comms Going Live Today

Ok, sounds good and thank you!

Martine

**From:** Tabor, Peter < peter@petfoodinstitute.org >

**Date:** July 18, 2018 at 10:40:10 PM EDT

**To:** Hartogensis, Martine < <u>Martine.Hartogensis@fda.hhs.gov</u>>

**Subject:** Re: DCM Comms Going Live Today

Thanks, Martine. Most participants PFI producer members participants are SMEs, with a few corporate/legal reps in the mix. I really want this webinar to focus on the science behind FDA's notice and got broad agreement from members during our prep for this meeting today.

Sent using OWA for iPhone

**From:** Hartogensis, Martine < <u>Martine.Hartogensis@fda.hhs.gov</u>>

**Sent:** Wednesday, July 18, 2018 7:16:01 PM

**To:** Tabor, Peter

**Subject:** RE: DCM Comms Going Live Today

Hi Peter,

Thank you so much for the list. Here are the folks invited from CVM:

Bill Burkholder

Siobhan DeLancey

Dave Rotstein

Pat McDermott

Jennifer Jones

Lauren Carey

Anne Norris

Lee Anne Palmer

David Edwards

Sarah Nemser

Janice Steinschneider

John Baker

Eric Nelson

Neal Bataller

Also, I recognize a few names on your list, but can you tell me (in general) if the PFI participants are mainly SMEs or leadership? We just want to get an idea of our audience.

Thanks very much in advance!

Martine

**From:** Tabor, Peter [mailto:peter@petfoodinstitute.org]

**Sent:** Wednesday, July 18, 2018 4:58 PM

**To:** Hartogensis, Martine < <u>Martine.Hartogensis@fda.hhs.gov</u>>

**Subject:** RE: DCM Comms Going Live Today

Good afternoon, Martine. Attached is a list of PFI member participants in tomorrow's webinar. Also attached is the proposed agenda and the questions we sent you earlier, just for reference.

Did you already send us a list of FDA participants in the webinar? If not, can you send it this afternoon/evening?

Thanks and we look forward to the call.

Regards,

#### Peter

O: + (b) (6) M: (b) (6)

From: Hartogensis, Martine < <a href="mailto:Martine.Hartogensis@fda.hhs.gov">Martine.Hartogensis@fda.hhs.gov</a>>

**Sent:** Monday, July 16, 2018 9:29 PM

**To:** Tabor, Peter < peter@petfoodinstitute.org > **Subject:** RE: DCM Comms Going Live Today

Hi Peter!

Looks great! Looking forward to our meeting Thursday!

Martine

**From:** Tabor, Peter < peter@petfoodinstitute.org >

**Date:** July 16, 2018 at 2:17:16 PM EDT

To: Hartogensis, Martine < <a href="Martine.Hartogensis@fda.hhs.gov">Martine.Hartogensis@fda.hhs.gov</a>>

**Subject:** RE: DCM Comms Going Live Today

Good afternoon, Martine. Not sure if you're still in Denver or on your way home – I hope the AVMA meeting went well. I wanted to get your input on a draft agenda for the Thu webinar, to make the most of everyone's time.

## Proposed Agenda

- Welcome, introductions and PFI anti-trust policy reminder PFI, FDA (10 minutes)
- Overview of the issue, including the FDA notice and the data FDA presented to PFI in June –
   FDA (30 minutes, including Qs from PFI)
- Review of questions PFI sent to FDA for the webinar PFI, FDA (50 minutes)
- Open Q&A PFI, FDA (20 minutes)

• Conclusion and adjourn (10 minutes)

Please take a look and reply to me at your earliest convenience (today if possible) with thoughts or suggested tweaks. Thanks and safe travels home.

Regards,

#### Peter

O: + (b) (6) M: (b) (6)

From: Hartogensis, Martine < <a href="mailto:Martine.Hartogensis@fda.hhs.gov">Martine.Hartogensis@fda.hhs.gov</a>>

**Sent:** Thursday, July 12, 2018 11:11 AM

**To:** Tabor, Peter < peter@petfoodinstitute.org > **Subject:** RE: DCM Comms Going Live Today

Hi Peter,

Yes, let's touch base. I am in a meeting until 12 and can call you then. Does that work for you?

Martine

**From:** Tabor, Peter [mailto:peter@petfoodinstitute.org]

Sent: Thursday, July 12, 2018 10:45 AM

**To:** Hartogensis, Martine < <u>Martine.Hartogensis@fda.hhs.gov</u>>

**Subject:** Re: DCM Comms Going Live Today

Thanks for the heads-up, Martine. Very kind of you. My colleagues and I will review the info and I'll be in touch this afternoon.

I was under the impression that our webinar next week would inform FDA's and pet food makers' understanding of the issue, perhaps before any public messaging was issued. So this is a little concerning. I imagine the public reaction might be quite severe and impact products that aren't implicated by FDA. Hopefully we can chat this afternoon.

Thanks again for reaching out.

### Sent using OWA for iPhone

**From:** Hartogensis, Martine < <u>Martine.Hartogensis@fda.hhs.gov</u>>

**Sent:** Thursday, July 12, 2018 10:34:41 AM

To: Tabor, Peter

**Subject:** DCM Comms Going Live Today

Hi Peter,

I just left you a VM. I am attaching the DCM comms materials that will be going live today. Please

| feel free             | to share th | em with you   | ur member    | s and let m | e know if yo | ou have any | questions. |          |        |
|-----------------------|-------------|---------------|--------------|-------------|--------------|-------------|------------|----------|--------|
| Martine               |             |               |              |             |              |             |            |          |        |
|                       | Hartogensi  |               |              |             |              |             |            |          |        |
|                       |             | erinary Medi  |              | ampliance   |              |             |            |          |        |
| Deputy D<br>(240) 402 |             | fice of Surve | alliance & C | ompliance   |              |             |            |          |        |
|                       |             |               |              |             |              |             |            |          |        |
|                       |             |               |              |             |              |             |            |          |        |
|                       |             |               |              |             |              |             |            |          |        |
|                       |             |               |              |             |              |             |            |          |        |
|                       |             |               |              |             |              |             |            |          |        |
|                       |             |               |              |             |              |             |            |          |        |
|                       |             |               |              |             |              |             |            |          |        |
|                       |             |               |              |             |              |             |            |          |        |
|                       |             |               |              |             |              |             |            |          |        |
|                       |             |               |              |             |              |             |            |          |        |
|                       |             |               |              |             |              |             |            |          |        |
|                       |             |               |              |             |              |             |            |          |        |
|                       |             |               |              |             |              |             |            |          |        |
|                       |             |               |              |             |              |             |            |          |        |
|                       |             |               |              |             |              |             |            |          |        |
|                       |             |               |              |             |              |             |            |          |        |
|                       |             |               |              |             |              |             |            |          |        |
|                       |             |               |              |             |              |             |            |          |        |
|                       |             |               |              |             |              |             |            |          |        |
|                       |             |               |              |             |              |             |            |          |        |
| e(s) of I             | Drafts ha   | ave been      | Withheld     | l in Full   | as (b)(5)    | immedia     | tely follo | owing th | is pag |
|                       |             |               |              |             |              |             | •          |          |        |
|                       |             |               |              |             |              |             |            |          |        |
|                       |             |               |              |             |              |             |            |          |        |
|                       |             |               |              |             |              |             |            |          |        |

From: <u>Jones, Jennifer L</u>

To: Hartogensis, Martine; Palmer, Lee Anne; Rotstein, David; Burkholder, William; Norris, Anne; DeLancey, Siobhan

Cc: McDermott, Patrick

**Subject:** RE: DCM Comms Going Live Today **Date:** Friday, July 27, 2018 7:54:00 AM

Attachments: <u>image002.png</u>

image004.png image006.jpg

## Good morning,

Here is the follow-up I had for PFI after yesterday's call about the dog that recovered after veterinary treatment, diet change, and supplementation.

13 year old Female Spayed Labrador Retriever

Diagnosed with DCM by echo at the end of October 2017.

Echo: severe eccenric left ventricular dilation, mild-moderate Mitral Valve regurgitation, mod-sev LA dilation, mild Tricuspid Valve regurgitation, mild Right Ventricular and right atrial dilation, moderate-severe decrease in contractility/heart muscle function

Eating a Grain free diet with the following parameters according to the label: Crude protein (min) 26%, Crude fat (min) 14%, Crude fiber (4.5%), Moisture (max) 10%, actual product Taurine level 0.05%

The vet treated with Lasix, benazepril, vetmedin, spironolactone, Taurine (1500 mg BID), L-carnitine (1500 mg TID) and **vet recommended a diet change** 

At the end of Feb 2018-recheck echo was improved: mild, improved eccentric Left Ventricular chamber dilation, mild, improved Mitral and very mild tricuspid valve regurgitation, normal/improved Left Atrial chamber dilation, subjectively normal Right Ventricular & Right Atrial dimensions, low normal improved left ventricular contractility/heart muscle function

The new diet had the following parameters according to the label: Crude protein (min) 22%, Crude fat (min) 14%, Crude fiber (max) 5.3%, Moisture (max) 10%, Taurine (min) 0.18%

Jennifer Jones, DVM Veterinary Medical Officer

Tel: 240-402-5421





From: Hartogensis, Martine

**Sent:** Thursday, July 26, 2018 11:59 AM

To: Palmer, Lee Anne <LeeAnne.Palmer@fda.hhs.gov>; Jones, Jennifer L

<Jennifer.Jones@fda.hhs.gov>; Rotstein, David <David.Rotstein@fda.hhs.gov>; Burkholder, William
<William.Burkholder@fda.hhs.gov>; Norris, Anne <Anne.Norris@fda.hhs.gov>; DeLancey, Siobhan
<Siobhan.Delancey@fda.hhs.gov>

**Cc:** McDermott, Patrick <Patrick.McDermott@fda.hhs.gov>

**Subject:** FW: DCM Comms Going Live Today

Just a few points from PFI before our webinar today.

Martine

**From:** Tabor, Peter [mailto:peter@petfoodinstitute.org]

**Sent:** Thursday, July 26, 2018 11:38 AM

**To:** Hartogensis, Martine < <u>Martine.Hartogensis@fda.hhs.gov</u>>

**Subject:** RE: DCM Comms Going Live Today

Good morning, Martine. First, thanks for this opportunity to engage with FDA on this issue. As difficult as it can be at times, I think this is positive and consistent with PFI members' commitment to product safety and pet health. The more we can work together and the sooner in the process, the better.

We have a good game of phone tag going so just wanted to send a quick note in case we don't speak before the webinar at 2:00pm.

- Per our conversation, we'll pick up where we left off. I'll start posing the questions we sent o FDA in advance of the 19 July webinar.
- I know we're scheduled for one hour but I imagine there will be a lot of interest, so please advise if you/your colleagues are ok with going longer if necessary hopefully no more than 10-15 minutes past our allotted time.
- One question I'll pose if others don't, perhaps near the end of the webinar, relates to FDA's messaging going forward on this issue. There's a lot of concern among pet food makers that an entire sector (grain-free) and a few ingredients (peas, lentils, legumes and potatoes) have been indicted when it appears that the issue is really about formulation by certain pet food makers since many grain-free diets and/or diets containing the aforementioned ingredients are not implicated. Also, any FDA messaging usually leads to a spike in calls to pet food makers' call centers, even if they don't make the products FDA may be investigating the jerky treats investigation is a perfect example.

That's all for now. I am unavailable until around 1:00pm but feel free to call after that if we need to speak before the webinar at 2:00pm.

Regards,

Peter

O: + (b) (6) M: (b) (6)

**From:** Hartogensis, Martine < <u>Martine.Hartogensis@fda.hhs.gov</u>>

**Sent:** Thursday, July 19, 2018 7:15 PM

**To:** Tabor, Peter < peter@petfoodinstitute.org >

**Cc:** (b) (6) <(b) (6) @petfoodinstitute.org>; Milton, Nanette <<u>Nanette.Milton@fda.hhs.gov</u>>

**Subject:** RE: DCM Comms Going Live Today

Ok. thanks Peter!

Nanette, can you work with (b) (6) to schedule an hour continuation of the PFI webinar? We got cut

off after the first hour...

Looks like Tuesday around 11 might work.

Thanks in advance!!

Martine

**From:** Tabor, Peter < peter@petfoodinstitute.org >

**Date:** July 19, 2018 at 4:40:25 PM EDT

**To:** Hartogensis, Martine < <u>Martine.Hartogensis@fda.hhs.gov</u>>

Cc: (b) (6) (b) (6) <u>@petfoodinstitute.org</u>>

**Subject:** RE: DCM Comms Going Live Today

Hi, Martine. Sorry this message is coming to you later than expected. If you could let us know whether Tuesday, 24 July in the morning (11:00am ET start time) works for you, I can notify our participants and get it on everyone's calendar.

Thanks again and we'll be in touch.

Regards,

Peter

O: + (b) (6) M: (b) (6)

**From:** Hartogensis, Martine < <u>Martine.Hartogensis@fda.hhs.gov</u>>

Sent: Thursday, July 19, 2018 11:30 AM

**To:** Tabor, Peter < peter@petfoodinstitute.org > **Subject:** RE: DCM Comms Going Live Today

Hi Peter,

No worries and I am available now. (b) (6)

Martine

**From:** Tabor, Peter [mailto:peter@petfoodinstitute.org]

**Sent:** Thursday, July 19, 2018 11:29 AM

**To:** Hartogensis, Martine < <u>Martine.Hartogensis@fda.hhs.gov</u>>

**Subject:** RE: DCM Comms Going Live Today

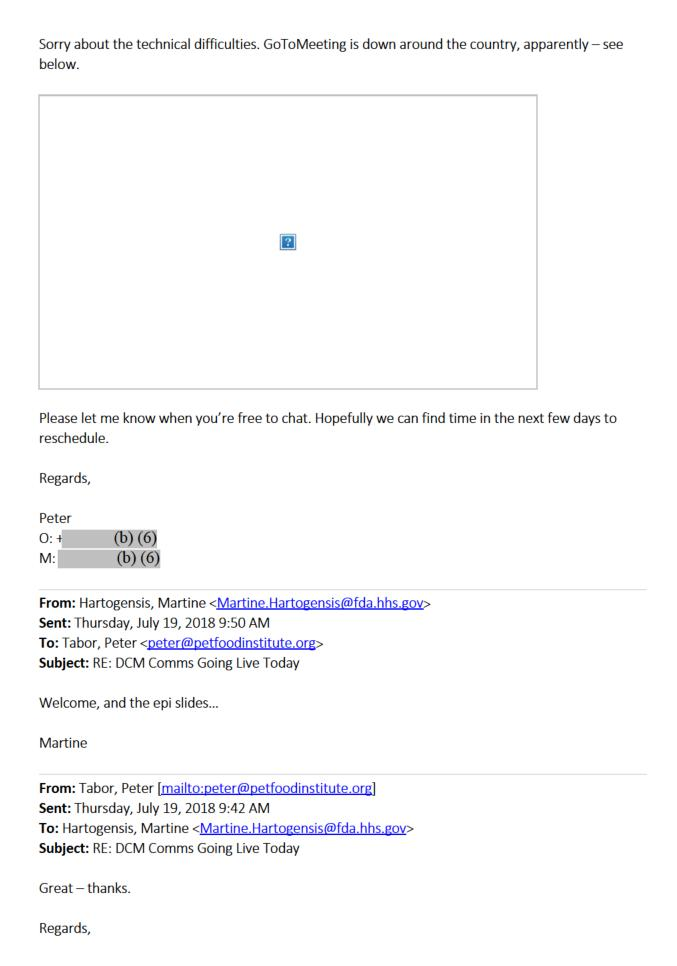

#### Peter

O: + (b) (6) M: (b) (6)

**From:** Hartogensis, Martine < <u>Martine.Hartogensis@fda.hhs.gov</u>>

**Sent:** Thursday, July 19, 2018 9:40 AM

**To:** Tabor, Peter < peter@petfoodinstitute.org > **Subject:** RE: DCM Comms Going Live Today

Hi Peter,

Here are the Vet-LIRN slides. I will be sending the epi slides in a bit.

Thanks!!

Martine

**From:** Tabor, Peter [mailto:peter@petfoodinstitute.org]

**Sent:** Thursday, July 19, 2018 9:11 AM

**To:** Hartogensis, Martine < <u>Martine.Hartogensis@fda.hhs.gov</u>>

**Subject:** RE: DCM Comms Going Live Today

Good morning, Martine. Will you/your FDA colleagues want to present anything on the screen? I recall during our last webinar with you that we could not give you presenter privileges in GoToMeeting – something to do with your IT/firewall, I think. If you want me to put anything on the screen, please send it to me. I have the redacted version of your presentation from June and the public announcement. Thanks.

Regards,

Peter

O: + (b) (6) M: (b) (6)

**From:** Hartogensis, Martine < <u>Martine.Hartogensis@fda.hhs.gov</u>>

**Sent:** Thursday, July 19, 2018 6:57 AM

**To:** Tabor, Peter < peter@petfoodinstitute.org > **Subject:** Re: DCM Comms Going Live Today

Ok, sounds good and thank you!

Martine

From: Tabor, Peter < peter@petfoodinstitute.org >

**Date:** July 18, 2018 at 10:40:10 PM EDT

**To:** Hartogensis, Martine < <u>Martine.Hartogensis@fda.hhs.gov</u>>

**Subject:** Re: DCM Comms Going Live Today

Thanks, Martine. Most participants PFI producer members participants are SMEs, with a few corporate/legal reps in the mix. I really want this webinar to focus on the science behind FDA's notice and got broad agreement from members during our prep for this meeting today.

Sent using OWA for iPhone

**From:** Hartogensis, Martine < <u>Martine.Hartogensis@fda.hhs.gov</u>>

**Sent:** Wednesday, July 18, 2018 7:16:01 PM

To: Tabor, Peter

**Subject:** RE: DCM Comms Going Live Today

Hi Peter,

Thank you so much for the list. Here are the folks invited from CVM:

Bill Burkholder

Siobhan DeLancey

Dave Rotstein

Pat McDermott

Jennifer Jones

Lauren Carey

Anne Norris

Lee Anne Palmer

David Edwards

Sarah Nemser

Janice Steinschneider

John Baker

Eric Nelson

Neal Bataller

Also, I recognize a few names on your list, but can you tell me (in general) if the PFI participants are mainly SMEs or leadership? We just want to get an idea of our audience.

Thanks very much in advance!

Martine

**From:** Tabor, Peter [mailto:peter@petfoodinstitute.org]

**Sent:** Wednesday, July 18, 2018 4:58 PM

**To:** Hartogensis, Martine < <u>Martine.Hartogensis@fda.hhs.gov</u>>

**Subject:** RE: DCM Comms Going Live Today

Good afternoon, Martine. Attached is a list of PFI member participants in tomorrow's webinar. Also attached is the proposed agenda and the questions we sent you earlier, just for reference.

Did you already send us a list of FDA participants in the webinar? If not, can you send it this afternoon/evening?

Thanks and we look forward to the call.

Regards,

#### Peter

O: + (b) (6) M: (b) (6)

**From:** Hartogensis, Martine < <u>Martine.Hartogensis@fda.hhs.gov</u>>

**Sent:** Monday, July 16, 2018 9:29 PM

**To:** Tabor, Peter < peter@petfoodinstitute.org > **Subject:** RE: DCM Comms Going Live Today

Hi Peter!

Looks great! Looking forward to our meeting Thursday!

Martine

**From:** Tabor, Peter < peter@petfoodinstitute.org >

**Date:** July 16, 2018 at 2:17:16 PM EDT

**To:** Hartogensis, Martine < <u>Martine.Hartogensis@fda.hhs.gov</u>>

**Subject:** RE: DCM Comms Going Live Today

Good afternoon, Martine. Not sure if you're still in Denver or on your way home – I hope the AVMA meeting went well. I wanted to get your input on a draft agenda for the Thu webinar, to make the most of everyone's time.

## Proposed Agenda

- Welcome, introductions and PFI anti-trust policy reminder PFI, FDA (10 minutes)
- Overview of the issue, including the FDA notice and the data FDA presented to PFI in June –

FDA (30 minutes, including Qs from PFI)

- Review of guestions PFI sent to FDA for the webinar PFI, FDA (50 minutes)
- Open Q&A PFI, FDA (20 minutes)
- Conclusion and adjourn (10 minutes)

Please take a look and reply to me at your earliest convenience (today if possible) with thoughts or suggested tweaks. Thanks and safe travels home.

Regards,

#### Peter

O: + (b) (6) M: (b) (6)

**From:** Hartogensis, Martine < <u>Martine.Hartogensis@fda.hhs.gov</u>>

**Sent:** Thursday, July 12, 2018 11:11 AM

**To:** Tabor, Peter < peter@petfoodinstitute.org > **Subject:** RE: DCM Comms Going Live Today

Hi Peter,

Yes, let's touch base. I am in a meeting until 12 and can call you then. Does that work for you?

#### Martine

**From:** Tabor, Peter [mailto:peter@petfoodinstitute.org]

**Sent:** Thursday, July 12, 2018 10:45 AM

**To:** Hartogensis, Martine < <u>Martine.Hartogensis@fda.hhs.gov</u>>

**Subject:** Re: DCM Comms Going Live Today

Thanks for the heads-up, Martine. Very kind of you. My colleagues and I will review the info and I'll be in touch this afternoon.

I was under the impression that our webinar next week would inform FDA's and pet food makers' understanding of the issue, perhaps before any public messaging was issued. So this is a little concerning. I imagine the public reaction might be quite severe and impact products that aren't implicated by FDA. Hopefully we can chat this afternoon.

Thanks again for reaching out.

#### Sent using OWA for iPhone

From: Hartogensis, Martine < <a href="mailto:Martine.Hartogensis@fda.hhs.gov">Martine.Hartogensis@fda.hhs.gov</a>>

**Sent:** Thursday, July 12, 2018 10:34:41 AM

**To:** Tabor, Peter

**Subject:** DCM Comms Going Live Today

Hi Peter,

I just left you a VM. I am attaching the DCM comms materials that will be going live today. Please feel free to share them with your members and let me know if you have any questions.

Martine

Martine Hartogensis, DVM FDA Center for Veterinary Medicine Deputy Director, Office of Surveillance & Compliance (240) 402-7178 From: (b) (6)
To: Jones, Jennifer L

**Subject:** RE: FDA case investigation for (b) (6) (800.261)

**Date:** Thursday, April 19, 2018 11:13:46 AM

Attachments: image002.png

image006.png

Hi Dr. Jones,

I will work on getting this record to you.

(b) (6)

**From:** Jones, Jennifer L [mailto:Jennifer.Jones@fda.hhs.gov]

**Sent:** Thursday, April 19, 2018 7:41 AM

To: (b) (6)

**Subject:** FDA case investigation for (b) (6) (800.261)

Good morning (b) (6)

Thank you for submitting your consumer complaint to FDA. I'm sorry to hear about (b) (6) illness. As part of our investigation, we'd like to request:

## • Full Medical Records

• Please email (preferred) or fax (301-210-4685) a copy of (b) (6) entire medical history (not just this event).

I attached a copy of our Vet-LIRN network procedures. The procedures describe how Vet-LIRN operates and how veterinarians help with our case investigations.

## Please respond to this email so that we can initiate our investigation.

Thank you kindly,

Dr. Jones

#### Jennifer L. A. Jones, DVM

Veterinary Medical Officer U.S. Food & Drug Administration Center for Veterinary Medicine

Office of Research

Veterinary Laboratory Investigation and Response Network (Vet-LIRN)

8401 Muirkirk Road, G704 Laurel, Maryland 20708 new tel: 240-402-5421 fax: 301-210-4685

e-mail: <u>jennifer.jones@fda.hhs.gov</u>

Web: http://www.fda.gov/AnimalVeterinary/ScienceResearch/ucm247334.htm



From: <u>CVCA - Cardiac Care for Pets</u> (b) (6)

To: <u>Jones, Jennifer L</u>

**Subject:** Re: FDA Case investigation for (b) (6) (EON-350158)

**Date:** Wednesday, March 28, 2018 6:28:29 PM

Attachments: image002.png

cho adata.ndf

Attached is entire medical records for (b) (6)..Please let us know if you need anything else-

Thank-

Dear Dr. Jones,

Thank you for following up on our patient, (b) (6). We will be sending you our complete records for (b) (6) including the primary veterinarian history that we have and the history from her previous emergency room visit. Unfortunately, the diagnosis was made in October and the client has disposed of the diet. We will certainly keep this in mind for future patients with dilated cardiomyopathy which could potentially be diet-related and have those owners keep a sample and record the lot number for future testing/tracking. Thank you again for looking into this issue for our patients.

Sincerely,

(b) (6) - Cardiology

On Wed, Mar 28, 2018 at 2:40 PM, Jones, Jennifer L < <u>Jennifer.Jones@fda.hhs.gov</u>> wrote:

Good afternoon (b) (6),

Thank you for submitting your consumer complaint to FDA. I'm sorry to hear about (b) (6) illness.

As part of our investigation, we'd like to request:

## • Full Medical Records

- Please email (preferred) or fax (301-210-4685) a copy of (b) (6) entire medical history (not just this event).
- Do you have records from her referring veterinarian?

## • Potentially Test Remaining OPEN product

- Do you have any remaining product left?
- Is there a lot number or best by date for the leftover food?

## Hold any remaining UNOPENED product for potential collection.

I attached a copy of our Vet-LIRN network procedures. The procedures describe how Vet-LIRN operates and how veterinarians help with our case investigations.

## Please respond to this email so that we can initiate our investigation.

Thank you kindly,

Dr. Jones

#### Jennifer L. A. Jones, DVM

Veterinary Medical Officer
U.S. Food & Drug Administration
Center for Veterinary Medicine
Office of Research
Veterinary Laboratory Investigation and Response Network (Vet-LIRN)
8401 Muirkirk Road, G704
Laurel, Maryland 20708
new tel: 240-402-5421

fax: 301-210-4685

e-mail: jennifer.jones@fda.hhs.gov

Web: http://www.fda.gov/AnimalVeterinary/ScienceResearch/ucm247334.htm



--

## **CVCA - Cardiac Care for Pets**

(b) (6)

Phone: (b) (6) Fax: (b) (6)

Email: (b) (6) ©cvcavets.com
Visit our website at: www.cvcavets.com

"Like" us on Facebook at: <a href="https://www.facebook.com/CVCAVETS">www.facebook.com/CVCAVETS</a>
"Follow" us on Instagram at: <a href="https://www.instagram.com/CVCAVETS">www.instagram.com/CVCAVETS</a>

## We want to hear from you! Access our online survey by clicking here.

If there is anything that we can do to improve our service for you, please do not hesitate to contact us directly. We would greatly appreciate your feedback and invite you to fill out a survey based on your experience with CVCA.

### Share your photos with us!

If you have a photo that you would like to share, we would love to post it on our Facebook page. Like us on <u>Facebook</u> and post to our wall or you can email the image with a fun fact

to <a href="mailto:cvcainfo@cvcavets.com">cvcainfo@cvcavets.com</a> and we will forward it to our Facebook administrator.

Please note -- Images are usually posted within 1 month of submission.

--

## CVCA - Cardiac Care for Pets

(b) (6)

Phone: (b) (6) Fax: (b) (6)

Email: (b) (6) Ocycavets.com
Visit our website at: www.cvcavets.com

"Like" us on Facebook at: <a href="https://www.facebook.com/CVCAVETS">www.facebook.com/CVCAVETS</a>
"Follow" us on Instagram at: <a href="https://www.instagram.com/CVCAVETS">www.instagram.com/CVCAVETS</a>

#### We want to hear from you! Access our online survey by clicking here.

If there is anything that we can do to improve our service for you, please do not hesitate to contact us directly. We would greatly appreciate your feedback and invite you to fill out a survey based on your experience with CVCA.

## Share your photos with us!

If you have a photo that you would like to share, we would love to post it on our Facebook page. Like us on <u>Facebook</u> and post to our wall or you can email the image with a fun fact

to  $\underline{\text{cvcainfo@cvcavets.com}}$  and we will forward it to our Facebook administrator.

Please note -- Images are usually posted within 1 month of submission.

Client: (b) (6)
Patient Name: (b) (6)

Patient Name: (0) (0)
Species: Canine

Breed: Labrador Retriever

Gender: Female/Spayed

Weight: 67.60 lbs Age: 11 Years

Doctor: (b) (6)DVM



| Test        | Results              | Reference Interval |      | LOW                                   | NORMAL   | HIGH     |                      |
|-------------|----------------------|--------------------|------|---------------------------------------|----------|----------|----------------------|
| Catalyst Dx | (November 14, 2      | 2017 4:20 PM)      | )    | "                                     |          |          | 10/27/17             |
| GLU<br>ODEA | 51 mg/dL             | 70 - 143           | LOW  | 4                                     |          |          | 10:05 AM<br>33 mg/dL |
| CREA<br>BUN | 1.5 mg/dL            | 0.5 - 1.8          |      |                                       | 4        |          | 1.1 mg/dL            |
| BUN/CREA    | 26 mg/di.            | 7 - 27             | ł    |                                       | 1        | .,       | 21 mg/di_            |
| HOS         | 17                   |                    |      |                                       |          |          | 19                   |
| A           | 4.3 mg/dL            | 2.5 - 6.8          | i    |                                       |          |          | 4.1 mg/dL            |
| P           | 10.8 mg/dL,          | 7.9 - 12.0         | - 1  |                                       |          |          | 10.5 mg/dL           |
| ı.<br>LB    | 8.0 g/dL<br>3.3 g/dL | 5.2 - 8.2          |      | ·····                                 | <u> </u> |          | 7.2 g/dL             |
| LOB         | 4.7 g/dŁ             | 2.2 - 3.9          |      |                                       |          |          | 3.4 g/dL             |
| LB/GLOB     | 4.7 S/OE<br>0.7      | 2.5 - 4.5          | HIGH |                                       | <u> </u> | 9        | 3.8 g/dL             |
| LT          | 81 U/L               | 10 - 125           | r    |                                       |          |          | 0.9                  |
| LKP         | 521 U/L              | 23 - 212           | HIGH |                                       | <u> </u> |          | 61 U/L               |
| GT .        | 31 U/L               | D - 11             | HIGH | · · · · · · · · · · · · · · · · · · · |          | <u> </u> | 440 U/L              |
| BIL         | < 0.1 mg/dL          | 0.0 - 0.9          |      |                                       |          | <u> </u> | 30 U/L               |
| HOL         | 301 mg/dL            | 110 - 320          | }    | <del></del>                           |          |          | < 0.1 mg/d <u>L</u>  |
| MYL         | 708 U/L              | 500 - 1500         | }    | <del></del>                           |          |          | 210 mg/dL            |
| PΑ          | 640 U/L              | 200 - 1800         |      |                                       |          | ·        | 726 U/L              |
| a           | 149 mmol/L           | 144 - 160          | ۱    | <del></del> .                         |          |          | 856 U/L              |
|             | 4.7 mmol/L           | 3.5 - 5.8          | ŀ    |                                       |          |          | 153 mmol/L           |
| a/K         | 32                   | -14 - 414          | L.   |                                       |          | .,.      | 5.3 mmol/L           |
| l           | 109 mmol/L           | 109 - 122          | Г    |                                       | - h      |          | 29                   |
| sm Calc     | 298 mmol/kg          | 1                  | Ł    |                                       |          |          | 117 mmol/L           |
|             |                      |                    |      |                                       |          |          | 307 mmol/kg          |

# **Patient Demographics**

**Study Date: 11/01/2017** (b) (6) Patient ID: (b) (6) Accession #: Alt ID: DOB: Gender: Wt: 67lb 4oz BSA: Age: Ht: (b) (6) Institution: CVCA Referring Physician: Physician of Record: Performed By: **Comments:** 

# **Adult Echo: Measurements and Calculations**

## **2D**

| LVIDd (2D)                             | 6.23 cm                                    | LVAd (A4C)         | 34.40 cm <sup>2</sup> | IVSd (2D)     | 0.932 cm             |
|--|--|--------------------|-----------------------|---------------|----------------------|
| LVPWd (2D)                             | 0.791 cm                                   | LVAs (A4C)         | 25.70 cm <sup>2</sup> | RVIDd/LVIDd   | 0.139                |
| EDV (2D-<br>Teich)                     | 196 ml                                     | EDV (A4C)          | 141 ml                | RVIDd (2D)    | 0.866 cm             |
| EDV (2D-<br>Cubed)                     | 242 ml                                     | ESV (A4C)          | 88.8 ml               | LA Area       | 24.1 cm <sup>2</sup> |
| A4Cd<br>LV Vol<br>LV Length<br>LV Area | 141 ml<br>6.89 cm<br>34.4 cm <sup>2</sup>  | LV Mass<br>(Cubed) | 239 g                 | LA Dimen (2D) | 4.2 cm               |
| A4Cs<br>LV Vol<br>LV Length<br>LV Area | 88.8 ml<br>6.13 cm<br>25.7 cm <sup>2</sup> | IVS/LVPW (2D)      | 1.18                  | LA/Ao (2D)    | 1.75                 |
| LVLd (A4C)                             | 6.9 cm                                     | SV (A4C)           | 52.2 ml               | AoR Diam (2D) | 2.4 cm               |
| LVLs (A4C)                             | 6.1 cm                                     | EF (A4C)           | 37.0 %                |               |                      |

## **MMode**

| IVSd (MM)        | 0.966 cm | SV (MM-<br>Teich)  | 78.0 ml | LVPW % (MM)        | 21.1 %    |
|------------------|----------|--------------------|---------|--------------------|-----------|
| LVIDd (MM)       | 6.30 cm  | FS (MM-Teich)      | 19.4 %  | RVIDd (MM)         | 0.322 cm  |
| LVPWd (MM)       | 0.859 cm | EF (MM-Teich)      | 38.8 %  | LA Dimen<br>(MM)   | 3.7 cm    |
| IVSs (MM)        | 1.11 cm  | EDV (MM-<br>Cubed) | 250 ml  | AoR Diam<br>(MM)   | 2.3 cm    |
| LVIDs (MM)       | 5.08 cm  | ESV (MM-<br>Cubed) | 131 ml  | LA/Ao (MM)         | 1.61      |
| LVPWs (MM)       | 1.04 cm  | SV (MM-<br>Cubed)  | 119 ml  | MV D-E Exc<br>Dist | 1.4 cm    |
| IVS/LVPW<br>(MM) | 1.12     | EF (MM-<br>Cubed)  | 47.6 %  | MV D-E Slope       | 43.6 cm/s |

| EDV (MM-<br>Teich) | 201 ml | FS (MM-<br>Cubed) | 19.4 % | MV E-F Slope | 19.1 cm/s |
|--------------------|--------|-------------------|--------|--------------|-----------|
| ESV (MM-<br>Teich) | 123 ml | IVS % (MM)        | 14.9 % | MV EPSS      | 1.4 cm    |

# Doppler

| LVOT Vmax    |           | MV Peak A Ve | l         | Lat A`Vel     | 10.7 cm/s |
|--------------|-----------|--------------|-----------|---------------|-----------|
| Max PG       | 7 mmHg    | Vel          | 75.2 cm/s |               |           |
| Vmax         | 134 cm/s  | PG           | 2 mmHg    |               |           |
| RVOT Vmax    |           | MV E/A       | 1.6       | E`/A` Lateral | 1.2       |
| Max PG       | 2 mmHg    |              |           |               |           |
| Vmax         | 77.1 cm/s |              |           |               |           |
| MR Vmax      |           | Lat E`Vel    | 12.7 cm/s | TR Vmax       |           |
| Max PG       | 100 mmHg  |              |           | Max PG        | 40 mmHg   |
| Vmax         | 501 cm/s  |              |           | Vmax          | 315 cm/s  |
| MV Peak E Ve | I         | E/Lat E`     | 9.8       |               |           |
| Vel          | 1.24 m/s  |              |           |               |           |
| PG           | 6 mmHg    |              |           |               |           |

# **Other Measurements**

| <u>Dimensions: 2D LAX</u>    |         |
|------------------------------|---------|
| LA lax (2D)                  | 5.41 cm |
| <u>Dimensions: Diameters</u> |         |
| LVID/Ao (2D)                 | 2.60    |
| EF & Volume: Simpson's       |         |
| Sphericity Id                | 1.1     |
| <u>Dimensions: Diameters</u> |         |
| LVEDDN                       | 2.31    |
| LVID/Ao (2D)                 | 2.60    |

# **Images**

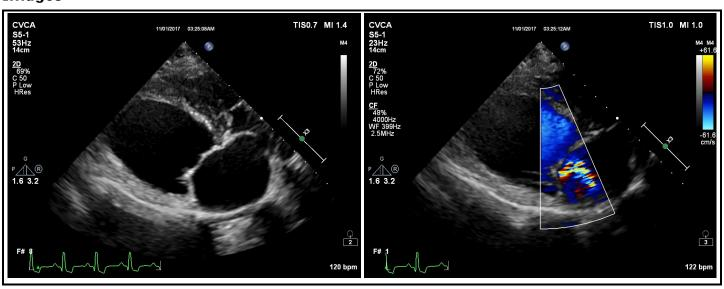

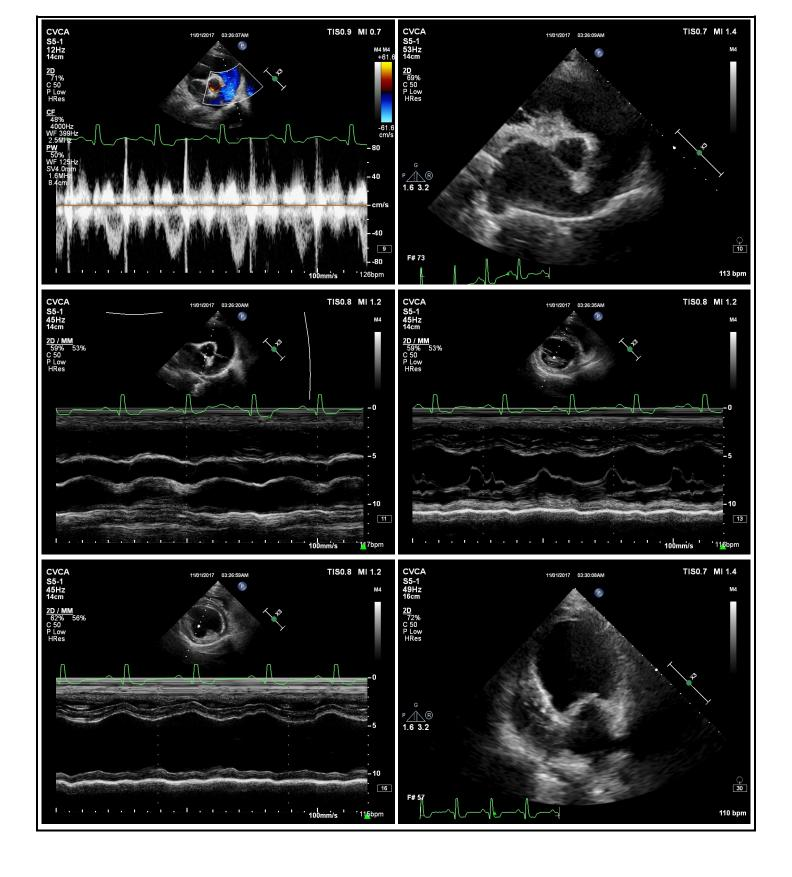

11/01/2017

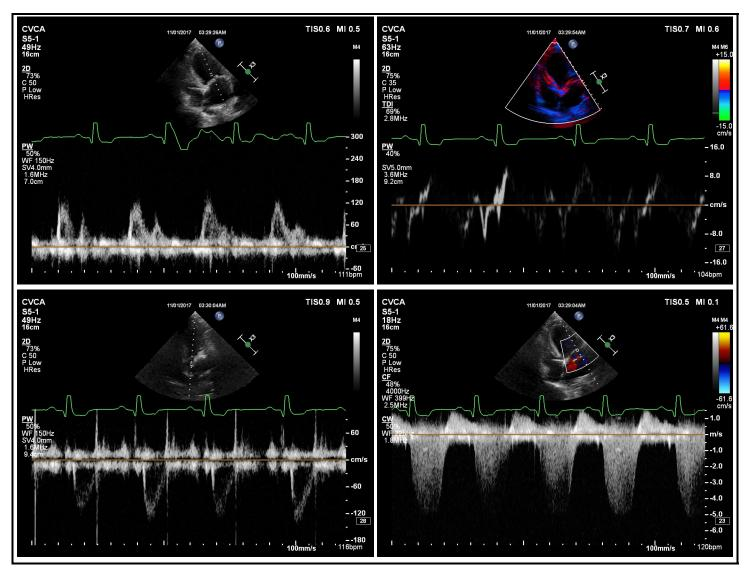

# Signature

Signature:

Name(Print): Date:

Patient Chart for (b) (6)

Date: 03-14-18, Time: 5:05p

Client: (b) (6) Page: 2

| 11-25-13 | 64.00 |
|----------|-------|
| 09-16-13 | 69.00 |
| 07-10-13 | 59.30 |
| 07-25-12 | 68,30 |
| 01-09-12 | 71.00 |

## MEDICAL HISTORY

| Date     | Ву      | Code     | Descr  | ription Qty (Variance) Photo             |
|----------|---------|----------|--------|--|
| 03-13-18 | (b) (6) | (b) (6)  |        | (b) (6)Requisition #33171286-9910        |
|          |         | 865      | Senior | or Screen                                |
|          |         |          |        | Attachments\8546' (b) (6)3.14.18 Lab.pdf |
|          |         | C153     | Office | Visit - Recheck                          |
|          |         | P163     | Blood  | i Pressure                               |
|          |         | CHECK-IN | Patien | nt check-in                              |

SMT: 11-14-17 at 10:51a: recheck blood chemistry profile w/ electrolytes. O wants AB

CMO: 02-12-18 at 4:59p; called o to r/s - ok with (b) (6)

AB2: 02-27-18 at 11:15a: exam, BP, sr screen per last CVCA report

SMT; 03-12-18 at 2:09p: LMOM

Age: 12y Weight: 71.50 Temp: 99.90 Respiration: 56.00 Pulse: 124.00

CRT; pink 1-2 secs.

#### SUBJECTIVE SECTION

exam, BP, sr screen per last CVCA report

resting resp around 16 per mom, doing well at home, eating/drinking normal, bathroom normal, minimal coughing only when excited, since o switched to cardiac food BMs are very dense and sometimes has trouble passing stool, no vomiting, no other concerns, per o is weaning p off lasix

## **OBJECTIVE SECTION**

## ABNORMALITIES

Oral Cavity mm pink

Cardiovascular

III/VI murmur as previously described

Respiratory

Respiratory rate normal; lungs eupneic

Lymphatic

All palpable LN's WNL

Other

euhydrated, BAR

#### **PLAN SECTION**

NOTES

BP 130-140 (LHL, size 5 cuff)

Patient Chart for (b) (6)

Date: 03-14-18, Time: 5:05p

Client: (b) (6)

Page: 3

Date By Code Description Qty (Variance) Photo

Senior screen to (b) (6) UA free catch

Disc firm stools and mild tenesmus- adv can trial metamucil but rec confirm with cardiologist ok to add

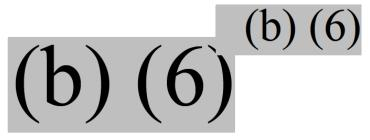

# CVCA CONSULTATION REQUEST FORM

| Date: Tuesday, (b) (6)  |
|---|
| Client Id #: (b) (6) Client Name: (b) (6)   |
| Address: (b) (6) City: (b) (6) State: (b) (6) Zip: (b) (6)                        |
| Telephone:  |
| Cellular:         :         (b) (6)           Cellular:         :         (b) (6) |
|   |
| Animal Name: (b) (6) Species: Canine Breed: Labrador Retriever                    |
| Color: Yellow Sex: spayed female Weight: 0Kg.                                     |
| Date of Birth: (b) (6) Age: 13 Yrs. 0 Mos.  |
| Referring Veterinary Hospital: No Vet<br>Doctor's Name: No Vet                    |
| Referring Veterinary Hospital Phone #: (b) (6) 000-0000                           |
| (b) (6) Doctor Requesting Consult: (b) (6) DVM                                    |

#### Relevant History / Physical Findings:

Cough started last Wednesday. Radiographs and blood work were performed. Radiographs revealed suspected cardiomegaly. Blood work showed mild ALP and GGT elevations. The owner made cardio-consultation on Friday however her cough got worse with pink tinged foam so(b) (6) was brought to (b) (6) for a cardiology consultation.

(b) (6) has been a healthy dog with no current medications. She is up to date on vaccination and heartworm preventative.

#### **Current Medications:**

Hydroxyzine, Doxycycline, and hydrocodone, which was stopped because her coughing got worse with those medications.

| Radiographs performed at:        |  |
|----------------------------------|--|
| $\square$ RDVM $\square$ (b) (6) |  |

# Consulting Cardiologist:

10/31/2017 CVCA Consult 2013 (b) (6) DVM, (b) (6)

# **Patient Demographics**

**Study Date: 02/26/2018** (b)(6)Patient ID: (b)(6)Alt ID: Accession #: DOB: Age: Gender: Wt: 73lb 0oz BSA: Ht: Institution: (b) (6) Referring Physician: Physician of Record: Performed By: (b) (6) **Comments:** 

## **Adult Echo: Measurements and Calculations**

## **2D**

| LVIDd (2D)         | 5.01 cm              | LVAd (A4C)    | 21.30 cm <sup>2</sup> | IVSd (2D)     | 1.24 cm              |
|--------------------|----------------------|---------------|-----------------------|---------------|----------------------|
| LVPWd (2D)         | 1.20 cm              | LVAs (A4C)    | 13.90 cm <sup>2</sup> | RVIDd/LVIDd   | 0.139                |
| EDV (2D-<br>Teich) | 119 ml               | EDV (A4C)     | 61.9 ml               | RVIDd (2D)    | 0.695 cm             |
| EDV (2D-<br>Cubed) | 126 ml               | ESV (A4C)     | 33.3 ml               | LA Area       | 15.8 cm <sup>2</sup> |
| A4Cd               |                      | LV Mass       | 186 g                 | LA Dimen (2D) | 2.9 cm               |
| LV Vol             | 61.9 ml              | (Cubed)       |                       |               |                      |
| LV Length          | 5.90 cm              |               |                       |               |                      |
| LV Area            | 21.3 cm <sup>2</sup> |               |                       |               |                      |
| A4Cs               |                      | IVS/LVPW (2D) | 1.03                  | LA/Ao (2D)    | 1.21                 |
| LV Vol             | 33.3 ml              |               |                       |               |                      |
| LV Length          | 4.79 cm              |               |                       |               |                      |
| LV Area            | 13.9 cm <sup>2</sup> |               |                       |               |                      |
| LVLd (A4C)         | 5.9 cm               | SV (A4C)      | 28.6 ml               | AoR Diam (2D) | 2.4 cm               |
| LVLs (A4C)         | 4.8 cm               | EF (A4C)      | 46.2 %                | HR - AV       | 82 bpm               |

#### **MMode**

| IVSd (MM)        | 1.09 cm  | SV (MM-<br>Teich)  | 52.1 ml  | LVPW % (MM)      | 40.9 %    |
|------------------|----------|--------------------|----------|------------------|-----------|
| LVIDd (MM)       | 4.96 cm  | FS (MM-Teich)      | 22.4 %   | RVIDd (MM)       | 0.806 cm  |
| LVPWd (MM)       | 0.965 cm | EF (MM-Teich)      | ) 44.9 % | LA Dimen<br>(MM) | 3.1 cm    |
| IVSs (MM)        | 1.58 cm  | EDV (MM-<br>Cubed) | 122 ml   | AoR Diam<br>(MM) | 2.4 cm    |
| LVIDs (MM)       | 3.85 cm  | ESV (MM-<br>Cubed) | 57.1 ml  | LA/Ao (MM)       | 1.29      |
| LVPWs (MM)       | 1.36 cm  | SV (MM-<br>Cubed)  | 64.9 ml  | MV D-E Slope     | 25.7 cm/s |
| IVS/LVPW<br>(MM) | 1.13     | EF (MM-<br>Cubed)  | 53.2 %   | MV E-F Slope     | 13.6 cm/s |

| EDV (MM-<br>Teich) | 116 ml  | FS (MM-<br>Cubed) | 22.4 % | MV EPSS | 0.3 cm |
|--------------------|---------|-------------------|--------|---------|--------|
| ESV (MM-<br>Teich) | 63.9 ml | IVS % (MM)        | 45.0 % |         |        |

# Doppler

| LVOT Vmax      | 10 manalla          | MV E/A    | 1.6       | E`/A` Medial | 1.3      |
|----------------|---------------------|-----------|-----------|--------------|----------|
| Max PG<br>Vmax | 18 mmHg<br>211 cm/s |           |           |              |          |
| RVOT Vmax      |                     | Med E`Vel | 5.71 cm/s | TR Vmax      |          |
| Max PG         | 3 mmHg              |           |           | Max PG       | 6 mmHg   |
| Vmax           | 91.2 cm/s           |           |           | Vmax         | 125 cm/s |
| MV Peak E Ve   | I                   | E/Med E`  | 8.5       |              |          |
| Vel            | 0.488 m/s           |           |           |              |          |
| PG             | 1 mmHg              |           |           |              |          |
| MV Peak A Ve   | I                   | Med A`Vel | 4.54 cm/s |              |          |
| Vel            | 30.8 cm/s           |           |           |              |          |
| PG             | 0 mmHg              |           |           |              |          |

# **Other Measurements**

| <u>Dimensions: Diameters</u> |                        |
|------------------------------|------------------------|
| LVID/Ao (2D)                 | 2.09                   |
| EDVI                         | 57.4 ml/m <sup>2</sup> |
| ESVI                         | 30.9 ml/m <sup>2</sup> |
| EF & Volume: Simpson's       |                        |
| Sphericity Id                | 1.2                    |
| <u>Dimensions: Diameters</u> |                        |
| LVEDDN                       | 1.77                   |
| LVID/Ao (2D)                 | 2.09                   |

# **Images**

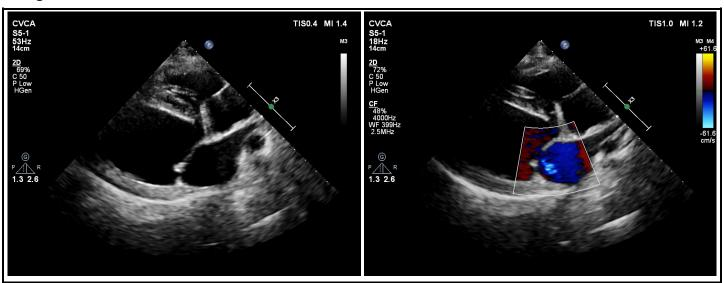

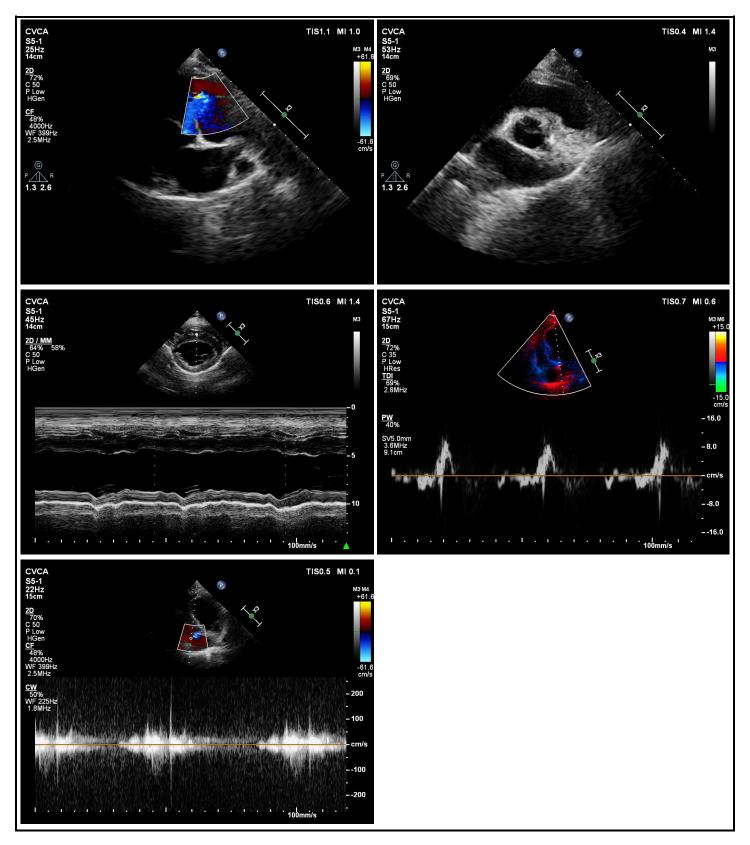

# Signature

Signature: Name(Print):

Date:

# CVCA, Cardiac Care for Pets

Phone: (b)(6)Fax: (b)(6)(b) (6) @cvcavets.com Email:

www.cvcavets.com

Client: (b) (6)

Co-owner:

Patient name: (b) (6) Species: Canine

Breed: Labrador Retriever

Sex: FS

Age: 13 years and 5 months old Weight: 33.18kg. / 73.15 lbs



(b) (6)

Primary Care Veterinarian: (b)(6)

Primary Care Hospital:

Phone: (b) (6)ext: (b)(6)Fax:

Email:

# **Cardiac Evaluation Report**

Exam Date: (b) (6)

#### Diagnosis

- Advanced dilated cardiomyopathy ruleout idiopathic vs. taurine-responsive
- · Mild to moderate mitral valve regurgitation as cause of heart murmur
- Trace tricuspid valve regurgitation
- Moderate to severe left atrial chamber dilation
- Severe eccentric left ventricular chamber dilation.
- Moderate to severe decrease in contractility/heart muscle function
- · Mild left ventricular wall thinning
- Mild right atrial and right ventricular chamber dilation
- Progressive cough rule out: early left sided congestive heart failure vs. mainstem bronchial compression

#### Medications

- Begin Lasix/Furosemide 40 mg tablets Give 1 tablet twice daily.
  - > For mild increases in respiratory rate/effort, you may give an additional dose of Lasix.
- If you are consistently giving an additional dose of Lasix, please contact our office so we may help adjust medications long-term.
  - > We may increase this dose in the future based on at home monitoring of breathing and recheck blood work.
- Begin Benazapril 10 mg tablets Give 1 tablet twice daily for 4 days then increase to 1 and 1/2 tablet twice daily
- Begin Vetmedin/Pimobendan 5mg tablets Give 1 and 1/2 tablets twice daily. Will switch to 7.5 mg EZ tablets at 1 tablet twice daily. The 7.5mg tablet will be compounded through (b) (6) pharmacy, please call them to set up shipping and billing (b)(6)
- Please call if you notice a decrease in appetite, vomiting, lethargy, weakness or any other signs of illness while beginning/adjusting the medications.
- Continue with monthly heartworm and flea/tick control as prescribed by (b) (6).

#### In 2 weeks, i(b) (6) is eating and feeling well:

 Begin Spironolactone 25 mg tablets - Give 1 tablet once daily for 4 days then increase to 1 tablet twice daily thereafter.

> (b) (6) 03/28/2018 CVCA

Begin Taurine 1500 mg twice daily.

Begin L-carnitine 1500 mg three times daily.

You may purchase the taurine and L-carnitine at any health food or nutrition store on the purchase the taurine and L-carnitine at any health food or nutrition store on the purchase the taurine and L-carnitine at any health food or nutrition store on the purchase the taurine and L-carnitine at any health food or nutrition store on the purchase the taurine and L-carnitine at any health food or nutrition store on the purchase the taurine and L-carnitine at any health food or nutrition store on the purchase the taurine and L-carnitine at any health food or nutrition store on the purchase the taurine and L-carnitine at any health food or nutrition store on the purchase the taurine and L-carnitine at any health food or nutrition store on the purchase the taurine and L-carnitine at any health food or nutrition store on the purchase the taurine and L-carnitine at any health food or nutrition store on the purchase the purch

Please allow 24-48 hours for CVCA to process prescription refill requests.

Refill all medications indefinitely unless directed by CVCA or your primary care veterinarian.

 $\langle$  Please check all medications and dosages on your discharge report against the pharmacy labels.

#### **Please Note**

Please see our website www.cvcavets.com for more information about(b) (6) dilated cardiomyopathy.

#### **Nutrition Recommendations:**

(b) (6) is on a specialized diet which could be contributing to taurine deficiency. Please change her to a new diet, as her housemate is on a novel protein diet - consider prescription diets such as Royal Canin or Science Diet. Please discuss diet options with (b) (6).

In patients with early/mild heart failure, CVCA recommends feeding a diet with less than 80 mg of sodium per 100 kCal of food (50-80 mg/100 kCal). In patients with refractory heart failure signs, further sodium restriction may be beneficial.

⟨ For more information about sodium content of various foods, please visit:

- Dog: <a href="http://vet tufts edu/wp-content/uploads/reduced\_sodium\_diet\_for\_dogs.pdf">http://vet tufts edu/wp-content/uploads/reduced\_sodium\_diet\_for\_dogs.pdf</a>
- O Treats: http://vet.tufts.edu/wp-content/uploads/treats for dogs with heart disease.pdf

CVCA recommends avoiding kidney diets unless (b) (6) has kidney disease that warrants protein restriction.

⟨ Diet changes should be done gradually (ie. over ~1 month) to avoid GI upset and avoided until (b) (6) is stable and eating well on the cardiac medications, usually about 2 weeks after starting or adjusting therapy.

\(
 \) If you are interested in a consultation with a veterinary nutritionist, please visit -\(
 \) \(
 \) \(
 \) \(
 \) \(
 \) \(
 \) \(
 \) \(
 \) \(
 \) \(
 \) \(
 \) \(
 \) \(
 \) \(
 \) \(
 \) \(
 \) \(
 \) \(
 \) \(
 \) \(
 \) \(
 \) \(
 \) \(
 \) \(
 \) \(
 \) \(
 \) \(
 \) \(
 \) \(
 \) \(
 \) \(
 \) \(
 \) \(
 \) \(
 \) \(
 \) \(
 \) \(
 \) \(
 \) \(
 \) \(
 \) \(
 \) \(
 \) \(
 \) \(
 \) \(
 \) \(
 \) \(
 \) \(
 \) \(
 \) \(
 \) \(
 \) \(
 \) \(
 \) \(
 \) \(
 \) \(
 \) \(
 \) \(
 \) \(
 \) \(
 \) \(
 \) \(
 \) \(
 \) \(
 \) \(
 \) \(
 \) \(
 \) \(
 \) \(
 \) \(
 \) \(
 \) \(
 \) \(
 \) \(
 \) \(
 \) \(
 \) \(
 \) \(
 \) \(
 \) \(
 \) \(
 \) \(
 \) \(
 \) \(
 \) \(
 \) \(
 \) \(
 \) \(
 \) \(
 \) \(
 \) \(
 \) \(
 \) \(
 \) \(
 \) \(
 \) \(
 \) \(
 \) \(
 \) \(
 \) \(
 \) \(
 \) \(
 \) \(
 \) \(
 \) \(
 \) \(
 \) \(
 \) \(
 \) \(
 \) \(
 \) \(
 \) \(
 \) \(
 \) \(
 \) \(
 \) \(
 \) \(
 \) \(
 \) \(
 \) \(
 \) \(
 \) \(
 \) \(
 \) \(
 \) \(
 \) \(
 \) \(
 \) \(
 \) \(
 \) \(
 \) \(
 \) \(
 \) \(
 \) \(
 \) \(
 \) \(
 \) \(
 \) \(
 \) \(
 \) \(
 \) \(
 \) \(
 \) \(
 \) \(
 \) \(
 \) \(
 \) \(
 \) \(
 \) \(
 \) \(
 \) \(
 \) \(
 \) \(
 \) \(
 \) \(
 \) \(
 \) \(
 \) \(
 \) \(
 \) \(
 \) \(
 \) \(
 \) \(
 \) \(
 \) \(
 \) \(
 \) \(
 \) \(
 \) \(
 \) \(
 \) \(
 \) \(
 \) \(
 \) \(
 \) \(
 \) \(
 \) \(
 \) \(
 \) \(
 \) \(
 \) \(
 \) \(
 \) \(
 \) \(
 \) \(
 \) \(
 \) \(
 \) \(
 \) \(
 \) \(
 \) \(
 \) \(
 \) \(
 \) \(
 \) \(
 \) \(
 \) \(
 \) \(
 \) \(
 \) \(
 \) \(
 \) \(
 \) \(
 \) \(
 \) \(
 \) \(
 \) \(
 \) \(
 \) \(
 \) \(
 \) \(
 \) \(
 \) \(
 \) \(
 \) \(
 \) \(
 \) \(
 \) \(
 \) \(
 \) \(
 \) \(
 \) \(
 \) \(
 \) \(
 \) \(
 \) \(
 \) \(
 \) \(
 \) \(
 \) \(
 \) \(
 \) \(
 \) \(
 \) \(
 \) \(
 \) \(
 \) \(
 \) \(
 \) \(
 \) \(
 \) \(
 \) \(
 \) \(
 \) \(

CVCA recommends fish oil supplements (omega-3 fatty acids) in many dogs with cardiac disease. Her dose should
 be approximately EPA 1220 mg and DHA 760 mg total per day. Please start at 1/2 the dose for one week, then
 increase to the full dose if tolerating well thereafter. Please avoid Cod liver oil and flax seed as well as products with Vit
 A and/or D.

For more information about fish oils, please visit -- <a href="http://vet tufts edu/heartsmart/diet/important-nutrients-for-pets-with-heart-disease/">http://vet tufts edu/heartsmart/diet/important-nutrients-for-pets-with-heart-disease/</a>

In addition to the supplements approved by Tuft's Veterinary Nutrition Service, other reputable brands include Welactin and Nordic Naturals.
 (b) (6) may have additional brand recommendations.

#### **Activity Recommendations**

⟨ Keep (b) (6) very quiet for the next 3-4 days with only brief leash walks to eliminate.

(Once her coughing has resolved, (b) (6) may gradually resume activity as she wants and is able to do. Please allow (b) (6) to take more breaks and rest during activity.

Please try avoid burst type activity, as this increases the arrhythmia risk and avoid exercise in the hot/humid weather.

\[
 \text{Please try to warm } \begin{align\*} \begin{align\*

#### At Home Monitoring:

\(\lambda\) Monitor for signs of cough, respiratory difficulty, exercise intolerance, abdominal swelling, weakness, lethargy, etc. If you note any of these symptoms, please notify CVCA or (b) (6) as these symptoms may indicate recurrent congestive heart failure. If you note an increase in cough, respiratory rate or effort, please feel free to give an additional dose of Lasix/Furosemide, while contacting CVCA.

 $\langle$  In order to monitor for the development of early congestive heart failure in the out-patient setting, we recommend monitoring your pet's resting respiratory rate several times a week. Normal resting respiratory rates should be less than 30 breaths per minute. Consider using a respiratory rate monitoring application to track(b) (6) respiratory rate - Cardalis or BI Pharma have reliable phone applications. Please contact us if you note a persitent or progressive increase.

In addition, (b) (6) is sadly at increased risk for sudden cardiac death due to her cardiac disease. Dobermans are particularly at risk for development of severe, sudden malignant arrhythmias that sadly may result in sudden death. However, we hope to minimize these risks with our treatment plan.

FDA-CVM-FOIA-2019-1704-000852
Information for (b) (6) CVCA (b) (6): 03/28/2018

#### Future Anesthesia/Fluid Recommendations

- Avoid intravenous or subcutaneous fluid therapy in the future, if possible. If fluid therapy is indicated, please contact CVCA.
- (b) (6) should not receive corticosteroids (prednisone) in the future please contact CVCA for recommendations, if corticosteroids are indicated.
- Avoid elective anesthesia, as(b) (6) is at high risk for complications due to the degree of cardiac disease. If anesthesia is necessary in the tuture, please contact CVCA for recommendations for monitoring and anesthetics.

#### Reevaluation

- Please recheck with (b) (6) in the next day or two to obtain taurine levels. Please forward these results when available.
- Please recheck with with electrolytes and as recommended by (b) (6) in 2 weeks for a follow up examination and blood chemistry profile (b) (6). Please forward these results when available.
- Please recheck with (b) (6) every 4-6 months for a follow up examination and blood chemistry profile with electrolytes and as recommended by (b) (6). Please forward these results when available.
- Please recheck with CVCA in 5 months for a follow up consultation/examination, blood pressure, and echocardiogram. Please contact us or schedule an earlier appointment i<sup>(b)</sup> (a) has any problems or symptoms indicative of worsening heart disease or if recommended by (b) (6).

#### Visit Summary

Heart Rate: 132 bpm BP: 100mmHg (based on MR gradient)

#### History:

(b) (6) developed a cough last Wednesday (10/25/17). Radiographs and blood work were performed by

The lab work (which is unavailable for review) reportedly showed an elevated ALP 440 and GGT 30 and mild lymphopenia. Thoracic radiographs were performed which revealed cardiomegaly. (b) (6) was treated with hydroxyzine 50mg BID, doxycycline 200mg AM and 100mg PM, and hydrocodone 5mg q8-12h. All medications were stopped on Monday as her cough had worsened and she was presented to the (b) (6) for a cardiac evaluation as her coughing had worsened and she had brought up a small volume of pink-tinged toam after a coughing fit. During this time there has been no evidence of lethargy and she continues to eat and drink normally at home.

PPHx: None Meds: None

Other: UTD on vaccinations, On HW preventative

Diet: Zignature (Kangaroo)

#### Physical Exam Findings

BAR, sweet but nervous

OP/EENT: Pink, moist mucous membranes, CRT <2s, mild periodontal disease, LS OU, clear AU, No nasal or ocular discharge, no cough on tracheal palpation

PLN: WNL

H/L: Grade 2/6 left apical protosystolic heart murmur, regular rhythm, strong synchronous femoral pulses, RR: 36 breaths/min, questionable mild increase in bronchovesicular sounds bilaterally, no crackles or wheezes ausculted, eupneic

Abd: Soft non-painful abdominal palpation, no palpable masses or fluid wave

MS/Neuro: BCS 5/9, Amb x 4, Mentally alert and appropriate

Integ: Normal turgor, subcutaneous mass left ventrum

#### Other Diagnostics:

10/27/17 pDVM CXR: Generalized cardiomegaly characterized by widening of the cardiac silhouette and loss of the caudal cardiac waist consistent with left atrial enlargement. Slight left auricular bulge. Increased sternal contact and rounding of the right heart on the VD radiograph. Dorsal deviation of the trachea. Prominent pulmonary vasculature with a questionable mild increase in interstitial opacity in the caudodorsal lung fields which may suggest early congestive heart failure/pulmonary edema.

#### **Echocardiographic Findings**

Severe left ventricular eccentric hypertrophy with apical rounding and increased spherocity, mild-moderate centrally FDA-CVM-FOIA-2019-1704-000853

Information for (b) (6) CVCA (b) (6): 03/28/2018

located mitral regurgitant jet, moderate-severe secondary left atrial dilation on 2D imaging and moderately-severely increased LA:Ao ratio on M-mode imaging, mild eccentric low velocity tricuspid regurgitation with mildly elevated estimated right ventricular pressures consistent with mild pulmonary hypertension, mild right ventricular and right atrial dilation, normal left and right ventricular outflow velocities, moderately to severely depressed indices of systolic function (FS% and EF% by modified Simpson's - LVDI 144ml/m^2, LVSI 90ml/m^2), increased EPSS, elevated transmitral inflow velocities and E:A wave ratio on spectral Doppler tracings, normal TDI E':A' ratio of the lateral mitral annulus, no masses, effusions or heartworms observed.

ECG during echocardiogram: Normal sinus rhythm. No ventricular ectopy noted.

#### Comments

Dear (b) (6),

Thank you for sending (b) (6) to see us with (b) (6) today. Sadly, (b) (6) has dilated cardiomyopathy with moderate to severe systolic dysfunction and moderate to severe left atrial dilation. This places her at a high risk of developing congestive heart failure and with the progression in her cough I am concerned that we may be dealing with congestive heart failure at this time. We have begun therapy to control congestive heart failure, support cardiac function, slow down the progression of the heart disease and improve survival. We are now seeing more dogs on specialized diets that are developing taurine deficiency and we have discussed submission of taurine levels to evaluate whether this may be a contributing factor to (b) (6) condition. (b) (7)(A) is interested in pursuing this test at your clinic, taurine levels should be drawn and placed in a heparinized tube (green top) and should be frozen and submitted to (b) (6) (who sends it to UC Davis). It will be interesting to see if this is a contributing factor to (b) (6) condition.

We will continue to closely monitor (b) (6) heart disease via serial echocardiography and institute further therapy when progression is noted. While on this course of medication, it is important to monitor the chemistry profiles and blood pressures. Dogs with dilated cardiomyopathy are at a higher risk of developing ventricular arrhythmias. None were noted today; however, it will be important to monitor for arrhythmias periodically in the future. Unfortunately, the prognosis is guarded after the onset of congestive heart failure, and we discussed with the (b) (6) family that the average survival is  $\sim$  6-12 months. Survival time is highly individually variable depending on response to therapy.

We appreciate your continued referrals and the trust you place in CVCA to co-manage your cardiac patients. We look forward to working with you on this case and others. In an effort to continue to improve CVCA's service to both you and your clients, please visit our website at www.cvcavets.com and complete our online referring veterinarian survey.

Sincerely,

(b) (6) - Cardiology

FDA-CVM-FOIA-2019-1704-000854 CVCA (b) (6): 03/28/2018



Case Summary:

(b) (6) a 13 Yrs. 0 Mos. old, spayed female, Labrador Retriever presented on Tuesday, (b) (6) to the (b) (6) for a coughing.

History: (b) (6) started coughing last Wednesday. She was brought to a primary veterinarian. Radiographs and blood work were performed. Radiographs revealed suspected cardiomegaly. Blood work showed mild ALP and GGT elevations. Prescribed hydroxyzine, doxycycline, and hydrocodone, which was stopped on Monday because her coughing got worse with those medications. The owner made an appointment with a CVCA on Friday(11-1-2017). However her cough got worse with pink tinged foam so (b) (6) was brought to (b) (6) for a cardiology consultation.

(b) (6) has been a healthy dog with no current medications. She is up to date on vaccination and heartworm preventative.

CBC (10-27-2017) WNL Chem (10-27-2017) ALP 440, GGT 30, other values were WNL OVA & Parasites (7-17-2017) Negative

Physical Exam:

(b) (6) 1:47 PM Vital Sign Weight 30.5 kilograms Temp 100.5 100 Resp Muc\_Me Pink/Healthy mb CRT Mentation QAR 0 - No visible Pain Pain Scale

BCS: 5/9

EENT: MM- pink. mild calculus and gingivitis, CRT <2 sec. Oral exam- no significant findings (NSF), Lenticular sclerosis on OU, throat -NSF.

Hydration appears: within normal limits (WNL)

Peripheral lymph nodes: Palpate WNL

Airway: RR= 30 BPM, no upper respiratory noise, airway not compromised,

Respiration: RR= 24 RPM, Eupneic with no crackles or wheezes. Bilateral breath sounds ausculted, normal bronchovesicular sounds.

 $\underline{\text{Cardiovascular}}$ : HR = 100 BPM, Heart auscults with NSF. No murmurs noted. Femoral pulses are adequate and synchronous.

<u>Abdomen</u>: Mildly tensed cranial abdomen on palpation, no organomegaly was noticed, <u>Neurologic</u>: Alert and responsive. Ambulatory with no CP deficits noted. Full neurologic examination was not performed. Integument: Hair coat has NSF. A 3cm x 3 cm soft subcutaneous mass was palpated on left caudal abdomen.

Musculoskeletal: Musculature is WNL.No obvious lameness or gait disturbance.

Urogenital: WNL

Rectal: Normal stool was palpated on rectal examination.

#### **Initial Diagnostics:**

Echocardiogram

#### Differential Diagnosis:

Coughs -R/O heart vs lung

#### Client Communication:

Plan:

Please call if you have any questions or concerns.

Thank you,

(b) (6) DVM

(b) (6) DVM

10/31/2017 Initial (b) (6)

(b) (6)<sub>DVM</sub>, (b) (6)

(b) (6) Account: 21467

(b)(6)Species: CANINE

LABRADOR\_RETRIE 111 FS

Requisition #: Accession #: Order recv'd: Ordered by: Reported:

Owner: Patient:

Breed:

Gender:

(b) (6) (b) (6) 07/11/2017 07/11/2017

OVA AND PARASITES 3 OR MORE

**OVA & PARASITES** 

NO OVA OR PARASITES SEEN

In cases of acute or chronic diarrhea in addition to a fecal floatation and antigen testing for ova and parasites consider testing for viral, bacterial and protozoal infectious agents using RealPCR (canine diarrhea panel: test code 2625; feline diarrhea panel: test code 2627).

(b)(6)07/11/2017

FINAL REPORT

PAGE 1 OF 1

| (b) (6)            | Name: Species: Breed: Color: DOB: SEX: (b) (6) Carine Lab Ret BIK (b) (6)  |
|--------------------|--|
| Date: 10 23 17     | 42.0 Jos. Tarab 3TF 3 y das # 302/(b) (6)  |
|                    | Rabics Vaccine Rical III Region  |
|                    | Boothier State of the State of  |
|                    | the fear recording the last north  |
|                    | Dish Hard Low (guilt monthly)  |
|                    | NC 34-604 (S. T.)  |
| 11/16/17           | 42.0/65. Duranus DAZP/L WHTO (b) (6)   |
| R. Part<br>mm. P/1 | Central Distance of Contract C |
|                    | COAN-16/RIP-LICTLEOM  Discription of the control of |
|                    | (b) (6)  |
|                    |  |
|                    | FDA CVM-FOIA-2019-1704-000858  |
|                    |  |

(b)(6)

|               | <b>\$</b> 1 |                        | (0) (0   |               |                  |  |
|---------------|-------------|------------------------|--|---------------|------------------|--|
| (h) (6)       | Name:       | Species:               | Breed:   | Color:        | DOB:             | SEX:                                     |
| (0) (0)       | (b) (6)     | Canine                 | Lab Reto   | Yellow        | (b) (6)          | 6) F/3)                                  |
| Date: 7/10/17 | 72 16S      | Inrab:                 | STF 3WIT   | 20#15801      | (0) (0)          |  |
|               | STAPHU      | Delym                  | e Exeme  | Dance         | € ®              | Minu<br>Rabies Vaccine                   |
|               | Fecalto     | (b) $(6)$              | DNPS   |               | 18331<br>12APR18 | Rabies Vaccine<br>Georgia<br>Introb@5 TF |
|               | DWO         | none                   | occassis   | nally         |                  | MERIAL                                   |
|               | consus      | · Sever                | al 500 >   | 2000          | - vac            | >  |
| -             | 00000       | es not                 | ed per   | 5.            | 070              |  |
| -             | PE PA       | S. HU                  | 72- NO   | audi          | ple              | Tool                                     |
|               | an ten      | -Darie                 | XV C. C.O.   | 200           | Lect             | tio _                                    |
|               | @A 0.0      | il o. M                | un tale  | In C          | Sell             | (en)                                     |
|               | 80 ma       | she s.                 | - 00000  | to lid        | Dimas            | 2010                                     |
|               | P. Due      | Idiali7/               | unes   | HI vae        | C14(1            | (6)                                      |
|               |             | 1, 1,                  | 1. 1.  | 1.0           |                  | / / /                                    |
|               |             | 21.                    |  | #3055         | 3/22650          | 2262 (p) (d                              |
| -1-1-         | · · ·       | 1. 1: <del>1/</del> 1/ | 1 / - 1/1  | (), >0        | ,                |  |
| 7/12/14       | Diep: Ho    | Wantix-4/              | Boon Lepk  | (#1) + ) tise | doses            |  |
|               | Tie         | WI I GWOLE             | Down left  | #305994       |                  | (b) (6                                   |
|               |             |                        |  | 200799        | C/0(c - c        | mu -                                     |
| 10/23/17      | Diso; Ad    | wanter 11              | Navy (253  | 16) 60K       | (H)              |  |
| 4             | X16 to 51   | have w/B               | och 0  | To ope        | # 321            | 7.80                                     |
|               |             |                        | 9  |               |                  | 55                                       |
| 10/27/17      | -105.5 lbs  |                        | 2h = X3-   | Ad notla      | thas?            | c  |
| ( ) O 0       | ed D        |                        | one orse whe   | ~ layer       | variot !         | 2 1                                      |
| 1100.7°       | PE, BAK     |                        | ous upomas   | 1 1           | mal n            | nasses.                                  |
|               | my pink     | eurydro                | The second secon | 1 tasta       | C. 1             | 200                                      |
|               | murmu       | Da a 50                | highline   | a no al       | n lu             | NO.                                      |
|               | Simunda. T  | Sve a Shire            | 10 VO ALL  | - Callan      | +horo            | Heaning                                  |
|               | expand f    | ullypor                | Walles Inc   | HOLBON        | 016              | MO                                       |
|               | Visable     | abd ro                 | moonen   | * 40 BY       | readly           | ing                                      |
|               | P. GARPL.   | ALP 440,               | rest 30, 4   | mous very     | 16, No           | Frest                                    |
|               | p. Lat +    | horax xera             | y heart  | appears       | st las           | 001                                      |
|               |             |                        | ,  | V 0           |                  | 0  |

(b) (6)

(b) (6)

| v          | Control Control Control Control  |               | (0) (0      |             |                |
|------------|--|---------------|-------------|-------------|----------------|
| (h) (6)    | Name:  | Species:      | Breed:      | Color:      | DOB: SEX:      |
| (0) (0)    | (b)(6)   | Carine        | Lab Ret     | Yellow      | (b) (6) F(5)   |
| Date 27 17 | Some Fa  | pacity        | 1 cdidor    | sal lun     | Selda-         |
| CONT!      | Trachea i  |               | 213         |             | )              |
|            | VD ahovax  | way: F        | Side of her |             | rded,          |
|            | una patt   | cesu 1855 AVI | murentan-   | HUS VEN-    |                |
|            | Review   |               |             | Chan        | chitistuy      |
|            | FUDY OSIS  | , ,           | cardia      | e, oper     |                |
|            | DISCR  | - 11          | art look    |             | SCHWDZ         |
|            | (0 test  | >MOS ago &    | on Hux),    | DCM (hear   | Enot addord),  |
|            | pericard   | ratessus      | con (heast  | t not all   | boadjetc       |
|            | Lecan  |               | estuts,     | consido     | C-120          |
| 131.88     | farall   | ergic lon     |             | Sput 18     |                |
|            | cardia   | e worke       | is of se    | TIMP        | of chiai       |
| X :        | Doc de   | for tro       | chia        | l count     | 1 Collect      |
|            | 02.00  | 30Y TV 0      | a da        | Z CUB (XCM) | (b)(6)         |
|            | 60108  | = = =         | se GHP      | Linul       |                |
|            | Not like   | eluaco        |             | asthus to   |                |
|            | A CONTRACTOR OF THE PROPERTY OF THE PARTY OF | edo bel       |             | ***         | 5d W           |
| 6          | upda   |               |             |             |                |
|            | B150: HU   | doxurun       | 50 mg #     | 20, 1PC     | Baron          |
|            | Hy   | anocodoni.    | one # 20    | 18008-12    | IN PONTHICKMAN |
|            | Dok  | ycycline 18   | DWO# 40     | 280am, 1800 | (b) (6)        |
|            |  | •             | 0 '         | 1           | 190            |
|            | 17   | ***           | 191         | #           | 321899         |
|            | <del> </del>   |               |             | 70 (2)      |                |
|            |  |               |             |             |                |
|            |  |               | Sept. Me    |             |                |
|            |  |               |             |             |                |
|            | -  |               |             |             |                |
|            |  |               |             | 8:          |                |
|            |  |               |             |             |                |
|            |  |               |             |             |                |
|            |  |               |             |             |                |

10/30/2017 18:17 (b) (6) Client: (b) (6)

Patient Name: (b) (o)

Species: Canine Breed: Labrador Retriever Gender: Female/Spayed Weight: 72.00 lbs

Age: 11 Years

Doctor: (b) (6) DVM

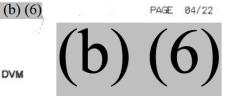

| Test  | Results  | Reference Interval   | LOW | NORMAL | HIGH |  |
|---|--|--|-----|--------|------|--|
| Catalyst Dx   | (October 27, 201   | 7 10:05 AM)  |     |        |      |  |
| GATAITYST DX GLU CREA BUN BUN/CREA PHOS CA TP ALB GLOB                    | 93 mg/dL<br>1.1 mg/dL<br>21 mg/dL<br>19<br>4.1 mg/dL<br>10.5 mg/dL<br>7.2 g/dL<br>3.4 g/dL   | 70 - 143<br>0.5 - 1.8<br>7 - 27<br>2.5 - 6.8<br>7.9 - 12.0<br>5.2 - 8.2<br>2.2 - 3.9   |     |        |      |  |
| ALB/GLOB<br>ALT<br>ALKP<br>GGT<br>TBIL<br>CHOL<br>AMYL<br>LIPA<br>Na<br>K | 3.8 g/dL<br>0.9<br>61 U/L<br>440 U/L<br>30 U/L<br>< 0.1 mg/dL<br>210 mg/dL<br>726 U/L<br>856 U/L<br>153 mmol/L<br>5,3 mmol/L<br>29 | 2.5 - 4.5<br>10 - 125<br>23 - 212 HIGH<br>0- 11 HIGH<br>0.0 - 0.9<br>110 - 320<br>500 - 1500<br>200 - 1800<br>144 - 160<br>3.5 - 5.8 |     |        |      |  |
| Na/K<br>Cl<br>Osm Calc  | 29<br>117 mmol/L<br>307 mmol/kg  | 109 - 122  |     |        |      |  |

Printed: October 27, 2017 10:05 AM

Page 2 of 2

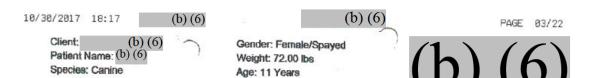

(b) (6) DVM

Doctor:

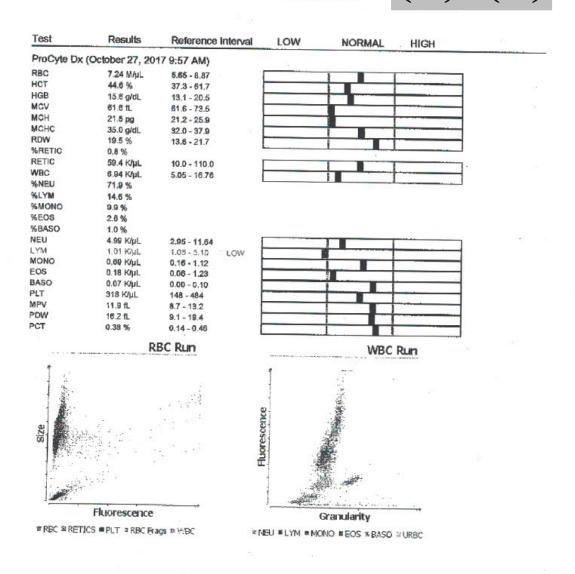

Printed: October 27, 2017 10:05 AM

Breed: Labrador Retriever

Page 1 of 2

|  | (b   | ) (6)   | (b) (  | 6)  |  | (b) (6)  |
|--|--|---|--|---|--|--|
| (b) (6)  PET OWNER: (b) (6)  SPECIES: CANSINE BREED: LABRADOR RE GENDER: FEMALE SPAYE AGE: 12Y   |  | ACCOUR<br>ORDERE  |  | (b) (6)   | DATE O   | (b) (6) stricn ±: 33171286-C stricn : 02/14/2018 streceipt: 02/14/2018 streceipt: 03/14/2018 |
| (b) (6) 865 SEN  | IOR SCREEN   | N   |  |   |  |  |
| HEMATOLOGY TEST RBC Hematocht Hemoglobin MCV L MCH MCHC % Reticulocyte Reticulocyte WBC % Neutrophil % Lymphocyte % Eosinophil Neutrophil L Lymphocyte Monocyte Eosinophil Basophil Platelet Platelet Comments Remarks  CHEMISTRY TEST Gjucose IDEXX SDMA ° Creatinine | RESULT 7.00 [3 43.3 [.] 44.2 [.] 62 [.] 20.3 [.] 32.8 [.] 0.3 21 [.] 7.3 [.] 76.1 14.3 7.0 2.5 0.0 5555 [.] 1044 [.] 511 [.] 190 [.] 0 [.] PLATELETS ON THE BLO SLIDE REV MICROSCO NO PARAS  RESULT 85 9 1.0 | (38.3 - (13.4 - (13.4 - (13.4 - (13.4 - (13.4 - (13.4 - (13.6 | 8.79) Mail. 55.5) % 20.7) g/dl. 6) fl. 28.1) pg 38.2) g/dl. 10) K/uL 11.6) K/uL 17.6) K/uL 1480) /ul. 1480) /ul. 1480) /ul. 6ED  RANGE 114) mg/dl. 4) ug/dl. 1.5) mg/dl. | J.,,  | 23<br>20<br>5.8<br>3.4<br>3.4<br>1.0<br>105<br>26<br><b>2243</b><br>117<br>0.1 | 'E<br>'E<br>'E<br>'E   |
| BUN BUN: Creatinine Ratio Phosphorus Calcium Sodium Potassium L Na:K Ratio   | 17<br>17.0<br>3.7<br>10.8<br>147<br>5.4  | (8.4 -  | - 8.1) mg/dL<br>- 11,8) mg/dL<br>- 152)<br>- 5.4) mmel/L   | White Blood Calls Red Blood Cells Bacteria Epithelial Cells Mucus Caste | 0-2<br>NONE<br>NONE SE<br>RARE (0-<br>NONE SE                                  | .1)<br>EEN   |

Get deeper insights: For complete access to this patient's diagnostic results, including historic values and images, login to www. Final report generated March 14, 2018

PAGE 1 of 2

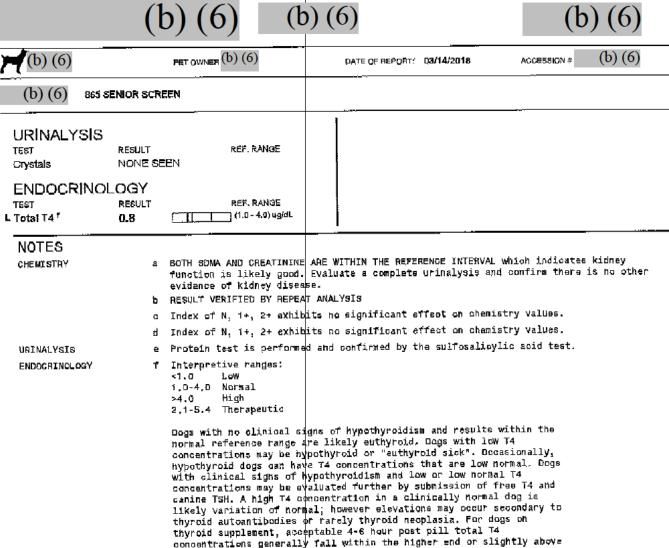

concentrations generally fall within the higher and or slightly above the reference range.

(b) (6)

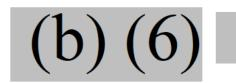

Account: 21467

Owner: Patient: Species: (b)(6)

CANINE

Breed:

LABRADOR\_RETRIE

Age: Gender:

11Y FS

Requisition #: Accession #: Order recy'd: Ordered by: Reported:

(b)(6)(b) (6) 11/03/2017 (b) (7)(A)

11/10/2017

| TAURINE (WHOLE BLOOD)      |              |                |   |  |
|----------------------------|--------------|----------------|---|--|
| Test                       |              | Result         |   |  |
| TAURINE                    | 168          | (200 - 350)    | L |  |
| Testing performed at Unive | rsity of Cal | ifornia, Davis | V |  |
|                            |              |                |   |  |

(b)(6)11/10/2017

FINAL REPORT

PAGE 1 OF 1

From: <u>Jones, Jennifer L</u>

To: "CVCA - Cardiac Care for Pets" (b) (6)

**Subject:** RE: FDA Case investigation for (b) (6) (EON-350158)

**Date:** Friday, March 30, 2018 8:28:00 AM

Attachments: <u>image001.png</u>

image004.png image002.png

Thank you for sending the records and reporting the case, (b) (6).

I hope you have a nice holiday and weekend,

Jennifer

Jennifer Jones, DVM

Veterinary Medical Officer

Tel: 240-402-5421



From: CVCA - Cardiac Care for Pets (b) (6) [mailto @cvcavets.com]

Sent: Wednesday, March 28, 2018 6:27 PM

**To:** Jones, Jennifer L < Jennifer. Jones@fda.hhs.gov>

**Subject:** Re: FDA Case investigation for (b) (6) (EON-350158)

Attached is entire medical records for (b) (6)...Please let us know if you need anything else-

Thank-

Dear Dr. Jones.

Thank you for following up on our patient, (b) (6). We will be sending you our complete records for (b) (6) including the primary veterinarian history that we have and the history from her previous emergency room visit. Unfortunately, the diagnosis was made in October and the client has disposed of the diet. We will certainly keep this in mind for future patients with dilated cardiomyopathy which could potentially be diet-related and have those owners keep a sample and record the lot number for future testing/tracking. Thank you again for looking into this issue for our patients.

Sincerely,

(b) (6) - Cardiology

On Wed, Mar 28, 2018 at 2:40 PM, Jones, Jennifer L < <u>Jennifer.Jones@fda.hhs.gov</u>> wrote:

Good afternoon (b) (6),

Thank you for submitting your consumer complaint to FDA. I'm sorry to hear about (b) (6) illness.

As part of our investigation, we'd like to request:

#### • Full Medical Records

- Please email (preferred) or fax (301-210-4685) a copy of (b) (6) entire medical history (not just this event).
- Do you have records from her referring veterinarian?

#### • Potentially Test Remaining OPEN product

- Do you have any remaining product left?
- Is there a lot number or best by date for the leftover food?
- Hold any remaining UNOPENED product for potential collection.

I attached a copy of our Vet-LIRN network procedures. The procedures describe how Vet-LIRN operates and how veterinarians help with our case investigations.

### Please respond to this email so that we can initiate our investigation.

Thank you kindly,

Dr. Jones

#### Jennifer L. A. Jones, DVM

Veterinary Medical Officer

U.S. Food & Drug Administration

Center for Veterinary Medicine

Office of Research

Veterinary Laboratory Investigation and Response Network (Vet-LIRN)

8401 Muirkirk Road, G704

Laurel, Maryland 20708

new tel: 240-402-5421

fax: 301-210-4685

e-mail: jennifer.jones@fda.hhs.gov

Web: http://www.fda.gov/AnimalVeterinary/ScienceResearch/ucm247334.htm



\_\_

#### **CVCA - Cardiac Care for Pets**

omo: (b) (6)

Phone: (b) (6)

Fax: (b) (6)

Email: (b) (6) @cvcavets.com
Visit our website at: www.cvcavets.com

"Like" us on Facebook at: <a href="https://www.facebook.com/CVCAVETS">www.facebook.com/CVCAVETS</a>
"Follow" us on Instagram at: <a href="https://www.instagram.com/CVCAVETS">www.instagram.com/CVCAVETS</a>

We want to hear from you! Access our online survey by clicking here.

If there is anything that we can do to improve our service for you, please do not hesitate to contact us directly. We would greatly appreciate your feedback and invite you to fill out a survey based on your experience with CVCA.

#### Share your photos with us!

If you have a photo that you would like to share, we would love to post it on our Facebook page. Like us on <u>Facebook</u> and post to our wall or you can email the image with a fun fact to <u>cycainfo@cycavets.com</u> and we will forward it to our Facebook administrator.

Please note -- Images are usually posted within 1 month of submission.

\_\_

#### **CVCA - Cardiac Care for Pets**

(b) (6)

Phone: (b) (6) Fax: (b) (6)

Email ©cvcavets.com
Visit our website at: www.cvcavets.com

"Like" us on Facebook at: <a href="https://www.facebook.com/CVCAVETS">www.facebook.com/CVCAVETS</a>
"Follow" us on Instagram at: <a href="https://www.instagram.com/CVCAVETS">www.instagram.com/CVCAVETS</a>

#### We want to hear from you! Access our online survey by clicking here.

If there is anything that we can do to improve our service for you, please do not hesitate to contact us directly. We would greatly appreciate your feedback and invite you to fill out a survey based on your experience with CVCA.

#### Share your photos with us!

If you have a photo that you would like to share, we would love to post it on our Facebook page. Like us on <u>Facebook</u> and post to our wall or you can email the image with a fun fact to <u>cvcainfo@cvcavets.com</u> and we will forward it to our Facebook administrator.

Please note -- Images are usually posted within 1 month of submission.

 From:
 Freeman, Lisa

 To:
 Jones, Jennifer L

 Subject:
 RE: reported cases

Date: Thursday, November 08, 2018 6:25:48 AM

Attachments: image001.png

image004.png image005.jpg

Hi Jen

You should have (b) (6) now – I submitted him on 10/25/18 (report 246795).

I have about 8 more to report that I've gotten behind on – I'll catch up on those this weekend.

(b) (4), (b) (5)

(b) (4), (b) (5) We've been hearing a lot of confusion and misinformation so hopefully this will remind people that it's not just taurine deficiency and it's not just grain-free diets. And that people should be reporting cases to you to help get this figured out quickly. So, you may start to get more cases reported.

Also, I was talking to Darcy yesterday and we were wondering if it would be worth another call to catch up.

Thanks!

Lisa

Lisa M. Freeman, DVM, PhD, DACVN
Board Certified Veterinary Nutritionist<sup>TM</sup>
Professor
Cummings School of Veterinary Medicine
Friedman School of Nutrition Science and Policy
Tufts Clinical and Translational Science Institute
Tufts University
www.petfoodology.org

From: Jones, Jennifer L < Jennifer. Jones@fda.hhs.gov>
Sent: Wednesday, November 07, 2018 10:11 AM
To: Freeman, Lisa < lisa.freeman@tufts.edu>

**Subject:** RE: reported cases

Hi Lisa,

We have all of the cases you listed below except (b) (6). It's fine to send me the additional records for the cases

Thank you for your tireless efforts at getting us the information.

It's greatly appreciated!!

Jen

Jennifer Jones, DVM Veterinary Medical Officer

| ? | ? |
|---|---|
|   |   |

From: Freeman, Lisa < <u>Lisa.Freeman@tufts.edu</u>>
Sent: Monday, October 01, 2018 3:51 PM

To: Jones, Jennifer L < <a href="mailto:Jennifer.Jones@fda.hhs.gov">Jennifer.Jones@fda.hhs.gov</a>

Subject: reported cases

#### Hi Jen

I was looking through which cases I've submitted (have a bunch more to add) and saw that 3 were in a separate account and there a few that are not showing up as having been reported.

| Could you check to see that these 3 are listed as having been reported? |
|---|
| cid:image006.jpg@01D47682.1955DAB0                                      |
|   |
|   |
|   |
|   |
|   |
|   |
|   |
|   |
|   |
|   |
|   |
|   |
|   |
|   |
|   |
|   |
|   |
|   |
|   |
|   |
|   |
|   |
|   |
|   |
|   |

- 2. Also, I have a 3 others that are not listed in my account but I'm pretty sure I reported. If not, I'll get them submitted:
  - (b) (6)
  - (b) (6)
  - (b) (6)

3. I keep sending you the extra medical records that won't fit in the reporting portal. Is there someone else I should send these to so I don't keep clogging your inbox?

Many thanks Lisa

Lisa M. Freeman, DVM, PhD, DACVN
Board Certified Veterinary Nutritionist<sup>TM</sup>
Professor
Cummings School of Veterinary Medicine
Friedman School of Nutrition Science and Policy
Tufts Clinical and Translational Science Institute
Tufts University
www.petfoodology.org

From:

Palmer, Lee Anne; Rotstein, David; Palmer, Lee Anne; Queen, Jackie L Ceric, Olgica; Nemser, Sarah; "Reimschuessel, Renate (Renate, Reimsch

Ceric, Olgica; Nemser, Sarah; "Reimschuessel, Renate (Renate, Reimschuessel@f RE: Zignature Kangaroo Formula: 800.261- EON-351031(b) (6) -owner (b) (6)-vet Subject:

Wednesday, May 09, 2018 6:53:00 AM

EON-351031: (b) (6) MRx.pdf image001.png image005.png

This was the product with low Taurine we recently tested (per feline AAECO minimum Tau).

Golden Retriever with low blood taurine and a persistent history of arytenoid dysfunction, possible doxy +/- prednisone responsive infectious (Bartonella?) arytenoid granulomas? Since 9 months old

#### MRx summary:

Presenting complaint 2/23/2018: CHF possible, consult; tachycardia, last 3 days dyspneic, no cough, poor appetite for 2 days, usually ravenous, decreased energy level, on pred (5 mg EOD) over a year, tried soloxine but discontinued because it wasn't helping; long history of a panting and swallowing disorder  $\Rightarrow$  diagnosed w/ DCM & L-CHF, tentative pulmonary edema  $\rightarrow$  start furosemide, pimobendan, and Taurine  $\rightarrow$  2/27 breathing better, eating ok, increased prednisone for gagging  $\rightarrow$  3/1 Tau low, dog still on Zignature Kangaroo diet  $\Rightarrow$  vet said legumes in the diet likely prevent Met & Cys absorption  $\Rightarrow$  switched to Royal Canin Kangaroo & Oat; the dog was on Zignature Kangaroo last 2-3 years, eats milkbones and baked dog treats from a bakery; before the Zignature, he ate Acana Ranch Lamb, Natural Balanace Bison & SP, Natural Balance Fish & SP, Zignature Trout & Salmon → no supplements were taken before the DCM diagnosis → by 3/13 dog was eating Royal Canin Kangaroo → 3/22 restless at night but RR = 22, try melatonin

PE 2/23: 40 kg, HR 120, gallop, panting; at rest/lying down still tachypneic

Labs: 2/23 Whole Blood Tau: 119 (200-350)

2/23 Echocardiogram: dilated LV w/ poor systolic function, LA enlarged, mod MR & TR, dec aortic and pulmonic flow

Prior MHx: 5/2014 aerophagia since 9 months old, episodes of gagging/choking with neck extension; 11/2014 myasthenia gravis negative; 5/2015 cerenia helps, gagging episodes increasing in frequency, no megaesophagus, nodule on left vocal fold w/ assymetry of arytenoid function-granulomatous inflammation and treated with Doxycycline for possible Bartonella (never tested); 6/2015 stopped air issues; 9/2015 good for two months then flair up of signs, then gone again, retreat with doxy; 3/2017 T4 & TSH low with WBC/NP elevated, recheck difficulty swallowing and upper airway noise → trial soloxine

Jennifer Jones, DVM Veterinary Medical Officer Tel: 240-402-5421 ?

From: Jones, Jennifer L

Sent: Friday, April 13, 2018 6:39 AM

To: Palmer, Lee Anne <LeeAnne.Palmer@fda.hhs gov>

Cc: Rotstein, David <David.Rotstein@fda.hhs gov>; Carey, Lauren <Lauren.Carey@fda.hhs.gov>

Subject: RE: Zignature Kangaroo Formula: (b) (6) - EON-351031

Thanks, Lee Anne. No, I wasn't expecting it, but I can start with MRx!

Jennifer Jones, DVM Veterinary Medical Officer Tel: 240-402-5421



From: Palmer, Lee Anne

Sent: Thursday, April 12, 2018 1:39 PM To: Jones, Jennifer L < Jennifer Jones@fda.hhs gov>

Cc: Rotstein, David < David.Rotstein@fda.hhs.gov>; Carey, Lauren < Lauren.Carey@fda.hhs.gov>

Subject: FW: Zignature Kangaroo Formula (b) (6) - EON-351031

Hi Jen - were you expecting this one? Thx - LA

From: PFR Event [mailto:pfreventcreation@fda.hhs gov]

Sent: Thursday, April 12, 2018 1:36 PM

To: Cleary, Michael \* < Michael. Cleary@fda.hhs.gov>; HQ Pet Food Report Notification < HQPetFoodReportNotification@fda.hhs.gov>;

Subject: Zignature Kangaroo Formula: (b) (6) - EON-351031

A PFR Report has been received and PFR Event [EON-351031] has been created in the EON System

A "PDF" report by name "2045676-report pdf" is attached to this email notification for your reference

Below is the summary of the report:

EON Key: EON-351031 ICSR #: 2045676

EON Title: PFR Event created for Zignature Kangaroo Formula; 2045676

| AE Date        | 02/22/2018 | Number Fed/Exposed | 1      |
|----------------|------------|--------------------|--------|
| Best By Date   |            | Number Reacted     | 1      |
| Animal Species | Dog        | Outcome to Date    | Stable |

| Breed             | Retriever - Golden |  |
|-------------------|--------------------|--|
| Age               | 6 Years            |  |
| District Involved | PFR- (b) (6) DO    |  |

**Product information** 

**Individual Case Safety Report Number: 2045676** 

Product Group: Pet Food

Product Name: Zignature Kangaroo Formula

Description: Feb 23, 2018 Patient presented to the cardiology service at dilated cardiomyopathy and left side congestive heart failure Whole blood taurine level was 119 (ref 200-350, critical level <150) At the time, patient

consuming Zignature Kangaroo Formula and was advised to change

Submission Type: Initial

Report Type: Adverse Event (a symptom, reaction or disease associated with the product)

Outcome of reaction/event at the time of last observation: Stable

Number of Animals Treated With Product: 1 Number of Animals Reacted With Product: 1

| Product Name               | Lot Number or ID | Best By Date |
|----------------------------|------------------|--------------|
| Zignature Kangaroo Formula |                  |              |

Sender information



Owner information

To view this PFR Event, please click the link below: https://eon fda gov/eon

To view the PFR Event Report, please click the link below:

(b)(6)

This email and attached document are being provided to you in your capacity as a Commissioned Official with the U S Department of Health and Human Services as authorized by law You are being provided with this information pursuant to your signed Acceptance of Commission

This email message is intended for the exclusive use of the recipient(s) named above It may contain information that is protected, privileged, or confidential Any dissemination, distribution, or copying is strictly prohibited

The information is provided as part of the Federal-State Integration initiative As a Commissioned Official and state government official, you are reminded of your obligation to protect non-public information, including trade secret and confidential commercial information that you receive from the U S Food and Drug Administration from further disclosure The information in the report is intended for situational awareness and should not be shared or acted upon independently Any and all actions regarding this information should be coordinated through your local district FDA office

Failure to adhere to the above provisions could result in removal from the approved distribution list. If you think you received this email in error, please send an email to FDAReportableFoods@fda hhs gov immediately

Client: (b) (6)
Phone: (b) (6)
Address: (b) (6)

Patient: (b) (6)
Species: Canine
Age: 6 Yrs. 2 Mos.

Breed: Retriever, Golden Sex: Neutered Male

Color: Blonde

| Date Type   | Staff   | History   |
|-------------|---------|---|
|             |         |   |
| 4/12/2018 C | (b) (6) | MEDICAL COMMENTS ***ADDENDUM 4/20/2018 4/12/2018 13:26 FDA Safety Reporting Portal - Individual Case Safety Report Number (ICSR) 2045676 ADDENDUM on 4/20/2018 at 08:34:23 from (b) (6) permission signed and returned to (6) |
| 3/24/2018 P | (b) (6) | 1.00 [None] of Postage (UPS) -1 Lb (POSTA)  Rx #: 2863492    0 Of 0 Refills  ***SHIP ONLINE ORDERS UPS ONLY!!!***   |
| 3/24/2018 C | (b) (6) | PHARMACY NOTE<br>TTO. Meds have been refilled   |
| 3/24/2018 P | (b) (6) | 100.00 tablet of Lasix (Salix / Furosemide) 50mg Tablet (M569) Rx #: 2852561    1 Of 12 Refills Filled by: (b) (6) 1 1/2 TABLETS BY MOUTH TWO TIMES A DAY   |
| 3/22/2018 C | (b) (6) | COMMUNICATIONS WITH CLIENT 3/22/2018 13:03 dog is restless at night, making breathing sound, but sRR is consistently at 22 brpm, so i do not think do has pulmonary edema, will try melatonin, recheck in end of april        |
|             |         | Hey His Melatonin dose is 4 or 5 mg once to three times a day.  |
|             |         | Depending on size tablet you get, a 4 mg tablet or a 5 mg tablet, then start by giving 1 tablet once day, 30 minutes before bed   |
|             |         | (b) (6)   |

B:Billing, C:Med note, CB:Call back, CK:Check-in, CM:Communications, D:Diagnosis, DH:Declined to history, E:Examination, ES:Estimates, I:Departing instr, L:Lab result, M:Image cases, P:Prescription, PA:PVL Accepted, PB:problems, PP:PVL Performed, PR:PVL Recommended, R:Correspondence, T:Images, TC:Tentative medI note, V:Vital signs

(b) (6)

Page 1 of 30

Date: 4/20/2018 5:17 PM

Client: (b)(6)Phone: (b) (6) Address:

Patient: Species: Canine Age: 6 Yrs. 2 Mos.

Breed: Retriever, Golden Sex: Neutered Male

Color: Blonde

| Date Type   | Staff   | History   |
|-------------|---------|---|
| 3/13/2018 C | (b) (6) | COMMUNICATIONS WITH CLIENT 3/13/2018 10:36 SWO - Owner consented to reporting (b) (6) case to the FDA. He has been on the Zignature Kangaroo for the past 2-3 years. Treats include Milkbones and baked dog treats from pet bakery. Prior to the Zignature Kangaroo, he consumed the Acana Ranch Lamb, Natural Balance Sweet Potato and Bison, Natural Balance Sweet Potato and Fish, Zignature Trout & Salmon. He was receiving no supplements prior to his DCM diagnosis. Owner will forward me a copy of her mos recent Chewy.com receipt for the Zignature. She does not have the bag anymore. will email her for additional information. She is now feeding the Royal Canin Kangaroo and Oats. |
| 3/1/2018 D  | (b) (6) | Taurine Deficiency Final  |
| 3/1/2018 C  | (b) (6) | COMMUNICATIONS WITH DOCTOR 3/1/2018 13:22 i called vet, to let them know taurine is low, she is still on kangaroo diet from Zignature, rec to change diet. The legumes in diet are most likely preventing methionine and cystine absorption, should switch to Royal Canin kangaroo and oats, i originally Im and he called back. he said he would call owner  |
| 3/1/2018 C  | (b) (6) | COMMUNICATIONS WITH CLIENT 3/1/2018 13:20 i called client to let her know taurine is low, she is still on kangaroo diet from Zignature, rec she talk to her vet at last appt, and she did to day at a recheck, and told her to wait. The legumes in diet are most likely preventing methionine and cystine absorption, should switch to Royal Canin kangaroo and oats, I will call her vet.   |
| 2/27/2018 C | (b) (6) | COMMUNICATIONS WITH CLIENT 2/27/2018 11:03 i called owner, dog is breathing better, eating fine, getting sRR 18-26, did have throat issues, does gagging, pred helped, increased pred again, continue as planned, waiting on taurine level. if normla will start enalapril  |
| 2/24/2018 L | (b) (6) | Miscellaneous results from (b) (6)  |

Page 2 of 30 Date: 4/20/2018 5:17 (b)(6)PM

Client: (b) (6)

Phone: (b) (6)

Address: (b) (6)

Patient: (b) (6)
Species: Canine
Age: 6 Yrs. 2 Mos.

**Breed:** Retriever, Golden **Sex:** Neutered Male

Color: Blonde

| Date | Type | Staff | History |
|------|------|-------|---------|
|------|------|-------|---------|

| (East) Requisi | (b)(6) Profile: Taurine | Posted<br>RE: 16759 | Final<br>Taurine 119 |
|----------------|-------------------------|---------------------|----------------------|
| Normal Values  | • •                     |                     |                      |
|                | Normal Range            |                     | Critical             |
| Level          |                         |                     |                      |
| Cat Plasma     | 60-120                  |                     | Less than            |
| 40             |                         |                     |                      |
| Whole Blo      | od 300-600              |                     | Less than            |
| 200            |                         |                     |                      |
| Dog Plasma     | 60-120                  |                     | Less than            |
| 40             | 00 120                  |                     | 2000 011411          |
| Whole Blo      | od 200-350              |                     | Less than            |
| 150            | ==3 55                  |                     |                      |
| TEST PERFORMED | AT                      |                     | (b) (4)              |

2/23/2018 C (b) (6) PHARMACY NOTE

Called (b) (6), spoke to (b) (6) Ordered Pimobendan 10 mg tiny tablets - 1 tablet two times a day, #100, 8 refills

2/23/2018 D (b) (6) 2/23/2018 D (b) (6) 2/23/2018 D (b) (6) 2/23/2018 I (b) (6) Pulmonary Edema Tentative

Taurine Deficiency Tentative Date Diagnosis made final: 03/01/18

Dilated Cardiomyopathy Tentative

Cardiology Discharge Instructions

(b) (6)

2/23/2018

A cardiologist has evaluated 600 and has diagnosed her with Dilated Cardiomyopathy (DCM). DCM means your pet has poor muscle contraction of the heart. This means the heart muscle does not pump as well as a normal dog. The heart has enlarged due to the poor muscle contraction. The change in the heart has caused fluid to form in the lungs, causing increased respiratory rate.

Please take a sleeping respiratory rate rate (sRR) at home. WHILE YOUR PET IS SLEEPING, count the number of times they breathe in over 15 seconds. Your pet should have 8 breathes or less over 15 seconds while sleeping. Do this once a day over the next 3 days, then 2 times a week thereafter.

The free app software for iPhone and Google Play that can help with this is Cardalis

B:Billing, C:Med note, CB:Call back, CK:Check-in, CM:Communications, D:Diagnosis, DH:Declined to history, E:Examination, ES:Estimates, I:Departing instr, L:Lab result, M:Image cases, P:Prescription, PA:PVL Accepted, PB:problems, PP:PVL Performed, PR:PVL Recommended, R:Correspondence, T:Images, TC:Tentative medl note, V:Vital signs

(b) (6)

Page 3 of 30

Date: 4/20/2018 5:17 PM

Client: (b) (6)
Phone: (b) (6)
Address: (b) (6)

Patient: (b) (6)
Species: Canine
Age: 6 Yrs. 2 Mos.

Breed: Retriever, Golden Sex: Neutered Male

Color: Blonde

Date Type Staff History

I have submitted blood for a taurine level. The result may not return for 2 weeks. In the mean time, please start Taurine at home, 2 gram two times a day with food. This can be purchased at any health food store. I will call in about 2 weeks with a taurine level.

#### **MEDICATIONS:**

Furosemide 50 mg tablets 1 1/2 tablet two times a day

Furosemide: Also called Salix or Lasix. This is a diuretic and will help clear the fluid from your pet's lungs. Your pet may drink more on this medication. Side effects include electrolyte abnormalities (if they stop eating), dehydration and kidney enzyme elevations. The blood work can be done to monitor these. This medication will be probably given for the life of your pet.

YOU CAN GET REFILLS OF THIS MEDICATION FROM YOUR VETERINARIAN OR HERE. THIS SIZE TABLET IS NOT AVAILABLE IN HUMAN PHARMACIES.

Pimobendan (b) (6) 10 mg tiny tablets - 1 tablet two times a day Pimobendan is a phosphodiasterase inhibitor that gives increased contractility and arterial vasodilation. This will help the heart function better, allow you dog to feel better and live longer. Any medication can upset the stomach. This drug does not typically cause this, but if you see any changes, please stop the drug till you talk to a doctor here at (b) (6). PLEASE GIVE THIS MEDICATION WITH (b) (6) MEALS. Even though package insert recommends giving on empty stomach, we have adjusted the dose so that you can give with meals. Giving on empty stomach is more likely to make your pet nauseous.

We will script this drug through (b) (6) Please call them in 4-5 days to order it, once we see that your dog will tolerate the drug.

Watch for the following clinical signs and call a veterinarian if you see any of these: Excessive panting or wheezing

Restlessness, unable to get comfortable

Decreased appetite

Lethargy/weakness, less interactive or hiding

Collapse or fainting

Sudden rear leg or front leg lameness

Open-mouth breathing

It has been a pleasure meeting you and caring for your (b) (6) Thank you for entrusting us with her care. If you have any further questions or problems, don't hesitate to call.

(b) (6)

(b) (6)

2/23/2018 P

(b) (6) 30.00 tablet of Pimobendan 10mg tiny tab (cpd) (MMP0T8)

Rx #: 2852563 0 Of 10 Refills

B:Billing, C:Med note, CB:Call back, CK:Check-in, CM:Communications, D:Diagnosis, DH:Declined to history, E:Examination, ES:Estimates, I:Departing instr, L:Lab result, M:Image cases, P:Prescription, PA:PVL Accepted, PB:problems, PP:PVL Performed, PR:PVL Recommended, R:Correspondence, T:Images, TC:Tentative medl note, V:Vital signs

(b) (6)

Page 4 of 30

Date: 4/20/2018 5:17

Client: (b) (6)Phone: (b) (6)Address: (b) (6)

Patient: (b) (6)

Species: Canine

Age: 6 Yrs. 2 Mos.

Breed: Retriever, Golden Sex: Neutered Male

Color: Blonde

Date Type Staff History

1 TABLET BY MOUTH TWO TIMES A DAY
100.00 tablet of Lasix (Salix / Furosemide) 50mg Tablet (M569)
Rx #: 2852561 0 Of 12 Refills
1 1/2 TABLETS BY MOUTH TWO TIMES A DAY

2/23/2018 C CARDIAC EVALUTION - CLOSED 02/24/2018 - Cardiac Evaluation

Date of evaluation: Friday, February 23, 2018

CHIEF COMPLAINT: tachypnea

**HISTORY**: last 3 days has been working hard to breath. No coughing. Appetite has been poor last 2 days, usually ravenous. Energy level seems down. No cardiac medications On 1/2 10 mg pred EOD for over year, Tried thyroid medication but stopped it, did not help. Has long history of panting and swallowing disorder.

**PHYSICAL EXAM**: BAR. HR = 120, regular rhythm, no murmur, gallop noted, pulses normal and synchronous. Mild tachypnea but panting, when rests lying down, still tachypnea. Normal bronchovesicular sounds bilaterally, no crackles or wheezes ausculted. BCS 5/9 PCS 0/4

ECHOCARDIOGRAM 2/23/18: BW 40 kg BSA 1.14

IVSd: 10 mm LVIDd: 64 mm LVPWd: 9 mm EPSS 21 mm

RWT = IVSd+LVPWd/LVIDd = 0.30, LVID long 90 mm, Sphericity index 1.41 (Lax/Sax,<1.65=increased sphericity).

Norm LA:Ao < 1.7, Normal LLAD < 42.93 mm, LVIDdn = 2.16 (N<1.73), LIVDsn = 1.63 (N<1.4)

MV E vel: 132, MV Dec T:89, MV A vel: 67, IVRT:71 ms, E:A 1.97 (N 1-2)E:IVRT 1.86 (N<2.5) Éa 10 E:Ea 13.2 (N<14.5)

Pa distensibility (mm): 11.7 - 5 = 57 %, PEP/ET = 96/170 = 0.56, > 0.4 is abnormal, with myocardial failure Tricuspid peak flow velocity 3.2 m/s, gradient 41 mmHg, acceleration time 88 ms, PAET 177 ms, ratio = 0.50 (ratio greater than 0.30 is considered normal)

100% spec for PH if AT< 45 ms +/or AT:ET < 0.25, 100% spec for Normal if AT>64 ms +/or AT:ET > 0.42

Grey zone for predicting: AT <58 ms (Se 88%, Sp 80%), AT:ET < 0.31 (Se 73% and Sp 87%)

**COMMENTS:** dilated LV with poor systolic function. Left atrial enlargement. Large EPSS. Moderate MR and TR. Reduce aortic and pulmonic flows. no pleural or pericardial effusion

**DIAGNOSIS/PROBLEM LIST:** dilated cardiomyopathy (DCM), left side congestive heart failure (LCHF)

**SUMMARY**: The dilated cardiomyopathy may be related to diet and taurine deficiency. There have been personal communications amongst cardiologist of a rash of cases of Golden Retrievers on grain free and/or kangaroo diets that have taurine deficiency cardiomyopathy. We pulled a whole blood level taurine today and started 2 grams of taurine BID. I also started furosemide and pimobendan as below. If taurine deficiency

B:Billing, C:Med note, CB:Call back, CK:Check-in, CM:Communications, D:Diagnosis, DH:Declined to history, E:Examination, ES:Estimates, I:Departing instr, L:Lab result, M:Image cases, P:Prescription, PA:PVL Accepted, PB:problems, PP:PVL Performed, PR:PVL Recommended, R:Correspondence, T:Images, TC:Tentative medI note, V:Vital signs

(b) (6) Page 5 of 30 Date: 4/20/2018 5:17 PM

Client: (b) (6)

Phone: (b) (6)

Address: (b) (6)

Patient: (b) (6)
Species: Canine
Age: 6 Yrs. 2 Mos.

Breed: Retriever, Golden Sex: Neutered Male

Color: Blonde

Date Type Staff History

cardiomyopathy, this could be reversible. It could take 2 months to see echo changes, but dog may feel better within a month. Recheck echocardiogram in 2 months. We should recheck a taurine level in 2 weeks. They will most likely do that with (b) (6).

**MEDICATIONS:** 

Furosemide 50 mg tablets 1 1/2 tablet two times a day

Pimobendan (b) (6) 10 mg tiny tablets - 1 tablet two times a day

Taurine at home, 2 grams two times a day with food.

2/23/2018 V Feb 23, 2018 01:06 PM Staff: (b)(6) (b)(6)Weight : 40.00 kilograms room 14 2/23/2018 CK CHF poss, setup by rdvm (b)(6)Reason for Visit: Consult Date Patient Checked Out: 02/23/18 Practice TF 2/23/2018 CB Callback - Call Client Back (CB) (b)(6)---- Note from (b) (6) on 2/23/2018 at 15:51:32 ----Called I (b) (6), spoke to (b) (6). ---- Note from (b) (6) on 2/23/2018 at 15:06:34 (b) (6) 10 mg tiny tablets - 1 tablet two times a day, #100, 8 Pimobendan refills 2/22/2018 TC RECORDS FROM RDVM/LDVM (see attachment) - TENTATIVE (b)(6)14:47 rDVM records attached. - Attachment(s) 3/10/2017 C (b) (6) COMMUNICATIONS WITH CLIENT 3/10/2017 10:26 updated owner regarding 60 60 recommending trial of soloxine. can be low from pred. but worth a try. can consider fluoro study in future. called into rdvm thyrotab 0.8 mg bid; recheck t4 4 hours post pill in a month 3/8/2017 L Endocrinology results from | (b)(6)(East) Requisition ID: Posted Final

B:Billing, C:Med note, CB:Call back, CK:Check-in, CM:Communications, D:Diagnosis, DH:Declined to history, E:Examination, ES:Estimates, I:Departing instr, L:Lab result, M:Image cases, P:Prescription, PA:PVL Accepted, PB:problems, PP:PVL Performed, PR:PVL Recommended, R:Correspondence, T:Images, TC:Tentative medI note, V:Vital signs

(b) (6)

Page 6 of 30

Date: 4/20/2018 5:17 PM

Client: (b) (6)
Phone: (b) (6)
Address: (b) (6)

Patient: (b) (6)

Species: Canine

Age: 6 Yrs. 2 Mos.

(b)(6) **Profile:** (b)(6)

Color: Blonde

**Breed:** Retriever, Golden **Sex:** Neutered Male

Date Type Staff History

Test Result
TSH <0.03 ng/mL

Reference Range

0 - 0.60

3/7/2017 C RAD RADIOLOGY REVIEW - CLOSED 03/08/2017

The right lateral views of the neck and thorax obtained today have been reviewed.

Ascn:

There are no significant abnormalities in the extra-thoracic soft tissues, visible skeletal structures, pleural space, pulmonary parenchyma and vessels, cardiovascular structures, mediastinum, and cranial abdomen.

An endoscopic evaluation may be considered for further investigation of the previously diagnosed arytenoid nodule.

This review was written by: (b) (6)

3/7/2017 V Mar 7, 2017 04:21 PM Staff: 06

Weight : 41.40 kilograms

3/7/2017 CK (b) (6) recheck for (b) (6)

Reason for Visit: Recheck

Date Patient Checked Out: 03/07/17 Practice TF

3/7/2017 C b 6 IM PHYSICAL EXAM NEW

3/7/2017 10:10

Chief Complaint: reevaluation of hard swallowing; upper airway noise

History: (b) (6) was originally evaluated in 2015 for hard swallowing, gagging. A laryngeal exam at that time revealed a nodule on the larynx which was biopsied as granulomatous. He has been on low dose prednisone since. Owner still notices hard swallowing and sometimes regurgitation. He also has upper airway noise when sleeping- breathes through nose and no nasal disharge. Occasional hoarse bark. No diarrhea, no pu/pd. He has gained weight. In 2015 a myasthenia titer was negative. Diet includes zignature kangeroo. unsure of current dose of pred 1 tab in morning and sometimes 1/2 tab at night unsure what strength

Previous Medical Problems:

B:Billing, C:Med note, CB:Call back, CK:Check-in, CM:Communications, D:Diagnosis, DH:Declined to history, E:Examination, ES:Estimates, I:Departing instr, L:Lab result, M:Image cases, P:Prescription, PA:PVL Accepted, PB:problems, PP:PVL Performed, PR:PVL Recommended, R:Correspondence, T:Images, TC:Tentative medl note, V:Vital signs

(b) (6) Page 7 of 30 Date: 4/20/2018 5:17 PM

Client: (b) (6)

Phone: (b) (6)

Address: (h) (6)

Patient: (b) (6)
Species: Canine
Age: 6 Yrs. 2 Mos.

Breed: Retriever, Golden ss. Sex: Neutered Male

Color: Blonde

Date Type Staff History

#### Medications/Supplements:

Current Diet:
- Frequency:
- Amount:
Subjective:

Mentation: Quiet, Alert, Responsive

Objective Findings

Temperature: 101.8 Pulse: 100 Respiration: panting MM: Pink/CRT < 1 sec.

Hydration Status: normal

Pain Score: /4

Weight: 41.4 kilograms

Body Condition Score/Muscle Score: 8/9/

Oropharyngeal: Normal Eyes/Ears: fundic normal Integument: Normal

Peripheral Lymph Nodes: Normal size

Cardiovascular/Respiratory: heart ausculted normal; lungs clear; occasionally hard

swallowing in the room

Abdominal Palpation: There was no obvious mass or organomegaly, and the

abdomen was non-painful.

Urogenital: Normal

Musculoskeletal/neurologic: normal ambulation; weak gag; hard swallowing during

exam

Rectal: Normal

Diagnostics:

Lab Work: see below

Radiographic Findings: Thoracic radiograph unremarkable- no megaesophageous,

lateral laryngeal radiograph normal

Other Diagnostics:

Problems/Differential Diagnoses/Assesssment:

Hard swallowing- rule out esophageal motility disorder, laryngeal / pharyngeal dysfunction, other types of neuromuscular condition; Low T4 consider secondary to chronic pred, hypothyroidism. Can consider trial of soloxine and recheck after a month. Other diagnostics to consider would be a fluoroscopy study of Leo swallowing.

Treatment:

(b)(6)

B:Billing, C:Med note, CB:Call back, CK:Check-in, CM:Communications, D:Diagnosis, DH:Declined to history, E:Examination, ES:Estimates, I:Departing instr, L:Lab result, M:Image cases, P:Prescription, PA:PVL Accepted, PB:problems, PP:PVL Performed, PR:PVL Recommended, R:Correspondence, T:Images, TC:Tentative medI note, V:Vital signs

Page 8 of 30 Date: 4/20/2018 5:17 PM

Client: (b) (6)
Phone: (b) (6)
Address: (b) (6)

Patient: (b) (6)
Species: Canine
Age: 6 Yrs. 2 Mos.

Breed: Retriever, Golden Sex: Neutered Male

Color: Blonde

Date Type Staff History

Plan/Recommendations:

3/7/2017 L

| Hematology re      | sults from                 |         | (b)(6) Requisition |
|--------------------|----------------------------|---------|--------------------|
| <b>ID</b> : (b)(6) | Posted                     | Final   |                    |
| Test               | Result                     |         | Reference Range    |
| HCT                | <b>45</b> %                |         | 36 - 60            |
| HGB                | 14.9 g/dL                  |         | 12.1 - 20.3        |
| MCHC               | 33 g/dL                    |         | 30 - 38            |
| WBC                | 19.6 10 <sup>3</sup> /uL H |         | 4.0 - 15.5         |
| Bands              | 0 %                        |         | 0 - 3              |
| RBC                | 6.1 10^6/uL                |         | 4.8 - 9.3          |
| MCV                | 73 fL                      |         | 58 - 79            |
| MCH                | 24.3 pg                    |         | 19 - 28            |
| ABS BASO           | 0 /uL                      |         | 0 - 150            |
| Platelet C         | •                          |         | 170 - 400          |
| Platelet E         | _                          |         |                    |
|                    | 91 % H                     |         | 60 - 77            |
| Lymphocyte         |                            |         | 12 - 30            |
| Monocytes          |                            |         | 3 - 10             |
| Eosinophil         | 0 % L                      |         | 2 - 10             |
| Basophils          | 0 %                        |         | 0 - 1              |
| Absolute N         | · ·                        |         | 2060 - 10600       |
| Absolute L         | 1176 /uL                   |         | 690 - 4500         |
| Absolute M         | 588 /uL                    |         | 0 - 840            |
| Absolute E         | 0 /uL                      |         | 0 - 1200           |
| Ascn:              | (b)(6) Profile             | : Compl | lete Blood Count   |

Platelet count reflects the minimum number due to platelet clumping.  $% \left( 1\right) =\left( 1\right) \left( 1\right) +\left( 1\right) \left( 1\right) \left( 1\right) +\left( 1\right) \left( 1\right) \left( 1\right) \left( 1\right) +\left( 1\right) \left( 1\right) \left($ 

3/7/2017 L

| Chemistry res       | ults from   | (b)(6) Requisition |
|---------------------|-------------|--------------------|
| <b>ID</b> : (b) (6) | Posted      | Final              |
| Test                | Result      | Reference Range    |
| ALB                 | 3.8 g/dL    | 2.7 - 4.4          |
| ALKP                | 48 IU/L     | 5 - 131            |
| ALT                 | 33 IU/L     | 12 - 118           |
| AMYL                | 461 IU/L    | 290 - 1125         |
| AST                 | 15 IU/L     | 15 - 66            |
| BUN/UREA            | 19 mg/dL    | 6 - 31             |
| Ca                  | 10.0 mg/dL  | 8.9 - 11.4         |
| Chloride            | 109 mEq/L   | 102 - 120          |
| CHOL                | 209 mg/dL   | 92 - 324           |
| CK                  | 67 IU/L     | 59 - 895           |
| CREA                | 0.2 mg/dL L | 0.5 - 1.6          |
| GGT                 | 2 IU/L      | 1 - 12             |

B:Billing, C:Med note, CB:Call back, CK:Check-in, CM:Communications, D:Diagnosis, DH:Declined to history, E:Examination, ES:Estimates, I:Departing instr, L:Lab result, M:Image cases, P:Prescription, PA:PVL Accepted, PB:problems, PP:PVL Performed, PR:PVL Recommended, R:Correspondence, T:Images, TC:Tentative medl note, V:Vital signs

(b) (6)

Page 9 of 30

Client: (b) (6)

Phone: (b) (6)

Address: (b) (6)

Patient: (b) (6)
Species: Canine
Age: 6 Yrs. 2 Mos.

Breed: Retriever, Golden Sex: Neutered Male

Color: Blonde

| Date Type  | Staff | History  |   |  |
|------------|-------|--|---|--|
|            |       |  |   |  |
|            |       | GLU<br>Mg  | 72 mg/dL<br>1.9 mEq/L   | 70 - 138<br>1.5 - 2.5  |
|            |       | PHOS<br>Potassium<br>Sodium                        | 4.6 mg/dL<br>4.5 mEq/L  | 2.5 - 6.0<br>3.6 - 5.5<br>139 - 154  |
|            |       | TBIL<br>TP   | 148 mEq/L<br>0.2 mg/dL<br>6.6 q/dL  | 0.1 - 0.3<br>5.0 - 7.4   |
|            |       | TRIG<br>GLOB                                       | 32 mg/dL<br>2.8 g/dL  | 29 - 291<br>1.6 - 3.6  |
|            |       | A/G Ratio<br>B/C Ratio                             | 2.8 g/di<br>1.4<br>95 н   | 0.8 - 2.0<br>4 - 27  |
|            |       | Na/K Ratio   | 33  | 27 - 38  |
| 3/7/2017 L |       | Endocrinology (b) (6) Requis                       | y results from (b)(6)   | (b)(6) Posted Final  |
|            |       | Test   | Result 0.6 ug/dL L  | Reference Range<br>0.8 - 3.5   |
|            |       | Ascn:  | (b)(6) Profile: Tot   | al T4  |
|            |       | equilibrium dialysis may hypothyroidis in patients | y be helpful in suppo<br>sm<br>demonstrating clinic                         | orting the diagnosis of all signs compatible with astomer Service for this |
| 3/7/2017 L |       | (b)(6) Requise Ascn: RE: 1045 Prec                 | s results from sition ID: (b)(6) (b)(6) Profile: Supe cisionP 50 U/L 24 - 1 | .40  |
|            |       | does not comp                                      | pletely<br>reatitis as a cause f  | formal PrecisionPSL result for gastrointestinal signs.                     |
|            |       |  | No significant inter  | ference.   |
|            |       |  |   |  |
|            |       |  |   |  |

3/6/2017 C (b) (6) COMMUNICATIONS WITH CLIENT 3/6/2017 12:55

(b)(6)

3/0/2017 12.33

sto confirmed appt w/ 606 @ 330 on 3/7

B:Billing, C:Med note, CB:Call back, CK:Check-in, CM:Communications, D:Diagnosis, DH:Declined to history, E:Examination, ES:Estimates, I:Departing instr, L:Lab result, M:Image cases, P:Prescription, PA:PVL Accepted, PB:problems, PP:PVL Performed, PR:PVL Recommended, R:Correspondence, T:Images, TC:Tentative medl note, V:Vital signs

Page 10 of 30

Date: 4/20/2018 5:17

Client: (b) (6)
Phone: (b) (6)
Address: (b) (6)

Patient: (b) (6)
Species: Canine
Age: 6 Yrs. 2 Mos.

**Breed:** Retriever, Golden **Sex:** Neutered Male

Color: Blonde

| Date Type    | Staff   | History  |
|--------------|---------|--|
|              |         |  |
| 2/26/2017 C  | (b) (6) | COMMUNICATIONS WITH CLIENT 2/26/2017 10:15 LMOM to confirm 3:30 pm (b) (6) appt tomorrow                                 |
| 2/23/2017 TC | (b) (6) | RECORDS FROM RDVM/LDVM (see attachment) - TENTATIVE 2/23/2017 20:36 Records from (b) (6) - Attachment(s)                 |
| 2/23/2017 C  | (b) (6) | COMMUNICATIONS WITH DOCTOR 2/23/2017 17:18 SW (b) (6) of (b) (6) to request updated records from 5/3/15 forward be faxed |
| 2/20/2016 C  | (b) (6) | RECEPTION ACTIONS NOTE faxed ref letters and labs to (b) (6) per (b) (6) req   |
| 9/28/2015 C  | (b) (6) | OUTSIDE PHARMACY RX ***ADDENDUM 10/2/2015 - Closed Sep 30/2015 Rx #: 0172  Prescribing doctor: (b) (6)                   |
|              |         | Pharmacy prescription called in to: (b) (6)  |
|              |         | Pharmacy Phone #: (b) (6) Pharmacy Fax #: (b) (6)  |
|              |         | Medication: Doxycycline 100mg  |
|              |         | Quantity and Unit of Measure: #56  |
|              |         | # of Refills: none   |
|              |         | Rx Instructions: 2t po q12h  |
|              |         | Is this medication a controlled substance?   |

B:Billing, C:Med note, CB:Call back, CK:Check-in, CM:Communications, D:Diagnosis, DH:Declined to history, E:Examination, ES:Estimates, I:Departing instr, L:Lab result, M:Image cases, P:Prescription, PA:PVL Accepted, PB:problems, PP:PVL Performed, PR:PVL Recommended, R:Correspondence, T:Images, TC:Tentative medl note, V:Vital signs

(b) (6) Page 11 of 30

Client: (b) (6)
Phone: (b) (6)
Address: (b) (6)

Patient: (b) (6)
Species: Canine
Age: 6 Yrs. 2 Mos.

Breed: Retriever, Golden Sex: Neutered Male

Color: Blonde

Additional Comments: faxed
ADDENDUM on 10/1/2015 at 21:11:18 from (b) (6)
Re-faxed as per request of (b) (6).
ADDENDUM on 10/2/2015 at 11:27:39 from (b) (6) they only have 200mg tablets
ADDENDUM on 10/2/2015 at 13:26:23 from (b) (6)
Owner said (b) (6) charged more than Target, refaxing script to Target fax (b) (6).

9/28/2015 C (b) (6) CC

COMMUNICATIONS WITH CLIENT

9/28/2015 13:29

was good for 2 months, then small flair up, then went away again for a few months. last time, we discussed repeat abx treat may not be helpful. discussed that we can repeat abx treatment as it worked for such a long period of time. discussed dual treatment for bartonella vs considering doxycycline and niacinamide. will try doxy/niacinamide and recheck 2 wks.

will rx doxy to local rdvm, niacinamide 500 mg PO q 8 hr to get at local health store (OTC)

6/1/2015 C

OUTSIDE PHARMACY RX - Closed Jun 04/2015

Rx #: (b) (6)

Prescribing doctor: (b) (6)

Pharmacy prescription called in to: Target Pharmacy

Pharmacy Phone #: (b) (6)

Pharmacy Fax #:

Medication: Doxycycline 100 mg

Quantity and Unit of Measure: #60/ 100 mg

# of Refills: 0

Rx Instructions: Give 2 tab PO q 12hr

Is this medication a controlled substance? Yes No

Additional Comments: Called into Target Pharmacy in (b) (6)

B:Billing, C:Med note, CB:Call back, CK:Check-in, CM:Communications, D:Diagnosis, DH:Declined to history, E:Examination, ES:Estimates, I:Departing instr, L:Lab result, M:Image cases, P:Prescription, PA:PVL Accepted, PB:problems, PP:PVL Performed, PR:PVL Recommended, R:Correspondence, T:Images, TC:Tentative medl note, V:Vital signs

(b) (6)

Page 12 of 30

Date: 4/20/2018 5:17

Client: (b) (6)

Phone: (b) (6)

Address: (b) (6)

Patient: (b) (6)
Species: Canine
Age: 6 Yrs. 2 Mos.

Breed: Retriever, Golden Sex: Neutered Male

Color: Blonde

| Date Type   | Staff   | History   |
|-------------|---------|---|
|             |         |   |
| 6/1/2015 C  | (b) (6) | COMMUNICATIONS WITH CLIENT 6/1/2015 16:05 within the last 3 days stopped doing the neck movement/episodes that he was having. still sounds congested. when he barks there sounds like there is something in there. would continue abx for bartonella unless we are planning to rescope him. owner needs refill of doxycyline. will touch base in 1-2 wks. |
| 5/17/2015 C | (b) (6) | COMMUNICATIONS WITH CLIENT 5/17/2015 10:26 swo and asked how 60:66 is doing, owner said she started ab's yesterday and so far he is doing well, owner will recheck in one week  |
| 5/15/2015 C | (b) (6) | OUTSIDE PHARMACY RX - Closed May 17/2015<br>Rx #: 0042  |
|             |         | Prescribing doctor: (b) (6)   |
|             |         | Pharmacy prescription called in to: (b) (6)   |
|             |         | Pharmacy Phone #: n/a Pharmacy Fax #: (b) (6)   |
|             |         | Medication: Enrofloxacin 136mg  |
|             |         | Quantity and Unit of Measure: 45  |
|             |         | # of Refills: 0   |
|             |         | Rx Instructions: Give 1.5 tab (204mg) po q 24hr   |
|             |         | Is this medication a controlled substance?  |
|             |         | Additional Comments: Faxed to (b) (6)   |
| 5/15/2015 C | (b) (6) | OUTSIDE PHARMACY RX<br>Rx #: 90115000043  |

B:Billing, C:Med note, CB:Call back, CK:Check-in, CM:Communications, D:Diagnosis, DH:Declined to history, E:Examination, ES:Estimates, I:Departing instr, L:Lab result, M:Image cases, P:Prescription, PA:PVL Accepted, PB:problems, PP:PVL Performed, PR:PVL Recommended, R:Correspondence, T:Images, TC:Tentative medl note, V:Vital signs

(b) (6) Page 13 of 30 Date: 4/20/2018 5:17 PM

Client: (b) (6)

Phone: (b) (6)

Address: (b) (6)

Patient: (b) (6)
Species: Canine
Age: 6 Yrs. 2 Mos.

(b)(6)

Breed: Retriever, GoldenSex: Neutered Male

Color: Blonde

Date Type Staff History

Prescribing doctor: (b) (6)

Pharmacy prescription called in to: Target-(b) (6)

Pharmacy Phone #:

Pharmacy Fax #:

Medication: Doxycycline 100mg

Quantity and Unit of Measure: #60

# of Refills: 0

Rx Instructions: Give 2 tab PO q12hr

Is this medication a controlled substance? No

Additional Comments:

5/15/2015 C (b) (6)

COMMUNICATIONS WITH CLIENT

\*\*\*ADDENDUM 5/15/2015

5/15/2015 16:27 SWO per (b) (6) cost of h

SWO per (b) (6), cost of bartonella test is \$342 which is something she can do via tech appt. or if O would prefer (b) (6) is OK with treating with AB's w/o testing. O wanted to know how long the course of AB's would be- per (b) (6) it would be a 2-4 week course. O also wanted to know if there is a chance of needing another course of AB's after the initial 2-4wk course, per (b) (6) P would not go on another course of AB's at that point. O would like go to skip blood test due to cost and try treating with AB's first. Would like called into Target Pharmacy in (b) (6)

ADDENDUM on 5/15/2015 at 18:45:06 from (b) (6)

called O, there are two medications- one is only veterinary can call into (b) (6) and the other can be called into target in (b) (6). O OK with this plan.

Called (b) (6) into target pharm and rx to be faxed to (b) (6).

5/12/2015 C

(b) (6)

COMMUNICATIONS WITH CLIENT

5/12/2015 14:50

called owner with results. granulomatous inflammation. can be infectious, inflammatory or immune mediated disease. discussed type of inflammation present, there is concern for possible infectious organism. discussed bartonella and that this can be difficult to diagnose. discussed triple blood draw and

B:Billing, C:Med note, CB:Call back, CK:Check-in, CM:Communications, D:Diagnosis, DH:Declined to history, E:Examination, ES:Estimates, I:Departing instr, L:Lab result, M:Image cases, P:Prescription, PA:PVL Accepted, PB:problems, PP:PVL Performed, PR:PVL Recommended, R:Correspondence, T:Images, TC:Tentative medl note, V:Vital signs

(b) (6)

Page 14 of 30

 $\begin{array}{c|c} \text{Client:} & \text{ (b) (6)} \\ \text{Phone:} & \text{ (b) (6)} \\ \text{Address:} & \text{ (b) (6)} \\ \end{array}$ 

Patient: (b) (6)
Species: Canine
Age: 6 Yrs. 2 Mos.

Breed: Retriever, Golden Sex: Neutered Male

Color: Blonde

Date Type Staff History

performing PCR and serology. discussed infecitous disease CE and the recommendations for testing for bartonella. will look into cost for tests and then take it from there, this may not be the cause for his signs, discussed whether inflammation causes dysfunction or dysfunction started first, may need steroids or doxepin, will be in touch with owner as soon as i can get pricing information, last night he had the worst night, couldn't lay down, panting like crazy.

5/12/2015 C

(b)(6)

IM TREATMENT NEW 5/12/2015

Internal Medicine Assessment: (b) (6) is a 2 yo MN golden retriever with episodes of swallowing and what appears to he "air sucking" behavior. ddx include laryngeal, pharyngeal disease, esophageal disease, epiglottal entrapment, epiglottal retroversion

nodule on vocal fold with assymetry of arytenoid function: granulomatous inflammation

consider infectious disease screening; however due to length of time this has been doing on this is considered less likely. Consider treatment with anti-inflammatory doses of prednisone for possible immune mediated vs sterile inflammation

if no improvement with either abx therapy, anti-inflammatory to possibly immunosuppressive steroid therapy, consider doxepin

Treatment: no treatment implemented today

Recommended Follow-up Care: looking into pricing for bartonella testing. will recheck/touch base with owner when this is available; may go to local rDVM for testing due to proximity

5/8/2015 L

RE: 7801 History:

Nodule on glottal opening. Episodes since he was 9 months

old.

Episodes are described as extending his neck repeatedly and gagging/choking and swallowing. (b) (6) would swallow hard repeatedly and

B:Billing, C:Med note, CB:Call back, CK:Check-in, CM:Communications, D:Diagnosis, DH:Declined to history, E:Examination, ES:Estimates, I:Departing instr, L:Lab result, M:Image cases, P:Prescription, PA:PVL Accepted, PB:problems, PP:PVL Performed, PR:PVL Recommended, R:Correspondence, T:Images, TC:Tentative medI note, V:Vital signs

(b) (6)

Page 15 of 30

Date: 4/20/2018 5:17

Client: (b) (5)

Phone: (b) (6)

Address: (b) (6)

Patient: (b) (6)
Species: Canine
Age: 6 Yrs. 2 Mos.

**Breed:** Retriever, Golden **Sex:** Neutered Male

Color: Blonde

Date Type Staff History

have continual lip licking with a stridorous noise when breathing. He  $\,$ 

licks the air. He will intermittently vomit, but not with every

episode. He has been treated with sucralfate, Cerenia and Pepcid. The

Cerenia seems to help, but does not completely resolve the signs.

Received: Multiple fragments - all processed.

RE: 601 Biopsy

DESCRIPTION/MICROSCOPIC FINDINGS/COMMENTS:

Sections of fragments of an ulcerated inflammatory mass lesion

affecting the glottal region are examined. This lesion is composed of

collagen bundles and fibroblasts arranged haphazardly among moderate  $% \left( 1\right) =\left( 1\right) +\left( 1\right$ 

numbers of capillaries. There are moderate numbers of neutrophils in

the stroma. There also is mild edema. No neoplasia or infectious  $% \left( 1\right) =\left( 1\right) \left( 1\right) +\left( 1\right) \left( 1\right) \left( 1\right) +\left( 1\right) \left( 1\right)$ 

organisms are seen.

MICROSCOPIC FINDINGS: Chronic-active, proliferative and granulomatous, inflammation

PROGNOSIS: Good

COMMENT: No neoplasia or infectious organisms are seen. These

proliferative inflammatory lesions are common. Most of these lesions

develop secondary to ruptured ducts of submucosal glands but some are  $% \left( 1\right) =\left( 1\right) +\left( 1$ 

a reaction to a small penetrating foreign body. Excision usually is curative.

PATHOLOGIST:

PATHOLOGIST: (b) (6) DVM, (b) (6) email: (b) (6) ph: (b) (6) ph: (b) (6)

5/7/2015 I

(b) (6)

For your pet's safety, he/she was intubated for the anesthetic. You may notice

B:Billing, C:Med note, CB:Call back, CK:Check-in, CM:Communications, D:Diagnosis, DH:Declined to history, E:Examination, ES:Estimates, I:Departing instr, L:Lab result, M:Image cases, P:Prescription, PA:PVL Accepted, PB:problems, PP:PVL Performed, PR:PVL Recommended, R:Correspondence, T:Images, TC:Tentative medl note, V:Vital signs

(b) (6)

Page 16 of 30

Date: 4/20/2018 5:17

Client: (b) (6)

Phone: (b) (6)

Address: (b) (6)

Patient: (b) (6)
Species: Canine
Age: 6 Yrs. 2 Mos.

Breed: Retriever, Golden Sex: Neutered Male

Color: Blonde

| Date Type      | Staff   | History   |
|----------------|---------|---|
| , <b>,</b> , , |         |   |
|                |         | some coughing for the next couple of days. This is normal due to a small amount of irritation to the throat from the endotracheal tube. If the coughing seems excessive please contact our office.  |
| 5/7/2015 I     | (b) (6) | water intake to small amounts at a time for the next 12-24 hours. Restrict intake to small amounts at a time for the next 12-24 hours. Restrict food intake to small amounts also; 1/3 of the normal ration this evening. Because the anesthetic can lower his body temperature, keep him where it is warm and dry.   |
| 5/7/2015 I     | (b) (6) | Today's oropharyngeal exam revealed a small white nodule, irregular on the left medial aspect, mid way up vocal fold. with suspected kissing lesion on the right aryepiglottic fold; Assymetry to the left and right arytenoid with seemingly inappropriate function of the left with collapse towards midline; both arytenoids were able to abduct when inspiring but were asymmetrical when this was occurring. edematous and swollen corniculate tubercle bilaterally; prominent tonsils which were erythematous and out of crytps  - nodule on vocal fold with assymetry of arytenoid function: r/o: pharyngeal or laryngeal dysfunction secondary to inflammation, neurogenic or infitrative |
| 5/7/2015 C     | (b) (6) | COMMUNICATIONS WITH CLIENT 5/7/2015 14:10 called owner post procedure. discussed scope findings. and discussed possible causes for findings. no treatment recommended until results available. okay to d/c at 5 pm.   |
| 5/7/2015 C     | (b) (6) | ENDOSCOPIC EVALUATION Upper Gastrointestinal: oropharyngeal exam: small white nodule, irregular on the left medial aspect, mid way up vocal fold. with suspected kissing lesion on the right aryepiglottic fold; Assymetry to the left and right arytenoid with seemingly inappropriate function of the left with collapse towards midline; both arytenoids were able to abduct when inspiring but were asymmetrical when this was occurring. edematous and swollen corniculate tubercle bilaterally; prominent tonsils which were erythematous and out of crytps   |
|                |         | Lower Gastrointestinal:   |
|                |         | Bronchoscopy:   |
|                |         | Rhinoscopy:   |
|                |         | Cystoscopy:   |

B:Billing, C:Med note, CB:Call back, CK:Check-in, CM:Communications, D:Diagnosis, DH:Declined to history, E:Examination, ES:Estimates, I:Departing instr, L:Lab result, M:Image cases, P:Prescription, PA:PVL Accepted, PB:problems, PP:PVL Performed, PR:PVL Recommended, R:Correspondence, T:Images, TC:Tentative medl note, V:Vital signs

(b) (6)

Page 17 of 30

Client: (b) (6)

Phone: (b) (6)

Address: (b) (6)

Patient: (b) (6)

Species: Canine

Age: 6 Yrs. 2 Mos.

Breed: Retriever, Golden Sex: Neutered Male

Color: Blonde

| Date Type  | Staff   | History   |
|------------|---------|---|
|            |         |   |
|            |         | Other:  |
|            |         | Biopsies: 3 biopsies obtained with minimal bleeding   |
|            |         | Culture/Sensitivity: Visual Inspection: suspected dysfunction of the left arytenoid with nodule present on the left vocal fold.   |
|            |         | Initial Recommendations: consider doxepin 100 mg PO q 12 hr pending biopsy results.   |
| 5/7/2015 C | (b) (6) | IM TREATMENT NEW 5/7/2015   |
|            |         | Internal Medicine Assessment: (b) (6) is a 2 yo MN golden retriever with episodes of swallowing and what appears to he "air sucking" behavior. ddx include laryngeal, pharyngeal disease, esophageal disease, epiglottal entrapment, epiglottal retroversion  |
|            |         | nodule on vocal fold with assymetry of arytenoid function: r/o: pharyngeal or laryngeal dysfunction secondary to inflammation, neurogenic or infitrative  |
|            |         | Treatment: no treatment today   |
|            |         | Recommended Follow-up Care: pending biopsies consider doxepin 100 mg PO q 12 hr   |
| 5/7/2015 C | (b) (6) | IM PHYSICAL EXAM<br>Chief Complaint:  |
|            |         | History: (b) (6) presented for endoscopic evaluation - prior hx:  |
|            |         | (b) (6) is a 3 yo MN golden retriever presenting for further evaluation of episodes that he has been having since he was 9 months old. He was evaluated in May 2014 are lab work and u/s were performed but did not elucidate the cause of his episodes. He was additionally evaluated by (b) (6) and the owner was told the problem was like |

B:Billing, C:Med note, CB:Call back, CK:Check-in, CM:Communications, D:Diagnosis, DH:Declined to history, E:Examination, ES:Estimates, I:Departing instr, L:Lab result, M:Image cases, P:Prescription, PA:PVL Accepted, PB:problems, PP:PVL Performed, PR:PVL Recommended, R:Correspondence, T:Images, TC:Tentative medl note, V:Vital signs

(b) (6)

Page 18 of 30

Date: 4/20/2018 5:17 PM

neurological but may not be treatable. The owner says the episodes are becoming more frequent and lasting longer. The episodes are described as extending his neck repeatedly and gagging/choking and swallowing. The owner showed a video at the consult and this behavior was witnessed where **b** 6 would swallow hard

Client: (b) (6)

Phone: (b) (6)

Address: (b) (6)

Patient: (b) (6)

Species: Canine

Age: 6 Yrs. 2 Mos.

Breed: Retriever, Golden Sex: Neutered Male

Color: Blonde

Date Type Staff History

repeatedly and have continual lip licking with a stridorous noise when breathing. The owner initially thought he had a hard time breathing. He licks the air. These episodes can occur anytime of day or night. It is initiated by drinking and occured in the exam room after drinking water. Eating is not as much of a trigger. He is eating dry food which the owner waters down. The owner has not tried canned food. She doesn't think that the episodes are related to consistency. He does not have episodes when active and out/about. He seems to have episodes when lying down or the owner will wake up and he will be doing this behavior. On the evening of an episode he will snore when sleeping. When he has an episode, (b) (6) heads to the front door to go outside and eat grass. He will intermittently vomit but not with every episode. He has no diarrhea. He is eating well. He seems to be acting normally otherwise. He has been treated with sucralfate, cerenia and pepcid. The cerenia seems to help but doesn't completely resove the signs. He has no travel history. He is currently not receiving any medication. He receives flea and tick prevention. He has no other medical problems reported.

Significant Physical Exam Findings: Mentation: BAR

Temperature: 102.4 Pulse: 100 Respiration: panting MM: Pink/CRT < 1 sec.

Hydration Status: adequate Weight: 36.6 kilograms Body Condition Score: 7/9

Oropharyngeal: minimal dental disease; no lesions noted; normal nasal planum;

normal cervical palpation

Eyes/Ears: clear OU; fundic exam WNL OU; clean AU

Integument: full coat; no ectoparasites Peripheral Lymph Nodes: Normal size

Cardiovascular/Respiratory: no murmur, no arrhythmia, ssp, normal by sounds,

eupneic

(b)(6)

Abdominal Palpation: There was no obvious mass or organomegaly, and the

abdomen was non-painful.

Urogenital: neutered male; no prepucial d/c

Musculoskeletal/neurologic: Normal ambulation 4; weak gag; remaining CN WNL; CP WNL; A complete neurologic and orthopedic exam was not performed.

Lab Work: Chemistry: BUN: 11, Creat: 1.4 - NSF CBC: HCT: 46.9%, WBC: 8.14, neut: 4.10, PLT: 57k

Radiographic Findings: CHIEF COMPLAINT/HISTORY: 5/3/2015. Internal Medicine Assessment: (b) (6) is a 2 yo MN golden retriever with episodes of swallowing and what appears to be "air sucking" behavior. ddx include laryngeal, pharyngeal disease, esophageal disease, epiglottal entrapment, epiglottal retroversion, primary GI disease unlikely, neuro disease -functional problem vs focal seizure.

B:Billing, C:Med note, CB:Call back, CK:Check-in, CM:Communications, D:Diagnosis, DH:Declined to history, E:Examination, ES:Estimates, I:Departing instr, L:Lab result, M:Image cases, P:Prescription, PA:PVL Accepted, PB:problems, PP:PVL Performed, PR:PVL Recommended, R:Correspondence, T:Images, TC:Tentative medI note, V:Vital signs

Page 19 of 30 Date: 4/20/2018 5:17 PM

Client: (b) (6)
Phone: (b) (6)
Address: (b) (6)

Patient: (b) (6)
Species: Canine
Age: 6 Yrs. 2 Mos.

**Breed:** Retriever, Golden **Sex:** Neutered Male

Color: Blonde

Date Type Staff History

FINDINGS: Three views of the thorax are available for review.

No significant abnormalities are present in the extra-thoracic soft tissues, skeletal structures, pleural and mediastinal spaces, pulmonary and cardiovascular structures, as well as in the visible cranial abdomen.

#### SUMMARY/CONCLUSIONS:

1. Normal thorax with no evidence of megaesophagus.

5/7/2015 L

(b)(6) In-clinic Chemistry results from Laboratory Requisition ID: Posted Final Reference Range Test Result 2.3 - 4.0ALB = 3.2 g/dL 23 - 212 ALKP = 73 U/L 10 - 125 ALT = 31 U/L AMYL = 744 U/L 500 - 1500 BUN/UREA = 11 mg/dL 7 - 277.9 - 12.0Ca = 9.4 mg/dL 112 mmol/L 109 - 122 Chloride = 110 - 320 257 mg/dL CHOL = 0.5 - 1.8CREA = 1.4 mg/dL GGT < < 0 U/L 0 - 11 97 mg/dL 74 - 143GLU = LIPA = PHOS = 1120 U/L 200 - 1800 4.0 mg/dL 2.5 - 6.83.5 - 5.84.7 mmol/L Potassium = 144 - 160 153 mmol/L Sodium = 0.3 mg/dL0.0 - 0.9TBIL = TP =  $6.0 \, \text{g/dL}$ 5.2 - 8.2GLOB = 2.5 - 4.52.8 g/dL ALB/GLOB = 1.1 BUN/CREA = 8 Na/K =33 303 mmol/kgOSM calc =

PCV=49% TS= 6.8g/dl (serum norm)

5/7/2015 V (b) (6)

May 7, 2015 10:20 AM Staff: (b)

Weight : 36.60 kilograms

B:Billing, C:Med note, CB:Call back, CK:Check-in, CM:Communications, D:Diagnosis, DH:Declined to history, E:Examination, ES:Estimates, I:Departing instr, L:Lab result, M:Image cases, P:Prescription, PA:PVL Accepted, PB:problems, PP:PVL Performed, PR:PVL Recommended, R:Correspondence, T:Images, TC:Tentative medI note, V:Vital signs

(b) (6)

Page 20 of 30

Client: (b) (6)
Phone: (b) (6)
Address: (b) (6)

Patient: (b) (6)
Species: Canine
Age: 6 Yrs. 2 Mos.

**Breed:** Retriever, Golden **Sex:** Neutered Male

Color: Blonde

Date Type Staff History

Temperature : 102.4
Pulse : 100
Respiration : pant

mm pk, crt <2s

5/7/2015 L

|           | results from    |                 |
|-----------|-----------------|-----------------|
|           | Requisition ID: |                 |
|           | Result          | Reference Range |
| HCT =     |                 | 37.3 - 61.7     |
| HGB =     | 16.3 g/dL       | 13.1 - 20.5     |
| MCHC =    |                 | 32.0 - 37.9     |
| WBC =     |                 | 5.05 - 16.76    |
| NEUT =    | 4.10 K/uL       | 2.95 - 11.64    |
| %NEUT =   | 50.4 %          |                 |
| EOS =     | 0.71 K/uL       | 0.06 - 1.23     |
| %EOS =    | 8.7 %           |                 |
| PLT *     | * 57 K/uL L     | 148 - 484       |
| Retics =  | 21.5 K/uL       | 10.0 - 110.0    |
| %Retics = | 0.3 %           |                 |
| RBC =     | 6.94 M/uL       | 5.65 - 8.87     |
| MCV =     |                 | 61.6 - 73.5     |
| MCH =     | 23.5 pg         | 21.2 - 25.9     |
| RDW =     | 18.1 %          | 13.6 - 21.7     |
| MPV -     | fL              | 8.7 - 13.2      |
| PDW -     |                 | 9.1 - 19.4      |
| PCT -     | %               | 0.14 - 0.46     |
| LYMPHS =  | 2.88 K/uL       | 1.05 - 5.10     |
| %LYMPHS = |                 |                 |
| MONOS =   | 0.43 K/uL       | 0.16 - 1.12     |
| %MONOS =  |                 |                 |
| BASO =    | 0.02 K/uL       | 0.00 - 0.10     |
| %BASO =   |                 | 3.33            |
|           | ·               |                 |

5/7/2015 C (b)
RADIOGRAPHIC REPORT

RADIOLOGY REPORT - FINAL 05/07/2015

CHIEF COMPLAINT/HISTORY: 5/3/2015. Internal Medicine Assessment: 60 60 is a 2 yo MN golden retriever with episodes of swallowing and what appears to be "air sucking" behavior. ddx include laryngeal, pharyngeal disease, esophageal disease, epiglottal entrapment, epiglottal retroversion, primary GI disease unlikely, neuro disease -functional problem vs focal seizure.

FINDINGS: Three views of the thorax are available for review.

B:Billing, C:Med note, CB:Call back, CK:Check-in, CM:Communications, D:Diagnosis, DH:Declined to history, E:Examination, ES:Estimates, I:Departing instr, L:Lab result, M:Image cases, P:Prescription, PA:PVL Accepted, PB:problems, PP:PVL Performed, PR:PVL Recommended, R:Correspondence, T:Images, TC:Tentative medl note, V:Vital signs

(b) (6)

Page 21 of 30

Date: 4/20/2018 5:17

Client: (b) (6) Phone: (b) (6) (d) Address: (b) (6)

Patient: (b) (6)
Species: Canine
Age: 6 Yrs. 2 Mos.

Color: Blonde

**Breed:** Retriever, Golden **Sex:** Neutered Male

Date Type Staff History

No significant abnormalities are present in the extra-thoracic soft tissues, skeletal structures, pleural and mediastinal spaces, pulmonary and cardiovascular structures, as well as in the visible cranial abdomen.

#### SUMMARY/CONCLUSIONS:

1. Normal thorax with no evidence of megaesophagus.

5/7/2015 CK (b) (6) Drop off for procedure w/ (b) (6) - CXR, chem III, CBC

Reason for Visit: Medicine Procedure

Date Patient Checked Out: 05/07/15 Practice TF

5/6/2015 C (b) (6) COMMUNICATIONS WITH CLIENT

5/6/2015 11:48

Spoke to O and confirmed (b) (6) procedure for tomorrow. Dropping off between 9:30 -10am. Told O no food after midnight and no water after 6am tomorrow. O knows she will not speak to (b) (6) at drop off. She thanked me for calling.

5/3/2015 C (b) (6) IM TREATMENT NEW 5/3/2015

(b)(6)

Internal Medicine Assessment: 60 60 is a 2 yo MN golden retriever with episodes of swallowing and what appears to he "air sucking" behavior. ddx include laryngeal, pharyngeal disease, esophageal disease, epiglottal entrapment, epiglottal retroversion, primary GI disease unlikely, neuro disease -functional problem vs focal seizure

recommend further evaluation including thoracic radiographs, sedated oral exam and endoscopy +/- fluoroscopy and esophagram.

Treatment: no treatment implemented

Recommended Follow-up Care: to return Thursday for further evaluation - chemistry, CBC thoracic radiographs, oral exam and endoscopy

B:Billing, C:Med note, CB:Call back, CK:Check-in, CM:Communications, D:Diagnosis, DH:Declined to history, E:Examination, ES:Estimates, I:Departing instr, L:Lab result, M:Image cases, P:Prescription, PA:PVL Accepted, PB:problems, PP:PVL Performed, PR:PVL Recommended, R:Correspondence, T:Images, TC:Tentative medI note, V:Vital signs

Page 22 of 30 Date: 4/20/2018 5:17 PM

Client: (b) (6)

Phone: (b) (6)

Address: (b) (6)

Patient: (b) (6)
Species: Canine
Age: 6 Yrs. 2 Mos.

**Breed:** Retriever, Golden **Sex:** Neutered Male

Color: Blonde

Date Type Staff History

5/3/2015 C



IM PHYSICAL EXAM Chief Complaint:

History: 6060 is a 3 yo MN golden retriever presenting for further evaluation of episodes that he has been having since he was 9 months old. He was evaluated in May 2014 and lab work and u/s were performed but did not elucidate the cause of his episodes. He was additionally evaluated by 600 and the owner was told the problem was likely neurological but may not be treatable. The owner says the episodes are becoming more frequent and lasting longer. The episodes are described as extending his neck repeatedly and gagging/choking and swallowing. The owner showed a video at the consult and this behavior was witnessed where (b) 69 would swallow hard repeatedly and have continual lip licking with a stridorous noise when breathing. The owner initially thought he had a hard time breathing. He licks the air. These episodes can occur anytime of day or night. It is initiated by drinking and occured in the exam room after drinking water. Eating is not as much of a trigger. He is eating dry food which the owner waters down. The owner has not tried canned food. She doesn't think that the episodes are related to consistency. He does not have episodes when active and out/about. He seems to have episodes when lying down or the owner will wake up and he will be doing this behavior. On the evening of an episode he will snore when sleeping. When he has an episode, 600 heads to the front door to go outside and eat grass. He will intermittently vomit but not with every episode. He has no diarrhea. He is eating well. He seems to be acting normally otherwise. He has been treated with sucralfate, cerenia and pepcid. The cerenia seems to help but doesn't completely resove the signs. He has no travel history. He is currently not receiving any medication. He receives flea and tick prevention. He has no other medical problems reported.

Significant Physical Exam Findings: Mentation: BAR

Temperature: 101.7 Pulse: 100 Respiration: panting MM: Pink/CRT < 1 sec.

Hydration Status: adequate Weight: 36.7 kilograms Body Condition Score: 7.9

Oropharyngeal: minimal dental disease; no lesions noted; normal nasal planum;

normal cervical palpation

Eyes/Ears: clear OU; fundic exam WNL OU; clean AU

Integument: full coat; no ectoparasites Peripheral Lymph Nodes: Normal size

Cardiovascular/Respiratory: no murmur, no arrhythmia, ssp, normal by sounds,

eupneic

B:Billing, C:Med note, CB:Call back, CK:Check-in, CM:Communications, D:Diagnosis, DH:Declined to history, E:Examination, ES:Estimates, I:Departing instr, L:Lab result, M:Image cases, P:Prescription, PA:PVL Accepted, PB:problems, PP:PVL Performed, PR:PVL Recommended, R:Correspondence, T:Images, TC:Tentative medI note, V:Vital signs

(b) (6)

Page 23 of 30

Client: (b) (6)

Phone: (b) (6)

Address: (b) (6)

Patient: (b) (6)
Species: Canine
Age: 6 Yrs. 2 Mos.

Breed: Retriever, Golden Sex: Neutered Male

Color: Blonde

| Date Type     | Staff   | History   |
|---------------|---------|---|
|               |         | Abdominal Palpation: There was no obvious mass or organomegaly, and the abdomen was non-painful.  Urogenital: neutered male; no prepucial d/c  Musculoskeletal/neurologic: Normal ambulation 4; weak gag; remaining CN WNL;  CP WNL; A complete neurologic and orthopedic exam was not performed.                                       |
|               |         | Lab Work: none performed today  Radiographic Findings: none performed today   |
| 5/3/2015 CK   | (b) (6) | Reason for Visit: Recheck Date Patient Checked Out: 05/03/15 Practice   |
| 11/21/2014 C  | (b)     | COMMUNICATIONS WITH CLIENT 11/21/2014 13:54 SWO - Myasthenia gravis test was negative, and so the next step for 60 60 would be an esophageal scope to determine the cause for his clinical signs. Owner thankful, will call and schedule with IM after thanksgiving.  |
| 11/14/2014 CK | (b) (6) | swallowing issues Reason for Visit: Consult Date Patient Checked Out: 11/14/14 Practice   |
| 5/31/2014 C   | (b) (6) | IM TREATMENT NEW 5/31/2014  Internal Medicine Assessment: (b) (6) is a 2 yo MN golden retriever with usual episodes of swallowing and what appears to he "air sucking" behavior. ddx include laryngeal, pharyngeal disease, esophageal disease, primary GI disease, neuro disease -functional problem vs focal seizure  Chemistry - NSF |
|               |         | CBC - NSF T4: WNL  No evidence of endocrine or metabolic disease based on screening labs.   |

B:Billing, C:Med note, CB:Call back, CK:Check-in, CM:Communications, D:Diagnosis, DH:Declined to history, E:Examination, ES:Estimates, I:Departing instr, L:Lab result, M:Image cases, P:Prescription, PA:PVL Accepted, PB:problems, PP:PVL Performed, PR:PVL Recommended, R:Correspondence, T:Images, TC:Tentative medl note, V:Vital signs

(b) (6)

Page 24 of 30

Client: (b) (6) Phone: (b)(6)Address: (b)

Patient: Species: Canine Age: 6 Yrs. 2 Mos.

Breed: Retriever, Golden Sex: Neutered Male

Color: Blonde

Date Type Staff **History** 

Treatment: no treatment implemented at this time

Recommended Follow-up Care: recheck after owner discusses steps with insurance company - to consider chest radiographs, neuro consult, sedated oral exam and endoscopy

5/31/2014 C

(b)(6)

COMMUNICATIONS WITH CLIENT

5/31/2014 11:29

Spoke with owner and relayed that blood results are all normal, owner would like to speak with insurance prior to scheduling appt. next steps could be to get neuro consult, sedated oral exam and endoscopy

5/31/2014 L

Hematology results from | (b)(6) Requisition Posted Final ID: Reference Range Test Result HCT 46 % 36 - 60HGB 15.9 g/dL 12.1 - 20.330 - 38MCHC 34.6 g/dL 8.1 10<sup>3</sup>/uL 4.0 - 15.5WRC 0 - 3Bands 0 % 6.3 10<sup>6</sup>/uL 4.8 - 9.3RBC 58 - 79 MCV 73 fL MCH 25.2 pg 19 - 28Platelet C 158 10<sup>3</sup>/uL L 170 - 400Platelet E **ADEQUATE** ADEQUATE -60 - 77 12 - 30 Neutrophil 49 % L 46 % H Lymphocyte **4** % 3 - 10Monocytes 2 - 10 Eosinophil 1 % L Basophils 0 % 0 - 1 Absolute N 3969 /uL 2060 - 10600 Absolute B 0 /uL 0 - 150Absolute L 3726 /uL 690 - 4500324 /uL 0 - 840Absolute M 0 - 120081 /uL Absolute E Profile: CBC Ascn: (b) (6)

Platelet count reflects the minimum number due to platelet clumping.

5/31/2014 L

Chemistry results from

(b)(6) Requisition

B:Billing, C:Med note, CB:Call back, CK:Check-in, CM:Communications, D:Diagnosis, DH:Declined to history, E:Examination, ES:Estimates, I:Departing instr, L:Lab result, M:Image cases, P:Prescription, PA:PVL Accepted, PB:problems, PP:PVL Performed, PR:PVL Recommended, R:Correspondence, T:Images, TC:Tentative medl note, V:Vital signs

(b)(6)

Page 25 of 30

Date: 4/20/2018 5:17

Client: (b) (6)

Phone: (b) (6)

Address: (b) (6)

Patient: (b) (6)
Species: Canine
Age: 6 Yrs. 2 Mos.

**Breed:** Retriever, Golden **Sex:** Neutered Male

Color: Blonde

Date Type Staff History

Posted Final ID: (b) (6) Test Result 3.5 g/dLALB 42 U/L ALKP ALT 28 U/L AMYL 515 U/L 20 U/L AST BUN/UREA 14 mg/dL 11.1 mg/dL Ca Chloride 109 mEq/L 298 mg/dL CHOL CK 40 U/L L CREA 1.2 mg/dL 6 U/L GGT 91 mg/dL GLU 428 U/L LIPA 1.7 mEq/L Mg 4.0 mg/dL PHOS Potassium 4.8 mEq/L Sodium 145 mEq/L TBIL 0.1 mg/dL5.9 g/dL ΤP TRIG 113 mg/dL GLOB 2.4 g/dL A/G Ratio 1.5 Ratio 12 Ratio B/C Ratio

92 - 324 59 - 895 0.5 - 1.6 1 - 12 70 - 138 77 - 695 1.5 - 2.5 2.5 - 6.0 3.6 - 5.5 139 - 154 0.1 - 0.3 5.0 - 7.4 29 - 291 1.6 - 3.6 0.8 - 2.0 4 - 27

Reference Range

2.7 - 4.4

5 - 131

12 - 118

15 - 66

6 - 31

290 - 1125

8.9 - 11.4

102 - 120

5/31/2014 L

Endocrinology results from (b)(6)
(b)(6) Requisition ID: (b)(6) Posted Final
Test Result Reference Range
T4 1.6 ug/dL 0.8 - 3.5
Ascn: (b)(6) Profile: Total T4

5/31/2014 L

Miscellaneous results from (b)(6)

(b)(6) Requisition ID: (b)(6) Posted Final

Ascn: (b)(6) Profile: Superchem

RE: 1050 Na/K Ratio 30

RE: 1050 Na/K Ratio 30 RE: 11067 Comment

Hemolysis 1+. No significant analyte interference.

5/30/2014 C

(b)(6)

**ULTRASOUND REPORT NEW** 

B:Billing, C:Med note, CB:Call back, CK:Check-in, CM:Communications, D:Diagnosis, DH:Declined to history, E:Examination, ES:Estimates, I:Departing instr, L:Lab result, M:Image cases, P:Prescription, PA:PVL Accepted, PB:problems, PP:PVL Performed, PR:PVL Recommended, R:Correspondence, T:Images, TC:Tentative medI note, V:Vital signs

(b)(6)

Page 26 of 30

Client: (b) (6)

Phone: (b) (6)

Address: (b) (6)

Patient: (b) (4)
Species: Canine
Age: 6 Yrs. 2 Mos.

Breed: Retriever, Golden Sex: Neutered Male

# of

Color: Blonde

Date Type Staff History

Referring Vet: Hospital:

ULTRASONOGRAPHIC FINDING:

Films:

Written: 5/30/2014

Liver The liver appeared diffusely normal; the liver margins were smooth.

Gallbladder The gall bladder appeared normal-the visible biliary tree is not dilated.

Spleen The spleen appeared normal.

Right Kidney The right kidney had good corticomedullary distinction; Smooth capsule; there were no nephroliths and the renal pelvis was not dilated. The right kidney measured: 6.73 cm

Left Kidney The left kidney had good corticomedullary distinction, Smooth capsule; there were no nephroliths and the renal pelvis was not dilated. The left kidney measured: 6.55 cm

Urinary Bladder The urinary bladder appeared normal; no urolith or masses seen.

Right Adrenal The right adrenal was normal size and shape measuring: 0.45 cm

Left Adrenal The left adrenal was normal size and shape measuring: 0.54 cm Stomach The stomach appeared normal and empty of ingesta

Small Intestines The small intestine appeared normal in layering and thickness measuring 0.51 - duodenum

Colon The colon appeared normal.

Pancreas The pancreatic region appeared normal.

Lymph Nodes There was no obvious mesenteric or sublumbar lymphadenopathy.

Prostate Appeared small and symmetrical for a neutered male.

Uterus

Testicles Not visualized - neutered.

Ovaries

Additional Comments: There was no free fluid noted. There were no overt abnormalities noted to explain patient's clinical signs.

5/30/2014 C

(b) (6)

IM TREATMENT NEW 5/30/2014

Internal Medicine Assessment: 66 is a 2 yo MN golden retriever with usual episodes of swallowing and what appears to he "air sucking" behavior. ddx include

B:Billing, C:Med note, CB:Call back, CK:Check-in, CM:Communications, D:Diagnosis, DH:Declined to history, E:Examination, ES:Estimates, I:Departing instr, L:Lab result, M:Image cases, P:Prescription, PA:PVL Accepted, PB:problems, PP:PVL Performed, PR:PVL Recommended, R:Correspondence, T:Images, TC:Tentative medI note, V:Vital signs

(b) (6)

Page 27 of 30

Client: (b) (6)

Phone: (b) (6)

Address: (b) (6)

Patient: (b) (6)

Species: Canine

Age: 6 Yrs. 2 Mos.

**Breed:** Retriever, Golden **Sex:** Neutered Male

Color: Blonde

Date Type Staff History

laryngeal, pharyngeal disease, esophageal disease, primary GI disease, neuro disease -functional problem vs focal seizure

Treatment: no treatment implemented at this time

Recommended Follow-up Care: pending lab results; consider fluroscopy, sedated oral exam and endoscopy with neuro exam prior.

5/30/2014 C

(b) (6)

IM PHYSICAL EXAM NEW 5/30/2014 22:58

Presenting Complaint:

History: (b) (6) is a 2 yo MN golden retriever presenting for episodes that the owner describes and extending his neck repeatedly and gagging/choking. The owner initially thought he had a hard time breathing. He licks the air. These episodes can occur anytime of day or night. It is not associated with eating or drinking specifically but does occur after drinking. He seems to have episodes when lying down or the owner will wake up and he will be doing this behavior. When he has an episode, (b) (6) heads to the front door to go outside and eat grass. He will intermittently vomit but not with every episode. He has no diarrhea. He used to have diarrhea until his diet was switched to natural balance fish and sweet potato. He has been treated with sucralfate, cerenia and pepcid. The cerenia seems to help but doesn't completely resove the signs. These episodes seemed to start when (b) (6) was 9 mo old and has been progressively more frequent. The last 1-2 weeks he is having daily signs. He has no travel history. He is currently not receiving any medication. He receives flea and tick prevention. He has no other medical problems reported.

Mentation: BAR

Temperature: 102 Pulse: 100 Respiration: panting MM: Pink/CRT < 1 sec.

Hydration Status: adequate Weight: 37.3 kilograms Body Condition Score: 7.9

Oropharyngeal: minimal dental disease; no lesions noted; normal nasal planum;

normal thyroid palpation

Eyes/Ears: clear OU; fundic exam WNL OU; clean AU

Integument: full coat; no ectoparasites Peripheral Lymph Nodes: Normal size

Cardiovascular/Respiratory: no murmur, no arrhythmia, ssp, normal by sounds,

eupneic

Abdominal Palpation: There was no obvious mass or organomegaly, and the

B:Billing, C:Med note, CB:Call back, CK:Check-in, CM:Communications, D:Diagnosis, DH:Declined to history, E:Examination, ES:Estimates, I:Departing instr, L:Lab result, M:Image cases, P:Prescription, PA:PVL Accepted, PB:problems, PP:PVL Performed, PR:PVL Recommended, R:Correspondence, T:Images, TC:Tentative medI note, V:Vital signs

(b) (6)

Page 28 of 30

Client:
Phone:

Address: (b) (6) (b) (6)

Patient: (b) (6)
Species: Canine
Age: 6 Yrs. 2 Mos.

**Breed:** Retriever, Golden **Sex:** Neutered Male

Color: Blonde

| Date Type    | Staff   | History  |
|--------------|---------|--|
|              |         | abdomen was non-painful. Urogenital: neutered male; no prepucial d/c Musculoskeletal/neurologic: Normal ambulation 4; weak gag; remaining CN WNL; CP WNL; A complete neurologic and orthopedic exam was not performed. Rectal: Normal  |
|              |         | Lab Work: cbc, superchem, T4 pending to (b) (4)  |
|              |         | Radiographic Findings: none performed  |
| 5/30/2014 I  | (b) (6) | b 6 has unusual signs that appear to be a lot of swallowing air. At this time it is not clear why this is happening; however, our plans to further evaluate this include lab work to rule out metabolic abnormalites, Gi malabsorption or thyroid problems. These tests are pending and I will call you when results are available. The next steps would include a neurology consultation, sedated oral exam followed by endoscopy to evaluate his clinical signs +/- chest radiographs. |
| 5/30/2014 V  | (b) (6) | May 30, 2014 12:26 PM Staff: (b)   |
| 5/30/2014 V  |         | May 30, 2014 12:26 PM  |
| 5/30/2014 CK | (b) (6) | Consult for possible scope Reason for Visit: Consult Date Patient Checked Out: 05/30/14 Practice TF  |
| 5/30/2014 L  | (b) (6) | Chemistry results from (b) (6) Services Requisition ID: (b) (6) Posted Final Test Result Reference Range COBALAMIN 442 ng/L 284 - 836 FOLATE 6.9 ug/L 4.8 - 19.0 Ascn: (b) (6) SS MN CANINE  |

5/29/2014 C (b) (6) COMMUNICATIONS WITH CLIENT

(b)(6)

5/29/2014 11:08

swo confirmed 5/30 apt at 1130

B:Billing, C:Med note, CB:Call back, CK:Check-in, CM:Communications, D:Diagnosis, DH:Declined to history, E:Examination, ES:Estimates, I:Departing instr, L:Lab result, M:Image cases, P:Prescription, PA:PVL Accepted, PB:problems, PP:PVL Performed, PR:PVL Recommended, R:Correspondence, T:Images, TC:Tentative medI note, V:Vital signs

Page 29 of 30 Date: 4/20/2018 5:17 PM

Client: (b) (6)

Phone: (b) (6)

Address: (b) (6)

Patient: (b) (6)
Species: Canine
Age: 6 Yrs. 2 Mos.

Breed: Retriever, Golden Sex: Neutered Male

Color: Blonde

| Date Type   | Staff   | History  |
|-------------|---------|--|
| 5/27/2014 C | (b) (6) | RECEPTION ACTIONS NOTE Recevied fax from (b) (6). Placed in box under (b) (6)  |
| 5/27/2014 C | (b) (6) | RECEPTION ACTIONS NOTE ***ADDENDUM 5/27/2014 recv'd fax from (b) (6) and (b) (6) in black bx under (b) (6) ADDENDUM on 5/27/2014 at 12:49:24 from (b) (6) Recv'd fax from (b) (6). Placed in black box under (b) (6) |

B:Billing, C:Med note, CB:Call back, CK:Check-in, CM:Communications, D:Diagnosis, DH:Declined to history, E:Examination, ES:Estimates, I:Departing instr, L:Lab result, M:Image cases, P:Prescription, PA:PVL Accepted, PB:problems, PP:PVL Performed, PR:PVL Recommended, R:Correspondence, T:Images, TC:Tentative medl note, V:Vital signs

(b)(6)

Page 30 of 30

# CARDIOLOGY DIET HISTORY FORM Please answer the following questions about your pet

| Pe   | t's name:  | Owner's name :  |  |  | _ Today's date:                  |                 |  |  |  |
|------|--|---|--|--|----------------------------------|-----------------|--|--|--|
| 1.   |  | nssess your pet's appetite? (mark the p   |  | below that best represents your pet's appetite)  Excellent |                                  |                 |  |  |  |
|      | F  | Poor  |  | Exc  | ellent                           |                 |  |  |  |
| 2.   | □Eats about the  | d a change in your pet's appetite over t<br>same amount as usual ☐Eats les<br>er different foods than usual ☐Other_   | s than usual                                 | ☐Eats more than  | n usual                          |                 |  |  |  |
| 3.   | Over the last few weeks, has your pet (check one)  □Lost weight □Gained weight □Stayed about the same weight □Don't know |   |  |  |                                  |                 |  |  |  |
| 4.   |  | ALL pet foods, people food, treats, sn ease include the brand, specific produ   |  |  |                                  |                 |  |  |  |
|      | Food (include s  | pecific product and flavor) Fo  | orm Am                                       | ount How   | often?                           | Fed since       |  |  |  |
|      |  | own in the table – <mark>please provide enoเ</mark>   |  |  |                                  | exact same food |  |  |  |
|      | Food (inclu  | ude specific product and flavor)  | Form   | Amount   | How often?                       | Fed since       |  |  |  |
|      |  | Chicken, Lentil, & Sweet Potato Adult   |  | 1 ½ cup  | 2x/day                           | Jan 2018        |  |  |  |
|      | 85% lean hambu   |   | microwaved                                   | 3 oz   | 1x/week                          | Jan 2015        |  |  |  |
|      | Pupperoni origina  |   | treat  | 1/2  | 1x/day                           | Aug 2015        |  |  |  |
|      | Rawhide  | 2 2001 112 01   | treat  | 6 inch twist   | 1x/week                          | Dec 2015        |  |  |  |
|      |  |   |  |  |                                  |                 |  |  |  |
|      |  |   |  |  |                                  |                 |  |  |  |
|      |  |   |  |  |                                  |                 |  |  |  |
|      |  |   |  |  |                                  |                 |  |  |  |
|      |  |   |  |  |                                  |                 |  |  |  |
|      | *Any additional di   | liet information can be listed on the bac   | ck of this sheet                             |  |                                  |                 |  |  |  |
| 5.   |  | o you give any dietary supplements to your pet (for example: vitamins, glucosamine, fatty acids, or any other applements)?   □Yes □No If yes, please list which ones and give brands and amounts: |  |  |                                  |                 |  |  |  |
|      |  | Brand   |  |  | ount per day                     |                 |  |  |  |
|      | Taurine  | □Yes □No  |  |  |                                  |                 |  |  |  |
|      | Carnitine  | □Yes □No  |  |  |                                  | <del></del>     |  |  |  |
|      | Antioxidants   | □Yes □No  |  |  |                                  |                 |  |  |  |
|      | Multivitamin<br>Fish oil   | □Yes □No  |  |  |                                  |                 |  |  |  |
|      | Coenzyme Q10   | □Yes □No  |  |  |                                  |                 |  |  |  |
|      | Other (please list   | .).   |  |  |                                  |                 |  |  |  |
|      | Example: Vitamir   |   | ature's Bounty                               |  | 500 mg table                     | ets – 1 per day |  |  |  |
|      |  |   |  |  |                                  |                 |  |  |  |
|      |  |   |  |  |                                  |                 |  |  |  |
| 6.   | ☐ I do not give a  | ny pet's dog/cat food   | lirectly in my pet's<br>n a Pill Pocket or s | similar product  | od                               |                 |  |  |  |
| Inf  | ·  | o be completed by the veterinarian:   |  |  |                                  |                 |  |  |  |
| 1111 |  |   |  |  |                                  |                 |  |  |  |
|      | Current body wei   | ght:kg  | Current                                      | body condition s   | , ,                              | <del></del>     |  |  |  |
|      | Muscle Condition   | n Score: □normal muscle □mild mus   | scle loss                                    |  | VM-FOIA-2019-170₄<br>Severe musc |                 |  |  |  |

From: <u>Hartogensis, Martine</u>

To: Palmer, Lee Anne; Jones, Jennifer L; Rotstein, David; Burkholder, William; Norris, Anne; DeLancey, Siobhan

Cc: McDermott, Patrick

Subject: FW: DCM Comms Going Live Today

Date: Thursday, July 26, 2018 11:59:22 AM

Attachments: <u>image001.jpg</u>

Just a few points from PFI before our webinar today.

#### Martine

**From:** Tabor, Peter [mailto:peter@petfoodinstitute.org]

Sent: Thursday, July 26, 2018 11:38 AM

**To:** Hartogensis, Martine < Martine. Hartogensis@fda.hhs.gov>

**Subject:** RE: DCM Comms Going Live Today

Good morning, Martine. First, thanks for this opportunity to engage with FDA on this issue. As difficult as it can be at times, I think this is positive and consistent with PFI members' commitment to product safety and pet health. The more we can work together and the sooner in the process, the better.

We have a good game of phone tag going so just wanted to send a quick note in case we don't speak before the webinar at 2:00pm.

- Per our conversation, we'll pick up where we left off. I'll start posing the questions we sent o FDA in advance of the 19 July webinar.
- I know we're scheduled for one hour but I imagine there will be a lot of interest, so please advise if you/your colleagues are ok with going longer if necessary hopefully no more than 10-15 minutes past our allotted time.
- One question I'll pose if others don't, perhaps near the end of the webinar, relates to FDA's messaging going forward on this issue. There's a lot of concern among pet food makers that an entire sector (grain-free) and a few ingredients (peas, lentils, legumes and potatoes) have been indicted when it appears that the issue is really about formulation by certain pet food makers since many grain-free diets and/or diets containing the aforementioned ingredients are not implicated. Also, any FDA messaging usually leads to a spike in calls to pet food makers' call centers, even if they don't make the products FDA may be investigating the jerky treats investigation is a perfect example.

That's all for now. I am unavailable until around 1:00pm but feel free to call after that if we need to speak before the webinar at 2:00pm.

#### Regards,

#### Peter



**From:** Hartogensis, Martine < <u>Martine.Hartogensis@fda.hhs.gov</u>>

**Sent:** Thursday, July 19, 2018 7:15 PM

**To:** Tabor, Peter < peter@petfoodinstitute.org >

**Cc:** (b) (6)>; Milton, Nanette < <u>Nanette.Milton@fda.hhs.gov</u>>

**Subject:** RE: DCM Comms Going Live Today

Ok, thanks Peter!

Nanette, can you work with (b) (6) to schedule an hour continuation of the PFI webinar? We got cut off after the first hour...

Looks like Tuesday around 11 might work.

Thanks in advance!!

Martine

**From:** Tabor, Peter < peter@petfoodinstitute.org >

Date: July 19, 2018 at 4:40:25 PM EDT

**To:** Hartogensis, Martine < <u>Martine.Hartogensis@fda.hhs.gov</u>>

Cc: (b) (6)

**Subject:** RE: DCM Comms Going Live Today

Hi, Martine. Sorry this message is coming to you later than expected. If you could let us know whether Tuesday, 24 July in the morning (11:00am ET start time) works for you, I can notify our participants and get it on everyone's calendar.

Thanks again and we'll be in touch.

Regards,

Peter

O: + (b) (6) M: + (b) (6)

**From:** Hartogensis, Martine < <u>Martine.Hartogensis@fda.hhs.gov</u>>

Sent: Thursday, July 19, 2018 11:30 AM

**To:** Tabor, Peter < peter@petfoodinstitute.org > **Subject:** RE: DCM Comms Going Live Today

Hi Peter,

(b) (6)

#### Martine

**From:** Tabor, Peter [mailto:peter@petfoodinstitute.org]

**Sent:** Thursday, July 19, 2018 11:29 AM

**To:** Hartogensis, Martine < <u>Martine.Hartogensis@fda.hhs.gov</u>>

**Subject:** RE: DCM Comms Going Live Today

Sorry about the technical difficulties. GoToMeeting is down around the country, apparently – see below.



Please let me know when you're free to chat. Hopefully we can find time in the next few days to reschedule.

Regards,

Peter



From: Hartogensis, Martine < <a href="mailto:Martine.Hartogensis@fda.hhs.gov">Martine.Hartogensis@fda.hhs.gov</a>>

**Sent:** Thursday, July 19, 2018 9:50 AM

**To:** Tabor, Peter < peter@petfoodinstitute.org > **Subject:** RE: DCM Comms Going Live Today

Welcome, and the epi slides...

Martine

**From:** Tabor, Peter [mailto:peter@petfoodinstitute.org]

**Sent:** Thursday, July 19, 2018 9:42 AM

**To:** Hartogensis, Martine < <u>Martine.Hartogensis@fda.hhs.gov</u>>

**Subject:** RE: DCM Comms Going Live Today

Great - thanks.

Regards,

Peter

O: + (b) (6) M: (b) (6)

**From:** Hartogensis, Martine < <u>Martine.Hartogensis@fda.hhs.gov</u>>

**Sent:** Thursday, July 19, 2018 9:40 AM

**To:** Tabor, Peter < peter@petfoodinstitute.org > **Subject:** RE: DCM Comms Going Live Today

Hi Peter.

Here are the Vet-LIRN slides. I will be sending the epi slides in a bit.

Thanks!!

Martine

**From:** Tabor, Peter [mailto:peter@petfoodinstitute.org]

**Sent:** Thursday, July 19, 2018 9:11 AM

**To:** Hartogensis, Martine < <u>Martine.Hartogensis@fda.hhs.gov</u>>

Subject: RE: DCM Comms Going Live Today

Good morning, Martine. Will you/your FDA colleagues want to present anything on the screen? I recall during our last webinar with you that we could not give you presenter privileges in GoToMeeting – something to do with your IT/firewall, I think. If you want me to put anything on the screen, please send it to me. I have the redacted version of your presentation from June and the public announcement. Thanks.

Regards,

Peter



**From:** Hartogensis, Martine < Martine. Hartogensis@fda.hhs.gov>

**Sent:** Thursday, July 19, 2018 6:57 AM

**To:** Tabor, Peter < peter@petfoodinstitute.org > **Subject:** Re: DCM Comms Going Live Today

Ok, sounds good and thank you!

Martine

**From:** Tabor, Peter < peter@petfoodinstitute.org >

Date: July 18, 2018 at 10:40:10 PM EDT

**To:** Hartogensis, Martine < <u>Martine.Hartogensis@fda.hhs.gov</u>>

**Subject:** Re: DCM Comms Going Live Today

Thanks, Martine. Most participants PFI producer members participants are SMEs, with a few corporate/legal reps in the mix. I really want this webinar to focus on the science behind FDA's notice and got broad agreement from members during our prep for this meeting today.

Sent using OWA for iPhone

From: Hartogensis, Martine < <a href="mailto:Martine.Hartogensis@fda.hhs.gov">Martine.Hartogensis@fda.hhs.gov</a>>

**Sent:** Wednesday, July 18, 2018 7:16:01 PM

**To:** Tabor, Peter

**Subject:** RE: DCM Comms Going Live Today

Hi Peter,

Thank you so much for the list. Here are the folks invited from CVM:

Bill Burkholder

Siobhan DeLancey

Dave Rotstein

Pat McDermott

Jennifer Jones

Lauren Carey

Anne Norris

Lee Anne Palmer

David Edwards

Sarah Nemser

Janice Steinschneider

John Baker

Eric Nelson

Neal Bataller

Also, I recognize a few names on your list, but can you tell me (in general) if the PFI participants are mainly SMEs or leadership? We just want to get an idea of our audience.

Thanks very much in advance!

Martine

**From:** Tabor, Peter [mailto:peter@petfoodinstitute.org]

**Sent:** Wednesday, July 18, 2018 4:58 PM

**To:** Hartogensis, Martine < <u>Martine.Hartogensis@fda.hhs.gov</u>>

**Subject:** RE: DCM Comms Going Live Today

Good afternoon, Martine. Attached is a list of PFI member participants in tomorrow's webinar. Also attached is the proposed agenda and the questions we sent you earlier, just for reference.

Did you already send us a list of FDA participants in the webinar? If not, can you send it this afternoon/evening?

Thanks and we look forward to the call.

Regards,

#### Peter

O: (b) (6) M: (b) (6)

From: Hartogensis, Martine < <a href="Martine.Hartogensis@fda.hhs.gov">Martine.Hartogensis@fda.hhs.gov</a>>

**Sent:** Monday, July 16, 2018 9:29 PM

**To:** Tabor, Peter < peter@petfoodinstitute.org > **Subject:** RE: DCM Comms Going Live Today

Hi Peter!

Looks great! Looking forward to our meeting Thursday!

Martine

From: Tabor, Peter < peter@petfoodinstitute.org >

**Date:** July 16, 2018 at 2:17:16 PM EDT

**To:** Hartogensis, Martine < <u>Martine.Hartogensis@fda.hhs.gov</u>>

#### **Subject:** RE: DCM Comms Going Live Today

Good afternoon, Martine. Not sure if you're still in Denver or on your way home – I hope the AVMA meeting went well. I wanted to get your input on a draft agenda for the Thu webinar, to make the most of everyone's time.

#### Proposed Agenda

- Welcome, introductions and PFI anti-trust policy reminder PFI, FDA (10 minutes)
- Overview of the issue, including the FDA notice and the data FDA presented to PFI in June FDA (30 minutes, including Qs from PFI)
- Review of questions PFI sent to FDA for the webinar PFI, FDA (50 minutes)
- Open Q&A PFI, FDA (20 minutes)
- Conclusion and adjourn (10 minutes)

Please take a look and reply to me at your earliest convenience (today if possible) with thoughts or suggested tweaks. Thanks and safe travels home.

Regards,

#### Peter

O: + (b) (6) M: + (b) (6)

**From:** Hartogensis, Martine < <u>Martine.Hartogensis@fda.hhs.gov</u>>

Sent: Thursday, July 12, 2018 11:11 AM

**To:** Tabor, Peter < peter@petfoodinstitute.org > **Subject:** RE: DCM Comms Going Live Today

Hi Peter,

Yes, let's touch base. I am in a meeting until 12 and can call you then. Does that work for you?

Martine

**From:** Tabor, Peter [mailto:peter@petfoodinstitute.org]

Sent: Thursday, July 12, 2018 10:45 AM

**To:** Hartogensis, Martine < <u>Martine.Hartogensis@fda.hhs.gov</u>>

**Subject:** Re: DCM Comms Going Live Today

Thanks for the heads-up, Martine. Very kind of you. My colleagues and I will review the info and I'll be in touch this afternoon.

I was under the impression that our webinar next week would inform FDA's and pet food makers' understanding of the issue, perhaps before any public messaging was issued. So this is

a little concerning. I imagine the public reaction might be quite severe and impact products that aren't implicated by FDA. Hopefully we can chat this afternoon. Thanks again for reaching out.

#### Sent using OWA for iPhone

**From:** Hartogensis, Martine < <u>Martine.Hartogensis@fda.hhs.gov</u>>

**Sent:** Thursday, July 12, 2018 10:34:41 AM

**To:** Tabor, Peter

**Subject:** DCM Comms Going Live Today

Hi Peter,

I just left you a VM. I am attaching the DCM comms materials that will be going live today. Please feel free to share them with your members and let me know if you have any questions.

Martine

Martine Hartogensis, DVM FDA Center for Veterinary Medicine Deputy Director, Office of Surveillance & Compliance (240) 402-7178 From: <u>Hartogensis, Martine</u>

To: Palmer, Lee Anne; Jones, Jennifer L

 Cc:
 Rotstein, David; Norris, Anne; Burkholder, William

 Subject:
 FW: DCM Information - Champion Petfoods

 Date:
 Tuesday, August 21, 2018 2:52:58 PM

Attachments: Jim Wagner vCard.vcf

Hi Lee Anne,

So sorry to bug you again! Anyway, just wondering if

(b)(5)

Many thanks in advance!

Martine

**From:** Jim Wagner [mailto:JWagner@championpetfoods.com]

**Sent:** Tuesday, August 21, 2018 1:02 PM

To: Hartogensis, Martine < Martine. Hartogensis@fda.hhs.gov>

**Subject:** DCM Information - Champion Petfoods

Dr. Hartogensis,

Good morning. I was speaking with Peter Tabor this morning regarding the DCM investigation.

I'm wondering if you could share with me any information regarding

b) (4

(b)

(4)

Thanks very much for your consideration.

Kind regards,

#### Jim Wagner

VP | Quality Assurance & Regulatory Champion Petfoods USA Inc



12871 Bowling Green Rd. | Auburn, Kentucky, United States | 42206



The information contained in this message is confidential and is intended for the addressee only. If you have received this message in error or there are any problems please notify the originator immediately. The unauthorized use, disclosure, copying or alteration of his message is strictly forbidden.

From: <u>Hartogensis, Martine</u>

To: <u>Jones, Jennifer L; Burkholder, William; Palmer, Lee Anne; Rotstein, David</u>

Cc: Norris, Anne

Subject: FW: Feedback on the September 4 webinar

Date: Monday, September 10, 2018 7:58:14 AM

Attachments: Petfood Industry CDM Webinar Questions.xlsx

#### Good Morning!

Just passing these questions along FYI that were sent in last week following the pet food industry.com webinar. Just some issues to consider in the DCM investigation. (b) (5)

Martine

From: Debbie Phillips < DPhillips@wattglobal.com>

Sent: Friday, September 07, 2018 4:46 PM

To: pfit nutrition <pfitnutrition@gmail.com>; Freeman, Lisa <Lisa.Freeman@tufts.edu>; Hartogensis,

Martine <Martine.Hartogensis@fda.hhs.gov>
Cc: Norris, Anne <Anne.Norris@fda.hhs.gov>
Subject: Feedback on the September 4 webinar

Hello Greg, Lisa and Martine:

Thank you again for being part of our webinar on Tuesday. It garnered what I believe are record numbers in every category in terms of the webinars we organize:

Total Registrants = 683 Live Attendees = 360 Survey Responses = 165

Typically our webinars draw about 200-300 registrants, with live participation at 30-40%. So these results show what an important topic this is for the pet food industry.

I'm not sure how the survey response rate ranks; I can tell you that the responses showed overwhelmingly that the topic was relevant or very relevant to respondents, and they were satisfied to very satisfied with the webinar.

We also received what I believe is a record number of questions and comments during the webinar: 97! That's why I couldn't get to all of them ... but I am sharing them here in the attached spreadsheet. I color-coded them for the person I thought was most appropriate (if the questioner didn't specify the speaker) or as general comments or questions that were answered during the webinar. (Sorry, I tried sorting according to the color but my Excel skills only go so far!)

I don't necessarily expect you to answer the ones directed to you, but I hope you might find them

helpful as you continue to study this issue or if you write about it.

Please let me know if you have any questions. Thanks again!

Have a good weekend, Debbie

DEBBIE PHILLIPS-DONALDSON

Editor-in-Chief, Petfood Industry/Petfood Forum

www.PetfoodIndustry.com

Watt Global Media

Office: +1.815.966.5424

Mobile: (b) (6)

dphillips@wattglobal.com

Skype: (b) (6)

www.gotomeet.me/DebbiePhillipsDonaldson

#### Register soon for upcoming Petfood Forum conferences!

Petfood R&D Showcase (Kansas State University, Manhattan, Kansas): October 9-11

Petfood Forum and Petfood Innovation Workshop 2019: April 29-May 1

Petfood Forum Europe 2019: June 13

Visit www.PetfoodForumEvents.com

## Petfood Industry Webinar. 180904. FDA p



# (b) (4)

# (b) (4)

# ossible dog food link to cardiomyopathy - Question & Answer

Blue = Hartogensis Green = Freeman Purple = Aldrich Orange = General questions/comments Black = Already

## **Question Asked**

Potatoes have been sold at very high levels for many more years than Grain Free. How can potatoes be separated out and questioned differently since they have been sold for many more years and no evident concern? Maybe solve quicker and

What percentage of the dogs with normal taurine levels had both whole blood and plasma taurine tested.

Can you elaborate on the soluble fiber-taurine interaction? Would insoluble fiber generate the same effect?

When Dr. Aldrich said potatoes are playing some part in this -It it white and or sweet potatoes?.

Can you ask Dr. Freeman about her research in this, her survey she is asking companies to fill out, and how this data will be reported?

For Greg - could he make an estimate on the highest level of legumes to be recommended in a product?

should we carefully advise use of grain free diets for apparently "at risk" breeds/types? Esp. for dogs where grain free is human choice rather than canine need.....

For Dr. Freeman: In the study that found Golden Retrievers and Cocker Spaniels had taurine deficiency, was this thought to be a genetic issue? Goldens are not usually mentioned in the list of "typical breeds", but Cocker Spaniels are. Also, you

Can Dr. Hartogenesis repeat the number of cases again and what the break out is? She went really fast. Thank you

Is there an increasing trend of case reporting after FDA announcement?

Will FDA take further steps regards this issue? If yes, what the timeline will be?

I represent a vet centric whole food nutrition company and we make both grain and grain free recipes made with real food. Our nutritionist learned about the issue through UC Davis 6 months ago. At that time we tested a cohort of dogs on our beef

Sorry - I meant potatoes are the second ingredient.

We have also failed to see any cardiac issues in year long feeding trials an in our almost 8 years of food production in whole food recipes.

Isn't ingredient quality (ie: meal vs real USDA certified meat) a primary factor in amino acid nutrition?

Have any cases involved commercially prepared fresh, whole food diets?

What about working with companies that make grain free diets that do not have this issue? We'd be interested in working with the FDA.

Has anyone looked at the source of Taurine used in these cases? You can get taurine from China for less than half the cost from japan or NZ.

How many companies involved? I hav ebeen told it only involves 3 companies?

Please define a "Boutique diet?"

Please define a "bag diet?"

With 6 of the top selling 7 formulas sold in US being grain free wouldn't you exppect a higher number affected formulas being grain free?

Do you think this can have anything to do with the potential lectin content of these foods as this can affect the absorption of nutrients?

Dr. Aldrich - with the rise now of the veggie and vegan recipes aren't you afraid that these kind of health problems due probably to some misformulation will occur more frequently? Because grain free just open the door to these new type of

Does this still appear to be fairly breed specific

Amy cases of mitral valve disease associated with these diets

Are there new varieities of legumes being grown & used

Was the taurine source looked at in the diet formulas? I am wondering if there may be an improvement with taurine supplementation in the diet vs taurine coming from the ingredients.

For the dogs taurine, was whole blood, serum or both tested?

Where are the recommendations Dr. Freeman discussed posted?

is the current sample size statistically significant?

How many dogs eat grain-free diets or diets with a lot of legume seeds in them?

I am not sure exactly how to phrase this but how often are the dieitary needs of dogs and cats tested? Every couple years to address any changes of need? ie Taurine levels

dietary needs in commercial pet food that is

Also being commercial frozen raw pet food doesnt have things like Legumes and are very high in organ meat - how dies this effect the Taurine issue?

I get a lot of question from my customers that many vets aren't getting the nutrition training they need. Very Hills and RC centered. Any comments on that? Do they have the wrong idea?

Do you have a recommendation for dog owners feeding exotic/grain free/legumes at the moment?

Do you have any figures for this from other countries? For example the Uk, where grain free is very popular at the moment

does chicken meal have lower leaves of taurine and methionine than chicken by-product meal

Does this reflect in any way on products that have passed AAFCO feeding trials for maintenance that are now correlated with DCM? Are AAFCO feeding trials adequate to identify this type of issue?

Will Dr. Freeman please define "boutique"

Is Dr. Aldrich saying that formulating via the "nutrient levels" method not sound??

he seems to be saying that if they haven't done feeding trials, this is where we are going to end up?

Is there a direct correlation between pulses and potatoes with DCM? A recent Washington Post article seemed to point more towards pulses/legumes rather than potatoes.

Is this limited to the US? Any reports coming from Europe?

Pending more information, is there any reason not to supplement with L-Taurine and L-Carnitine? Any feedback on the dosing for dogs?

- 1) What is a high level of pulse / legume ingredient in a dog food?
- 2) Diets fed to case animals any difference is case numbers between diets containing whole pulses vs pulse fractions (whole peas vs pea protein for example)

Dr. Aldrich mentioned increased fermentation in the colon and I wondered if anyone is studying that potential connection?

Has this webinar been submitted for veterinary CE units?

if rendered meal is a potential issue because of variability of amino acids, is fresh meats that are lightly cooked a better source? fresh cooked pet foods using muscle meats that are not rendered meals may be fine. please make a comment on

talking to vets will only get the vet to suggest a diet that they sell....this isn't necessarily the answer

Are veterinarian able to give the right nutritional advice, knowing that most veterinarian are not nutritionists, and had very limited nutrition training in vet school

Potatoes are not legumes or pulses. They are tubers, also considered nightshades. Are we confident they are also included in this or do the potato foods being investigated also include legume ingredients?

What do we know about the type of protein in the diets investigated? Could the problem be that legumes are very high in protein and so the protein levels of these foods are high but the MEAT protein is not? Wouldn't that cause a deficiency in an

please define "Boutique diet"

define "typical ingredients"

are pet food manufacturers required to test a breakdown of animo acids along with their protein content?

what percent of those ~150 were potato based and not legume/pulse based?

sounds like youre saying validation by feed trials is even more important, yes?

Sounds like diet VARIATION might be an easy recommendation. should we make that one?

Jennifer, Does anyone of them know the taurine value in those kind of diets?

if a pet owner has a dog breed that is predisposed to DCM (great dane or boxer, for instance), and they are feeding a grain free diet, would it be recommended to have the dog tested even if the dog has not shown any signs of illness and "appears"

Could there be a role played by solanine or saponin that come from tubers and legumes?

Do we foresee this causing AAFCO to change their nutrient level recommendations for any of the amino acids?

Can you give an example of a exotic, boutique, bag diet...ingredients etc that you reference that were involved in the cases reported as possible association to DCM

With the multitude of "grain free" diets available...what would your message be to the public about the grain free diets that are being fed to date and how to choose a grain free diet

Has a link to Selenium availability been studied deeply as research has found that selenium availability is often decreased by certain processing steps?

Is this study only related to kibble foods? Has there been a link to DCM to real, whole peas, or just pea derivatives used in kibble? If so, what's the maximum percentage of real peas you'd recommend having in a recipe?

Many veterinarians have no idea about foods and are not aware of the recent issues being discussed today? What then.

Does the FDA data support Dr. Freeman's assessment that smaller companies and exotic ingredients are implicated?

For the prospective study, is the food and biological (blood, feces, urine) just analyzing for taurine or also for all the sulfur amino acids, carnitine, betaine, choline, B6, B12, and folic acid? All of these participate in sulfur amino acid metabolism. Are other attributes of the animal being examined as well, specifically: estimate of body fat, age, level of exercise, and genetic (rather than pheotypic) evaluation.

When FSMA was implemented most companies moved to using greater temperatures to mitigate bacterial contamination, has anyone considered that we seriously ramped up heat damaged protein because of this? Does everyone understand that It appears that whole blood and plasma taurine are the primary measures being used to assess taurine status, but these values do not appear to correlate with DCM in many cases. Are there any other biomarkers of taurine status or taurine-Given the variability in taurine status in cases vs. controls (similar to Dr. Freeman's statement - many cases are not taurine responsive), what other nutrients may be involved?

Given this issue, what is the chance that AAFCO will work on providing a taurine recommendation for dogs in the future? It is unknown why the taurine-responsive DCM publications from the early 2000's were apparently ignored by AAFCO. Will it be

Have one specific diet or company been common in these cases?

Question for Dr Freeman please: May I ask the age of the dogs which have DCM but not Taurine deficient

Question for Dr Aldrich please: Would adding Taurine to the diet help when some dogs are showing a good or high level of Taurine in testing?

Since grain free canine diets are so popular, wouldn't is be reasonable to assume that its not unusual for the majority of the diets to be grain free?

Hi Umesh from India, what was approximate duration of feeding grain free diets in affected dogs before developing DCM Thank you

Has the FDA or cardiac vets rules out genetics in the cases being discussed? Thanks

AAFCO doesn't list taurine as an essential nutrient for dogs--you said that you looked at the foods and they weren't taurine deficient. What does that mean?

In regards to added legumes, is alfalfa considered one of the suspect ingredients?

It has been recommended that whole blood taurine levels are preferred over plasma taurine levels. UC Davis is one lab that does these however there is another lab that prefers 'plasma' as the sample of preference based on the equipment being Do those patients w/ 'diet associated DCM' that have normal or high taurine levels respond to taurine supplementation in reagrds to the DCM changes?

what do you mean by Typical ingredient foods to go back to?

A lot of foods with grain have peas and pea protein also, so it depends on the %, and they would have lower % most likely?

are some meat proteins that are better than others for Taurine production.

i don't think you can label just the small manufacturers, because large ones also use exotic ingredients.

no way, Vet's will suggest Hill's and Royal Canin before better foods with better ingredients. Vets have just started to get involved with foods in the past few years. I think food is the last thing they are knowledgeable about in my opinion. Question for Dr Martine Hartogensis - Has the FDA looked at other issues that could lead to lower taurine status? For example trace mineral status? Legumes are higher in phytates which can bind minerals and cause similar issues? Also, has Question for Dr Martine Hartogensis: How many of the offending foods actual have supplied analyticals and digestibility information?

would anyone on the staff recommend their friends and family to feed grain free diets using these questionable ingredients? would you recommend them to stop feeding these diets?

, answered during webinar

From: <u>Carey, Lauren</u>

To: Hartogensis, Martine; Jones, Jennifer L; Nemser, Sarah; Palmer, Lee Anne; Rotstein, David

Subject: RE: DCM Comms Going Live Today

Date: Thursday, July 19, 2018 9:27:38 AM

Attachments: PFI - 7-18-2018 DCM Presentation.ppt

Hi Martine,

Slides attached. I'm willing to make any changes. Just let me know.

Thanks, Lauren

From: Hartogensis, Martine

**Sent:** Thursday, July 19, 2018 9:23 AM

**To:** Jones, Jennifer L <Jennifer.Jones@fda.hhs.gov>; Nemser, Sarah <Sarah.Nemser@fda.hhs.gov>; Palmer, Lee Anne <LeeAnne.Palmer@fda.hhs.gov>; Carey, Lauren <Lauren.Carey@fda.hhs.gov>;

Rotstein, David <David.Rotstein@fda.hhs.gov> **Subject:** FW: DCM Comms Going Live Today

Hi!

If you are comfortable and want to send me slides for the webinar today, that would be great. PFI can put them on the shared screen.

Thanks!! Martine

**From:** Tabor, Peter [mailto:peter@petfoodinstitute.org]

**Sent:** Thursday, July 19, 2018 9:11 AM

**To:** Hartogensis, Martine < <u>Martine.Hartogensis@fda.hhs.gov</u>>

**Subject:** RE: DCM Comms Going Live Today

Good morning, Martine. Will you/your FDA colleagues want to present anything on the screen? I recall during our last webinar with you that we could not give you presenter privileges in GoToMeeting – something to do with your IT/firewall, I think. If you want me to put anything on the screen, please send it to me. I have the redacted version of your presentation from June and the public announcement. Thanks.

Regards,

Peter

O: (b) (6) (b) (6)

**From:** Hartogensis, Martine < <u>Martine.Hartogensis@fda.hhs.gov</u>>

**Sent:** Thursday, July 19, 2018 6:57 AM

**To:** Tabor, Peter < peter@petfoodinstitute.org > **Subject:** Re: DCM Comms Going Live Today

Ok, sounds good and thank you!

Martine

**From:** Tabor, Peter < peter@petfoodinstitute.org >

**Date:** July 18, 2018 at 10:40:10 PM EDT

**To:** Hartogensis, Martine < <u>Martine.Hartogensis@fda.hhs.gov</u>>

**Subject:** Re: DCM Comms Going Live Today

Thanks, Martine. Most participants PFI producer members participants are SMEs, with a few corporate/legal reps in the mix. I really want this webinar to focus on the science behind FDA's notice and got broad agreement from members during our prep for this meeting today.

Sent using OWA for iPhone

From: Hartogensis, Martine < <a href="mailto:Martine.Hartogensis@fda.hhs.gov">Martine.Hartogensis@fda.hhs.gov</a>>

**Sent:** Wednesday, July 18, 2018 7:16:01 PM

**To:** Tabor, Peter

**Subject:** RE: DCM Comms Going Live Today

Hi Peter,

Thank you so much for the list. Here are the folks invited from CVM:

Bill Burkholder

Siobhan DeLancev

Dave Rotstein

Pat McDermott

Jennifer Jones

Lauren Carey

Anne Norris

Lee Anne Palmer

David Edwards

Sarah Nemser

Janice Steinschneider

John Baker

Fric Nelson

Neal Bataller

Also, I recognize a few names on your list, but can you tell me (in general) if the PFI participants are mainly SMEs or leadership? We just want to get an idea of our audience.

Thanks very much in advance!

Martine

**From:** Tabor, Peter [mailto:peter@petfoodinstitute.org]

**Sent:** Wednesday, July 18, 2018 4:58 PM

**To:** Hartogensis, Martine < <u>Martine.Hartogensis@fda.hhs.gov</u>>

**Subject:** RE: DCM Comms Going Live Today

Good afternoon, Martine. Attached is a list of PFI member participants in tomorrow's webinar. Also attached is the proposed agenda and the questions we sent you earlier, just for reference.

Did you already send us a list of FDA participants in the webinar? If not, can you send it this afternoon/evening?

Thanks and we look forward to the call.

Regards,

# Peter



**From:** Hartogensis, Martine < <u>Martine.Hartogensis@fda.hhs.gov</u>>

**Sent:** Monday, July 16, 2018 9:29 PM

**To:** Tabor, Peter < peter@petfoodinstitute.org > **Subject:** RE: DCM Comms Going Live Today

Hi Peter!

Looks great! Looking forward to our meeting Thursday!

Martine

**From:** Tabor, Peter < peter@petfoodinstitute.org >

**Date:** July 16, 2018 at 2:17:16 PM EDT

To: Hartogensis, Martine < <a href="Martine.Hartogensis@fda.hhs.gov">Martine.Hartogensis@fda.hhs.gov</a>>

**Subject:** RE: DCM Comms Going Live Today

Good afternoon, Martine. Not sure if you're still in Denver or on your way home – I hope the AVMA meeting went well. I wanted to get your input on a draft agenda for the Thu webinar, to make the most of everyone's time.

# Proposed Agenda

- Welcome, introductions and PFI anti-trust policy reminder PFI, FDA (10 minutes)
- Overview of the issue, including the FDA notice and the data FDA presented to PFI in June FDA (30 minutes, including Qs from PFI)
- Review of guestions PFI sent to FDA for the webinar PFI, FDA (50 minutes)
- Open Q&A PFI, FDA (20 minutes)
- Conclusion and adjourn (10 minutes)

Please take a look and reply to me at your earliest convenience (today if possible) with thoughts or suggested tweaks. Thanks and safe travels home.

Regards,

## Peter



**From:** Hartogensis, Martine < <u>Martine.Hartogensis@fda.hhs.gov</u>>

**Sent:** Thursday, July 12, 2018 11:11 AM

**To:** Tabor, Peter < peter@petfoodinstitute.org > **Subject:** RE: DCM Comms Going Live Today

Hi Peter,

Yes, let's touch base. I am in a meeting until 12 and can call you then. Does that work for you?

Martine

**From:** Tabor, Peter [mailto:peter@petfoodinstitute.org]

Sent: Thursday, July 12, 2018 10:45 AM

**To:** Hartogensis, Martine < <u>Martine.Hartogensis@fda.hhs.gov</u>>

**Subject:** Re: DCM Comms Going Live Today

Thanks for the heads-up, Martine. Very kind of you. My colleagues and I will review the info and I'll be in touch this afternoon.

I was under the impression that our webinar next week would inform FDA's and pet food makers' understanding of the issue, perhaps before any public messaging was issued. So this is a little concerning. I imagine the public reaction might be quite severe and impact products

that aren't implicated by FDA. Hopefully we can chat this afternoon. Thanks again for reaching out.

# Sent using OWA for iPhone

From: Hartogensis, Martine < <a href="mailto:Martine.Hartogensis@fda.hhs.gov">Martine.Hartogensis@fda.hhs.gov</a>>

**Sent:** Thursday, July 12, 2018 10:34:41 AM

**To:** Tabor, Peter

**Subject:** DCM Comms Going Live Today

Hi Peter,

I just left you a VM. I am attaching the DCM comms materials that will be going live today. Please feel free to share them with your members and let me know if you have any questions.

Martine

Martine Hartogensis, DVM FDA Center for Veterinary Medicine Deputy Director, Office of Surveillance & Compliance (240) 402-7178

# 7/18/2018 Database Review DCM Reports as of

# DCM Reports as of 7/12/2018 FDA CVM Update

- 31 reports
- 3 cat reports
- 7 cats reacted, 1 cat died
- 28 dog reports
- 30 dogs reacted, 3 died

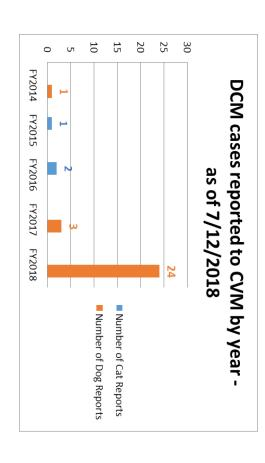

# DCM Reports as of 7/12/2018 FDA CVM Update

- 31 reports discussed in CVM Update
- 28 dog reports

| N  | Range    | Mean     | Dogs         |
|----|----------|----------|--------------|
| 28 | 2.5 - 13 | 7.7      | Age (yrs)    |
| 28 | 11 - 141 | 62.6     | Weight (lbs) |
| Z  | Μ        | F        | Gender       |
| 26 | 14 (54%) | 12 (46%) |              |

# DCM Reports as of 7/18/2018 Review

- 7/12/2018: CVM Update discussing FDA investigation into potential connection between diet and cases of canine heart disease
- 80 new cardiac-type reports received as of 7/18/2018 review
  - 77 cardiac reports, 2 respiratory reports,
     1 GF report did not fully complete report
  - 43 new reports specifically mention DCM in report narrative or within attachments
  - Several other GF food reports through Safety Reporting Portal. Likely reported due to GF diet article, but no cardiac signs.

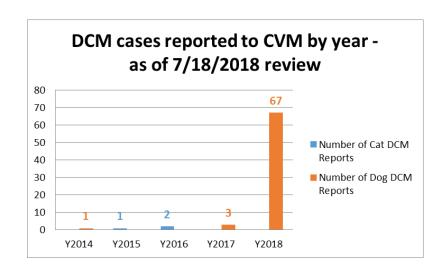

# DCM Reports as of 7/18/2018 Review

- 31 reports discussed in CVM Update
- Additional 43 DCM reports as of 7/18/18
  - Number likely to change as we review medical records
  - More reports coming in
- All new reports are dog reports

| Dogs  | Age (yrs) | Veight (lbs | Gender |          |
|-------|-----------|-------------|--------|----------|
| Mean  | 7.4       | 62.4        | F      | 27 (39%) |
| Range | 1 - 13    | 11 - 145    | М      | 42 (61%) |
| N     | 70        | 66          | N      | 69       |

# DCM Cases Reported to CVM as of 7/18/2018 Review

| Breed                      | Number of Dogs |
|----------------------------|----------------|
| Golden Retriever           | 12             |
| Mixed                      | 12             |
| Labrador Retriever         | 7              |
| Great Dane                 | 6              |
| American Cocker Spaniel    | 3              |
| Bulldog                    | 2              |
| Doberman Pinscher          | 2              |
| French Bulldog             | 2              |
| Saluki                     | 2              |
| Shih Tzu                   | 2              |
| Afghan Hound               | 1              |
| Australian Shepherd        | 1              |
| Basset Hound               | 1              |
| Boxer                      | 1              |
| Bull Terrier               | 1              |
| Chinese Crested - Hairless | 1              |
| Dalmation                  | 1              |
| German Shepherd Dog        | 1              |
| Gordon Setter              | 1              |
| Greyhound                  | 1              |
| Irish Terrier              | 1              |
| Maltese                    | 1              |
| Miniature Pinscher         | 1              |
| Miniature Schnauzer        | 1              |
| Portuguese Water Dog       | 1              |
| Schnauzer (unspecified)    | 1              |
| Shetland Sheepdog          | 1              |
| Standard Poodle            | 1              |
| Vizsla                     | 1              |
| Whippet                    | 1              |
| Unknown                    | 1              |

FDA-CVM-FOIA-2019-1704-000935

# Foods Reported in Canine DCM Cases Received by CVM

| <u>.</u>           | Number of |   | Number of     |
|--------------------|-----------|---|---------------|
| Brands             | Reports   | Flavor of Brand   |               |
| Zignature          | 9         | Kangaroo Formula  | 7             |
|                    |           | Lamb Formula  | 1             |
|                    |           | Venison Formula   | 1             |
|                    | 8         | Salmon Meal & Sweet Potato  | 2             |
| Nature's Domain    |           | Organic Chicken & Pea   | 2             |
| Nature's Domain    |           | Turkey Meal & Sweet Potato  | 2             |
|                    |           | Unknown   | 2             |
|                    | 7         | Kangaroo & Red Lentils  | 5             |
| California Natural |           | Kangaroo & Red Lentils; Venison & Green Lentils                   | 1             |
|                    |           | Venison & Sweet Potato(?)   | 1             |
|                    |           | Coastal Catch   | 2             |
|                    | 7         | Meadow Feast  | 2             |
| Earthborn Holistic |           | Great Plains Feast  | 1             |
|                    |           | Primitive Natural   | 1             |
|                    |           | Unknown   | 1             |
|                    | 6         | Grain Free Large Breed  | 2             |
| 4Health            |           | Grain Free Beef & Potato  | 2             |
| 4nearth            |           | Grain Free  | 1             |
|                    |           | Large Breed Formula (unknown if Grain Free)                       | 1             |
| Blue Buffalo       | 4         | Multiple Blue Buffalo Products                                    | 2             |
| Blue Bullato       |           | Blue Basics Salmon & Potato Adult                                 | 3             |
|                    | 4         | Pacific Stream Canine Formula with Smoked Salmon                  | 1             |
| Taste of the Wild  |           | Sierra Mountain Canine Formula with Roasted Lamb                  | 1             |
|                    |           | Pacific Stream Canine Formula with Smoked Salmon; Prey Angus Beef | 1             |
|                    |           | Turkey Flavor; Bison Flavor                                       | 1             |
|                    | 3         | Four-Star Lamb & Lentil Recipe                                    | 1             |
| Fromm              |           | Four-Star Surf & Turf   | 1             |
|                    |           | Heartland Adult Gold FDA-G  | VM-FOIA-2019- |

704-000936

# Foods Reported in Canine DCM Cases Received by CVM

| Brands                  | Number of Reports | Flavor of Brand  | Number of Reports |
|-------------------------|-------------------|--|-------------------|
| Nature's Recipe         | 3                 | Grain Free Salmon, Sweet Potato & Pumpkin Recipe                                       | 2                 |
| Nature 3 Recipe         | 3                 | Easy-To-Digest Fish Meal & Potato Recipe   | 1                 |
|                         | 3                 | Nutrish Cat Food   | 1                 |
| Rachael Ray             |                   | Nutrish Dog Food   | 1                 |
|                         |                   | Nutrish Zero Grain Free Salmon & Sweet Potato; Nutrish Zero Grain Beef, Potato & Bison | 1                 |
| Acana                   | 2                 | Lamb & Apple Singles Formula   | 1                 |
| Halo                    | 2                 | Grain Free   | 1                 |
| Halo                    | 2                 | Salmon Dry Food  | 1                 |
| Merrick                 | 2                 | Purrfect Bistro Grain Free Real Chicken Recipe   | 1                 |
|                         |                   | Grain Free Real Salmon + Sweet Potato Recipe   | 1                 |
| Natural Balance         | 2                 | L.I.D. Sweet Potato & Bison Formula  | 1                 |
| Natural Balance         |                   | L.I.D. Sweet Potato & Venison Formula  | 1                 |
| Fromm; Farmina          | 1                 | Four-Star Lamb & Lentil Recipe; Chicken & Pomegranate                                  | 1                 |
| Hill's                  | 1                 | U/D Prescription Diet (not Grain Free)   | 1                 |
| Lotus; Nature's Variety | 1                 | Oven-Baked Grain Free Fish; Instinct Raw Boost Chicken                                 | 1                 |
| Merrick; Wellness       | 1                 | Grain Free Rabbit & Chickpeas; Grain Free Wild Game                                    | 1                 |
| Evo                     | 1                 | Grainfree Turkey & Chicken Formula Cat & Kitten  | 1                 |
| Nature's Variety        | 1                 | Instinct LID Lamb Meal & Peas Formula  | 1                 |
| NutriSource             | 1                 | Adult  | 1                 |
| Orijen                  | 1                 | Unknown  | 1                 |
| Unknown                 | 1                 | Limited Ingredient Kangaroo  | 1                 |
| Victor                  | 1                 | Hi-Pro Plus (not Grain Free); Salmon & Sweet Potato                                    | 1                 |

\* To Gave an update >

@ & choline >

(b) (5) (5) (5)

12000

> Toxities >

(b)(6)

(b) (5) (b) (5)

# INGREDIENT ISSUES Greg Aldrich, PhD

# Legume seed oligosaccharides: How much is just right in dog and cat diets?



with them must be taken into

consideration. S.Piyaset I istockphoto.com

of grain-free diets, large concentrations of oligosaccharides are being introduced into dog and cat

foods. The legume seeds such as peas, lentils, chickpeas and various beans are the leading sources. These legume seeds bring great variety to the pet aisle, have more protein than the cereal grains, and possess other phytonutrients considered valuable to overall health. However, they carry with them significant quantities of fermentable oligosaccharides. In small amounts, these may be beneficial to the animal, but at large concentrations they can become an issue.

Finding when we cross the line from benefit to issue is important.

# The impact of oligosaccharides on pet food formulations

Information regarding the impact of oligosaccharides on dogs and cats is not easily available. Perhaps this is due in part to the relative newness of these legume seeds in pet diets. So, one must extrapolate from the human and farm animal literature or look to work with soybeans to get an idea of what might be occurring. The legume seed oligosaccharides in the raffinose family are 3-5 carbon short chain sugars (raffinose, stachyose and verbascose). They are indigestible by mammalian enzymes and pass to the colon where they are fermented by the microflora.

Unfortunately, these oligosaccharides seem to be generally overlooked by pet food companies promoting their grainfree options; not so much for the benefit that they might provide, but for the sheer magnitude they contribute to soluble fiber in the colon. This can be especially exaggerated in the limited-ingredient diets in which legume seeds might comprise upwards of 40 percent of a formula.

The total concentration of oligosaccharides can be 6 percent to 9 percent of the legume seed mass. At that rate, they could

Dr. Aldrich is president of Pet Food & Ingredient Technology Inc. He is also the author of Petfood Industry magazine's monthly column, "Ingredient Insights."

July 2018 PetfoodIndustry

FDA-CVM-FOIA-2019-1704-000940





contribute upwards of 2.5 percent to 3 percent oligosaccharides to the formula.

That is HUGE. Yes, there may be some benefit, but there can also be some challenges. Notably, this amount of excess fermentable substrate can tip the balance in the colon, shifting the populations within the colonic environment and altering the osmotic balance and gas production. That is to say, the contents of the bowel become more fluid and the result is soft stools, diarrhea and flatulence. There may also be alterations to nutritional balance by changing things like the enterohepatic recirculation of taurine and reductions in mineral utilization.

There is some work on the topic in the research literature. It generally shows equivocal results with little downside. This seems somewhat surprising on the surface because soft stools are a leading complaint among pet owners, more so for those owning larger dogs. So, what is to be done? Quantification of the oligosaccharides would be a natural first step, but that presumes a threshold level is known or established, which is not the case.

Validation testing with a population of animals representative of those being fed the diet might be in order. Most feeding studies are done with Beagle dogs and domestic shorthair "Tabby" cats. While Beagle dogs are great for most research, this may be one area where they come up short. Specifically, they seem to produce more consistent stools than many other breeds. That's a good thing if you have to pick up after them. Not so good if you want to explore diet effects on a larger dog. As for cats, this is an area almost devoid of research information.

# Managing legume seed oligosaccharides

So, in lieu of solid evidence, extrapolation can be valuable. If one assumes arbitrarily that 1 percent oligosaccharides is a threshold and the legume seeds contain no more than 4 percent oligosaccharides (which is a low estimate), then a formulation maximum could be 25 percent. That is a fairly

# Looking back: Slow adoption of fructooligosaccharide in pet foods

www.PetfoodIndustry.com/articles/6006

generous portion, but would require the addition of a tuber starch from sweet potatoes, potatoes or tapioca to fill out the remainder of the formula in most extruded products. The complementary non-legume starch might be helpful for processing as well.

Another route to help manage oligosaccharide content

# The Industry Leader in Pet food Testing for over 30 years

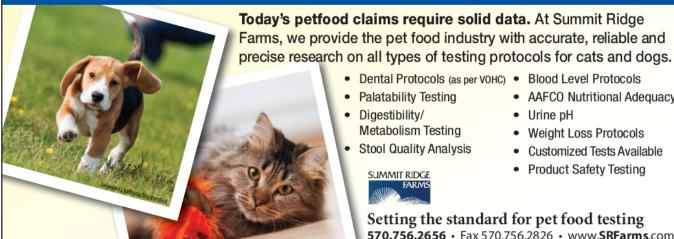

- Dental Protocols (as per VOHC) •
- Palatability Testing
- Digestibility/ Metabolism Testing
- Stool Quality Analysis

- **Blood Level Protocols**
- AAFCO Nutritional Adequacy
- Urine pH
- Weight Loss Protocols
- Customized Tests Available
- **Product Safety Testing**

FDA-CVM-FOIA-2019-1704-000941

Setting the standard for pet food testing 570.756.2656 • Fax 570.756.2826 • www.SRFarms.com

PetfoodIndustry July 2018





## **⇒INGREDIENT ISSUES**

is through processing. It can provide some benefit in the reduction or modification of the oligosaccharides in the legume seed. Soaking and/ or washing (losses via leaching), autoclaving (pressure cooking), and extrusion have been shown to reduce their concentration by a percentage point or two. Work with navy beans would suggest that after being cooked/processed, they can be added into a formula at levels up to 25 percent without affecting stool consistency or diet digestibility. Additionally, sprouting the legume seeds will decrease the oligosaccharides substantially.

Finally, some effort has been made to include enzymes in the diet to decrease the level of oligosaccharides, much like a person would take "Beano" alongside a bowl of chili. The enzyme used most prominently for this is alpha-galactosidase. While it has been effective for humans and farm animals, in practice this enzyme has not been effective for dogs, quite possibly because of the very short transit time in the gut - enzymes take moisture, heat and time to do their thing.

# Final considerations

In the end, working with legume seeds can provide many advantages to a pet food. However, the concentration of oligosaccharides that they carry with them must be considered. Dilution with another starch source from cereal grains or tubers can help offset this appreciable concentration of oligosaccharides. Judicious management of these legume seeds in the diet can provide benefit to colonic fermentation and animal gut health. However, pushing the boundaries beyond 25 percent of the diet should be validated in feeding assays to confirm that they are not having any negative effects on digestion and elimination that the pet and their owner would not appreciate. 🔳



**Develop Products** and Processes in a

# **Food Development** Laboratory

Imagine a full-scale extrusion pet food production facility fully staffed with experienced professionals ready to assist in all aspects of food product development of processing. The 1 Solution Group Product Development Facility allows you to work collaboratively with our experienced personnel to develop new products, perfect production processes and ultimately scale up for actual commercial

The 1 Solution Group Product Development Facility and staff provides clients a full scale, real world environment to develop and optimize products and the production process. We're one phone call away it's time to put our knowledge to work for you.



1 Solution Group 100 Airport Road Sabetha, Kansas 66534

phone: 785 285 8411 fax: 785 284 3143 jherbster@1solutiongroup.com www.1solutiongroup.com

FDA-CVM-FOIA-2019-1704-000942

PetfoodIndustry July 2018



From: Freeman, Lisa
To: Jones, Jennifer L
Subject: as promised

 Date:
 Wednesday, August 08, 2018 4:43:32 PM

 Attachments:
 Canine DCM protocol external 7-8-18.docx

# Hi Jennifer

Below are the WSAVA guidelines and also my blog that expands on the quality control measures.

https://www.wsava.org/WSAVA/media/Arpita-and-Emma-editorial/Selecting-the-Best-Food-for-your-Pet.pdf

http://vetnutrition.tufts.edu/2016/12/questions-you-should-be-asking-about-your-pets-food/

Also, I think I sent the attached to you before but resending in case.

Thanks

Lisa

Lisa M. Freeman, DVM, PhD, DACVN
Board Certified Veterinary Nutritionist<sup>TM</sup>
Professor
Cummings School of Veterinary Medicine
Friedman School of Nutrition Science and Policy
Tufts Clinical and Translational Science Institute
Tufts University
www.petfoodology.org

# Recommended DCM Protocol 6/27/18

- Collect a complete diet history form on all patients at every visit (exact diet, treats, table food, rawhides/chews, supplements, and foods used for medication administration). See below and attached for diet history forms.
- 2. If patient is eating any diet besides those made by well-known, reputable companies or if eating a boutique, exotic ingredient, or grain-free (BEG) diet:
  - Have owner save all current foods they are feeding (including bags, cans, or other packaging)
  - Report case to the FDA (the FDA website includes other useful tips for suspected important information for pet food complaints): https://www.fda.gov/animalveterinary/safetyhealth/reportaproblem/ucm182403.htm
- 3. Measure whole blood and plasma taurine. Recommend sending samples to the University of California Davis Amino Acid Laboratory: http://www.vetmed.ucdavis.edu/vmb/labs/aal/
  - o If owner declines measuring both, we recommend at least measuring whole blood taurine
  - Reference ranges for risk of taurine-deficient dilated cardiomyopathy should be interpreted cautiously. In some cases (particularly golden retrievers), DCM has been diagnosed in dogs with whole blood taurine levels between 150-225 nmol/L. These patients have responded well to diet change and taurine supplementation such that the "no known risk for taurine deficiency" range may need to be breed specific. Due to ongoing research in golden retrievers with taurine responsive DCM, a whole blood taurine level of at least 250 nmol/L is recommended.
- 4. Consider screening other dogs in the household eating same diet
- 5. Start taurine supplementation. Although it is unclear whether dogs that are not taurine deficient gain any benefits from taurine supplementation, we currently recommend changing the diet and recommending taurine supplementation. Because there are such problems with the quality control of dietary supplements, be sure to recommend a taurine supplement with independent quality control testing. Taurine supplements that appeared to have good quality control in one study (although it is now an old study: Bragg RR. Composition, disintegrative properties, and labeling compliance of commercially available taurine and carnitine dietary products. JAVMA 2009) included: NOW, Solgar, Swanson, Twinlab, and Vitamin Shoppe.

Although the optimal dose is unknown, we recommend the following based on body weight:

- <10 kg: 250 mg q 12 hr</li>
  10-25 kg: 500 mg q 12 hr
  >25 kg: 1000 mg q 12 hr
- 6. Change the diet to one with more typical ingredients, including grains (e.g., chicken, beef, rice, corn, wheat) made by a well-known, reputable company with a long track record of producing good quality diets. Avoid grain-free diets. Changing to a raw, homecooked, or vegetarian diet is not protective (and may increase the risk for other nutritional deficiencies). If a patient requires a homecooked diet or has other medical conditions that require special considerations, consider referring the owner to a veterinary nutritionist (acvn.org) for optimal nutritional recommendations.
- 7. Repeat echography in 3-4 months, although changes may take up to 6-9 months.

For a recent post on this topic on the Petfoodology website (including links to other posts about pet food, ingredients, food allergies, and other myths): <a href="http://vetnutrition.tufts.edu/2018/06/a-broken-heart-risk-of-heart-disease-in-boutique-or-grain-free-diets-and-exotic-ingredients/">http://vetnutrition.tufts.edu/2018/06/a-broken-heart-risk-of-heart-disease-in-boutique-or-grain-free-diets-and-exotic-ingredients/</a>

Meeting between FDA, Tufts, and Florida

Attendees: Anne Norris, Aurelie Pohl, Lauren Carey, Lisa Freeman, Sarah Peloquin, Siobhan DeLancey, William Burkholder, Darcy Adin, David Rotstein, Lee Anne Palmer

Discussed ACVIM findings-to be published soon.

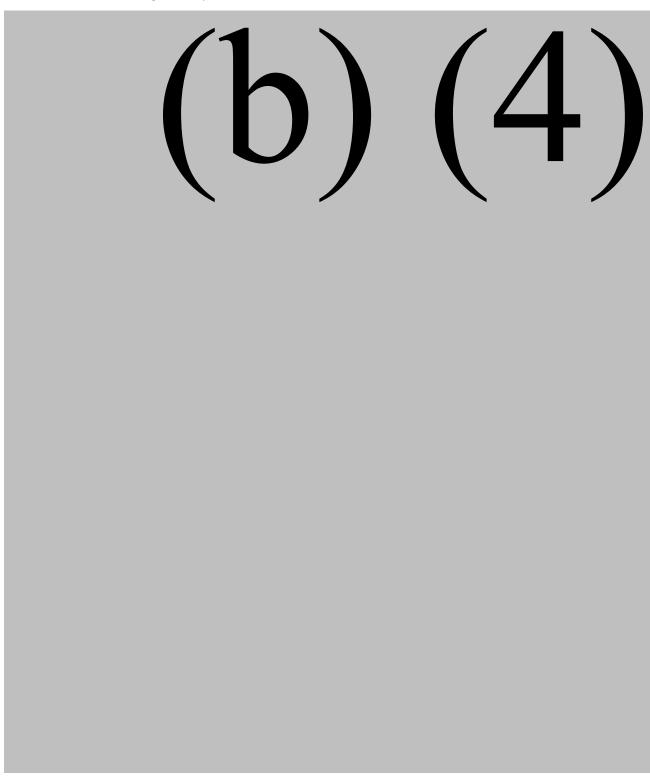

From: Darcy Adin
To: Jones, Jennifer L

Cc: Freeman, Lisa; adind@ufl.edu

Subject: checking in

Date: Wednesday, November 07, 2018 3:20:51 PM

# Hi Jennifer,

I hope you are doing well! I wanted to check in with you to let you know that I have changed affiliations and am now working at the University of Florida (my new email is <a href="mailto:adind@ufl.edu">adind@ufl.edu</a>, copied above).

Dr. Freeman and I wanted to check to see if your group be willing to have a follow up call regarding the dietary induced DCM issue?

Thanks! Darcy

--

Darcy B. Adin, DVM, DACVIM (Cardiology) Adjunct Clinical Assistant Professor of Cardiology North Carolina State University NC State Veterinary Hospital 1060 William Moore Drive Raleigh, NC 27607 919-513-6032 From: <u>Jones, Jennifer L</u>

To: Rotstein, David; Queen, Jackie L; Palmer, Lee Anne; Carey, Lauren

Cc: "Reimschuessel, Renate (Renate.Reimschuessel@fda.hhs.gov)"; Ceric, Olgica; Nemser, Sarah

 Subject:
 DCM cases-food-Iodine screening results

 Date:
 Monday, April 23, 2018 10:31:00 AM

 Attachments:
 800.261-MSU-iodine results.pdf

image001.png image004.png

FYI-lodine < 10ppm for the foods tested. Exogenous thyrotoxicosis unlikely a cause of the DCM Multiple EONs Involved:

• 800.218

o EON-323515

o EON-345822

• 800.261

o EON-350158

# Jennifer L. A. Jones, DVM

Veterinary Medical Officer U.S. Food & Drug Administration Center for Veterinary Medicine

Office of Research

Veterinary Laboratory Investigation and Response Network (Vet-LIRN)

8401 Muirkirk Road, G704 Laurel, Maryland 20708 new tel: 240-402-5421 fax: 301-210-4685

e-mail: <u>jennifer.jones@fda.hhs.gov</u>

Web: http://www.fda.gov/AnimalVeterinary/ScienceResearch/ucm247334.htm







Director: Dr. Rachel Y. Reams

Page 1 of 1

4125 Beaumont Road Lansing, MI 48910-8104 Phone: 517-353-1683 Fax: 517-353-5096 www.animalhealth.msu.edu

# REPORT OF LABORATORY EXAMINATION

Client: RC107973/ U.S. Food & Drug Adm (71095) Owner: FDA Vet-LIRN, -

Center for Veterinary Medicine 8401 Muirkirk Rd, G202 HFV 500

Laurel, MD 20708

Report #: C18103012 Admit: Jones, Dr.

**Received:** 04/13/18 11:43 **Herd: Sex:** Unknown

Printed: 04/20/18 14:32 Species: Non-Animal Age:

| Animal ID           | lodine Feed<br>Wet or Dry? | lodine, Feed<br>(ug/g) |
|---------------------|----------------------------|------------------------|
| 800261DOGKIBBLE     | Dry                        | 4.20                   |
| 800218SUB2DOGKIBBLE | Dry                        | 4.04                   |
| 800218SUB6DOGKIBBLE | Dry                        | 1.87                   |
| 800218SUB5DOGKIBBLE | Dry                        | 3.19                   |
| 800218SUB4DOGKIBBLE | Dry                        | 1.58                   |

# **Case Comments**

Method: ICP-MS

(b) (6)

4/20/2018 2:27:48 PM EDT

Questions for Cardiologists

(b) (6), (b) (5)

(b) (6), (b) (5)

(b) (6), (b) (5)

# (b) (6), (b) (5)

### (b) (6), (b) (5)

### (b) (6), (b) (5)

### CARDIOLOGY DIET HISTORY FORM Please answer the following questions about your pet

| Pe  | t's name:   | Owi   |  | Today's date:  |  |   |  |  |
|-----|---|---|--|--|--|---|--|--|
| 1.  | How would you assess your pet's appetite? (mark   |   | ·  | k the point on the line that best represents your pet's appetite)  Excellent |  |   |  |  |
| 2.  | □Eats about the sa  | ame amount as usual   | □Eats less than usua   | eks? (check all that apply) uts less than usual Other                        |  |   |  |  |
| 3.  |   | Over the last few weeks, has your pet (check one)<br>■Lost weight   |  |  |  |   |  |  |
| 4.  |   | below <u>ALL</u> pet foods, people food, treats, snack, dental chews, rawhides, and any other food i ats. Please include the brand, specific product, and flavor so we know exactly what you pet is |  |  |  |   |  |  |
|     | <u>Food</u>   |   | Form   | Amount   | How often?                                       | Fed since   |  |  |
|     | Examples: Nutro Grain Free C Merrick Grain Free 85% lean hamburg Pupperoni original Rawhide | Cowboy Cookout<br>ger   | reet Potato Adult - dry<br>can<br>microwaved<br>treat<br>treat     | 1 ½ cups<br>½ large can<br>3 oz<br>1/2<br>6 inch strip                       | 2x/day<br>1x/day<br>1x/week<br>1x/day<br>1x/week | Jan, 2017<br>Jan, 2018<br>Jan, 2015<br>Aug, 2015<br>Dec, 2015 |  |  |
| 5.  | Do you give any die   | etary supplements to y  | rour pet (for example: vita<br>, please list which ones a<br>Brand | mins, glucosamii<br>nd give brands a   | nd amounts:                                      | ny other  |  |  |
|     | Coenzyme Q10  | □Yes □No  □Yes □No □Yes □No   | Drund  |  | coapoulo Hambol,                                 |   |  |  |
| 6.  | ☐ I do not give any ☐ I give them witho ☐ I put them in my ☐ I put them in a P              | out any food<br>pet's dog/cat food<br>Pill Pocket or similar pro  | oduct  |  |  |   |  |  |
| Inf | ormation below to   | be completed by the   | veterinarian:  |  |  |   |  |  |
|     | Current body weigh  | ht:   | kg C   | current body cond  | dition score (1-9):                              | /9  |  |  |
|     | Muscle Condition S  | Score: Inormal muscl  | e □mild muscle loss □  | Imoderate muscl  | e loss □severe m<br>FDA-CVM-FOIA-2019            |   |  |  |

From: <u>Hartogensis, Martine</u>

To: Milton, Nanette; Palmer, Lee Anne; Rotstein, David; McDermott, Patrick; DeLancey, Siobhan; Burkholder,

William; Norris, Anne; Jones, Jennifer L; Carey, Lauren

Cc: Edwards, David

**Subject:** RE: Information: PFI & CVM Webinar on July 19 (pre-meeting)

Date: Tuesday, July 17, 2018 2:32:24 PM
Attachments: Hartogensis AVMA Animal Food 2018.pptx

-----Original Appointment-----

From: Milton, Nanette

**Sent:** Thursday, July 12, 2018 11:26 AM

To: Milton, Nanette; Palmer, Lee Anne; Rotstein, David; McDermott, Patrick; DeLancey, Siobhan;

Burkholder, William; Hartogensis, Martine; Norris, Anne; Jones, Jennifer L; Carey, Lauren

Cc: Edwards, David

**Subject:** Information: PFI & CVM Webinar on July 19 (pre-meeting)

When: Tuesday, July 17, 2018 1:30 PM-2:30 PM (UTC-05:00) Eastern Time (US & Canada).

Where: C/R 181 and WebEx

Hi Nanette,

Please send the attached questions to the CVM folks attending the webinar on the  $19^{th}$ .

Can you set up a pre-meeting from CVM so we can discuss?

Also, let PFI know who will be attending from CVM.

Thanks!

Martine

From: Dana Brooks [mailto:Dana@petfoodinstitute.org]

**Sent:** Thursday, July 12, 2018 9:23 AM

**To:** Hartogensis, Martine < <u>Martine.Hartogensis@fda.hhs.gov</u>>

**Cc:** Tabor, Peter < peter@petfoodinstitute.org > **Subject:** Information: PFI & CVM Webinar on July 19

Importance: High

Martine,

I wanted to reconfirm the webinar is scheduled for July 19. I'm sharing some questions with you in advance that may be asked by our members. These are the questions that our producer members presented to PFI as we informed them of the DCM incidents. I hope this is helpful to your team.

Please let us know who will be joining the call. We will do the same from our end.

### Thank you so much, Dana Brooks

-- Do not delete or change any of the following text. --

### Join WebEx meeting

Meeting number (access code):

(b) (6)

Meeting password:

Join by phone

+1-877-465-7975 US Toll Free

Global call-in numbers | Toll-free calling restrictions

Can't join the meeting?

If you are a host, go here to view host information.

IMPORTANT NOTICE: Please note that this WebEx service allows audio and other information sent during the session to be recorded, which may be discoverable in a legal matter. By joining this session, you automatically consent to such recordings. If you do not consent to being recorded, discuss your concerns with the host or do not join the session.



## Animal Food Safety

Martine Hartogensis, DVM
Deputy Director
Office of Surveillance & Compliance
Center for Veterinary Medicine
U.S. FOOD AND DRUG ADMINISTRATION

American Veterinary Medical Association July 15, 2018



### OVERVIEW





www.fda.gov

# WHAT IS FDA'S ROLE IN ANIMAL FOOD?



www.fda.gov

# FDA'S ROLE IN ANIMAL FOOD



- Livestock, poultry and aquaculture feed
- Pet foods and pet treats
- Exotic animal diets, such as those used in zoos
- Nutritional supplements for animals
- Raw materials and ingredients

w.raa.gov

# FDA'S ROLE IN ANIMAL FOOD



- Drug based on intended use Food Additive a component of food that is not GRAS
- Color Additive capable of imparting color

# FDA'S ROLE IN ANIMAL FOOD



**Prevention** 

**Partnerships Enhanced** 

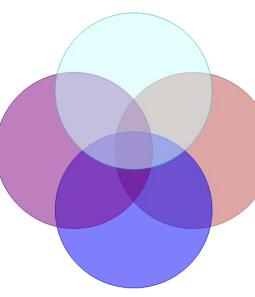

and Response Compliance, Inspections,

**Import Safety** 

www.fda.gov

### FSMA



- \*\*Shifting the focus from responding to foodborne illness to preventing it\*\*
- Accredited Third-Party Certification
- Current Good Manufacturing Practice and Hazard Analysis and Risk-Based Preventive Controls for Food for Animals
- Foreign Supplier Verification Programs (FSVP)
- Mitigation Strategies to Protect Food Against Intentional Adulteration
- Sanitary Transportation of Human and Animal Food
- <u>Standards for the Growing, Harvesting, Packing, and Holding of Produce for Human Consumption</u>
- Voluntary Qualified Importer Program (VQIP)





- An appropriate product name
- All ingredients in descending order of predominance by weight
- Statement of net quantity of contents, and
- Address of manufacturer or distributor



### SUMMARY



www.fda.gov

## WHAT IS AAFCO?



www.fda.gov



## AAFCO IS A REGULATORY BODY?

www.fda.gov

### AAFCO



- An association with no regulatory authority
- Members are government officials responsible for enforcing laws regulating the safe production and labeling of animal food:
  - Federal government
  - State governments
  - International governments
- Develops model bills and model regulations that are adopted and implemented by many states



### AAFCO OFFICIAL PUBLICATION

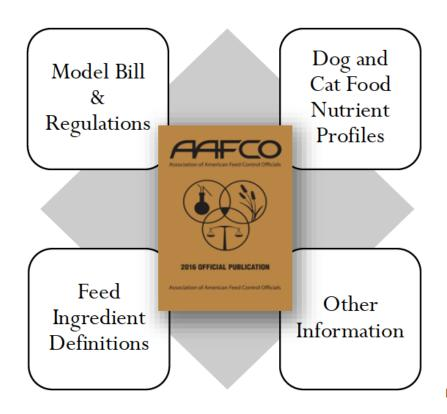

www.fda.gov

### SUMMARY



www.fda.gov



### WHAT CAN I PUT IN ANIMAL FOOD IN THE US?

- a. Anything that seems to be the latest craze and is marketable
- Articles that are GRAS, Approved Food or Color Additives, or defined AAFCO Feed Ingredients
- c. Common dietary supplements for people
- d. Internationally approved ingredients



### REGULATORY CLASSES FOR ARTICLES ADDED TO ANIMAL FOOD

- Food
  - Unprocessed grains, meats, and fruits or vegetables with a history of use
- Other ingredients or "articles"
  - Any component or mixture added to and/or comprising a commercial animal food
  - Includes many different substances for various uses
  - Multiple regulatory pathways available



### REGULATORY CLASSES FOR ARTICLES ADDED TO ANIMAL FOOD

- Food additive
  - Approved food additives are in 21 CFR 573
- Generally recognized as safe for an intended use (GRAS)
  - Partial list in 21 CFR 582
  - Previously affirmed GRAS by FDA in 21 CFR 584
  - Self-conclusion by qualified experts
    - FDA concurrence is not required
    - Voluntary GRAS Notifications
- Defined feed ingredient
  - Published in the Official Publication of AAFCO

### REGULATORY CLASSES FOR ARTICLES ADDED TO ANIMAL FOOD



### Color additive

- Colors the food itself or the tissues, milk or eggs from animals consuming the food
- 21 CFR 73 and 74

### New animal drug

- Intended for diagnosis, cure, mitigation, treatment or prevention of disease
- Affects the structure or function of the animal other than by providing nutrition, taste, or aroma
- 21 CFR 558

### **Animal Food AE**



Voluntary Reporting (veterinarian/pet owner)



Safety Reporting Portal:

-Pet Food Reports (PFRs)

-Livestock Food Reports (LFRs)

Small % received other ways, including MedWatch forms.

Consumer Complaint
Coordinators (District Offices):
Consumer Complaints in FACTS

https://www.fda.gov/animalveterinary/safetyhealth/reportaproblem/uoma/18244036.9htmq-000976



### Safety Reporting Portal

- Opened May 2010
- Accepts Pet Food Reports (PFRs), Livestock Food Reports (LFRs) and Reportable Food Registry reports (RFRs). Also used for drug reports from manufacturers, certain NIH clinical trial reports. LFRs (Livestock Food Reports) section opened in 2014
- Allows owners, veterinarians or concerned citizens to enter pet food reports online through a structured questionnaire
- Accepts PFR reports concerning adverse events, product problems or both
- Can upload medical records, photographs, other documents
- Not available for adverse drug event reports from consumers or veterinarians as this time



### Safety Reporting Portal

1. Login

PASSWORD

Log In

Forgot your password?

Remember me

EMAIL

ABOUT THE PORTAL SAFETY REPORT DIRECTORY FAQS

RELATED LINKS CONTACT US

### The Safety Reporting Portal

The Safety Reporting Portal (SRP) streamlines the process of reporting product safety issues to the Food & Drug Administration (FDA) and the National Institutes of Health (NIH).

Whatever your role, (manufacturer, health care professional, researcher, public health official, or concerned citizen), when you submit a safety report through this Portal, you make a vital contribution to the safety of America's food supply, medicines, and other products that touch us all.

### **Begin Reporting Here**

### 2. Report As Guest

Not ready to create an account but would Or like to submit a report?

Report as Guest

You can do that here.

### Account Renefits

- · Save a draft
- Easier follow up
- · View submissions
- Faster data entry

Create Account

### Who Should Submit a Safety Report?

Organizations and people in certain professional roles, such as the following, may be required by law to submit safety reports under some circumstances.

- · Food Manufacturers, Processors, Packers, and Holders
- Researchers
- An applicant of an approved drug product or a manufacturer, distributor or packer listed on the label of any drug product
- Drug Manufacturers
- . Dietary supplement manufacturers, packers, and distributors

Others, including health care providers, public health officials, and other professionals, as well as consumers and concerned citizens, ma voluntarily submit reports if they encounter safety issues with a product and/or unanticipated harmful effects that they believe are related to a product.

Learn more about mandatory and voluntary reporting

### Reports You Can Submit Through this Portal

FDA safety issues involving:

- Marketed human drug and therapeutic biologics
- Human or animal reportable foods
- Animal drugs
- Animal foods
- Tobacco products
- Dietary supplements

NIH safety issues involving:

NIH gene-transfer research

For other issues, find out where to submit your report.



# Reporter is guided through required and optional questions

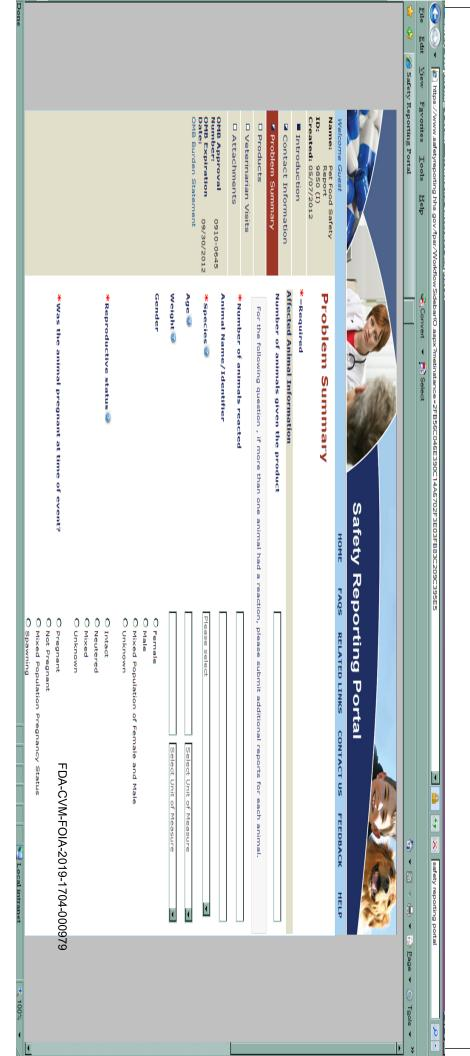

### Why an SRP for pet food reports? History: Mar. 15, 2007





- Pets diet more limited, ingredients in common, can serve as sentinels for problem ingredients.
- Menu Foods announced recall of 60 million containers "cuts and gravy" style food - 100 brands
- Company had received complaints of animals in kidney failure ~ wheat gluten new supplier.

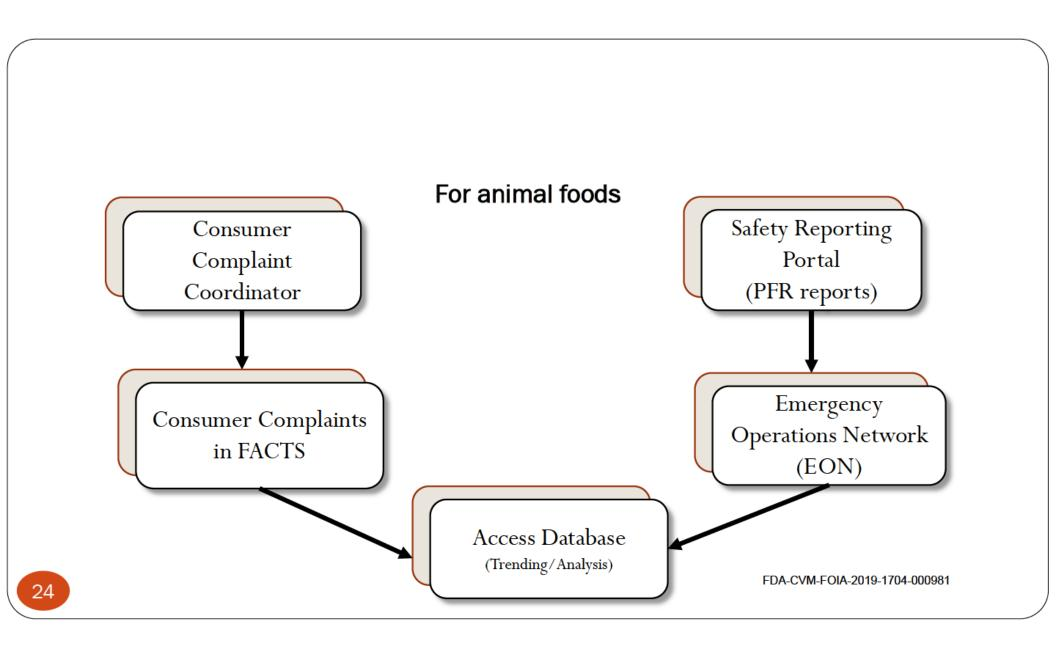

### CVM Animal Food Response



- Regular meetings to discuss animal food related adverse events and product problems
- Includes CVM Experts in Veterinary Nutrition, Pathology, Compliance, Toxicology, Chemistry and Epidemiology
- Veterinary Laboratory Response Network (Vet-LRN)
- Share UTD information regarding ongoing investigations, signals, outbreaks, etc. FDA-CVM-FOIA-2019-1704-000982



### Some Recent Pet Food Issues...

- Listeria monocytogenenes, Clostridium botulinum, Salmonella sp. - recalls involving raw pet food
- Dilated Cardiomyopathy

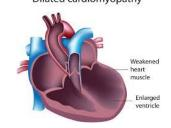

- Elevated thyroid hormone beef cans and treats
- Pentobarbitol

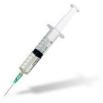

### RAW FOODS: Increased Consumer Reports of Sick Pets and Sick People



- Vet-LIRN Labs Test:
  - fecal samples
  - open products
     (investigational testing)
- Isolate pathogens

Sequence DNA – Do they match?

- Regulatory Response
- States also do their own surveillance testing









### Salmonella Reading in Raw Turkey-Based Pet Food: Human Illness and Multistate Outbreak



- Investigation-Index Case
  - Epidemiology: 2 children from a household with GI symptoms; culture positive for Salmonella Reading
  - Traceback: Raw turkey-based pet food
  - Microbiology:
    - Raw turkey and children had the same S. Reading based on Whole Genome Sequencing
    - Multi-drug resistant
  - FDA CVM Response: Class 1 Recall and Public Notification (Firm and FDA)
- Outbreak Investigation
  - Rare pattern of *S*. Reading led to identification of cases in multiple states
  - 81 cases in 25 states; 36 hospitalizations and no deaths
  - Non-human isolates found including 120 food isolates, raw turkey pet food, and 1 dog
  - 42/55 people interviewed had turkey exposure (raw and processed), raw turkey pet food
  - Possibly a persistent stain in the population, environment, or animal feed

### Dilated Cardiomyopathy (DCM) cases



- Approximately 24 cases of veterinary cardiologist-diagnosed DCM were reported to FDA CVM between 4/3/2014 and 6/12/2018
  - 3 of those 24 are cat cases 7 cats involved
  - 21 dogs

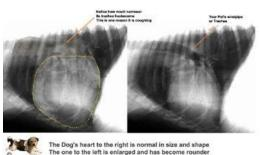

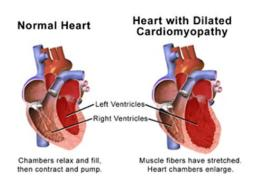



### DCM cases reported to CVM

| Age<br>(yrs) | Dogs   | Wt (lbs) | Dogs    | Gender | Dogs     |
|--------------|--------|----------|---------|--------|----------|
| Mean         | 7.5    | Mean     | 58.6    | F      | 8 (42%)  |
| Range        | 2 - 13 | Range    | 14 - 96 | M      | 11 (58%) |
| N            | 20     | N        | 17      | N      | 19       |

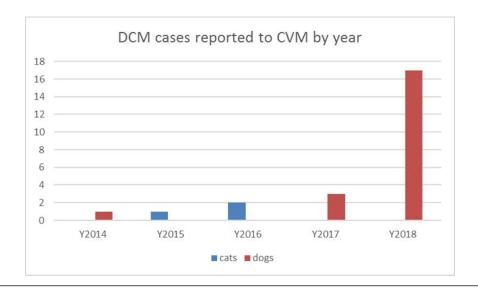

## DCM cases reported to CVM - dog breeds

# Foods reported in Canine DCM cases CVM has received

| ו ססמט ומססו נפט וו | FOODS INDOITING III CAIIIIN DOIN CASES OVIN IIAS INCRIVED                  |                               |            |
|---------------------|--|-------------------------------|------------|
| Brand               | Flavor   | Number                        |            |
|                     |  | of                            |            |
|                     |  | reports                       |            |
| California Naturals | GF L.I.D. Kangaroo & Red Lentils Recipe (1 also ate Venison/green lentils) | 4                             |            |
| Zionafure           | Limited Ingredient Formula Kangaroo (3). 1 is lamb                         | 4                             |            |
| 4Health             | Grain Free Formulas (one is unclear)                                       | ω                             |            |
| Nature's Recipe     | Grain Free Salmon, Sweet Potato & Pumpkin Recipe (same household — 2 dogs) | 2                             |            |
| Acana               | Lamb & Apple Singles Formula   | <b>-</b>                      |            |
| Blue Buffalo        | Blue Basics GF Salmon & Potato; Blue Basics Salmon                         | 1                             |            |
| Earthborn Holistic  | Primitive Natural  | _                             |            |
| Hill's              | U/D Prescription Diet  | _                             |            |
| Nature's Domain     | Turkey Meal & Sweet Potato   | _                             |            |
| Nature's Variety    | Instinct LID Lamb Meal & Peas Formula                                      | FDA-CVM-FOIA-2019-1704-000989 | 704-000989 |
| Taste of the Wild   | Pacific Stream Canine Formula with Smoked Salmon                           |                               |            |
|                     |  |                               |            |



# Dietary ingredient exposure on a case basis (n = 41)

|                | Ingredi | ents on a | a case basis: |
|----------------|---------|-----------|---------------|
|                | Yes     | No        | percent       |
| Grain-free     | 39      | 2         | 95            |
| Peas           | 38      | 2         | 95            |
| Lentils        | 22      | 18        | 55            |
| Flaxseed       | 32      | 8         | 80            |
| Kangaroo       | 15      | 25        | 37 5          |
| Lamb           | 7       | 31        | 18            |
| Salmon         | 10      | 28        | 26            |
| Rice           | 3       | 37        | 7 5           |
| Taurine added? | 14      | 26        | 35            |
|                |         |           |               |

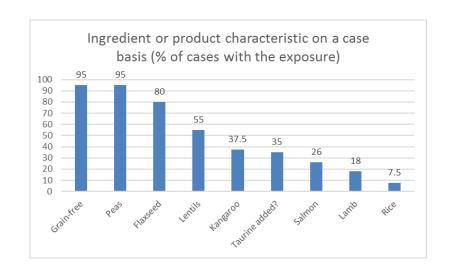

# Product Testing



#### Multiple products have been tested for:

- Minerals and Metals
  - Ca, Mg, P, Fe, Co, Cu, Zn, Se, I
- Amino Acids
  - Taurine, Cysteine, Methionine

#### **Bottom Line:**

No abnormalities identified FDA-CVM-FOIA-2019-1704-000991

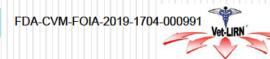

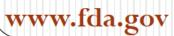

# Product Testing Results



| Product Name             | Tau (%) | Cys (%) | Met (%) | Met-Cys (%) |
|--------------------------|---------|---------|---------|-------------|
| Avg All GF foods         | 0.16    | 0.32    | 0.63    | 0.95        |
| Avg All Non-GF Dog foods | 0.14    | 0.34    | 0.61    | 0.95        |
| Avg All Non-GF Cat Foods | 0.22    | 0.46    | 0.77    | 1.23        |

- No AAFCO Tau requirement in dogs.
- Average Tau, Cys, Met, and Met-Cys content in Grain Free dog foods is similar to the non-GF dog foods.
- The non-GF cat foods tend to have higher average levels, because they have greater minimum AAFCO requirements.



www.fda.gov

# Product Testing Results



| Product   | Grain<br>Free? | Species | Tau (%) | Cys (%) | Met (%) | Met-Cys (%) |
|-----------|----------------|---------|---------|---------|---------|-------------|
| Product A | Yes            | Canine  | 0 26    | 0 26    | 0 64    | 0 9         |
| Product A | Yes            | Canine  | 0 11    | 0 26    | 0 61    | 0 87        |
| Product A | Yes            | Canine  | 0 14    | 0 28    | 0 86    | 1 14        |
| Product B | Yes            | Canine  | 0 12    | 0 36    | 0 69    | 1 05        |
| Product C | Yes            | Canine  | 0 2     | 0 34    | 0 51    | 0 85        |
| Product D | Yes            | Canine  | 0.051   | 0.33    | 0.4     | 0.73        |
| Product E | Yes            | Canine  | 0 25    | 0 38    | 07      | 1 08        |
| Product F | No             | Canine  | 0 22    | 0 32    | 0 66    | 0 98        |
| Product G | No             | Canine  | 0 11    | 0 3     | 0 57    | 0 87        |
| Product G | No             | Canine  | 0 11    | 0 3     | 0 6     | 0 9         |
| Product H | No             | Canine  | 0 11    | 0 31    | 0 58    | 0 89        |
| Product I | No             | Canine  | 0 12    | 0 32    | 0 65    | 0 97        |
| Product J | No             | Both    | 0 19    | 0 46    | 0 6     | 1 06        |
| Product K | No             | Feline  | 0 24    | 0 42    | 0 78    | 1 2         |
| Product L | No             | Feline  | 0 24    | 0 5     | 0 94    | 1 44        |

- Because the Grain free and Non-GF foods have a similar Tau, Cys, Met, and Met-Cys content, we can look closely at one product.
- It has adequate Met and Met-Cys levels, which should enable a dog to make adequate Tau, without needing Tau in the food.
- However, the dog eating this diet had how. Whole blood Taurine.

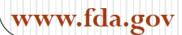



# Product Testing Results



# Of the grain free products tested:

- Most GF products have more legume sources than Non-GF
- Most GF products have legume sources higher in the ingredient list than Non-GF

| ш |         |                |               |                          |                       |                     |  |
|---|---------|----------------|---------------|--------------------------|-----------------------|---------------------|--|
|   | Product | Grain<br>free? | Dog Tau level | Tau added to<br>product? | Met added to product? | # Legume<br>Sources | Names (place in ingredient list)   |
|   | A       | Yes            | wnl (2)       | No                       | Met                   | 4                   | red lentils (2), green lentils (3), peas (4), pea fiber (7)  |
|   | A       | Yes            | store-bought  | No                       | Met                   | 4                   | red lentils (2), green lentils (3), peas (4), pea fiber (7)  |
|   | A       | Yes            | 292 (wnl)     | No                       | Met                   | 4                   | red lentils (2), green lentils (3), peas (4), pea fiber (7)  |
| Π | В       | Yes            | unknown       | No                       | No                    | 3                   | peas (2), green lentils (3), pea fiber (5)   |
|   | С       | Yes            | unknown       | Yes                      | Met                   | 4                   | peas (3) lentils (4) chickpeas (5) pea flour (14)  |
|   | D       | Yes            | Low           | No                       | No                    | 6                   | peas (3), chickpeas (4), pea flour (5), red lentils (8), green lentils (9), pea protein (11)   |
| ľ | E       | Yes            | unknown       | Yes                      | No                    | 1                   | peas (4)   |
|   | F       | No             |               | Yes                      | No                    | 1                   | pea fiber (10)   |
|   | G       | No             |               | No                       | Met                   | 0                   | · ` ` ´  |
|   | Н       | No             |               | No                       | Met                   | 1                   | green peas (22)  |
|   | I       | No             |               | No                       | Met                   | 1                   | green peas (20)  |
|   | J       | No             |               | Yes                      | No                    | 3                   | soybean (3), pea protein (5), peas (9)   |
|   | K       | No             |               | Yes (11+)                | No                    | EDA-C               | VM-FOIA-2019-7704-000994)  |
|   | L       | No             |               | Yes                      | No                    | 0                   | THE TOTAL PORT OF THE TOTAL PO |
|   |         |                |               |                          |                       |                     |  |

www.fda.gov

### Prospective Case Investigations



- Collecting well-documented cases with thorough feeding histories
  - Full medical records
  - Dietary and environmental exposure interviews
- Informed Diagnostic Testing
  - Clinical samples
  - Leftover product

FDA-CVM-FOIA-2019-1704-000995

www.fda.gov

# Canine Exogenous Thyrotoxicosis

- Although hypothyroidism is a common endocrine disorder in dogs, naturally occurring hyperthyroidism is considered rare or uncommon (Kohler, 2012 and Broome, 2015)
- Causes in dogs:
  - Neoplasia: usually a thyroid gland carcinoma (vs. adenoma in cats)
  - Excessive thyroid hormone replacement therapy in hypothyroid dogs
  - Dietary exposure (has been reported in both humans and dogs)
- Clinical signs can include weight loss, PU/PD, vomiting, diarrhea, agitation, restlessness, tachycardia and panting, however, clinical signs may unapparent
- Thyroid gland can enter food when it's not adequately trimmed away from "gullet" (laryngeal/tracheal area tissue). Thyroid hormones are not destroyed by gastric acid when eaten and are absorbed.

FDA-CVM-FOIA-2017-1784-9099



# Dietary hyperthyroidism reports

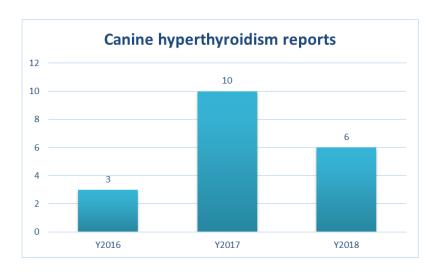

| Primary Suspect Product                             | # reports |
|---|-----------|
| Wellness 95% Beef Canned food                       | 4         |
| Milo's Kitchen Grilled Burger Bites, Steak Grillers | 4         |
| Blue Buffalo Lamb and Rice Adult Recipe             | 2         |
| American Jerky Bison Bars                           | 2         |
| Dave's 95% Premium Beef                             | 1         |
| Green Tripe w/ Trachea & Gullet                     | 1         |
| Real Meat Beef/Lamb Jerky                           | 1         |
| Merrick - multiple products                         | 1         |
| Stella & Chewy's Meal Mixers (beef)                 | 1         |
| Nature's Variety Beef/Barley Raw                    | 1         |
| K-9 Kravings All Life Stages Dog food               | 1         |



# Reports for other types of issues

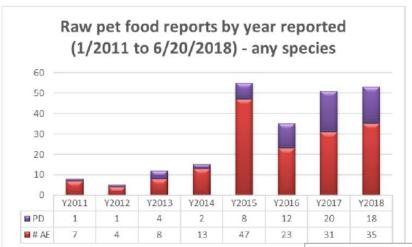

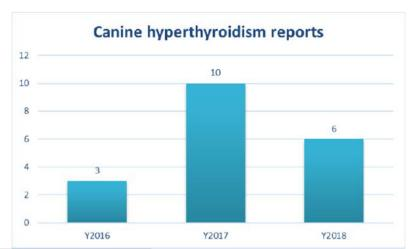

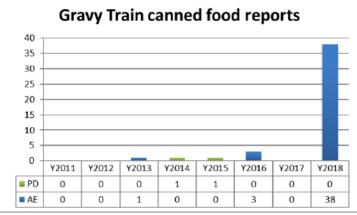

FDA-CVM-FOIA-2019-1704-000998

# Adverse event reports for Smucker's canned food products by year of receipt



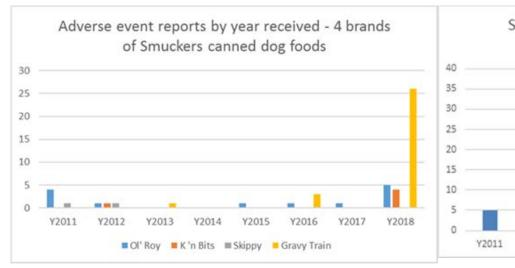

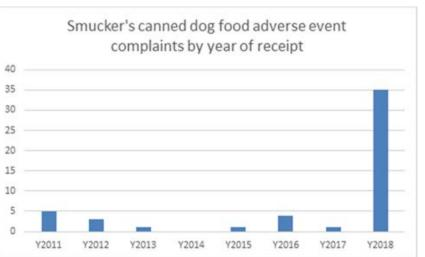





## Take Home Points

- FDA regulates animal food @ federal level & AAFCO creates "model bills" for potential federal, state and international use.
- Animals can be sentinels for broader food issues
  - More limited diet generally (less variety)
- Report suspected cases to FDA!
  - We may follow up to obtain patient records, patient samples, and/or food samples.





# THANK YOU!

www.fda.gov/safefeed

www.fda.gov

FDA-CVM-FOIA-2019-1704-001001

44

From: <u>Hartogensis, Martine</u>

To: Milton, Nanette; Burkholder, William; DeLancey, Siobhan; Rotstein, David; McDermott, Patrick; Jones, Jennifer L;

Carey, Lauren; Norris, Anne; Palmer, Lee Anne

Cc: Edwards, David; Reimschuessel, Renate; Nemser, Sarah; Steinschneider, Janice; Baker, John D; Nelson, Eric;

Bataller, Neal

**Subject:** RE: Dilated Cardiomyopathy

**Date:** Wednesday, July 18, 2018 7:10:31 PM

Attachments: 20180718 Participants list for Grain Free Diet and DCM call with FDA.DOCX

#### Good Evening!

I am attaching a list of PFI participants FYI. Please pass this along to anyone I may have missed.

Thank you!!

Martine

-----Original Appointment-----

From: Milton, Nanette

**Sent:** Friday, July 06, 2018 10:22 AM

To: Milton, Nanette; Burkholder, William; Hartogensis, Martine; DeLancey, Siobhan; Rotstein, David;

McDermott, Patrick; Jones, Jennifer L; Carey, Lauren; Norris, Anne; Palmer, Lee Anne

**Cc:** Edwards, David; Reimschuessel, Renate; Nemser, Sarah; Steinschneider, Janice; Baker, John D;

Nelson, Eric; Bataller, Neal

**Subject:** Dilated Cardiomyopathy

When: Thursday, July 19, 2018 10:00 AM-12:00 PM (UTC-05:00) Eastern Time (US & Canada).

Where: Webinar

Please join my meeting from your computer, tablet or smartphone.

https://global.gotomeeting.com/join/ (b) (6)

You can also dial in using your phone.

United States: (b) (6)

Access Code: (b) (6)

Joining from a video-conferencing room or system?

Dial: (b) (6)

Cisco devices: (b) (6)

First GoToMeeting? Let's do a quick system check: https://link.gotomeeting.com/system-check

Hi Nanette,

Can you work with Dana Brooks from PFI to schedule a 1-2 hour webinar? The topic is Dilated Cardiomyopathy.

These folks should be included:

David Rotstein
Jennifer Jones (OR)
Lee Anne Palmer
Lauren Carey
Siobhan DeLancey
Anne Norris (in OD)
Bill Burkholder
Martine Hartogensis
Pat McDermott

Thanks very much in advance! Martine

| Member Name           | Company                           |
|-----------------------|-----------------------------------|
| Royal Witcher         | Sunshine Mills, Inc.              |
| Gayan Hettiarachchi   | Champion Pet Foods LP             |
| Carlos Gonzalez       | Hill's Pet Nutrition, Inc.        |
| Bill Behnken          | American Nutrition, Inc.          |
| Sarah Barrett         | Barrett Petfood Innovations       |
| Valerie Zimmer        | Perfection Pet Food               |
| Alan Bostick          | Sunshine Mills, Inc.              |
| Jim Bolton            | American Nutrition, Inc.          |
| Chinedu Ogbonna       | Champion Pet Foods LP             |
| Jay Trivedi           | Central Garden & Pet              |
| Darren Stephens       | American Nutrition, Inc.          |
| Leslie Hancock-Monroe | The J.M. Smucker Company          |
| Kim Spinelli          | The J.M. Smucker Company          |
| Marcie Campion        | Cargill                           |
| John Dickerson        | Cargill                           |
| Greg Thompson         | Blue Buffalo Company              |
| Nancy K Cook          | Cook & Associates Consulting, LLC |
| Numey R Cook          | (Sunshine Mills, Inc.)            |
| Steve Mills           | American Nutrition, Inc.          |
| Kelly Stevens         | Blue Buffalo Company              |
| Sandra Furbee         | Nestle Purina PetCare Company     |
| Jim Wagner            | Champion Pet Foods LP             |
| Todd Harper           | Blue Buffalo Company              |
| Raquel Maymir         | Blue Buffalo Company              |
| Jason Vickers         | Mars Petcare US                   |
| James Chen            | Central Garden & Pet              |
| Royal Witcher         | Sunshine Mills, Inc.              |
| Kelly Stevens         | Blue Buffalo Company              |
| Stephanie Salinas     | Central Garden & Pet              |
| Gail Kuhlman          | Mars Petcare US                   |
| Greg Reinhart         | Blue Buffalo Company              |
| Mark Brinkmann        | Diamond Petfood                   |
| Nolan Frantz          | Blue Buffalo Company              |
| Chase Rasmussen       | Tuffy's Pet Foods                 |
| Sean McNear           | Blue Buffalo Company              |
| Melissa Brookshire    | Diamond Petfood                   |
| Roxanne Cool          | The J.M. Smucker Company          |
| Kelvin Hawkins        | Nestle Purina PetCare Company     |
| Heather Clarkson      | Spectrum Brands, Inc.             |
| Matt Golladay         | BrightPet Nutrition Group         |
| Christine Pendlebury  | Champion Pet Foods LP             |
| Gail Kuhlman          | Mars Petcare US                   |
| David McLain          | Perfection Pet Foods              |
| Richard MacLean       | Blue Buffalo Company              |
| James Barritt         | Mars Petcare US                   |
| Santo Perez           | Spectrum Brands, Inc.             |
| Allen Bingham         | Bil-Jac Foods, Inc.               |

| Natasha Bangel        | Hill's Pet Nutrition, Inc.    |
|-----------------------|-------------------------------|
| Tom Forster           | Hill's Pet Nutrition, Inc.    |
| Tiffany Bierer        | Mars Petcare US               |
| Candance Sady         | Hill's Pet Nutrition, Inc.    |
| Leah Lambrakis        | Simmons Pet Foods, Inc.       |
| Dave Lemmon           | The J.M. Smucker Company      |
| Michael Wood          | Merrick Pet Care, Inc.        |
| Steven Zicker         | Hill's Pet Nutrition, Inc.    |
| Victoria Carmella     | Blue Buffalo Company          |
| Christina Germain     | Nestle Purina PetCare Company |
| Brittany Vester Boler | Nestle Purina PetCare Company |
| Adam Ekonomon         | The J.M. Smucker Company      |
| Jay Hernandez         | American Nutrition, Inc.      |
| Kathy Gross           | Hill's Pet Nutrition, Inc.    |
| Larry Thompson        | Nestle Purina PetCare Company |
| Tim Simonds           | Merrick Pet Care, Inc.        |
| Alex Cedeno           | The J.M. Smucker Company      |
| Jeff Johnston         | Champion Pet Foods LP         |
| Brad Schulz           | C.J. Foods Inc.               |
| Bruce Blackford       | Midwestern Petfoods           |
| George Collings       | Midwestern Petfoods           |
| Jeff Nunn             | Midwestern Petfoods           |
| Dan Rice              | Champion Pet Foods LP         |
|                       |                               |

Client: Patient: (b)(6)Species: Canine Phone: (b) (6) Address: (b)(6)

Age: 6 Yrs. 2 Mos.

Color: Blonde

Staff Date Type History

(b) (6)

4/12/2018 C MEDICAL COMMENTS \*\*\*ADDENDUM 4/20/2018 (b) (6)

> 4/12/2018 13:26

FDA Safety Reporting Portal - Individual Case Safety Report Number (ICSR)

2045676

ADDENDUM on 4/20/2018 at 08:34:23 from (b) (6), BVSc, MRCVS,

**ACVIM** 

permission signed and returned to (b)

3/24/2018 P 1.00 [None] of Postage (UPS) -1 Lb (POSTA) (b) (6)

Rx #: 2863492 0 Of 0 Refills

\*\*\*SHIP ONLINE ORDERS UPS ONLY!!!\*\*\*

Lasix

Breed: Retriever, Golden

Sex: Neutered Male

3/24/2018 C PHARMACY NOTE

TTO. Meds have been refilled

100.00 tablet of Lasix (Salix / Furosemide) 50mg Tablet (M569) 3/24/2018 P (b) (6)

Rx #: 2852561 1 Of 12 Refills Filled by: (b) 1 1/2 TABLETS BY MOUTH TWO TIMES A DAY

3/22/2018 C COMMUNICATIONS WITH CLIENT (b)(6)

> 3/22/2018 13:03

dog is restless at night, making breathing sound, but sRR is consistently at 22 brpm, so i do not think do has pulmonary edema, will try melatonin, recheck in

end of april

Hey

His Melatonin dose is 4 or 5 mg once to three times a day.

Depending on size tablet you get, a 4 mg tablet or a 5 mg tablet, then start by

giving 1 tablet once day, 30 minutes before bed

(b)

(b)(6)

B:Billing, C:Med note, CB:Call back, CK:Check-in, CM:Communications, D:Diagnosis, DH:Declined to history, E:Examination, ES:Estimates, I:Departing instr, L:Lab result, M:Image cases, P:Prescription, PA:PVL Accepted, PB:problems, PP:PVL Performed, PR:PVL Recommended, R:Correspondence, T:Images, TC:Tentative medl note, V:Vital signs

> Page 1 of 30 Date: 4/20/2018 5:17 PM

 Client:
 (b) (6)
 Patient:
 (b) (6)

 Phone:
 (b) (6)
 Species:
 Canine
 Breed:
 Retriever, Golden

 Address:
 (b) (6)
 Age:
 6 Yrs. 2 Mos.
 Sex:
 Neutered Male

 (b) (6)
 Color:
 Blonde

| Date Type   | Staff   | History  |
|-------------|---------|--|
| 3/13/2018 C | (b) (6) | COMMUNICATIONS WITH CLIENT 3/13/2018 10:36 (b) (6) - Owner consented to reporting (b) (6) case to the FDA. He has been on the Zignature Kangaroo for the past 2-3 years. Treats include Milkbones and baked dog treats from pet bakery. Prior to the Zignature Kangaroo, he consumed the Acana Ranch Lamb, Natural Balance Sweet Potato and Bison, Natural Balance Sweet Potato and Fish, Zignature Trout & Salmon. He was receiving no supplements prior to his DCM diagnosis. Owner will forward me a copy of her most recent Chewy.com receipt for the Zignature. She does not have the bag anymore. I will email her for additional information. She is now feeding the Royal Canin Kangaroo and Oats. |
| 3/1/2018 D  | (b) (6) | Taurine Deficiency Final   |
| 3/1/2018 C  | (b) (6) | COMMUNICATIONS WITH DOCTOR 3/1/2018 13:22 i called vet, to let them know taurine is low, she is still on kangaroo diet from Zignature, rec to change diet. The legumes in diet are most likely preventing methionine and cystine absorption, should switch to Royal Canin kangaroo and oats, i originally Im and he called back. he said he would call owner   |
| 3/1/2018 C  | (b) (6) | COMMUNICATIONS WITH CLIENT 3/1/2018 13:20 i called client to let her know taurine is low, she is still on kangaroo diet from Zignature, rec she talk to her vet at last appt, and she did to day at a recheck, and told her to wait. The legumes in diet are most likely preventing methionine and cystine absorption, should switch to Royal Canin kangaroo and oats, I will call her vet.  |
| 2/27/2018 C | (b) (6) | COMMUNICATIONS WITH CLIENT 2/27/2018 11:03 i called owner, dog is breathing better, eating fine, getting sRR 18-26, did have throat issues, does gagging, pred helped, increased pred again, continue as planned, waiting on taurine level. if normla will start enalapril   |
| 2/24/2018 L | (b) (6) | Miscellaneous results from (b)(4)  |

B:Billing, C:Med note, CB:Call back, CK:Check-in, CM:Communications, D:Diagnosis, DH:Declined to history, E:Examination, ES:Estimates, I:Departing instr, L:Lab result, M:Image cases, P:Prescription, PA:PVL Accepted, PB:problems, PP:PVL Performed, PR:PVL Recommended, R:Correspondence, T:Images, TC:Tentative medl note, V:Vital signs

(b) (6) Page 2 of 30 Date: 4/20/2018 5:17 PM

Client: (b) (6) Patient: (b) (6) Patient: Canine

Phone: (b) (6) Species: Canine Breed: Retriever, Golden Address: (b) (6) Age: 6 Yrs. 2 Mos. Sex: Neutered Male Color: Blonde

Date Type Staff History

(b) (6) Requisition ID: (b) (6) Posted Final Ascn: (b) (6) Profile: Taurine RE: 16759 Taurine 119 Normal Values (nmols/ml)

Normal Range Critical Level Cat Plasma 60-120 Less than 40 300-600 Whole Blood Less than 200 Dog Plasma 60-120 Less than 40 Whole Blood 200-350 Less than

150 TEST PERFORMED AT (b) (4)

2/23/2018 C (b) (6) PHARMACY NOTE

(b)(6)

Called (b) (6) Pharmacy, spoke to (b) (6). Ordered Pimobendan 10 mg tiny tablets - 1 tablet two times a day, #100, 8 refills

2/23/2018 D (b) (6) Pulmonary Edema Tentative
2/23/2018 D (b) (6) Taurine Deficiency Tentative Date Diagnosis made final: 03/01/18
2/23/2018 D (b) (6) Dilated Cardiomyopathy Tentative
2/23/2018 I (b) (6) Cardiology Discharge Instructions

(b) (6) 2/23/2018

A cardiologist has evaluated (b) and has diagnosed her with Dilated Cardiomyopathy (DCM). DCM means your pet has poor muscle contraction of the heart. This means the heart muscle does not pump as well as a normal dog. The

heart. This means the heart muscle does not pump as well as a normal dog. The heart has enlarged due to the poor muscle contraction. The change in the heart has caused fluid to form in the lungs, causing increased respiratory rate.

Please take a sleeping respiratory rate rate (sRR) at home. WHILE YOUR PET IS SLEEPING, count the number of times they breathe in over 15 seconds. Your pet should have 8 breathes or less over 15 seconds while sleeping. Do this once a day over the next 3 days, then 2 times a week thereafter.

The free app software for iPhone and Google Play that can help with this is Cardalis

B:Billing, C:Med note, CB:Call back, CK:Check-in, CM:Communications, D:Diagnosis, DH:Declined to history, E:Examination, ES:Estimates, I:Departing instr, L:Lab result, M:Image cases, P:Prescription, PA:PVL Accepted, PB:problems, PP:PVL Performed, PR:PVL Recommended, R:Correspondence, T:Images, TC:Tentative medI note, V:Vital signs

Page 3 of 30 Date: 4/20/2018 5:17 PM

 Client:
 (b) (6)
 Patient:
 (b) (6)

 Phone:
 (b) (6)
 Species: Canine

 Address:
 (b) (6)
 Age: 6 Yrs. 2 Mo

(b) (6)

ecies: Canine Breed: Retriever, Golden Sex: Neutered Male

Color: Blonde

Date Type Staff History

I have submitted blood for a taurine level. The result may not return for 2 weeks. In the mean time, please start Taurine at home, 2 gram two times a day with food. This can be purchased at any health food store. I will call in about 2 weeks with a taurine level.

#### **MEDICATIONS:**

Furosemide 50 mg tablets 1 1/2 tablet two times a day

Furosemide: Also called Salix or Lasix. This is a diuretic and will help clear the fluid from your pet's lungs. Your pet may drink more on this medication. Side effects include electrolyte abnormalities (if they stop eating), dehydration and kidney enzyme elevations. The blood work can be done to monitor these. This medication will be probably given for the life of your pet.

YOU CAN GET REFILLS OF THIS MEDICATION FROM YOUR VETERINARIAN OR HERE. THIS SIZE TABLET IS NOT AVAILABLE IN HUMAN PHARMACIES.

Pimobendan (b) (6) 10 mg tiny tablets - 1 tablet two times a day Pimobendan is a phosphodiasterase inhibitor that gives increased contractility and arterial vasodilation. This will help the heart function better, allow you dog to feel better and live longer. Any medication can upset the stomach. This drug does not typically cause this, but if you see any changes, please stop the drug till you talk to a doctor here at (b) (6). PLEASE GIVE THIS MEDICATION WITH (b) (6) MEALS. Even though package insert recommends giving on empty stomach, we have adjusted the dose so that you can give with meals. Giving on empty stomach is more likely to make your pet nauseous.

We will script this drug through (b) (6) Please call them in 4-5 days to order it, once we see that your dog will tolerate the drug.

Watch for the following clinical signs and call a veterinarian if you see any of these: Excessive panting or wheezing

Restlessness, unable to get comfortable

Decreased appetite

Lethargy/weakness, less interactive or hiding

Collapse or fainting

Sudden rear leg or front leg lameness

Open-mouth breathing

It has been a pleasure meeting you and caring for your 6. Thank you for entrusting us with her care. If you have any further questions or problems, don't hesitate to call.

(b) (6)

2/23/2018 P (b) (6)

30.00 tablet of Pimobendan 10mg tiny tab (cpd) (MMP0T8)

Rx #: 2852563 0 Of 10 Refills

B:Billing, C:Med note, CB:Call back, CK:Check-in, CM:Communications, D:Diagnosis, DH:Declined to history, E:Examination, ES:Estimates, I:Departing instr, L:Lab result, M:Image cases, P:Prescription, PA:PVL Accepted, PB:problems, PP:PVL Performed, PR:PVL Recommended, R:Correspondence, T:Images, TC:Tentative medl note, V:Vital signs

(b) (6) Page 4 of 30 Date: 4/20/2018 5:17 PM

 Client:
 (b) (6)
 Patient:
 (b) (6)

 Phone:
 (b) (6)
 Species:
 Canine
 Breed:
 Retriever, Golden

 Address:
 (b) (6)
 Age:
 6 Yrs. 2 Mos.
 Sex:
 Neutered Male

 (b) (6)
 Color:
 Blonde

| Date Type   | Staff   | History  |
|-------------|---------|--|
| 2/23/2018 P | (b) (6) | 1 TABLET BY MOUTH TWO TIMES A DAY<br>100.00 tablet of Lasix (Salix / Furosemide) 50mg Tablet (M569)<br>Rx #: 2852561 0 Of 12 Refills<br>1 1/2 TABLETS BY MOUTH TWO TIMES A DAY |
| 2/23/2018 C | (b) (6) | CARDIAC EVALUTION - CLOSED 02/24/2018 - Cardiac Evaluation   |

Date of evaluation: Friday, February 23, 2018

CHIEF COMPLAINT: tachypnea

**HISTORY**: last 3 days has been working hard to breath. No coughing. Appetite has been poor last 2 days, usually ravenous. Energy level seems down. No cardiac medications On 1/2 10 mg pred EOD for over year, Tried thyroid medication but stopped it, did not help. Has long history of panting and swallowing disorder.

**PHYSICAL EXAM**: BAR. HR = 120, regular rhythm, no murmur, gallop noted, pulses normal and synchronous. Mild tachypnea but panting, when rests lying down, still tachypnea. Normal bronchovesicular sounds bilaterally, no crackles or wheezes ausculted. BCS 5/9 PCS 0/4

ECHOCARDIOGRAM 2/23/18: BW 40 kg BSA 1.14

IVSd: 10 mm LVIDd: 64 mm LVPWd: 9 mm EPSS 21 mm

RWT = IVSd+LVPWd/LVIDd = 0.30, LVID long 90 mm, Sphericity index 1.41 (Lax/Sax,<1.65=increased sphericity).

Norm LA:Ao < 1.7, Normal LLAD < 42.93 mm, LVIDdn = 2.16 (N<1.73), LIVDsn = 1.63 (N<1.4)

MV E vel: 132, MV Dec T:89, MV A vel: 67, IVRT:71 ms, E:A 1.97 (N 1-2)E:IVRT 1.86 (N<2.5) Ea 10 E:Ea 13.2 (N<14.5)

Pa distensibility (mm): 11.7 - 5 = 57 %, PEP/ET = 96/170 = 0.56, > 0.4 is abnormal, with myocardial failure Tricuspid peak flow velocity 3.2 m/s, gradient 41 mmHg, acceleration time 88 ms, PAET 177 ms, ratio = 0.50 (ratio greater than 0.30 is considered normal)

100% spec for PH if AT< 45 ms +/or AT:ET < 0.25, 100% spec for Normal if AT>64 ms +/or AT:ET > 0.42

Grey zone for predicting: AT <58 ms (Se 88%, Sp 80%), AT:ET < 0.31 (Se 73% and Sp 87%)

**COMMENTS:** dilated LV with poor systolic function. Left atrial enlargement. Large EPSS. Moderate MR and TR. Reduce aortic and pulmonic flows. no pleural or pericardial effusion

**DIAGNOSIS/PROBLEM LIST:** dilated cardiomyopathy (DCM), left side congestive heart failure (LCHF)

**SUMMARY**: The dilated cardiomyopathy may be related to diet and taurine deficiency. There have been personal communications amongst cardiologist of a rash of cases of Golden Retrievers on grain free and/or kangaroo diets that have taurine deficiency cardiomyopathy. We pulled a whole blood level taurine today and started 2 grams of taurine BID. I also started furosemide and pimobendan as below. If taurine deficiency

B:Billing, C:Med note, CB:Call back, CK:Check-in, CM:Communications, D:Diagnosis, DH:Declined to history, E:Examination, ES:Estimates, I:Departing instr, L:Lab result, M:Image cases, P:Prescription, PA:PVL Accepted, PB:problems, PP:PVL Performed, PR:PVL Recommended, R:Correspondence, T:Images, TC:Tentative medI note, V:Vital signs

(b) (6) Page 5 of 30 Date: 4/20/2018 5:17 PM

 Client:
 (b) (6)
 Patie

 Phone:
 (b) (6)
 Specie

 Address:
 (b) (6)
 Ag

(b) (6)

Patient: (b) (6)
Species: Canine
Age: 6 Yrs. 2 Mos.

Breed: Retriever, Golden Sex: Neutered Male

Color: Blonde

Date Type Staff History

cardiomyopathy, this could be reversible. It could take 2 months to see echo changes, but dog may feel better within a month. Recheck echocardiogram in 2 months. We should recheck a taurine level in 2 weeks. They will most likely do that with 6) (6).

**MEDICATIONS:** 

Furosemide 50 mg tablets 1 1/2 tablet two times a day

Pimobendan 6)610 mg tiny tablets - 1 tablet two times a day

Taurine at home, 2 grams two times a day with food.

| 2/23/2018 V  | (b)     | Feb 23, 2018 01:06 PM Staff: (b)   |
|--------------|---------|--|
|              |         | Weight : 40.00 kilograms<br>room 14  |
| 2/23/2018 CK | (b) (6) | CHF poss, setup by rdvm Reason for Visit: Consult  |
| 2/23/2018 CB | (b) (6) | Date Patient Checked Out: 02/23/18 Practice TF Callback - Call Client Back (CB) Note from (b) (6) on 2/23/2018 at 15:51:32 Called (b) (6), spoke to (b) (6) Note from (b) (6), BVSc, MRCVS, ACVIM on 2/23/2018 at 15:06:34 Pimobendan (b) (6) 10 mg tiny tablets - 1 tablet two times a day, #100, 8 refills |
| 2/22/2018 TC | (b)     | RECORDS FROM RDVM/LDVM (see attachment) - TENTATIVE 2/22/2018 14:47 rDVM records attached Attachment(s)  |
| 3/10/2017 C  | (b)     | COMMUNICATIONS WITH CLIENT 3/10/2017 10:26 updated owner regarding 6)- recommending trial of soloxine. can be low from pred. but worth a try. can consider fluoro study in future. called into rdvm thyrotab 0.8 mg bid; recheck t4 4 hours post pill in a month   |
| 3/8/2017 L   |         | Endocrinology results from (b)(4) (b)(6) Requisition ID: (b)(6) Posted Final   |

B:Billing, C:Med note, CB:Call back, CK:Check-in, CM:Communications, D:Diagnosis, DH:Declined to history, E:Examination, ES:Estimates, I:Departing instr, L:Lab result, M:Image cases, P:Prescription, PA:PVL Accepted, PB:problems, PP:PVL Performed, PR:PVL Recommended, R:Correspondence, T:Images, TC:Tentative medl note, V:Vital signs

(b) (6) Page 6 of 30 Date: 4/20/2018 5:17

Client: (b) (6)
Phone: (b) (6)
Address: (b) (6)

Patient: (b) (6)
Species: Canine
Age: 6 Yrs. 2 Mos.

(b)(6) Profile: TSH

Breed: Retriever, Golden Sex: Neutered Male

Color: Blonde

Date Type

Staff History

(b)(6)

Test Result
TSH <0.03 ng/mL

Reference Range

0 - 0.60

3/7/2017 C

(b) (6)

RADIOLOGY REVIEW - CLOSED 03/08/2017

The right lateral views of the neck and thorax obtained today have been reviewed.

Ascn:

There are no significant abnormalities in the extra-thoracic soft tissues, visible skeletal structures, pleural space, pulmonary parenchyma and vessels, cardiovascular structures, mediastinum, and cranial abdomen.

An endoscopic evaluation may be considered for further investigation of the previously diagnosed arytenoid nodule.

This review was written by:

(b) (6), DVM, DACVR, DACVS

3/7/2017 V

**(b)** 

Mar 7, 2017 04:21 PM Staff: (b)

Weight : 41.40 kilograms

3/7/2017 CK

**(b)** 

recheck for (b) (6) Reason for Visit: Recheck

Date Patient Checked Out: 03/07/17 Practice TF

3/7/2017 C

(b)

IM PHYSICAL EXAM NEW

3/7/2017 10:10

Chief Complaint: reevaluation of hard swallowing; upper airway noise

History: (b) was originally evaluated in 2015 for hard swallowing, gagging. A laryngeal exam at that time revealed a nodule on the larynx which was biopsied as granulomatous. He has been on low dose prednisone since. Owner still notices hard swallowing and sometimes regurgitation. He also has upper airway noise when sleeping- breathes through nose and no nasal disharge. Occasional hoarse bark. No diarrhea, no pu/pd. He has gained weight. In 2015 a myasthenia titer was negative. Diet includes zignature kangeroo. unsure of current dose of pred 1 tab in morning and sometimes 1/2 tab at night unsure what strength

**Previous Medical Problems:** 

B:Billing, C:Med note, CB:Call back, CK:Check-in, CM:Communications, D:Diagnosis, DH:Declined to history, E:Examination, ES:Estimates, I:Departing instr, L:Lab result, M:Image cases, P:Prescription, PA:PVL Accepted, PB:problems, PP:PVL Performed, PR:PVL Recommended, R:Correspondence, T:Images, TC:Tentative medl note, V:Vital signs

(b) (6)

Page 7 of 30

Date: 4/20/2018 5:17 PM

Client: (b) (6)

Phone: (b) (6)
Address: (b) (6)
(b) (6)

Patient: (b) (6)

Species: Canine Breed: Retriever, Golden Age: 6 Yrs. 2 Mos. Sex: Neutered Male

Color: Blonde

Date Type Staff History

#### Medications/Supplements:

**Current Diet:** 

- Frequency:

Amount: Subjective:

Mentation: Quiet, Alert, Responsive

Objective Findings

Temperature: 101.8 Pulse: 100 Respiration: panting MM: Pink/CRT < 1 sec.

Hydration Status: normal

Pain Score: /4

Weight: 41.4 kilograms

Body Condition Score/Muscle Score: 8/9/

Oropharyngeal: Normal Eyes/Ears: fundic normal Integument: Normal

Peripheral Lymph Nodes: Normal size

Cardiovascular/Respiratory: heart ausculted normal; lungs clear; occasionally hard

swallowing in the room

Abdominal Palpation: There was no obvious mass or organomegaly, and the

abdomen was non-painful. Urogenital: Normal

Musculoskeletal/neurologic: normal ambulation; weak gag; hard swallowing during

exam

Rectal: Normal

Diagnostics:

Lab Work: see below

Radiographic Findings: Thoracic radiograph unremarkable- no megaesophageous,

lateral laryngeal radiograph normal

Other Diagnostics:

Problems/Differential Diagnoses/Assesssment:

Hard swallowing- rule out esophageal motility disorder, laryngeal / pharyngeal dysfunction, other types of neuromuscular condition; Low T4 consider secondary to chronic pred, hypothyroidism. Can consider trial of soloxine and recheck after a month. Other diagnostics to consider would be a fluoroscopy study of 6 swallowing.

Treatment:

(b)(6)

B:Billing, C:Med note, CB:Call back, CK:Check-in, CM:Communications, D:Diagnosis, DH:Declined to history, E:Examination, ES:Estimates, I:Departing instr, L:Lab result, M:Image cases, P:Prescription, PA:PVL Accepted, PB:problems, PP:PVL Performed, PR:PVL Recommended, R:Correspondence, T:Images, TC:Tentative medl note, V:Vital signs

Page 8 of 30 Date: 4/20/2018 5:17 PM

 Client:
 (b) (6)
 Patient:
 (b) (6)

 Phone:
 (b) (6)
 Species:
 Canine
 Breed:
 Retriever, Golden

 Address:
 (b) (6)
 Age:
 6 Yrs. 2 Mos.
 Sex:
 Neutered Male

 (b) (6)
 Color:
 Blonde

Date Type Staff History

#### Plan/Recommendations:

| 3/7/2017 L | Hematology res | sults from           | (b)(4) (East) Requisition |
|------------|----------------|----------------------|---------------------------|
|            | ID: (b) (6)    | Posted Final         |                           |
|            | Test           | Result               | Reference Range           |
|            | HCT            | 45 %                 | 36 - 60                   |
|            | HGB            | 14.9 g/dL            | 12.1 - 20.3               |
|            | MCHC           | 33 g/dL              | 30 - 38                   |
|            | WBC            | 19.6 10^3/uL H       | 4.0 - 15.5                |
|            | Bands          | 0 %                  | 0 - 3                     |
|            | RBC            | 6.1 10^6/uL          | 4.8 - 9.3                 |
|            | MCV            | 73 fL                | 58 - 79                   |
|            | MCH            | 24.3 pg              | 19 - 28                   |
|            | ABS BASO       | 0 /uL                | 0 - 150                   |
|            | Platelet C     | 128 10^3/uL L        | 170 - 400                 |
|            | Platelet E     | ADEQUATE             |                           |
|            | Neutrophil     | 91 % H               | 60 - 77                   |
|            | Lymphocyte     | 6 % L                | 12 - 30                   |
|            | Monocytes      | 3 %                  | 3 - 10                    |
|            | Eosinophil     | 0 % L                | 2 - 10                    |
|            | Basophils      | 0 %                  | 0 - 1                     |
|            | Absolute N     | 17836 /uL H          | 2060 - 10600              |
|            | Absolute L     | 1176 /uL             | 690 - 4500                |
|            | Absolute M     | 588 /uL              | 0 - 840                   |
|            | Absolute E     | 0 /uL                | 0 - 1200                  |
|            | Ascn:          | (b)(6) Profile: Comp | lete Blood Count          |

Platelet count reflects the minimum number due to platelet clumping.

3/7/2017 L

| Chemistry res       | ults from   | (b)(4) (b)(6) Requisition |
|---------------------|-------------|---------------------------|
| <b>ID</b> : (b) (6) | Posted      | Final                     |
| Test                | Result      | Reference Range           |
| ALB                 | 3.8 g/dL    | 2.7 - 4.4                 |
| ALKP                | 48 IU/L     | 5 - 131                   |
| ALT                 | 33 IU/L     | 12 - 118                  |
| AMYL                | 461 IU/L    | 290 - 1125                |
| AST                 | 15 IU/L     | 15 - 66                   |
| BUN/UREA            | 19 mg/dL    | 6 - 31                    |
| Ca                  | 10.0 mg/dL  | 8.9 - 11.4                |
| Chloride            | 109 mEq/L   | 102 - 120                 |
| CHOL                | 209 mg/dL   | 92 - 324                  |
| CK                  | 67 IU/L     | 59 - 895                  |
| CREA                | 0.2 mg/dL L | 0.5 - 1.6                 |
| GGT                 | 2 IU/L      | 1 - 12                    |

B:Billing, C:Med note, CB:Call back, CK:Check-in, CM:Communications, D:Diagnosis, DH:Declined to history, E:Examination, ES:Estimates, I:Departing instr, L:Lab result, M:Image cases, P:Prescription, PA:PVL Accepted, PB:problems, PP:PVL Performed, PR:PVL Recommended, R:Correspondence, T:Images, TC:Tentative medl note, V:Vital signs

(b) (6)

Page 9 of 30 Date: 4/20/2018 5:17 PM

 Client:
 (b) (6)
 Patient:
 (b) (6)

 Phone:
 (b) (6)
 Species:
 Canine
 Breed:
 Retriever, Golden

 Address:
 (b) (6)
 Age:
 6 Yrs. 2 Mos.
 Sex:
 Neutered Male

 (b) (6)
 Color:
 Blonde

| Date Type  | Staff | History  |  |   |                                 |
|------------|-------|--|--|---|---------------------------------|
| -          |       | Mg 1.9<br>PHOS 4.6<br>Potassium 4.5<br>Sodium 148<br>TBIL 0.2<br>TP 6.6<br>TRIG 32 m   | g/dL   | 70 - 138<br>1.5 - 2.5<br>2.5 - 6.0<br>3.6 - 5.5<br>139 - 154<br>0.1 - 0.3<br>5.0 - 7.4<br>29 - 291<br>1.6 - 3.6<br>0.8 - 2.0<br>4 - 27<br>27 - 38 |                                 |
| 3/7/2017 L |       | Ascn: (b)( The Total T4 result of the sequilibrium of the sequilib | n ID: (b)(6)<br>ult<br>ug/dL L   | Reference Rang<br>0.8 - 3.5<br>T4<br>0 mcg/dl. A F<br>ing the diagno  | ree-T4 by<br>sis of<br>ble with |
| 3/7/2017 L |       | Miscellaneous resumble (b) (6) Requisition Ascn: (b) (6) RE: 1045 Precision Pancreatitis is undoes not completed exclude pancreatiting RE: 11067 Comment Hemolysis 1+ No signature (b) (c) (c) (d) (d) (d) (d) (d) (d) (d) (d) (d) (d  | n ID: (b)(6) ) Profile: Superon P 50 U/L 24 - 140 nlikely, but a nor ly tis as a cause for | chem<br>mal PrecisionE<br>gastrointesti   |                                 |

3/6/2017 C COMMUNICATIONS WITH CLIENT 3/6/2017 12:55

(b) confirmed appt w/ (b) @ 330 on 3/7

B:Billing, C:Med note, CB:Call back, CK:Check-in, CM:Communications, D:Diagnosis, DH:Declined to history, E:Examination, ES:Estimates, I:Departing instr, L:Lab result, M:Image cases, P:Prescription, PA:PVL Accepted, PB:problems, PP:PVL Performed, PR:PVL Recommended, R:Correspondence, T:Images, TC:Tentative medI note, V:Vital signs

(b) (6) Page 10 of 30 Date: 4/20/2018 5:17 PM

 Client:
 (b) (6)
 Patient:

 Phone:
 (b) (6)
 Species: Canine

 Address:
 (b) (6)
 Age: 6 Yrs. 2

(b) (6)

Age: 6 Yrs. 2 Mos.

Color: Blonde

Breed: Retriever, Golden
Sex: Neutered Male

Date Type Staff **History** 2/26/2017 C COMMUNICATIONS WITH CLIENT (b) (6) 2/26/2017 10:15 (b) (6) to confirm 3:30 pm (b) (6) appt tomorrow 2/23/2017 TC RECORDS FROM RDVM/LDVM (see attachment) - TENTATIVE (b) 2/23/2017 20:36 Records from (b) (6) - Attachment(s) 2/23/2017 C COMMUNICATIONS WITH DOCTOR (b) (6) 2/23/2017 17:18 (b) (6) to request updated records from 5/3/15 forward be (b) (6) Of faxed RECEPTION ACTIONS NOTE 2/20/2016 C (b) faxed ref letters and labs to (b) (6) per o's req 9/28/2015 C (b) (6) OUTSIDE PHARMACY RX \*\*\*ADDENDUM 10/2/2015 - Closed Sep 30/2015 Rx #: 0172 Prescribing doctor: Pharmacy prescription called in to: (b)(6)Pharmacy Phone #: (b)(6)Pharmacy Fax #: (b)(6)Medication: Doxycycline 100mg Quantity and Unit of Measure: #56 # of Refills: none Rx Instructions: 2t po q12h Is this medication a controlled substance?

B:Billing, C:Med note, CB:Call back, CK:Check-in, CM:Communications, D:Diagnosis, DH:Declined to history, E:Examination, ES:Estimates, I:Departing instr, L:Lab result, M:Image cases, P:Prescription, PA:PVL Accepted, PB:problems, PP:PVL Performed, PR:PVL Recommended, R:Correspondence, T:Images, TC:Tentative medl note, V:Vital signs

(b) (6) Page 11 of 30 Date: 4/20/2018 5:17

Client: Patient: (b)(6)Phone: Species: Canine Breed: Retriever, Golden (b) (6) Sex: Neutered Male Address: Age: 6 Yrs. 2 Mos. (b)(6)Color: Blonde (b) (6) Staff Date Type History Additional Comments: faxed ADDENDUM on 10/1/2015 at 21:11:18 from (b)(6)Re-faxed as per request of (b) (6). ADDENDUM on 10/2/2015 at 11:27:39 from (b)(6)they only have 200mg tablets ADDENDUM on 10/2/2015 at 13:26:23 from (b) (6) charged more than Target, refaxing script to Target fax (b) (6). 9/28/2015 C COMMUNICATIONS WITH CLIENT (b)(6)9/28/2015 13:29 (b) was good for 2 months, then small flair up, then went away again for a few months, last time, we discussed repeat abx treat may not be helpful, discussed that we can repeat abx treatment as it worked for such a long period of time. discussed dual treatment for bartonella vs considering doxycycline and niacinamide. will try doxy/niacinamide and recheck 2 wks. will rx doxy to local rdvm, niacinamide 500 mg PO q 8 hr to get at local health store (OTC) OUTSIDE PHARMACY RX - Closed Jun 04/2015 6/1/2015 C (b)

Rx #: PIYM90115000055

Prescribing doctor: (b) (6

Pharmacy prescription called in to: Target Pharmacy

Pharmacy Phone #: (b) (6)

Pharmacy Fax #:

Medication: Doxycycline 100 mg

Quantity and Unit of Measure: #60/ 100 mg

# of Refills: 0

(b)(6)

Rx Instructions: Give 2 tab PO q 12hr

Is this medication a controlled substance? Yes No

Additional Comments: Called into Target Pharmacy in (b) (6)

B:Billing, C:Med note, CB:Call back, CK:Check-in, CM:Communications, D:Diagnosis, DH:Declined to history, E:Examination, ES:Estimates, I:Departing instr, L:Lab result, M:Image cases, P:Prescription, PA:PVL Accepted, PB:problems, PP:PVL Performed, PR:PVL Recommended, R:Correspondence, T:Images, TC:Tentative medl note, V:Vital signs

Page 12 of 30 Date: 4/20/2018 5:17 PM

Client: Patient: (b)(6)Phone: Species: Canine (b) (6) Address: (b)(6)

(b) (6)

Age: 6 Yrs. 2 Mos.

Breed: Retriever, Golden Sex: Neutered Male

Color: Blonde

Date Type Staff History

6/1/2015 C COMMUNICATIONS WITH CLIENT (b)(6)

> 6/1/2015 16:05

within the last 3 days stopped doing the neck movement/episodes that he was having. still sounds congested. when he barks there sounds like there is something in there, would continue abx for bartonella unless we are planning to rescope him.

owner needs refill of doxycyline. will touch base in 1-2 wks.

COMMUNICATIONS WITH CLIENT 5/17/2015 C (b) (6)

> 5/17/2015 10:26

(b) and asked how (b) is doing, owner said she started ab's yesterday and so far

he is doing well, owner will recheck in one week

5/15/2015 C OUTSIDE PHARMACY RX - Closed May 17/2015 (b)(6)

Rx #: 0042

Prescribing doctor: (b) (6)

Pharmacy prescription called in to: (b)(6)

Pharmacy Phone #: n/a

Pharmacy Fax #:

Medication: Enrofloxacin 136mg

Quantity and Unit of Measure: 45

# of Refills: 0

Rx Instructions: Give 1.5 tab (204mg) po q 24hr

Is this medication a controlled substance?

Additional Comments: Faxed to

5/15/2015 C **OUTSIDE PHARMACY RX** (b)

Rx #: 90115000043

B:Billing, C:Med note, CB:Call back, CK:Check-in, CM:Communications, D:Diagnosis, DH:Declined to history, E:Examination, ES:Estimates, I:Departing instr, L:Lab result, M:Image cases, P:Prescription, PA:PVL Accepted, PB:problems, PP:PVL Performed, PR:PVL Recommended, R:Correspondence, T:Images, TC:Tentative medl note, V:Vital signs

> Page 13 of 30 Date: 4/20/2018 5:17 (b)(6)PM

Client: (b)(6)

Phone: (b) (6) Address: (b)(6)(b) (6)

Patient: Species: Canine

Age: 6 Yrs. 2 Mos.

Breed: Retriever, Golden Sex: Neutered Male

Color: Blonde

Staff Date Type History

Prescribing doctor: (b) (6)

Pharmacy prescription called in to: Target- (b) (6)

Pharmacy Phone #:

(b) (6)

Pharmacy Fax #:

Medication: Doxycycline 100mg

Quantity and Unit of Measure: #60

# of Refills: 0

Rx Instructions: Give 2 tab PO q12hr

Is this medication a controlled substance? No

Additional Comments:

5/15/2015 C

(b)

COMMUNICATIONS WITH CLIENT \*\*\*ADDENDUM 5/15/2015 5/15/2015 16:27

(b) (6) per (b) (6), cost of bartonella test is \$342 which is something she can do via tech appt. or if O would prefer (b) (6) is OK with treating with AB's w/o testing. O wanted to know how long the course of AB's would be-per (b) (6) it would be a 2-4 week course. O also wanted to know if there is a chance of needing another course of AB's after the initial 2-4wk course, per (b) (6) P would not go on another course of AB's at that point. O would like go to skip blood test due to cost and try treating with AB's first. Would like called into Target Pharmacy in (b) (6) ADDENDUM on 5/15/2015 at 18:45:06 from

called O, there are two medications- one is only veterinary can call into (b) (6) and the other can be called into target in (b) (6). O OK with this plan.

Called doxy into target pharm and rx to be faxed to

5/12/2015 C

(b)(6)

COMMUNICATIONS WITH CLIENT

5/12/2015 14:50

called owner with results, granulomatous inflammation, can be infectious, inflammatory or immune mediated disease. discussed type of inflammation present, there is concern for possible infectious organism. discussed bartonella and that this can be difficult to diagnose. discussed triple blood draw and

B:Billing, C:Med note, CB:Call back, CK:Check-in, CM:Communications, D:Diagnosis, DH:Declined to history, E:Examination, ES:Estimates, I:Departing instr, L:Lab result, M:Image cases, P:Prescription, PA:PVL Accepted, PB:problems, PP:PVL Performed, PR:PVL Recommended, R:Correspondence, T:Images, TC:Tentative medl note, V:Vital signs

(b)(6)

Page 14 of 30

Date: 4/20/2018 5:17 PM

Client: Patient: (b)(6)Phone: Species: Canine Breed: Retriever, Golden (b) (6) Sex: Neutered Male Address: Age: 6 Yrs. 2 Mos. (b)(6)Color: Blonde (b)(6)

#### Date Type Staff History

performing PCR and serology, discussed infectious disease CE and the recommendations for testing for bartonella. will look into cost for tests and then take it from there, this may not be the cause for his signs, discussed whether inflammation causes dysfunction or dysfunction started first, may need steroids or doxepin. will be in touch with owner as soon as i can get pricing information. last night he had the worst night. couldn't lay down. panting like crazy.

#### 5/12/2015 C IM TREATMENT NEW (b)(6)5/12/2015

Internal Medicine Assessment: (b) is a 2 yo MN golden retriever with episodes of swallowing and what appears to he "air sucking" behavior. ddx include laryngeal, pharyngeal disease, esophageal disease, epiglottal entrapment, epiglottal retroversion

nodule on vocal fold with assymetry of arytenoid function: granulomatous inflammation

consider infectious disease screening; however due to length of time this has been doing on this is considered less likely. Consider treatment with anti-inflammatory doses of prednisone for possible immune mediated vs sterile inflammation

if no improvement with either abx therapy, anti-inflammatory to possibly immunosuppressive steroid therapy, consider doxepin

Treatment: no treatment implemented today

Recommended Follow-up Care: looking into pricing for bartonella testing. will recheck/touch base with owner when this is available; may go to local rDVM for testing due to proximity

Miscellaneous results from (b) (6)

(b)(6) Requisition ID: (b) (6) Posted Final Ascn: (b) (6) Profile: Histopathology, Full Written

Report

RE: 7801 History:

Nodule on glottal opening. Episodes since he was 9 months

(b)(6)

Episodes are described as extending his neck repeatedly and gagging/choking and swallowing. (b) would swallow hard repeatedly and

B:Billing, C:Med note, CB:Call back, CK:Check-in, CM:Communications, D:Diagnosis, DH:Declined to history, E:Examination, ES:Estimates, I:Departing instr, L:Lab result, M:Image cases, P:Prescription, PA:PVL Accepted, PB:problems, PP:PVL Performed, PR:PVL Recommended, R:Correspondence, T:Images, TC:Tentative medl note, V:Vital signs

> Page 15 of 30 Date: 4/20/2018 5:17 PM

Client: (b) (6) Patient: (b) (6)

Phone: (b) (6) Species: Canine Breed: Retriever, Golden Address: (b) (6) Age: 6 Yrs. 2 Mos. Sex: Neutered Male

Color: Blonde

Date Type Staff History

(b)(6)

have continual lip licking with a stridorous noise when breathing. He

licks the air. He will intermittently vomit, but not with every

episode. He has been treated with sucralfate, Cerenia and Pepcid. The

Cerenia seems to help, but does not completely resolve the signs.

Received: Multiple fragments - all processed.

RE: 601 Biopsy

DESCRIPTION/MICROSCOPIC FINDINGS/COMMENTS:

Sections of fragments of an ulcerated inflammatory mass lesion

affecting the glottal region are examined. This lesion is composed of

collagen bundles and fibroblasts arranged haphazardly among moderate

numbers of capillaries. There are moderate numbers of neutrophils in

the stroma. There also is mild edema. No neoplasia or infectious

organisms are seen.

MICROSCOPIC FINDINGS: Chronic-active, proliferative and granulomatous,

inflammation

PROGNOSIS: Good

COMMENT: No neoplasia or infectious organisms are seen.

proliferative inflammatory lesions are common. Most of these lesions

develop secondary to ruptured ducts of submucosal glands but some are

a reaction to a small penetrating foreign body. Excision usually is curative.

PATHOLOGIST:

(b)(6)

PATHOLOGIST: (b)(6) DVM, PhD, DIPLOMATE ACVP email: (b)(6).com, ph: (b)(6)

(b) (6) I (b) (6) For your pet's safety, he/she was intubated for the anesthetic. You may notice

B:Billing, C:Med note, CB:Call back, CK:Check-in, CM:Communications, D:Diagnosis, DH:Declined to history, E:Examination, ES:Estimates, I:Departing instr, L:Lab result, M:Image cases, P:Prescription, PA:PVL Accepted, PB:problems, PP:PVL Performed, PR:PVL Recommended, R:Correspondence, T:Images, TC:Tentative medl note, V:Vital signs

Page 16 of 30 Date: 4/20/2018 5:17 PM

 Client:
 (b) (6)
 Patient:
 (b) (6)

 Phone:
 (b) (6)
 Species:
 Canine
 Breed:
 Retriever, Golden

 Address:
 (b) (6)
 Age:
 6 Yrs. 2 Mos.
 Sex:
 Neutered Male

 (b) (6)
 Color:
 Blonde

| Data Time | C+-#    | I listam.   |
|-----------|---------|---|
| Date Type | Staff   | History   |
| (b) (6)   | (b) (6) | some coughing for the next couple of days. This is normal due to a small amount of irritation to the throat from the endotracheal tube. If the coughing seems excessive please contact our office.  (b) received an anesthetic. Please keep him confined until full recovery. Restrict water intake to small amounts at a time for the next 12-24 hours. Restrict food  |
|           |         | intake to small amounts also; 1/3 of the normal ration this evening. Because the anesthetic can lower his body temperature, keep him where it is warm and dry.  |
| (b) (6)   | (b) (6) | Today's oropharyngeal exam revealed a small white nodule, irregular on the left medial aspect, mid way up vocal fold. with suspected kissing lesion on the right aryepiglottic fold; Assymetry to the left and right arytenoid with seemingly inappropriate function of the left with collapse towards midline; both arytenoids were able to abduct when inspiring but were asymmetrical when this was occurring. edematous and swollen corniculate tubercle bilaterally; prominent tonsils which were erythematous and out of crytps  - nodule on vocal fold with assymetry of arytenoid function: r/o: pharyngeal or laryngeal dysfunction secondary to inflammation, neurogenic or infitrative |
| (b) (6) C | (b) (6) | COMMUNICATIONS WITH CLIENT  (b) (6) 14:10  (b) (6). discussed scope findings. and discussed possible causes for findings. no treatment recommended until results available. okay to d/c at 5 pm.  |
| (b) (6) C | (6) (6) | ENDOSCOPIC EVALUATION Upper Gastrointestinal: oropharyngeal exam: small white nodule, irregular on the left medial aspect, mid way up vocal fold. with suspected kissing lesion on the right aryepiglottic fold; Assymetry to the left and right arytenoid with seemingly inappropriate function of the left with collapse towards midline; both arytenoids were able to abduct when inspiring but were asymmetrical when this was occurring. edematous and swollen corniculate tubercle bilaterally; prominent tonsils which were erythematous and out of crytps   |
|           |         | Lower Gastrointestinal:   |
|           |         | Bronchoscopy:   |
|           |         | Rhinoscopy:   |
|           |         | Cystoscopy:   |

B:Billing, C:Med note, CB:Call back, CK:Check-in, CM:Communications, D:Diagnosis, DH:Declined to history, E:Examination, ES:Estimates, I:Departing instr, L:Lab result, M:Image cases, P:Prescription, PA:PVL Accepted, PB:problems, PP:PVL Performed, PR:PVL Recommended, R:Correspondence, T:Images, TC:Tentative medl note, V:Vital signs

(b) (6)

Page 17 of 30 Date: 4/20/2018 5:17 PM

Client: (b)(6)Phone: (b) (6) Address: (b)(6)

(b) (6)

Patient: Species: Canine Age: 6 Yrs. 2 Mos.

Breed: Retriever, Golden Sex: Neutered Male

Color: Blonde

Date Type Staff History

Other:

Biopsies: 3 biopsies obtained with minimal bleeding

Culture/Sensitivity:

Visual Inspection: suspected dysfunction of the left arytenoid with nodule present

on the left vocal fold.

Initial Recommendations: consider doxepin 100 mg PO q 12 hr pending biopsy

results.

(b) (6) C IM TREATMENT NEW (b)(6)

(b) (6)

Internal Medicine Assessment: (b) is a 2 yo MN golden retriever with episodes of swallowing and what appears to he "air sucking" behavior. ddx include laryngeal, pharyngeal disease, esophageal disease, epiglottal entrapment, epiglottal retroversion

nodule on vocal fold with assymetry of arytenoid function: r/o: pharyngeal or laryngeal dysfunction secondary to inflammation, neurogenic or infitrative

Treatment: no treatment today

Recommended Follow-up Care: pending biopsies consider doxepin 100 mg PO q

12 hr

IM PHYSICAL EXAM (b) (6) C (b)(6)

(b)(6)

Chief Complaint:

History: (b) presented for endoscopic evaluation - prior hx:

(b) is a 3 yo MN golden retriever presenting for further evaluation of episodes that he has been having since he was 9 months old. He was evaluated in May 2014 and lab work and u/s were performed but did not elucidate the cause of his episodes. He was additionally evaluated by (b) and the owner was told the problem was likely neurological but may not be treatable. The owner says the episodes are becoming more frequent and lasting longer. The episodes are described as extending his neck repeatedly and gagging/choking and swallowing. The owner showed a video at the consult and this behavior was witnessed where (b) would swallow hard

B:Billing, C:Med note, CB:Call back, CK:Check-in, CM:Communications, D:Diagnosis, DH:Declined to history, E:Examination, ES:Estimates, I:Departing instr, L:Lab result, M:Image cases, P:Prescription, PA:PVL Accepted, PB:problems, PP:PVL Performed, PR:PVL Recommended, R:Correspondence, T:Images, TC:Tentative medl note, V:Vital signs

> Page 18 of 30 Date: 4/20/2018 5:17

PM

Client: (b)(6)Phone: (b) (6) Address:

(b)(6)(b) (6)

Patient: Species: Canine

Age: 6 Yrs. 2 Mos.

Breed: Retriever, Golden Sex: Neutered Male

Color: Blonde

Date Type Staff History

> repeatedly and have continual lip licking with a stridorous noise when breathing. The owner initially thought he had a hard time breathing. He licks the air. These episodes can occur anytime of day or night. It is initiated by drinking and occured in the exam room after drinking water. Eating is not as much of a trigger. He is eating dry food which the owner waters down. The owner has not tried canned food. She doesn't think that the episodes are related to consistency. He does not have episodes when active and out/about. He seems to have episodes when lying down or the owner will wake up and he will be doing this behavior. On the evening of an episode he will snore when sleeping. When he has an episode, b heads to the front door to go outside and eat grass. He will intermittently vomit but not with every episode. He has no diarrhea. He is eating well. He seems to be acting normally otherwise. He has been treated with sucralfate, cerenia and pepcid. The cerenia seems to help but doesn't completely resove the signs. He has no travel history. He is currently not receiving any medication. He receives flea and tick prevention. He has no other medical problems reported.

Significant Physical Exam Findings: Mentation: BAR

Temperature: 102.4 Pulse: 100 Respiration: panting MM: Pink/CRT < 1 sec.

Hydration Status: adequate Weight: 36.6 kilograms Body Condition Score: 7/9

Oropharyngeal: minimal dental disease; no lesions noted; normal nasal planum;

normal cervical palpation

Eyes/Ears: clear OU; fundic exam WNL OU; clean AU

Integument: full coat; no ectoparasites Peripheral Lymph Nodes: Normal size

Cardiovascular/Respiratory: no murmur, no arrhythmia, ssp, normal by sounds,

eupneic

(b) (6)

Abdominal Palpation: There was no obvious mass or organomegaly, and the

abdomen was non-painful.

Urogenital: neutered male; no prepucial d/c

Musculoskeletal/neurologic: Normal ambulation 4; weak gag; remaining CN WNL;

CP WNL; A complete neurologic and orthopedic exam was not performed.

Lab Work: Chemistry: BUN: 11, Creat: 1.4 - NSF CBC: HCT: 46.9%, WBC: 8.14, neut: 4.10, PLT: 57k

Radiographic Findings: CHIEF COMPLAINT/HISTORY: 5/3/2015. Internal Medicine Assessment: (b) is a 2 yo MN golden retriever with episodes of swallowing and what appears to be "air sucking" behavior. ddx include laryngeal, pharyngeal disease, esophageal disease, epiglottal entrapment, epiglottal retroversion, primary GI disease unlikely, neuro disease -functional problem vs focal seizure.

B:Billing, C:Med note, CB:Call back, CK:Check-in, CM:Communications, D:Diagnosis, DH:Declined to history, E:Examination, ES:Estimates, I:Departing instr, L:Lab result, M:Image cases, P:Prescription, PA:PVL Accepted, PB:problems, PP:PVL Performed, PR:PVL Recommended, R:Correspondence, T:Images, TC:Tentative medl note, V:Vital signs

> Page 19 of 30 Date: 4/20/2018 5:17 PM

Client: Patient: (b)(6)Species: Canine Phone: (b)(6)Address:

Breed: Retriever, Golden Sex: Neutered Male Age: 6 Yrs. 2 Mos. (b)(6)(b) (6)

Color: Blonde

Staff Date Type History

FINDINGS: Three views of the thorax are available for review.

No significant abnormalities are present in the extra-thoracic soft tissues, skeletal structures, pleural and mediastinal spaces, pulmonary and cardiovascular structures, as well as in the visible cranial abdomen.

#### SUMMARY/CONCLUSIONS:

1. Normal thorax with no evidence of megaesophagus.

(b)(4) In-clinic (b) (6) Chemistry results from Laboratory Requisition ID: Posted Final Test Result Reference Range ALB = 2.3 - 4.03.2 g/dL 23 - 212 73 U/L ALKP = 10 - 125ALT = 31 U/L 744 U/L 500 - 1500 AMYL =7 - 27BUN/UREA = 11 mg/dL 7.9 - 12.09.4 mg/dL Ca = 109 - 122 Chloride = 112 mmol/L 110 - 320 257 mg/dL CHOL = 0.5 - 1.8CREA = 1.4 mg/dL GGT < < 0 U/L 0 - 1197 mg/dL 74 - 143GLU = LIPA = 1120 U/L 200 - 1800 PHOS = 4.0 mg/dL 2.5 - 6.83.5 - 5.84.7 mmol/L Potassium = 144 - 160 Sodium = 153 mmol/L 0.0 - 0.9TBIL = 0.3 mg/dL5.2 - 8.2 2.5 - 4.5 TP =  $6.0 \, \text{g/dL}$ GLOB = 2.8 g/dL ALB/GLOB = 1.1 BUN/CREA = 8 Na/K =33 303 mmol/kg OSM calc =

PCV=49% TS= 6.8g/dl (serum norm)

(b) (6) 10:20 AM Staff: (b) (b) (6) V (b) Weight : 36.60 kilograms

(b)(6)

B:Billing, C:Med note, CB:Call back, CK:Check-in, CM:Communications, D:Diagnosis, DH:Declined to history, E:Examination, ES:Estimates, I:Departing instr, L:Lab result, M:Image cases, P:Prescription, PA:PVL Accepted, PB:problems, PP:PVL Performed, PR:PVL Recommended, R:Correspondence, T:Images, TC:Tentative medl note, V:Vital signs

> Page 20 of 30 Date: 4/20/2018 5:17 PM

Client: (b) (6)

Phone: (b) (6)

Address: (b) (6)

(b) (6)

Patient: (b) (6)
Species: Canine
Age: 6 Yrs. 2 Mos.
Color: Blonde

Breed: Retriever, Golden Sex: Neutered Male

Date Type Staff History

Temperature : 102.4
Pulse : 100
Respiration : pant

mm pk, crt <2s

(b) (6)

| Hematology | results from    | (b)(4) In-clinic    |
|------------|-----------------|---------------------|
| Laboratory | Requisition ID: | (b)(6) Posted Final |
| Test       | Result          | Reference Range     |
| HCT =      | 46.9 %          | 37.3 - 61.7         |
| HGB =      | 16.3 g/dL       | 13.1 - 20.5         |
| MCHC =     | 34.8  g/dL      | 32.0 - 37.9         |
| WBC =      | 8.14 K/uL       | 5.05 - 16.76        |
| NEUT =     | 4.10 K/uL       | 2.95 - 11.64        |
| %NEUT =    | 50.4 %          |                     |
| EOS =      | 0.71 K/uL       | 0.06 - 1.23         |
| %EOS =     | 8.7 %           |                     |
| PLT *      | * 57 K/uL L     | 148 - 484           |
| Retics =   | 21.5 K/uL       | 10.0 - 110.0        |
| %Retics =  | 0.3 %           |                     |
| RBC =      | 6.94 M/uL       | 5.65 - 8.87         |
|            | 67.6 fL         | 61.6 - 73.5         |
| MCH =      | 23.5 pg         | 21.2 - 25.9         |
| RDW =      | 18.1 %          | 13.6 - 21.7         |
| MPV -      | fL              | 8.7 - 13.2          |
| PDW -      | fL              | 9.1 - 19.4          |
| PCT -      | %               | 0.14 - 0.46         |
| LYMPHS =   | 2.88 K/uL       | 1.05 - 5.10         |
| %LYMPHS =  | 35.4 %          |                     |
| MONOS =    | 0.43 K/uL       | 0.16 - 1.12         |
| %MONOS =   | 5.3 %           |                     |
| BASO =     | 0.02 K/uL       | 0.00 - 0.10         |
| %BASO =    | 0.2 %           |                     |
|            |                 |                     |

(b) (6) C (b) RADIOGRAPHIC REPORT

RADIOLOGY REPORT - FINAL

(b)(6)

CHIEF COMPLAINT/HISTORY: 5/3/2015. Internal Medicine Assessment: (b) is a 2 yo MN golden retriever with episodes of swallowing and what appears to be "air sucking" behavior. ddx include laryngeal, pharyngeal disease, esophageal disease, epiglottal entrapment, epiglottal retroversion, primary GI disease unlikely, neuro disease -functional problem vs focal seizure.

FINDINGS: Three views of the thorax are available for review.

B:Billing, C:Med note, CB:Call back, CK:Check-in, CM:Communications, D:Diagnosis, DH:Declined to history, E:Examination, ES:Estimates, I:Departing instr, L:Lab result, M:Image cases, P:Prescription, PA:PVL Accepted, PB:problems, PP:PVL Performed, PR:PVL Recommended, R:Correspondence, T:Images, TC:Tentative medl note, V:Vital signs

(b) (6)

Page 21 of 30

Date: 4/20/2018 5:17

Client: (b) (6)

Phone: (b) (6)

Address: (b) (6)

(b) (6)

Patient: (b) (6)
Species: Canine
Age: 6 Yrs. 2 Mos.

Breed: Retriever, Golden Sex: Neutered Male

Color: Blonde

Date Type Staff History

No significant abnormalities are present in the extra-thoracic soft tissues, skeletal structures, pleural and mediastinal spaces, pulmonary and cardiovascular structures, as well as in the visible cranial abdomen.

#### SUMMARY/CONCLUSIONS:

1. Normal thorax with no evidence of megaesophagus.

(b)

(b) (6) CK (b) (6)

Drop off for procedure w/ (b) (6) - CXR, chem III, CBC

Reason for Visit: Medicine Procedure

Date Patient Checked Out: (b) (6) Practice TF

(b) (6) C

COMMUNICATIONS WITH CLIENT

(b) (6) 11:48

Spoke to O and confirmed (b) (6) procedure for tomorrow. Dropping off between 9:30 -10am. Told O no food after midnight and no water after 6am tomorrow. O knows she will not speak to (b) (6) at drop off. She thanked me for calling.

5/3/2015 C

(b) (6) IM TREATMENT NEW 5/3/2015

Internal Medicine Assessment: (b) is a 2 yo MN golden retriever with episodes of swallowing and what appears to he "air sucking" behavior. ddx include laryngeal, pharyngeal disease, esophageal disease, epiglottal entrapment, epiglottal retroversion, primary GI disease unlikely, neuro disease -functional problem vs focal seizure

recommend further evaluation including thoracic radiographs, sedated oral exam and endoscopy +/- fluoroscopy and esophagram.

Treatment: no treatment implemented

Recommended Follow-up Care: to return (b) (6) for further evaluation - chemistry, CBC thoracic radiographs, (b) (6)

B:Billing, C:Med note, CB:Call back, CK:Check-in, CM:Communications, D:Diagnosis, DH:Declined to history, E:Examination, ES:Estimates, I:Departing instr, L:Lab result, M:Image cases, P:Prescription, PA:PVL Accepted, PB:problems, PP:PVL Performed, PR:PVL Recommended, R:Correspondence, T:Images, TC:Tentative medl note, V:Vital signs

(b) (6)

Page 22 of 30

Date: 4/20/2018 5:17

Client: (b) (6) Patient: (b) (6)

Chief Complaint:

Phone: (b) (6) Species: Canine Breed: Retriever, Golden Address: (b) (6) Age: 6 Yrs. 2 Mos. Sex: Neutered Male Color: Blonde

Date Type Staff History

5/3/2015 C (b) (6) IM PHYSICAL EXAM

History: (b) is a 3 yo MN golden retriever presenting for further evaluation of episodes that he has been having since he was 9 months old. He was evaluated in May 2014 and lab work and u/s were performed but did not elucidate the cause of his episodes. He was additionally evaluated by (b) and the owner was told the problem was likely neurological but may not be treatable. The owner says the episodes are becoming more frequent and lasting longer. The episodes are described as extending his neck repeatedly and gagging/choking and swallowing. The owner showed a video at the consult and this behavior was witnessed where (b) would swallow hard repeatedly and have continual lip licking with a stridorous noise when breathing. The owner initially thought he had a hard time breathing. He licks the air. These episodes can occur anytime of day or night. It is initiated by drinking and occured in the exam room after drinking water. Eating is not as much of a trigger. He is eating dry food which the owner waters down. The owner has not tried canned food. She doesn't think that the episodes are related to consistency. He does not have episodes when active and out/about. He seems to have episodes when lying down or the owner will wake up and he will be doing this behavior. On the evening of an episode he will snore when sleeping. When he has an episode, (b) heads to the front door to go outside and eat grass. He will intermittently vomit but not with every episode. He has no diarrhea. He is eating well. He seems to be acting normally otherwise. He has been treated with sucralfate, cerenia and pepcid. The cerenia seems to help but doesn't completely resove the signs. He has no travel history. He is currently not receiving any medication. He receives flea and tick prevention. He has no other medical problems reported.

Significant Physical Exam Findings: Mentation: BAR

Temperature: 101.7 Pulse: 100 Respiration: panting MM: Pink/CRT < 1 sec.

Hydration Status: adequate Weight: 36.7 kilograms Body Condition Score: 7.9

Oropharyngeal: minimal dental disease; no lesions noted; normal nasal planum;

normal cervical palpation

Eyes/Ears: clear OU; fundic exam WNL OU; clean AU

Integument: full coat; no ectoparasites Peripheral Lymph Nodes: Normal size

Cardiovascular/Respiratory: no murmur, no arrhythmia, ssp, normal by sounds,

eupneic

(b) (6)

B:Billing, C:Med note, CB:Call back, CK:Check-in, CM:Communications, D:Diagnosis, DH:Declined to history, E:Examination, ES:Estimates, I:Departing instr, L:Lab result, M:Image cases, P:Prescription, PA:PVL Accepted, PB:problems, PP:PVL Performed, PR:PVL Recommended, R:Correspondence, T:Images, TC:Tentative medl note, V:Vital signs

Page 23 of 30 Date: 4/20/2018 5:17 PM

Client: Patient: (b)(6)Phone: Species: Canine (b) (6) Address: (b)(6)

(b) (6)

Breed: Retriever, Golden Sex: Neutered Male Age: 6 Yrs. 2 Mos. Color: Blonde

Staff Date Type History

Abdominal Palpation: There was no obvious mass or organomegaly, and the

abdomen was non-painful.

Urogenital: neutered male; no prepucial d/c

Musculoskeletal/neurologic: Normal ambulation 4; weak gag; remaining CN WNL; CP WNL; A complete neurologic and orthopedic exam was not performed.

Lab Work: none performed today

Radiographic Findings: none performed today

5/3/2015 CK Reason for Visit: Recheck (b)(6)

Date Patient Checked Out: 05/03/15 Practice TF

11/21/2014 C COMMUNICATIONS WITH CLIENT (b)

> 11/21/2014 13:54

(b) (6) - Myasthenia gravis test was negative, and so the next step for (b) would be an esophageal scope to determine the cause for his clinical signs. Owner thankful,

will call and schedule with IM after thanksgiving.

11/14/2014 CK swallowing issues (b)

Reason for Visit: Consult

Date Patient Checked Out: 11/14/14 Practice TF

5/31/2014 C IM TREATMENT NEW (b)(6)

(b)(6)

5/31/2014

Internal Medicine Assessment: (b) is a 2 yo MN golden retriever with usual episodes of swallowing and what appears to he "air sucking" behavior. ddx include laryngeal, pharyngeal disease, esophageal disease, primary GI disease, neuro

disease -functional problem vs focal seizure

Chemistry - NSF **CBC - NSF** T4: WNL

No evidence of endocrine or metabolic disease based on screening labs.

B:Billing, C:Med note, CB:Call back, CK:Check-in, CM:Communications, D:Diagnosis, DH:Declined to history, E:Examination, ES:Estimates, I:Departing instr, L:Lab result, M:Image cases, P:Prescription, PA:PVL Accepted, PB:problems, PP:PVL Performed, PR:PVL Recommended, R:Correspondence, T:Images, TC:Tentative medl note, V:Vital signs

> Page 24 of 30 Date: 4/20/2018 5:17 PM

 Client:
 (b) (6)
 Patient:
 (b) (6)

 Phone:
 (b) (6)
 Species:
 Canine

 Address:
 (b) (6)
 Age:
 6 Yrs. 2 Mos

(b) (6)

Species: Canine Breed: Retriever, Golden
Age: 6 Yrs. 2 Mos. Sex: Neutered Male
Color: Blonde

Date Type Staff History

Treatment: no treatment implemented at this time

Recommended Follow-up Care: recheck after owner discusses steps with insurance company - to consider chest radiographs, neuro consult, sedated oral exam and endoscopy

5/31/2014 C (b) (6) COMMUNICATIONS WITH CLIENT

5/31/2014 11:29

Spoke with owner and relayed that blood results are all normal. owner would like to speak with insurance prior to scheduling appt. next steps could be to get neuro consult, sedated oral exam and endoscopy

5/31/2014 L Hematology results from (b) (4) Requisition

Posted Final ID: Test Result Reference Range HCT 46 % 36 - 60HGB 15.9 g/dL 12.1 - 20.330 - 38MCHC 34.6 g/dL 8.1 10<sup>3</sup>/uL 4.0 - 15.5WBC 0 - 3Bands 0 % RBC 6.3 10<sup>6</sup>/uL 4.8 - 9.358 - 79 MCV 73 fL 25.2 pg MCH 19 - 28Platelet C 158 10<sup>3</sup>/uL L 170 - 400ADEQUATE -Platelet E ADEQUATE 49 % L 60 - 77 Neutrophil 12 - 3046 % H Lymphocyte Monocytes 3 - 10**4** % Eosinophil 2 - 10 1 % L 0 - 1 Basophils 0 % Absolute N 3969 /uL 2060 - 10600 Absolute B 0 /uL 0 - 150Absolute L 3726 /uL 690 - 4500324 /uL 0 - 840Absolute M 0 - 120081 /uL Absolute E Profile: CBC Ascn: (b)(6)

ASCH: (b) (b) Profile: CBC

Platelet count reflects the minimum number due to platelet clumping.

5/31/2014 L Chemistry results from (b)(4) Requisition

B:Billing, C:Med note, CB:Call back, CK:Check-in, CM:Communications, D:Diagnosis, DH:Declined to history, E:Examination, ES:Estimates, I:Departing instr, L:Lab result, M:Image cases, P:Prescription, PA:PVL Accepted, PB:problems, PP:PVL Performed, PR:PVL Recommended, R:Correspondence, T:Images, TC:Tentative medl note, V:Vital signs

(b)(6)

Page 25 of 30 Date: 4/20/2018 5:17 PM

Client: Patient: (b)(6)

Species: Canine Breed: Retriever, Golden Phone: (b)(6)Sex: Neutered Male Address: Age: 6 Yrs. 2 Mos. (b)(6)Color: Blonde

Date Type Staff History

(b) (6)

Posted Final ID: (b) (6) Test Result Reference Range ALB 3.5 g/dL 2.7 - 4.442 U/L 5 - 131ALKP ALT 28 U/L 12 - 118 AMYL 515 U/L 290 - 1125 15 - 66 20 U/L AST 6 - 31BUN/UREA 14 mg/dL 8.9 - 11.411.1 mg/dL Ca 102 - 120 Chloride 109 mEq/L 92 - 324 CHOL 298 mg/dL 40 U/L L 59 - 895 CK 0.5 - 1.6CREA 1.2 mg/dL 1 - 12 GGT 6 U/L 70 - 138 91 mg/dL GLU 77 - 695 428 U/L LIPA 1.7 mEq/L 1.5 - 2.5Mg 4.0 mg/dL 2.5 - 6.0PHOS 4.8 mEq/L 3.6 - 5.5Potassium Sodium 145 mEq/L 139 - 154 0.1 - 0.3TBIL 0.1 mg/dL5.0 - 7.4ΨЪ 5.9 g/dL 29 - 291 TRIG 113 mg/dL GLOB 2.4 g/dL1.6 - 3.60.8 - 2.0A/G Ratio 1.5 Ratio B/C Ratio 12 Ratio

Endocrinology results from 5/31/2014 L (b)(6) Requisition ID: (b)(6) Final Posted Test Result Reference Range T41.6 ug/dL 0.8 - 3.5

(b)(6) Profile: Total T4 Ascn:

5/31/2014 L Miscellaneous results from (b)(6) Requisition ID: (b)(6) Final Posted

Ascn: (b)(6) Profile: Superchem

RE: 1050 Na/K Ratio 30

RE: 11067 Comment

Hemolysis 1+. No significant analyte interference.

5/30/2014 C ULTRASOUND REPORT NEW (b)(6)

B:Billing, C:Med note, CB:Call back, CK:Check-in, CM:Communications, D:Diagnosis, DH:Declined to history, E:Examination, ES:Estimates, I:Departing instr, L:Lab result, M:Image cases, P:Prescription, PA:PVL Accepted, PB:problems, PP:PVL Performed, PR:PVL Recommended, R:Correspondence, T:Images, TC:Tentative medl note, V:Vital signs

Page 26 of 30 Date: 4/20/2018 5:17 (b)(6)PM

Client: Patient: (b)(6)Phone: Species: Canine (b) (6) Address:

Breed: Retriever, Golden Sex: Neutered Male Age: 6 Yrs. 2 Mos.

Color: Blonde

Date Type Staff History

(b)(6)

(b) (6)

Referring Vet: Hospital:

**ULTRASONOGRAPHIC FINDING:** # of

Films:

Written: 5/30/2014

The liver appeared diffusely normal; the liver margins were smooth. The gall bladder appeared normal-the visible biliary tree is not Gallbladder dilated.

Spleen The spleen appeared normal.

Right Kidney The right kidney had good corticomedullary distinction; Smooth capsule; there were no nephroliths and the renal pelvis was not dilated. The right kidnev measured: 6.73 cm

Left Kidney The left kidney had good corticomedullary distinction, Smooth capsule; there were no nephroliths and the renal pelvis was not dilated. The left kidney measured: 6.55 cm

The urinary bladder appeared normal; no urolith or masses Urinary Bladder

The right adrenal was normal size and shape measuring: 0.45 Right Adrenal cm

Left Adrenal The left adrenal was normal size and shape measuring: 0.54 cm The stomach appeared normal and empty of ingesta

**Small Intestines** The small intestine appeared normal in layering and thickness measuring 0.51 - duodenum

Colon The colon appeared normal.

The pancreatic region appeared normal.

There was no obvious mesenteric or sublumbar Lymph Nodes lymphadenopathy.

Prostate Appeared small and symmetrical for a neutered male.

Uterus

Testicles Not visualized - neutered.

Ovaries

Additional Comments: There was no free fluid noted. There were no overt abnormalities noted to explain patient's clinical signs.

5/30/2014 C IM TREATMENT NEW (b) (6) 5/30/2014

(b)(6)

Internal Medicine Assessment: (b) is a 2 yo MN golden retriever with usual episodes of swallowing and what appears to he "air sucking" behavior. ddx include

B:Billing, C:Med note, CB:Call back, CK:Check-in, CM:Communications, D:Diagnosis, DH:Declined to history, E:Examination, ES:Estimates, I:Departing instr, L:Lab result, M:Image cases, P:Prescription, PA:PVL Accepted, PB:problems, PP:PVL Performed, PR:PVL Recommended, R:Correspondence, T:Images, TC:Tentative medl note, V:Vital signs

> Page 27 of 30 Date: 4/20/2018 5:17 PM

 Client:
 (b) (6)
 Patient:

 Phone:
 (b) (6)
 Species: Canine

 Address:
 (b) (6)
 Age: 6 Yrs. 2

(b) (6)

Species: Canine Breed: Retriever, Golden Sex: Neutered Male

Color: Blonde

Date Type Staff History

laryngeal, pharyngeal disease, esophageal disease, primary GI disease, neuro disease -functional problem vs focal seizure

Treatment: no treatment implemented at this time

Recommended Follow-up Care: pending lab results; consider fluroscopy, sedated oral exam and endoscopy with neuro exam prior.

5/30/2014 C

(b) (6)

IM PHYSICAL EXAM NEW 5/30/2014 22:58

Presenting Complaint:

History: (b) is a 2 yo MN golden retriever presenting for episodes that the owner describes and extending his neck repeatedly and gagging/choking. The owner initially thought he had a hard time breathing. He licks the air. These episodes can occur anytime of day or night. It is not associated with eating or drinking specifically but does occur after drinking. He seems to have episodes when lying down or the owner will wake up and he will be doing this behavior. When he has an episode, (b) heads to the front door to go outside and eat grass. He will intermittently vomit but not with every episode. He has no diarrhea. He used to have diarrhea until his diet was switched to natural balance fish and sweet potato. He has been treated with sucralfate, cerenia and pepcid. The cerenia seems to help but doesn't completely resove the signs. These episodes seemed to start when (b) was 9 mo old and has been progressively more frequent. The last 1-2 weeks he is having daily signs. He has no travel history. He is currently not receiving any medication. He receives flea and tick prevention. He has no other medical problems reported.

Mentation: BAR

Temperature: 102 Pulse: 100 Respiration: panting MM: Pink/CRT < 1 sec.

Hydration Status: adequate Weight: 37.3 kilograms Body Condition Score: 7.9

Oropharyngeal: minimal dental disease; no lesions noted; normal nasal planum;

normal thyroid palpation

Eyes/Ears: clear OU; fundic exam WNL OU; clean AU

Integument: full coat; no ectoparasites Peripheral Lymph Nodes: Normal size

Cardiovascular/Respiratory: no murmur, no arrhythmia, ssp, normal by sounds,

eupneic

Abdominal Palpation: There was no obvious mass or organomegaly, and the

B:Billing, C:Med note, CB:Call back, CK:Check-in, CM:Communications, D:Diagnosis, DH:Declined to history, E:Examination, ES:Estimates, I:Departing instr, L:Lab result, M:Image cases, P:Prescription, PA:PVL Accepted, PB:problems, PP:PVL Performed, PR:PVL Recommended, R:Correspondence, T:Images, TC:Tentative medl note, V:Vital signs

(b) (6)

Page 28 of 30

Date: 4/20/2018 5:17 PM

 Client:
 (b) (6)
 Patient:
 (b) (6)

 Phone:
 (b) (6)
 Species:
 Canine
 Breed:
 Retriever, Golden

 Address:
 (b) (6)
 Age:
 6 Yrs. 2 Mos.
 Sex:
 Neutered Male

 Color:
 Blonde

| Date Type                  | Staff   | History  |  |
|----------------------------|---------|--|--|
|                            |         | abdomen was non-painful. Urogenital: neutered male; no prepucial d/c Musculoskeletal/neurologic: Normal ambulation 4; weak gag; remaining CN WNL; CP WNL; A complete neurologic and orthopedic exam was not performed. Rectal: Normal  Lab Work: cbc, superchem, T4 pending to (b) (4)  Radiographic Findings: none performed  |  |
| 5/30/2014 I<br>5/30/2014 V | (b) (6) | (b) has unusual signs that appear to be a lot of swallowing air. At this time it is not clear why this is happening; however, our plans to further evaluate this include lab work to rule out metabolic abnormalites, Gi malabsorption or thyroid problems. These tests are pending and I will call you when results are available. The next steps would include a neurology consultation, sedated oral exam followed by endoscopy to evaluate his clinical signs +/- chest radiographs.  May 30, 2014 12:26 PM Staff: (b) |  |
|                            |         | Weight : 37.30 kilograms   |  |
| 5/30/2014 V                |         | May 30, 2014 12:26 PM  |  |
| 5/30/2014 CK               | (b) (6) | Consult for possible scope Reason for Visit: Consult Date Patient Checked Out: 05/30/14 Practice TF  |  |
| 5/30/2014 L                | (b) (6) | Chemistry results from (b)(4) Requisition ID: (b)(6) Posted Final Test Result Reference Range COBALAMIN 442 ng/L 284 - 836 FOLATE 6.9 ug/L 4.8 - 19.0 Ascn: (b)(6) SS MN CANINE  |  |
| 5/29/2014 C                | (b) (6) | COMMUNICATIONS WITH CLIENT 5/29/2014 11:08   |  |

© © confirmed 5/30 apt at 1130

(b) (6)

B:Billing, C:Med note, CB:Call back, CK:Check-in, CM:Communications, D:Diagnosis, DH:Declined to history, E:Examination, ES:Estimates, I:Departing instr, L:Lab result, M:Image cases, P:Prescription, PA:PVL Accepted, PB:problems, PP:PVL Performed, PR:PVL Recommended, R:Correspondence, T:Images, TC:Tentative medl note, V:Vital signs

Page 29 of 30 Date: 4/20/2018 5:17 PM

Client: (b) (6) Patient:

Phone: (b) (6)
Address: (b) (6)
(b) (6)

Patient: (b) (6)
Species: Canine
Age: 6 Yrs. 2 Mos.

Breed: Retriever, Golden Sex: Neutered Male

Color: Blonde

| Date Type   | Staff   | History   |
|-------------|---------|---|
| 5/27/2014 C | (b) (6) | RECEPTION ACTIONS NOTE  Recevied fax from (b) (6). Placed in box under "****  |
| 5/27/2014 C | (b) (6) | RECEPTION ACTIONS NOTE ***ADDENDUM 5/27/2014 recv'd fax from (b) (6) and (b) (6) in black bx under '%.  ADDENDUM on 5/27/2014 at 12:49:24 from (b) (6) Recv'd fax from (b) (6). Placed in black box under '%. |

B:Billing, C:Med note, CB:Call back, CK:Check-in, CM:Communications, D:Diagnosis, DH:Declined to history, E:Examination, ES:Estimates, I:Departing instr, L:Lab result, M:Image cases, P:Prescription, PA:PVL Accepted, PB:problems, PP:PVL Performed, PR:PVL Recommended, R:Correspondence, T:Images, TC:Tentative medl note, V:Vital signs

(b) (6)

Page 30 of 30 Date: 4/20/2018 5:17 PM

From: Milton, Nanette

Palmer, Lee Anne; Rotstein, David; McDermott, Patrick; DeLancey, Siobhan; Burkholder, William; Hartogensis, To:

Martine; Norris, Anne; Jones, Jennifer L; Carey, Lauren

Subject: Information: PFI & CVM Webinar on July 19 (pre-meeting)

Attachments: PFI Questions for CVM Regarding DCM.docx

Hi Nanette,

Please send the attached questions to the CVM folks attending the webinar on the 19th.

Can you set up a pre-meeting from CVM so we can discuss?

Also, let PFI know who will be attending from CVM.

Thanks! Martine

From: Dana Brooks [mailto:Dana@petfoodinstitute.org <mailto:Dana@petfoodinstitute.org>]

Sent: Thursday, July 12, 2018 9:23 AM

To: Hartogensis, Martine < Martine. Hartogensis@fda.hhs.gov < mailto: Martine. Hartogensis@fda.hhs.gov >>

Cc: Tabor, Peter epetfoodinstitute.org <mailto:peter@petfoodinstitute.org>

Subject: Information: PFI & CVM Webinar on July 19

Importance: High

Martine.

I wanted to reconfirm the webinar is scheduled for July 19. I'm sharing some questions with you in advance that may be asked by our members. These are the questions that our producer members presented to PFI as we informed them of the DCM incidents. I hope this is helpful to your team.

Please let us know who will be joining the call. We will do the same from our end.

Thank you so much, Dana Brooks

-- Do not delete or change any of the following text. --

Join WebEx meeting <a href="https://fda1.webex.com/fda1/j.php?MTID=md1669c061ce203d0436a270da081f36e">https://fda1.webex.com/fda1/j.php?MTID=md1669c061ce203d0436a270da081f36e</a>

Meeting number (access code):

Meeting password:

Join by phone

+1-877-465-7975 US Toll Free

Global call-in numbers <a href="https://fda1.webex.com/fda1/globalcallin.php?serviceType=MC&ED=7002862&tollFree=1">https://fda1.webex.com/fda1/globalcallin.php?serviceType=MC&ED=7002862&tollFree=1</a> | Toll-free calling restrictions <a href="https://e-meetings.verizonbusiness.com/global/pdf/Verizon\_Audio\_Conferencing\_Global\_Access\_Information\_August2017.pdf">https://e-meetings.verizonbusiness.com/global/pdf/Verizon\_Audio\_Conferencing\_Global\_Access\_Information\_August2017.pdf</a>

Can't join the meeting? <a href="https://collaborationhelp.cisco.com/article/WBX000029055">https://collaborationhelp.cisco.com/article/WBX000029055</a>

 $If you are a host, go here < https://fda1.webex.com/fda1/j.php?MTID = m0dab1d42838e7d6c5224d9d372e353d1 > \ to view host information.$ 

IMPORTANT NOTICE: Please note that this WebEx service allows audio and other information sent during the session to be recorded, which may be discoverable in a legal matter. By joining this session, you automatically consent to such recordings. If you do not consent to being recorded, discuss your concerns with the host or do not join the session.

### **PFI Questions for FDA CVM Regarding DCM**

Questions Regarding the Language and Overall Scope of the Investigation

Is "grain-free" an adequate descriptor of the category of diets being examined?

Dr. Lisa Freeman at Tufts University indicates the incidence of DCM is associated with more than just grain-free diets: <a href="http://vetnutrition.tufts.edu/2018/06/a-broken-heart-risk-of-heart-disease-in-boutique-or-grain-free-diets-and-exotic-ingredients/">http://vetnutrition.tufts.edu/2018/06/a-broken-heart-risk-of-heart-disease-in-boutique-or-grain-free-diets-and-exotic-ingredients/</a>.

Will FDA CVM consider the need for further evaluation of any link between pet food diets and incidence of DCM before deciding whether to issue a public notice?

### **Questions Regarding Investigation History**

Can FDA CVM share more information regarding the breeds of dogs and ages involved in its observations, including information on which breeds it believes are predisposed to DCM? Also, has FDA CVM looked into the relationships between dogs exhibiting DCM to determine whether/how genetics could be playing a role in the observed cases of DCM? Can the FDA share the details around the formal diagnoses of DCM in these dogs? Were the diagnoses based on clinical pathology blood or serum samples alone? Was there any supporting electrocardiographic data for these animals? Similarly, were the diagnoses confirmed with medical imaging data or post-mortem gross pathology/histopathology evaluations?

Can FDA CVM share the comprehensive diet histories of the impacted animals and the total dietary fiber, soluble fiber and viscous fiber content of the diets tested?

Is a nutritionist gathering diet history information as part of FDA's investigation?

What were the protein sources and digestibility in each of these diets?

Were any (paired or whole) blood or plasma tests for taurine performed? Was any urine taurine measured before or after treatment?

In the case of the dog that improved with a diet change from one grain-free diet to another, what were the dietary taurine levels, total dietary fiber levels and digestibility percentages of the implicated and treatment diets?

In dogs whose condition improved, in addition to diet change, what level of taurine supplementation was given?

How much of the research presented at the ACVIM forum (on June 14) represents the full series of complaints that FDA CVM is investigating?

Does FDA CVM believe that other brands are implicated as well, and, if so, what are the data used by the agency to reach this conclusion?

Is there a common supplier or co-manufacturer of ingredients and/or products? Given that not all grain-free diets are linked to an increase in DCM, has the agency evaluated other grain-free diets that share the same legume sources as the diets consumed by dogs that developed DCM?

Are there other pathologies being considered?

Research presented at ACVIM did not definitively conclude that the recently observed increase in DCM is a taurine issue (although low taurine has previously been linked to increased incidence of DCM).

What is known about the formulations, ingredient handling and processing conditions for the diets that FDA CVM considers possibly associated with DCM?
What is known about the amino acid balance in the diets containing pulses?

### Questions Regarding Certain Product Attributes and the Incidence of DCM

Has FDA CVM considered whether there might be a connection between products that are not adding sufficient sources of vitamins and minerals and the incidence of DCM? What evaluations have been done to determine the presence/absence of sufficient vitamins and minerals in any of the diets identified as linked to incidents of DCM? Has FDA CVM considered what impact other dietary factors have on the intestinal tract in light of the tendency of many grain-free diets to contain higher levels of soluble fiber as compared to conventional diets?

If taurine is not recognized as an essential nutrient for dogs and there is no standard developed, is FDA CVM considering recommending a minimum taurine level for all dog food diets?

If a taurine requirement were to be proposed for dogs, would the requirement be based on repletion data or data shown to maintain normal blood taurine levels?

Since the whole blood taurine was normal in tested dogs that were fed a grain-free diet, is taurine supplementation through food effective?

Are the taurine dosage levels used in the treatment of DCM cases safe for long-term use?

Is FDA CVM examining the presence of certain legumes and their levels as potentially impacting the synthesis of taurine? If so, what conclusions have been drawn?

What other anti-nutrient factors may be present in legumes, tubers and other non-grain-type ingredients? Can these factors be measured in the finished product and can safe-levels be set against these?

Green peas have been a common ingredient in single animal protein source diets since the 1990s. Have there been any proposed mechanisms to explain why there is an emergence of pea- association in DCM?

Given the growing trend today toward pet food recipes that utilize novel ingredients over conventional ingredient diets (such as corn, wheat, soy, chicken, pork), is there consideration that the current generation of pet foods will require a unique set of nutrient requirements based on new knowledge of ingredient-nutrient interactions and manufacturing capabilities? What efforts would be needed to redefine nutrient requirements?

#### Diets reported in cases received by FDA-CVM between 7/12/2018 and 8/14/2018 per online searches

#### 4Health GF Beef & Potato:

#### Ingredients:

Beef, Beef Meal, Pea Protein, Dried Peas, Whole Potato, Pea Flour, Poultry Fat (preserved with Mixed Tocopherols), Dried Plain Beet Pulp, Natural Flavor, Whole Flaxseed, Salt, Potassium Chloride, Brewers Dried Yeast, Zinc Proteinate, Vitamin E Supplement, Iron Proteinate, L-Ascorbyl-2-Polyphosphate (source of Vitamin C), Choline Chloride, Manganese Proteinate, Dried Bacillus Coagulans Fermentation Product, Copper Proteinate, Niacin, d-Calcium Pantothenate, Biotin, Sodium Selenite, Vitamin A Supplement, Riboflavin Supplement, Thiamine Mononitrate, Vitamin B12 Supplement, Calcium Iodate, Pyridoxine Hydrochloride (source of Vitamin B6), Vitamin D3 Supplement, Folic Acid.

#### 4Health GF Large breed formula:

#### Ingredients:

Turkey, Turkey Meal, Garbanzo Beans, Lentils, Peas, Potatoes, Tapioca, Chicken Fat (Preserved with Mixed Tocopherols), Egg Product, Tomato Pomace, Natural Flavor, Flaxseed, Ocean Fish Meal, Salt, Choline Chloride, Glucosamine Hydrochloride, Dried Chicory Root, Tomatoes, Blueberries, Raspberries, Chondroitin Sulfate, Yucca Schidigera Extract, Dried Lactobacillus Acidophilus Fermentation Product, Dried Bifidobacterium Animalis Fermentation Product, Dried Lactobacillus Reuteri Fermentation Product, Vitamin E Supplement, Beta Carotene, Iron Proteinate, Zinc Proteinate, Copper Proteinate, Ferrous Sulfate, Zinc Sulfate, Copper Sulfate, Potassium Iodide, Thiamine Mononitrate (Vitamin B1), Manganese Proteinate, Manganous Oxide, Ascorbic Acid, Vitamin A Supplement, Biotin, Niacin, Calcium Pantothenate, Manganese Sulfate, Sodium Selenite, Pyridoxine Hydrochloride (Vitamin B6), Vitamin B12 Supplement, Riboflavin (Vitamin B2), Vitamin D Supplement, Folic Acid.

#### ALL Acana products are grain-free per their website

Acana Singles Lamb & Apple (single protein source):

ACANA Lamb & Apple features one single, easily digestible animal protein. Fresh and raw lamb meat, organs and cartilage are delivered in WholePrey ratios and supply virtually all the necessary nutrients, vitamins and amino acids naturally and completely.

Deboned lamb, lamb meal, whole lentils, whole peas, lamb liver, pollock oil, lentil fiber, pea starch, lamb fat, apples, natural lamb flavor, lamb cartilage, lamb tripe, pumpkin, salt, mixed tocopherols (preservative), zinc proteinate, dried kelp, calcium pantothenate, taurine, freeze dried lamb liver, copper proteinate, chicory root, turmeric, dried lactobacillus acidophilus fermentation product, dried bifidobacterium animalis fermentation product, dried lactobacillus casei fermentation product.

#### Acana Pork & Squash Singles:

Deboned pork, pork meal, whole lentils, pork liver, pork fat, whole peas, lentil fiber, pea starch, butternut squash, pollock oil, natural pork flavor, pork cartilage, pumpkin, salt, mixed tocopherols (preservative), zinc proteinate, dried kelp, calcium pantothenate, taurine, freeze dried pork liver, copper proteinate, chicory root, turmeric, dried lactobacillus acidophilus

fermentation product, dried bifidobacterium animalis fermentation product, dried lactobacillus casei fermentation product

#### Acana Duck & Pear Singles:

Deboned duck, duck meal, whole lentils, whole peas, duck liver, duck fat, lentil fiber, pears, pollock oil, pea starch, natural duck flavor, duck cartilage, pumpkin, salt, mixed tocopherols (preservative), zinc proteinate, dried kelp, calcium pantothenate, vitamin A acetate, freeze dried duck liver, copper proteinate, chicory root, turmeric, dried lactobacillus acidophilus fermentation product, dried bifidobacterium animalis fermentation product, dried lactobacillus casei fermentation product.

### Blue Buffalo Life Protection Formula Chicken & Brown Rice NOT GF:

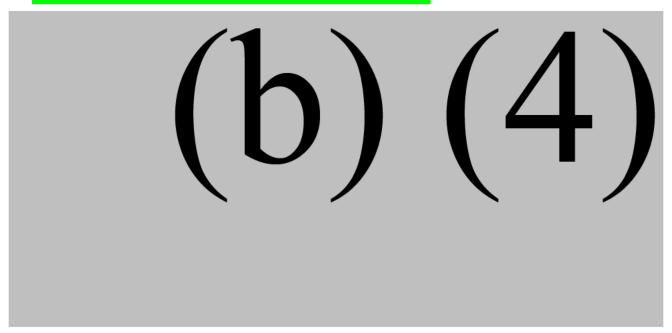

Blue Buffalo Freedom Chicken (GF)

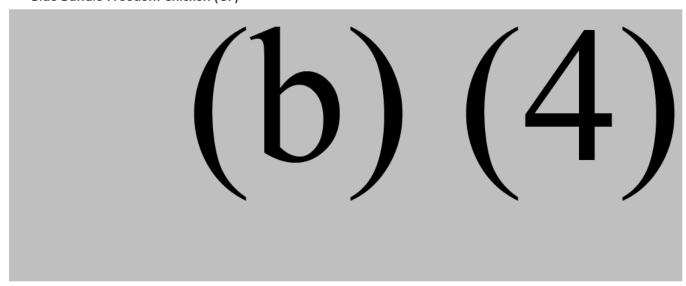



Blue Buffalo Blue Basics Salmon & Potato Recipe Adult (Limited-Ingredient, Grain Free)



## Blue Buffalo Life Protection Lamb (NOT GF):



Blue Buffalo Wilderness Chicken

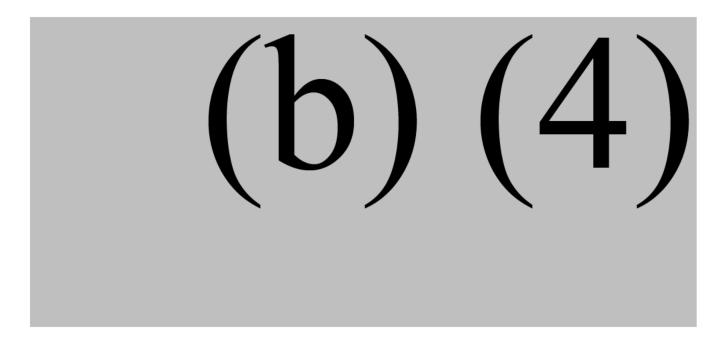

Blue Buffalo Wilderness Salmon:

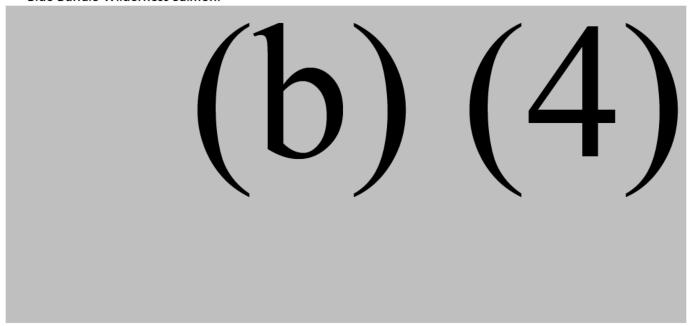

California Natural - LID - GF - Kangaroo Red Lentils

Ingredients

Kangaroo; Red Lentils; Green Lentils; Peas; Sunflower Oil (Preserved with Mixed Tocopherols); Flaxseed; Pea Fiber; Dicalcium Phosphate; Natural Flavors; Calcium Carbonate; Salt; DL-Methionine; Minerals (Zinc Proteinate, Iron Proteinate, Copper Proteinate, Manganese Proteinate, Calcium Iodate); Vitamins (Betaine Hydrochloride, Vitamin A Supplement, Niacin Supplement, Calcium Pantothenate, Beta

Carotene, Vitamin B12 Supplement, Vitamin D3 Supplement, Riboflavin Supplement, Pyridoxine Hydrochloride, Thiamine Mononitrate, Biotin, Folic Acid); Vitamin E Supplement; Rosemary Extract

#### Cal Naturals Venison and Green Lentils:

#### Ingredients

Venison, Green Lentils, Red Lentils, Peas, Sunflower Oil (Preserved with Mixed Tocopherols), Flaxseed, Pea Fiber, Calcium Carbonate, Dicalcium Phosphate, Natural Flavors, Salt, Potassium Chloride, DL-Methionine, Taurine, Minerals (Zinc Proteinate, Iron Proteinate, Copper Proteinate, Manganese Proteinate, Calcium Iodate) Vitamin E Supplement, Vitamins (Betaine Hydrochloride, Vitamin A Supplement, Niacin Supplement, Calcium Pantothenate, Beta Carotene, Vitamin B12 Supplement, Vitamin D3 Supplement, Riboflavin Supplement, Pyridoxine Hydrochloride, Thiamine Mononitrate, Biotin, Folic Acid) Rosemary Extract

#### Canidae GF Pure Land Bison LID

Bison, lamb meal, sweet potatoes, peas, lentils, carrots, pork meal, tapioca, canola oil, suncured alfalfa, natural flavor, minerals (iron proteinate, zinc proteinate, copper proteinate, ferrous sulfate, zinc sulfate, copper sulfate, potassium iodide, manganese proteinate, manganous oxide, manganese sulfate, sodium selenite), vitamins (vitamin E supplement, thiamine mononitrate, ascorbic acid, vitamin A supplement, biotin, niacin, calcium pantothenate, pyridoxine hydrochloride, vitamin B12 supplement, riboflavin, vitamin D3 supplement, folic acid), choline chloride, mixed tocopherols (a preservative), dried enterococcus faecium fermentation product, dried lactobacillus acidophilus fermentation product, dried lactobacillus casei fermentation product, dried lactobacillus plantarum fermentation product, dried trichoderma longibrachiatum fermentation extract.

#### Canidae GF Pure Fields Small Breed:

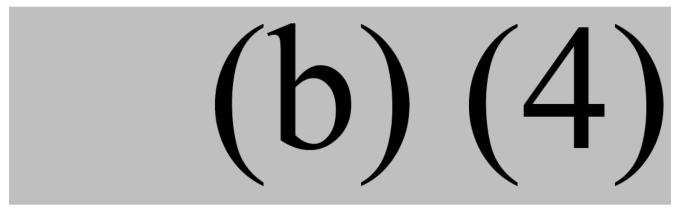

Diamond Naturals Grain-free: example – chose beef, but chicken & white fish flavors also had same top pulses

Beef, lamb meal, sweet potatoes, peas, lentils, pea flour, canola oil (preserved with mixed tocopherols), tomato pomace, flaxseed, fish meal, natural flavor, salmon oil (source of DHA), salt, DL-methionine, choline chloride, taurine, dried chicory root, yucca schidigera extract, tomatoes, blueberries, raspberries, dried Lactobacillus plantarum fermentation product, dried Bacillus subtilis fermentation product, dried Lactobacillus acidophilus fermentation product, dried Enterococcus faecium fermentation product, dried Bifidobacterium animalis fermentation product, vitamin E supplement, iron proteinate, zinc proteinate, copper proteinate, ferrous sulfate, zinc sulfate, copper sulfate, potassium iodide, thiamine mononitrate (vitamin B1), manganese proteinate, manganous oxide, ascorbic acid, vitamin A supplement, biotin, niacin, calcium pantothenate, manganese sulfate, sodium selenite, pyridoxine hydrochloride (vitamin B6), vitamin B12 supplement, riboflavin (vitamin B2), vitamin D supplement, folic acid.

Earthborn Holistic Coastal Catch: (Grain-free Formulas – ALL their dry foods)

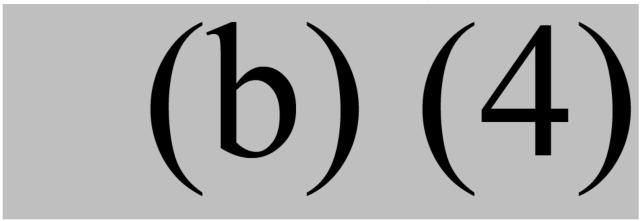

Earthborn Holistic Meadow Feast (GF):

(b) (4)

Earthborn Holistic Great Plains (GF):

(b) (4)

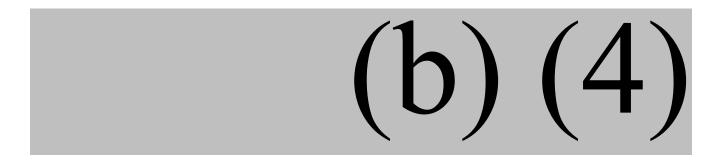

First-Mate Weight Control Senior Pacific Ocean Fish Meal Formula LID GF dry

Ingredients

(b) (4)

(b) (4)

Fromm:

Fromm Heartland Gold Large Breed (GF)

(b) (4)

Fromm Four Star Lamb & Lentil (GF)

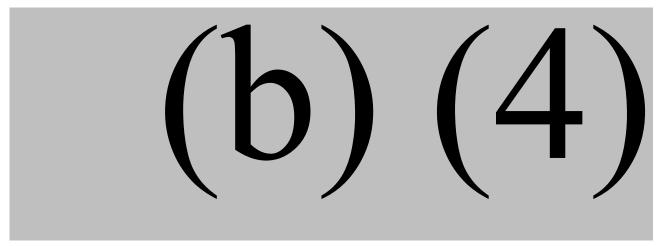

Fromm Four Star Surf & Turf (GF)

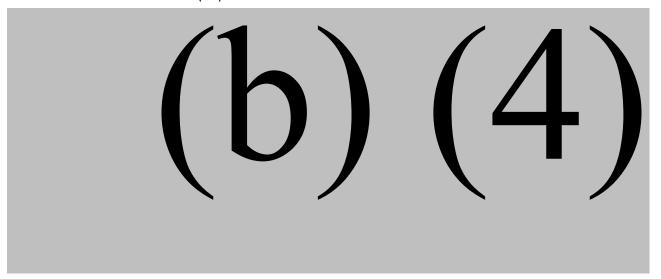

Farmina – Chicken and Pomegranate – has both no grain and low grain dry foods (not sure which fed)

Halo Salmon (no other info)

Ingredients

(b)(4)

Halo Salmon GF – ingredients not given

#### Kirkland Signature Healthy Weight Formula:

Chicken meal, brown rice, peas, cracked pearled barley, millet, powdered cellulose, oatmeal, chicken, rice bran, potatoes, dried beet pulp, chicken fat (preserved with natural tocopherols), natural flavor, flaxseed, fish meal, egg product, choline chloride, glucosamine hydrochloride, dried chicory root, chondroitin sulfate, L-Carnitine, dried Lactobacillus acidophilus fermentation product, dried Bifidobacterium animalis fermentation product, dried Lactobacillus reuteri fermentation product, carrots, dried kelp, apples, cranberries, rosemary extract, parsley flake, vitamin E supplement, iron proteinate, zinc sulfate, copper sulfate, potassium iodide, thiamine mononitrate, manganese proteinate, manganous oxide, ascorbic acid, vitamin A supplement, biotin, niacin, calcium pantothenate, manganese sulfate, sodium selenite, pyridoxine hydrochloride (vitamin B6), vitamin B12 supplement, riboflavin, vitamin D supplement, folic acid.

Lotus Oven-Baked Fish Recipe Grain-free Dry dog food:

Sardine, Pollock, Dried Potato, Dried Peas, Dried Egg Product, Pea Fiber, Tapioca Flour, Organic Soybean Oil(Preserved with Mixed Tocopherols and Citric Acid) Brewers Dried Yeast, Dicalcium Phosphate, Sweet Potatoes, Monosodium Phosphate, Whole Ground Flaxseed, Calcium Carbonate, Sea Salt, Salmon Oil, Olive Oil, Carrots, Apples, Garlic, Spinach, Pumpkin, Blueberries, Dried Kelp, Zinc Proteinate, Iron Proteinate, Vitamin E Supplement, Copper Proteiante, Manganese Proteinate, Niacin, Sodium Selenite, Calcium Pantothenate, Inulin, Yucca Schidigera, Dried Lactobacillus Acidophilus Fermentation Solubles, Lactobacillus Lactis Fermentation Solubles and Lactobacillus Casei Fermentation Solubles, Folic Acid, Vitamin A Supplement, Riboflavin Supplement, Calcium Iodate, Vitamin B12 Supplement, Thiamine Mononitrate, Pyridoxine Hydrochloride, Vitamin D3 Supplement, Rosemary Extract.

Merrick Lil' Plates - TUBBED: (GF) (lots of other flavors – all gf)

Petite Pot Pie: Deboned Chicken, Chicken Broth, Turkey Broth, Chicken Liver, Dried Egg Whites, Potato Starch, Potatoes, Carrots, Peas, Apples, Guar Gum, Sunflower Oil, Tricalcium Phosphate, Salt, Sodium Phosphate, Natural Flavor, Potassium Chloride, Calcium Carbonate, Minerals (Zinc Amino Acid Chelate, Iron Amino Acid Chelate, Copper Amino Acid Chelate, Manganese Amino Acid Chelate, Sodium Selenite, Cobalt Amino Acid Chelate, Potassium Iodide), Choline Chloride, Vitamins (Vitamin E Supplement, Thiamine Mononitrate, Niacin Supplement, D-Calcium Pantothenate, Vitamin A Supplement, Riboflavin

Supplement, Biotin, Vitamin B12 Supplement, Pyridoxine Hydrochloride, Vitamin D3 Supplement, Folic Acid), Rosemary, Sage, Thyme, Xanthan Gum.

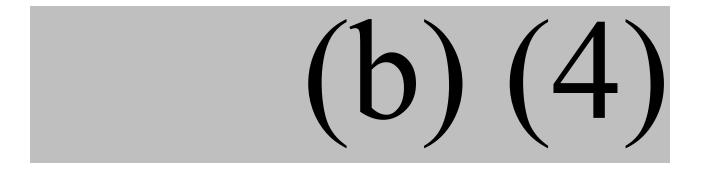

(b) (4)

Merrick Grain-free Rabbit and Chickpea:



Wellness CORE Grain-free Wild Game (proteins vary)

New Formulation: Duck, Lamb Meal, Chickpeas, Peas, Turkey Meal, Lentils, Pea Protein, Chicken Fat (Preserved with Mixed Tocopherols), Tomato Pomace, Wild Boar, Rabbit, Ground Flaxseed, Dried Egg Product, Natural Duck Flavor, Choline Chloride, Spinach, Broccoli, Potassium Chloride, Kale, Vitamin E Supplement, Carrots, Parsley, Apples, Blueberries, Taurine, Mixed Tocopherols Added to Preserve Freshness, Zinc Proteinate, Glucosamine Hydrochloride, Chondroitin Sulfate, Zinc Sulfate, Calcium

Carbonate, Niacin, Ferrous Sulfate, Iron Proteinate, Beta-Carotene, Vitamin A Supplement, Copper Sulfate, Thiamine Mononitrate, Copper Proteinate, Manganese Proteinate, Manganese Sulfate, D-Calcium Pantothenate, Sodium Selenite, Pyridoxine Hydrochloride, Chicory Root Extract, Yucca Schidigera Extract, Riboflavin, Vitamin D3 Supplement, Biotin, Calcium Iodate, Vitamin B12 Supplement, Folic Acid, Ascorbic Acid (Vitamin C), Dried Lactobacillus Plantarum Fermentation Product, Dried Enterococcus Faecium Fermentation Product, Dried Lactobacillus Casei Fermentation Product, Dried Lactobacillus Acidophilus Fermentation Product, Rosemary Extract, Green Tea Extract, Spearmint Extract.



Natural Balance (Dick Van Patten's ) LID Sw P & Venison



Sweet Potatoes, Venison, Pea Protein, Potato Protein, Canola Oil (Preserved with Mixed Tocopherols), Brewers Dried Yeast, Natural Flavor, Dicalcium Phosphate, Salmon Oil (Preserved with Mixed Tocopherols), Flaxseed, Dried Potato Products, Calcium Carbonate, Salt, Dl-Methionine, Minerals (Zinc Proteinate, Zinc Sulfate, Ferrous Sulfate, Iron Proteinate, Copper Sulfate, Copper Proteinate, Manganese Sulfate, Manganese Proteinate, Calcium Iodate, Sodium Selenite), Choline Chloride, Vitamins (Vitamin E Supplement, Niacin, D-Calcium Pantothenate, Vitamin A Supplement, Riboflavin Supplement, Thiamine Mononitrate, Vitamin D3 Supplement, Pyridoxine Hydrochloride, Folic Acid, Biotin, Vitamin B12

Supplement), Taurine, Mixed Tocopherols (Preservative), Rosemary Extract, Green Tea Extract, Spearmint Extract.

Natural Balance Sw P and Bison:



Old Formula:

(b) (4)

Natural Balance LID chicken & sw pot gf:

(b) (4)

Natural Balance Sw Pot and Fish LID GF

Sweet Potatoes, Salmon, Menhaden Fish Meal, Potato Protein, Canola Oil (Preserved with Mixed Tocopherols), Natural Flavor, Dried Potato Products, Salt, Salmon Oil (Preserved with Mixed Tocopherols), Dl-Methionine, Minerals (Zinc Proteinate, Zinc Sulfate, Ferrous Sulfate, Iron Proteinate, Copper Sulfate, Copper Proteinate, Manganese Sulfate, Manganese Proteinate, Calcium Iodate, Sodium Selenite), Vitamins (Vitamin E Supplement, Niacin, D-Calcium Pantothenate, Vitamin A Supplement, Riboflavin Supplement, Thiamine Mononitrate, Vitamin D3 Supplement, Pyridoxine Hydrochloride, Folic

Acid, Biotin, Vitamin B12 Supplement), Choline Chloride, Flaxseed, Potassium Chloride, Taurine, Citric Acid (Preservative), Mixed Tocopherols (Preservative), Rosemary Extract.

Nature's Domain (Kirkland - GF) Salmon & Sw P

Salmon meal, sweet potatoes, peas, potatoes, canola oil, ocean fish meal, pea protein, potato fibre, natural flavour, flaxseed, salt, choline chloride, dried chicory root, tomatoes, blueberries, raspberries, yucca schidigera extract, dried Lactobacillus acidophilus fermentation product, dried Bifidobacterium animalis fermentation product, dried Lactobacillus reuteri fermentation product, vitamin E supplement, iron proteinate, zinc proteinate, copper proteinate, ferrous sulfate, zinc sulfate, copper sulfate, potassium iodide, thiamine mononitrate (vitamin B1), manganese proteinate, manganous oxide, ascorbic acid, vitamin A supplement, biotin, niacin, calcium pantothenate, manganese sulfate, sodium selenite, pyridoxine hydrochloride (vitamin B6), vitamin B12 supplement, riboflavin (vitamin B2), vitamin D supplement, folic acid.

Nature's Domain GF turkey meal & sw p:

Turkey meal, sweet potatoes, peas, potatoes, canola oil, tomato pomace, flaxseed, natural flavor, salmon oil (a source of DHA), salt, choline chloride, dried chicory root, tomatoes, blueberries, raspberries, yucca schidigera extract, dried Lactobacillus acidophilus fermentation product, dried Bifidobacterium animalis fermentation product, dried Lactobacillus reuteri fermentation product, vitamin E supplement, iron proteinate, zinc proteinate, copper proteinate, ferrous sulfate, zinc sulfate, copper sulfate, potassium iodide, thiamine mononitrate (vitamin B1), manganese proteinate, manganous oxide, ascorbic acid, vitamin A supplement, biotin, niacin, calcium pantothenate, manganese sulfate, sodium selenite, pyridoxine hydrochloride (vitamin B6), vitamin B12 supplement, riboflavin (vitamin B2), vitamin D supplement, folic acid.

Nature's Domain Organic Chicken and Pea (GF):

Organic chicken, organic peas, organic lentils, organic garbanzo beans, organic sweet potatoes, organic potatoes, organic canola oil (preserved with mixed tocopherols), organic sunflower meal, organic canola meal, organic flaxseed, natural flavor, organic pea protein, calcium carbonate, choline chloride, taurine, organic kelp, vitamin E supplement, iron proteinate, zinc proteinate, copper proteinate, ferrous sulfate, zinc sulfate, copper sulfate, potassium iodide, thiamine mononitrate (vitamin B1), manganese proteinate, manganous oxide, ascorbic acid, vitamin A supplement, biotin, niacin, calcium pantothenate, manganese sulfate, sodium selenite, pyridoxine hydrochloride (vitamin B6), vitamin B12 supplement, riboflavin (vitamin B2), vitamin D supplement, folic acid.

Nature's Domain Beef meal and sw pot (GF):

Beef meal, sweet potatoes, garbanzo beans, peas, canola oil, egg product, pea flour, tomato pomace, flaxseed, brewers yeast, natural flavor, potato protein, pea protein, salmon oil (a source of DHA), salt, choline chloride, dried chicory root, yucca schidigera extract, tomatoes, blueberries, raspberries, dried Lactobacillus acidophilus fermentation product, dried Bifidobacterium animalis fermentation product, dried Lactobacillus reuteri fermentation product, vitamin E supplement, iron proteinate, zinc proteinate, copper proteinate, ferrous sulfate, zinc sulfate, copper sulfate, potassium iodide, thiamine mononitrate

(vitamin B1), manganese proteinate, manganous oxide, ascorbic acid, vitamin A supplement, biotin, niacin, calcium pantothenate, manganese sulfate, sodium selenite, pyridoxine hydrochloride (vitamin B6), vitamin B12 supplement, riboflavin (vitamin B2), vitamin D supplement, folic acid.

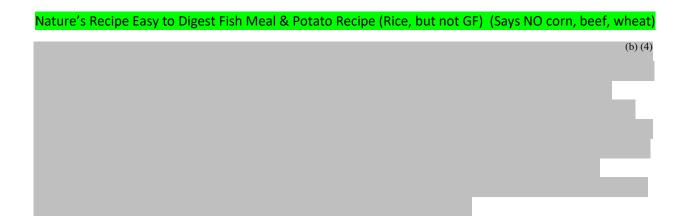

### NutriSource chicken pea GF

Chicken, chicken meal, peas, pea starch, pea flour, chicken fat (preserved with mixed tocopherols and citric acid), flax seeds, alfalfa meal, natural turkey and chicken flavors, salmon meal (a source of fish oil), dried tomato pomace, sunflower oil, dried brewers yeast, dried egg product, salt, potassium chloride, minerals (zinc proteinate, iron proteinate, copper proteinate, manganese proteinate, cobalt proteinate, selenium yeast), vitamins (vitamin A acetate, vitamin D3 supplement, vitamin E supplement, niacin, d-calcium pantothenate, thiamine mononitrate, pyridoxine hydrochloride, riboflavin supplement, folic acid, biotin, vitamin B12 supplement), lactic acid, glucosamine hydrochloride, choline chloride, L-ascorbyl-2-polyphosphate (source of vitamin C), chondroitin sulfate, yucca schidigera extract, calcium iodate, rosemary extract, yeast culture (Saccharomyces cerevisiae), dried Lactobacillus acidophilus fermentation product, dried Enterococcus faecium fermentation product, dried Aspergillus niger fermentation extract, dried Trichoderma longibrachiatum fermentation extract, dried Bacillus subtilis fermentation extract.

Petcurean GO! LID Venison Sensitivity & Shine (GF, termed "zero-grain"):

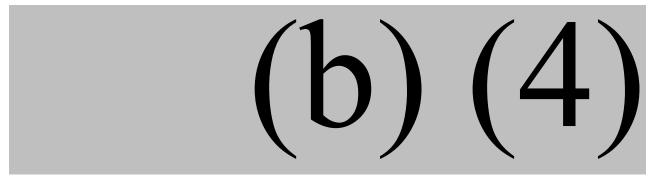

Pure Balance Wild & Free (GF) - Walmart

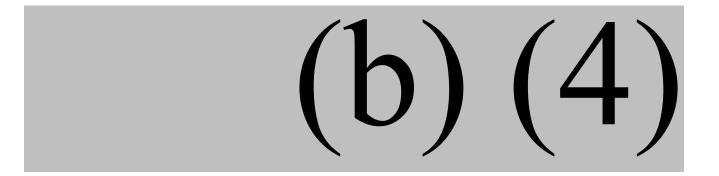

### Purina ONE Lamb & Rice:

Lamb (Source of Glucosamine), Rice Flour, Whole Grain Corn, Whole Grain Wheat, Chicken By-Product Meal (Source of Glucosamine), Corn Gluten Meal, Soybean Meal, Beef Fat Naturally Preserved with Mixed-Tocopherols, Mono and Dicalcium Phosphate, Glycerin, Calcium Carbonate, Liver Flavor, Salt, Caramel Color, Soybean Oil, Potassium Chloride, Dried Carrots, Dried Peas, Vitamins [Vitamin E Supplement, Niacin (Vitamin B-3), Vitamin A Supplement, Calcium Pantothenate (Vitamin B-5), Thiamine Mononitrate (Vitamin B-1), Vitamin B-12 Supplement, Riboflavin Supplement (Vitamin B-2), Pyridoxine Hydrochloride (Vitamin B-6), Folic Acid (Vitamin B-9), Menadione Sodium Bisulfite Complex (Vitamin K), Vitamin D-3 Supplement, Biotin (Vitamin B-7)], Minerals [Zinc Sulfate, Ferrous Sulfate, Manganese Sulfate, Copper Sulfate, Calcium Iodate, Sodium Selenite], Choline Chloride, L-Lysine Monohydrochloride, Sulfur. V-4162.

Rachael Ray Nutrish Zero-Grain Salmon and Sw Pot:



Taste of the Wild Sierra Mountain Lamb (All flavors of dry dog food are GF)

Lamb, lamb meal, sweet potatoes, egg product, lentils, peas, pea flour, canola oil, potatoes, dried yeast, roasted lamb, tomato pomace, natural flavor, salmon oil (a source of DHA), salt, DL-methionine, choline chloride, taurine, dried chicory root, tomatoes, blueberries, raspberries, yucca schidigera extract, dried Lactobacillus plantarum fermentation product, dried Bacillus subtilis fermentation product, dried Lactobacillus acidophilus fermentation product, dried Enterococcus faecium fermentation product, dried Bifidobacterium animalis fermentation product, vitamin E supplement, iron proteinate, zinc proteinate, copper proteinate, ferrous sulfate, zinc sulfate, copper sulfate, potassium iodide, thiamine mononitrate (vitamin B1), manganese proteinate, manganous oxide, ascorbic acid, vitamin A supplement., Biotin,

niacin, calcium pantothenate, manganese sulfate, sodium selenite, pyridoxine hydrochloride (vitamin B6), vitamin B12 supplement, riboflavin (vitamin B2), vitamin D supplement, folic acid.

### V-Dog Kinder Kibble Vegan Adult Dry (RICE, not really GF):

Dried Peas, Pea Protein, Brown Rice, Oatmeal, Potato Protein, Sorghum, Canola Oil (Preserved with Mixed Tocopherols), Natural Flavor, Suncured Alfalfa Meal, Brewers Dried Yeast, Dicalcium Phosphate, Flaxseeds, Millet, Calcium Carbonate, Lentils, Peanut Hearts, Quinoa, Sunflower Chips, Salt, Potassium Chloride, Choline Chloride, Taurine, Dried Carrots, Minerals (Ferrous Sulfate, Zinc Sulfate, Copper Sulfate, Sodium Selenite, Manganese Sulfate, Calcium Iodate), DI-methionine, Dried Parsley, Vitamins (Vitamin E Supplement, Vitamin A Supplement, Niacin Supplement, D-calcium Pantothenate, Riboflavin Supplement, Vitamin D2 Supplement, Thiamine Mononitrate, Vitamin B12 Supplement, Pyridoxine Hyrdochloride, Biotin, Folic Acid), L-Ascorbyl-2-Polyphosphate (A Source Of Vitamin C), Preserved with Citric Acid, Preserved with Mixed Tocopherols, Dried Blueberries, Dried Cranberries, Dried Celery, Yucca Schidigera Extract, Dried Lettuce, L-Carnitine, Dried Watercress, Dried Spinach, Rosemary Extract.

### Victor Hi-Pro Plus Formula Dry Dog food (no corn, wheat, soy or glutens) NOT GF

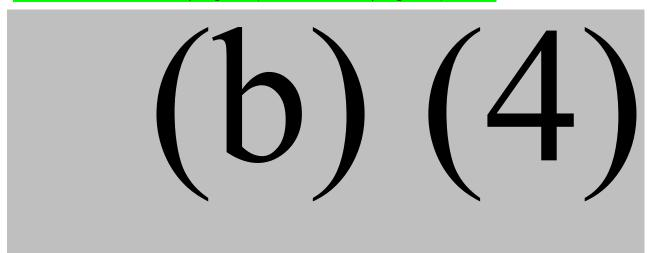

#### Whole Hearted GF Lamb and Lentil

Lamb, lamb meal, lentils, chickpeas, peas, pea flour, canola oil (preserved with mixed tocopherols), fava beans, flaxseed, tomato pomace, natural flavor, salmon oil, salt, choline chloride, dried chicory root, yucca schidigera extract, dried Lactobacillus acidophilus fermentation product, dried Bifidobacterium animalis fermentation product, dried Lactobacillus reuteri fermentation product, vitamin E supplement, iron proteinate, zinc proteinate, copper proteinate, ferrous sulfate, zinc sulfate, copper sulfate, potassium iodide, thiamine mononitrate (source of vitamin B1), manganese proteinate, manganous oxide, ascorbic acid (preservative), vitamin A supplement, biotin, niacin, calcium pantothenate, manganese sulfate, sodium selenite, pyridoxine hydrochloride (source of vitamin B6), vitamin B12 supplement, riboflavin (vitamin B2), vitamin D3 supplement, folic acid.

Zignature Kangaroo LID GF dry:

Kangaroo, Kangaroo Meal, Peas, Chickpeas, Pea Flour, Sunflower Oil (preserved with Citric Acid), Flaxseed, Red Lentils, Green Lentils, Dehydrated Alfalfa Meal, Pea Protein, Natural Flavors, Salt, Minerals (Zinc Proteinate, Iron Proteinate, Copper Proteinate, Manganese Proteinate, Cobalt Proteinate, Selenium Yeast), Choline Chloride, Potassium Chloride, Calcium Carbonate, Vitamins (Vitamin A, Acetate, Vitamin D3 Supplement, Vitamin E Supplement, Niacin, d-Calcium Pantothenate, Thiamine Mononitrate, Pyridoxine Hydrochloride, Riboflavin Supplement, Folic Acid, Biotin, Vitamin B12 Supplement), Lactic Acid, Calcium Iodate, Preserved With Mixed Tocopherols.

Zignature Whitefish LID GF dry:

(b) (4)

Zignature Venison LID GF Dry:

(b) (4)

Zignature Lamb LID GF dry:

(b) (4)

Zignature Zssential LID GF dry:

(b) (4)

Join | Store | Career Center | Public Resources | Sign In

SEARCH

Membership News & Publications Professional Development Economics & Practice Advocacy Meetings & Events About AVMA Policy

You are here Home | News & Publications | JAVMA News

PRINT

SHARE THIS!



### JAVMA

**AVMA Journals** 

Scientific Articles

News Archives

News Photo Galleries

Business Classifieds

About JAVMA

#### AJVR

Read AJVR

About AJVR



**Convention Newspaper** 

**AVMA Collections** 

AVMA@Work Blog

Newsletters

Hot Issues

RSS Feeds

Press Room



ISSUES

August 01, 2018

# Unusual pet diets may be linked to heart disease

By Greg Cima

Posted July 11, 2018

Some specialty diets may be causing heart disease in dogs, and researchers are trying to identify the connection.

Dr. Lisa M. Freeman, a nutritionist and professor at the Cummings School of Veterinary Medicine at Tufts University, wrote June 4 on the university's Petfoodology blog about a 4-year-old Beagle-Labrador mixed-breed dog saved from life-threatening dilated cardiomyopathy with treatment and a change of diet. Before treatment, the dog had been eating grain-free pet food containing kangaroo meat and chickpeas.

"It appears that diet may be increasing dogs' risk for heart disease because owners have fallen victim to the many myths and misperceptions about pet food," she wrote. "If diet proves to be the cause, this truly is heart-breaking to me."

Anne Norris, a spokeswoman for the Food and Drug Administration's Office of Foods and Veterinary Medicine, said the agency is studying a possible connection and will share more information when possible. Dr. Freeman had noted that the FDA and cardiologists are investigating a possible link between diet and dilated cardiomyopathy.

A dog or cat with dilated cardiomyopathy has an enlarged, weak heart, which can cause abnormal rhythms, congestive heart failure, and death.

Cats and at least some dogs can develop dilated cardiomyopathy if their diets contain too little taurine, an amino acid found in meat and milk. It is a neurotransmitter and cell membrane stabilizer, among other functions, according to the National Institutes of Health.

Despite the known link between dilated cardiomyopathy and taurine deficiency, most dogs that develop the disease have taurine concentrations within reference limits. The cause of cardiomyopathy in those dogs is typically unknown, but Dr. Freeman wrote that she has seen a consistent connection with boutique diets.

The Cummings Veterinary Medical Center also is warning people that they should tell a veterinary cardiologist if their pets have heart disease and eat foods that are homemade, raw, or vegetarian or that are made by small companies

Information from the Morris Animal Foundation, which is funding research on dilated cardiomyopathy at the University of California-Davis, indicates the number of dogs with the disease may have increased recently among Golden Retrievers. Dr. Josh Stern, a cardiologist, is studying potential genetic links between Golden

"I suspect that Golden Retrievers might have something in their genetic make-up that makes them less efficient at making taurine," Dr. Stern said in an article from the foundation. "Couple that with certain diets, and you've given them a double hit. If you feed them a diet that has fewer building blocks for taurine or a food component that inhibits this synthesis, they pop up with DCM."



FDA-CVM-FOIA-2019-1704-001057



Dr. Freeman recommends that owners submit a report to the FDA when their dogs are determined to have dilated cardiomyopathy. The Department of Health and Human Services accepts reports to the FDA.



#### OTHER AVMA SITES

Externs on the Hill National Pet Week Animal Health SmartBrief
WebMD® Pet Health Community



Contact | AVMA Careers | Help | Site Map | Privacy | Terms of Use

Copyright © 2018 American Veterinary Medical Association

From: <u>Jones, Jennifer L</u>

To: "Darcy Adin"; Freeman, Lisa

Cc: adind@ufl.edu
Subject: RE: checking in

**Date:** Thursday, November 15, 2018 10:57:00 AM

Attachments: <u>image003.png</u>

image004.png image005.png

Great! I sent a calendar appointment. Please forward as necessary.

Would you be willing to forward me a copy of the DCM article for JAVMA? I'd like to share it with our communication team. They may get some inquiries after it's release, and it would help them prepare.

Jennifer Jones, DVM Veterinary Medical Officer

Tel: 240-402-5421

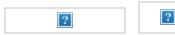

From: Darcy Adin <dbadin@ncsu.edu>

**Sent:** Thursday, November 15, 2018 8:01 AM **To:** Freeman, Lisa <Lisa.Freeman@tufts.edu>

**Cc:** Jones, Jennifer L < Jennifer.Jones@fda.hhs.gov>; adind@ufl.edu

**Subject:** Re: checking in

Hi Jennifer,

Based on Lisa's times, I could do the 3rd from 9-1 and the 4th from 9-1.

Thanks! Darcy

On Nov 15, 2018, at 7:55 AM, Freeman, Lisa < Lisa.Freeman@tufts.edu > wrote:

Hi Jen

Dec 3 (9-1 or after 3), 4 (anytime), or 5 (10-3) would work for me.

**Thanks** 

Lisa

Lisa M. Freeman, DVM, PhD, DACVN

Board Certified Veterinary Nutritionist TM

Professor

Cummings School of Veterinary Medicine

Friedman School of Nutrition Science and Policy

Tufts Clinical and Translational Science Institute

**Tufts University** 

www.petfoodology.org

**From:** Jones, Jennifer L < <u>Jennifer.Jones@fda.hhs.gov</u>>

Sent: Thursday, November 15, 2018 7:44 AM

To: Darcy Adin < <a href="mailto:dbadin@ncsu.edu">dbadin@ncsu.edu</a>>

**Cc:** Freeman, Lisa < <u>lisa.freeman@tufts.edu</u>>; <u>adind@ufl.edu</u>

Subject: RE: checking in

Good morning Darcy and Lisa,

Yes, let's plan for a meeting after Thanksgiving. When in early December would work well for you?

Thanks,

Jen

Jennifer Jones, DVM Veterinary Medical Officer

Tel: 240-402-5421





From: Darcy Adin <a href="mailto:dbadin@ncsu.edu">dbadin@ncsu.edu</a>>

**Sent:** Wednesday, November 07, 2018 3:20 PM **To:** Jones, Jennifer L < <u>Jennifer.Jones@fda.hhs.gov</u>>

**Cc:** Freeman, Lisa < <u>lisa.freeman@tufts.edu</u>>; <u>adind@ufl.edu</u>

Subject: checking in

Hi Jennifer,

I hope you are doing well! I wanted to check in with you to let you know that I have changed affiliations and am now working at the University of Florida (my new email is <a href="mailto:adind@ufl.edu">adind@ufl.edu</a>, copied above).

Dr. Freeman and I wanted to check to see if your group be willing to have a follow up call regarding the dietary induced DCM issue?

Thanks! Darcy

--

Darcy B. Adin, DVM, DACVIM (Cardiology)
Adjunct Clinical Assistant Professor of Cardiology
North Carolina State University
NC State Veterinary Hospital
1060 William Moore Drive
Raleigh, NC 27607
919-513-6032

From: Palmer, Lee Anne

To: Jones, Jennifer L; Rotstein, David; Queen, Jackie L; Carey, Lauren

Cc: Reimschuessel, Renate; Ceric, Olgica; Nemser, Sarah

Subject: RE: DCM cases-food-Iodine screening results

Date: Friday, May 04, 2018 10:20:58 AM

Attachments: <u>image002.png</u>

image004.png image007.png image010.png image012.png

I know dogs can synthesize taurine, so if met and cyst are adequate

(b)

(5)

From: Jones, Jennifer L

Sent: Friday, May 4, 2018 10:04 AM

To: Palmer, Lee Anne < Lee Anne. Palmer@fda.hhs.gov>; Rotstein, David

<David.Rotstein@fda.hhs.gov>; Queen, Jackie L <Jackie.Queen@fda.hhs.gov>; Carey, Lauren

<Lauren.Carey@fda.hhs.gov>

**Cc:** Reimschuessel, Renate <Renate.Reimschuessel@fda.hhs.gov>; Ceric, Olgica <Olgica.Ceric@fda.hhs.gov>; Nemser, Sarah <Sarah.Nemser@fda.hhs.gov>

Subject: RE: DCM cases-food-lodine screening results

There is no minimum for dogs...it is apparently a conditionally essential amino acid because dogs can make it from methione and cystine.

Jennifer Jones, DVM Veterinary Medical Officer

Tel: 240-402-5421





From: Palmer, Lee Anne

Sent: Friday, May 04, 2018 10:01 AM

**To:** Jones, Jennifer L < <a href="mailto:lennifer.Jones@fda.hhs.gov">! Rotstein, David < <a href="mailto:David.Rotstein@fda.hhs.gov">David.Rotstein@fda.hhs.gov</a>);

Queen, Jackie L < <u>Jackie.Queen@fda.hhs.gov</u>>; Carey, Lauren < <u>Lauren.Carey@fda.hhs.gov</u>>

**Cc:** Reimschuessel, Renate < Renate.Reimschuessel@fda.hhs.gov>; Ceric, Olgica < Olgica.Ceric@fda.hhs.gov>; Nemser, Sarah < Sarah.Nemser@fda.hhs.gov>

**Subject:** RE: DCM cases-food-lodine screening results

Interesting...so the AAFCO minimum for cats is 0.1% DMB, is there a DMB for dogs? (If not, maybe there should be...)

From: Jones, Jennifer L

**Sent:** Friday, May 4, 2018 9:46 AM

**To:** Rotstein, David <<u>David.Rotstein@fda.hhs.gov</u>>; Queen, Jackie L <<u>Jackie.Queen@fda.hhs.gov</u>>; Palmer, Lee Anne <<u>LeeAnne.Palmer@fda.hhs.gov</u>>; Carey, Lauren <<u>Lauren.Carey@fda.hhs.gov</u>>

**Cc:** Reimschuessel, Renate < Renate.Reimschuessel@fda.hhs.gov >; Ceric, Olgica < Olgica.Ceric@fda.hhs.gov >; Nemser, Sarah < Sarah.Nemser@fda.hhs.gov >

Subject: RE: DCM cases-food-lodine screening results

One more nutritional deficiency-Taurine low based on AAFCO's Feline Minimum for Extruded foods. The dog consuming the product had a low whole blood Taurine level.

Taurine = 45.5 mg/100g = 0.0455g/100g = 0.046% As Is Basis
 If we assume a max of 10% moisture per the label (= 90% DMB),
 then 0.0455 / 0.90 = 0.05% DMB, which is less than the AAFCO minimum for cats
 eating extruded foods (0.1% DMB.)

- Cystine = 293 mg/100g = 0.293 g/100g = 0.29% As Is Basis
   If we assume a max of 10% moisture per the label (= 90% DMB), then 0.293 / 0.90 = 0.33%
   DMB
- Methionine = 358mg/100g = 0.358 g/100g = 0.36% As Is Basis
   If we assume a max of 10% moisture per the label (= 90% DMB),
   then 0.358 / 0.90 = 0.4% DMB, which is greater than the AAFCO minimum for growth & reproduction of 0.35% DMB.

The Methionine-cystine % = 0.4% + 0.33% = 0.73% DMB, which is greater than the AAFCO minimum for growth & reproduction of 0.7% DMB.

Jennifer Jones, DVM Veterinary Medical Officer

Tel: 240-402-5421



**From:** Jones, Jennifer L

Sent: Monday, April 23, 2018 10:32 AM

**To:** Rotstein, David <<u>David.Rotstein@fda.hhs.gov</u>>; Queen, Jackie L <<u>Jackie.Queen@fda.hhs.gov</u>>; Palmer, Lee Anne <<u>LeeAnne.Palmer@fda.hhs.gov</u>>; Carey, Lauren <<u>Lauren.Carey@fda.hhs.gov</u>>

**Cc:** 'Reimschuessel, Renate (<u>Renate.Reimschuessel@fda.hhs.gov</u>)'

<<u>Renate.Reimschuessel@fda.hhs.gov</u>>; Ceric, Olgica <<u>Olgica.Ceric@fda.hhs.gov</u>>; Nemser, Sarah <<u>Sarah.Nemser@fda.hhs.gov</u>>

**Subject:** DCM cases-food-lodine screening results

FYI-lodine < 10ppm for the foods tested. Exogenous thyrotoxicosis unlikely a cause of the DCM Multiple EONs Involved:

- 800.218
  - o EON-323515
  - o EON-345822

• 800.261

o EON-350158

### Jennifer L. A. Jones, DVM

Veterinary Medical Officer U.S. Food & Drug Administration Center for Veterinary Medicine

Office of Research

Veterinary Laboratory Investigation and Response Network (Vet-LIRN)

8401 Muirkirk Road, G704 Laurel, Maryland 20708 new tel: 240-402-5421

fax: 301-210-4685

e-mail: <u>jennifer.jones@fda.hhs.gov</u>

Web: http://www.fda.gov/AnimalVeterinary/ScienceResearch/ucm247334.htm





From: <u>Jones, Jennifer L</u>

To: Rotstein, David; Queen, Jackie L; Palmer, Lee Anne; Carey, Lauren

Cc: "Reimschuessel, Renate (Renate.Reimschuessel@fda.hhs.gov)"; Ceric, Olgica; Nemser, Sarah

**Subject:** RE: DCM cases-food-Iodine screening results

**Date:** Friday, May 04, 2018 9:45:00 AM

Attachments: EON-350158-Ward-case summary-5.4.2018.doc

800.261- (b) (4) -Tau-Cys-Met.PDF

image001.png image002.png image003.png

One more nutritional deficiency-Taurine low based on AAFCO's Feline Minimum for Extruded foods. The dog consuming the product had a low whole blood Taurine level.

Taurine = 45.5 mg/100g = 0.0455g/100g = 0.046% As Is Basis
 If we assume a max of 10% moisture per the label (= 90% DMB),

then 0.0455 / 0.90 = 0.05% DMB, which is less than the AAFCO minimum for cats

eating extruded foods (0.1% DMB.)

- Cystine = 293 mg/100g = 0.293 g/100g = 0.29% As Is Basis
   If we assume a max of 10% moisture per the label (= 90% DMB), then 0.293 / 0.90 = 0.33%
   DMB
- Methionine = 358mg/100g = 0.358 g/100g = 0.36% As Is Basis If we assume a max of 10% moisture per the label (= 90% DMB),

then 0.358 / 0.90 = 0.4% DMB, which is greater than the AAFCO minimum for growth & reproduction of 0.35% DMB.

The Methionine-cystine % = 0.4% + 0.33% = 0.73% DMB, which is greater than the AAFCO minimum for growth & reproduction of 0.7% DMB.

Jennifer Jones, DVM Veterinary Medical Officer

Tel: 240-402-5421





From: Jones, Jennifer L

**Sent:** Monday, April 23, 2018 10:32 AM

**To:** Rotstein, David <David.Rotstein@fda.hhs.gov>; Queen, Jackie L <Jackie.Queen@fda.hhs.gov>; Palmer, Lee Anne <LeeAnne.Palmer@fda.hhs.gov>; Carey, Lauren <Lauren.Carey@fda.hhs.gov> **Cc:** 'Reimschuessel, Renate (Renate.Reimschuessel@fda.hhs.gov)'

<Renate.Reimschuessel@fda.hhs.gov>; Ceric, Olgica <Olgica.Ceric@fda.hhs.gov>; Nemser, Sarah
<Sarah.Nemser@fda.hhs.gov>

**Subject:** DCM cases-food-lodine screening results

FYI-lodine < 10ppm for the foods tested. Exogenous thyrotoxicosis unlikely a cause of the DCM Multiple EONs Involved:

• 800.218

o EON-323515

- o EON-345822
- 800.261
  - o EON-350158

### Jennifer L. A. Jones, DVM

Veterinary Medical Officer U.S. Food & Drug Administration Center for Veterinary Medicine Office of Research

Veterinary Laboratory Investigation and Response Network (Vet-LIRN)

8401 Muirkirk Road, G704 Laurel, Maryland 20708 new tel: 240-402-5421

fax: 301-210-4685 e-mail: <a href="mailto:jennifer.jones@fda.hhs.gov">jennifer.jones@fda.hhs.gov</a>

Web: <a href="http://www.fda.gov/AnimalVeterinary/ScienceResearch/ucm247334.htm">http://www.fda.gov/AnimalVeterinary/ScienceResearch/ucm247334.htm</a>





### **Vet-LIRN Case Summary Document**

| Vet-LIRN Case Number:        | 800.261   |
|------------------------------|---|
| EON/CC#:                     | EON-350158  |
| Owner LAST Name:             | (b) (6)   |
| Vet LAST Name:               | (b) (6)   |
| Vet-LIRN Initiation Date:    | 3/28/2018   |
| MedRec: Requested:           | Received with Complaint   |
| MedRec: Received:            |   |
| MedRec: Significant finding: |   |
| Vet-LIRN Tests (planned):    | <ul> <li>MSU         <ul> <li>lodine</li> </ul> </li> <li>(b) (6)         <ul> <li>Cys-Met-Tau</li> </ul> </li> </ul> |
| Vet-LIRN Test Results:       | <ul> <li>Iodine &lt; 10 ppm-no suspicion of<br/>exogenous thyroid tissue</li> <li>Tau</li> </ul>                      |
| Result Interpretation:       |   |
| IF NFA, justification:       |   |

COMPLAINT Narrative: At the time of diagnosis (b) (6), (b) (6) was a 13 year old female spayed Labrador retriever who had been maintained on a Zignature Kangaroo formula. She presented with a history of a progressive cough which, prior to presentation, became productive and she coughed up a small volume of pink foam (possible pulmonary edema). On examination she had a 2/6 left apical systolic heart murmur and on echo diagnosed with advanced dilated cardiomyopathy with severe left ventricular dilation, moderate to severe left ventricular systolic dysfunction, and moderate to severe left atrial dilation. Thoracic radiographs were suspicious for early congestive heart failure. A whole blood taurine level was submitted and was low at 168. She was treatment with furosemide, benazepril, pimobendan, spironolactone, taurine and l-carnitine and her diet was changed to Royal Canin Early Cardiac. At her recheck in 2/26/18, (b) (6) heart had improved significantly with now mild dilated cardiomyopathy with normalized left atrial dimensions, mild left ventricular dilation and low normal left ventricular systolic function. The furosemide was able to be discontinued at this time.

Signalment: (b) -13 yr FS Lab

Signs: productive, progressive cough

Food Product: Zignature Kangaroo Formula

Plan:

MRx

• Open product for Tau, Cysteine, Methionine, +/- Beta-Alanine

MRx summary:

Presenting complaint 10/27 to rDVM: developed a cough on 10/25, cough for 3-4 days, not lethargic, normal eating/drinking, no vomiting or diarrhea, worse when lying down, dog didn't cough while in clinic except for a tracheal cough when pulling on the leash → treated with hydroxyzine, doxycycline, hydrocodone → stopped all 3 drugs Monday b/c cough worsened → to ER on (b) (6) after coughing up pink tinged foam; no lethargy, continues to eat and drink; UTD on vaccines and HWP, no drugs → treat with Lasix, benazepril, vetmedin, spironolactone, Tau, L-carnitine and vet recommended a diet change → labwork done 11/14 → to rDVM 11/16: doing well → recheck 2/26/18: intermittent cough, related to excitement, change diet to RC Early Cardiac → on recheck improved → suspect Tau responsive DCM-mild, suspect cough secondary to bronchial or primary respiratory disease → recheck 3/13: resting RR 16 rpm, minimal coughing only when excited, since switching to cardiac food BMs are dense and tenesmus, owner Is weaning dog off lasix

**PE 10/27 @ rDVM:** numerous lipomatous & dermal masses, no audible murmur or arrhythmia, shallow breathing

<u>PE</u>(b) (6) <u>@ specialist:</u> LS-OU, HR 100 bpm, mild periodontal disease, Gr II/VI, left apical protosystolic murmur, questionable mild inc bronchovesicular sounds bilaterally, SC mass left ventrum, mildly tense cranial abdominal palpation

PE 11/16 @ rDVM: mild underbite, H/L wnl

PE 2/26: Gr III/VI pansystolic, PMI MV, reg rhythm with S3 gallop, HR 130, BCS 6/9, hepatomegaly

PE 3/13: T 99.9F, RR 56, HR 124 bpm, Gr III/VI murmur, rest nsf

**<u>Labs:</u>** 10/27 CBC: Lym 1.01 (1.05-5.1)

-3/13: Lym 1044 (1060-4950), Plt 615 (143-448), Plt inc on direct

10/27 Chem: ALP 440 (23-212), GGT 30 (0-11), rest nsf

-11/14: Glu 51 (70-143), Glob 4.7 (2.5-4.5), ALP 621, GGT 31

-3/13: Na:K 27, ALP 2243 (5-180), GGT 117 (0-13)

(b) (6) BP 100 (based on Echo)

-2/26:155 mg Hg, direct measurement

-3/13: 130-140 mmHg, direct measurement

11/3 Tau-blood: 168 (200-350)

3/13 UA: 1.010, pH 5

3/13 TT4: 0.8 (1-4)

Rads 10/27: generalized cardiomegaly, left atrial enlargement, slight left auricular bulge, increased sternal contact & rounded heart, dorsal tracheal deviation, prominent pulmonary vasculature with questionably mild inc interstitial opacity in caudal-dorsal lungs, suggesting early CHF/PE

(b) (6) Echo: severe LV hypertrophy, mild-mod MV regurgitation, mod-sev LA dilation,

mild TV regurg, mild RV & RA dilation, mod-sev lower systolic function values

-2/26: mild LV dilation, mild MV regurg, normal LA, mild TV regurg, normal RV & RA, low normal systolic functional indices of LV

(b) (6) **ECG:** normal sinus rhythm

**Prior MHx**: 7/2017: doing well at home-occasionally coughs, several SQ masses, no murmur or cough on tracheal palpation; 10/23/2017-vaccines, doing well per O, no murmur ausculted, not been getting HWP consistently,

An article about beta-alanine: <a href="https://academic.oup.com/alcalc/article/36/1/29/138000">https://academic.oup.com/alcalc/article/36/1/29/138000</a> If Tau & Cys/Met are normal, we may need to reconsider other MOA's causing this, unrelated to the food.

I emailed the vet to request the full MRx and see if lot/best by information available for the leftover food.

### 4/4/2018

JJ-Vet sent the full MRx available and does not have any leftover food. We will purchase the food for testing. A dog from a previous case without food (800.218-Hitchcock), Cocker Spaniel with Low Tau and also eating Zignature Essentials Kangaroo.

MRx added to above summary.

### 4/10/18

JG – Received the sample. Treat-sub1 (Zignature, Kangaroo formula)

### 4/11/2018

JJ-JG received the sample. I prepared the lab submission forms and will aliquot the sample today for testing.

### 4/12/2018

JJ-I prepared the samples and sent them to MSU for iodine screening and (b) (4) for Tau/Cys/Met screening.

### 5/4/2018

JJ-The MSU iodine results were < 10 ppm and not suspicious for exogenous thyroid tissue.

The (b) (4) results came back for Taurine, Cystine, and Methionine.

- Taurine = 45.5 mg/100g = 0.0455g/100g = 0.046% As Is Basis
   If we assume a max of 10% moisture per the label (= 90% DMB),
   then 0.0455 / 0.90 = 0.05% DMB, which is less than the AAFCO minimum for cats eating extruded foods (0.1% DMB.)
- Cystine = 293 mg/100g = 0.293 g/100g = 0.29% As Is Basis
   If we assume a max of 10% moisture per the label (= 90% DMB), then 0.293 / 0.90 = 0.33% DMB
- Methionine = 358mg/100g = 0.358 g/100g = 0.36% As Is Basis
   If we assume a max of 10% moisture per the label (= 90% DMB),

then 0.358 / 0.90 = 0.4% DMB, which is greater than the AAFCO minimum for growth & reproduction of 0.35% DMB.

The Methionine-cystine % = 0.4% + 0.33% = 0.73% DMB, which is greater than the AAFCO minimum for growth & reproduction of 0.7% DMB.

BLUF: Taurine was low based on the AAFCO minimum for feline extruded foods.



Report Number: Report Date:

01-May-2018

Report Status:

Final

2119443-0

### Certificate of Analysis

### Food and Drug Administration - CVM

8401 Muirkirk Rd.

Laurel Maryland 20708 United States

| Sample Name:        | 1-dog food                      | (b) (6) Sample:   | 7192972             |
|---------------------|---------------------------------|-------------------|---------------------|
| Project ID          | FDA_CVM-20180413-0004           | Receipt Date      | 13-Apr-2018         |
| PO Number           | HHSF223201610005I HHSF22301003T | Receipt Condition | Ambient temperature |
| Sample Serving Size |                                 | Login Date        | 13-Apr-2018         |
| Description         | 800.261-sub                     | Online Order      | 20                  |

| Analysis                 | Result       |
|--------------------------|--------------|
| Cystine and Methionine * |              |
| Cystine                  | 293 mg/100g  |
| Methionine               | 358 mg/100g  |
| Taurine                  |              |
| Taurine                  | 45.5 mg/100g |

Method References Testing Location

Cystine and Methionine (AAAC\_S)

(b) (6)

(b) (6)

Official Methods of Analysis of AOAC INTERNATIONAL, Method 982.30 E(a/b)

Taurine (TAUR\_LC\_S)

Official Methods of Analysis of AOAC INTERNATIONAL, Method 999.12, AOAC International Gaithersburg, MD, USA, (Modified)

R. Schuster, "Determination of Amino Acids in Biological, Pharmaceutical, Plant and Food Samples by Automated Precolumn Derivatization and HPLC", *Journal of Chromatography*, *431*:271-284, (1988) (Modified)

Henderson, J.W., Ricker, R.D. Bidlingmeyer, B.A., Woodward, C., "Rapid, Accurate, Sensitive, and Reproducible HPLC Analysis of Amino Acids, Amino Acid Analysis Using Zorbax Eclipse-AAA columns and the Agilent 1100 HPLC," Agilent Publication, 2000 (Modified)

Henderson, J.W., Books, A., "Improved Amino Acid Methods using Agilent Zorbax Eclipse Plus C18 Columns for a Variety of Agilent LC Instrumentation and Separation Goals," Agilent Application Note 5990-4547, (2010).

# Testing Location(s) Released on Behalf of (b) (6) by (b) (6) (b) (6) (c) (d) (d) (d) (e) (e) (f) (e) (f) (f)

These results apply only to the items tested. This certificate of analysis shall not be reproduced, except in its entirety, without the written approval of (b) (6)

\* This analysis is not ISO accredited.

Printed: 01-May-2018 2:31 pm

From: Rotstein, David

To: <u>Jones, Jennifer L; Norris, Anne; Carey, Lauren; Palmer, Lee Anne</u>

Cc:DeLancey, SiobhanSubject:RE: DCM-Follow up call?

**Date:** Monday, August 06, 2018 10:57:15 AM

That will work

David Rotstein, DVM, MPVM, Dipl. ACVP CVM Vet-LIRN Liaison CVM OSC/DC/CERT 7519 Standish Place (b) (6) (BB)

This e-mail message is intended for the exclusive use of the recipient(s) named above. It may contain information that is protected, privileged, or confidential, and it should not be disseminated, distributed, or copied to persons not authorized to receive such information. If you are not the intended recipient, any dissemination, distribution, or copying is strictly prohibited. If you think you received this e-mail message in error, please e-mail the sender immediately at david.rotstein@fda.hhs.gov.

-----Original Message-----

From: Jones, Jennifer L

Sent: Monday, August 06, 2018 10:46 AM

To: Norris, Anne <Anne.Norris@fda hhs.gov>; Carey, Lauren <Lauren.Carey@fda hhs.gov>; Rotstein, David

<David.Rotstein@fda hhs.gov>; Palmer, Lee Anne <LeeAnne.Palmer@fda.hhs.gov>

Cc: DeLancey, Siobhan <Siobhan.Delancey@fda.hhs.gov>

Subject: RE: DCM-Follow up call?

Would Wed from 4-5 work?

Jennifer Jones, DVM Veterinary Medical Officer

Tel: 240-402-5421

----Original Message----

From: Norris, Anne

Sent: Monday, August 06, 2018 8:34 AM

To: Carey, Lauren < Lauren. Carey@fda.hhs.gov>; Rotstein, David < David.Rotstein@fda.hhs.gov>; Jones, Jennifer

L <Jennifer.Jones@fda.hhs.gov>; Palmer, Lee Anne <LeeAnne.Palmer@fda.hhs.gov>

Cc: DeLancey, Siobhan <Siobhan.Delancey@fda.hhs.gov>

Subject: RE: DCM-Follow up call?

I'm interested. Best times would be this morning or Tuesday afternoon. My calendar should be up to date.

Thanks!

----Original Message-----

From: Carey, Lauren

Sent: Monday, August 06, 2018 7:10 AM

To: Rotstein, David <David.Rotstein@fda.hhs.gov>; Jones, Jennifer L <Jennifer.Jones@fda.hhs.gov>; Palmer, Lee

Anne <LeeAnne.Palmer@fda.hhs.gov>

Cc: DeLancey, Siobhan <Siobhan.Delancey@fda.hhs.gov>; Norris, Anne <Anne.Norris@fda.hhs.gov>

Subject: RE: DCM-Follow up call?

I'm interested. I'm free every afternoon except today and all day Friday. Lee Anne's out for the week but I'll take notes for her.

----Original Message-----

From: Rotstein, David

Sent: Monday, August 06, 2018 6:48 AM

To: Jones, Jennifer L < Jennifer.Jones@fda.hhs.gov>; Palmer, Lee Anne < LeeAnne.Palmer@fda hhs.gov>; Carey,

Lauren <Lauren.Carey@fda.hhs.gov>

Cc: DeLancey, Siobhan <Siobhan.Delancey@fda.hhs.gov>; Norris, Anne <Anne.Norris@fda hhs.gov>

Subject: RE: DCM-Follow up call?

I'm interested. Vet-LIRN grants Tues and Thursday; I can do today, Wednesday, and possibly Friday.

David Rotstein, DVM, MPVM, Dipl. ACVP CVM Vet-LIRN Liaison CVM OSC/DC/CERT 7519 Standish Place
(b) (6) (BB)

This e-mail message is intended for the exclusive use of the recipient(s) named above. It may contain information that is protected, privileged, or confidential, and it should not be disseminated, distributed, or copied to persons not authorized to receive such information. If you are not the intended recipient, any dissemination, distribution, or copying is strictly prohibited. If you think you received this e-mail message in error, please e-mail the sender immediately at david.rotstein@fda.hhs.gov.

----Original Message-----

From: Jones, Jennifer L

Sent: Monday, August 06, 2018 6:42 AM

To: Rotstein, David <David.Rotstein@fda.hhs.gov>; Palmer, Lee Anne <LeeAnne.Palmer@fda.hhs.gov>; Carey,

Lauren <Lauren.Carey@fda.hhs.gov>

Cc: DeLancey, Siobhan <Siobhan.Delancey@fda.hhs.gov>; Norris, Anne <Anne.Norris@fda.hhs.gov>

Subject: FW: DCM-Follow up call?

Are you folks interested in attending? Let me know your availability this week (except Thursday).

Jennifer Jones, DVM Veterinary Medical Officer

Tel: 240-402-5421

----Original Message----

From: Darcy Adin [mailto:dbadin@ncsu.edu] Sent: Friday, August 03, 2018 11:29 PM

To: Jones, Jennifer L < Jennifer. Jones@fda.hhs.gov>

Cc: Lisa Freeman < lisa freeman@tufts.edu>

Subject: Follow up call?

Hi Dr. Jones,

Dr. Freeman and I are wondering if your group would be willing to have another conference call as a follow-up to discuss the nutritionally based DCM cases? As you know, since the release of the FDA statement, there has been much discussion among the public and the veterinary community, and we thought it could be useful to reconvene.

Thank you for your thoughts! Darcy

From: Rotstein, David

To: Carey, Lauren; Ceric, Olgica; Jones, Jennifer L; Glover, Mark; Nemser, Sarah; Palmer, Lee Anne; Queen, Jackie

L; Reimschuessel, Renate

Subject: Re: Facebook Taurine Deficiency Warning Date: Monday, February 12, 2018 7:16:58 AM

### Thanks Lauren

I agree the verdict is out on the cause, but gutsy to raise awareness like that!

From: Carey, Lauren <Lauren.Carey@fda.hhs.gov>

**Date:** February 12, 2018 at 7:10:21 AM EST

**To:** Ceric, Olgica <Olgica.Ceric@fda.hhs.gov>, Jones, Jennifer L <Jennifer.Jones@fda.hhs.gov>, Glover, Mark <Mark.Glover@fda.hhs.gov>, Nemser, Sarah <Sarah.Nemser@fda.hhs.gov>, Palmer, Lee Anne <LeeAnne.Palmer@fda.hhs.gov>, Queen, Jackie L <Jackie.Queen@fda.hhs.gov>, Reimschuessel, Renate <Renate.Reimschuessel@fda.hhs.gov>, Rotstein, David <David.Rotstein@fda.hhs.gov>

**Subject:** Facebook Taurine Deficiency Warning

FYI, I saw this posted on a veterinary hospital facebook page. Apparently the post comments were overflowing with anger because the hospital warned pet owners that grain free diets were not necessarily magical or good. People do love their "grain free."

From: <u>Jones, Jennifer L</u>

To: Carey, Lauren; Ceric, Olgica; Glover, Mark; Nemser, Sarah; Palmer, Lee Anne; Queen, Jackie L; Reimschuessel,

Renate; Rotstein, David

Subject: RE: Facebook Taurine Deficiency Warning Date: Monday, February 12, 2018 7:12:00 AM

Attachments: <u>image001.png</u>

image003.png

Yes, unfortunatley,

(b)(5)?

guess we'll see when we test...

Thanks for sharing, Lauren!

Jennifer Jones, DVM Veterinary Medical Officer

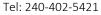





**From:** Carey, Lauren

**Sent:** Monday, February 12, 2018 7:10 AM

**To:** Ceric, Olgica <Olgica.Ceric@fda.hhs.gov>; Jones, Jennifer L <Jennifer.Jones@fda.hhs.gov>; Glover, Mark <Mark.Glover@fda.hhs.gov>; Nemser, Sarah <Sarah.Nemser@fda.hhs.gov>; Palmer, Lee Anne <LeeAnne.Palmer@fda.hhs.gov>; Queen, Jackie L <Jackie.Queen@fda.hhs.gov>; Reimschuessel, Renate <Renate.Reimschuessel@fda.hhs.gov>; Rotstein, David <David.Rotstein@fda.hhs.gov>

Subject: Facebook Taurine Deficiency Warning

FYI, I saw this posted on a veterinary hospital facebook page. Apparently the post comments were overflowing with anger because the hospital warned pet owners that grain free diets were not necessarily magical or good. People do love their "grain free."

From: Jones, Jennifer L

To: Freeman, Lisa

**Subject:** RE: FDA Update Links-Live 6/27/2019 **Date:** Monday, July 15, 2019 7:05:00 AM

Attachments: image005.png

image006.png image001.png image002.png

Hi Lisa,

Yes, I absolutely have time. I'll gather my group here and send a few calendar appointments.

Thank you,

Jen

Jennifer Jones, DVM Veterinary Medical Officer

Tel: 240-402-5421





From: Freeman, Lisa <Lisa.Freeman@tufts.edu>

**Sent:** Friday, July 05, 2019 4:02 PM

**To:** Jones, Jennifer L < Jennifer. Jones@fda.hhs.gov> **Subject:** RE: FDA Update Links-Live 6/27/2019

Hi Jen

It would probably make the most sense to schedule a time to chat with Darcy and me.

Do you have some time in the next couple weeks?

Thanks Lisa

Lisa M. Freeman, DVM, PhD, DACVN

Board Certified Veterinary Nutritionist<sup>TM</sup>

Professor

**Cummings School of Veterinary Medicine** 

Friedman School of Nutrition Science and Policy

Tufts Clinical and Translational Science Institute

Tufts University

www.petfoodology.org

**From:** Jones, Jennifer L < <u>Jennifer.Jones@fda.hhs.gov</u>>

**Sent:** Friday, July 05, 2019 6:50 AM

**To:** Freeman, Lisa < <u>Lisa.Freeman@tufts.edu</u>> **Cc:** Norris, Anne < <u>Anne.Norris@fda.hhs.gov</u>>

**Subject:** RE: FDA DCM Update Links-Live 6/27/2019

Hi Lisa,

No, I did not hear about any preliminary data from Bill. I'd love to read anything you're willing to share.

Thanks again,

Jen

Jennifer Jones, DVM Veterinary Medical Officer

Tel: 240-402-5421



From: Freeman, Lisa < Lisa.Freeman@tufts.edu >

Sent: Thursday, June 27, 2019 11:20 AM

**To:** Jones, Jennifer L < <u>Jennifer.Jones@fda.hhs.gov</u>> **Cc:** Norris, Anne < <u>Anne.Norris@fda.hhs.gov</u>>

Subject: Re: FDA DCM Update Links-Live 6/27/2019

Hi Jen. I heard rumors of something coming so thanks for letting me know. Did you hear from Bill B about our preliminary data presented at ACVIM? Let me know if you'd like to discuss Thanks. Lisa

Sent from my iPhone

On Jun 27, 2019, at 11:14 AM, Jones, Jennifer L < <a href="mailto:lennifer.Jones@fda.hhs.gov">Jennifer.Jones@fda.hhs.gov</a> wrote:

Good morning,

I wanted to let you know that FDA Consumer update about DCM when live this morning. Here are the links:

**CVM Update** 

Web Update - DCM Investigation

Web QA (Updated)

Vet-LIRN Update

DCM Complaint Spreadsheet - 1/1/14 - 4/30/19

If you have any questions about the content, please direct them to:

AskCVM@fda.hhs.gov

Thank you and take care, Jen

Jennifer L. A. Jones, DVM

Veterinary Medical Officer U.S. Food & Drug Administration Center for Veterinary Medicine

Office of Research

Veterinary Laboratory Investigation and Response Network (Vet-LIRN)

8401 Muirkirk Road, G704 Laurel, Maryland 20708 new tel: 240-402-5421 fax: 301-210-4685

e-mail: <u>jennifer.jones@fda.hhs.gov</u>

Web: http://www.fda.gov/AnimalVeterinary/ScienceResearch/ucm247334.htm

<image005.png> <image006.png>

From: <u>Jones, Jennifer L</u>

To: "Darcy Adin"; Freeman, Lisa
Subject: RE: Follow up call?

**Date:** Tuesday, August 07, 2018 6:42:00 AM

Attachments: image001.png

image003.png

Absolutely, Darcy. Please do!

Jennifer Jones, DVM Veterinary Medical Officer

Tel: 240-402-5421





From: Darcy Adin [mailto:dbadin@ncsu.edu]
Sent: Monday, August 06, 2018 7:33 PM
To: Freeman, Lisa <Lisa.Freeman@tufts.edu>
Cc: Jones, Jennifer L <Jennifer.Jones@fda.hhs.gov>

**Subject:** Re: Follow up call?

Hi Jennifer

Would it be ok to invite the others who were previously involved in our call? If so, I'll ask them if they are available at that time.

Thank you! Darcy

On Aug 6, 2018, at 6:48 PM, Darcy Adin < dbadin@ncsu.edu > wrote:

That would work for me as well. Thank you! Darcy

On Mon, Aug 6, 2018 at 11:00 AM, Freeman, Lisa < Lisa.Freeman@tufts.edu > wrote:

That works for me

Thanks

LIsa

----Original Message----

From: Jones, Jennifer L < Jennifer. Jones@fda.hhs.gov>

Sent: Monday, August 6, 2018 10:47 AM To: Darcy Adin <a href="mailto:dbadin@ncsu.edu">dbadin@ncsu.edu</a>>

Cc: Freeman, Lisa < lisa.freeman@tufts.edu>

Subject: RE: Follow up call?

Good morning Darcy and Lisa,

Would you be available Wed at 4 pm?

Jen

Jennifer Jones, DVM Veterinary Medical Officer

Tel: 240-402-5421

----Original Message----

From: Darcy Adin [mailto:dbadin@ncsu.edu] Sent: Friday, August 03, 2018 11:29 PM

To: Jones, Jennifer L < <u>Jennifer.Jones@fda.hhs.gov</u>>

Cc: Lisa Freeman < lisa.freeman@tufts.edu>

Subject: Follow up call?

Hi Dr. Jones,

Dr. Freeman and I are wondering if your group would be willing to have another conference call as a follow-up to discuss the nutritionally based DCM cases? As you know, since the release of the FDA statement, there has been much discussion among the public and the veterinary community, and we thought it could be useful to reconvene.

Thank you for your thoughts! Darcy

\_\_

Darcy B. Adin, DVM, DACVIM (Cardiology) Clinical Assistant Professor of Cardiology North Carolina State University NC State Veterinary Hospital 1060 William Moore Drive Raleigh, NC 27607 919-513-6032 From: (b) (6)
To: Darcy Adin

Cc: <u>Joshua A Stern; Korinn Saker; Fries, Ryan C; Freeman, Lisa; Jones, Jennifer L</u>

Subject: Re: hold-FDA call w/ NCSU & Tufts re: DCM Date: Tuesday, August 07, 2018 8:30:34 AM

### Hi Darcy and others,

I am on vacation this week at the (b) (6) and am not sure exactly where we will be tomorrow at 4, but will do my best1

(b) (6)

On Tue, Aug 7, 2018 at 7:08 AM, Darcy Adin < dbadin@ncsu.edu > wrote: Hi Josh, Korinn, Ryan and (b) (6),

I know it is short notice but if any of you are available to conference with Dr. Jones and her group at the FDA, we would love to have you join us tomorrow (wednesday) at 4pm EST to discuss where we are with investigations after the FDA statement release.

Thanks!

Darcy and Lisa

----- Forwarded message ------

From: Jones, Jennifer L < Jennifer.Jones@fda.hhs.gov>

Date: Mon, Aug 6, 2018 at 10:58 AM

Subject: hold-FDA call w/ NCSU & Tufts re: DCM

To: "Norris, Anne" < Anne. Norris@fda.hhs.gov >, "DeLancey, Siobhan"

<Siobhan.Delancey@fda.hhs.gov>, "Rotstein, David" <David.Rotstein@fda.hhs.gov>,

"Palmer, Lee Anne" < Lee Anne. Palmer@fda.hhs.gov >, "Carey, Lauren"

< <u>Lauren.Carey@fda.hhs.gov</u>>, "Reimschuessel, Renate" < <u>Renate.Reimschuessel@fda.hhs.</u>

gov>, "Ceric, Olgica" < Olgica. Ceric@fda.hhs.gov>, "Nemser, Sarah"

<<u>Sarah.Nemser@fda.hhs.gov</u>>, Darcy Adin <<u>dbadin@ncsu.edu</u>>, Lisa Freeman

lisa.freeman@tufts.edu>

-- Do not delete or change any of the following text. --

### Join Webex meeting

Meeting number (access code)

Meeting password

(b) (6)

(c)

Join by phone

+1-210-795-0506 US Toll

+1-877-465-7975 US Toll Free

### Global call-in numbers | Toll-free calling restrictions

### Can't join the meeting?

If you are a host, go here to view host information.

IMPORTANT NOTICE: Please note that this Webex service allows audio and other information sent during the session to be recorded, which may be discoverable in a legal matter. By joining this session, you automatically consent to such recordings. If you do not consent to being recorded, discuss your concerns with the host or do not join the session.

--

Darcy B. Adin, DVM, DACVIM (Cardiology) Clinical Assistant Professor of Cardiology North Carolina State University NC State Veterinary Hospital 1060 William Moore Drive Raleigh, NC 27607 919-513-6032

(b) (6), DVM, DACVIM (Cardiology) ACVIM Cardiology Secretary From: Freeman, Lisa

To: Jones, Jennifer L

Subject: RE: Meeting to discuss ACVIM findings
Date: Tuesday, July 16, 2019 3:07:10 PM

Attachments: <u>image004.png</u> image006.png

Hi Jen I could make any of those work Thanks Lisa

Lisa M. Freeman, DVM, PhD, DACVN
Board Certified Veterinary Nutritionist<sup>TM</sup>
Professor
Cummings School of Veterinary Medicine
Friedman School of Nutrition Science and Policy
Tufts Clinical and Translational Science Institute
Tufts University
www.petfoodology.org

From: Jones, Jennifer L < Jennifer. Jones@fda.hhs.gov>

Sent: Tuesday, July 16, 2019 1:23 PM

**To:** Freeman, Lisa <Lisa.Freeman@tufts.edu>; ADIN,DARCY BRITTAIN <adind@ufl.edu>; Palmer, Lee Anne <LeeAnne.Palmer@fda.hhs.gov>; Carey, Lauren <Lauren.Carey@fda.hhs.gov>; Norris, Anne <Anne.Norris@fda.hhs.gov>; DeLancey, Siobhan <Siobhan.Delancey@fda.hhs.gov>; Rotstein, David <David.Rotstein@fda.hhs.gov>; Peloquin, Sarah <Sarah.Peloquin@fda.hhs.gov>; Burkholder, William <William.Burkholder@fda.hhs.gov>

Subject: Meeting to discuss ACVIM findings

### Good afternoon everyone,

Lisa mentioned sharing some updates on the preliminary DCM findings from work with Darcy. The work was previously presented at ACVIM. Please reply by voting on the best day and time to meet to discuss their update.

If the voting does not work, here are the dates/times.

Tues July 30 at 2pm Mon Aug 5 at 11am Mon Aug 12 at 1pm

Looking forward to chatting with you.

Take care,

Jen

### Jennifer L. A. Jones, DVM

Veterinary Medical Officer U.S. Food & Drug Administration Center for Veterinary Medicine Office of Research Veterinary Laboratory Investigation and Response Network (Vet-LIRN)

8401 Muirkirk Road, G704 Laurel, Maryland 20708 new tel: 240-402-5421

fax: 301-210-4685

e-mail: <u>jennifer.jones@fda.hhs.gov</u>

Web: <a href="http://www.fda.gov/AnimalVeterinary/ScienceResearch/ucm247334.htm">http://www.fda.gov/AnimalVeterinary/ScienceResearch/ucm247334.htm</a>





 From:
 Freeman, Lisa

 To:
 Jones, Jennifer L

 Cc:
 ADIN, DARCY BRITTAIN

**Subject:** Re: Meeting with Tufts and UFL-discuss ACVIM findings

**Date:** Tuesday, July 23, 2019 8:25:58 AM

```
Hi Jen.
Any of these work except 8/27 at 8 am
Thanks. Lisa
Sent from my iPhone
> On Jul 23, 2019, at 7:07 AM, Jones, Jennifer L < Jennifer. Jones@fda.hhs.gov> wrote:
> Would any of these dates work well?
> 8/13 at either 8 am or 10 am
> 8/19 at 10 am
> 8/26 at 10 am or 11 am
> 8/27 at 8 am or 10 am
>
> Jennifer Jones, DVM
> Veterinary Medical Officer
> Tel: 240-402-5421
>
> -----Original Message-----
> From: ADIN, DARCY BRITTAIN <adind@ufl.edu>
> Sent: Thursday, July 18, 2019 11:00 AM
> To: Jones, Jennifer L < Jennifer.Jones@fda.hhs.gov>; Freeman, Lisa < Lisa.Freeman@tufts.edu>
> Subject: RE: Meeting with Tufts and UFL-discuss ACVIM findings
> Hi Jennifer,
> Monday and Tuesday mornings work best for me if there are any dates where that would work for you?
> Thanks!
> Darcy
> -----Original Message-----
> From: Jones, Jennifer L < Jennifer. Jones@fda.hhs.gov>
> Sent: Thursday, July 18, 2019 10:30 AM
> To: Freeman, Lisa <Lisa.Freeman@tufts.edu>; ADIN,DARCY BRITTAIN <adind@ufl.edu>
> Subject: RE: Meeting with Tufts and UFL-discuss ACVIM findings
> Absolutely! Darcy, when are some good dates for you in August?
> Jennifer Jones, DVM
> Veterinary Medical Officer
> Tel: 240-402-5421
> -----Original Message-----
> From: Freeman, Lisa < Lisa.Freeman@tufts.edu>
> Sent: Thursday, July 18, 2019 10:27 AM
```

```
> To: ADIN,DARCY BRITTAIN <adind@ufl.edu>; Jones, Jennifer L < Jennifer.Jones@fda hhs.gov>
> Subject: RE: Meeting with Tufts and UFL-discuss ACVIM findings
> Hi Jen
> I'd love to have Darcy there. Could we look a little farther out for a date when she is available?
> Thanks
> Lisa
> Lisa M. Freeman, DVM, PhD, DACVN
> Board Certified Veterinary NutritionistTM Professor Cummings School of Veterinary Medicine Friedman School
of Nutrition Science and Policy Tufts Clinical and Translational Science Institute Tufts University
https://urldefense.proofpoint.com/v2/url?u=http-3A www.petfoodology.org&d=DwIGaQ&c=sJ6xIWYx-
zLMB3EPkvcnVg&r=V5a7URrvXpMRhVvlyTKAig&m=q2cdn42ly1j-
4kUqufSPes05nnq2f18hE6RBLDWOVqk&s=uQ-QwXWfNT9U4KBuYqDEDHtfFvlnFDP3gFpILADaRfM&e=
>
> -----Original Message-----
> From: ADIN, DARCY BRITTAIN < adind@ufl.edu>
> Sent: Wednesday, July 17, 2019 9:18 PM
> To: Jones, Jennifer L < Jennifer. Jones@fda.hhs.gov>
> Cc: Freeman, Lisa <Lisa.Freeman@tufts.edu>
> Subject: Re: Meeting with Tufts and UFL-discuss ACVIM findings
> Hi Jen,
> Unfortunately I won't be able to make the call but hopefully Dr. Freeman will be able to?
> Take care
> Darcy
>> On Jul 17, 2019, at 10:23 AM, Jones, Jennifer L < Jennifer.Jones@fda hhs.gov> wrote:
>> Please forward if I missed anyone. This time seemed to work well for most folks.
>>
>>
>> -- Do not delete or change any of the following text. --
>>
>>
>> When it's time, join your Webex meeting here.
>>
>>
>>
                                                                                    (b)(6)
>> Meeting number (access code):
                                                            (b)(6)
>> Meeting password:
>>
>>
>>
>>
>>
>>
>> Join<a href="https://urldefense.proofpoint.com/v2/url?u=https-3A">> Join<a href="https://urldefense.proofpoint.com/v2/url?u=https-3A">https://urldefense.proofpoint.com/v2/url?u=https-3A</a> fda1.webex.c
>> om_f da1_j.php-3FMTID-3Dm1e91ed293192a5751cf81fe0a878393f\&d=DwMFAw\&c=sJacobiae for the control of the cont
>> 6xIWYx-zLMB3EPkvcnVg&r=V5a7URrvXpMRhVvlyTKAig&m=8l8p6oias09ebW7G x6RUT
```

```
>> OrVjDMkiyrP9TxSrZeD0c&s=1Z05fOSrbYymRFMVCtPEpVkagDdW3BUjFDUb0L4zt0g&e=
>>
>>
>>
>>
>> Join by phone
>> Tap to call in from a mobile device (attendees only)
>> +1-210-795-0506 US Toll
>> +1-877-465-7975 US Toll Free
>> Global call-in
>> numbers<a href="https://urldefense.proofpoint.com/v2/url?u=https-3A">>> numbers<a href="https://urldefense.proofpoint.com/v2/url?u=https-3A">+ fda1.webe
>> x.com fda1 globalcallin.php-3FMTID-3Dm5dfe31deee3865c2ecbe371b84b925c3
>> &d=DwMFAw&c=sJ6xIWYx-zLMB3EPkvcnVg&r=V5a7URrvXpMRhVvlyTKAig&m=8l8p6oia
>> s09ebW7G x6RUTOrVjDMkiyrP9TxSrZeD0c&s=V0vg6coPT-BiW7QgJ7lu9obvpfbl7Qbt
>> LivD7M9LQmQ&e=> | Toll-free calling
>> restrictions<a href="https://urldefense.proofpoint.com/v2/url?u=https-3A">> restrictions<a href="https://urldefense.proofpoint.com/v2/url?u=https-3A">+ e-2D</a>
>> meetings.verizonbusiness.com global pdf Verizon-5FAudio-5FConferencing
>> -5FGlobal-5FAccess-5FInformation-5FAugust2017.pdf&d=DwMFAw&c=sJ6xIWYx-
>> zLMB3EPkvcnVg&r=V5a7URrvXpMRhVvlyTKAig&m=8l8p6oias09ebW7G x6RUTOrVjDMk
>> iyrP9TxSrZeD0c&s=mGRi5gQiwNLfT7Oib YoAmYq9o4RPteyYX9yoBLI2fA&e=>
>>
>>
>>
>>
>> Need help? Go to
>> https://urldefense.proofpoint.com/v2/url?u=http-3A help.webex.com&d=D
>> wIGaQ&c=sJ6xIWYx-zLMB3EPkvcnVg&r=V5a7URrvXpMRhVvlyTKAig&m=q2cdn42ly1j-
>> 4kUqufSPes05nnq2f18hE6RBLDWOVqk&s=1HTkYG-gl2 tHUjfBHV36a0bvVDljyunwQqE
>> D-hFGB4&e=
>> <a href="https://urldefense.proofpoint.com/v2/url?u=http-3A">> help.webex.com&d=
>> DwMFAw&c=sJ6xIWYx-zLMB3EPkvcnVg&r=V5a7URrvXpMRhVvlyTKAig&m=8l8p6oias09
>> ebW7G x6RUTOrVjDMkiyrP9TxSrZeD0c&s=rA1k3wfkBJHshv4RBxaGyjT8xaJ9P9xdoDC
>> a10X4174&e=>
>>
>>
>>
>>
>> <meeting.ics>
```

From: Rotstein, David

To: Jones, Jennifer L; Palmer, Lee Anne; Carey, Lauren; Peloquin, Sarah; Burkholder, William; Freeman, Lisa;

ADIN, DARCY BRITTAIN; Pohl, Aurelie; Norris, Anne; DeLancey, Siobhan

Cc: <u>Ceric, Olgica</u>

**Subject:** RE: Meeting with Tufts and UFL-discuss ACVIM findings

**Date:** Tuesday, August 13, 2019 8:43:06 AM

Attachments: Histopathologic Findings – Confirmed and Non-Confirmed DCM [Autosaved] [Autosaved].pptx

image001.png image002.jpg image003.jpg image004.jpg image005.jpg image006.jpg

Please do not forward.

### thanks

David Rotstein, DVM, MPVM, Dipl. ACVP CVM Vet-LIRN Liaison CVM OSC/DC/CERRT 7519 Standish Place







This e-mail message is intended for the exclusive use of the recipient(s) named above. It may contain information that is protected, privileged, or confidential, and it should not be disseminated, distributed, or copied to persons not authorized to receive such information. If you are not the intended recipient, any dissemination, distribution, or copying is strictly prohibited. If you think you received this e-mail message in error, please e-mail the sender immediately at <a href="mailto:david.rotstein@fda.hhs.gov">david.rotstein@fda.hhs.gov</a>.

-----Original Appointment-----

From: Jones, Jennifer L

**Sent:** Wednesday, July 17, 2019 10:19 AM

**To:** Jones, Jennifer L; Palmer, Lee Anne; Carey, Lauren; Rotstein, David; Peloquin, Sarah; Burkholder, William; Freeman, Lisa; ADIN, DARCY BRITTAIN; Pohl, Aurelie; Norris, Anne; DeLancey, Siobhan

Cc: Ceric, Olgica

**Subject:** Meeting with Tufts and UFL-discuss ACVIM findings

When: Tuesday, August 13, 2019 8:00 AM-9:00 AM (UTC-05:00) Eastern Time (US & Canada).

Where: virtual meeting

Please forward if I missed anyone.

-- Do not delete or change any of the following text. --

### When it's time, join your Webex meeting here.

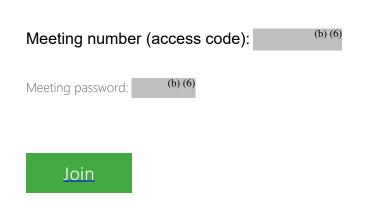

### Join by phone

Tap to call in from a mobile device (attendees only)

+1-210-795-0506 US Toll

**+1-877-465-7975** US Toll Free

Global call-in numbers | Toll-free calling restrictions

Need help? Go to <a href="http://help.webex.com">http://help.webex.com</a>





# Histopathologic Findings — Confirmed and Non-Confirmed DCM

FDA-CVM-FOIA-2019-1704-001089

# DCM & Non-DCM Cases

- Cases
- Cases from CVCA and PFRs
- Dogs:
- 6 DCM based on echo
- 3 non-DCM:
- Sudden death
- Endocardiosis with lung and bladder mass
- Cardiomegaly with CHF

## Plan

- Full necropsy and histopathologic evaluation
- Cardiac evaluation
  - Adapted Protocol Kogia Cardiomyopathy
  - Weights and measurements
  - Histopathologic Findings
    - DCM
      - 2 types (with overlap)
        - Fatty change (infiltration)degenerative
        - · Wavy fiber -attenuation
- Grid Pathology
  - Individual
  - Population

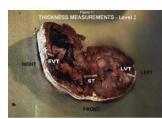

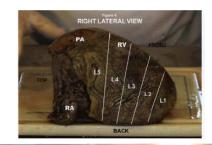



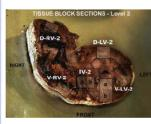

FOIA-2019-1704-001091

Cardiomyopathy Types: Tidholm A and Jonsson L. 2005. Vet Pathol 42: 1-8.

# Histologic Findings

- Group:
  - Primary DCM (5/6)
  - Secondary DCM (1/6)- infectious
- Histo- Cardiac
  - Cardiomyocyte atrophy and degeneration (5/5)
  - Fatty infiltration (steatosis)(4/5)
  - Interstitial edema (3/5)
  - (mild) interstitial myocarditis (3/5)
  - Endocardiosis (5/5)
  - Fibrosis (4/5)
- Histo- Non-Cardiac (associated with cardiac disease)
  - Pulmonary edema (3/5)
  - Pulmonary fibrosis (3/5)
  - Hepatic chronic passive congestion (4/5)

# DCM: Gross

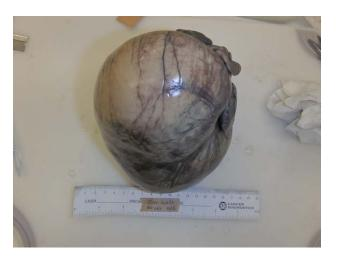

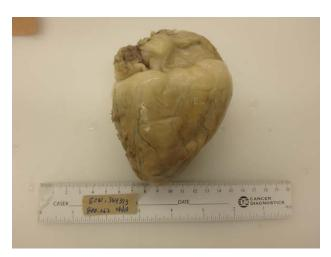



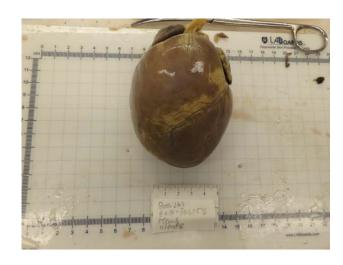

FDA-CVM-FOIA-2019-1704-001093





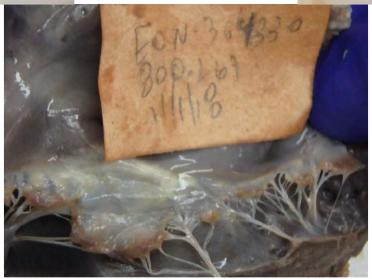

FDA-CVM-FOIA-2019-1704-001094

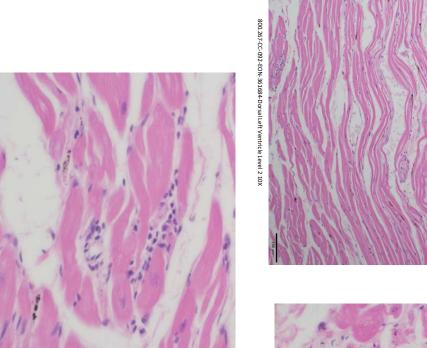

800.267-CC-092-EON-361684-Left Atrioventricular Valve- 2X

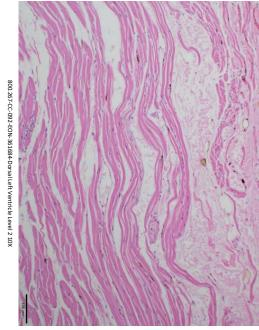

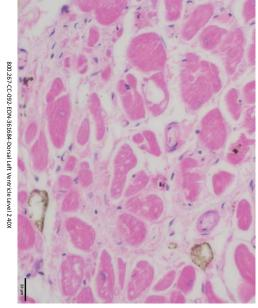

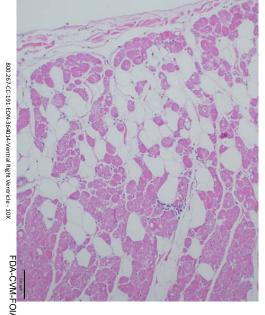



800.267-CC-092-EON-361684-Dorsal Left Ventricle Level 2 40X-b

## Secondary DCM & Non-DCM Cases

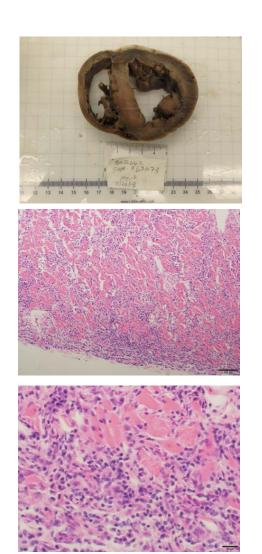

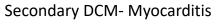

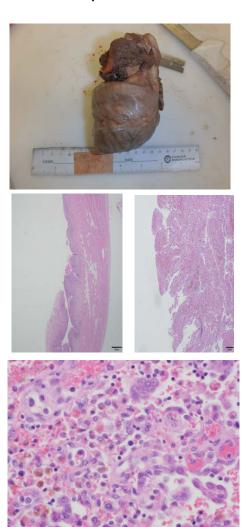

Mesothelioma



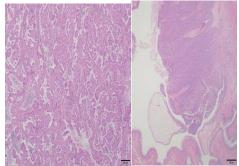

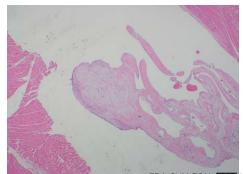

Bronchoalveolar Carcinoma (middle photo) & Endocardiosis (lower photo)

From: <u>Hartogensis, Martine</u>

To: Edwards, David; Palmer, Lee Anne; Burkholder, William; Jones, Jennifer L; Rotstein, David; Carey, Lauren;

Norris, Anne, DeLancey, Siobhan, Conway, Charlotte

Cc: <u>McDermott, Patrick; Reimschuessel, Renate</u>

Subject: Weekly DCM Call with PFI :)

Date: Friday, August 17, 2018 4:02:00 PM

Hi,

I had my weekly DCM call with PFI to share our updated case numbers (thank you Lee Anne and Lauren!) with Peter Tabor. I mentioned the 94 new cases involving DCM (~92 percent labeled as grain-free).

(b) (5), (b) (4)

That's it for now and thank you all for all your help!!

Martine

| CCD.                    | 2045676                                   |  |   |  |  |  |
|-------------------------|---|--|---|--|--|--|
| CSR:                    | 2045676                                   |  |   |  |  |  |
| Type Of Submission:     | Initial                                   |  |   |  |  |  |
| Report Version:         | FPSR.FDA.PETF.V.V1                        |  |   |  |  |  |
| Type Of Report:         | Adverse Event (a symptom,                 | reaction or disease a  | associated with the product)                    |  |  |  |
| Reporting Type:         | Voluntary                                 |  |   |  |  |  |
| Report Submission Date: | 2018-04-12 13:26:01 EDT                   |  |   |  |  |  |
| Reported Problem:       | Problem Description:                      | Feb 23, 2018 Patient presented to the cardiology service at for tachypnea. He was diagnosed with dilated cardiomyopathy and left side congestive heart failure. Whole blood taurine level was 119 (ref 200-350, critical level <150). At the time, patient consuming Zignature Kangaroo Formula and was advised to change. |   |  |  |  |
|                         | Date Problem Started:                     | red: 02/22/2018  |   |  |  |  |
|                         | Concurrent Medical<br>Problem:            | Yes  |   |  |  |  |
|                         | Pre Existing Conditions:                  | : History of swallowing disorder; on Prednisone 10mg every other day since 2015 following biopsy of nodule on larynx (granulomatous)   |   |  |  |  |
|                         | Outcome to Date:                          | : Stable   |   |  |  |  |
| Product Information:    | Product Name:                             | Zignature Kangaroo   | Formula   |  |  |  |
|                         | Product Type:                             |  |   |  |  |  |
|                         | Lot Number:                               |  |   |  |  |  |
|                         | Package Type:                             | BAG  |   |  |  |  |
|                         | Possess Unopened                          |  |   |  |  |  |
|                         | Product:                                  |  |   |  |  |  |
|                         | Possess Opened<br>Product:                |  |   |  |  |  |
|                         | Product Use<br>Information:               | <b>D</b> ecomption:  | Owner feeding for 2-3 years prior to diagnosis. |  |  |  |
|                         |   | Last Exposure<br>Date:   |   |  |  |  |
|                         |   | Time Interval<br>between Product<br>Use and Adverse<br>Event:  |   |  |  |  |
|                         |   | Product Use<br>Stopped After the<br>Onset of the<br>Adverse Event:   |   |  |  |  |
|                         |   | Perceived<br>Relatedness to<br>Adverse Event:  | Possibly related                                |  |  |  |
|                         |   | Other Foods or<br>Products Given<br>to the Animal<br>During This Time<br>Period:   |   |  |  |  |
|                         | Manufacturer<br>/Distributor Information: |  |   |  |  |  |
|                         | Purchase Location<br>Information:         | Name:  | Chewy.com                                       |  |  |  |
| Animal Information:     | Name:                                     | (b)  |   |  |  |  |
|                         | Type Of Species:                          | 100  |   |  |  |  |
|                         |   | Retriever - Golden   |   |  |  |  |
|                         | Gender:                                   |  |   |  |  |  |
|                         | Reproductive Status:                      |  |   |  |  |  |
|                         | itoproductive status.                     |  |   |  |  |  |

|                       | Age:                                   | 6 Years                           |                                     |
|-----------------------|--|-----------------------------------|-------------------------------------|
|                       | Assessment of Prior<br>Health:         | Good                              |                                     |
|                       | Number of Animals Given the Product:   | 1                                 |                                     |
|                       | Number of Animals<br>Reacted:          | 1                                 |                                     |
|                       | Owner Information:                     | Owner<br>Information<br>provided: | Yes                                 |
|                       |  | Contact:                          | Name: (b) (6) Phone: (b) (6)        |
|                       |  | Address:                          | (b) (6)                             |
|                       | Healthcare Professional                | Practice Name:                    | United States (b) (6)               |
|                       | Information:                           | Contact:                          |                                     |
|                       |  | Joniuoti                          | Phone: (b) (6)                      |
|                       |  | Address:                          |                                     |
|                       |  | Address                           | (b) (6)                             |
|                       |  | Type of                           | United States Referred veterinarian |
|                       |  | Veterinarian:<br>Date First Seen: |                                     |
| Sender Information:   | Name:                                  | (b) (6)                           |                                     |
|                       | Address:                               |                                   |                                     |
|                       |  | United States                     |                                     |
|                       | Contact:                               | Phone:                            | (b) (6)                             |
|                       |  | Email:                            | (b) (6)                             |
|                       | Reporter Wants to<br>Remain Anonymous: | No                                |                                     |
|                       | Permission To Contact<br>Sender:       |                                   |                                     |
|                       | Preferred Method Of Contact:           |                                   |                                     |
|                       | Reported to Other Parties:             |                                   |                                     |
| Additional Documents: |  |                                   |                                     |
|                       |  |                                   |                                     |
|                       |  |                                   |                                     |
|                       |  |                                   |                                     |
|                       |  |                                   |                                     |
|                       |  |                                   |                                     |
|                       |  |                                   |                                     |
|                       |  |                                   |                                     |
|                       |  |                                   | FDA-CVM-FOIA-2019-1704-001099       |

From: Palmer, Lee Anne
To: Hartogensis, Martine

Cc: Carey, Lauren; Rotstein, David; Jones, Jennifer L; Burkholder, William

**Subject:** PFI - CVM webinar and premeeting for next week - (b) (6) ... will need to miss (I had informed

Nanette)

**Date:** Thursday, July 12, 2018 11:42:47 AM

Attachments: Information PFI CVM Webinar on July 19 (pre-meeting).msg

image001.png image002.jpg image003.jpg image004.jpg image005.jpg image006.jpg

Importance: High

Hi – never good timing, but we have (b) (6) next week. I let Nanette know last week when the PFI meeting was scheduled. Understandably, she didn't want to move the meeting since it's hard to schedule. I will not be on either Tuesday or Thursday of next week for the meeting. Lauren should be well able to cover anything from our team.

Sorry to miss – thanks and good luck. Looks like an interesting set of questions from PFI...

Thanks, Lee Anne

#### Lee Anne M. Palmer, VMD, MPH

Team Leader HFV-242, Supervisory VMO

Center for Veterinary Medicine OSC, Division of Veterinary Product Safety U.S. Food and Drug Administration

Tel: 240-402-5767

Leeanne.palmer@fda.hhs.gov

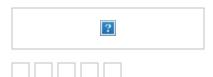

From: Milton, Nanette

To: Palmer, Lee Anne; Rotstein, David; McDermott, Patrick; DeLancey, Siobhan; Burkholder, William; Hartogensis,

Martine; Norris, Anne; Jones, Jennifer L; Carey, Lauren

Subject: Information: PFI & CVM Webinar on July 19 (pre-meeting)

Attachments: PFI Questions for CVM Regarding DCM.docx

Hi Nanette,

Please send the attached questions to the CVM folks attending the webinar on the 19th.

Can you set up a pre-meeting from CVM so we can discuss?

Also, let PFI know who will be attending from CVM.

Thanks! Martine

From: Dana Brooks [mailto:Dana@petfoodinstitute.org <mailto:Dana@petfoodinstitute.org>] Sent: Thursday, July 12, 2018 9:23 AM

To: Hartogensis, Martine <a href="martine-Hartogensis@fda.hhs.gov">Martine Hartogensis@fda.hhs.gov</a>

Cc: Tabor, Peter peter@petfoodinstitute.org <mailto:peter@petfoodinstitute.org> >

Subject: Information: PFI & CVM Webinar on July 19

Importance: High

Martine.

I wanted to reconfirm the webinar is scheduled for July 19. I'm sharing some questions with you in advance that may be asked by our members.

These are the questions that our producer members presented to PFI as we informed them of the DCM incidents. I hope this is helpful to your team.

Please let us know who will be joining the call. We will do the same from our end.

Thank you so much, Dana Brooks

-- Do not delete or change any of the following text. --

Join WebEx meeting <a href="https://fda1.webex.com/fda1/j.php?MTID=md1669c061ce203d0436a270da081f36e">https://fda1.webex.com/fda1/j.php?MTID=md1669c061ce203d0436a270da081f36e</a>

Meeting number (access code) (b) (6)

Meeting password: (b) (6)

Join by phone

+1-877-465-7975 US Toll Free

Global call-in numbers <a href="https://fda1.webex.com/fda1/globalcallin.php?serviceType=MC&ED=7002862&tollFree=1">https://e-meetings.verizonbusiness.com/global/pdf/Verizon\_Audio\_Conferencing\_Global\_Access\_Information\_August2017.pdf</a>

Can't join the meeting? <a href="https://collaborationhelp.cisco.com/article/WBX000029055">https://collaborationhelp.cisco.com/article/WBX000029055</a>

If you are a host, go here <a href="https://fda1.webex.com/fda1/j.php?MTID=m0dab1d42838e7d6c5224d9d372e353d1">https://fda1.webex.com/fda1/j.php?MTID=m0dab1d42838e7d6c5224d9d372e353d1</a> to view host information.

IMPORTANT NOTICE: Please note that this WebEx service allows audio and other information sent during the session to be recorded, which may be discoverable in a legal matter. By joining this session, you automatically consent to such recordings. If you do not consent to being recorded, discuss your concerns with the host or do not join the session.

## **PFI Questions for FDA CVM Regarding DCM**

Questions Regarding the Language and Overall Scope of the Investigation

Is "grain-free" an adequate descriptor of the category of diets being examined?

Dr. Lisa Freeman at Tufts University indicates the incidence of DCM is associated with more than just grain-free diets: <a href="http://vetnutrition.tufts.edu/2018/06/a-broken-heart-risk-of-heart-disease-in-boutique-or-grain-free-diets-and-exotic-ingredients/">http://vetnutrition.tufts.edu/2018/06/a-broken-heart-risk-of-heart-disease-in-boutique-or-grain-free-diets-and-exotic-ingredients/</a>.

Will FDA CVM consider the need for further evaluation of any link between pet food diets and incidence of DCM before deciding whether to issue a public notice?

## **Questions Regarding Investigation History**

Can FDA CVM share more information regarding the breeds of dogs and ages involved in its observations, including information on which breeds it believes are predisposed to DCM? Also, has FDA CVM looked into the relationships between dogs exhibiting DCM to determine whether/how genetics could be playing a role in the observed cases of DCM? Can the FDA share the details around the formal diagnoses of DCM in these dogs? Were the diagnoses based on clinical pathology blood or serum samples alone? Was there any supporting electrocardiographic data for these animals? Similarly, were the diagnoses confirmed with medical imaging data or post-mortem gross pathology/histopathology evaluations?

Can FDA CVM share the comprehensive diet histories of the impacted animals and the total dietary fiber, soluble fiber and viscous fiber content of the diets tested?

Is a nutritionist gathering diet history information as part of FDA's investigation?

What were the protein sources and digestibility in each of these diets?

Were any (paired or whole) blood or plasma tests for taurine performed? Was any urine taurine measured before or after treatment?

In the case of the dog that improved with a diet change from one grain-free diet to another, what were the dietary taurine levels, total dietary fiber levels and digestibility percentages of the implicated and treatment diets?

In dogs whose condition improved, in addition to diet change, what level of taurine supplementation was given?

How much of the research presented at the ACVIM forum (on June 14) represents the full series of complaints that FDA CVM is investigating?

Does FDA CVM believe that other brands are implicated as well, and, if so, what are the data used by the agency to reach this conclusion?

Is there a common supplier or co-manufacturer of ingredients and/or products? Given that not all grain-free diets are linked to an increase in DCM, has the agency evaluated other grain-free diets that share the same legume sources as the diets consumed by dogs that developed DCM?

Are there other pathologies being considered?

Research presented at ACVIM did not definitively conclude that the recently observed increase in DCM is a taurine issue (although low taurine has previously been linked to increased incidence of DCM).

What is known about the formulations, ingredient handling and processing conditions for the diets that FDA CVM considers possibly associated with DCM?
What is known about the amino acid balance in the diets containing pulses?

#### Questions Regarding Certain Product Attributes and the Incidence of DCM

Has FDA CVM considered whether there might be a connection between products that are not adding sufficient sources of vitamins and minerals and the incidence of DCM? What evaluations have been done to determine the presence/absence of sufficient vitamins and minerals in any of the diets identified as linked to incidents of DCM? Has FDA CVM considered what impact other dietary factors have on the intestinal tract in light of the tendency of many grain-free diets to contain higher levels of soluble fiber as compared to conventional diets?

If taurine is not recognized as an essential nutrient for dogs and there is no standard developed, is FDA CVM considering recommending a minimum taurine level for all dog food diets?

If a taurine requirement were to be proposed for dogs, would the requirement be based on repletion data or data shown to maintain normal blood taurine levels?

Since the whole blood taurine was normal in tested dogs that were fed a grain-free diet, is taurine supplementation through food effective?

Are the taurine dosage levels used in the treatment of DCM cases safe for long-term use?

Is FDA CVM examining the presence of certain legumes and their levels as potentially impacting the synthesis of taurine? If so, what conclusions have been drawn?

What other anti-nutrient factors may be present in legumes, tubers and other non-grain-type ingredients? Can these factors be measured in the finished product and can safe-levels be set against these?

Green peas have been a common ingredient in single animal protein source diets since the 1990s. Have there been any proposed mechanisms to explain why there is an emergence of pea- association in DCM?

Given the growing trend today toward pet food recipes that utilize novel ingredients over conventional ingredient diets (such as corn, wheat, soy, chicken, pork), is there consideration that the current generation of pet foods will require a unique set of nutrient requirements based on new knowledge of ingredient-nutrient interactions and manufacturing capabilities? What efforts would be needed to redefine nutrient requirements?

 From:
 DeLancey, Siobhan

 To:
 Steven Rosenthal

 Cc:
 Jones, Jennifer L

**Subject:** RE: FDA-CVCA Confidentiality Agreement for signature

**Date:** Wednesday, July 18, 2018 6:27:59 AM

Attachments: <u>image001.png</u>

image002.jpg image003.jpg image004.jpg image005.jpg image006.jpg

Steve, can you give me a call at your convenience today? I should be at my desk most of the day. Right now the only time I know I'll be unavailable is 10:30-11:30.

#### Siobhan DeLancey, RVT, MPH

Senior Advisor for Strategic Initiatives Center for Veterinary Medicine U.S. Food and Drug Administration

O: 240-402-9973 M: 202-510-4177

#### Siobhan.DeLancey@fda.hhs.gov

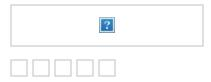

**From:** Steven Rosenthal [mailto:steven.rosenthal@cvcavets.com]

**Sent:** Tuesday, July 17, 2018 10:37 PM

**To:** Jones, Jennifer L < Jennifer.Jones@fda.hhs.gov> **Cc:** DeLancey, Siobhan < Siobhan.Delancey@fda.hhs.gov>

**Subject:** Re: FDA-CVCA Confidentiality Agreement for signature

OK Here we go - this time it is signed Sorry for the first mishap Steve

Steven Rosenthal DVM Dip ACVIM, Cardiology CVCA Cardiac Care for Pets Annapolis, Towson, Columbia, Gaithersburg, Rockville and Frederick, MD Vienna, Leesburg, Springfield, Fairfax and Richmond, VA Louisville, KY

Email:steven.rosenthal@cvcavets.com Visit our Website: www.cvcavets.com

"Like" our Fan Page: www.facebook.com/CVCAVETS

"Follow" us on Instagram: <a href="https://www.instagram.com/cvcavets">https://www.instagram.com/cvcavets</a>

On Jul 17, 2018, at 3:32 PM, Jones, Jennifer L < <u>Jennifer.Jones@fda.hhs.gov</u>> wrote:

Good afternoon Steve,



len

Jennifer Jones, DVM Veterinary Medical Officer

Tel: 240-402-5421

<image001.png> <image004.png>

From: Jones, Jennifer L

**Sent:** Tuesday, July 17, 2018 10:11 AM

**To:** 'Steven Rosenthal' < steven.rosenthal@cvcavets.com>

**Subject:** RE: FDA-CVCA Confidentiality Agreement for signature

No worries. Please sign this copy. It has our office director's signature.

Jennifer Jones, DVM Veterinary Medical Officer

Tel: 240-402-5421

<image001.png> <image003.png>

**From:** Steven Rosenthal [mailto:steven.rosenthal@cvcavets.com]

Sent: Tuesday, July 17, 2018 10:06 AM

**To:** Jones, Jennifer L < <u>Jennifer.Jones@fda.hhs.gov</u>>

**Subject:** Re: FDA-CVCA Confidentiality Agreement for signature

I guess that would be a good idea - my apologies I will send it tonight - too many things on my plate - I thought I signed it before scanning

Sent from my iPhone

On Jul 17, 2018, at 8:40 AM, Jones, Jennifer L < <u>Jennifer.Jones@fda.hhs.gov</u>> wrote:

Good morning Dr. Rosenthal,
Thank you for sending the agreement. I don't see a signature on the document. Can you please resend?
Thank you again,
Jen

Jennifer Jones, DVM

Veterinary Medical Officer

Tel: 240-402-5421

<image001.png> <image003.png>

**From:** Steven Rosenthal [mailto:steven.rosenthal@cvcavets.com]

**Sent:** Monday, July 16, 2018 10:53 PM

**To:** Jones, Jennifer L < <u>Jennifer.Jones@fda.hhs.gov</u>>

**Subject:** Re: FDA-CVCA Confidentiality Agreement for signature

Here is the signed agreement Thanks Steve

Steven Rosenthal DVM Dip ACVIM, Cardiology CVCA Cardiac Care for Pets Annapolis, Towson, Columbia, Gaithersburg, Rockville and Frederick, MD Vienna, Leesburg, Springfield, Fairfax and Richmond, VA Louisville, KY

Email:steven.rosenthal@cvcavets.com Visit our Website: www.cvcavets.com

"Like" our Fan Page: www.facebook.com/CVCAVETS

"Follow" us on Instagram: https://www.instagram.com/cvcavets

On Jul 16, 2018, at 6:58 AM, Jones, Jennifer L < <u>Jennifer.Jones@fda.hhs.gov</u>> wrote:

Good morning Steve,

There are a few goals with the collaboration. (b) (4), (b) (5)

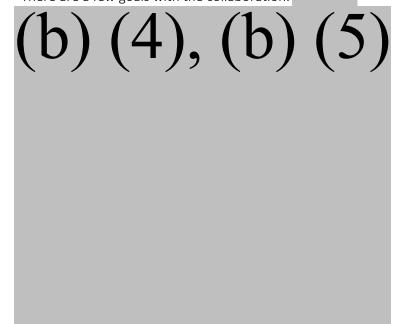

(b) (4), (b) (5) I'm happy to discuss further by phone.

Have a great week, Jen

Jennifer Jones, DVM Veterinary Medical Officer Tel: 240-402-5421

<image001.png> <image003.png>

From: Steven Rosenthal

[mailto:steven.rosenthal@cvcavets.com]
Sent: Sunday, July 15, 2018 8:32 PM

To: Jones, Jennifer L < <u>Jennifer.Jones@fda.hhs.gov</u>>
Cc: (b) (6) < (b) (6) <u>@cvcavets.com</u>>
Subject: Re: FDA-CVCA Confidentiality Agreement for

signature

Just a quick question and then I can forward I am no attorney so some of the language is legal mumbo jumbo

Will we as CVCA have

(b)(5)

Steve

Steven Rosenthal DVM Dip ACVIM, Cardiology CVCA Cardiac Care for Pets Annapolis, Towson, Columbia, Gaithersburg, Rockville and Frederick, MD Vienna, Leesburg, Springfield, Fairfax and Richmond, VA Louisville, KY

Email:steven.rosenthal@cvcavets.com
Visit our Website: www.cvcavets.com

"Like" our Fan Page: www.facebook.com/CVCAVETS

"Follow" us on Instagram: https://www.instagram.com/cvcavets

On Jul 9, 2018, at 9:29 AM, Jones, Jennifer L < <u>Jennifer.Jones@fda.hhs.gov</u>> wrote:

Good morning Dr. Rosenthal,
Please sign the attached confidentiality
agreement. After you sign, I'll route it to our
Office Director for signature. I'll send you a final
version with all signatures, and we can set-up
the call to discuss the case investigations.
Thank you,

#### Jennifer L. A. Jones, DVM

Veterinary Medical Officer U.S. Food & Drug Administration Center for Veterinary Medicine Office of Research

Veterinary Laboratory Investigation and Response Network (Vet-

LIRN)

8401 Muirkirk Road, G704 Laurel, Maryland 20708 new tel: 240-402-5421 fax: 301-210-4685

e-mail: <u>jennifer.jones@fda.hhs.gov</u>

Web: <a href="http://www.fda.gov/AnimalVeterinary/ScienceResearch/ucm247334.htm">http://www.fda.gov/AnimalVeterinary/ScienceResearch/ucm247334.htm</a>

<image001.png> <image002.png>

<CVCA-FDA CDA-6.26.2018-Final.pdf>

#### Riera-Seivane, Jaime

From: Rotstein, David

**Sent:** Tuesday, June 18, 2019 8:01 AM

To: Hartogensis, Martine; Forfa, Tracey; Hodges, April; McCoig, Amber

**Subject:** Please confirm- Firm Contacts by CVM

Martine,

I wanted to confirm what I heard yesterday.

(b) (5)

(b) (5)

Thank you,

Dave

David Rotstein, DVM, MPVM, Dipl. ACVP
CVM Vet-LIRN Liaison
CVM OSC/DC/CERT
7519 Standish Place
(b) (6) (BR)







This e-mail message is intended for the exclusive use of the recipient(s) named above. It may contain information that is protected, privileged, or confidential, and it should not be disseminated, distributed, or copied to persons not authorized to receive such information. If you are not the intended recipient, any dissemination, distribution, or copying is strictly prohibited. If you think you received this e-mail message in error, please e-mail the sender immediately at david.rotstein@fda.hhs.gov.

Medical Records
Jones, Jennifer L

(b) (6) records
Friday, April 20, 2018 5:18:44 PM

(b) (6) records.pdf From: To: Subject:

Date:

**Attachments:** 

See Attached

Client: (b) (6)

Phone: (b) (6)

Address: (b) (6)

(b)(6)

Patient: (b) (6)
Species: Canine
Age: 6 Yrs. 2 Mos.

**Breed:** Retriever, Golden **Sex:** Neutered Male

Color: Blonde

| Date Type   | Staff   | History   |
|-------------|---------|---|
|             |         |   |
| 4/12/2018 C | (b) (6) | MEDICAL COMMENTS ***ADDENDUM 4/20/2018 4/12/2018 13:26 FDA Safety Reporting Portal - Individual Case Safety Report Number (ICSR) 2045676 ADDENDUM on 4/20/2018 at 08:34:23 from (b) (6), BVSc, MRCVS, ACVIM permission signed and returned to (b) |
| 3/24/2018 P | (b) (6) | 1.00 [None] of Postage (UPS) -1 Lb (POSTA) Rx #: 2863492 0 Of 0 Refills ***SHIP ONLINE ORDERS UPS ONLY!!!*** Lasix  |
| 3/24/2018 C | (b)     | PHARMACY NOTE<br>TTO. Meds have been refilled   |
| 3/24/2018 P | (b) (6) | 100.00 tablet of Lasix (Salix / Furosemide) 50mg Tablet (M569) Rx #: 2852561    1 Of 12 Refills Filled by: (b) 1 1/2 TABLETS BY MOUTH TWO TIMES A DAY   |
| 3/22/2018 C | (b) (6) | COMMUNICATIONS WITH CLIENT 3/22/2018 13:03 dog is restless at night, making breathing sound, but sRR is consistently at 22 brpm, so i do not think do has pulmonary edema, will try melatonin, recheck in end of april                            |
|             |         | Hey His Melatonin dose is 4 or 5 mg once to three times a day.  Depending an aire tablet you get a 4 mg tablet or a 5 mg tablet, then start by  |
|             |         | Depending on size tablet you get, a 4 mg tablet or a 5 mg tablet, then start by giving 1 tablet once day, 30 minutes before bed   |
|             |         | (b)   |

B:Billing, C:Med note, CB:Call back, CK:Check-in, CM:Communications, D:Diagnosis, DH:Declined to history, E:Examination, ES:Estimates, I:Departing instr, L:Lab result, M:Image cases, P:Prescription, PA:PVL Accepted, PB:problems, PP:PVL Performed, PR:PVL Recommended, R:Correspondence, T:Images, TC:Tentative medl note, V:Vital signs

(b) (6)

Page 1 of 30

 Client:
 (b) (6)
 Patient:

 Phone:
 (b) (6)
 Species:

 Address:
 (b) (6)
 Age:

 (b) (6)
 Color:

Patient: (b) (6)
Species: Canine
Age: 6 Yrs. 2 Mos.

Breed: Retriever, Golden Sex: Neutered Male

Color: Blonde

| Date T    | уре | Staff   | History   |
|-----------|-----|---------|---|
| 3/13/2018 | С   | (b) (6) | COMMUNICATIONS WITH CLIENT 3/13/2018 10:36 SWO - Owner consented to reporting (b) (6) case to the FDA. He has been on the Zignature Kangaroo for the past 2-3 years. Treats include Milkbones and baked dog treats from pet bakery. Prior to the Zignature Kangaroo, he consumed the Acana Ranch Lamb, Natural Balance Sweet Potato and Bison, Natural Balance Sweet Potato and Fish, Zignature Trout & Salmon. He was receiving no supplements prior to his DCM diagnosis. Owner will forward me a copy of her mos recent Chewy.com receipt for the Zignature. She does not have the bag anymore. will email her for additional information. She is now feeding the Royal Canin Kangaroo and Oats. |
| 3/1/2018  | D   | (b) (6) | Taurine Deficiency Final  |
| 3/1/2018  | С   | (b) (6) | COMMUNICATIONS WITH DOCTOR 3/1/2018 13:22 i called vet, to let them know taurine is low, she is still on kangaroo diet from Zignature, rec to change diet. The legumes in diet are most likely preventing methionine and cystine absorption, should switch to Royal Canin kangaroo and oats, i originally Im and he called back. he said he would call owner  |
| 3/1/2018  | С   | (b) (6) | COMMUNICATIONS WITH CLIENT 3/1/2018 13:20 i called client to let her know taurine is low, she is still on kangaroo diet from Zignature, rec she talk to her vet at last appt, and she did to day at a recheck, and told her to wait. The legumes in diet are most likely preventing methionine and cystine absorption, should switch to Royal Canin kangaroo and oats, I will call her vet.   |
| 2/27/2018 | С   | (b) (6) | COMMUNICATIONS WITH CLIENT 2/27/2018 11:03 i called owner, dog is breathing better, eating fine, getting sRR 18-26, did have throat issues, does gagging, pred helped, increased pred again, continue as planned, waiting on taurine level. if normla will start enalapril  |
| 2/24/2018 | L   | (b) (6) | Miscellaneous results from (b) (6)  |

B:Billing, C:Med note, CB:Call back, CK:Check-in, CM:Communications, D:Diagnosis, DH:Declined to history, E:Examination, ES:Estimates, I:Departing instr, L:Lab result, M:Image cases, P:Prescription, PA:PVL Accepted, PB:problems, PP:PVL Performed, PR:PVL Recommended, R:Correspondence, T:Images, TC:Tentative medI note, V:Vital signs

(b) (6)

Page 2 of 30 Date: 4/20/2018 5:17 PM

Client: (b)(6)Phone: (b)(6)Address: (b)(6)

Patient: Species: Canine Age: 6 Yrs. 2 Mos.

Breed: Retriever, Golden Sex: Neutered Male

Color: Blonde

Date Type Staff History

(b) (6)

(East) Requisition ID: (b)(6) Posted Final Ascn: (b)(6) Profile: Taurine RE: 16759 Taurine 119 Normal Values (nmols/ml)

Normal Range Critical Level Cat Plasma 60-120 Less than 40

Whole Blood 300-600 200

Less than

Dog

Plasma 60-120 Less than Whole Blood 200-350 Less than

150 TEST PERFORMED AT

(b) (4)

2/23/2018 C PHARMACY NOTE (b)(6)

Called (b) (6), spoke to (b) (6). Ordered Pimobendan 10 mg

tiny tablets - 1 tablet two times a day, #100, 8 refills

2/23/2018 D (b)(6)2/23/2018 D (b)(6)2/23/2018 D (b)(6)2/23/2018 I (b)(6)

Pulmonary Edema Tentative

Taurine Deficiency Tentative Date Diagnosis made final: 03/01/18

Dilated Cardiomyopathy Tentative

Cardiology Discharge Instructions

Dr∥ (b)(6)2/23/2018

A cardiologist has evaluated (b) and has diagnosed her with Dilated Cardiomyopathy (DCM). DCM means your pet has poor muscle contraction of the heart. This means the heart muscle does not pump as well as a normal dog. The heart has enlarged due to the poor muscle contraction. The change in the heart has caused fluid to form in the lungs, causing increased respiratory rate.

Please take a sleeping respiratory rate rate (sRR) at home. WHILE YOUR PET IS SLEEPING, count the number of times they breathe in over 15 seconds. Your pet should have 8 breathes or less over 15 seconds while sleeping. Do this once a day over the next 3 days, then 2 times a week thereafter.

The free app software for iPhone and Google Play that can help with this is Cardalis

B:Billing, C:Med note, CB:Call back, CK:Check-in, CM:Communications, D:Diagnosis, DH:Declined to history, E:Examination, ES:Estimates, I:Departing instr, L:Lab result, M:Image cases, P:Prescription, PA:PVL Accepted, PB:problems, PP:PVL Performed, PR:PVL Recommended, R:Correspondence, T:Images, TC:Tentative medl note, V:Vital signs

(b)(6)

Page 3 of 30

Client: (b) (6)

Phone: (b) (6)

Address: (b) (6)

(b) (6)

Patient: (b) (6)
Species: Canine
Age: 6 Yrs. 2 Mos.

**Breed:** Retriever, Golden **Sex:** Neutered Male

Color: Blonde

Date Type Staff History

I have submitted blood for a taurine level. The result may not return for 2 weeks. In the mean time, please start Taurine at home, 2 gram two times a day with food. This can be purchased at any health food store. I will call in about 2 weeks with a taurine level.

#### **MEDICATIONS:**

Furosemide 50 mg tablets 1 1/2 tablet two times a day

Furosemide: Also called Salix or Lasix. This is a diuretic and will help clear the fluid from your pet's lungs. Your pet may drink more on this medication. Side effects include electrolyte abnormalities (if they stop eating), dehydration and kidney enzyme elevations. The blood work can be done to monitor these. This medication will be probably given for the life of your pet.

YOU CAN GET REFILLS OF THIS MEDICATION FROM YOUR VETERINARIAN OR HERE. THIS SIZE TABLET IS NOT AVAILABLE IN HUMAN PHARMACIES.

Pimobendan ( (b) (6)) 10 mg tiny tablets - 1 tablet two times a day Pimobendan is a phosphodiasterase inhibitor that gives increased contractility and arterial vasodilation. This will help the heart function better, allow you dog to feel better and live longer. Any medication can upset the stomach. This drug does not typically cause this, but if you see any changes, please stop the drug till you talk to a doctor here at (b) (6). PLEASE GIVE THIS MEDICATION WITH (b) (6) MEALS. Even though package insert recommends giving on empty stomach, we have adjusted the dose so that you can give with meals. Giving on empty stomach is more likely to make your pet nauseous.

We will script this drug through (b) (6) Please call them in 4-5 days to order it, once we see that your dog will tolerate the drug.

Watch for the following clinical signs and call a veterinarian if you see any of these: Excessive panting or wheezing

Restlessness, unable to get comfortable

Decreased appetite

Lethargy/weakness, less interactive or hiding

Collapse or fainting

Sudden rear leg or front leg lameness

Open-mouth breathing

It has been a pleasure meeting you and caring for your (b) (6) Thank you for entrusting us with her care. If you have any further questions or problems, don't hesitate to call.

(b)

2/23/2018 P

(b) (6)

30.00 tablet of Pimobendan 10mg tiny tab (cpd) (MMP0T8)

Rx #: 2852563 0 Of 10 Refills

B:Billing, C:Med note, CB:Call back, CK:Check-in, CM:Communications, D:Diagnosis, DH:Declined to history, E:Examination, ES:Estimates, I:Departing instr, L:Lab result, M:Image cases, P:Prescription, PA:PVL Accepted, PB:problems, PP:PVL Performed, PR:PVL Recommended, R:Correspondence, T:Images, TC:Tentative medl note, V:Vital signs

(b) (6) Page 4 of 30 Date: 4/20/2018 5:17 PM

(b) (6) 2) Client: Patient: Phone: Species: Canine (b)(6)

Age: 6 Yrs. 2 Mos. Address: (b)(6)(b) (6)

Color: Blonde

Date Type Staff **History** 

1 TABLET BY MOUTH TWO TIMES A DAY

2/23/2018 P 100.00 tablet of Lasix (Salix / Furosemide) 50mg Tablet (M569) (b)(6)

Rx #: 2852561 0 Of 12 Refills

1 1/2 TABLETS BY MOUTH TWO TIMES A DAY

CARDIAC EVALUTION - CLOSED 02/24/2018 - Cardiac Evaluation 2/23/2018 C (b) (6)

Date of evaluation: Friday, February 23, 2018

CHIEF COMPLAINT: tachypnea

**HISTORY**: last 3 days has been working hard to breath. No coughing. Appetite has been poor last 2 days, usually ravenous. Energy level seems down. No cardiac medications On 1/2 10 mg pred EOD for over year. Tried thyroid medication but stopped it, did not help. Has long history of panting and swallowing disorder.

PHYSICAL EXAM: BAR. HR = 120, regular rhythm, no murmur, gallop noted, pulses normal and synchronous. Mild tachypnea but panting, when rests lying down, still tachypnea. Normal bronchovesicular sounds bilaterally, no crackles or wheezes ausculted. BCS 5/9 PCS 0/4

ECHOCARDIOGRAM 2/23/18: BW 40 kg BSA 1.14

IVSd: 10 mm LVIDd: 64 mm LVPWd: 9 mm EPSS 21 mm

IVSs: 14 mm LVIDs: 52 mm LVPWs: 11 mm %FS: 19 % Pa: 21 mm Ao: 24 mm LAD: 43 mm LA:Ao ratio 1.79 LA max: 48 mm LLAD: 56 mm

RWT = IVSd+LVPWd/LVIDd = 0.30, LVID long 90 mm, Sphericity index 1.41 (Lax/Sax,<1.65=increased sphericity).

Norm LA:Ao < 1.7, Normal LLAD < 42.93 mm, LVIDdn = 2.16 (N<1.73), LIVDsn = 1.63 (N<1.4)

MV E vel: 132, MV Dec T:89, MV A vel: 67, IVRT:71 ms, E:A 1.97 (N 1-2)E:IVRT 1.86 (N<2.5) Ea 10 E:Ea 13.2 (N<14.5)

Pa distensibility (mm): 11.7 - 5 = 57 %, PEP/ET = 96/170 = 0.56, > 0.4 is abnormal, with myocardial failure Tricuspid peak flow velocity 3.2 m/s, gradient 41 mmHg, acceleration time 88 ms, PAET 177 ms, ratio = 0.50 (ratio greater than 0.30 is considered normal)

100% spec for PH if AT< 45 ms +/or AT:ET < 0.25, 100% spec for Normal if AT>64 ms +/or AT:ET > 0.42

Grey zone for predicting: AT <58 ms (Se 88%, Sp 80%), AT:ET < 0.31 (Se 73% and Sp 87%)

**COMMENTS:** dilated LV with poor systolic function. Left atrial enlargement. Large EPSS. Moderate MR and TR. Reduce aortic and pulmonic flows. no pleural or pericardial effusion

**DIAGNOSIS/PROBLEM LIST:** dilated cardiomyopathy (DCM), left side congestive heart failure (LCHF)

**SUMMARY**: The dilated cardiomyopathy may be related to diet and taurine deficiency. There have been personal communications amongst cardiologist of a rash of cases of Golden Retrievers on grain free and/or kangaroo diets that have taurine deficiency cardiomyopathy. We pulled a whole blood level taurine today and started 2 grams of taurine BID. I also started furosemide and pimobendan as below. If taurine deficiency

B:Billing, C:Med note, CB:Call back, CK:Check-in, CM:Communications, D:Diagnosis, DH:Declined to history, E:Examination, ES:Estimates, I:Departing instr, L:Lab result, M:Image cases, P:Prescription, PA:PVL Accepted, PB:problems, PP:PVL Performed, PR:PVL Recommended, R:Correspondence, T:Images, TC:Tentative medl note, V:Vital signs

> Page 5 of 30 Date: 4/20/2018 5:17 (b)(6)PM

Breed: Retriever, Golden

Sex: Neutered Male

Client: (b) (6)

Phone: (b) (6)

Address: (b) (6)

(b) (6)

Patient: (b) (6)
Species: Canine
Age: 6 Yrs. 2 Mos.

Breed: Retriever, Golden Sex: Neutered Male

Color: Blonde

Date Type Staff History

cardiomyopathy, this could be reversible. It could take 2 months to see echo changes, but dog may feel better within a month. Recheck echocardiogram in 2 months. We should recheck a taurine level in 2 weeks. They will most likely do that with (b) (6).

**MEDICATIONS:** 

Furosemide 50 mg tablets 1 1/2 tablet two times a day

Pimobendan (6) (6) 10 mg tiny tablets - 1 tablet two times a day

Taurine at home, 2 grams two times a day with food.

| 2/23/2018 V  | (b)     | Feb 23, 2018 01:06 PM Staff: (b)   |
|--------------|---------|--|
|              |         | Weight : 40.00 kilograms room 14   |
| 2/23/2018 CK | (b) (6) | CHF poss, setup by rdvm Reason for Visit: Consult  |
| 2/23/2018 CB | (b) (6) | Date Patient Checked Out: 02/23/18 Practice TF Callback - Call Client Back (CB) Note from (b) (6) on 2/23/2018 at 15:51:32 Called (b) (6), spoke to (b) (6) Note from (b) (6), BVSc, MRCVS, ACVIM on 2/23/2018 at 15:06:34 Pimobendan ((b) (6)) 10 mg tiny tablets - 1 tablet two times a day, #100, 8 refills |
| 2/22/2018 TC | (b)     | RECORDS FROM RDVM/LDVM (see attachment) - TENTATIVE 2/22/2018 14:47 rDVM records attached Attachment(s)  |
| 3/10/2017 C  | (b)     | COMMUNICATIONS WITH CLIENT 3/10/2017 10:26 updated owner regarding (b)- recommending trial of soloxine. can be low from pred. but worth a try. can consider fluoro study in future. called into rdvm thyrotab 0.8 mg bid; recheck t4 4 hours post pill in a month  |
| 3/8/2017 L   |         | Endocrinology results from (b)(6)  |

B:Billing, C:Med note, CB:Call back, CK:Check-in, CM:Communications, D:Diagnosis, DH:Declined to history, E:Examination, ES:Estimates, I:Departing instr, L:Lab result, M:Image cases, P:Prescription, PA:PVL Accepted, PB:problems, PP:PVL Performed, PR:PVL Recommended, R:Correspondence, T:Images, TC:Tentative medl note, V:Vital signs

(b) (6) Page 6 of 30 Date: 4/20/2018 5:17 PM

Client: (b)(6)Phone: (b)(6)Address: (b)(6)

Patient: Species: Canine Age: 6 Yrs. 2 Mos.

Breed: Retriever, Golden Sex: Neutered Male

Color: Blonde

Date Type

Staff

**History** 

(b) (6)

Test TSH

Ascn:

Result < 0.03 ng/mL(b)(6) Profile: TSH Reference Range

0 - 0.60

3/7/2017 C

(b) (6)

RADIOLOGY REVIEW - CLOSED 03/08/2017

The right lateral views of the neck and thorax obtained today have been reviewed.

There are no significant abnormalities in the extra-thoracic soft tissues, visible skeletal structures, pleural space, pulmonary parenchyma and vessels, cardiovascular structures, mediastinum, and cranial abdomen.

An endoscopic evaluation may be considered for further investigation of the previously diagnosed arytenoid nodule.

This review was written by:

(b) (6), DVM, DACVR, DACVS

3/7/2017 V

(b)

Mar 7, 2017 04:21 PM Staff: (b)

Weight : 41.40 kilograms

3/7/2017 CK

(b)

recheck for (b) (6)

Reason for Visit: Recheck

Date Patient Checked Out: 03/07/17 Practice TF

3/7/2017 C

(b)

IM PHYSICAL EXAM NEW

3/7/2017 10:10

Chief Complaint: reevaluation of hard swallowing; upper airway noise

History: (b) was originally evaluated in 2015 for hard swallowing, gagging. A laryngeal exam at that time revealed a nodule on the larynx which was biopsied as granulomatous. He has been on low dose prednisone since. Owner still notices hard swallowing and sometimes requigitation. He also has upper airway noise when sleeping- breathes through nose and no nasal disharge. Occasional hoarse bark. No diarrhea, no pu/pd. He has gained weight. In 2015 a myasthenia titer was negative. Diet includes zignature kangeroo, unsure of current dose of pred 1 tab in morning and sometimes 1/2 tab at night unsure what strength

Previous Medical Problems:

B:Billing, C:Med note, CB:Call back, CK:Check-in, CM:Communications, D:Diagnosis, DH:Declined to history, E:Examination, ES:Estimates, I:Departing instr, L:Lab result, M:Image cases, P:Prescription, PA:PVL Accepted, PB:problems, PP:PVL Performed, PR:PVL Recommended, R:Correspondence, T:Images, TC:Tentative medl note, V:Vital signs

(b)(6)

Page 7 of 30

Client: (b) (6)

Phone: (b) (6)

Address:

(b) (6) (b) (6) (b) (6) Patient: (b) (6)
Species: Canine

Age: 6 Yrs. 2 Mos.
Color: Blonde

**Breed:** Retriever, Golden **Sex:** Neutered Male

Date Type Staff History

#### Medications/Supplements:

Current Diet:
- Frequency:
- Amount:

Subjective:

Mentation: Quiet, Alert, Responsive

Objective Findings

Temperature: 101.8 Pulse: 100 Respiration: panting MM: Pink/CRT < 1 sec.

Hydration Status: normal

Pain Score: /4

Weight: 41.4 kilograms

Body Condition Score/Muscle Score: 8/9/

Oropharyngeal: Normal Eyes/Ears: fundic normal Integument: Normal

Peripheral Lymph Nodes: Normal size

Cardiovascular/Respiratory: heart ausculted normal; lungs clear; occasionally hard

swallowing in the room

Abdominal Palpation: There was no obvious mass or organomegaly, and the

abdomen was non-painful.

Urogenital: Normal

Musculoskeletal/neurologic: normal ambulation; weak gag; hard swallowing during

exam

Rectal: Normal

Diagnostics:

Lab Work: see below

Radiographic Findings: Thoracic radiograph unremarkable- no megaesophageous,

lateral laryngeal radiograph normal

Other Diagnostics:

Problems/Differential Diagnoses/Assesssment:

Hard swallowing- rule out esophageal motility disorder, laryngeal / pharyngeal dysfunction, other types of neuromuscular condition; Low T4 consider secondary to chronic pred, hypothyroidism. Can consider trial of soloxine and recheck after a month. Other diagnostics to consider would be a fluoroscopy study of by swallowing.

Treatment:

(b) (6)

B:Billing, C:Med note, CB:Call back, CK:Check-in, CM:Communications, D:Diagnosis, DH:Declined to history, E:Examination, ES:Estimates, I:Departing instr, L:Lab result, M:Image cases, P:Prescription, PA:PVL Accepted, PB:problems, PP:PVL Performed, PR:PVL Recommended, R:Correspondence, T:Images, TC:Tentative medI note, V:Vital signs

Page 8 of 30 Date: 4/20/2018 5:17 PM

Client: Patient: Phone: Species: Canine (b)(6)Address: (b)(6)

(b)(6)

Age: 6 Yrs. 2 Mos.

Breed: Retriever, Golden Sex: Neutered Male

Color: Blonde

**Date Type** Staff **History** 

Plan/Recommendations:

3/7/2017 L

| Hematology re       | sults from                            |        | (b)(6) Requisition |
|---------------------|---------------------------------------|--------|--------------------|
| <b>ID</b> : (b) (6) | Posted                                | Final  |                    |
| Test                | Result                                |        | Reference Range    |
| HCT                 | <b>45</b> %                           |        | 36 - 60            |
| HGB                 | 14.9 g/dL                             |        | 12.1 - 20.3        |
| MCHC                | 33 g/dL                               |        | 30 - 38            |
| WBC                 | 19.6 10 <sup>3</sup> /uL H            |        | 4.0 - 15.5         |
| Bands               | 0 %                                   |        | 0 - 3              |
| RBC                 | 6.1 10^6/uL                           |        | 4.8 - 9.3          |
| MCV                 | 73 fL                                 |        | 58 - 79            |
| MCH                 | 24.3 pg                               |        | 19 - 28            |
| ABS BASO            | 0 /uL                                 |        | 0 - 150            |
| Platelet C          |                                       |        | 170 - 400          |
| Platelet E          |                                       |        |                    |
|                     | 91 % H                                |        | 60 - 77            |
| Lymphocyte          | 6 % L                                 |        | 12 - 30            |
| Monocytes           |                                       |        | 3 - 10             |
| Eosinophil          | 0 % L                                 |        | 2 - 10             |
| Basophils           | 0 %                                   |        | 0 - 1              |
| Absolute N          |                                       |        | 2060 - 10600       |
| Absolute L          |                                       |        | 690 - 4500         |
| Absolute M          | · · · · · · · · · · · · · · · · · · · |        | 0 - 840            |
| Absolute E          | 0 /uL                                 |        | 0 - 1200           |
| Ascn:               | (b)(6) Profile                        | : Comp | lete Blood Count   |

Platelet count reflects the minimum number due to platelet clumping.

3/7/2017 L

| Chemistry res       | ults from   | (b)(6) Requisition |
|---------------------|-------------|--------------------|
| <b>ID</b> : (b) (6) | Posted      | Final              |
| Test                | Result      | Reference Range    |
| ALB                 | 3.8 g/dL    | 2.7 - 4.4          |
| ALKP                | 48 IU/L     | 5 - 131            |
| ALT                 | 33 IU/L     | 12 - 118           |
| AMYL                | 461 IU/L    | 290 - 1125         |
| AST                 | 15 IU/L     | 15 - 66            |
| BUN/UREA            | 19 mg/dL    | 6 - 31             |
| Ca                  | 10.0 mg/dL  | 8.9 - 11.4         |
| Chloride            | 109 mEq/L   | 102 - 120          |
| CHOL                | 209 mg/dL   | 92 - 324           |
| CK                  | 67 IU/L     | 59 - 895           |
| CREA                | 0.2 mg/dL L | 0.5 - 1.6          |
| GGT                 | 2 IU/L      | 1 - 12             |

B:Billing, C:Med note, CB:Call back, CK:Check-in, CM:Communications, D:Diagnosis, DH:Declined to history, E:Examination, ES:Estimates, I:Departing instr, L:Lab result, M:Image cases, P:Prescription, PA:PVL Accepted, PB:problems, PP:PVL Performed, PR:PVL Recommended, R:Correspondence, T:Images, TC:Tentative medl note, V:Vital signs

(b) (6)

Page 9 of 30

 Client:
 (b) (6)
 Patient:
 (b) (6)

 Phone:
 (b) (6)
 Species:
 Canine

 Address:
 (b) (6)
 Age:
 6 Yrs. 2 Mos.

ecies: Canine
Age: 6 Yrs. 2 Mos.

Breed: Retriever, Golden
Sex: Neutered Male

(b) (6) Color: Blonde

| Date Type  | Staff | History   |   |   |
|------------|-------|---|---|---|
| Bute Type  | Jun   | GLU Mg PHOS Potassium Sodium TBIL TP TRIG GLOB A/G Ratio B/C Ratio Na/K Ratio | 72 mg/dL<br>1.9 mEq/L<br>4.6 mg/dL<br>4.5 mEq/L<br>148 mEq/L<br>0.2 mg/dL<br>6.6 g/dL<br>32 mg/dL<br>2.8 g/dL<br>1.4<br>95 H      | 70 - 138<br>1.5 - 2.5<br>2.5 - 6.0<br>3.6 - 5.5<br>139 - 154<br>0.1 - 0.3<br>5.0 - 7.4<br>29 - 291<br>1.6 - 3.6<br>0.8 - 2.0<br>4 - 27<br>27 - 38 |
| 3/7/2017 L |       | equilibrium dialysis may hypothyroidism in patients of                        | ition ID: (b)(6)  Result  0.6 ug/dL L (b)(6) Profile: Total  result is less than 1  be helpful in support  demonstrating clinical | 1.0 mcg/dl. A Free-T4 by  |
| 3/7/2017 L |       | Pancreatitis does not complexclude pancre RE: 11067 Comm                      | ition ID: (b)(6) (b)(6) Profile: Supero isionP 50 U/L 24 - 140 is unlikely, but a non letely eatitis as a cause for               | ) rmal PrecisionPSL result r gastrointestinal signs.  |

3/6/2017 C (b) COMMUNIC

(b) (6)

COMMUNICATIONS WITH CLIENT 3/6/2017 12:55

(b) confirmed appt w/ gr @ 330 on 3/7

B:Billing, C:Med note, CB:Call back, CK:Check-in, CM:Communications, D:Diagnosis, DH:Declined to history, E:Examination, ES:Estimates, I:Departing instr, L:Lab result, M:Image cases, P:Prescription, PA:PVL Accepted, PB:problems, PP:PVL Performed, PR:PVL Recommended, R:Correspondence, T:Images, TC:Tentative medI note, V:Vital signs

Page 10 of 30 Date: 4/20/2018 5:17 PM

Client: (b) (6)

Phone: (b) (6)

Address: (b) (6)

(b)(6)

Patient: (b) (6)
Species: Canine
Age: 6 Yrs. 2 Mos.

**Breed:** Retriever, Golden **Sex:** Neutered Male

Color: Blonde

| Date Type    | Staff   | History   |
|--------------|---------|---|
|              |         |   |
| 2/26/2017 C  | (b) (6) | COMMUNICATIONS WITH CLIENT 2/26/2017 10:15  (b) (6) to confirm 3:30 pm (b) (6) appt tomorrow                              |
| 2/23/2017 TC | (b)     | RECORDS FROM RDVM/LDVM (see attachment) - TENTATIVE 2/23/2017 20:36 Records from (b) (6) - Attachment(s)                  |
| 2/23/2017 C  | (b) (6) | COMMUNICATIONS WITH DOCTOR 2/23/2017 17:18  SW (b) (6) of (b) (6) to request updated records from 5/3/15 forward be faxed |
| 2/20/2016 C  | (b)     | RECEPTION ACTIONS NOTE faxed ref letters and labs to  |
| 9/28/2015 C  | (b) (6) | OUTSIDE PHARMACY RX ***ADDENDUM 10/2/2015 - Closed Sep 30/2015 Rx #: 0172   |
|              |         | Prescribing doctor: (b) (6)   |
|              |         | Pharmacy prescription called in to: (b) (6)   |
|              |         | Pharmacy Phone #: (b) (6) Pharmacy Fax #: (b) (6)   |
|              |         | Medication: Doxycycline 100mg   |
|              |         | Quantity and Unit of Measure: #56   |
|              |         | # of Refills: none  |
|              |         | Rx Instructions: 2t po q12h   |
|              |         | Is this medication a controlled substance?  |

B:Billing, C:Med note, CB:Call back, CK:Check-in, CM:Communications, D:Diagnosis, DH:Declined to history, E:Examination, ES:Estimates, I:Departing instr, L:Lab result, M:Image cases, P:Prescription, PA:PVL Accepted, PB:problems, PP:PVL Performed, PR:PVL Recommended, R:Correspondence, T:Images, TC:Tentative medl note, V:Vital signs

(b) (6)

Page 11 of 30 Date: 4/20/2018 5:17 PM

Client: (b)(6)Patient: Phone: Species: Canine (b)(6)Address: (b)(6)

(b)(6)

Breed: Retriever, Golden Age: 6 Yrs. 2 Mos. Sex: Neutered Male

Color: Blonde

Date Type Staff **History** 

Additional Comments: faxed

ADDENDUM on 10/1/2015 at 21:11:18 from Re-faxed as per request of (b) (6).

ADDENDUM on 10/2/2015 at 11:27:39 from (b) (6)

they only have 200mg tablets

ADDENDUM on 10/2/2015 at 13:26:23 from

Owner said (b) (6) charged more than Target, refaxing script to Target fax

(b) (6).

9/28/2015 C COMMUNICATIONS WITH CLIENT (b)(6)

9/28/2015 13:29

(b) was good for 2 months, then small flair up, then went away again for a few months. last time, we discussed repeat abx treat may not be helpful. discussed that we can repeat abx treatment as it worked for such a long period of time. discussed dual treatment for bartonella vs considering doxycycline and niacinamide.

will try doxy/niacinamide and recheck 2 wks.

will rx doxy to local rdvm, niacinamide 500 mg PO q 8 hr to get at local health store

(OTC)

6/1/2015 C OUTSIDE PHARMACY RX - Closed Jun 04/2015

Rx #: PIYM90115000055

Prescribing doctor: (b) (6)

Pharmacy prescription called in to: Target Pharmacy

Pharmacy Phone #: (b)(6)

Pharmacy Fax #:

Medication: Doxycycline 100 mg

Quantity and Unit of Measure: #60/ 100 mg

# of Refills: 0

(b) (6)

Rx Instructions: Give 2 tab PO q 12hr

Is this medication a controlled substance? Yes No

Additional Comments: Called into Target Pharmacy in

B:Billing, C:Med note, CB:Call back, CK:Check-in, CM:Communications, D:Diagnosis, DH:Declined to history, E:Examination, ES:Estimates, I:Departing instr, L:Lab result, M:Image cases, P:Prescription, PA:PVL Accepted, PB:problems, PP:PVL Performed, PR:PVL Recommended, R:Correspondence, T:Images, TC:Tentative medl note, V:Vital signs

> Page 12 of 30 Date: 4/20/2018 5:17

Client: (b)(6)Phone: (b)(6)Address: (b)(6)

Patient: Species: Canine Age: 6 Yrs. 2 Mos.

Breed: Retriever, Golden Sex: Neutered Male

Color: Blonde

| Date Type | Staff | History |  |  |
|-----------|-------|---------|--|--|
| •         |       |         |  |  |

6/1/2015 C COMMUNICATIONS WITH CLIENT (b)(6)

(b) (6)

6/1/2015 16:05

within the last 3 days stopped doing the neck movement/episodes that he was having. still sounds congested. when he barks there sounds like there is something in there. would continue abx for bartonella unless we are planning to rescope him.

owner needs refill of doxycyline. will touch base in 1-2 wks.

5/17/2015 C COMMUNICATIONS WITH CLIENT (b) (6)

> 5/17/2015 10:26

swo and asked how (b) is doing, owner said she started ab's yesterday and so far

he is doing well, owner will recheck in one week

5/15/2015 C OUTSIDE PHARMACY RX - Closed May 17/2015 (b)(6)

Rx #: 0042

Prescribing doctor: (b) (6)

Pharmacy prescription called in to: (b)(6)

Pharmacy Phone #: n/a

Pharmacy Fax #:

Medication: Enrofloxacin 136mg

Quantity and Unit of Measure: 45

# of Refills: 0

Rx Instructions: Give 1.5 tab (204mg) po q 24hr

Is this medication a controlled substance?

Additional Comments: Faxed to

5/15/2015 C **OUTSIDE PHARMACY RX** Rx #: 90115000043

(b) (6)

B:Billing, C:Med note, CB:Call back, CK:Check-in, CM:Communications, D:Diagnosis, DH:Declined to history, E:Examination, ES:Estimates, I:Departing instr, L:Lab result, M:Image cases, P:Prescription, PA:PVL Accepted, PB:problems, PP:PVL Performed, PR:PVL Recommended, R:Correspondence, T:Images, TC:Tentative medl note, V:Vital signs

> Page 13 of 30 Date: 4/20/2018 5:17 PM

Client: (b)(6)Phone: (b)(6)

Address: (b)(6)(b) (6) Patient:

Species: Canine Age: 6 Yrs. 2 Mos.

(b)(6)

Color: Blonde

Breed: Retriever, Golden

Sex: Neutered Male

#### Date Type Staff **History**

Prescribing doctor: (b) (6)

Pharmacy prescription called in to: Target- (b) (6)

Pharmacy Phone #: Pharmacy Fax #:

Medication: Doxycycline 100mg

Quantity and Unit of Measure: #60

# of Refills: 0

Rx Instructions: Give 2 tab PO q12hr

Is this medication a controlled substance? No

Additional Comments:

#### 5/15/2015 C

(b)

COMMUNICATIONS WITH CLIENT 5/15/2015 16:27

\*\*\*ADDENDUM 5/15/2015

SWO per (b) (6), cost of bartonella test is \$342 which is something she can do via tech appt. or if O would prefer (b) (6) is OK with treating with AB's w/o testing. O wanted to know how long the course of AB's would be-per (b) (6) it would be a 2-4 week course. O also wanted to know if there is a chance of needing another course of AB's after the initial 2-4wk course, per (b) (6) P would not go on another course of AB's at that point. O would like go to skip blood test due to cost and try treating with AB's first. Would like called into Target Pharmacy in (b) (6)

ADDENDUM on 5/15/2015 at 18:45:06 from

called O, there are two medications- one is only veterinary can call into animal hospital and the other can be called into target in (b) (6). O OK with this plan. Called doxy into target pharm and rx to be faxed to (b) (6) animal hospital.

#### 5/12/2015 C

(b) (6)

COMMUNICATIONS WITH CLIENT

5/12/2015 14:50

called owner with results. granulomatous inflammation. can be infectious, inflammatory or immune mediated disease. discussed type of inflammation present, there is concern for possible infectious organism. discussed bartonella and that this can be difficult to diagnose. discussed triple blood draw and

B:Billing, C:Med note, CB:Call back, CK:Check-in, CM:Communications, D:Diagnosis, DH:Declined to history, E:Examination, ES:Estimates, I:Departing instr, L:Lab result, M:Image cases, P:Prescription, PA:PVL Accepted, PB:problems, PP:PVL Performed, PR:PVL Recommended, R:Correspondence, T:Images, TC:Tentative medl note, V:Vital signs

(b)(6)

Page 14 of 30

 Client:
 (b) (6)
 Patient:
 (b) (6)

 Phone:
 (b) (6)
 Species:
 Canine
 Breed:
 Retriever, Golden

 Address:
 (b) (6)
 Age:
 6 Yrs. 2 Mos.
 Sex:
 Neutered Male

 Color:
 Blonde

Date Type Staff History

performing PCR and serology. discussed infecitous disease CE and the recommendations for testing for bartonella. will look into cost for tests and then take it from there, this may not be the cause for his signs, discussed whether inflammation causes dysfunction or dysfunction started first, may need steroids or doxepin, will be in touch with owner as soon as i can get pricing information, last night he had the worst night, couldn't lay down, panting like crazy.

5/12/2015 C

(b) (6) IM TREATMENT NEW 5/12/2015

Internal Medicine Assessment: (b) is a 2 yo MN golden retriever with episodes of swallowing and what appears to he "air sucking" behavior, ddx include laryngeal,

swallowing and what appears to he "air sucking" behavior. ddx include laryngeal, pharyngeal disease, esophageal disease, epiglottal entrapment, epiglottal retroversion

nodule on vocal fold with assymetry of arytenoid function: granulomatous inflammation

consider infectious disease screening; however due to length of time this has been doing on this is considered less likely. Consider treatment with anti-inflammatory doses of prednisone for possible immune mediated vs sterile inflammation

if no improvement with either abx therapy, anti-inflammatory to possibly immunosuppressive steroid therapy, consider doxepin

Treatment: no treatment implemented today

Recommended Follow-up Care: looking into pricing for bartonella testing. will recheck/touch base with owner when this is available; may go to local rDVM for testing due to proximity

5/8/2015 L Miscellaneous results from

(b)(6) Requisition ID: (b)(6) Posted Final Ascn: (b)(6) Profile: Histopathology, Full Written

Report

RE: 7801 History:

Nodule on glottal opening. Episodes since he was 9 months

old.

(b)(6)

Episodes are described as extending his neck repeatedly and gagging/choking and swallowing.  $\[ \]$  (b) would swallow hard repeatedly and

B:Billing, C:Med note, CB:Call back, CK:Check-in, CM:Communications, D:Diagnosis, DH:Declined to history, E:Examination, ES:Estimates, I:Departing instr, L:Lab result, M:Image cases, P:Prescription, PA:PVL Accepted, PB:problems, PP:PVL Performed, PR:PVL Recommended, R:Correspondence, T:Images, TC:Tentative medl note, V:Vital signs

Page 15 of 30 Date: 4/20/2018 5:17 PM

Client: (b) (6)

Phone: (b) (6)

Address: (b) (6)

(b)(6)

Patient: (b) (6)
Species: Canine
Age: 6 Yrs. 2 Mos.

**Breed:** Retriever, Golden **Sex:** Neutered Male

Color: Blonde

#### Date Type Staff History

have continual lip licking with a stridorous noise when breathing. He

licks the air. He will intermittently vomit, but not with every

episode. He has been treated with sucralfate, Cerenia and Pepcid. The

Cerenia seems to help, but does not completely resolve the signs.

Received: Multiple fragments - all processed.

RE: 601 Biopsy

DESCRIPTION/MICROSCOPIC FINDINGS/COMMENTS:

Sections of fragments of an ulcerated inflammatory mass lesion

affecting the glottal region are examined. This lesion is composed of

collagen bundles and fibroblasts arranged haphazardly among moderate

numbers of capillaries. There are moderate numbers of neutrophils in

the stroma. There also is mild edema. No neoplasia or infectious

organisms are seen.

MICROSCOPIC FINDINGS: Chronic-active, proliferative and granulomatous, inflammation

PROGNOSIS: Good

COMMENT: No neoplasia or infectious organisms are seen. These

proliferative inflammatory lesions are common. Most of these lesions

develop secondary to ruptured ducts of submucosal glands but some are  $% \left( 1\right) =\left( 1\right) +\left( 1$ 

a reaction to a small penetrating foreign body. Excision usually is curative.

PATHOLOGIST:

PATHOLOGIST: (b) (6) DVM, PhD, DIPLOMATE ACVP email: (b) (6) .com, ph: (b) (6

5/7/2015 I

(b) (6)

For your pet's safety, he/she was intubated for the anesthetic. You may notice

B:Billing, C:Med note, CB:Call back, CK:Check-in, CM:Communications, D:Diagnosis, DH:Declined to history, E:Examination, ES:Estimates, I:Departing instr, L:Lab result, M:Image cases, P:Prescription, PA:PVL Accepted, PB:problems, PP:PVL Performed, PR:PVL Recommended, R:Correspondence, T:Images, TC:Tentative medl note, V:Vital signs

(b) (6)

Page 16 of 30

Date: 4/20/2018 5:17

Client: (b) (6)

Phone: (b) (6)

Address: (b) (6)

(b) (6)

Patient: (b) (6)
Species: Canine
Age: 6 Yrs. 2 Mos.

**Breed:** Retriever, Golden **Sex:** Neutered Male

Color: Blonde

| Date Type  | Staff   | History   |
|------------|---------|---|
| ,,,        |         |   |
|            |         | some coughing for the next couple of days. This is normal due to a small amount of irritation to the throat from the endotracheal tube. If the coughing seems excessive please contact our office.  |
| 5/7/2015 I | (b) (6) | (b) received an anesthetic. Please keep him confined until full recovery. Restrict water intake to small amounts at a time for the next 12-24 hours. Restrict food intake to small amounts also; 1/3 of the normal ration this evening. Because the   |
| 5/7/2015 I | (b) (6) | anesthetic can lower his body temperature, keep him where it is warm and dry. Today's oropharyngeal exam revealed a small white nodule, irregular on the left medial aspect, mid way up vocal fold. with suspected kissing lesion on the right aryepiglottic fold; Assymetry to the left and right arytenoid with seemingly inappropriate function of the left with collapse towards midline; both arytenoids were able to abduct when inspiring but were asymmetrical when this was occurring. edematous and swollen corniculate tubercle bilaterally; prominent tonsils which were erythematous and out of crytps  - nodule on vocal fold with assymetry of arytenoid function: r/o: pharyngeal or laryngeal dysfunction secondary to inflammation, neurogenic or infitrative |
| 5/7/2015 C | (b) (6) | COMMUNICATIONS WITH CLIENT 5/7/2015 14:10 called owner post procedure. discussed scope findings. and discussed possible causes for findings. no treatment recommended until results available. okay to d/c at 5 pm.   |
| 5/7/2015 C | (b) (6) | ENDOSCOPIC EVALUATION Upper Gastrointestinal: oropharyngeal exam: small white nodule, irregular on the left medial aspect, mid way up vocal fold. with suspected kissing lesion on the right aryepiglottic fold; Assymetry to the left and right arytenoid with seemingly inappropriate function of the left with collapse towards midline; both arytenoids were able to abduct when inspiring but were asymmetrical when this was occurring. edematous and swollen corniculate tubercle bilaterally; prominent tonsils which were erythematous and out of crytps   |
|            |         | Lower Gastrointestinal:   |
|            |         | Bronchoscopy:   |
|            |         | Rhinoscopy:   |
|            |         | Cystoscopy:   |

B:Billing, C:Med note, CB:Call back, CK:Check-in, CM:Communications, D:Diagnosis, DH:Declined to history, E:Examination, ES:Estimates, I:Departing instr, L:Lab result, M:Image cases, P:Prescription, PA:PVL Accepted, PB:problems, PP:PVL Performed, PR:PVL Recommended, R:Correspondence, T:Images, TC:Tentative medl note, V:Vital signs

(b) (6)

Page 17 of 30

Client: (b) (6)

Phone: (b) (6)

Address: (b) (6)

(b) (6)

Patient: (b) (6)
Species: Canine
Age: 6 Yrs. 2 Mos.

**Breed:** Retriever, Golden **Sex:** Neutered Male

Color: Blonde

Date Type Staff **History** Other: Biopsies: 3 biopsies obtained with minimal bleeding Culture/Sensitivity: Visual Inspection: suspected dysfunction of the left arytenoid with nodule present on the left vocal fold. Initial Recommendations: consider doxepin 100 mg PO g 12 hr pending biopsy results. IM TREATMENT NEW 5/7/2015 C (b)(6)5/7/2015 Internal Medicine Assessment (b) is a 2 yo MN golden retriever with episodes of swallowing and what appears to he "air sucking" behavior. ddx include laryngeal, pharyngeal disease, esophageal disease, epiglottal entrapment, epiglottal retroversion nodule on vocal fold with assymetry of arytenoid function: r/o: pharyngeal or laryngeal dysfunction secondary to inflammation, neurogenic or infitrative Treatment: no treatment today Recommended Follow-up Care: pending biopsies consider doxepin 100 mg PO q 12 hr

5/7/2015 C

(b)(6)

IM PHYSICAL EXAM Chief Complaint:

History: (b) presented for endoscopic evaluation - prior hx:

(b) is a 3 yo MN golden retriever presenting for further evaluation of episodes that he has been having since he was 9 months old. He was evaluated in May 2014 and lab work and u/s were performed but did not elucidate the cause of his episodes. He was additionally evaluated by (b) and the owner was told the problem was likely neurological but may not be treatable. The owner says the episodes are becoming more frequent and lasting longer. The episodes are described as extending his neck repeatedly and gagging/choking and swallowing. The owner showed a video at the consult and this behavior was witnessed where (b) would swallow hard

B:Billing, C:Med note, CB:Call back, CK:Check-in, CM:Communications, D:Diagnosis, DH:Declined to history, E:Examination, ES:Estimates, I:Departing instr, L:Lab result, M:Image cases, P:Prescription, PA:PVL Accepted, PB:problems, PP:PVL Performed, PR:PVL Recommended, R:Correspondence, T:Images, TC:Tentative medl note, V:Vital signs

(b) (6)

Page 18 of 30

Client: (b)(6)Phone: (b)(6)Address:

(b)(6)(b)(6)

Patient: Species: Canine

Age: 6 Yrs. 2 Mos. Color: Blonde

Breed: Retriever, Golden Sex: Neutered Male

Date Type Staff **History** 

> repeatedly and have continual lip licking with a stridorous noise when breathing. The owner initially thought he had a hard time breathing. He licks the air. These episodes can occur anytime of day or night. It is initiated by drinking and occured in the exam room after drinking water. Eating is not as much of a trigger. He is eating dry food which the owner waters down. The owner has not tried canned food. She doesn't think that the episodes are related to consistency. He does not have episodes when active and out/about. He seems to have episodes when lying down or the owner will wake up and he will be doing this behavior. On the evening of an episode he will snore when sleeping. When he has an episode, (b) heads to the front door to go outside and eat grass. He will intermittently vomit but not with every episode. He has no diarrhea. He is eating well. He seems to be acting normally otherwise. He has been treated with sucralfate, cerenia and pepcid. The cerenia seems to help but doesn't completely resove the signs. He has no travel history. He is currently not receiving any medication. He receives flea and tick prevention. He has no other medical problems reported.

Significant Physical Exam Findings: Mentation: BAR

Temperature: 102.4 Pulse: 100 Respiration: panting MM: Pink/CRT < 1 sec.

Hydration Status: adequate Weight: 36.6 kilograms Body Condition Score: 7/9

Oropharyngeal: minimal dental disease; no lesions noted; normal nasal planum;

normal cervical palpation

Eves/Ears: clear OU; fundic exam WNL OU; clean AU

Integument: full coat; no ectoparasites Peripheral Lymph Nodes: Normal size

Cardiovascular/Respiratory: no murmur, no arrhythmia, ssp, normal by sounds,

eupneic

(b)(6)

Abdominal Palpation: There was no obvious mass or organomegaly, and the

abdomen was non-painful.

Urogenital: neutered male; no prepucial d/c

Musculoskeletal/neurologic: Normal ambulation 4: weak gag: remaining CN WNL: CP WNL; A complete neurologic and orthopedic exam was not performed.

Lab Work: Chemistry: BUN: 11, Creat: 1.4 - NSF CBC: HCT: 46.9%, WBC: 8.14, neut: 4.10, PLT: 57k

Radiographic Findings: CHIEF COMPLAINT/HISTORY: 5/3/2015. Internal Medicine Assessment: (b) is a 2 yo MN golden retriever with episodes of swallowing and what appears to be "air sucking" behavior. ddx include laryngeal, pharyngeal disease, esophageal disease, epiglottal entrapment, epiglottal retroversion, primary GI disease unlikely, neuro disease -functional problem vs focal seizure.

B:Billing, C:Med note, CB:Call back, CK:Check-in, CM:Communications, D:Diagnosis, DH:Declined to history, E:Examination, ES:Estimates, I:Departing instr, L:Lab result, M:Image cases, P:Prescription, PA:PVL Accepted, PB:problems, PP:PVL Performed, PR:PVL Recommended, R:Correspondence, T:Images, TC:Tentative medl note, V:Vital signs

> Page 19 of 30 Date: 4/20/2018 5:17

Client: (b) (6)

Phone: (b) (6)

Address: (b) (6)

(b) (6)

**History** 

Patient: (b) (6)
Species: Canine
Age: 6 Yrs. 2 Mos.

**Breed:** Retriever, Golden **Sex:** Neutered Male

Color: Blonde

Date Type Staff

FINDINGS: Three views of the thorax are available for review.

No significant abnormalities are present in the extra-thoracic soft tissues, skeletal structures, pleural and mediastinal spaces, pulmonary and cardiovascular structures, as well as in the visible cranial abdomen.

#### SUMMARY/CONCLUSIONS:

1. Normal thorax with no evidence of megaesophagus.

5/7/2015 L

(b)(6) In-clinic Chemistry results from Laboratory Requisition ID: Posted Final Reference Range Test Result ALB = 3.2 g/dL 2.3 - 4.023 - 212 ALKP = 73 U/L 10 - 125 ALT = 31 U/L AMYL = 744 U/L 500 - 1500 BUN/UREA = 11 mg/dL 7 - 277.9 - 12.0Ca = 9.4 mg/dL 109 - 122 112 mmol/L Chloride = 257 mg/dL 110 - 320CHOL = 0.5 - 1.8CREA = 1.4 mg/dL GGT < < 0 U/L 0 - 1197 mg/dL 74 - 143GLU = LIPA = 1120 U/L 200 - 1800 PHOS = 4.0 mg/dL 2.5 - 6.83.5 - 5.84.7 mmol/L Potassium = 144 - 160 153 mmol/L Sodium = 0.3 mg/dL0.0 - 0.9TBIL = TP =  $6.0 \, \text{g/dL}$ 5.2 - 8.2GLOB = 2.5 - 4.52.8 g/dL ALB/GLOB = 1.1 BUN/CREA = 8 Na/K =33 303 mmol/kgOSM calc =

PCV=49% TS= 6.8g/dl (serum norm)

5/7/2015 V

May 7, 2015 10:20 AM Staff: (b)

Weight : 36.60 kilograms

B:Billing, C:Med note, CB:Call back, CK:Check-in, CM:Communications, D:Diagnosis, DH:Declined to history, E:Examination, ES:Estimates, I:Departing instr, L:Lab result, M:Image cases, P:Prescription, PA:PVL Accepted, PB:problems, PP:PVL Performed, PR:PVL Recommended, R:Correspondence, T:Images, TC:Tentative medl note, V:Vital signs

(b) (6)

(b)

Page 20 of 30

Client: (b) (6)

Phone: (b) (6)

Address: (b) (6)

(b) (6)

Patient: (b) (6)
Species: Canine
Age: 6 Yrs. 2 Mos.

**Breed:** Retriever, Golden **Sex:** Neutered Male

Color: Blonde

Date Type Staff History

Temperature : 102.4
Pulse : 100
Respiration : pant

mm pk, crt <2s

5/7/2015 L

| Hematology | results from    | (b)(6) In-clinic |       |
|------------|-----------------|------------------|-------|
| Laboratory | Requisition ID: | (b) (6) Posted I | Final |
| Test       | Result          | Reference Range  | 9     |
| HCT =      | 46.9 %          | 37.3 - 61.7      |       |
| HGB =      | 16.3 g/dL       | 13.1 - 20.5      |       |
| MCHC =     | 34.8 g/dL       |                  |       |
| WBC =      | 8.14 K/uL       | 5.05 - 16.76     |       |
| NEUT =     |                 | 2.95 - 11.64     |       |
|            | <b>50.4</b> %   |                  |       |
| EOS =      | 0.71 K/uL       | 0.06 - 1.23      |       |
| %EOS =     | 8.7 %           |                  |       |
| PLT *      | * 57 K/uL L     |                  |       |
|            | 21.5 K/uL       | 10.0 - 110.0     |       |
| %Retics =  | 0.3 %           |                  |       |
|            | 6.94 M/uL       |                  |       |
|            | 67.6 fL         | 61.6 - 73.5      |       |
|            | 23.5 pg         | 21.2 - 25.9      |       |
| RDW =      |                 | 13.6 - 21.7      |       |
| MPV -      |                 | 8.7 - 13.2       |       |
|            | fL              | 9.1 - 19.4       |       |
| PCT -      |                 | 0.14 - 0.46      |       |
|            | 2.88 K/uL       | 1.05 - 5.10      |       |
|            | 35.4 %          |                  |       |
|            | 0.43 K/uL       | 0.16 - 1.12      |       |
| %MONOS =   |                 |                  |       |
|            | 0.02 K/uL       | 0.00 - 0.10      |       |
| %BASO =    | 0.2 %           |                  |       |
|            |                 |                  |       |

5/7/2015 C FAC RADIOGRAPHIC REPORT

RADIOLOGY REPORT - FINAL 05/07/2015

CHIEF COMPLAINT/HISTORY: 5/3/2015. Internal Medicine Assessment: (b) is a 2 yo MN golden retriever with episodes of swallowing and what appears to be "air sucking" behavior. ddx include laryngeal, pharyngeal disease, esophageal disease, epiglottal entrapment, epiglottal retroversion, primary GI disease unlikely, neuro disease -functional problem vs focal seizure.

FINDINGS: Three views of the thorax are available for review.

B:Billing, C:Med note, CB:Call back, CK:Check-in, CM:Communications, D:Diagnosis, DH:Declined to history, E:Examination, ES:Estimates, I:Departing instr, L:Lab result, M:Image cases, P:Prescription, PA:PVL Accepted, PB:problems, PP:PVL Performed, PR:PVL Recommended, R:Correspondence, T:Images, TC:Tentative medl note, V:Vital signs

(b) (6)

Page 21 of 30

Date: 4/20/2018 5:17

PM

 Client:
 (b) (6)
 Patient:
 (b) (6)

 Phone:
 (b) (6)
 Species:
 Canine
 Breed:
 Retriever, Golden

 Address:
 (b) (6)
 Age:
 6 Yrs. 2 Mos.
 Sex:
 Neutered Male

 (b) (6)
 Color:
 Blonde

No significant abnormalities are present in the extra-thoracic soft tissues, skeletal structures, pleural and mediastinal spaces, pulmonary and cardiovascular structures, as well as in the visible cranial abdomen.

#### SUMMARY/CONCLUSIONS:

1. Normal thorax with no evidence of megaesophagus.

5/7/2015 CK (b) (6) Drop off for procedure w/ (b) (6) - CXR, chem III, CBC

Reason for Visit: Medicine Procedure

Date Patient Checked Out: 05/07/15 Practice TF

5/6/2015 C COMMUNICATIONS WITH CLIENT

5/6/2015 11:48

Spoke to O and confirmed (b) (6) procedure for tomorrow. Dropping off between 9:30 -10am. Told O no food after midnight and no water after 6am tomorrow. O knows she will not speak to (b) (6) at drop off. She thanked me for calling.

5/3/2015 C (b) (6) IM TREATMENT NEW 5/3/2015

(b) (6)

Internal Medicine Assessment: (b) is a 2 yo MN golden retriever with episodes of swallowing and what appears to he "air sucking" behavior. ddx include laryngeal, pharyngeal disease, esophageal disease, epiglottal entrapment, epiglottal retroversion, primary GI disease unlikely, neuro disease -functional problem vs focal seizure

recommend further evaluation including thoracic radiographs, sedated oral exam and endoscopy +/- fluoroscopy and esophagram.

Treatment: no treatment implemented

Recommended Follow-up Care: to return Thursday for further evaluation - chemistry, CBC thoracic radiographs, oral exam and endoscopy

B:Billing, C:Med note, CB:Call back, CK:Check-in, CM:Communications, D:Diagnosis, DH:Declined to history, E:Examination, ES:Estimates, I:Departing instr, L:Lab result, M:Image cases, P:Prescription, PA:PVL Accepted, PB:problems, PP:PVL Performed, PR:PVL Recommended, R:Correspondence, T:Images, TC:Tentative medl note, V:Vital signs

Page 22 of 30 Date: 4/20/2018 5:17 PM

Client: (b) (6) Phone: (b)(6)Address:

Patient: Species: Canine Age: 6 Yrs. 2 Mos. (b)(6)(b) (6)

Breed: Retriever, Golden Sex: Neutered Male

Color: Blonde

Date Type Staff **History** 

5/3/2015 C

(b)(6)

IM PHYSICAL EXAM Chief Complaint:

History: (b) is a 3 yo MN golden retriever presenting for further evaluation of episodes that he has been having since he was 9 months old. He was evaluated in May 2014 and lab work and u/s were performed but did not elucidate the cause of his episodes. He was additionally evaluated by (b) and the owner was told the problem was likely neurological but may not be treatable. The owner says the episodes are becoming more frequent and lasting longer. The episodes are described as extending his neck repeatedly and gagging/choking and swallowing. The owner showed a video at the consult and this behavior was witnessed where (b) would swallow hard repeatedly and have continual lip licking with a stridorous noise when breathing. The owner initially thought he had a hard time breathing. He licks the air. These episodes can occur anytime of day or night. It is initiated by drinking and occured in the exam room after drinking water. Eating is not as much of a trigger. He is eating dry food which the owner waters down. The owner has not tried canned food. She doesn't think that the episodes are related to consistency. He does not have episodes when active and out/about. He seems to have episodes when lying down or the owner will wake up and he will be doing this behavior. On the evening of an episode he will snore when sleeping. When he has an episode, (b) heads to the front door to go outside and eat grass. He will intermittently vomit but not with every episode. He has no diarrhea. He is eating well. He seems to be acting normally otherwise. He has been treated with sucralfate, cerenia and pepcid. The cerenia seems to help but doesn't completely resove the signs. He has no travel history. He is currently not receiving any medication. He receives flea and tick prevention. He has no other medical problems reported.

Significant Physical Exam Findings: Mentation: BAR

Temperature: 101.7 Pulse: 100 Respiration: panting MM: Pink/CRT < 1 sec.

Hydration Status: adequate Weight: 36.7 kilograms Body Condition Score: 7.9

Oropharyngeal: minimal dental disease; no lesions noted; normal nasal planum;

normal cervical palpation

Eyes/Ears: clear OU; fundic exam WNL OU; clean AU

Integument: full coat; no ectoparasites Peripheral Lymph Nodes: Normal size

Cardiovascular/Respiratory: no murmur, no arrhythmia, ssp, normal by sounds,

eupneic

B:Billing, C:Med note, CB:Call back, CK:Check-in, CM:Communications, D:Diagnosis, DH:Declined to history, E:Examination, ES:Estimates, I:Departing instr, L:Lab result, M:Image cases, P:Prescription, PA:PVL Accepted, PB:problems, PP:PVL Performed, PR:PVL Recommended, R:Correspondence, T:Images, TC:Tentative medl note, V:Vital signs

> (b)(6)Page 23 of 30 Date: 4/20/2018 5:17 PM

Client: (b) (6)

Phone: (b) (6)

Address: (b) (6)

(b) (6)

Patient: (b) (6)
Species: Canine
Age: 6 Yrs. 2 Mos.

**Breed:** Retriever, Golden **Sex:** Neutered Male

Color: Blonde

| Date Type     | Staff   | History  |
|---------------|---------|--|
|               |         | Abdominal Palpation: There was no obvious mass or organomegaly, and the abdomen was non-painful.  Urogenital: neutered male; no prepucial d/c  Musculoskeletal/neurologic: Normal ambulation 4; weak gag; remaining CN WNL;  CP WNL; A complete neurologic and orthopedic exam was not performed.                                  |
|               |         | Lab Work: none performed today   |
|               |         | Radiographic Findings: none performed today  |
| 5/3/2015 CK   | (b) (6) | Reason for Visit: Recheck<br>Date Patient Checked Out: 05/03/15 Practice TF  |
| 11/21/2014 C  | (b)     | COMMUNICATIONS WITH CLIENT 11/21/2014 13:54 SWO - Myasthenia gravis test was negative, and so the next step for (b) would be an esophageal scope to determine the cause for his clinical signs. Owner thankful, will call and schedule with (b) (4) after thanksgiving.  |
| 11/14/2014 CK | (b)     | swallowing issues<br>Reason for Visit: Consult<br>Date Patient Checked Out: 11/14/14 Practice TF   |
| 5/31/2014 C   | (b) (6) | IM TREATMENT NEW 5/31/2014  Internal Medicine Assessment (b) is a 2 yo MN golden retriever with usual episodes of swallowing and what appears to he "air sucking" behavior. ddx include laryngeal, pharyngeal disease, esophageal disease, primary GI disease, neuro disease -functional problem vs focal seizure  Chemistry - NSF |
|               |         | Chemistry - NSF CBC - NSF T4: WNL  No evidence of endocrine or metabolic disease based on screening labs.  |

B:Billing, C:Med note, CB:Call back, CK:Check-in, CM:Communications, D:Diagnosis, DH:Declined to history, E:Examination, ES:Estimates, I:Departing instr, L:Lab result, M:Image cases, P:Prescription, PA:PVL Accepted, PB:problems, PP:PVL Performed, PR:PVL Recommended, R:Correspondence, T:Images, TC:Tentative medl note, V:Vital signs

(b) (6)

Page 24 of 30

Client: (b) (6) Phone: (b)(6)Address: (b)(6)

Patient: Species: Canine Age: 6 Yrs. 2 Mos.

Color: Blonde

Breed: Retriever, Golden Sex: Neutered Male

Staff Date Type **History** 

(b) (6)

Treatment: no treatment implemented at this time

Recommended Follow-up Care: recheck after owner discusses steps with insurance company - to consider chest radiographs, neuro consult, sedated oral exam and endoscopy

5/31/2014 C

(b)(6)

#### COMMUNICATIONS WITH CLIENT

5/31/2014 11:29

Spoke with owner and relayed that blood results are all normal, owner would like to speak with insurance prior to scheduling appt. next steps could be to get neuro consult, sedated oral exam and endoscopy

5/31/2014 L

Hematology results from (b)(6) Requisition Posted Final ID: Reference Range Test Result HCT **46** % 36 - 6012.1 - 20.3HGB 15.9 g/dL 30 - 38MCHC 34.6 g/dL 8.1 10<sup>3</sup>/uL 4.0 - 15.5WRC 0 - 3Bands 0 % 6.3 10<sup>6</sup>/uL 4.8 - 9.3RBC 58 - 79 MCV 73 fL MCH 25.2 pg 19 - 28Platelet C 158 10<sup>3</sup>/uL L 170 - 400Platelet E **ADEQUATE** ADEQUATE -49 % L 60 - 77 12 - 30 Neutrophil 46 % H Lymphocyte **4** % 3 - 10Monocytes 2 - 10 Eosinophil 1 % L Basophils 0 % 0 - 1 Absolute N 3969 /uL 2060 - 10600 Absolute B 0 /uL 0 - 150Absolute L 3726 /uL 690 - 4500324 /uL 0 - 840Absolute M 0 - 120081 /uL Absolute E Profile: CBC Ascn: (b) (6)

Platelet count reflects the minimum number due to platelet clumping.

5/31/2014 L

Chemistry results from

(b)(6) Requisition

B:Billing, C:Med note, CB:Call back, CK:Check-in, CM:Communications, D:Diagnosis, DH:Declined to history, E:Examination, ES:Estimates, I:Departing instr, L:Lab result, M:Image cases, P:Prescription, PA:PVL Accepted, PB:problems, PP:PVL Performed, PR:PVL Recommended, R:Correspondence, T:Images, TC:Tentative medl note, V:Vital signs

(b)(6)

Page 25 of 30

Client: (b) (6) Patient: Species: Canine Phone: (b)(6)

Address: Age: 6 Yrs. 2 Mos. (b)(6)Color: Blonde (b) (6)

Breed: Retriever, Golden

Sex: Neutered Male

#### Staff Date Type History

Posted Final ID: (b) (6) Test Result Reference Range ALB 3.5 g/dL2.7 - 4.442 U/L 5 - 131 ALKP ALT 28 U/L 12 - 118 AMYL 515 U/L 290 - 1125 20 U/L 15 - 66 AST 6 - 31BUN/UREA 14 mg/dL 8.9 - 11.4 11.1 mg/dL Ca 102 - 120 Chloride 109 mEq/L 92 - 324 59 - 895 298 mg/dL CHOL CK 40 U/L L 0.5 - 1.6CREA 1.2 mg/dL 6 U/L 1 - 12 GGT 70 - 13891 mg/dL GLU 77 - 695 428 Ū/L LIPA 1.5 - 2.51.7 mEq/L Mg 2.5 - 6.0PHOS 4.0 mg/dL 3.6 - 5.5Potassium 4.8 mEq/L Sodium 145 mEq/L 139 - 154TBIL 0.1 mg/dL0.1 - 0.35.9 g/dL 5.0 - 7.4ΤP TRIG 29 - 291 113 mg/dL 1.6 - 3.6 GLOB 2.4 g/dL 0.8 - 2.0A/G Ratio 1.5 Ratio B/C Ratio 12 Ratio

5/31/2014 L Endocrinology results from

(b)(6) Requisition ID: (b)(6) Final Posted Result Test Reference Range 0.8 - 3.5T41.6 ug/dL

(b)(6) Profile: Total T4 Ascn:

5/31/2014 L Miscellaneous results from

(b)(6) Requisition ID: (b)(6) Posted Final

Ascn: (b)(6) Profile: Superchem

RE: 1050 Na/K Ratio 30

RE: 11067 Comment

Hemolysis 1+. No significant analyte interference.

5/30/2014 C ULTRASOUND REPORT NEW (b)(6)

(b)(6)

B:Billing, C:Med note, CB:Call back, CK:Check-in, CM:Communications, D:Diagnosis, DH:Declined to history, E:Examination, ES:Estimates, I:Departing instr, L:Lab result, M:Image cases, P:Prescription, PA:PVL Accepted, PB:problems, PP:PVL Performed, PR:PVL Recommended, R:Correspondence, T:Images, TC:Tentative medl note, V:Vital signs

> Page 26 of 30 Date: 4/20/2018 5:17 PM

Client: (b) (6)

Phone: (b) (6)

Address: (b) (6)

(b) (6)

Patient: (b) (6)
Species: Canine
Age: 6 Yrs. 2 Mos.

**Breed:** Retriever, Golden **Sex:** Neutered Male

Color: Blonde

Date Type Staff History

Referring Vet: Hospital:

ULTRASONOGRAPHIC FINDING:

# of

Films:

Written: 5/30/2014

Liver The liver appeared diffusely normal; the liver margins were smooth.

Gallbladder The gall bladder appeared normal-the visible biliary tree is not dilated.

Spleen The spleen appeared normal.

Right Kidney The right kidney had good corticomedullary distinction; Smooth capsule; there were no nephroliths and the renal pelvis was not dilated. The right kidney measured: 6.73 cm

Left Kidney The left kidney had good corticomedullary distinction, Smooth capsule; there were no nephroliths and the renal pelvis was not dilated. The left kidney measured: 6.55 cm

Urinary Bladder The urinary bladder appeared normal; no urolith or masses seen.

Right Adrenal The right adrenal was normal size and shape measuring: 0.45 cm

Left Adrenal The left adrenal was normal size and shape measuring: 0.54 cm Stomach The stomach appeared normal and empty of ingesta

Small Intestines The small intestine appeared normal in layering and thickness measuring 0.51 - duodenum

Colon The colon appeared normal.

Pancreas The pancreatic region appeared normal.

Lymph Nodes There was no obvious mesenteric or sublumbar lymphadenopathy.

Prostate Appeared small and symmetrical for a neutered male.

Uterus

Testicles Not visualized - neutered.

**Ovaries** 

Additional Comments: There was no free fluid noted. There were no overt abnormalities noted to explain patient's clinical signs.

5/30/2014 C

(b)(6)

IM TREATMENT NEW 5/30/2014

Internal Medicine Assessment: (b) is a 2 yo MN golden retriever with usual episodes of swallowing and what appears to he "air sucking" behavior. ddx include

B:Billing, C:Med note, CB:Call back, CK:Check-in, CM:Communications, D:Diagnosis, DH:Declined to history, E:Examination, ES:Estimates, I:Departing instr, L:Lab result, M:Image cases, P:Prescription, PA:PVL Accepted, PB:problems, PP:PVL Performed, PR:PVL Recommended, R:Correspondence, T:Images, TC:Tentative medI note, V:Vital signs

(b) (6)

Page 27 of 30

Date: 4/20/2018 5:17

PM

Client: (b) (6)

Phone: (b) (6)

Address: (b) (6)

Patient: (b) (6)
Species: Canine
Age: 6 Yrs. 2 Mos.

**Breed:** Retriever, Golden **Sex:** Neutered Male

Color: Blonde

Date Type

Staff History

(b) (6)

laryngeal, pharyngeal disease, esophageal disease, primary GI disease, neuro disease -functional problem vs focal seizure

Treatment: no treatment implemented at this time

Recommended Follow-up Care: pending lab results; consider fluroscopy, sedated oral exam and endoscopy with neuro exam prior.

5/30/2014 C

(b)(6)

IM PHYSICAL EXAM NEW 5/30/2014 22:58

Presenting Complaint:

History: (b) is a 2 yo MN golden retriever presenting for episodes that the owner describes and extending his neck repeatedly and gagging/choking. The owner initially thought he had a hard time breathing. He licks the air. These episodes can occur anytime of day or night. It is not associated with eating or drinking specifically but does occur after drinking. He seems to have episodes when lying down or the owner will wake up and he will be doing this behavior. When he has an episode,

(b) heads to the front door to go outside and eat grass. He will intermittently vomit but not with every episode. He has no diarrhea. He used to have diarrhea until his diet was switched to natural balance fish and sweet potato. He has been treated with sucralfate, cerenia and pepcid. The cerenia seems to help but doesn't completely resove the signs. These episodes seemed to start when (b) was 9 mo old and has been progressively more frequent. The last 1-2 weeks he is having daily signs. He has no travel history. He is currently not receiving any medication. He receives flea and tick prevention. He has no other medical problems reported.

Mentation: BAR

Temperature: 102 Pulse: 100 Respiration: panting MM: Pink/CRT < 1 sec.

Hydration Status: adequate Weight: 37.3 kilograms Body Condition Score: 7.9

Oropharyngeal: minimal dental disease; no lesions noted; normal nasal planum;

normal thyroid palpation

Eyes/Ears: clear OU; fundic exam WNL OU; clean AU

Integument: full coat; no ectoparasites Peripheral Lymph Nodes: Normal size

Cardiovascular/Respiratory: no murmur, no arrhythmia, ssp, normal by sounds,

eupneic

Abdominal Palpation: There was no obvious mass or organomegaly, and the

B:Billing, C:Med note, CB:Call back, CK:Check-in, CM:Communications, D:Diagnosis, DH:Declined to history, E:Examination, ES:Estimates, I:Departing instr, L:Lab result, M:Image cases, P:Prescription, PA:PVL Accepted, PB:problems, PP:PVL Performed, PR:PVL Recommended, R:Correspondence, T:Images, TC:Tentative medI note, V:Vital signs

(b) (6)

Page 28 of 30

 Client:
 (b) (6)
 Pat

 Phone:
 (b) (6)
 Spec

 Address:
 (b) (6)
 Co

Patient: (b) (6)
Species: Canine
Age: 6 Yrs. 2 Mos.

Breed: Retriever, Golden Sex: Neutered Male

Color: Blonde

| Date Type                  | Staff   | History  |
|----------------------------|---------|--|
|                            |         | abdomen was non-painful. Urogenital: neutered male; no prepucial d/c Musculoskeletal/neurologic: Normal ambulation 4; weak gag; remaining CN WNL; CP WNL; A complete neurologic and orthopedic exam was not performed. Rectal: Normal  Lab Work: cbc, superchem, T4 pending to (b) (4)  Radiographic Findings: none performed  |
| 5/30/2014 I<br>5/30/2014 V | (b) (6) | (b) has unusual signs that appear to be a lot of swallowing air. At this time it is not clear why this is happening; however, our plans to further evaluate this include lab work to rule out metabolic abnormalites, Gi malabsorption or thyroid problems. These tests are pending and I will call you when results are available. The next steps would include a neurology consultation, sedated oral exam followed by endoscopy to evaluate his clinical signs +/- chest radiographs.  May 30, 2014 12:26 PM Staff: (b) |
|                            |         | Weight : 37.30 kilograms   |
| 5/30/2014 V                |         | May 30, 2014 12:26 PM  |
| 5/30/2014 CK               | (b) (6) | Consult for possible scope Reason for Visit: Consult Date Patient Checked Out: 05/30/14 Practice TF  |
| 5/30/2014 L                | (b) (6) | Chemistry results from (b) (6) Services Requisition ID: (b) (6) Posted Final Test Result Reference Range COBALAMIN 442 ng/L 284 - 836 FOLATE 6.9 ug/L 4.8 - 19.0 Ascn: (b) (6) SS MN CANINE  |

5/29/2014 C (b) (6) COMMUNICATIONS WITH CLIENT

(b) (6)

5/29/2014 11:08

swo confirmed 5/30 apt at 1130

B:Billing, C:Med note, CB:Call back, CK:Check-in, CM:Communications, D:Diagnosis, DH:Declined to history, E:Examination, ES:Estimates, I:Departing instr, L:Lab result, M:Image cases, P:Prescription, PA:PVL Accepted, PB:problems, PP:PVL Performed, PR:PVL Recommended, R:Correspondence, T:Images, TC:Tentative medI note, V:Vital signs

Page 29 of 30 Date: 4/20/2018 5:17 PM

Client: (b) (6)

Phone: (b) (6)

Address: (b) (6)

Patient: (b) (6)
Species: Canine
Age: 6 Yrs. 2 Mos.

**Breed:** Retriever, Golden **Sex:** Neutered Male

(b) (6) (b) (6)

Color: Blonde

| Date Type   | Staff   | History   |
|-------------|---------|---|
| 5/27/2014 C | (b) (6) | RECEPTION ACTIONS NOTE Recevied fax from (b) (6). Placed in box under "("   |
| 5/27/2014 C | (b) (6) | RECEPTION ACTIONS NOTE ***ADDENDUM 5/27/2014 recv'd fax from (b) (6) and (b) (6) in black bx under (b) ". ADDENDUM on 5/27/2014 at 12:49:24 from (b) (6) Recv'd fax from (b) (6). Placed in black box under (b) |

B:Billing, C:Med note, CB:Call back, CK:Check-in, CM:Communications, D:Diagnosis, DH:Declined to history, E:Examination, ES:Estimates, I:Departing instr, L:Lab result, M:Image cases, P:Prescription, PA:PVL Accepted, PB:problems, PP:PVL Performed, PR:PVL Recommended, R:Correspondence, T:Images, TC:Tentative medl note, V:Vital signs

(b) (6)

Page 30 of 30

From: Jones, Jennifer L "Freeman, Lisa" To: Subject: RE: as promised

Date: Wednesday, August 08, 2018 5:15:00 PM

Attachments: image001.png

image003.png

#### Thank you!

Jennifer Jones, DVM Veterinary Medical Officer

Tel: 240-402-5421





**From:** Freeman, Lisa [mailto:Lisa.Freeman@tufts.edu]

Sent: Wednesday, August 08, 2018 4:43 PM

**To:** Jones, Jennifer L < Jennifer. Jones@fda.hhs.gov>

Subject: as promised

#### Hi Jennifer

Below are the WSAVA guidelines and also my blog that expands on the quality control measures.

https://www.wsava.org/WSAVA/media/Arpita-and-Emma-editorial/Selecting-the-Best-Foodfor-your-Pet.pdf

http://vetnutrition.tufts.edu/2016/12/guestions-you-should-be-asking-about-your-pets-food/

Also, I think I sent the attached to you before but resending in case.

**Thanks** 

Lisa

Lisa M. Freeman, DVM, PhD, DACVN Board Certified Veterinary Nutritionist TM Professor **Cummings School of Veterinary Medicine** Friedman School of Nutrition Science and Policy Tufts Clinical and Translational Science Institute **Tufts University** www.petfoodology.org

 From:
 Conway, Charlotte

 To:
 Edwards, David

 Subject:
 FW: DCM Plan

**Date:** Tuesday, June 04, 2019 1:55:00 PM

**Attachments:** DCM Project Plan.docx

fyi

**From:** Forfa, Tracey

**Sent:** Tuesday, June 04, 2019 12:22 PM

**To:** Steinberg, Nadine <Nadine.Steinberg@fda.hhs.gov>; DeLancey, Siobhan <Siobhan.Delancey@fda.hhs.gov>; Norris, Anne <Anne.Norris@fda.hhs.gov>; Hartogensis, Martine <Martine.Hartogensis@fda.hhs.gov>; Palmer, Lee Anne <LeeAnne.Palmer@fda.hhs.gov>; Carey, Lauren <Lauren.Carey@fda.hhs.gov>

**Cc:** Dewitt, Susan J <Susan.Dewitt@fda.hhs.gov>; Cepeda, Sandra <Sandra.Cepeda@fda.hhs.gov>; Murphy, Jeanette <Jenny.Murphy@fda.hhs.gov>; Conway, Charlotte <Charlotte.Conway@fda.hhs.gov>

Subject: DCM Plan

(b) (5)

Thank you!!!

# DCM Plan



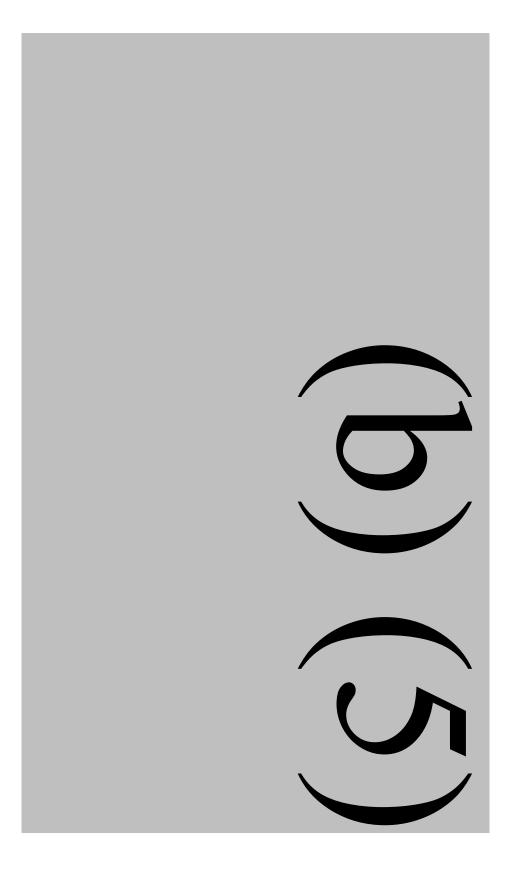

| From: To: Cc: Subject: Date: Attachments:     | Cepeda, Sandra Palmer, Lee Anne Hartogensis, Martine RE: Copy of DCM Complaint File - 4-24-2019.xls FOR REDACTION Thursday, April 25, 2019 9:44:10 AM image001.png image002.jpg image004.jpg image005.jpg image005.jpg image006.jpg |
|---|---|
| Good morning I                                | Lee Anne – We'll start working on this.   |
| I can convert it                              | to PDF.   |
| Thanks!<br>Sandra                             |   |
| <b>To:</b> Cepeda, Sar <b>Cc:</b> Hartogensis | Lee Anne April 25, 2019 9:18 AM Indra <sandra.cepeda@fda.hhs.gov> Indra <martine.hartogensis@fda.hhs.gov> Indra Complaint File - 4-24-2019.xls FOR REDACTION</martine.hartogensis@fda.hhs.gov></sandra.cepeda@fda.hhs.gov>          |
| Hi Sandra – the                               | Center has request we prepare a file of DCM complaints for webposting (b) (5)   |
| know what you                                 | prefer.   |
| Thank you so m                                | uch!  |
| Lee Anne                                      |   |
| Team Leader HFV-Center for Veterin            | eterinary Product Safety  g Administration  |
|   |   |